## Case 60

71 year old Chinese gentleman with history of diabetes and hypertension. Presented with nephrotic syndrome.





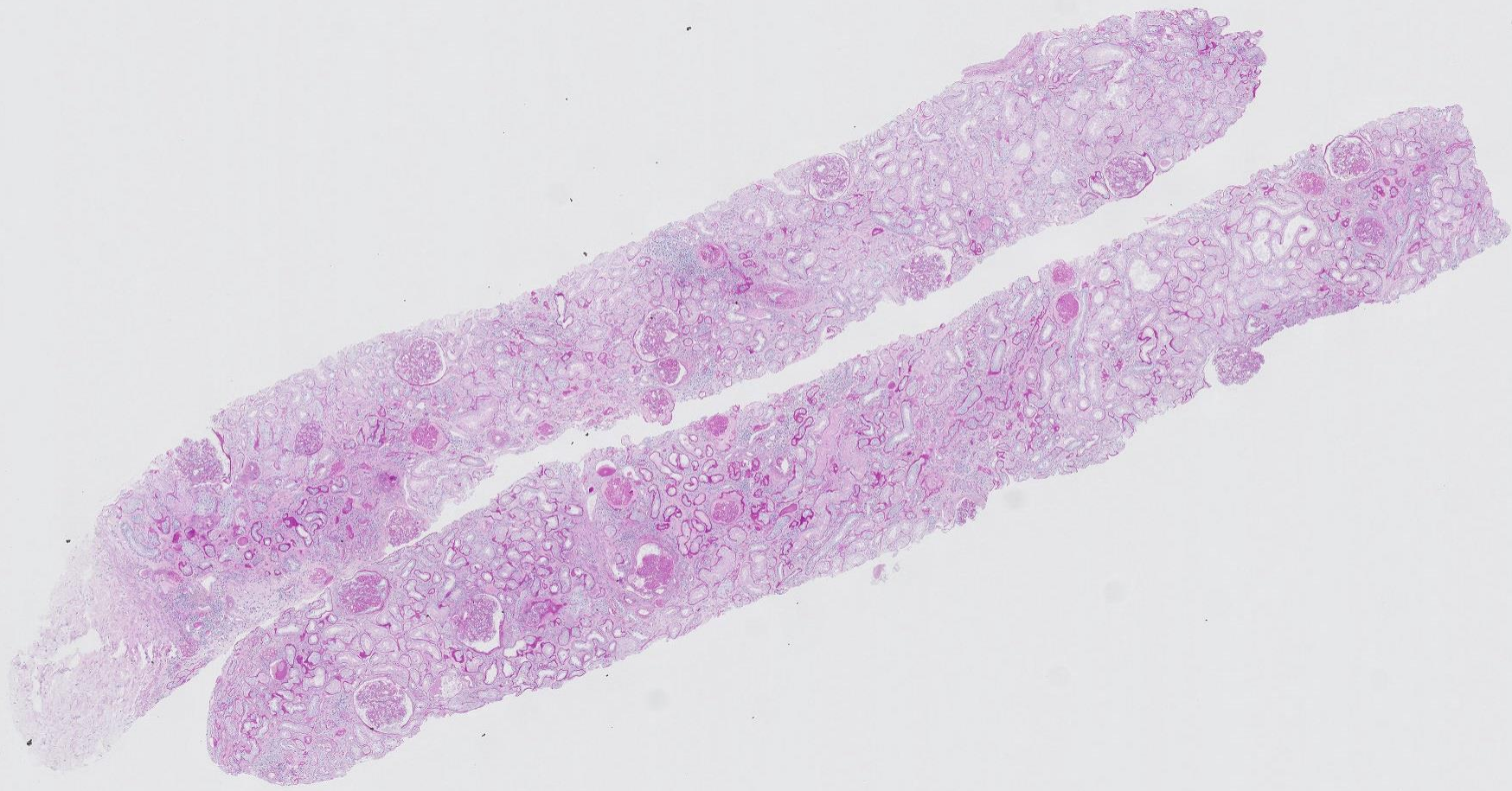

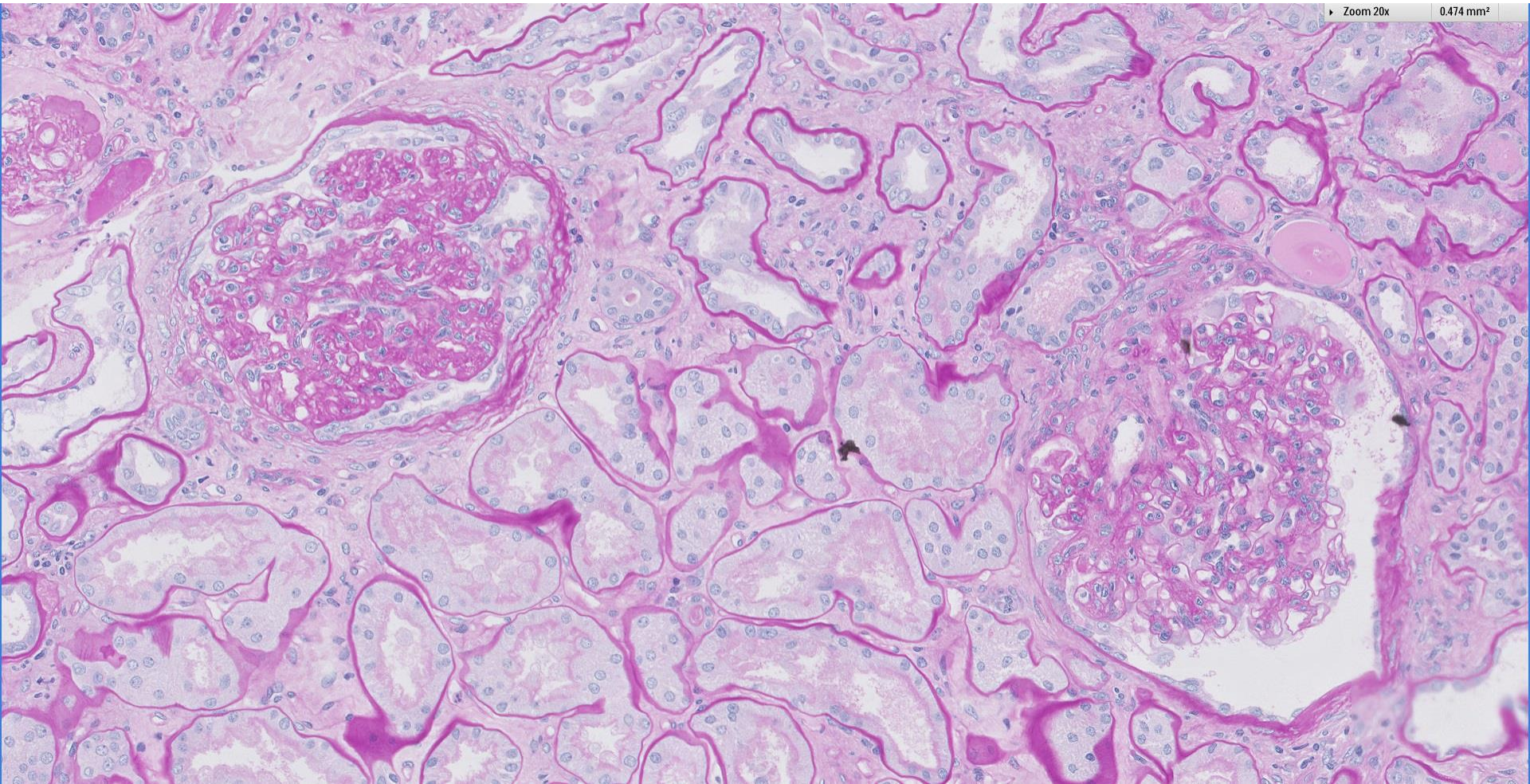

Zoom 20x

0.474 mm<sup>2</sup>

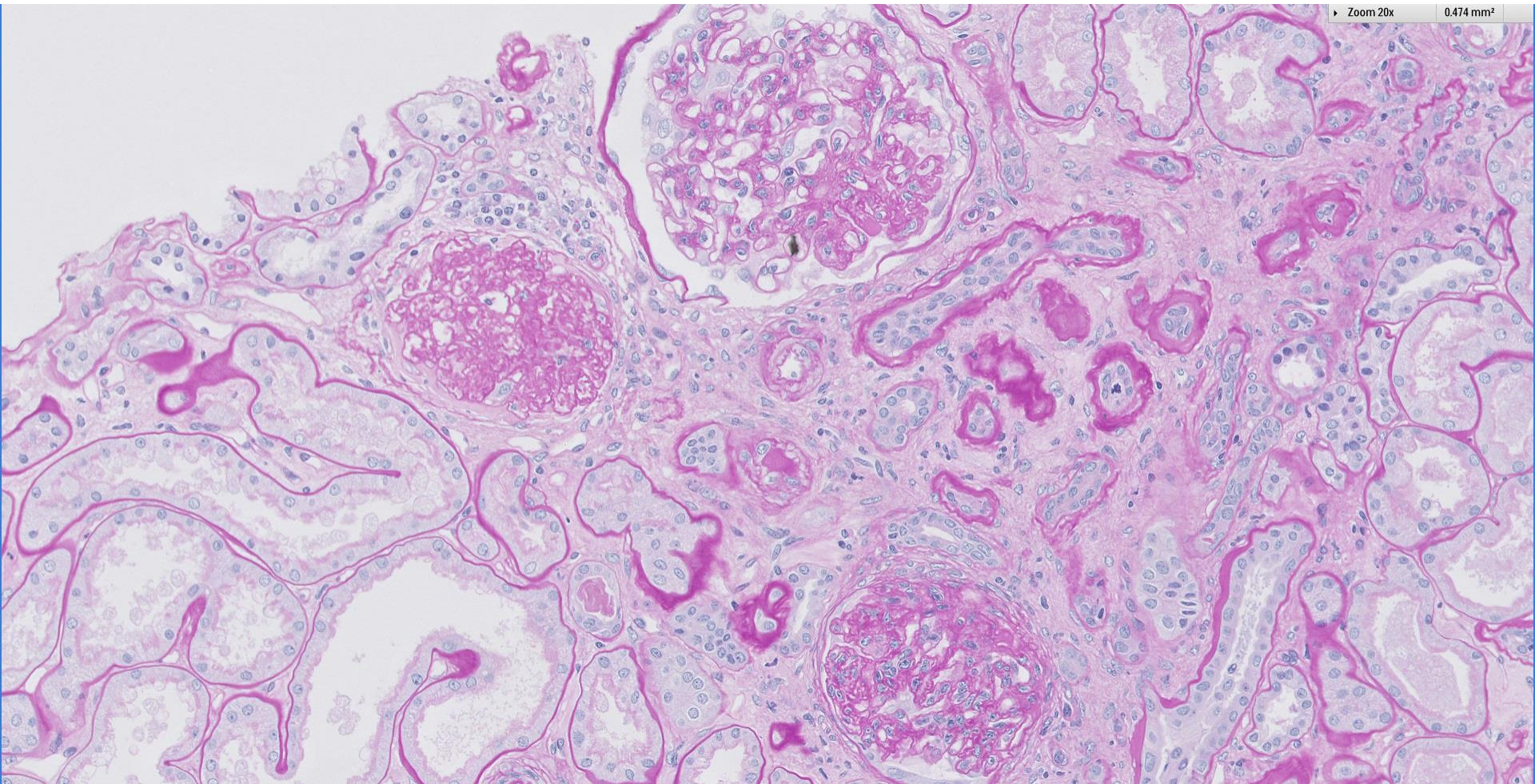

Zoom 20x

0.474 mm<sup>2</sup>



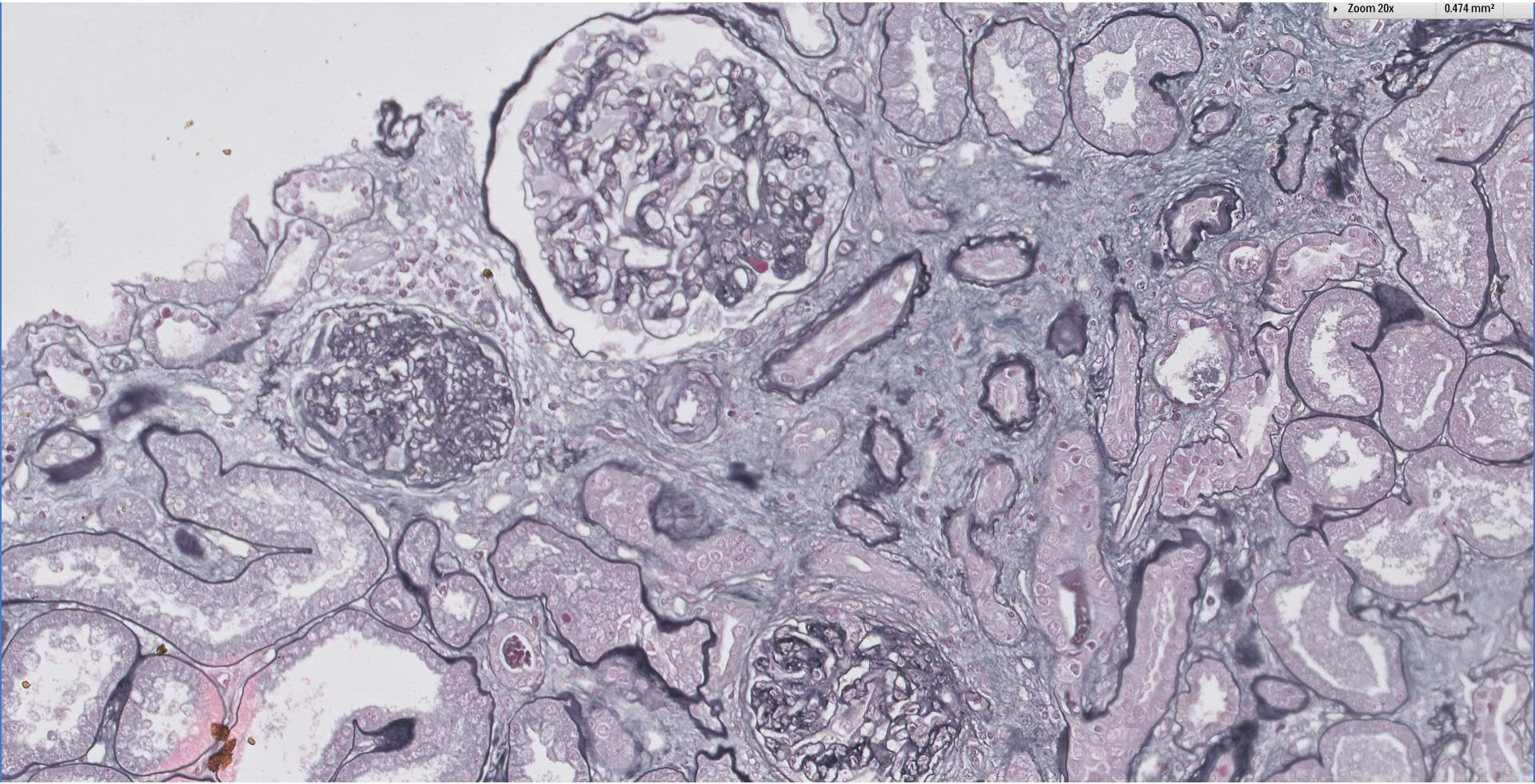

IgG



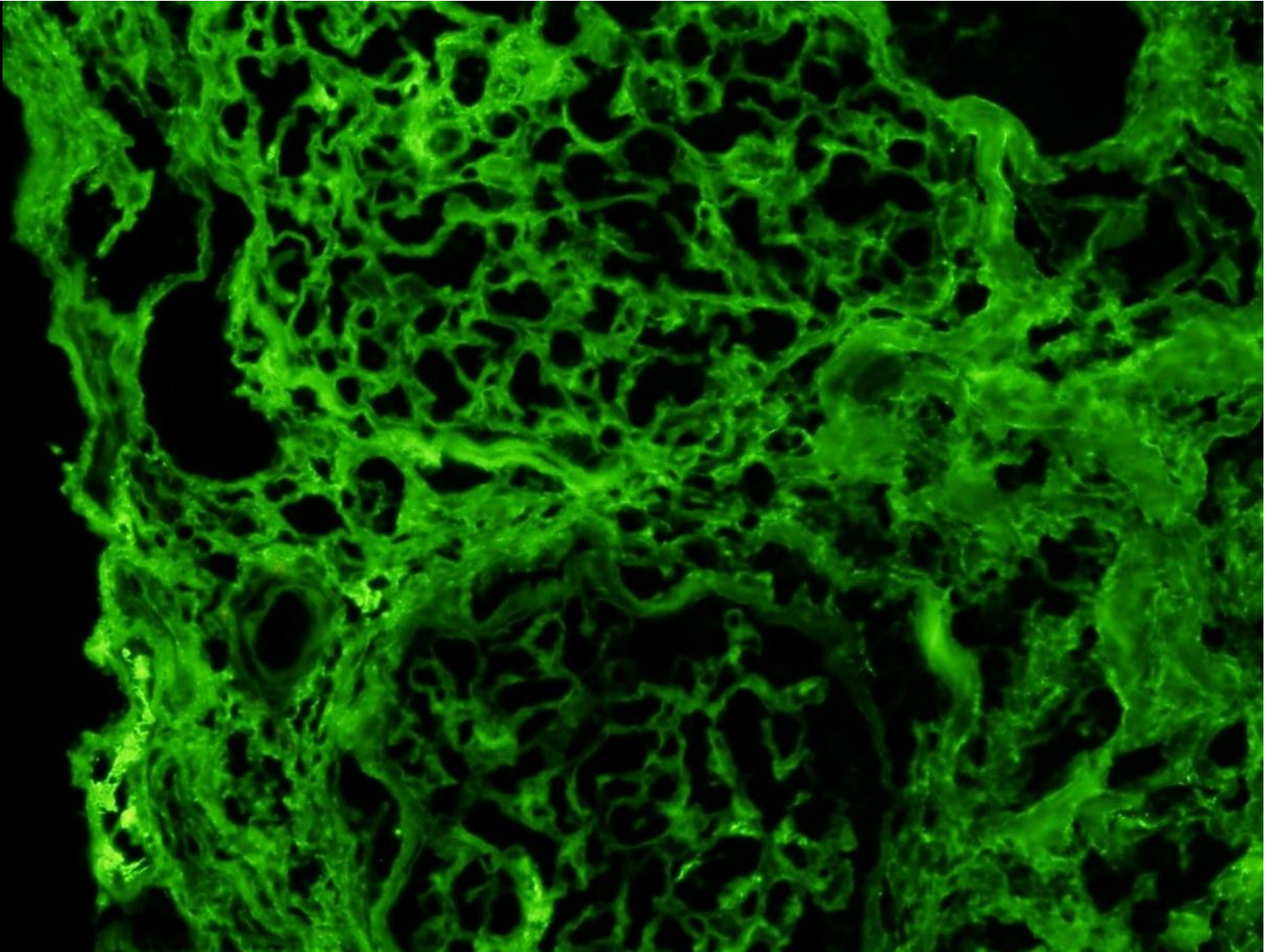

IgA

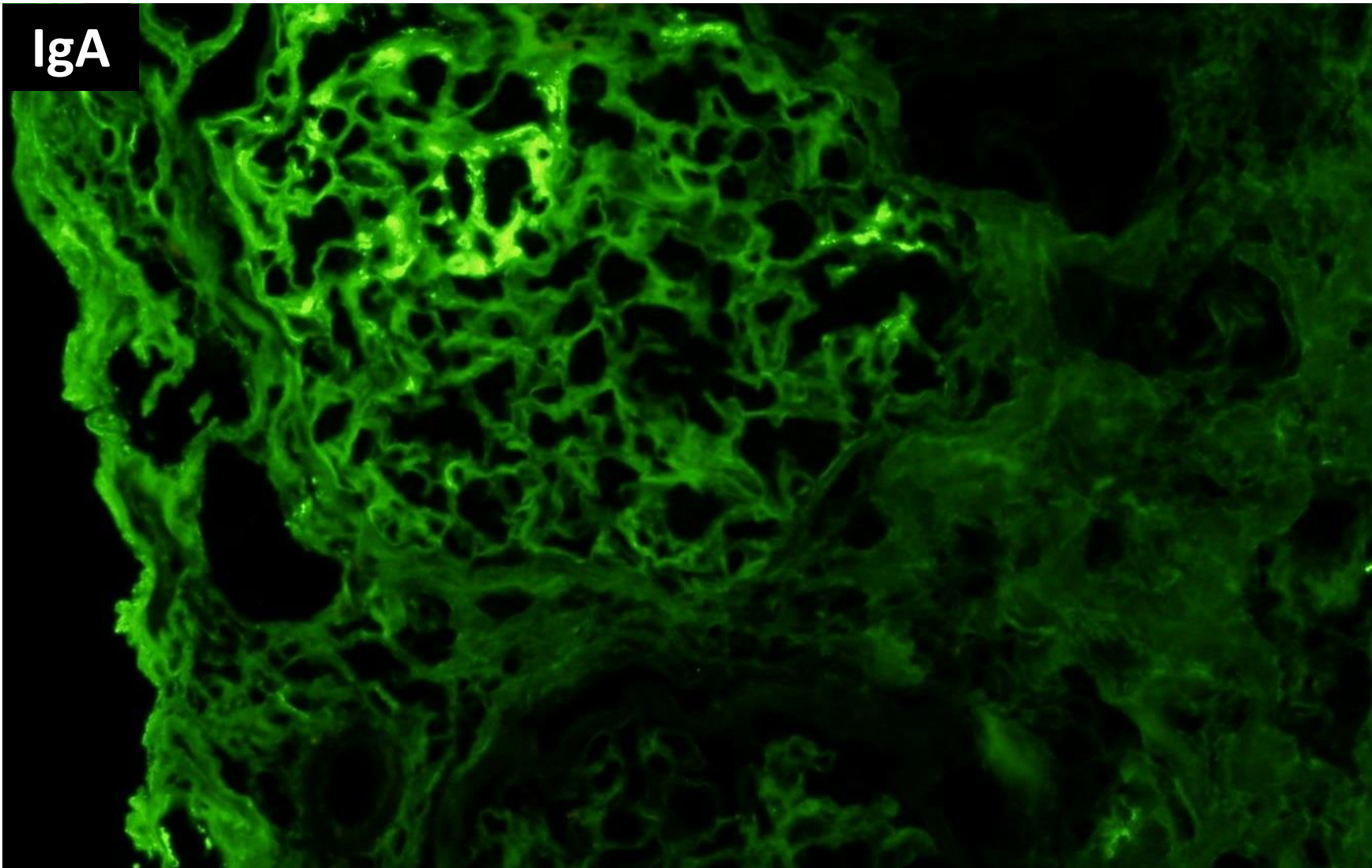

IgM

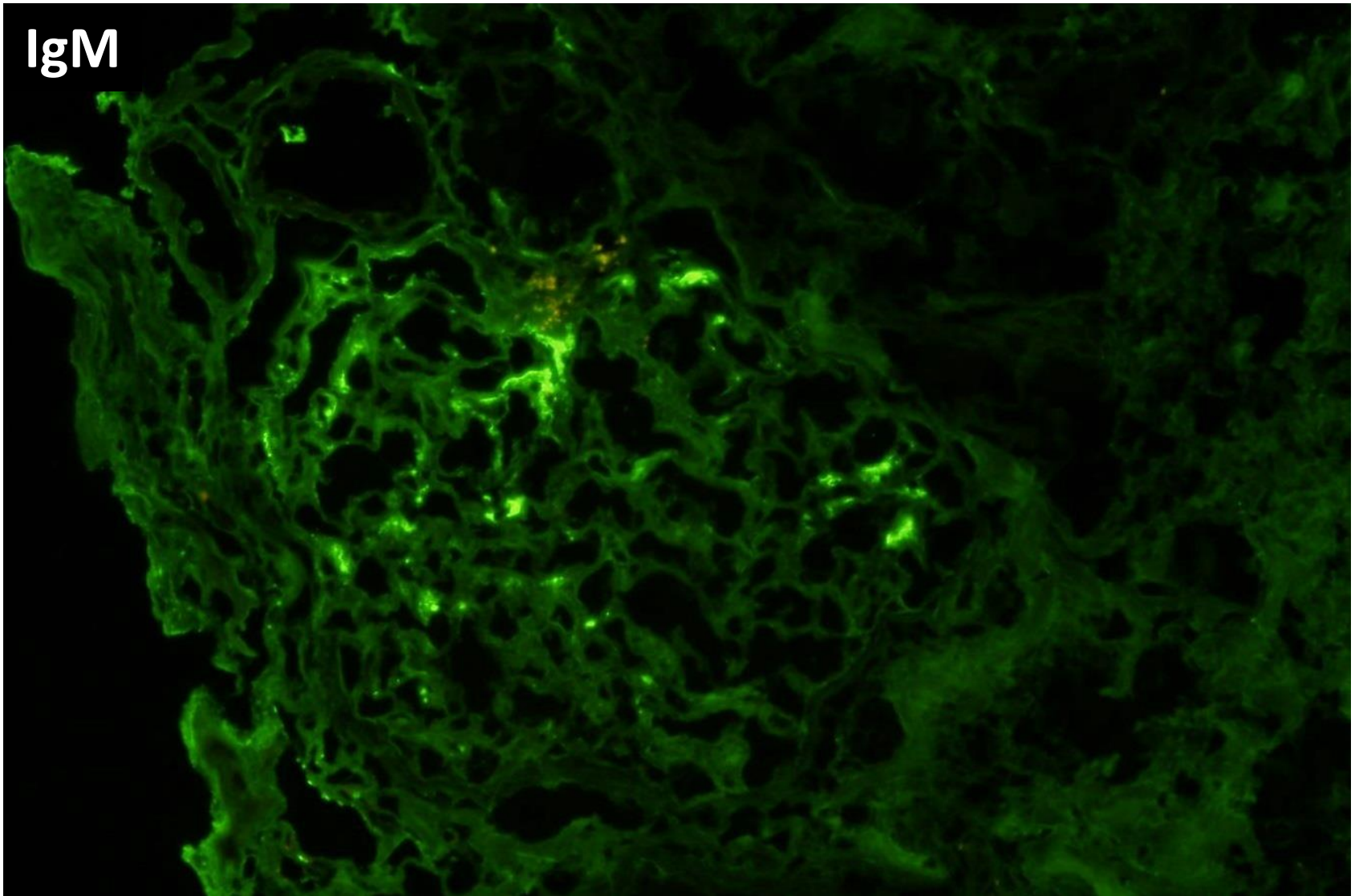

C3

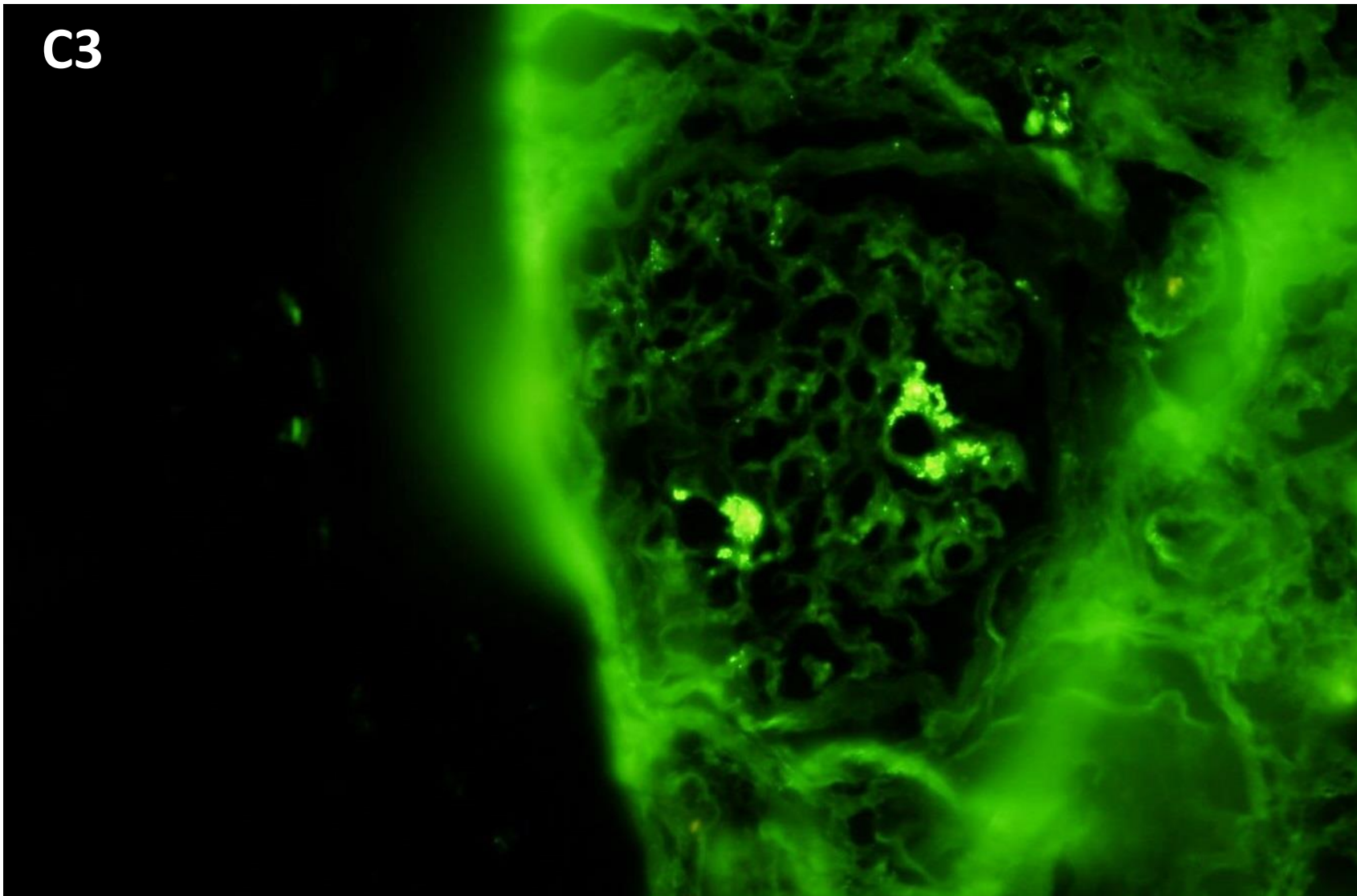

lambda

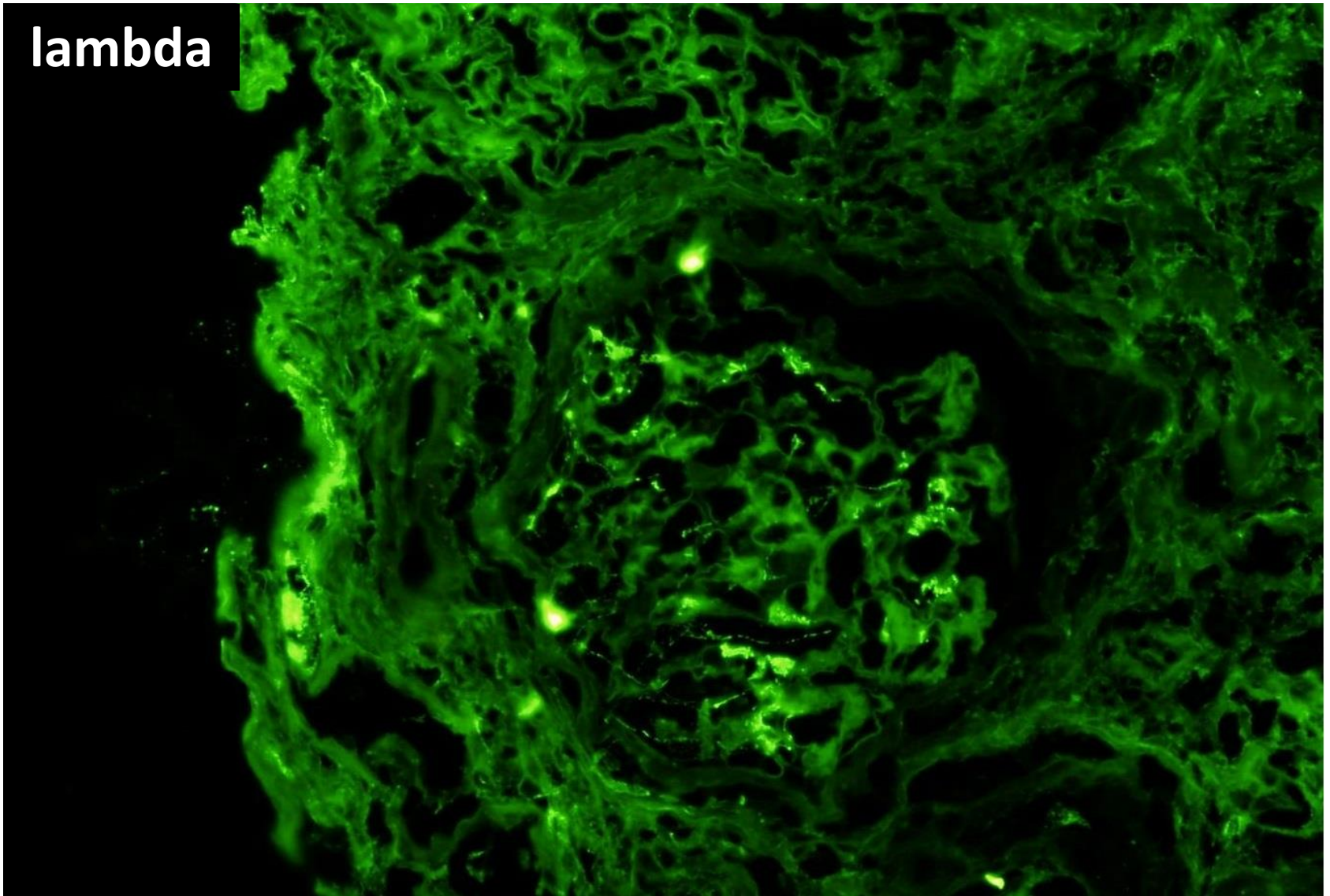

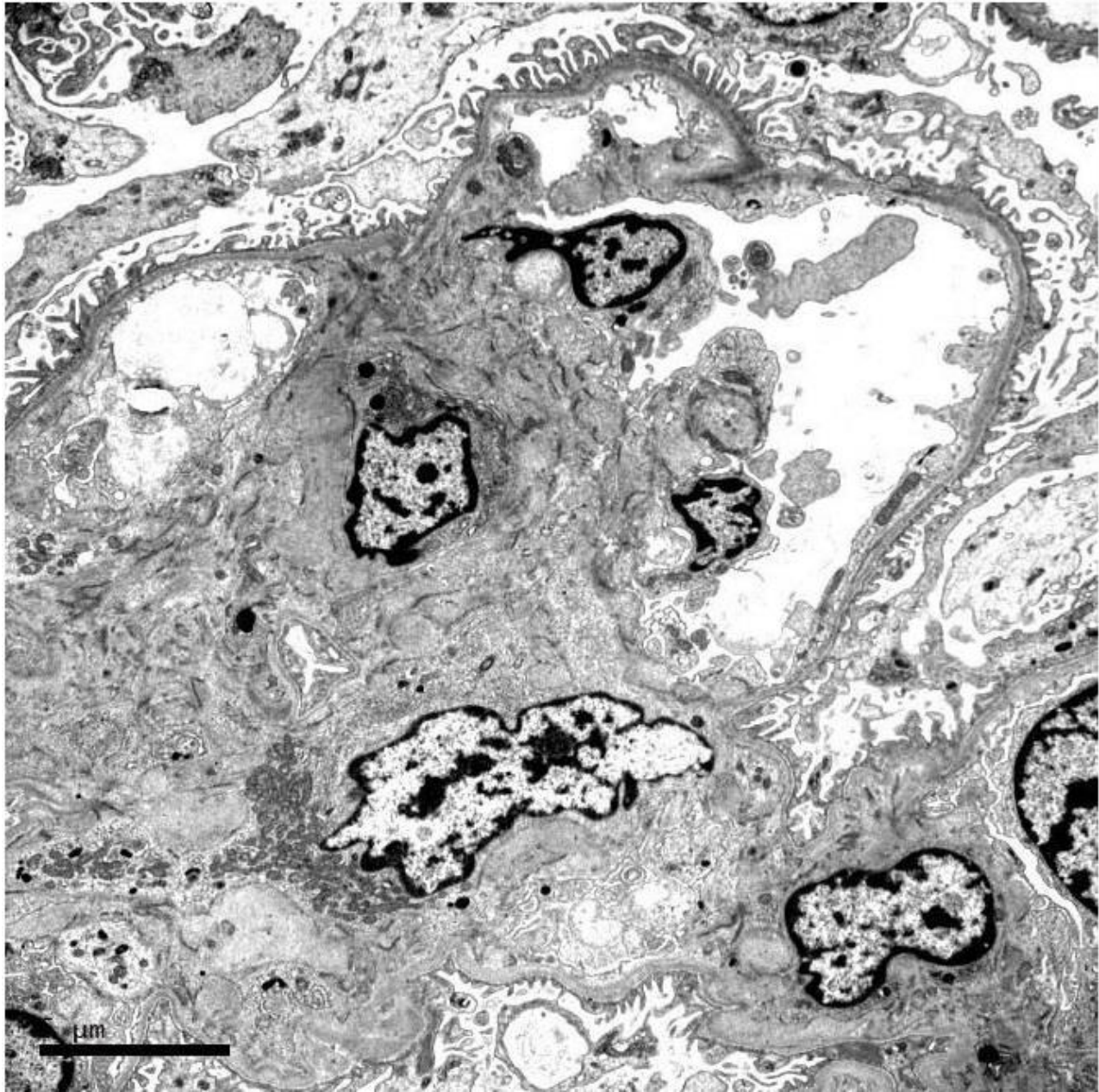

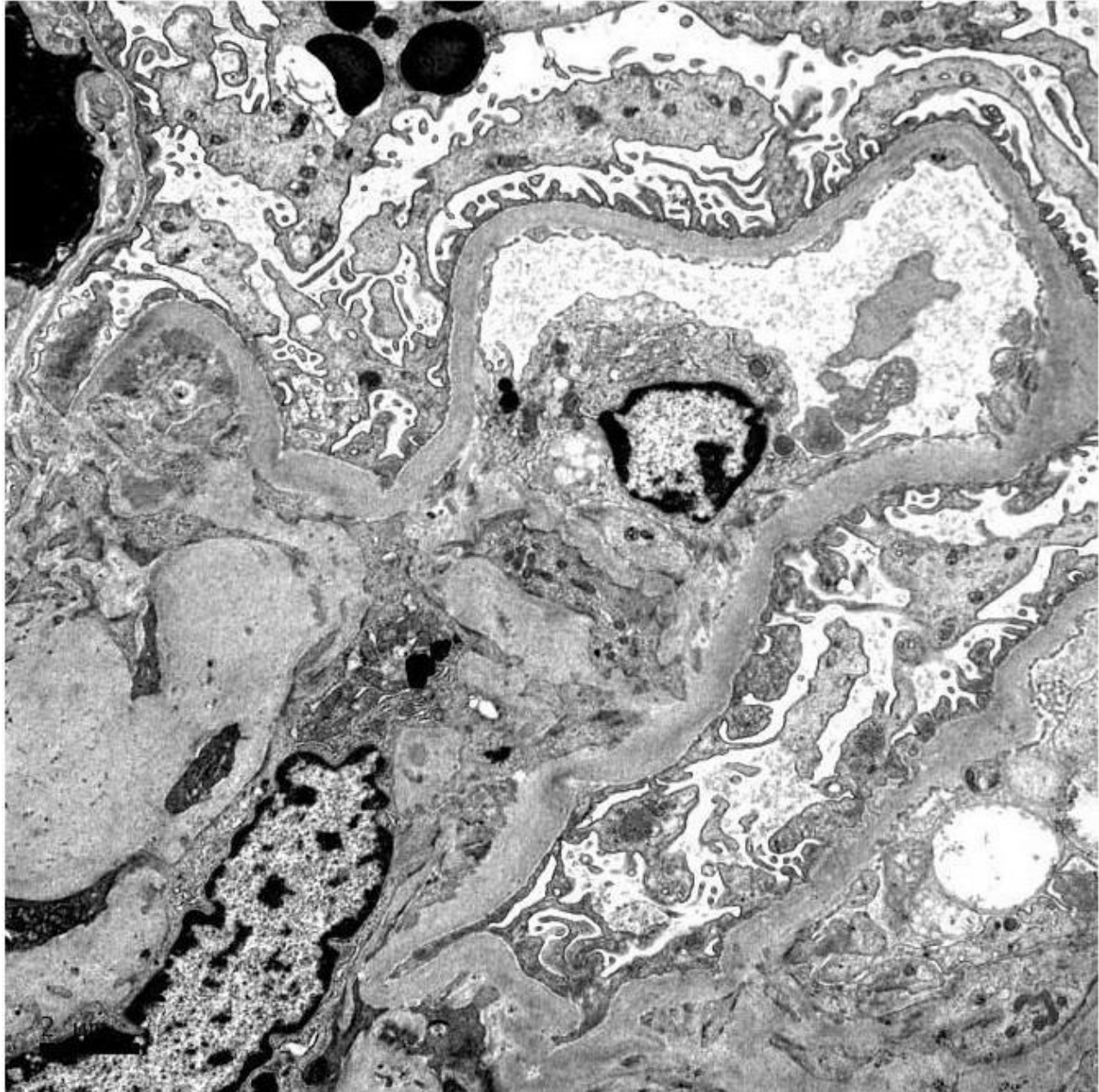

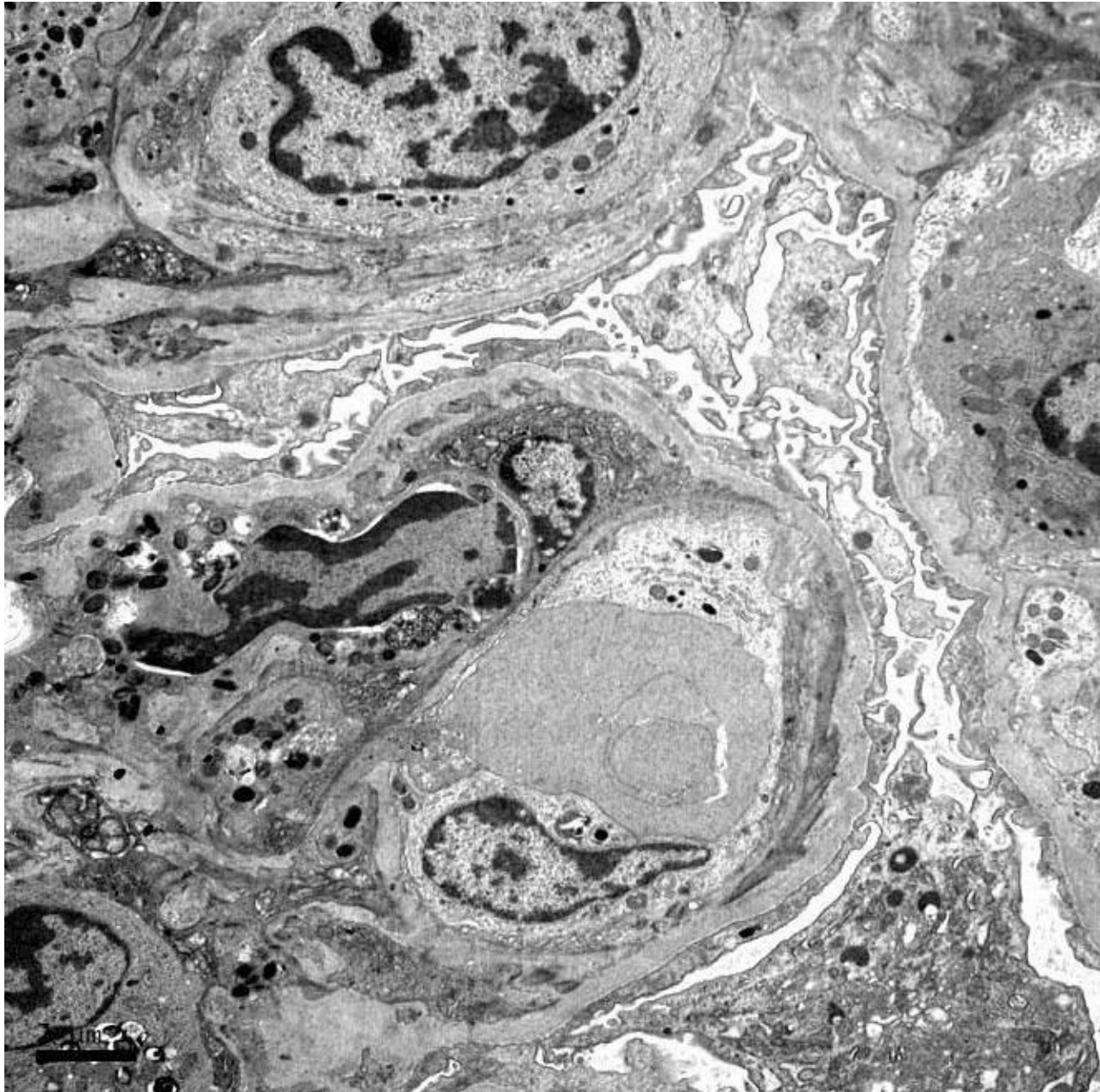

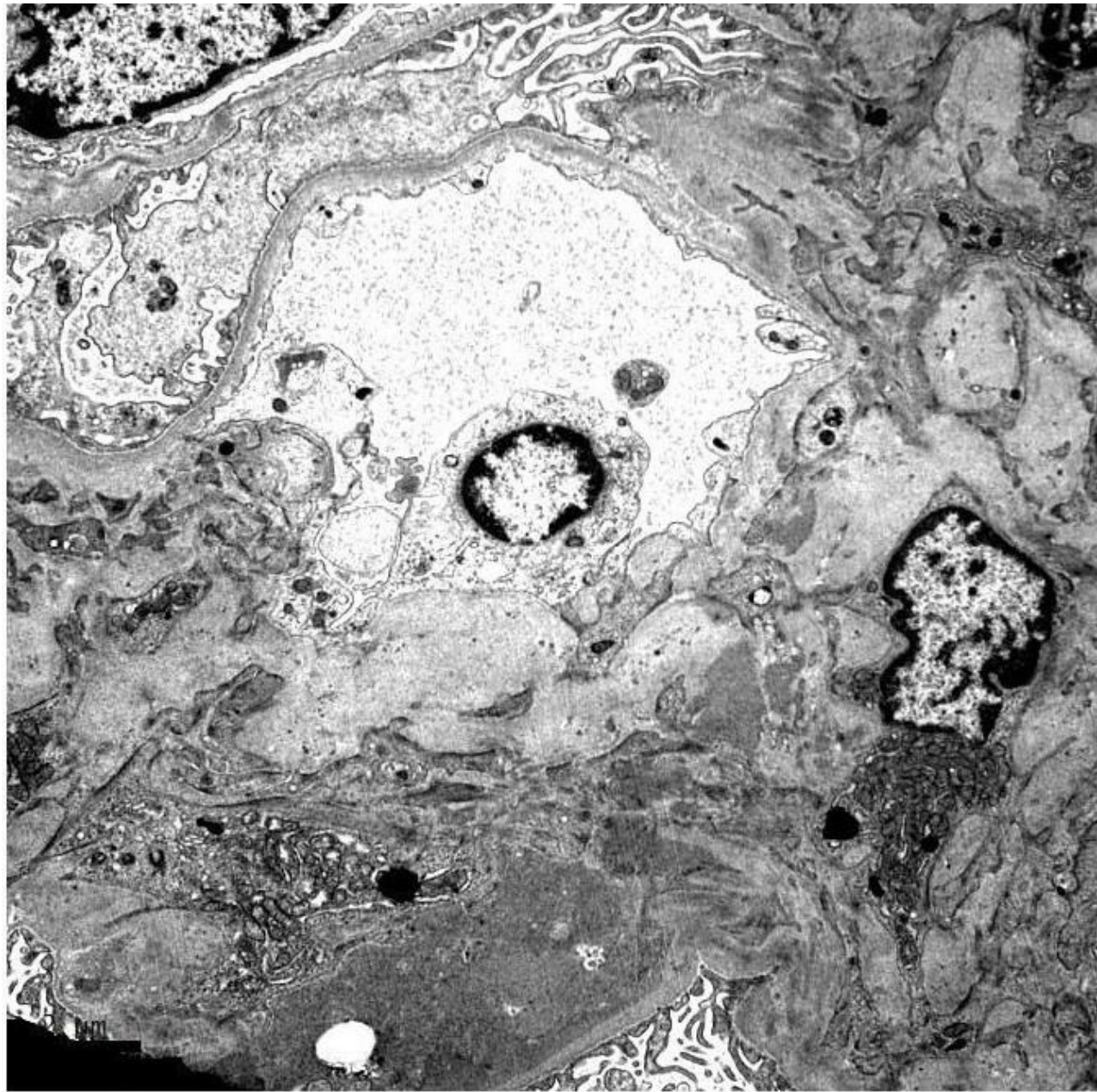

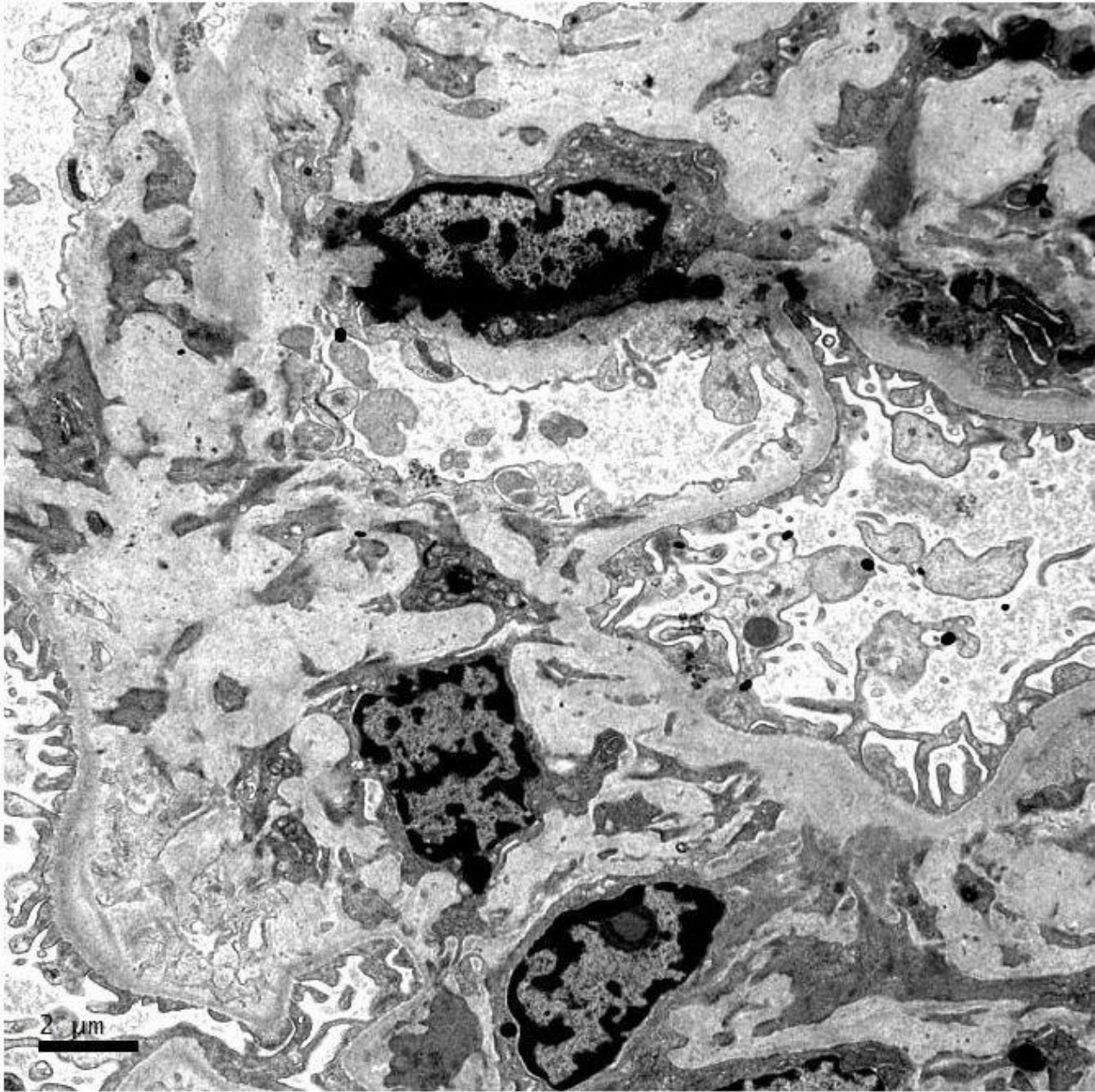

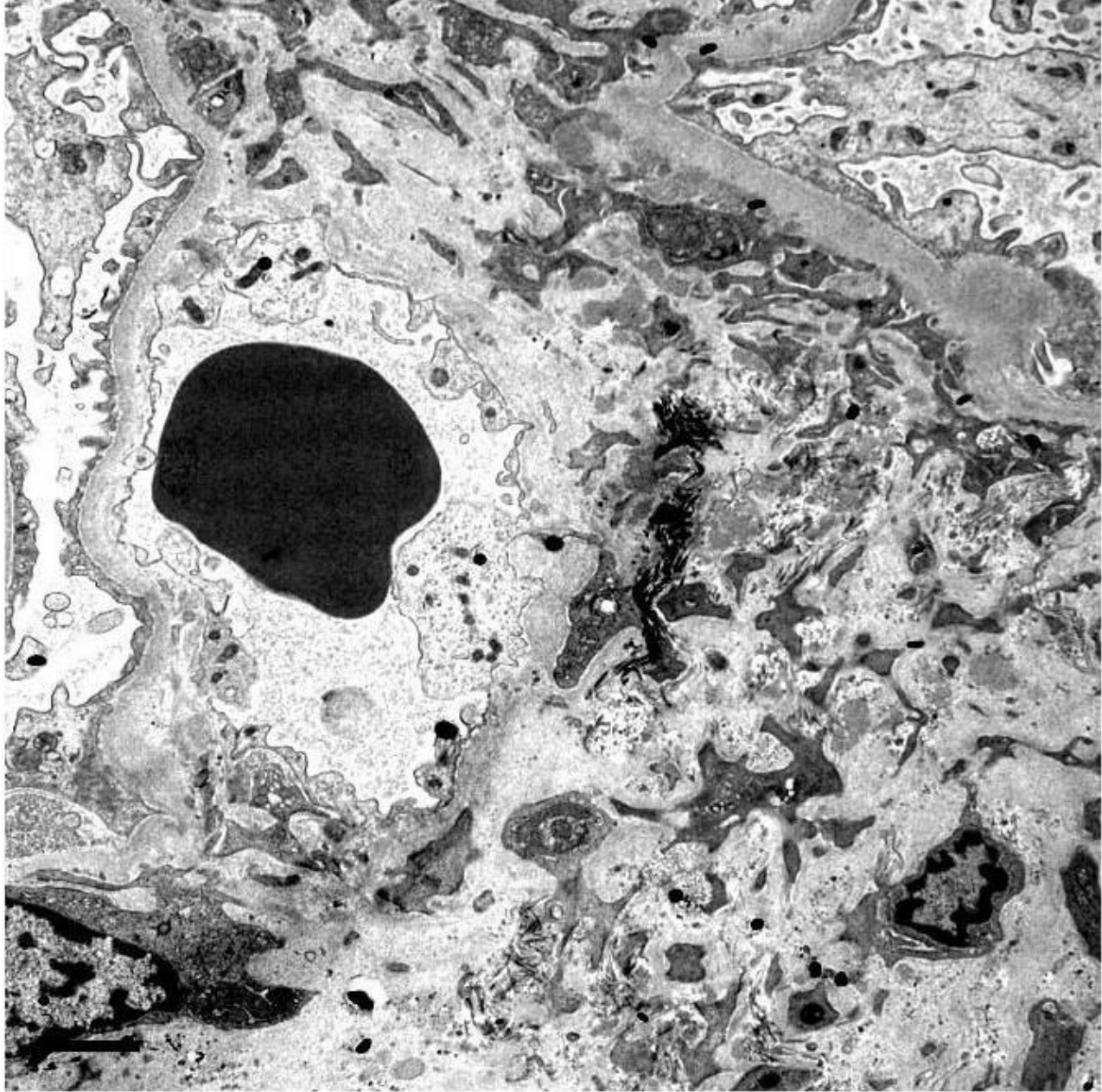

# RENAL BIOPSY CLINICOPATHOLOGICAL WORKSHOP 2018



**PATHOLOGY**



Division of Pathology  
Singapore General Hospital



Department of Renal Medicine  
Singapore General Hospital



**MEDICINE**