Case 58

50 year old Chinese lady with history of HTN. Presented with stage 3 CKD and nephrotic range proteinuria.

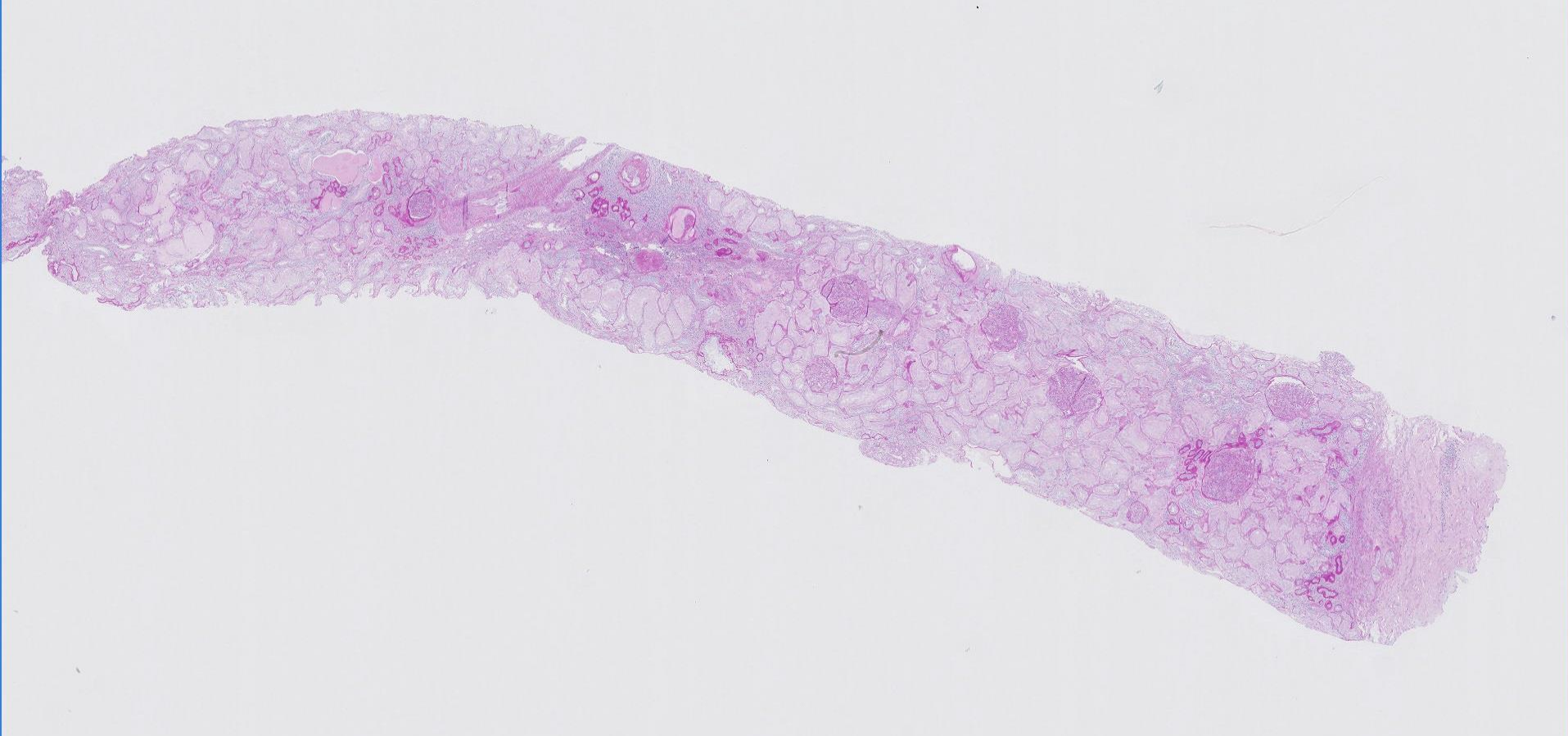

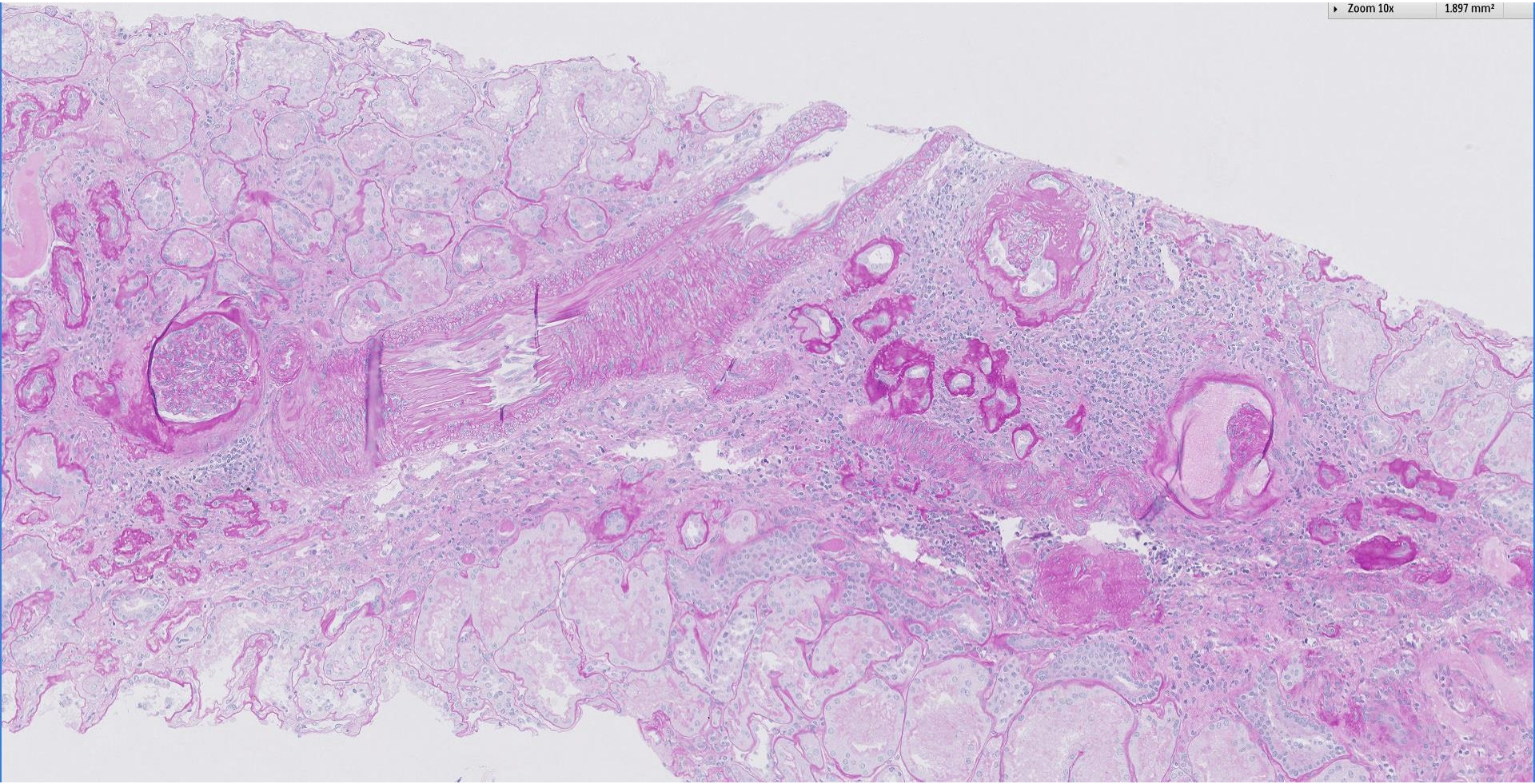

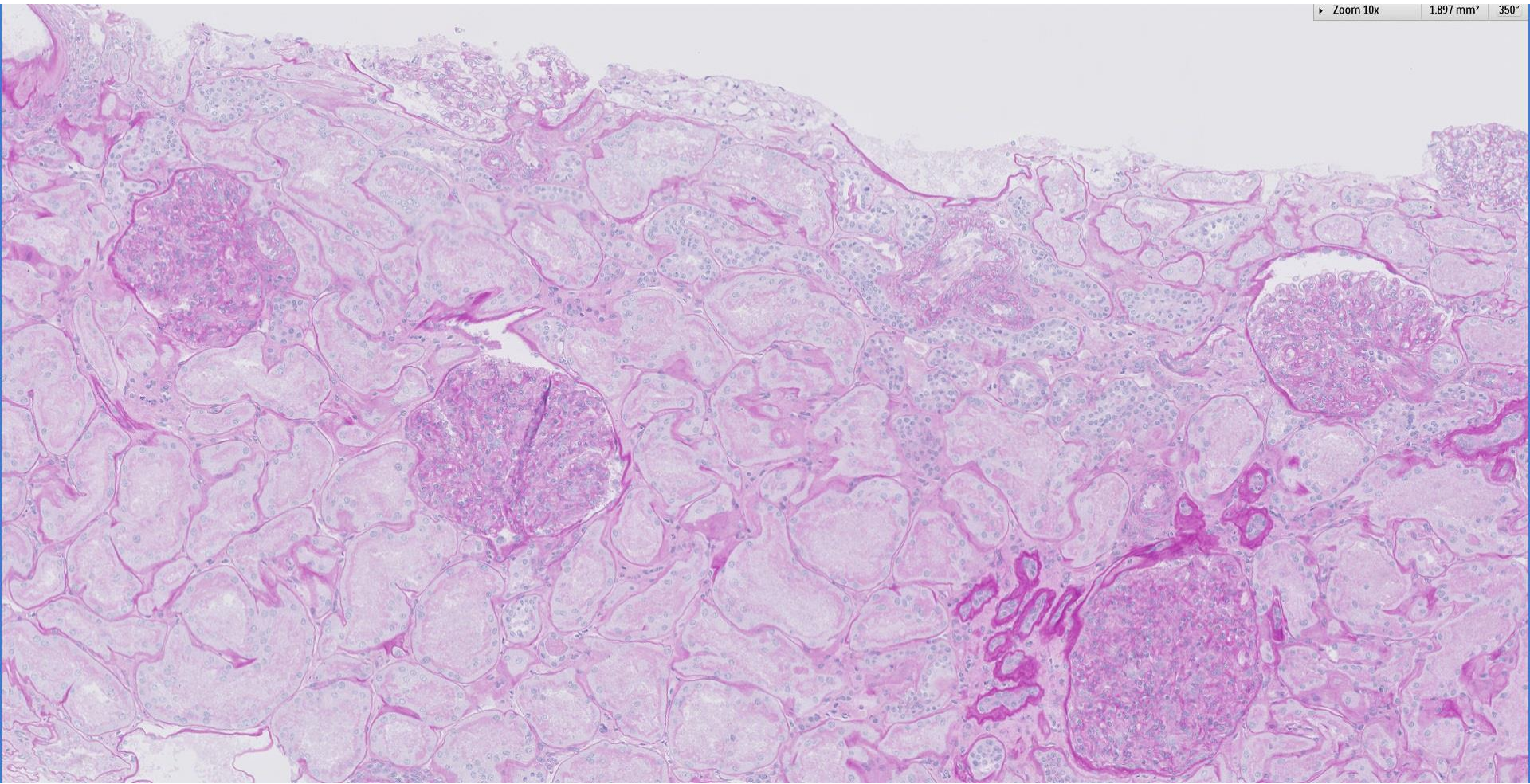

Zoom 20x

0.474 mm²

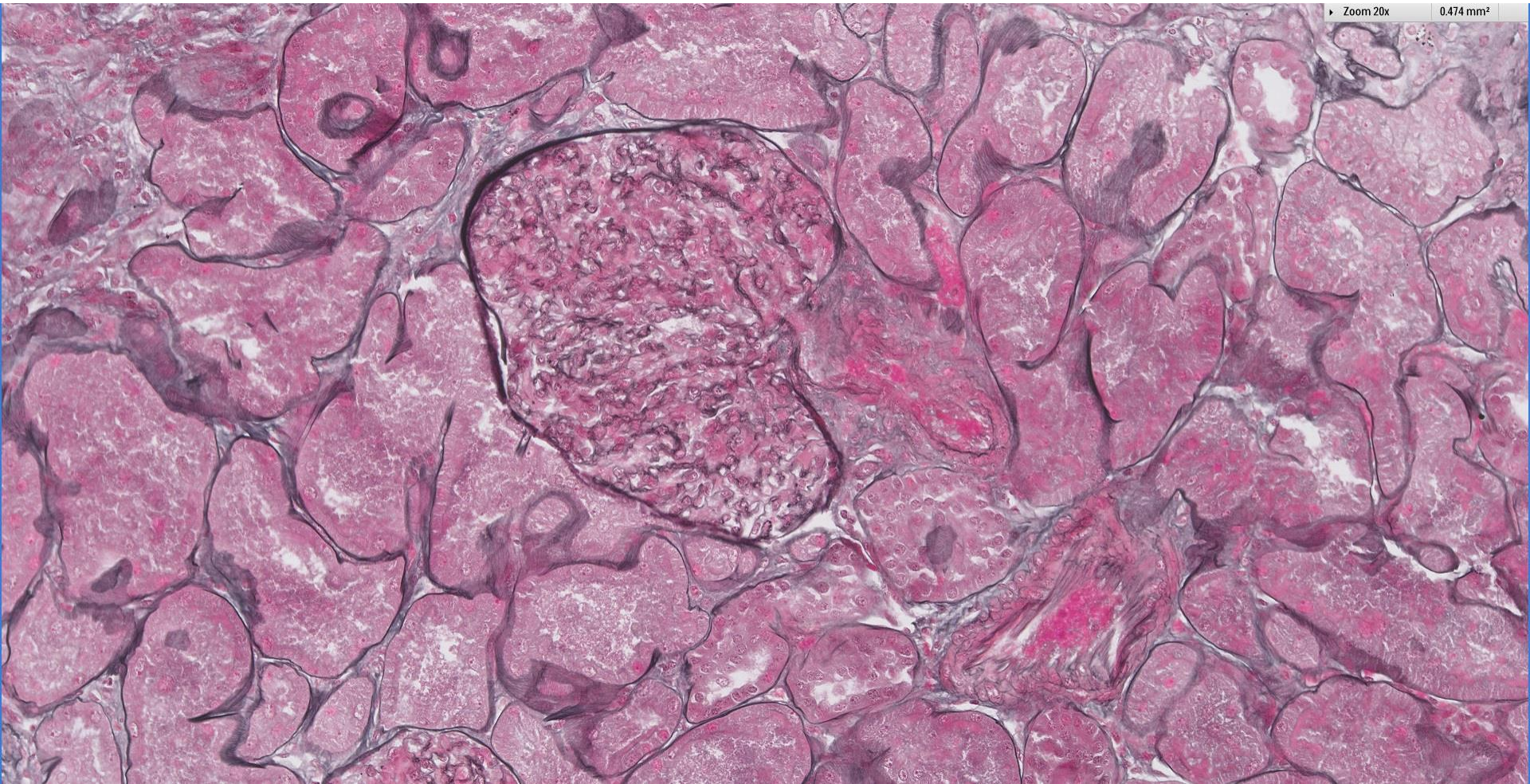

C3



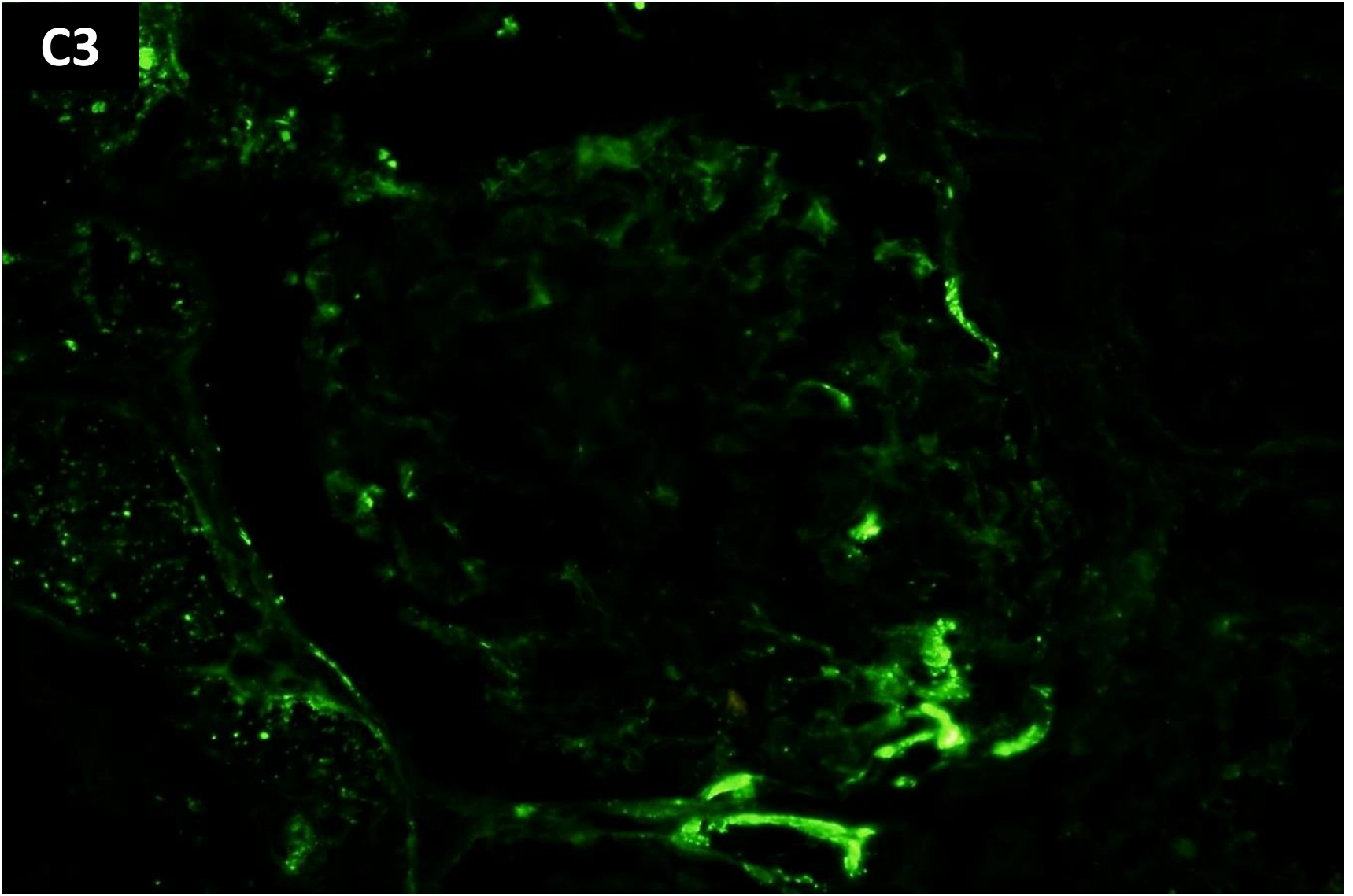

IgM









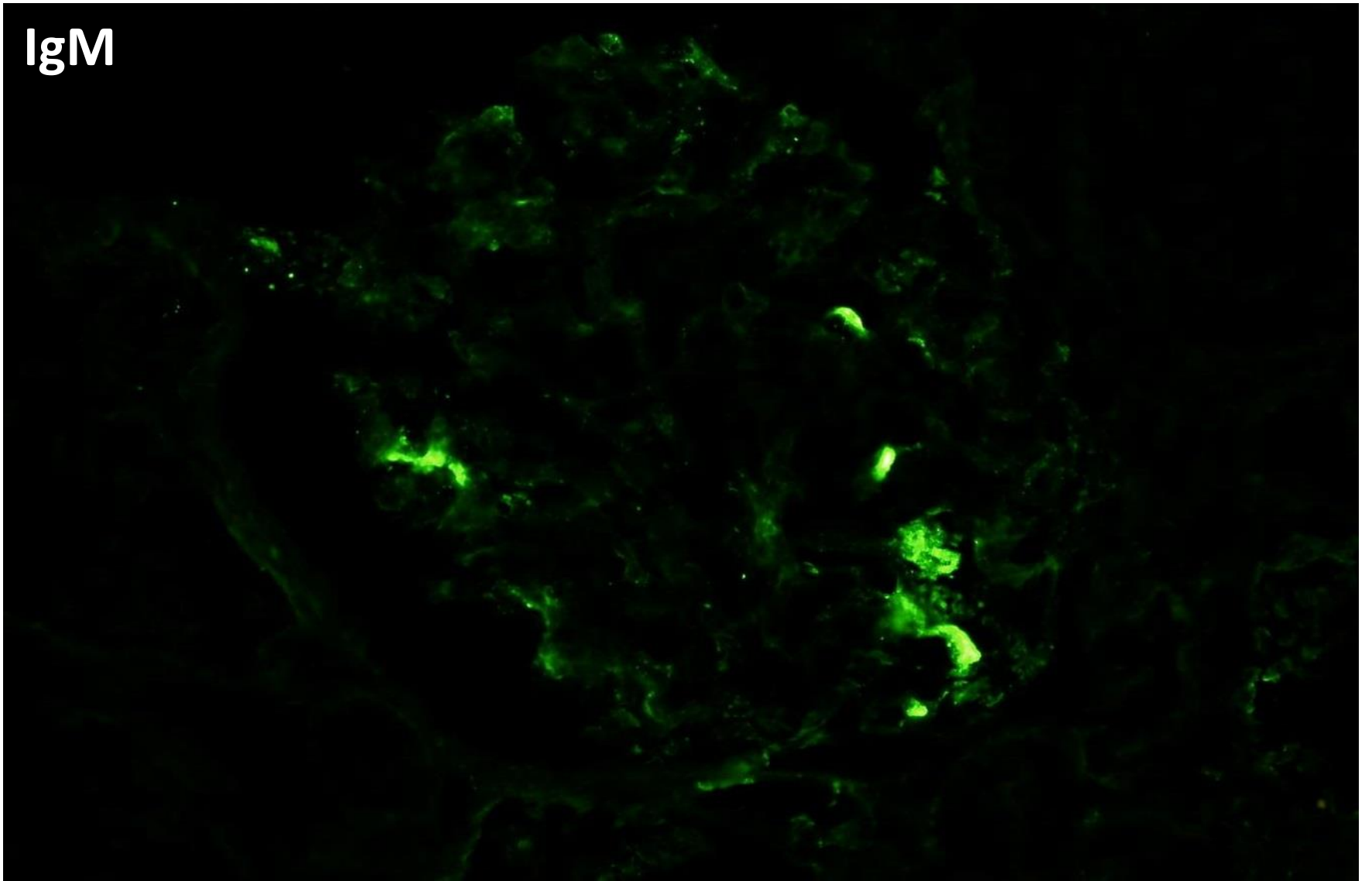

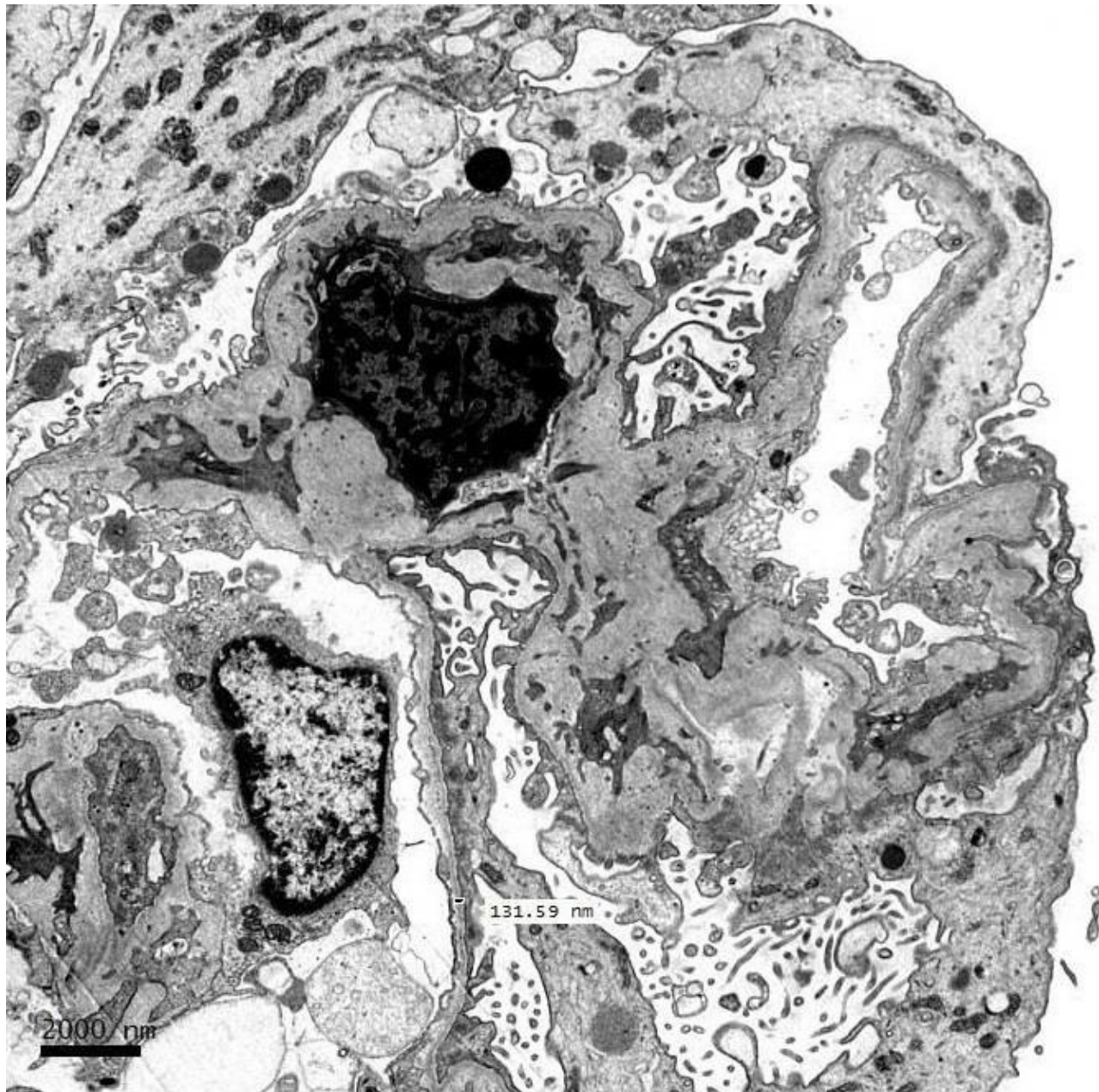

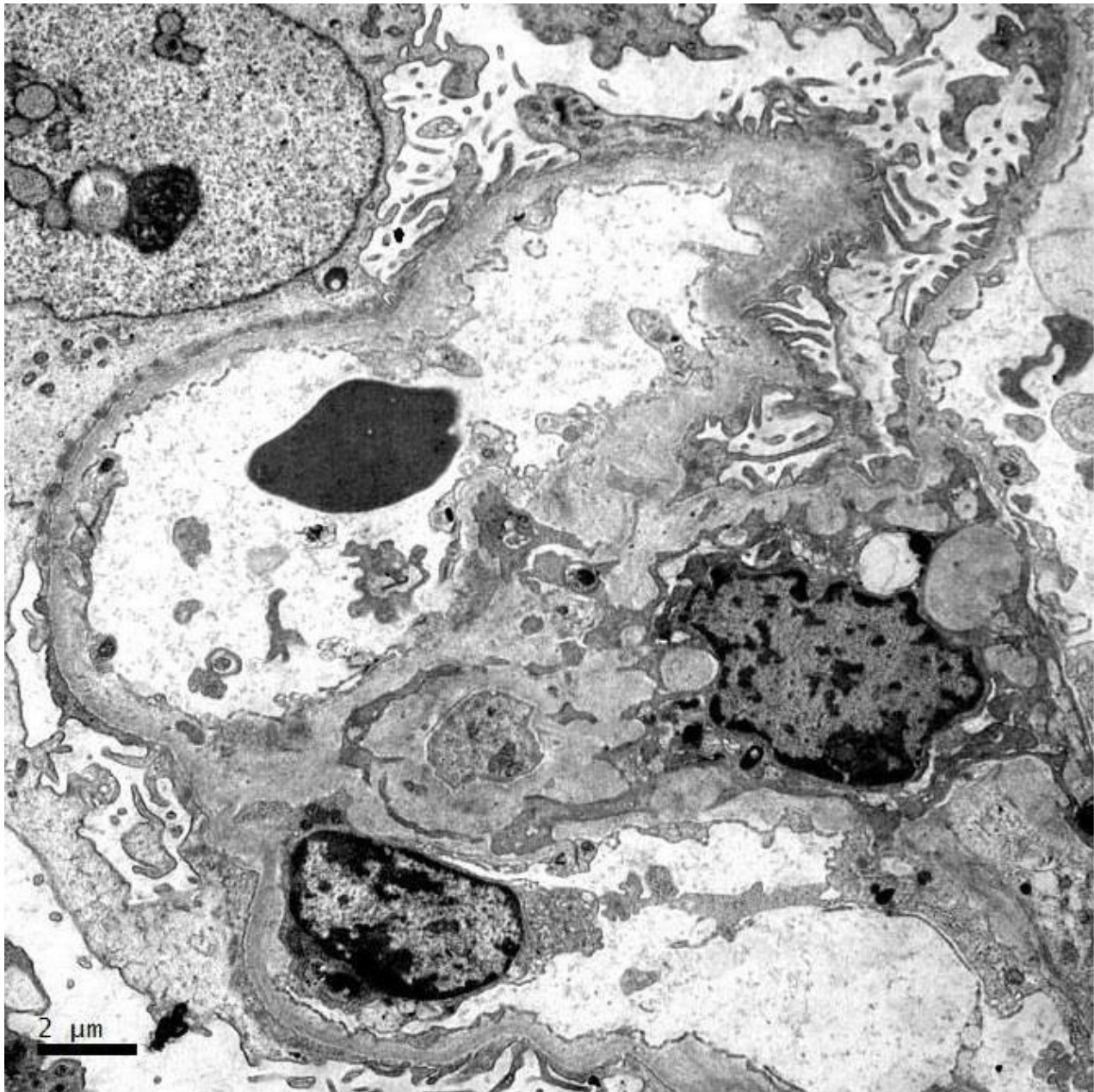

RENAL BIOPSY CLINICOPATHOLOGICAL WORKSHOP 2018



PATHOLOGY



Division of Pathology
Singapore General Hospital



Department of Renal Medicine
Singapore General Hospital



MEDICINE