## *Case 57*

41 year old Chinese lady who had a previous biopsy showing IgAN. Defaulted treatment and presented with hypertensive urgency and AKI 3 years later.



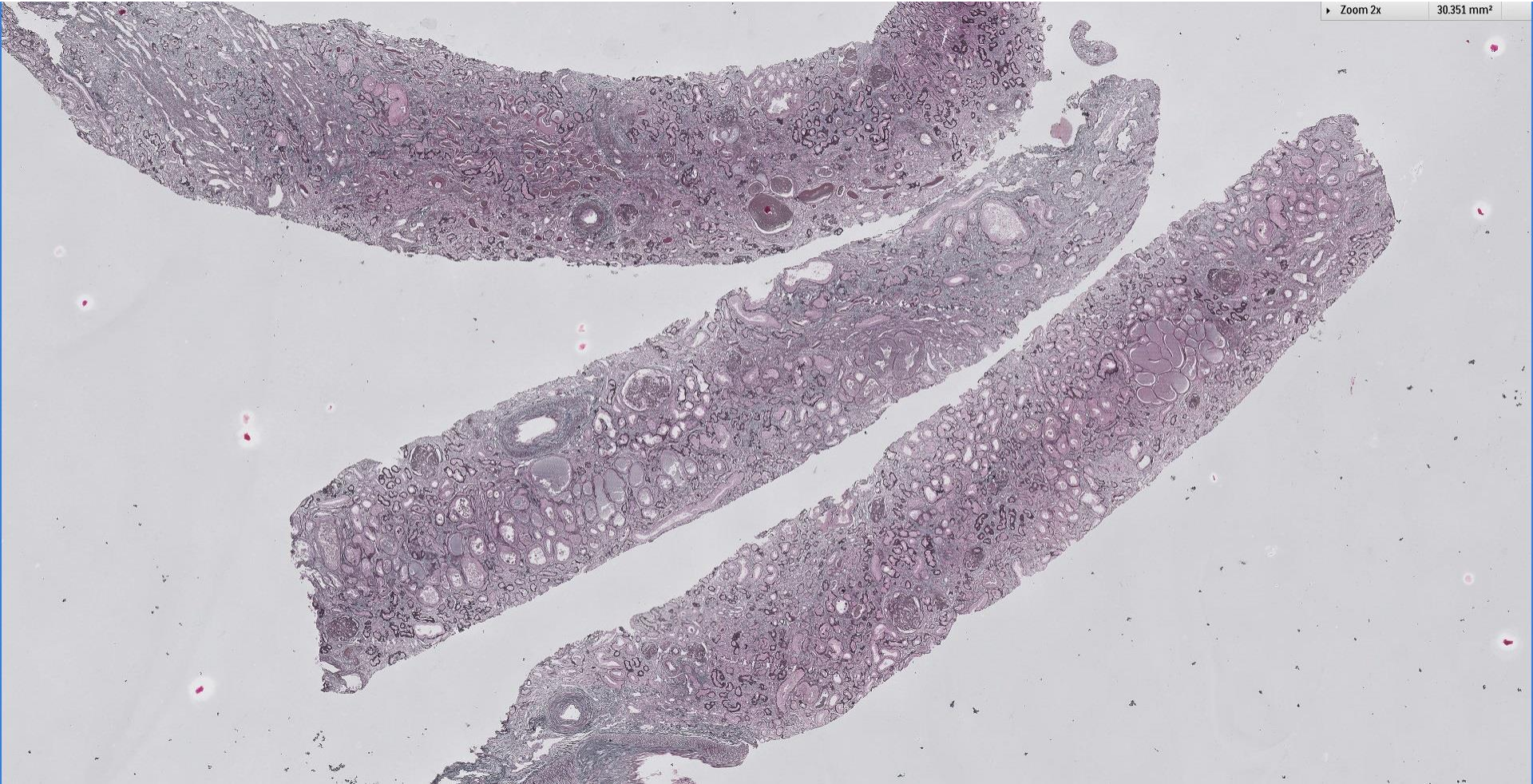

Zoom 10x

1.897 mm<sup>2</sup>



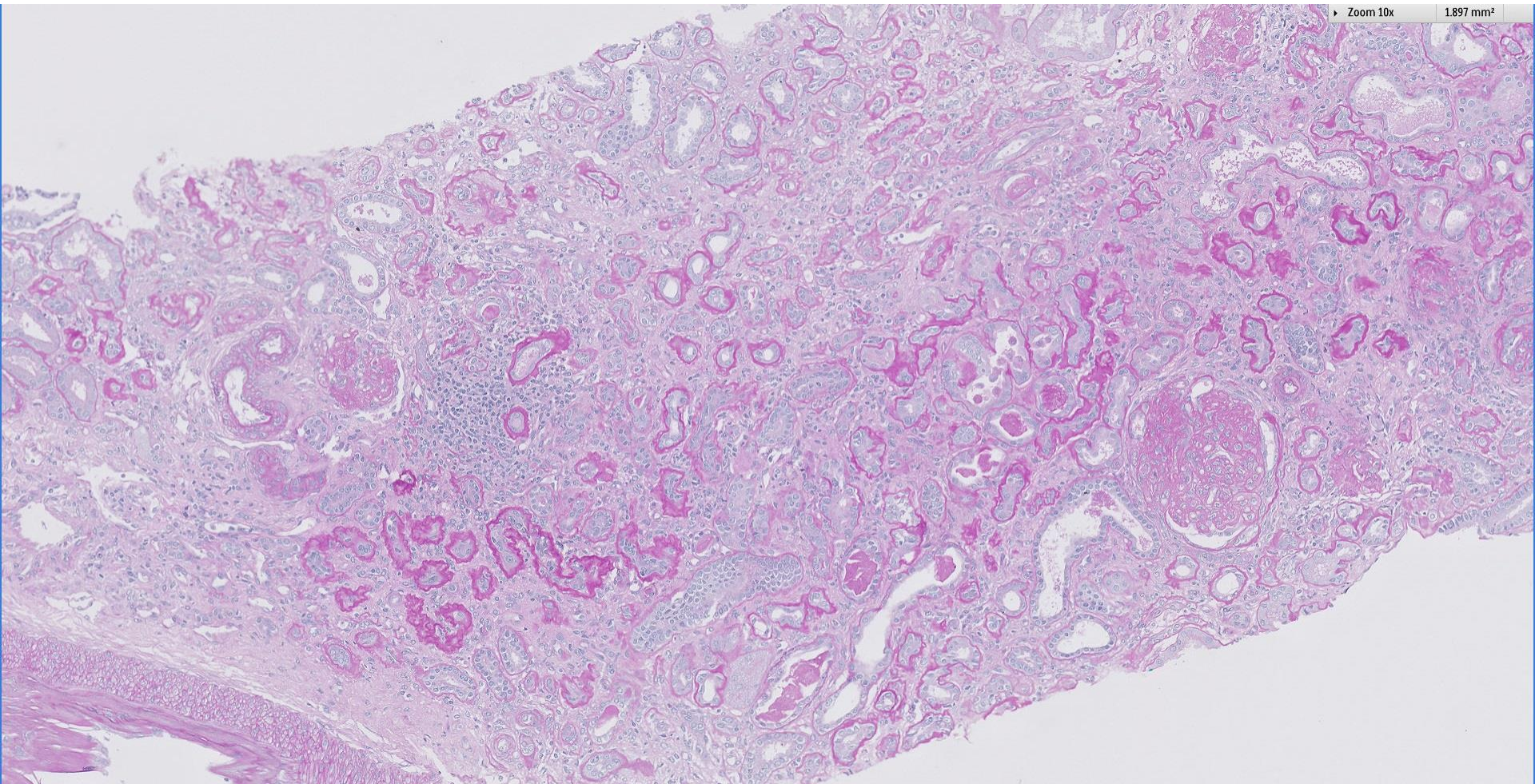

Zoom 40x

0.119 mm<sup>2</sup>

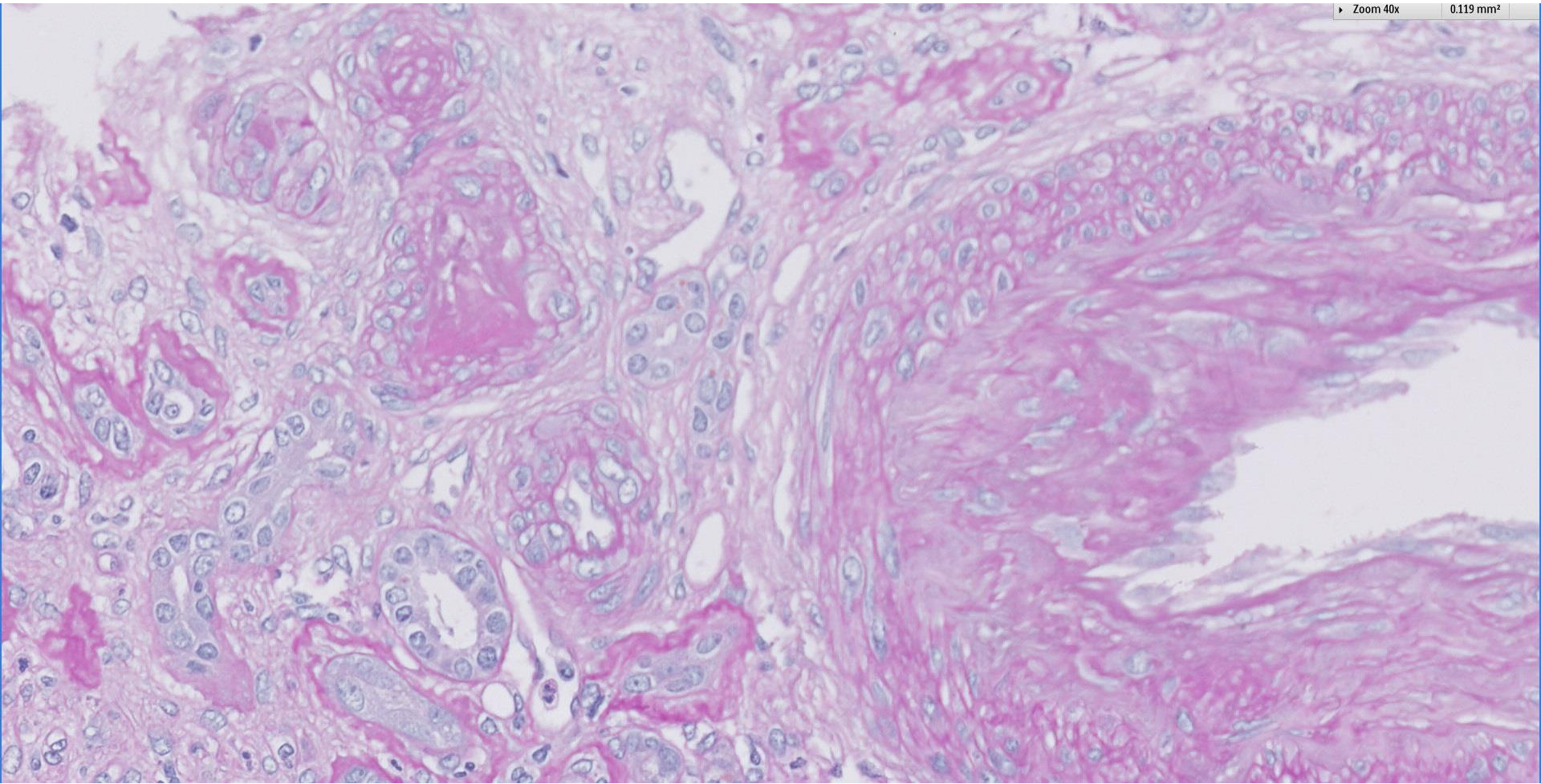

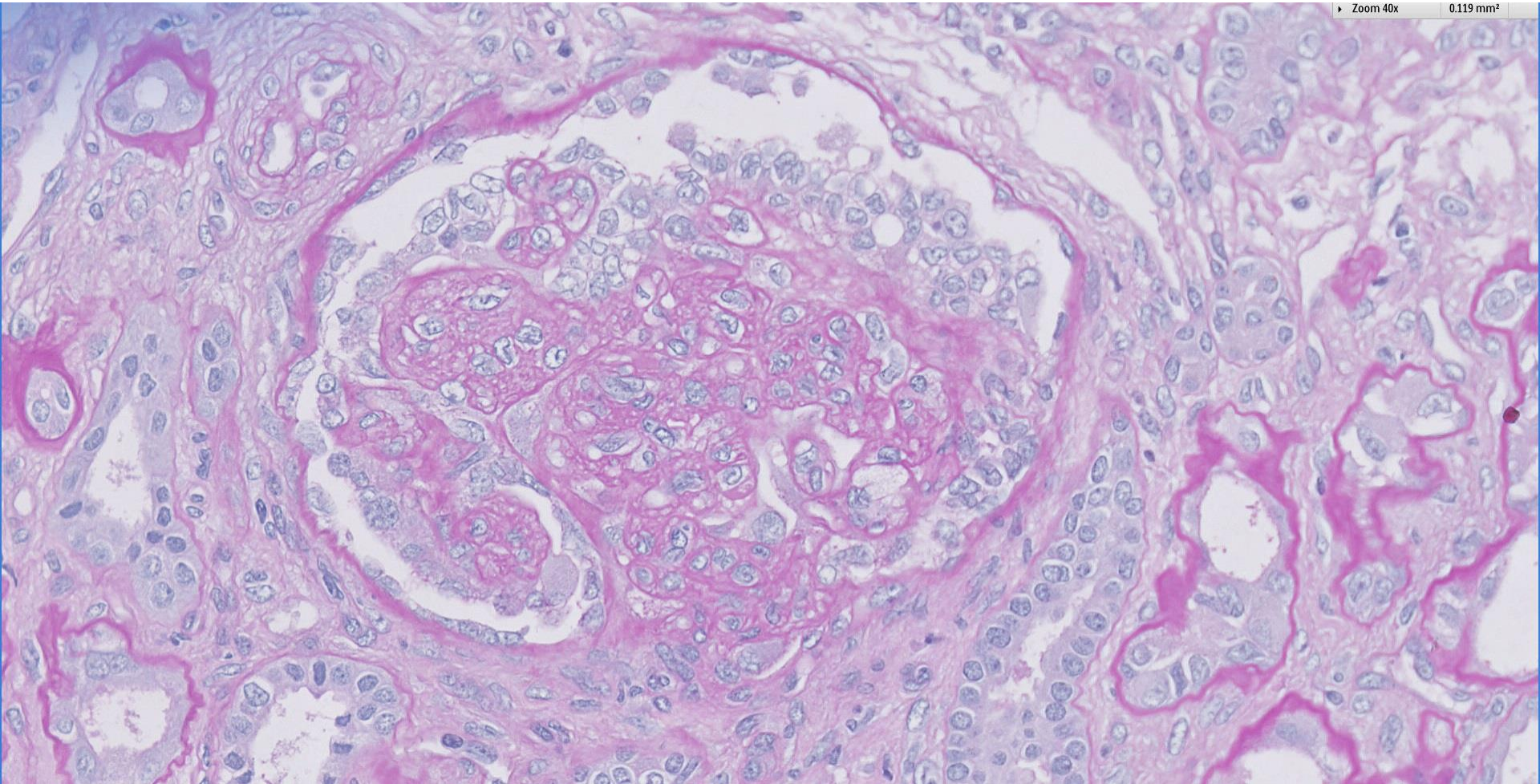

IgG



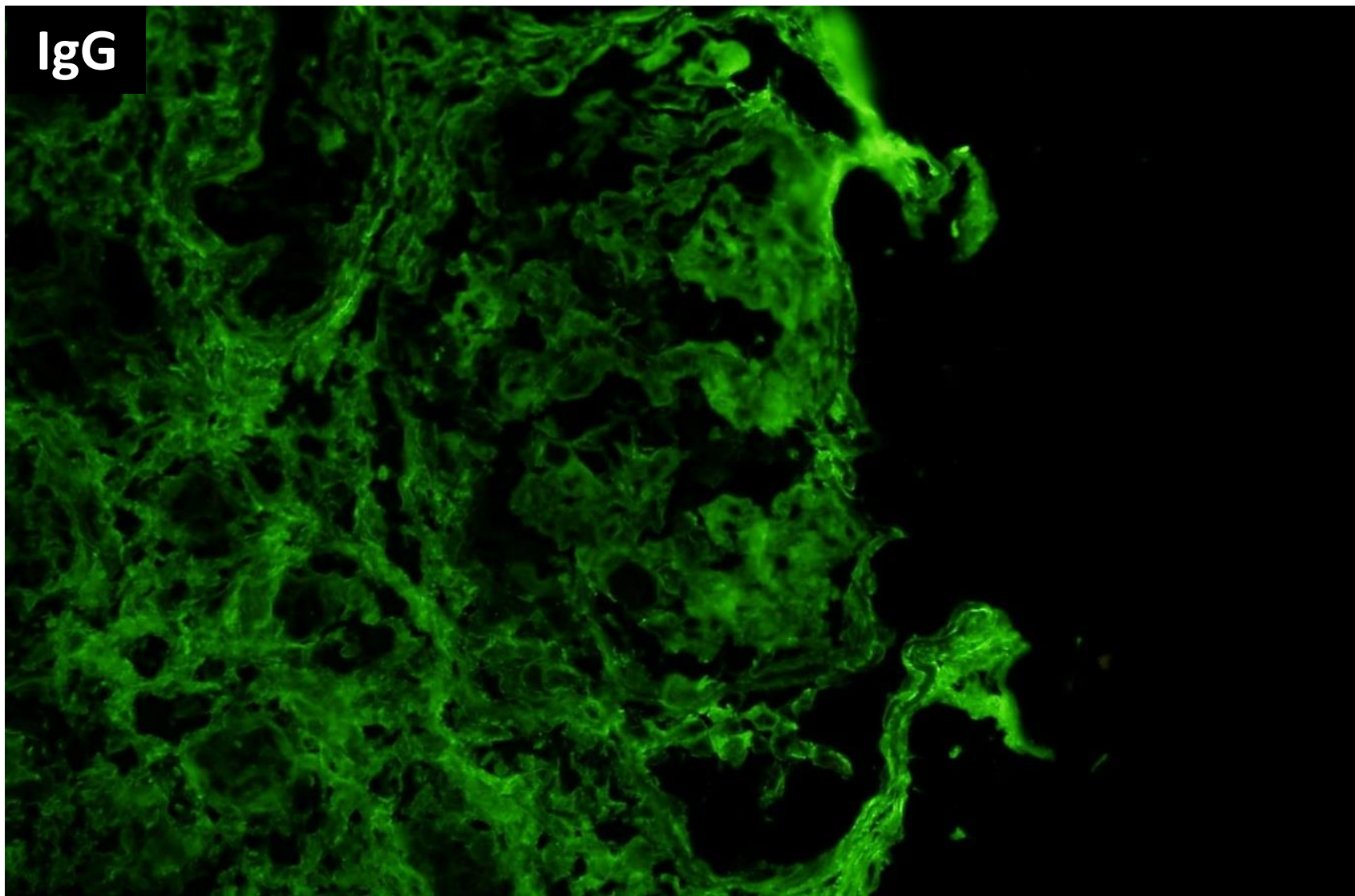

IgA

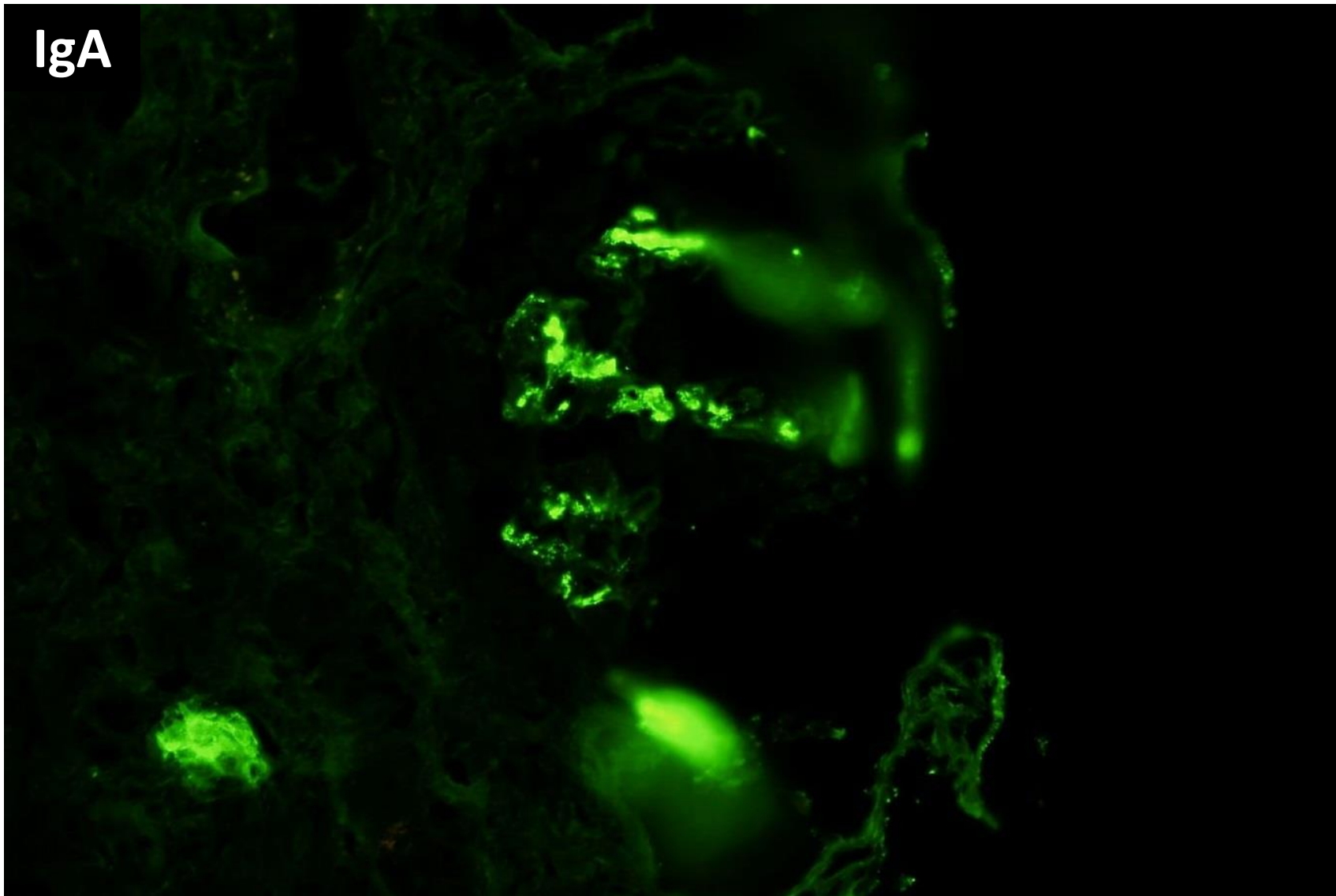

IgM

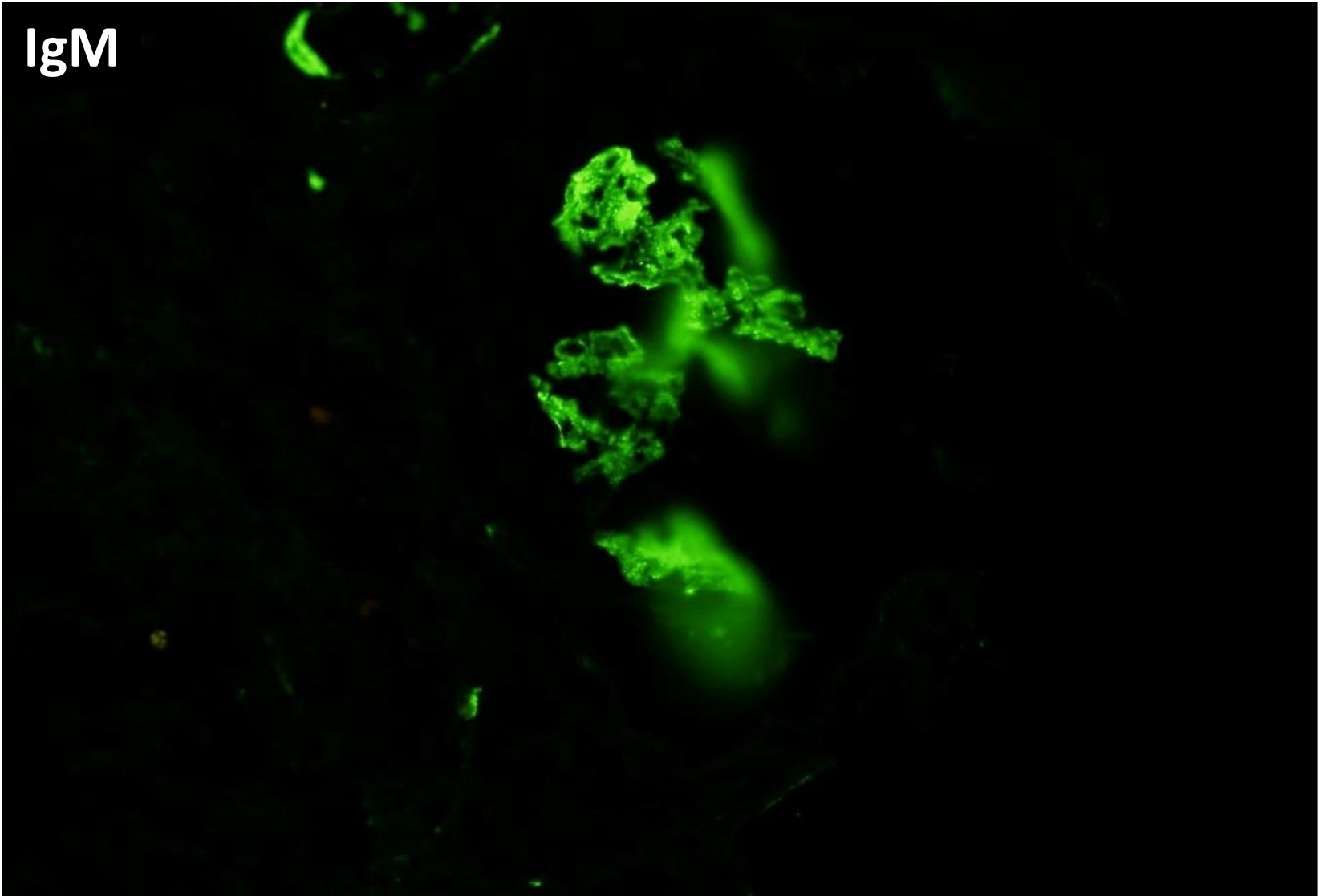

C3













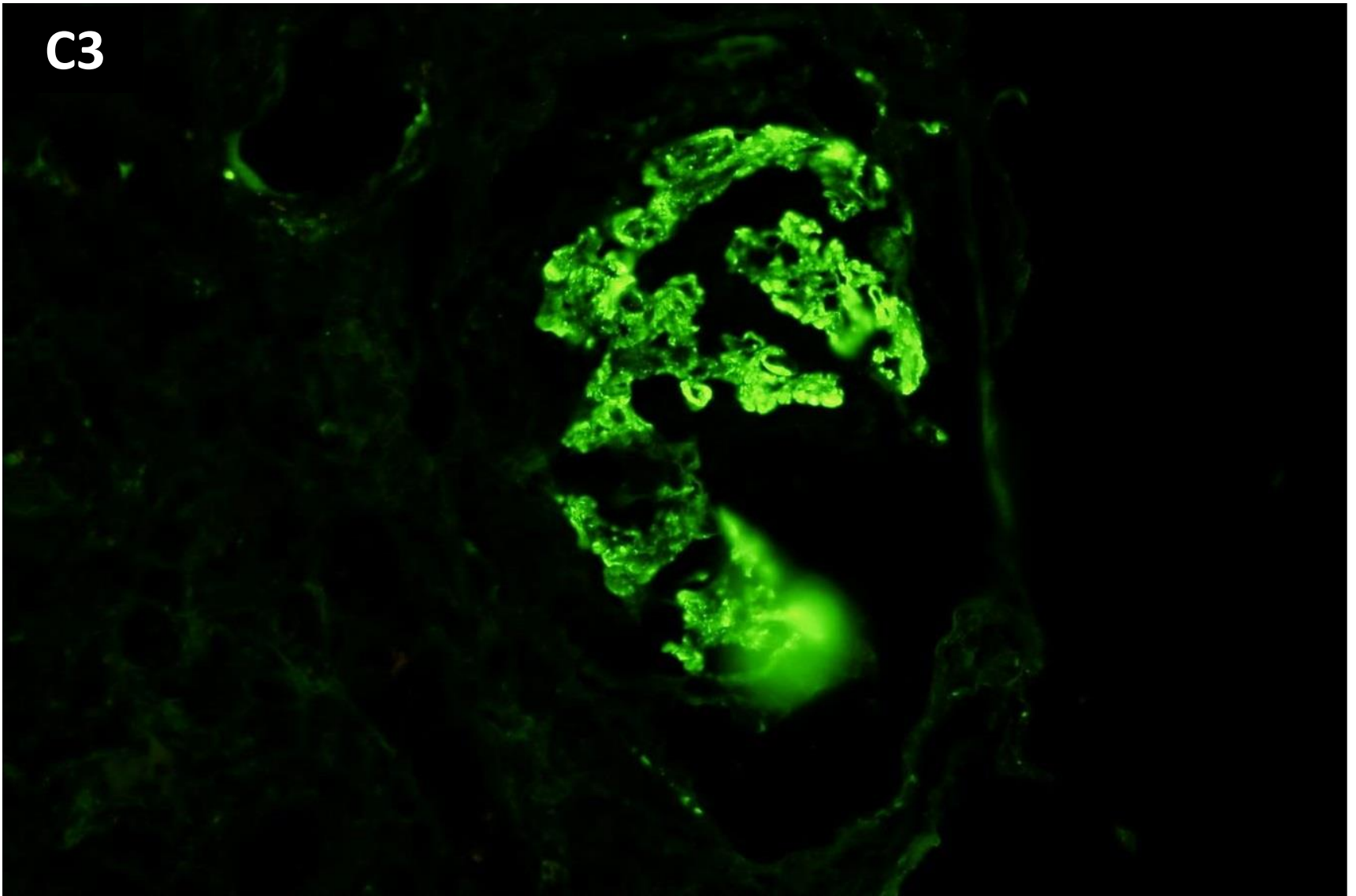

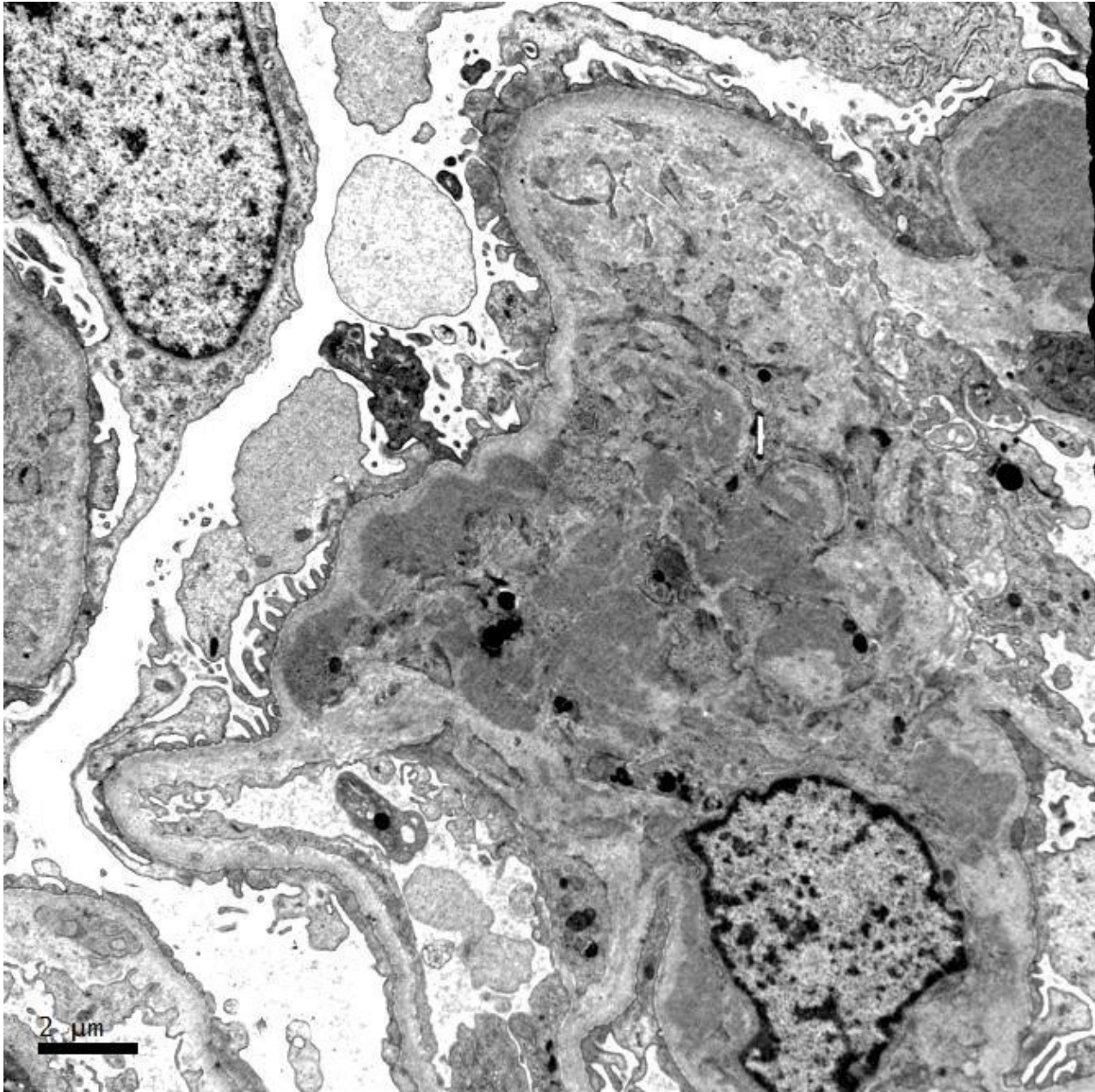

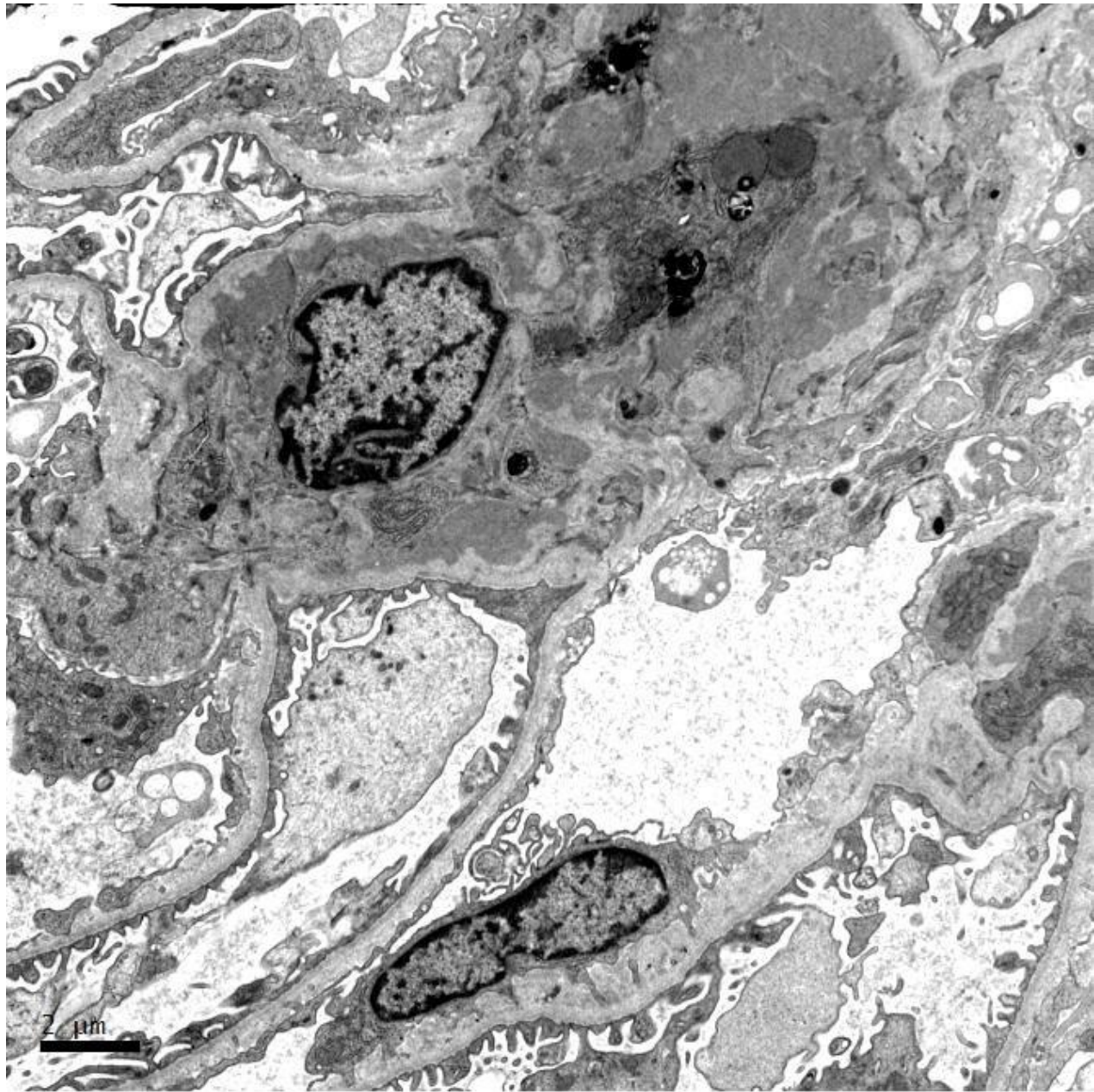

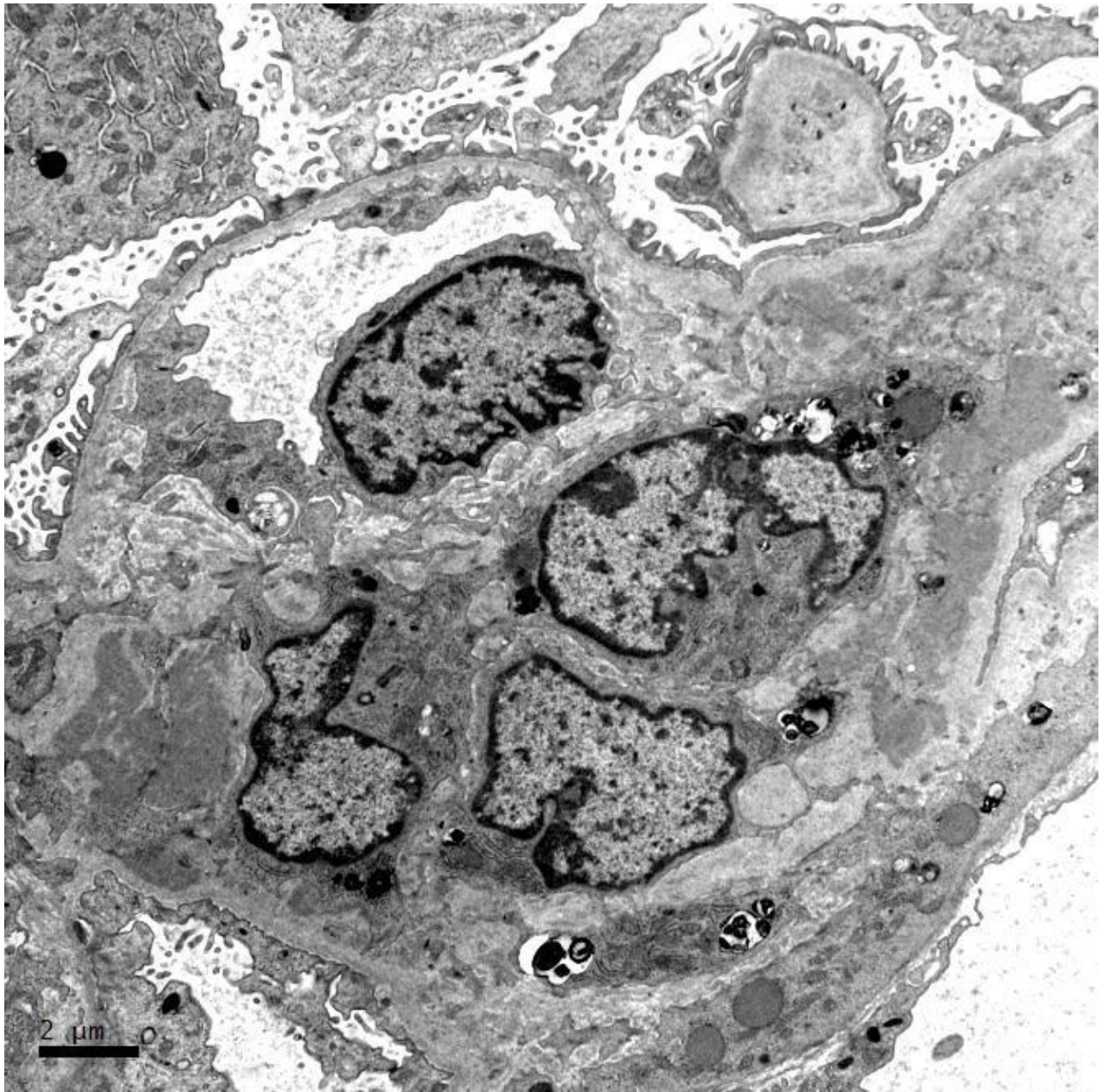

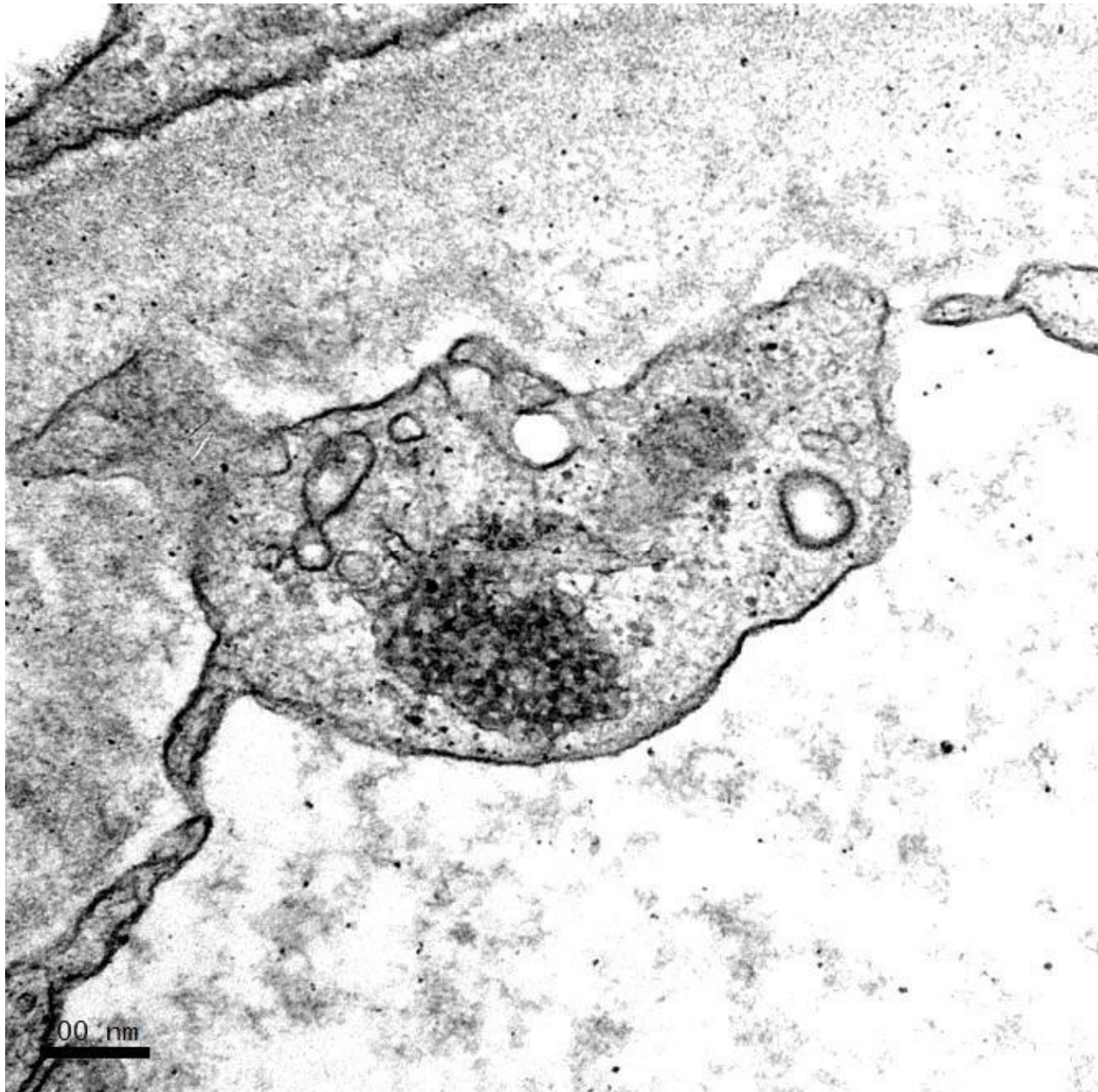

# RENAL BIOPSY CLINICOPATHOLOGICAL WORKSHOP 2018



**PATHOLOGY**



Division of Pathology  
Singapore General Hospital



Department of Renal Medicine  
Singapore General Hospital



**MEDICINE**