## *Case 21*

66 year old male with diabetes and CKD Stage 3 with progressive renal dysfunction.



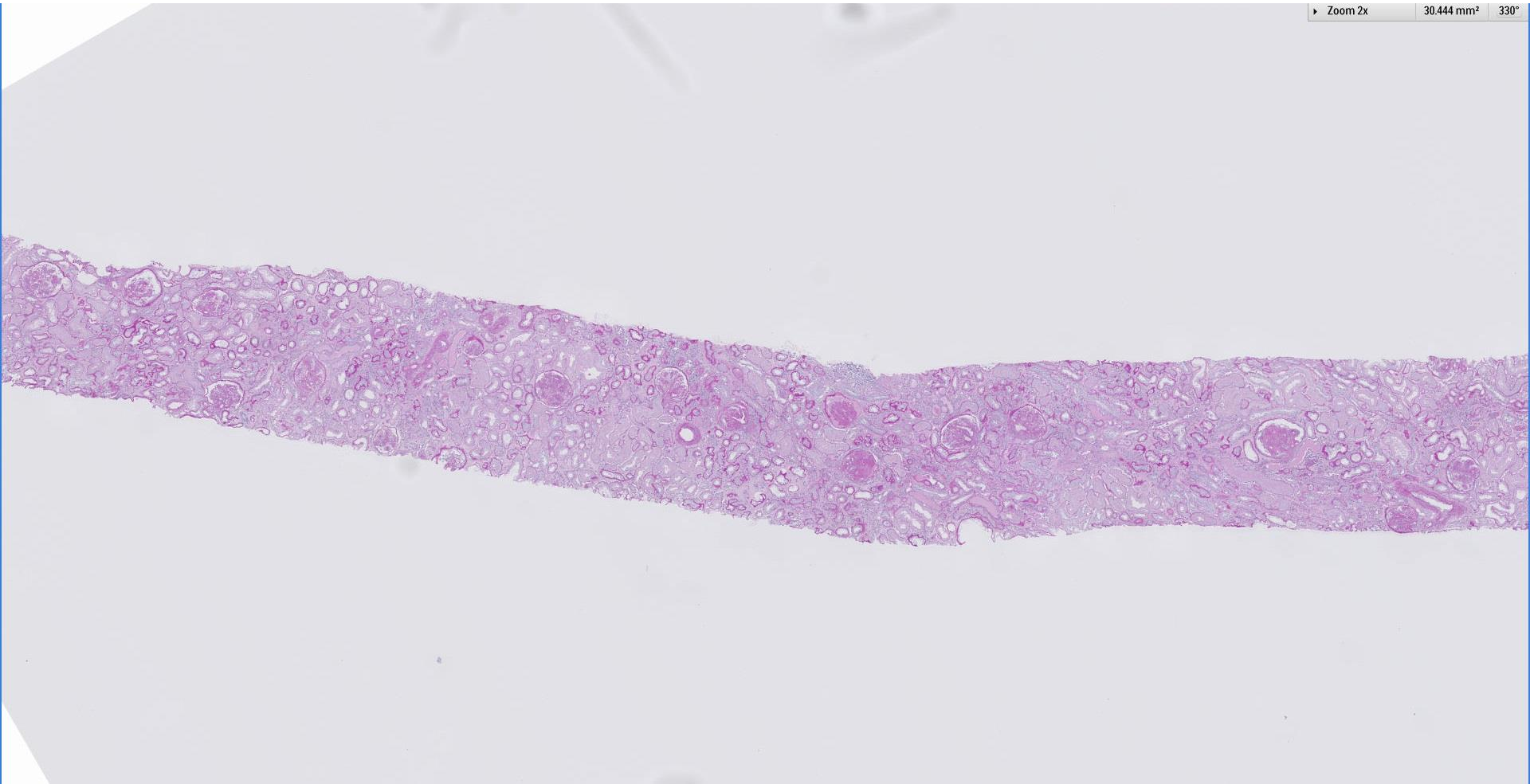

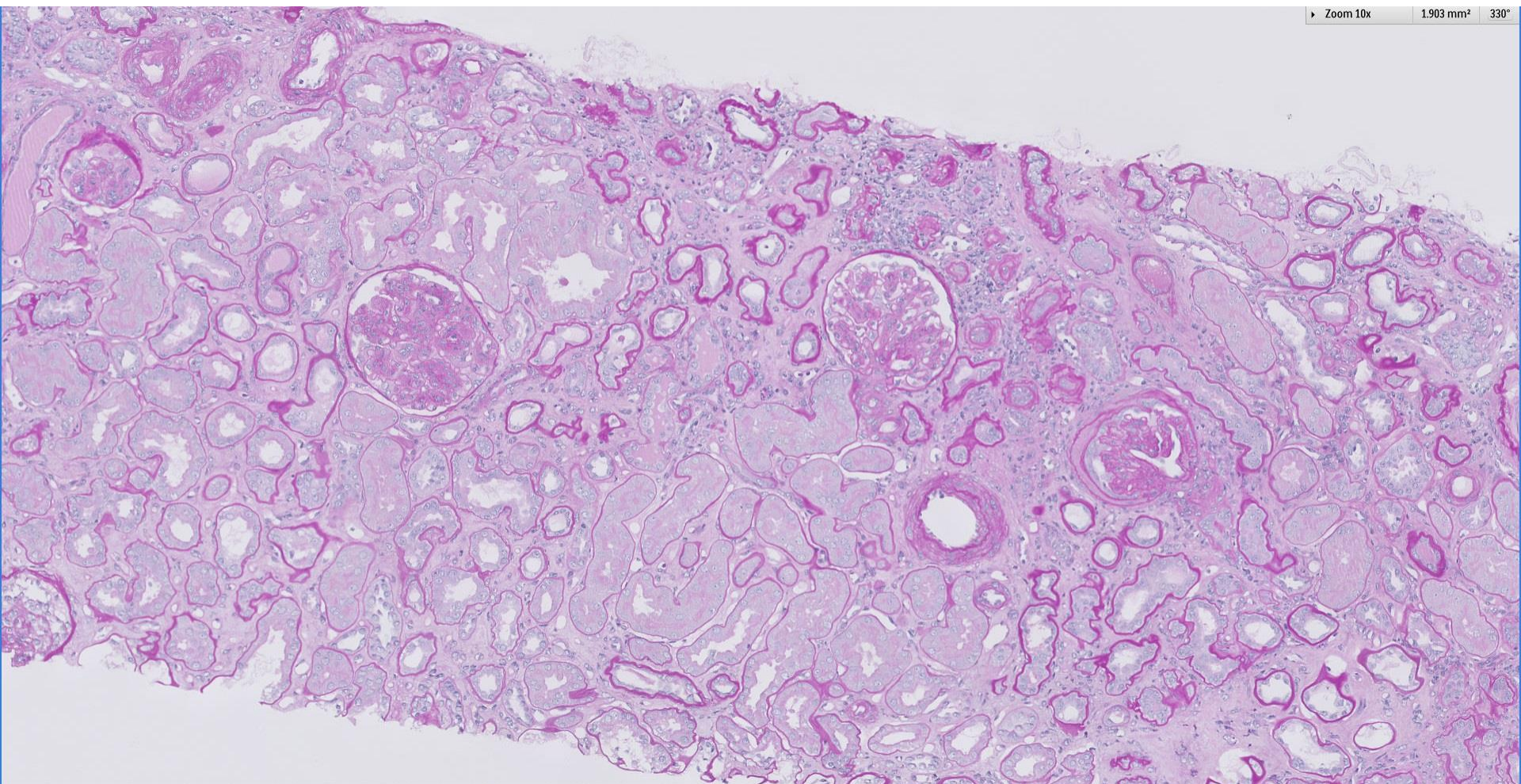

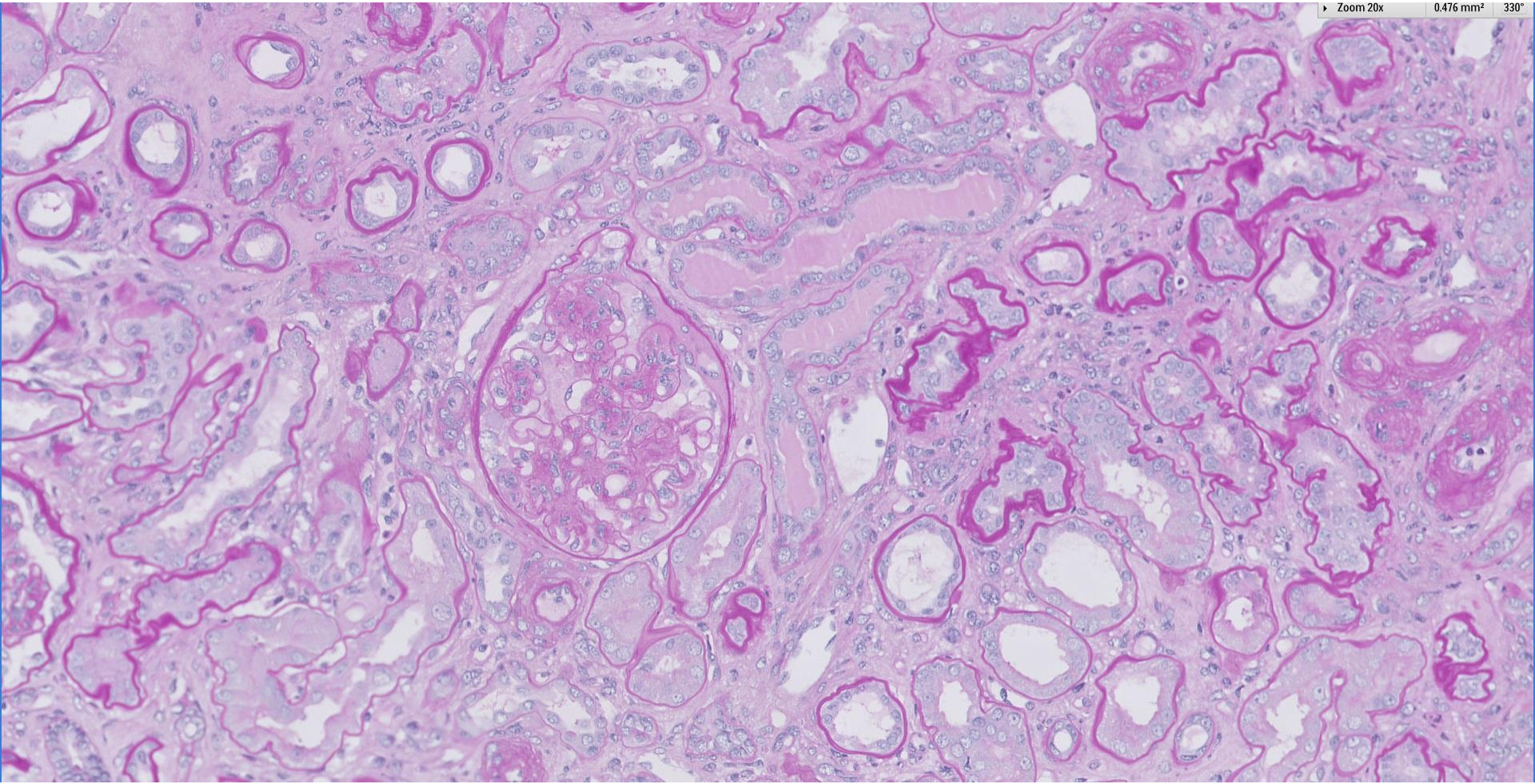

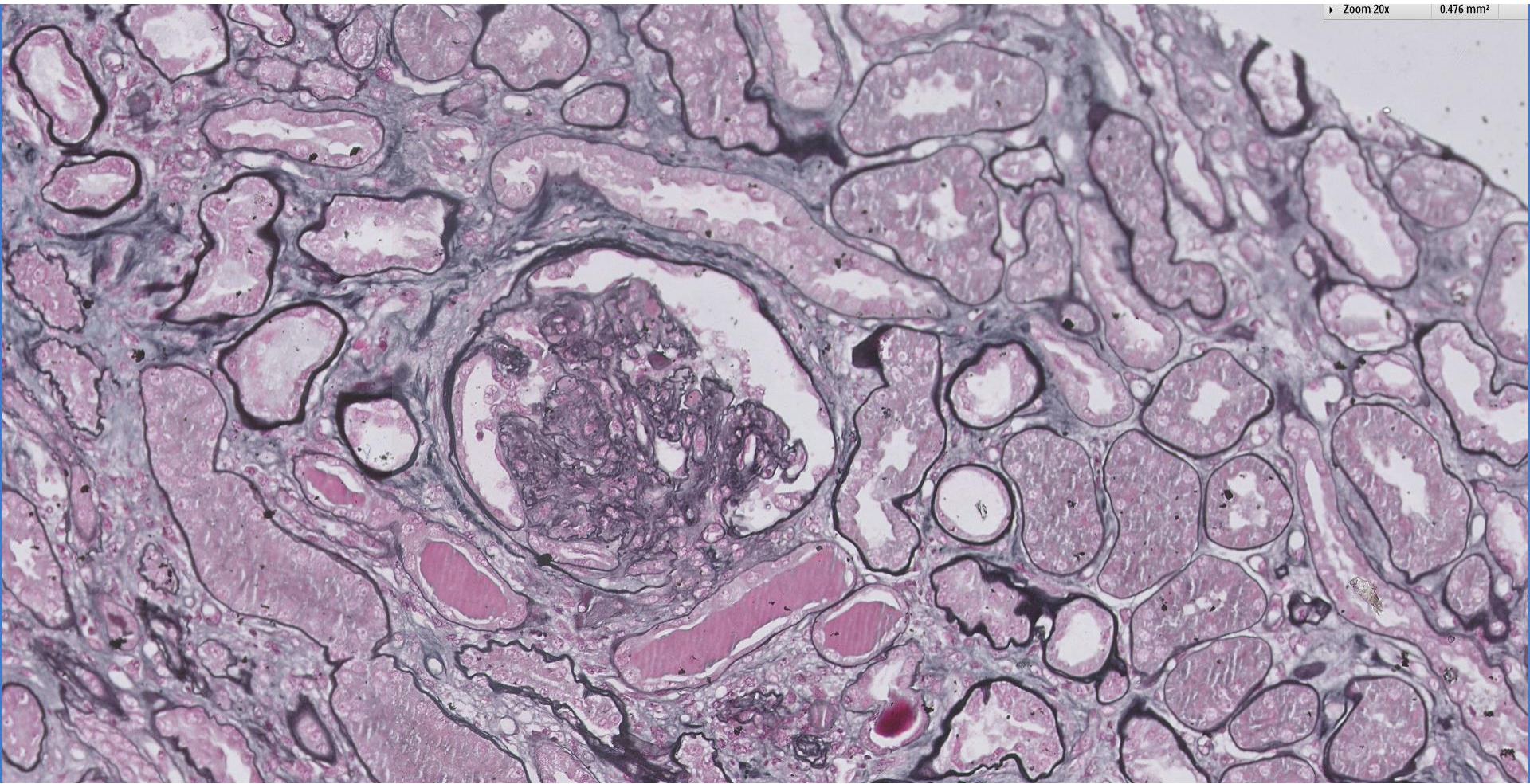

Zoom 40x

0.119 mm<sup>2</sup>

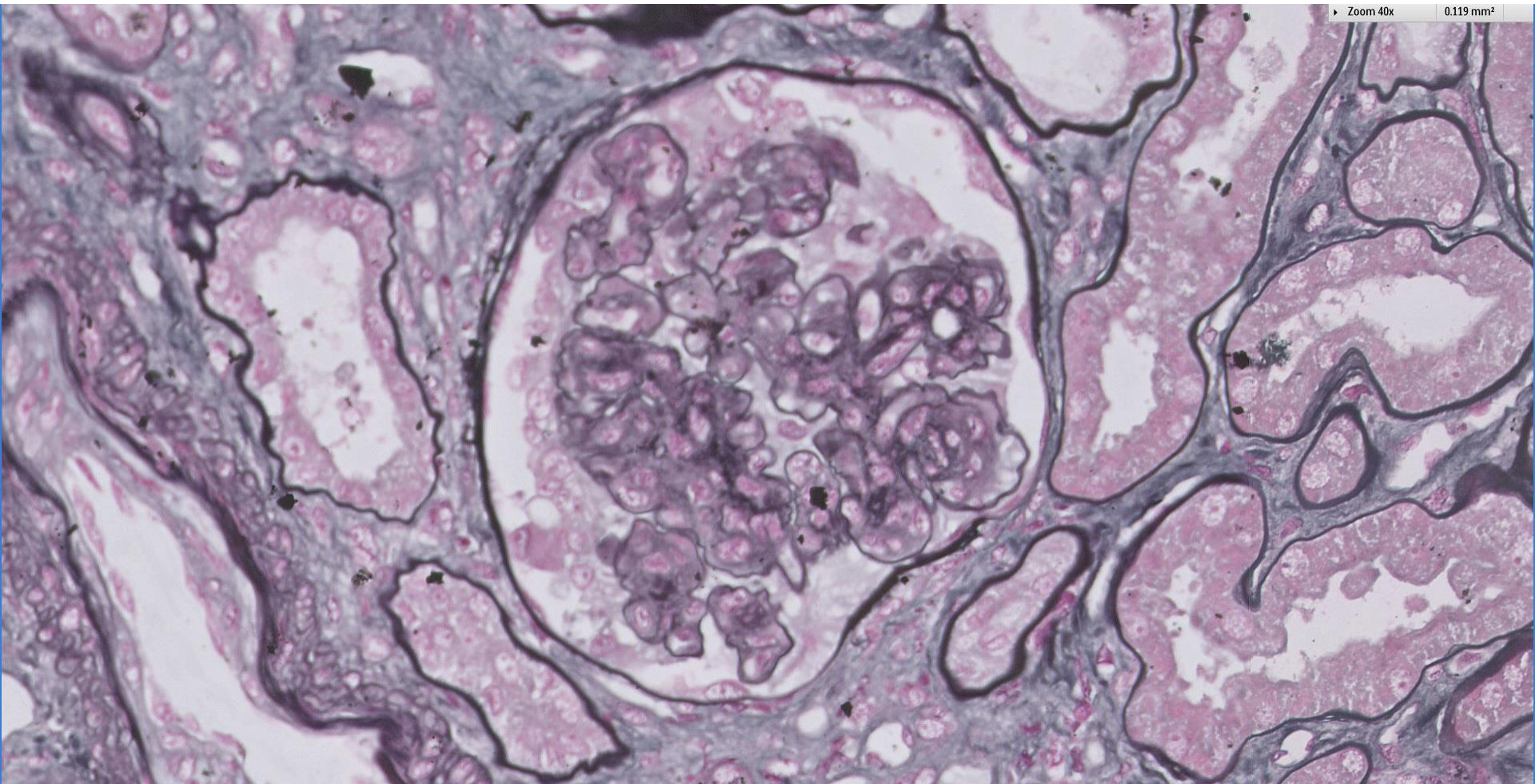

IgG

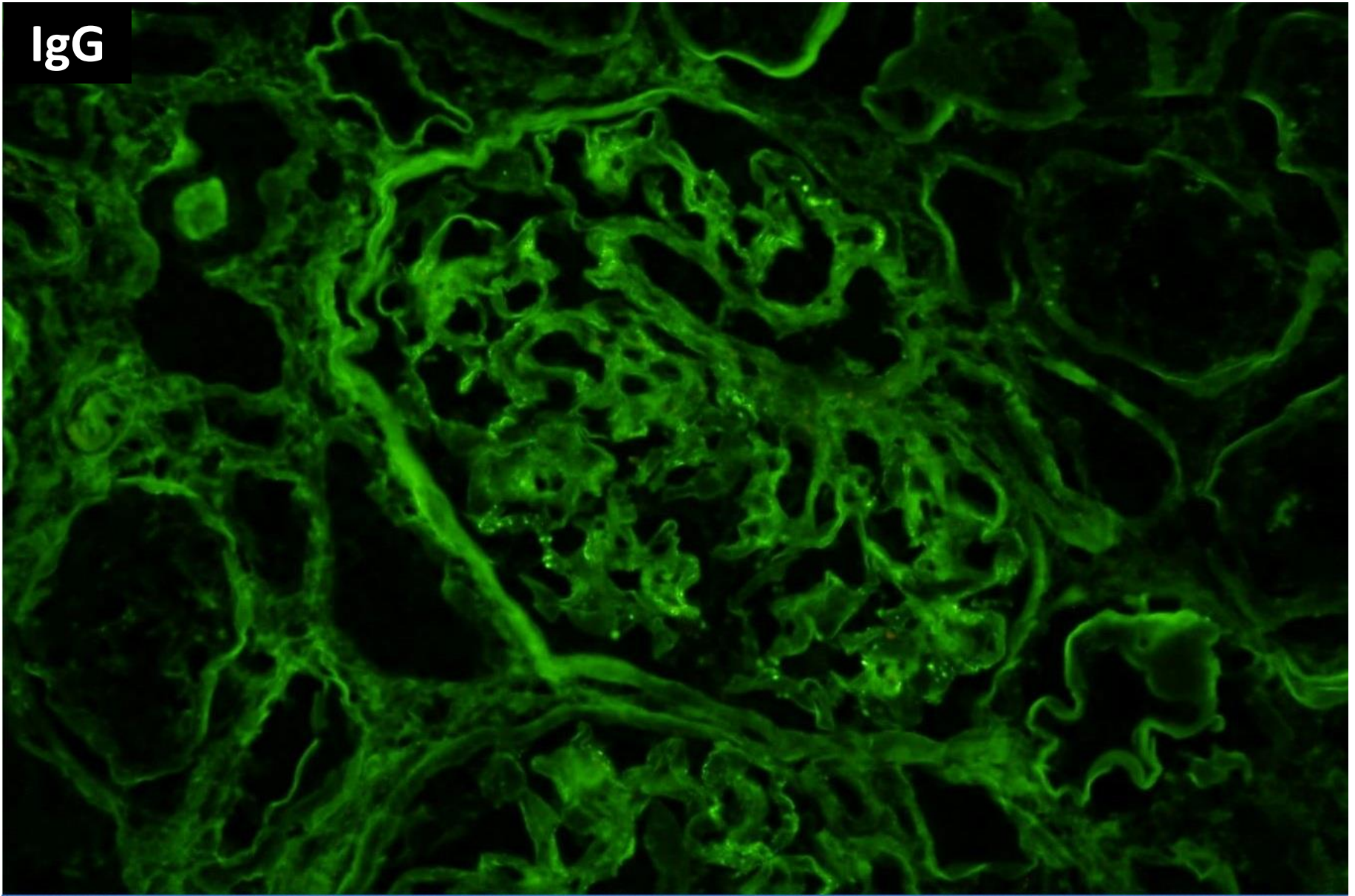

IgM

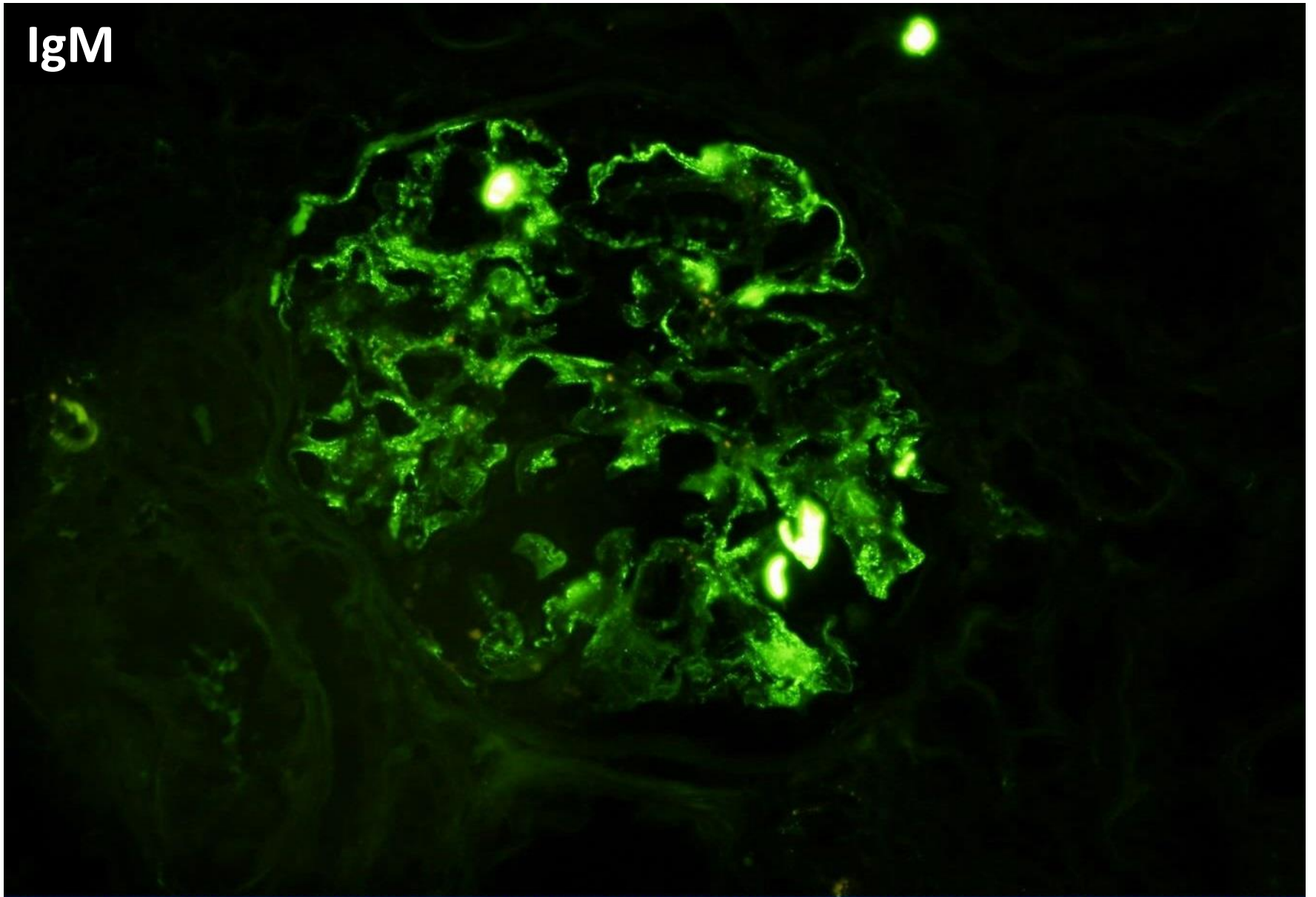

C3

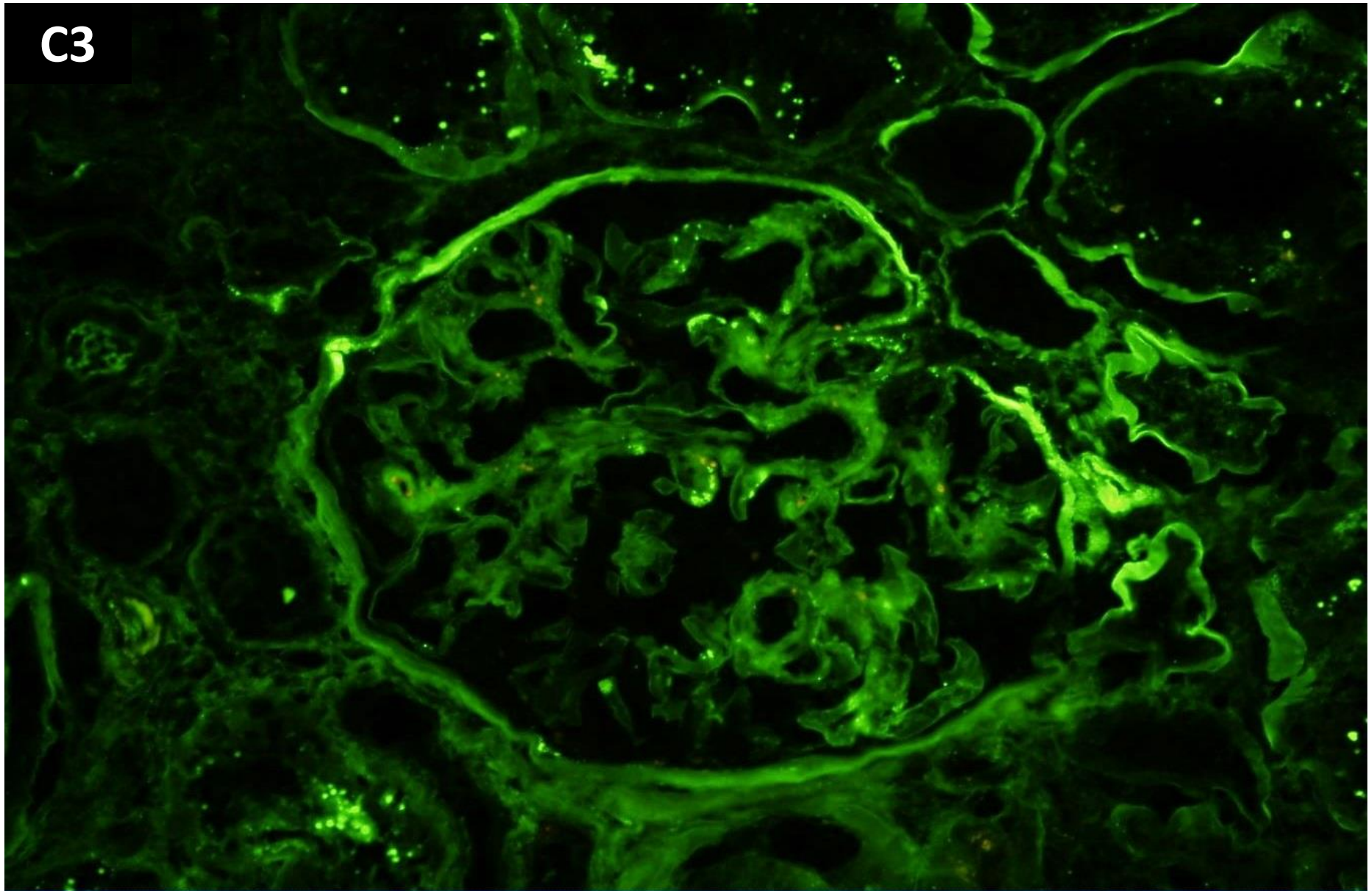

C1q



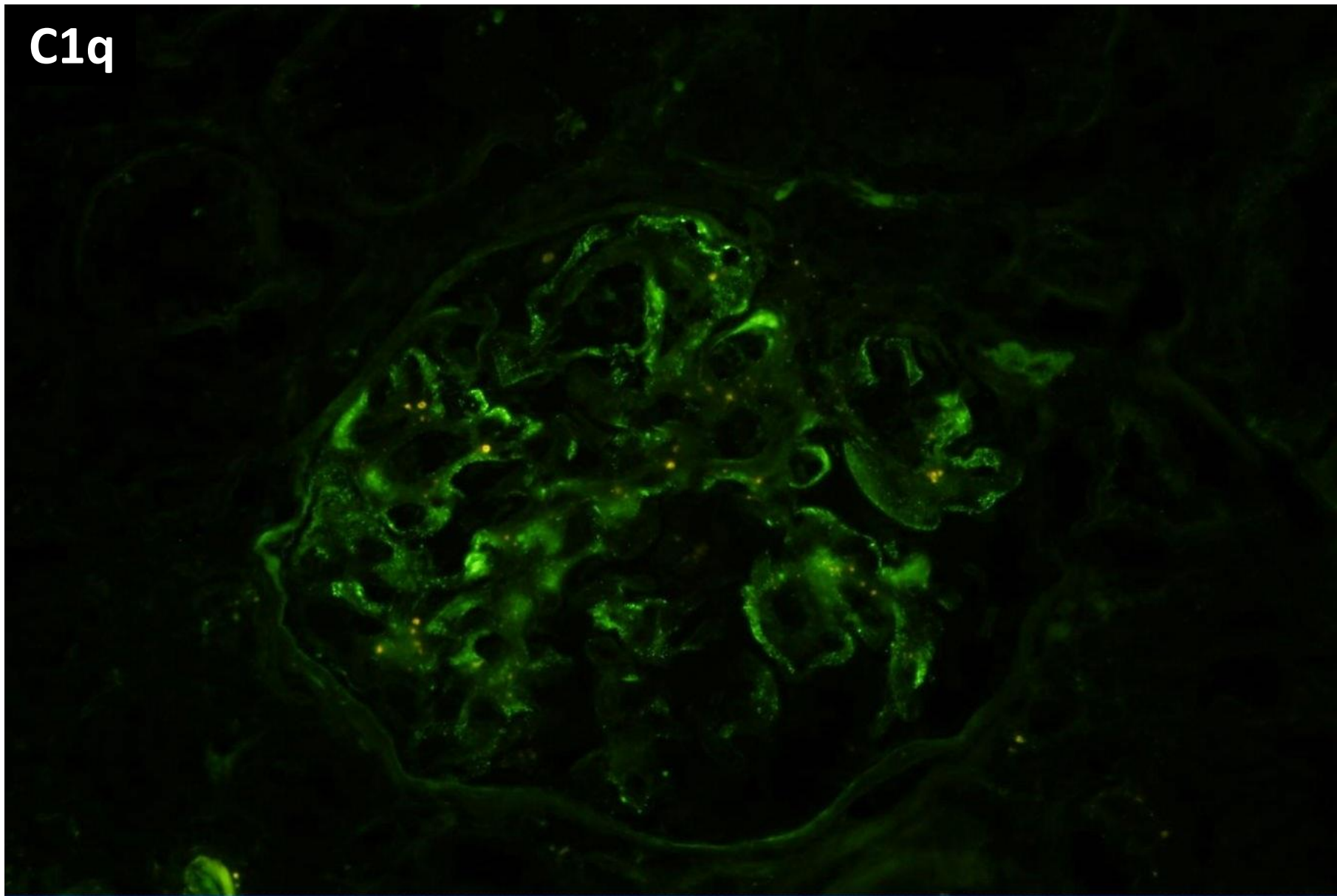

albumin















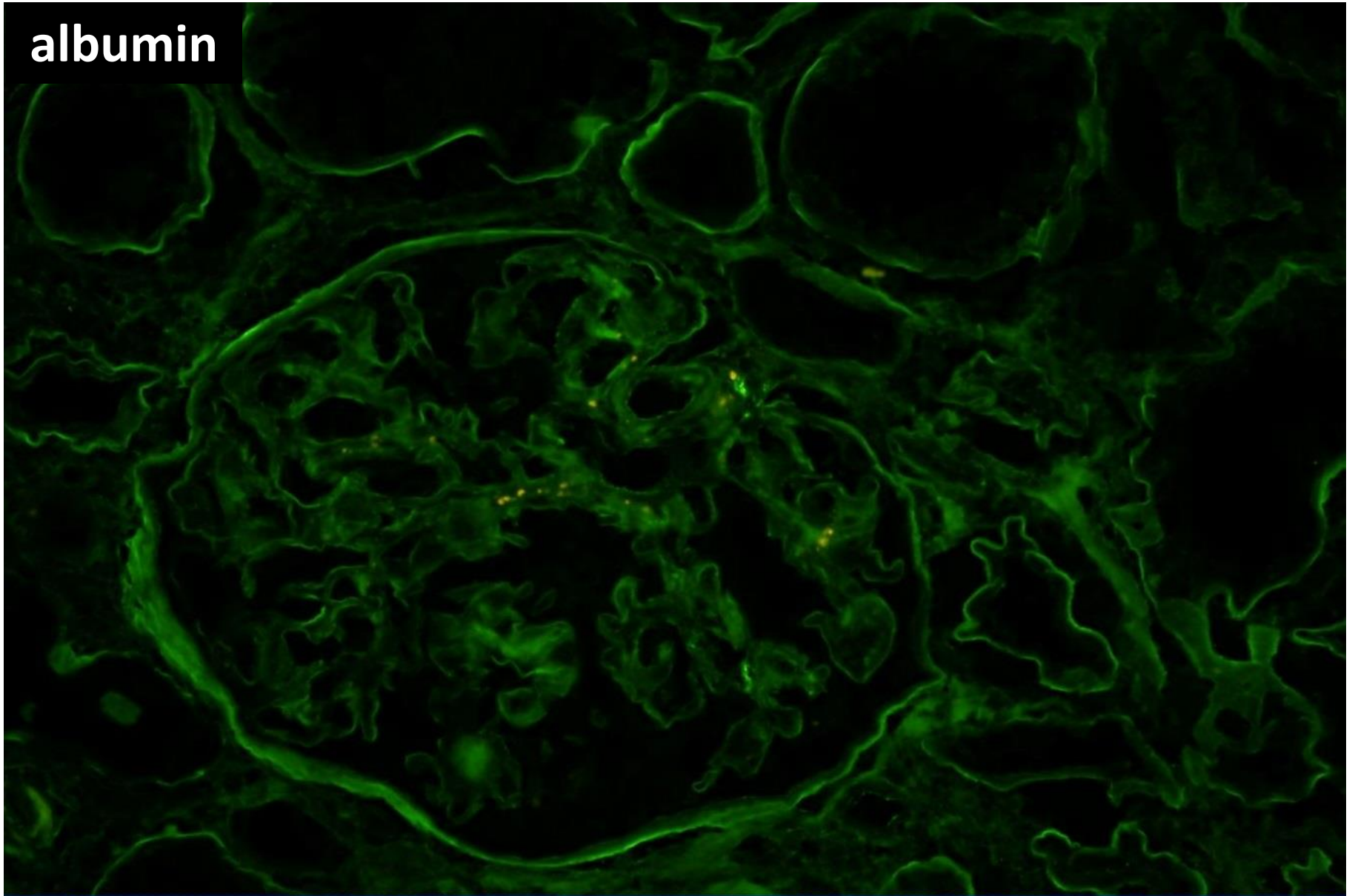

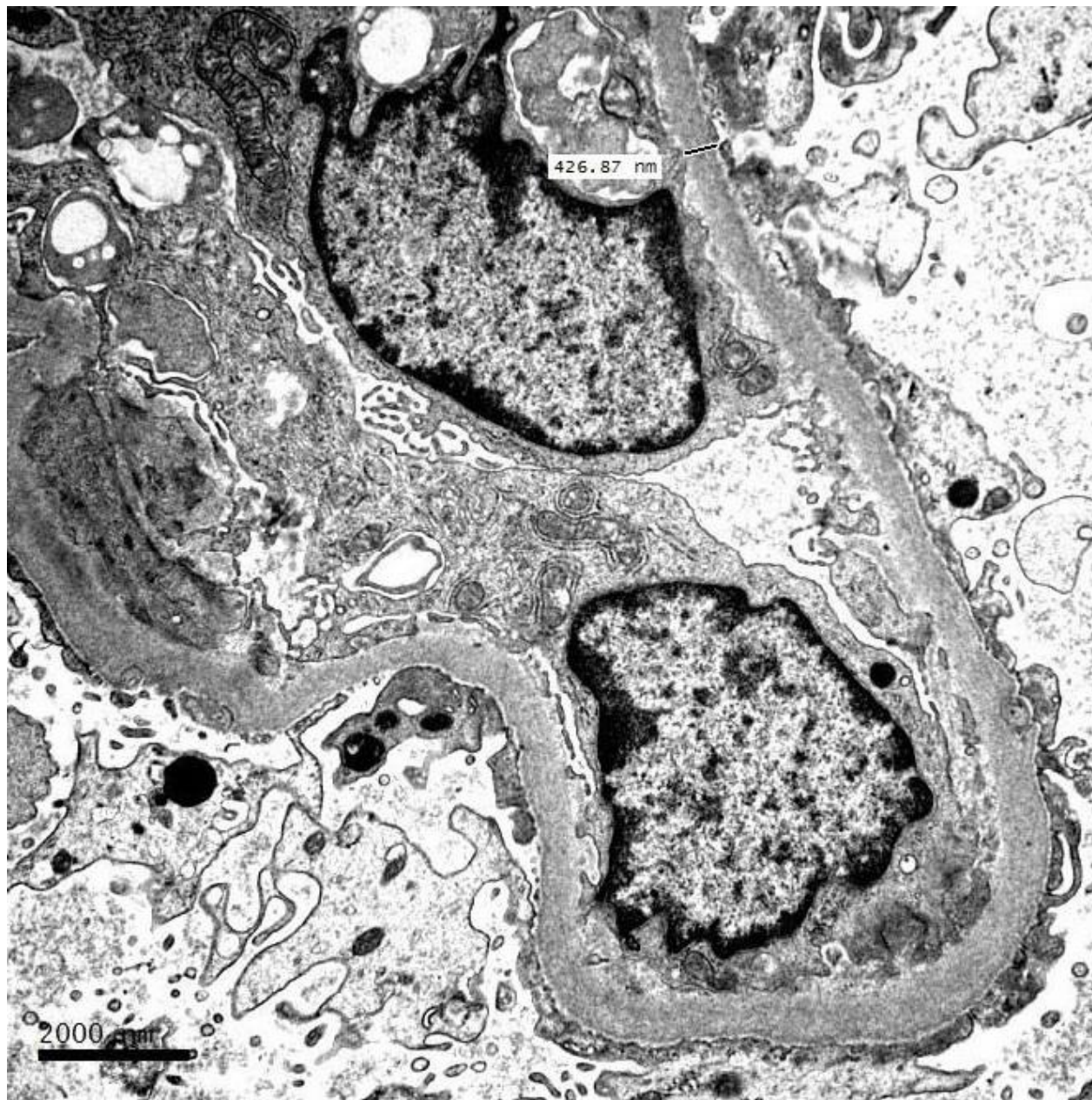

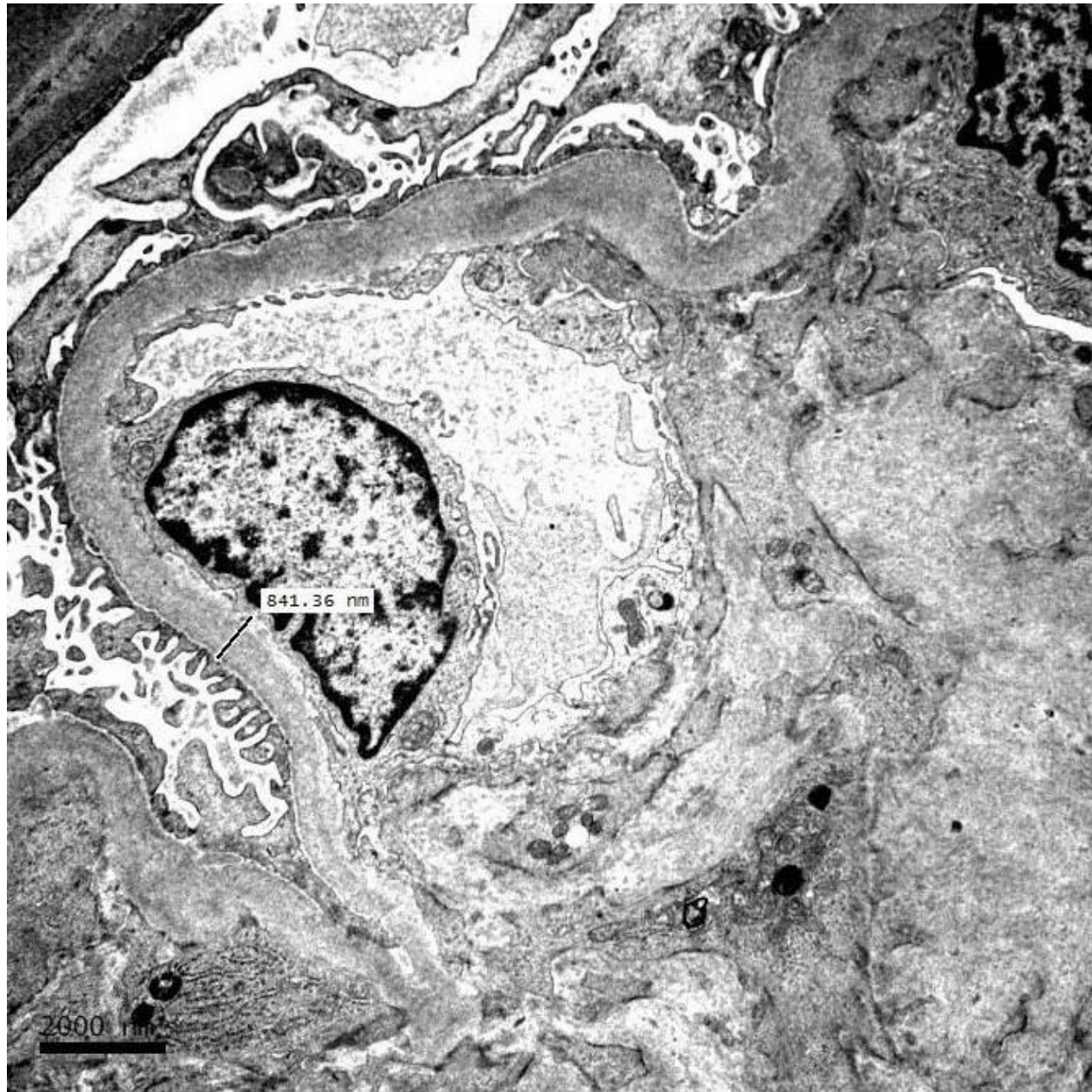

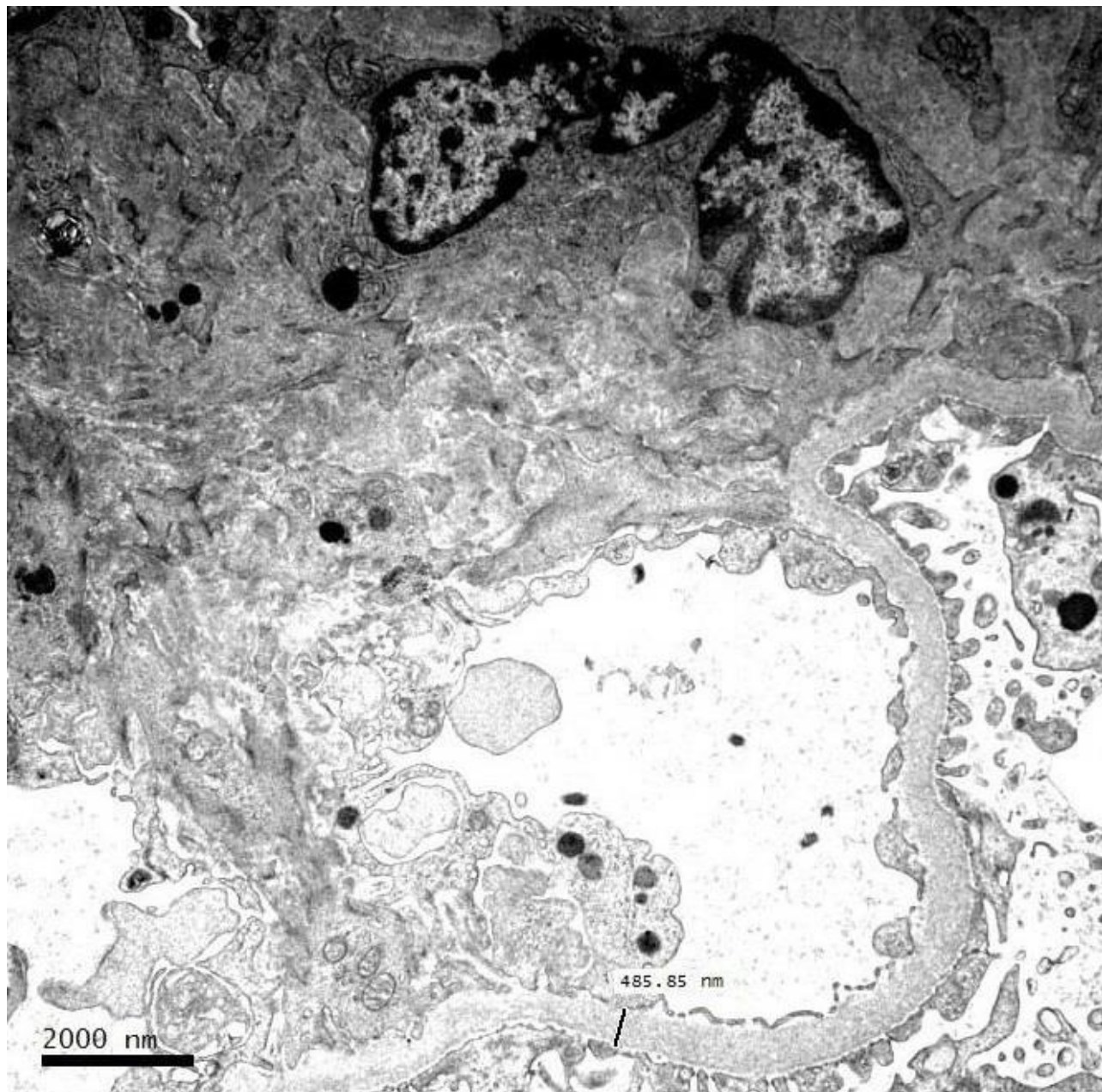

# RENAL BIOPSY CLINICOPATHOLOGICAL WORKSHOP 2018



**PATHOLOGY**



Division of Pathology  
Singapore General Hospital



Department of Renal Medicine  
Singapore General Hospital



**MEDICINE**