Case 12

59 year old diabetic and hypertensive male with nephrotic syndrome for 1 month.



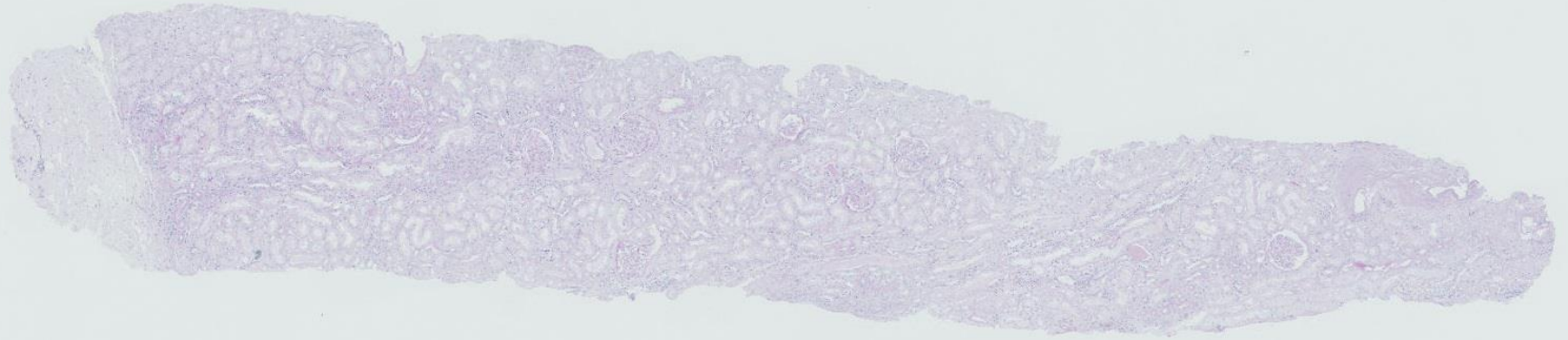

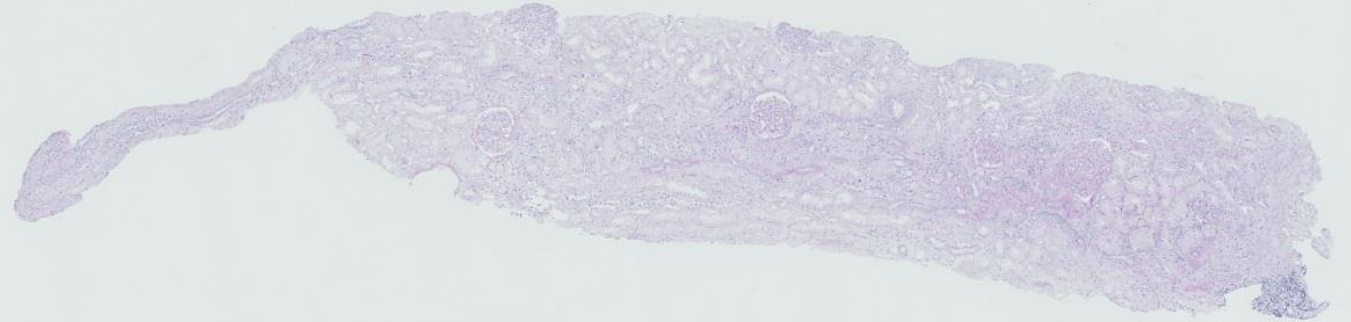

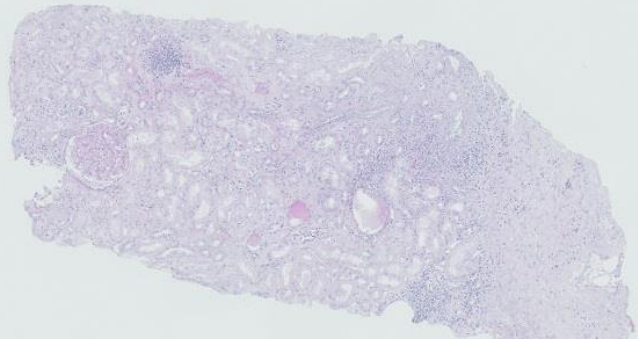

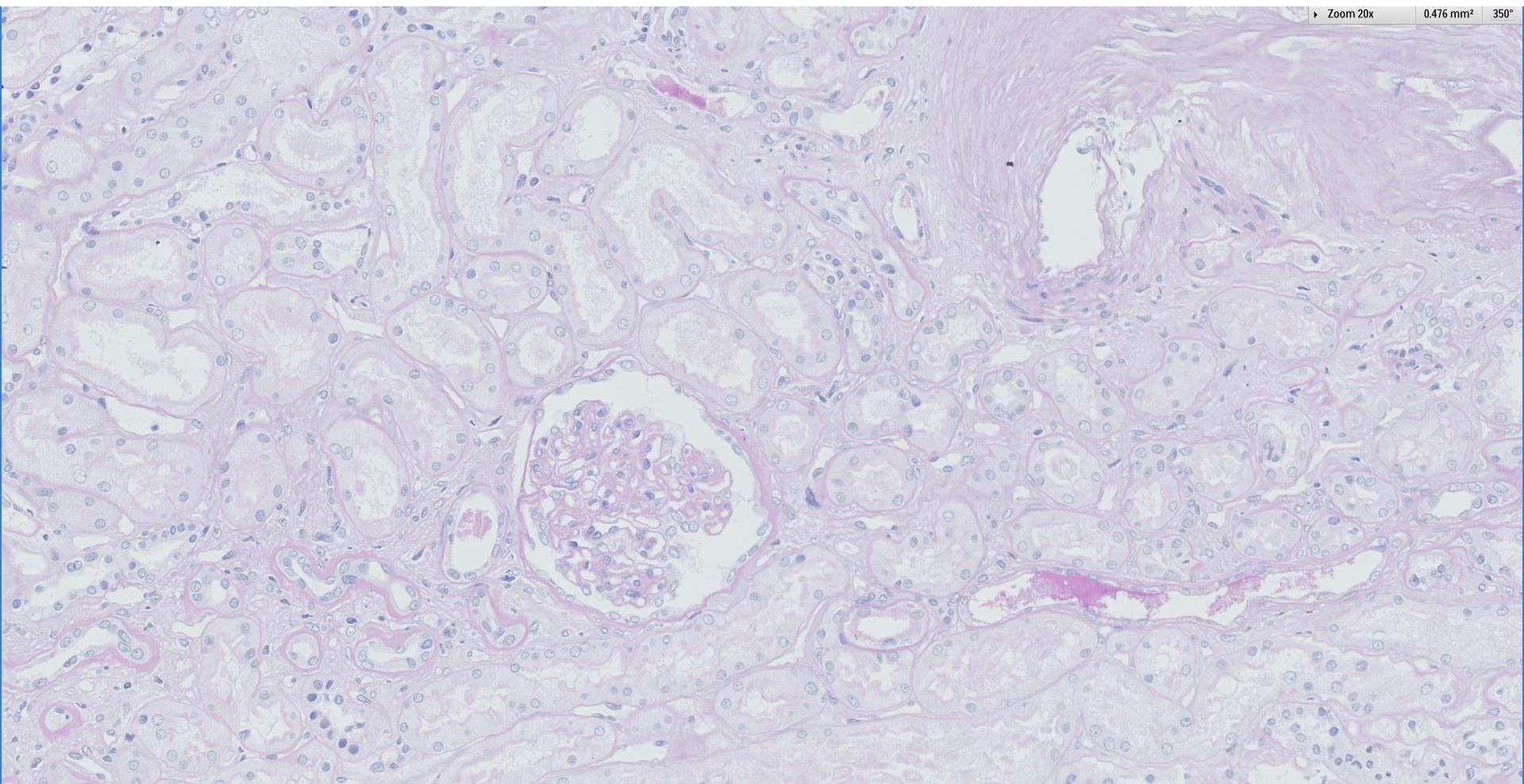

Zoom 40x

0.119 mm²



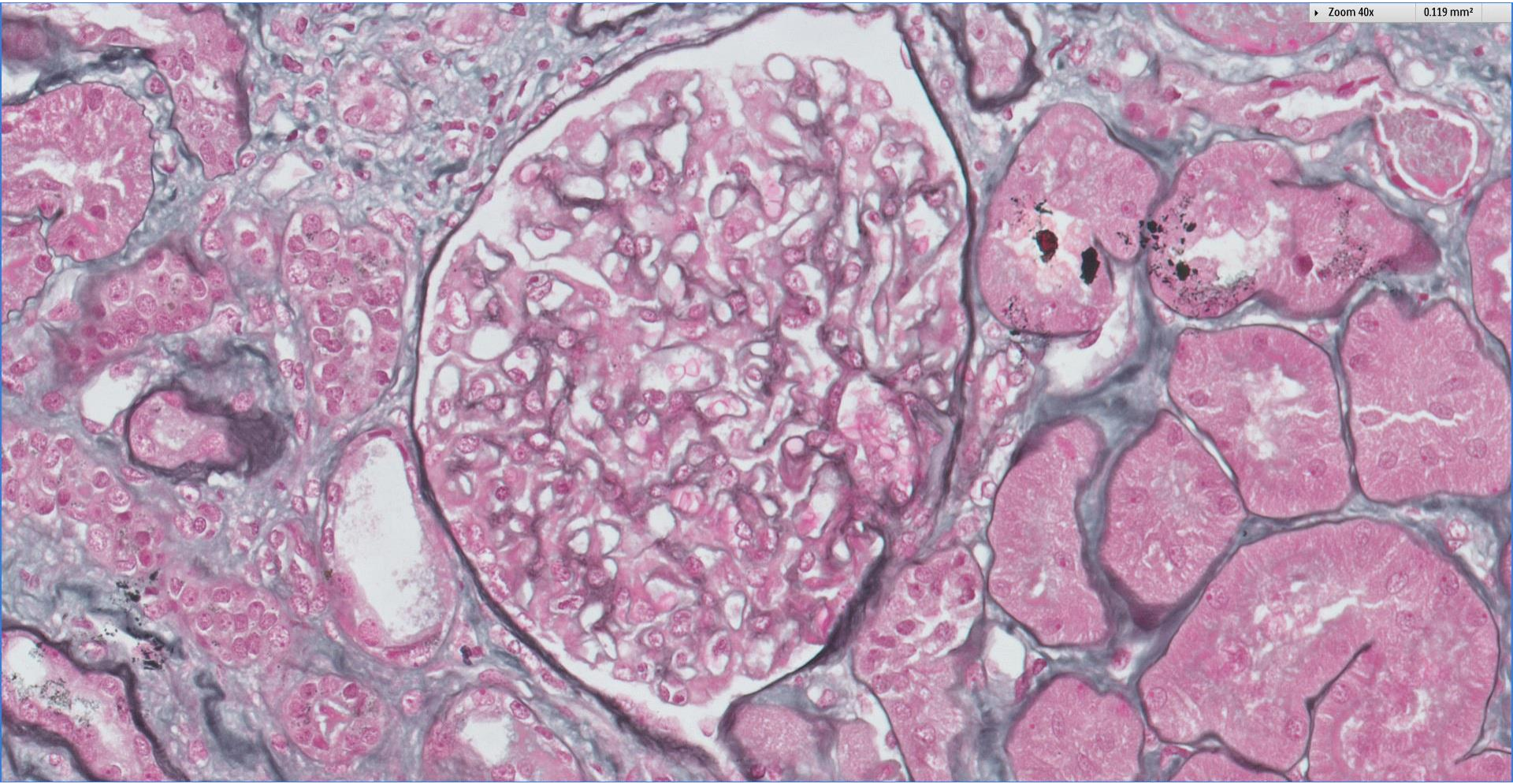

IgG



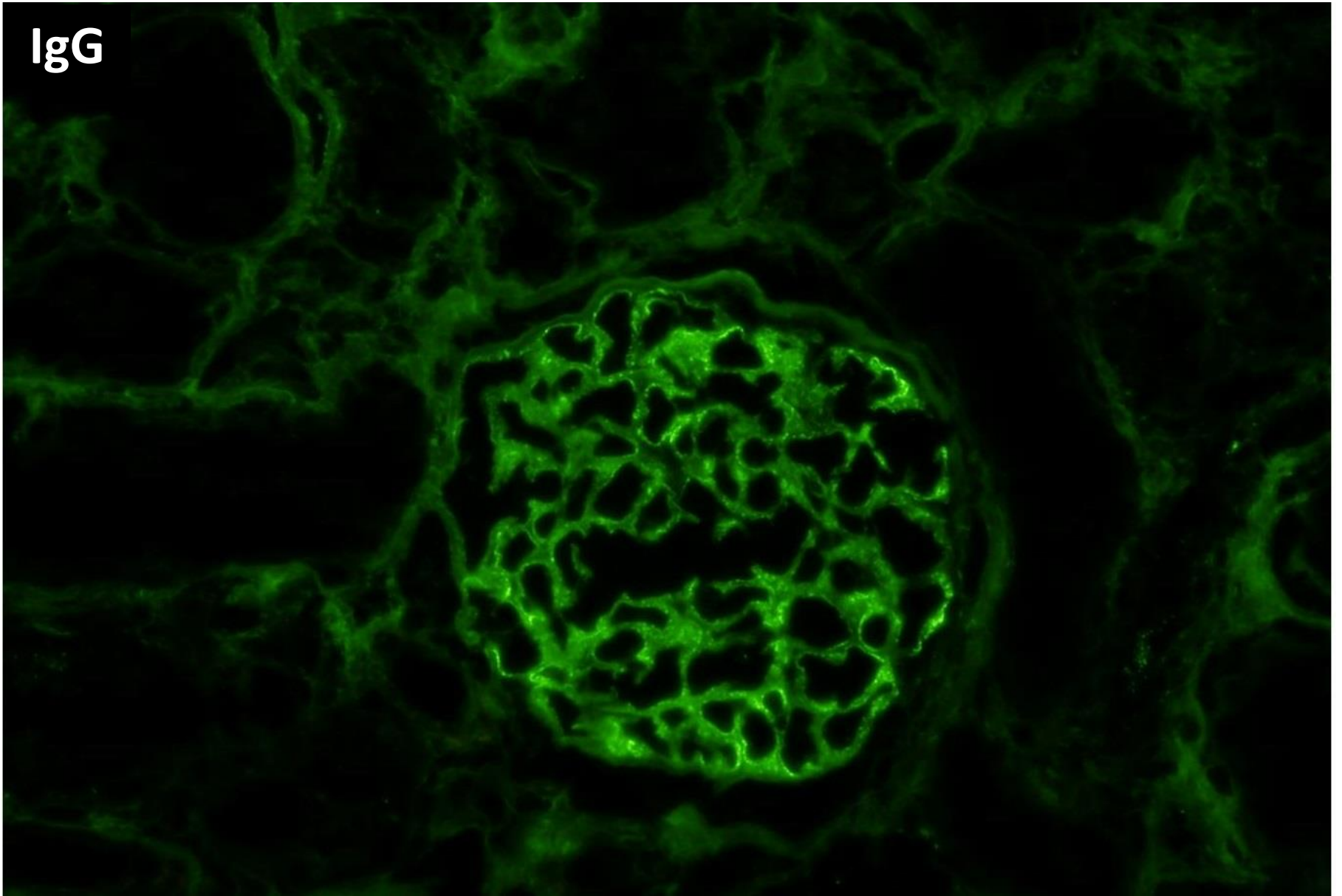

IgM



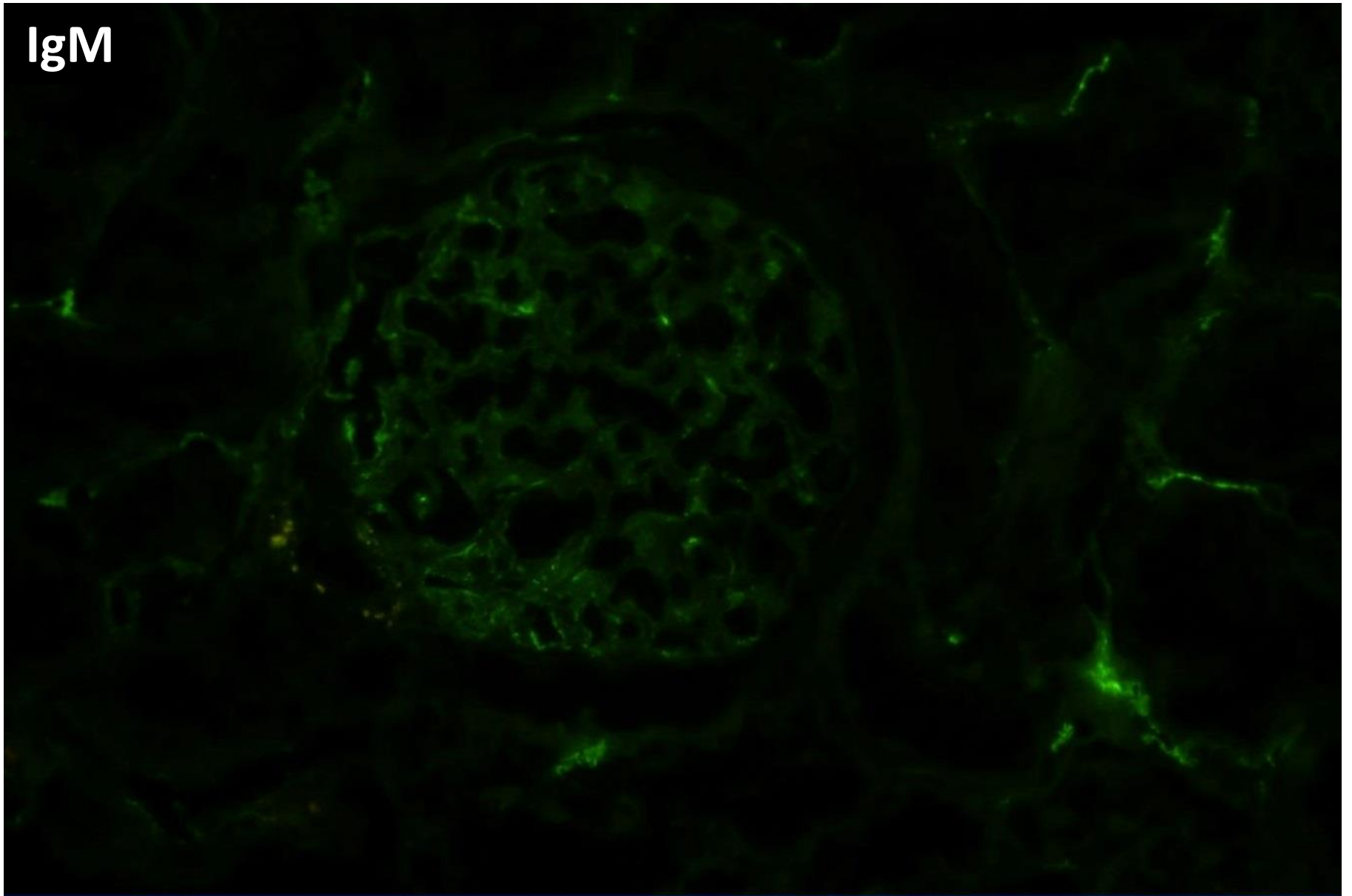

C3



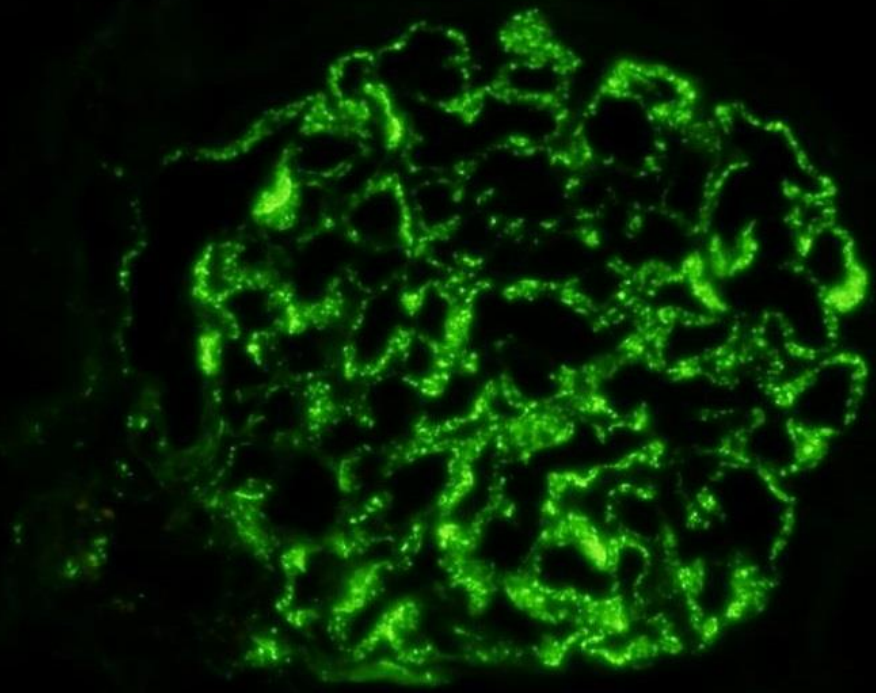

C1q



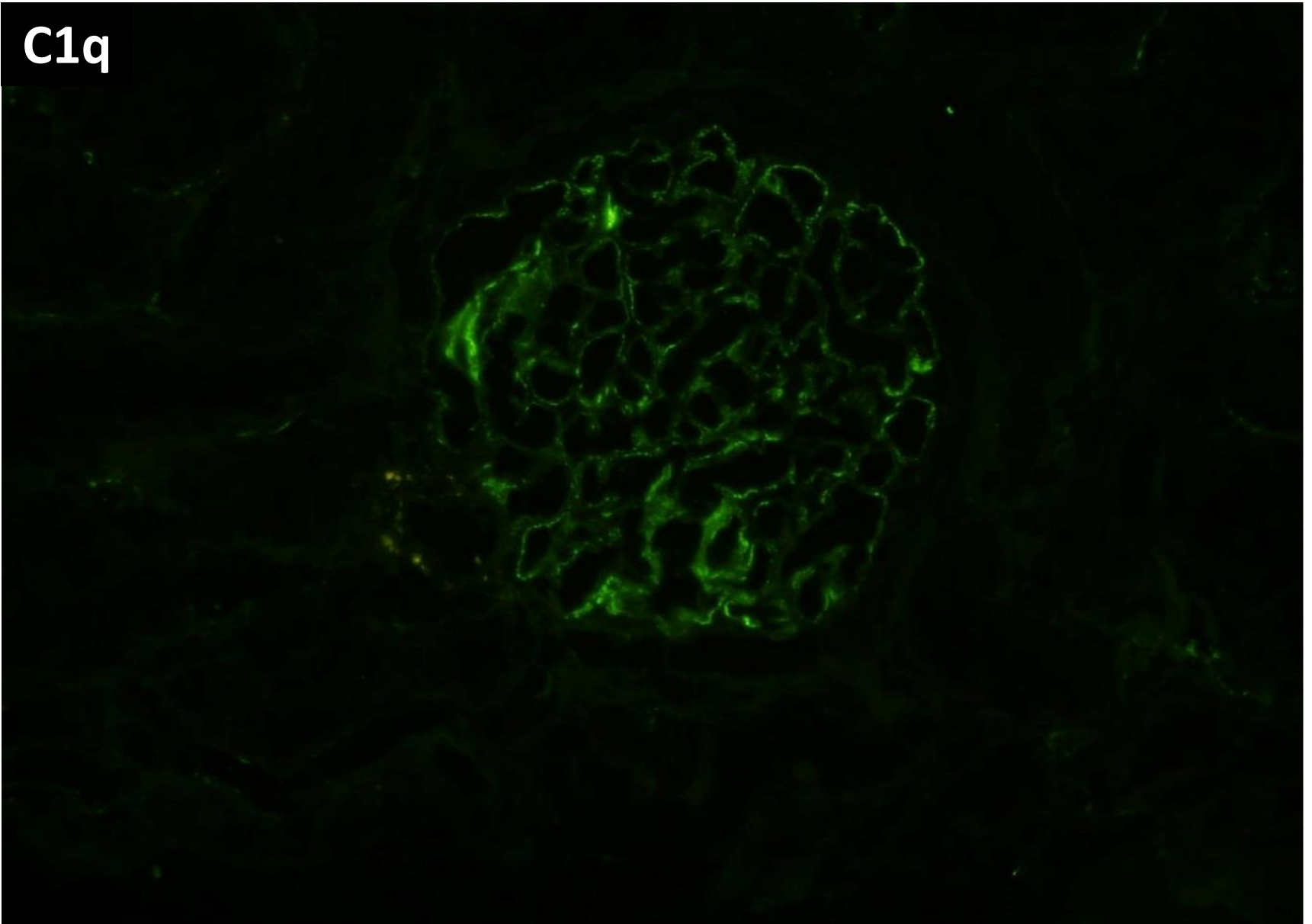

kappa



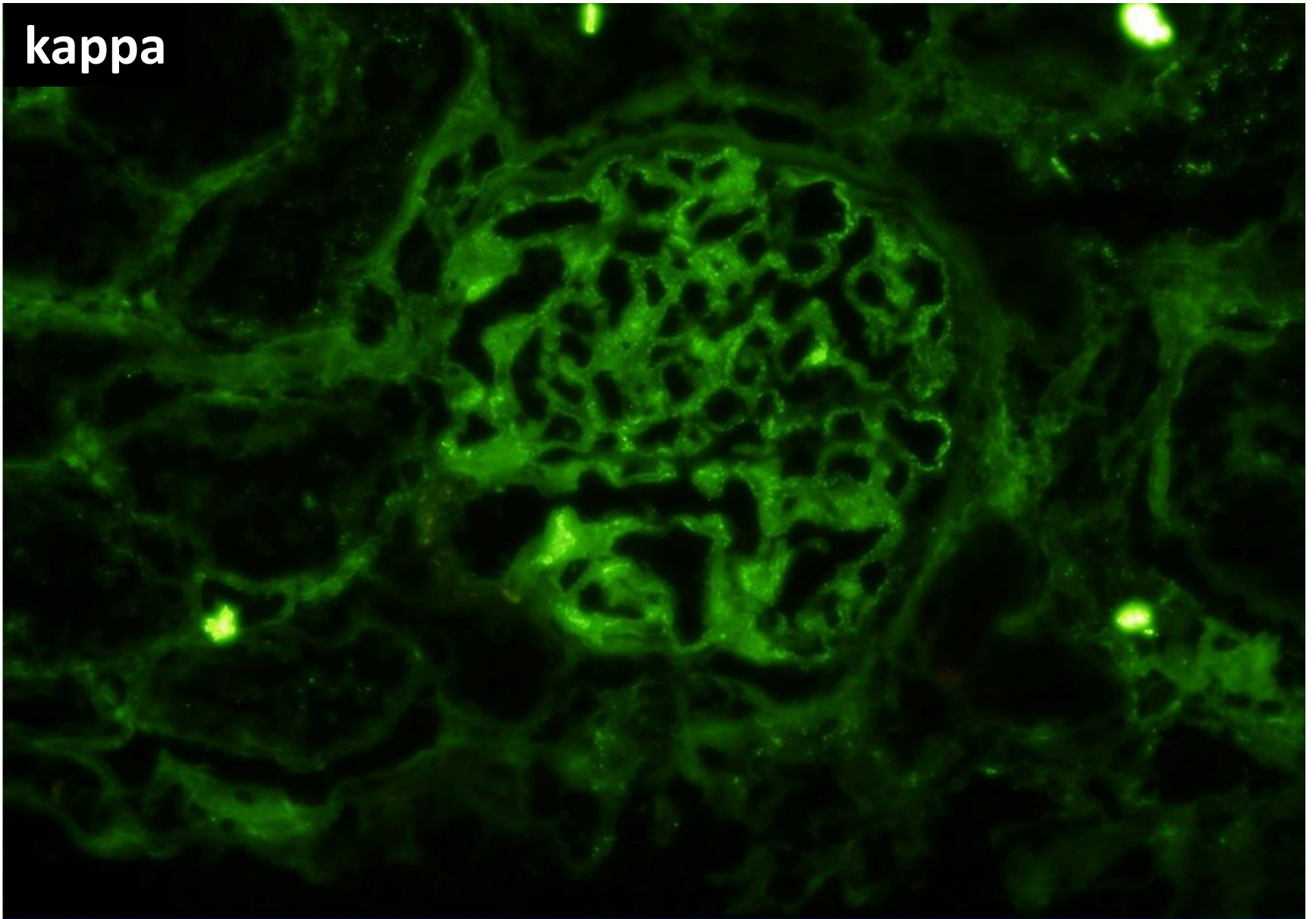

lambda

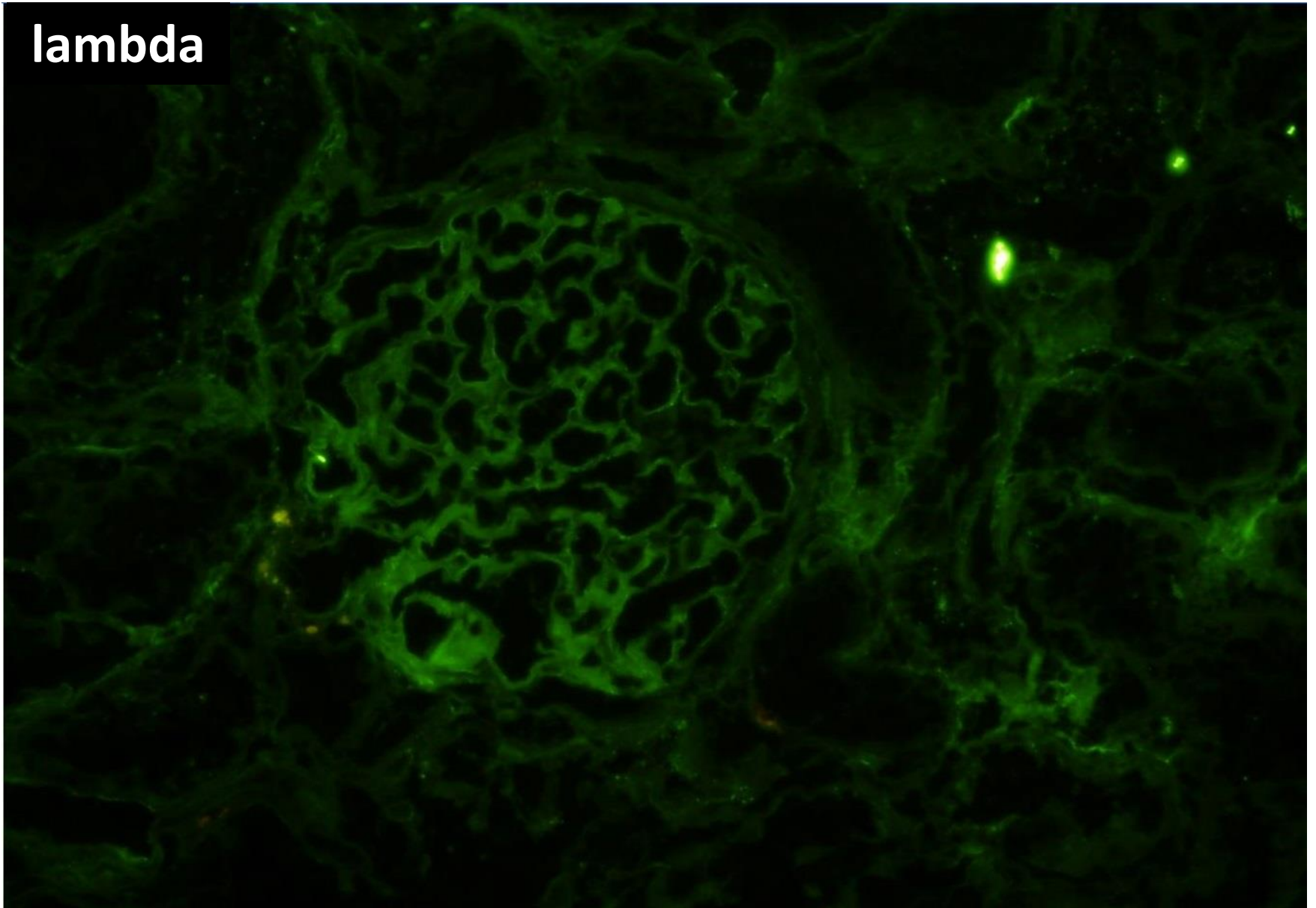

PLA2R control

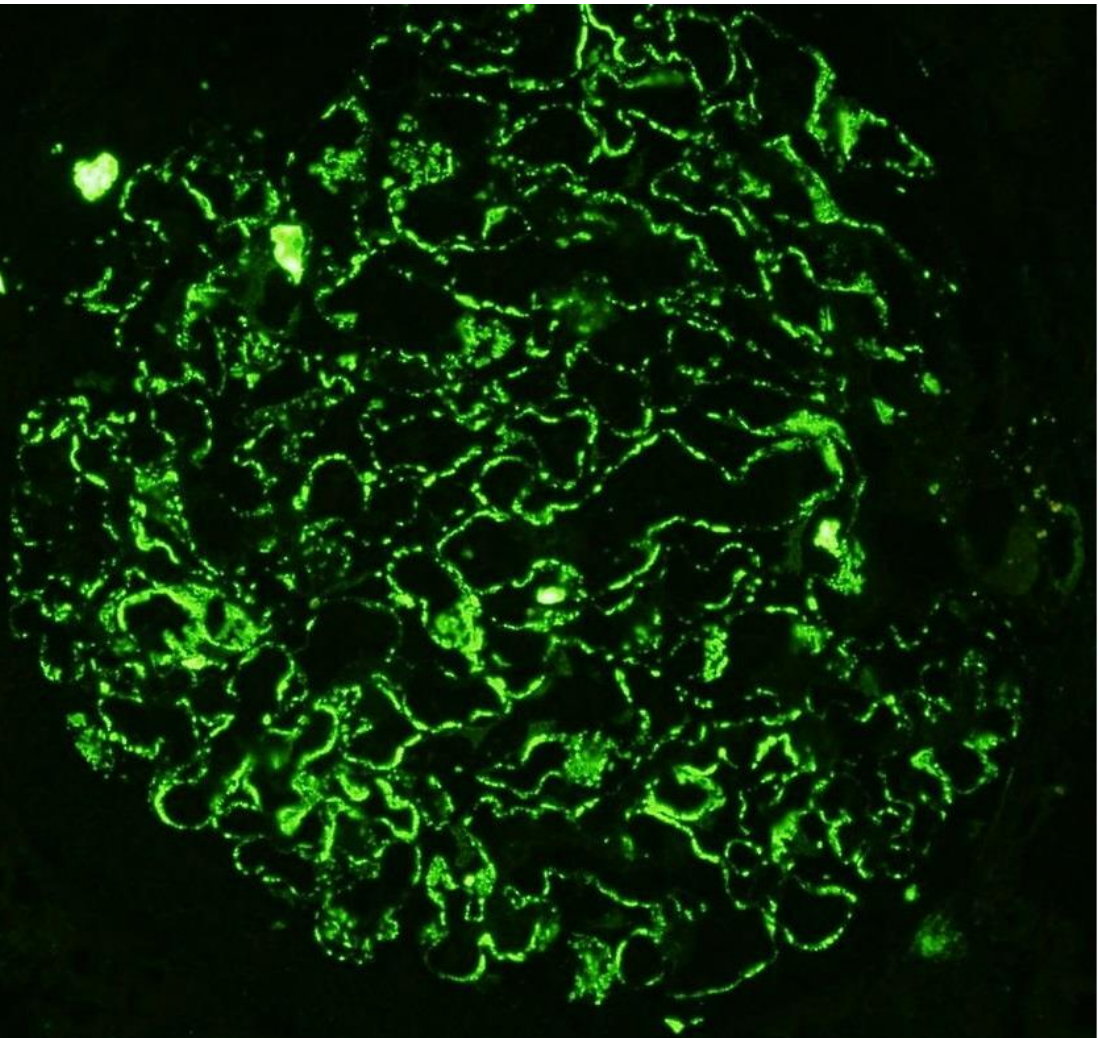

PLA2R













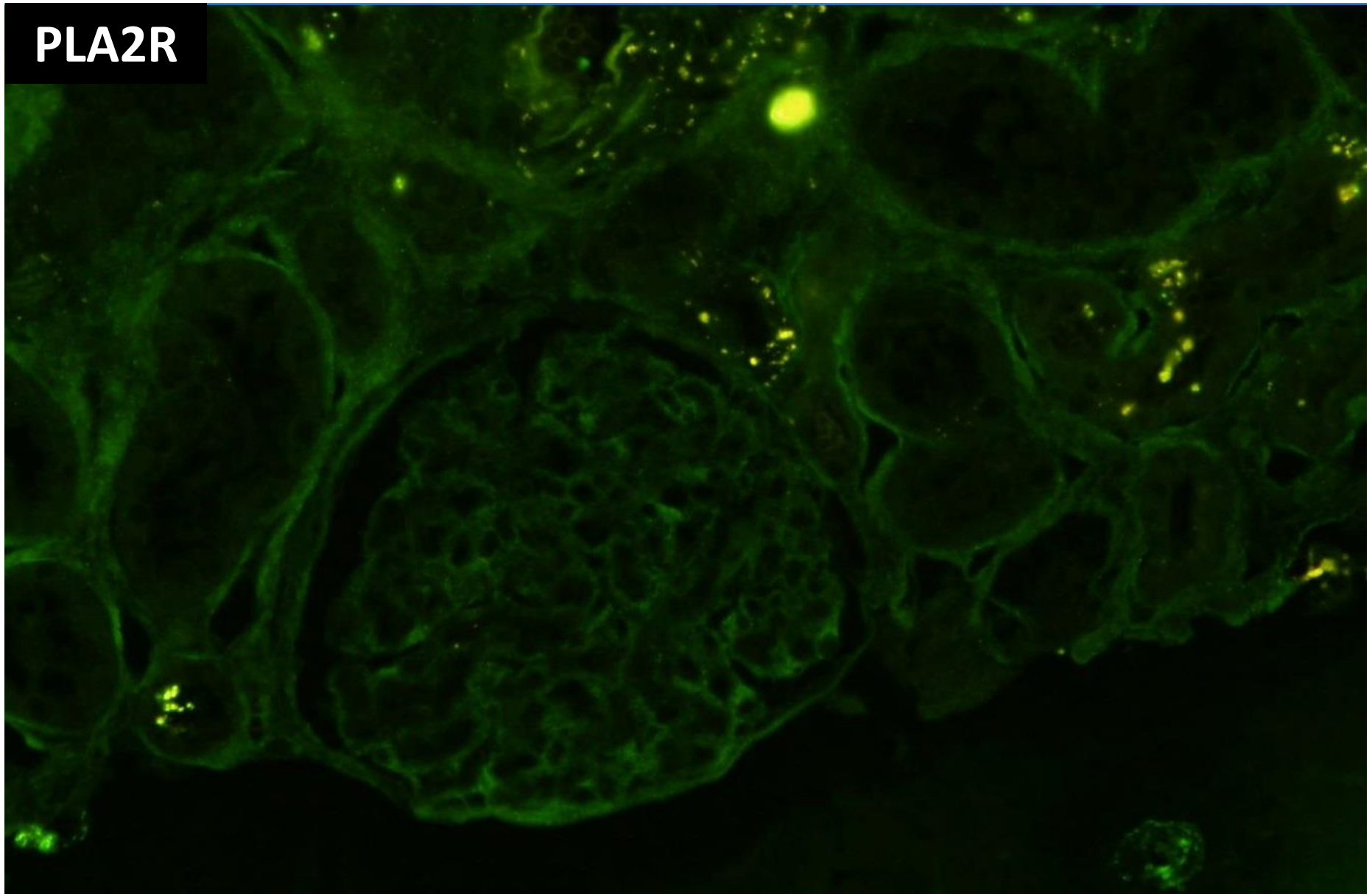

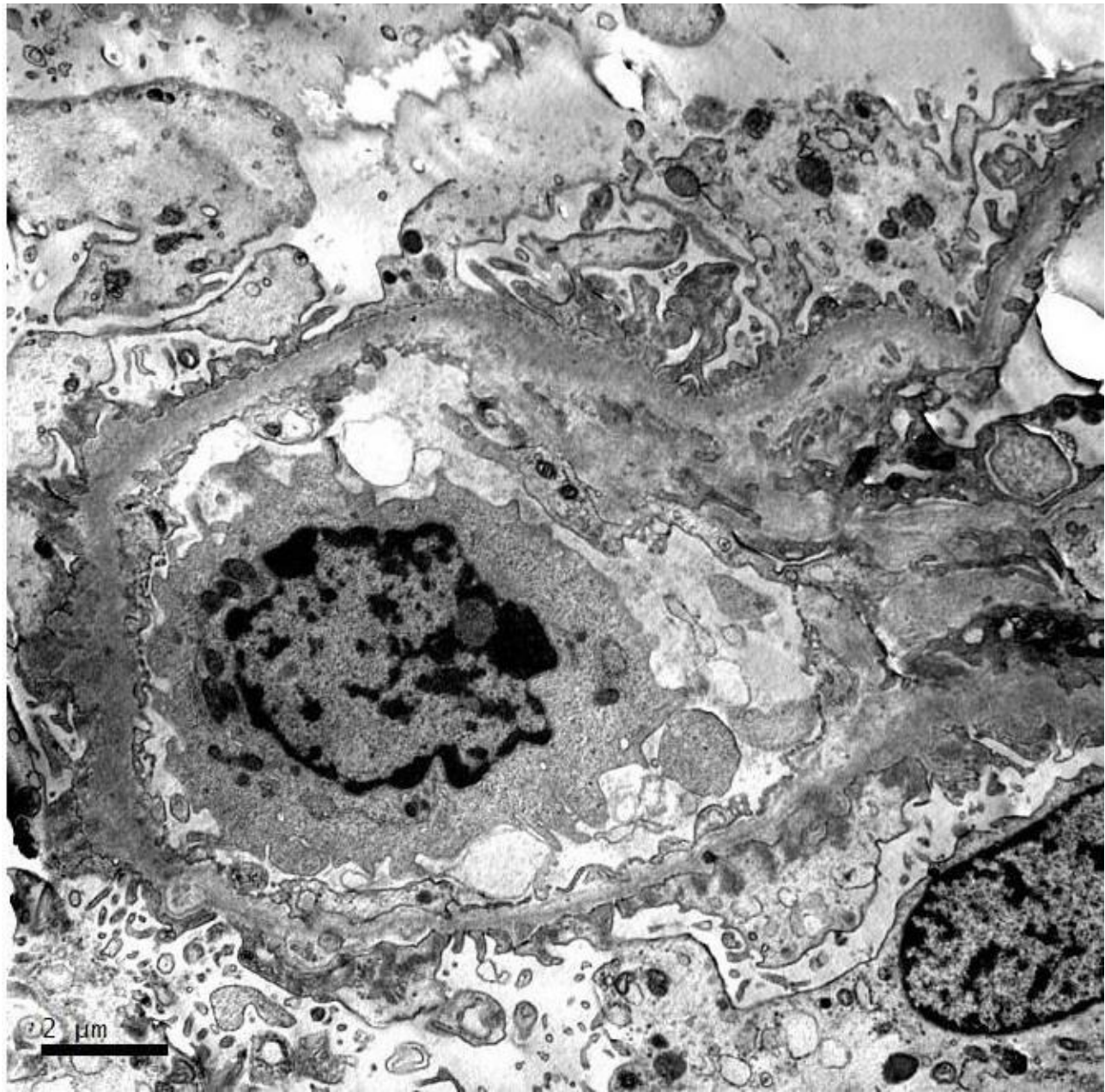

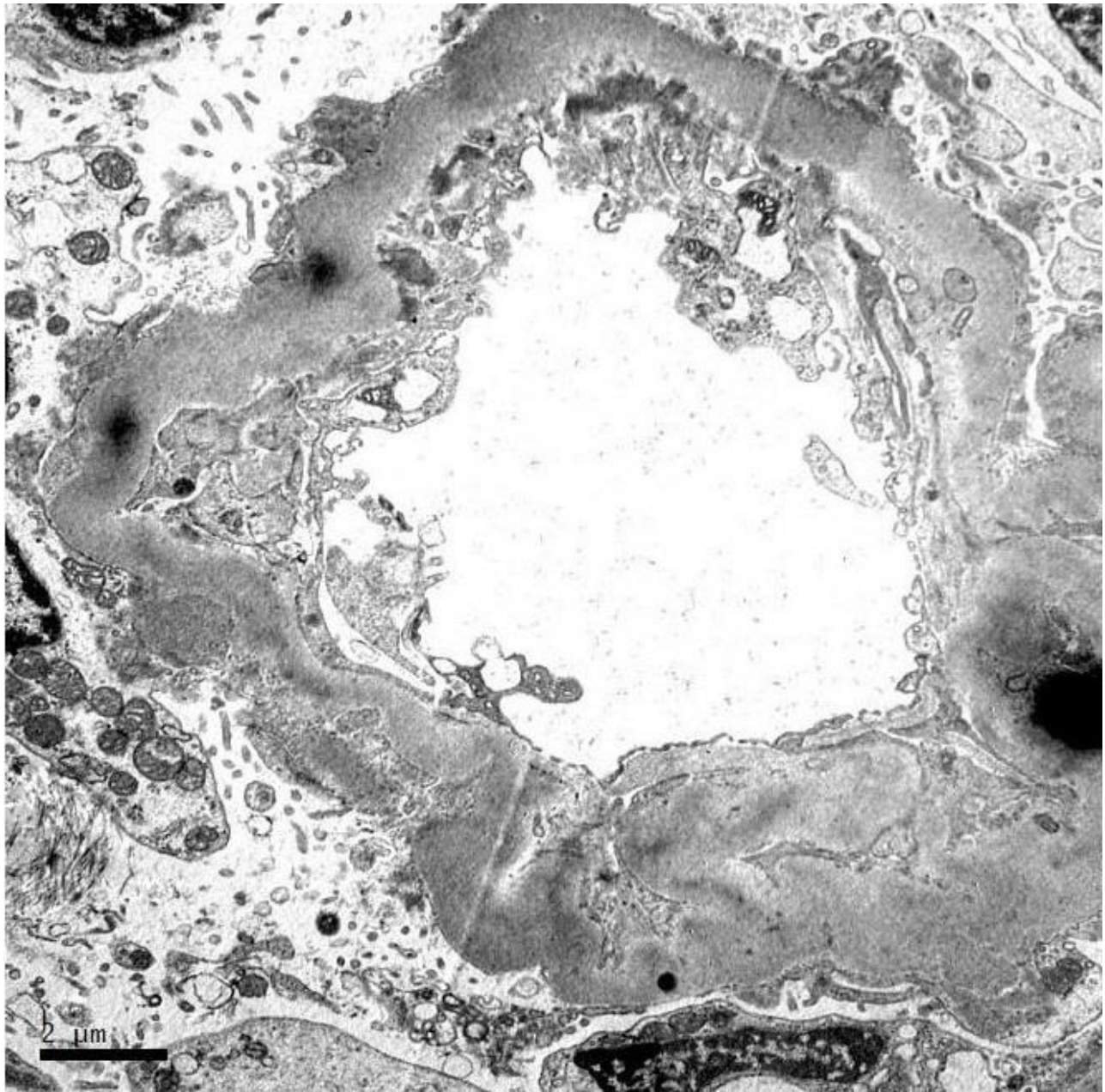

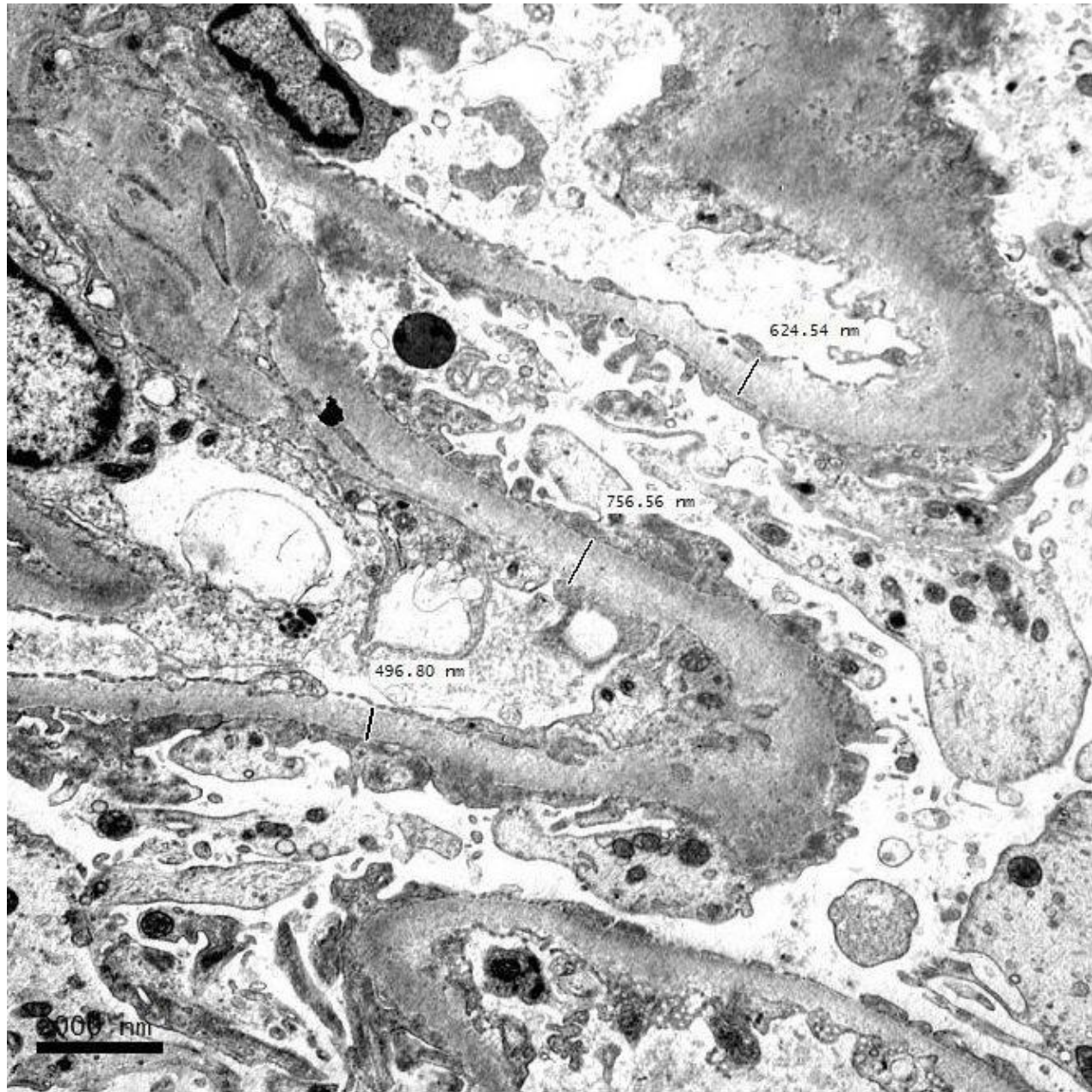

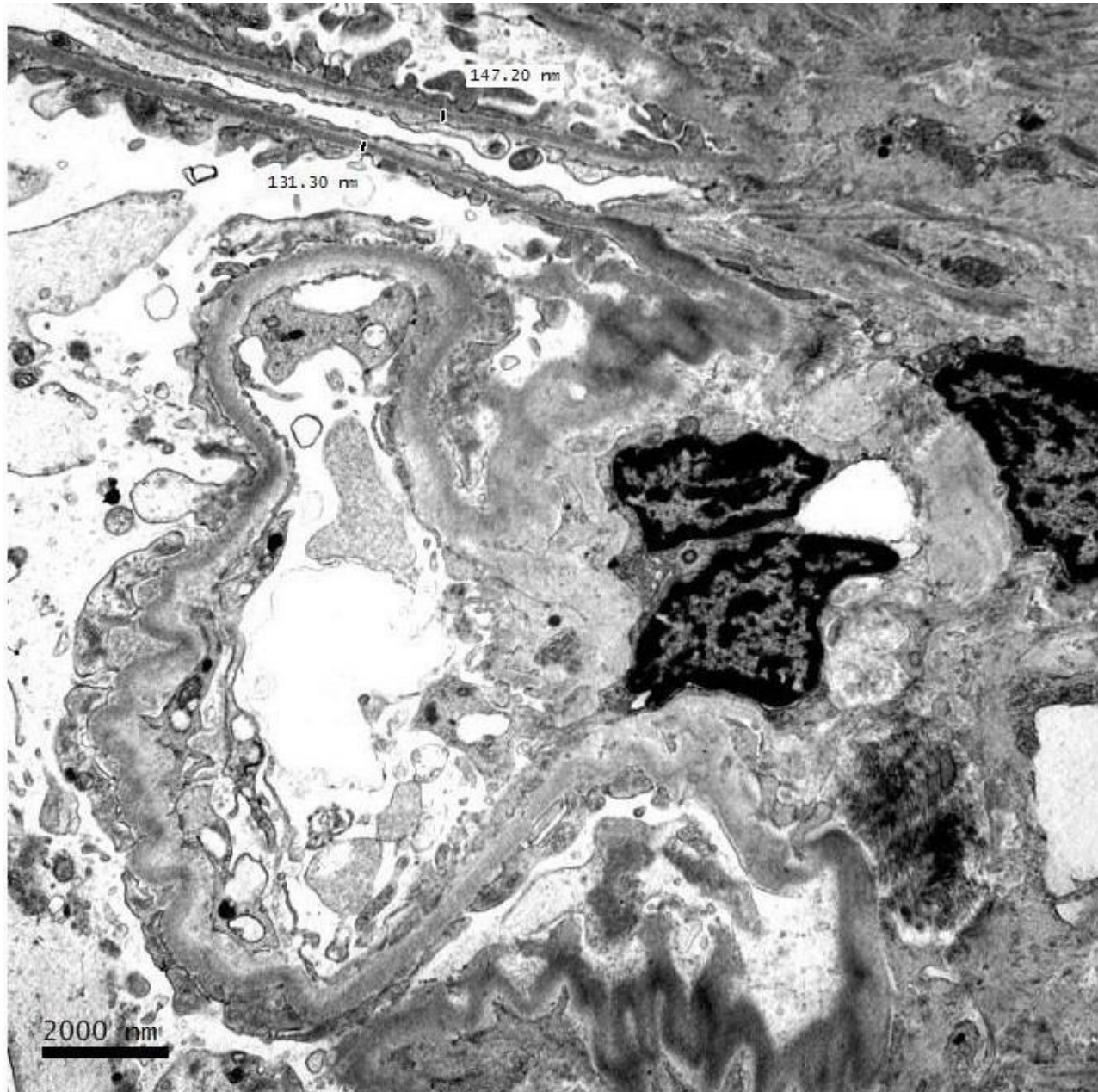

RENAL BIOPSY CLINICOPATHOLOGICAL WORKSHOP 2018



PATHOLOGY



Division of Pathology
Singapore General Hospital



Department of Renal Medicine
Singapore General Hospital



MEDICINE