Case 6

32 year old diabetic male with acute kidney injury, urine red blood cells 45 per hpf and UPCR 0.5-0.7 g/g started on dapagliflozin 3 months ago. Anti-MPO Ab was 45 IU/ml.



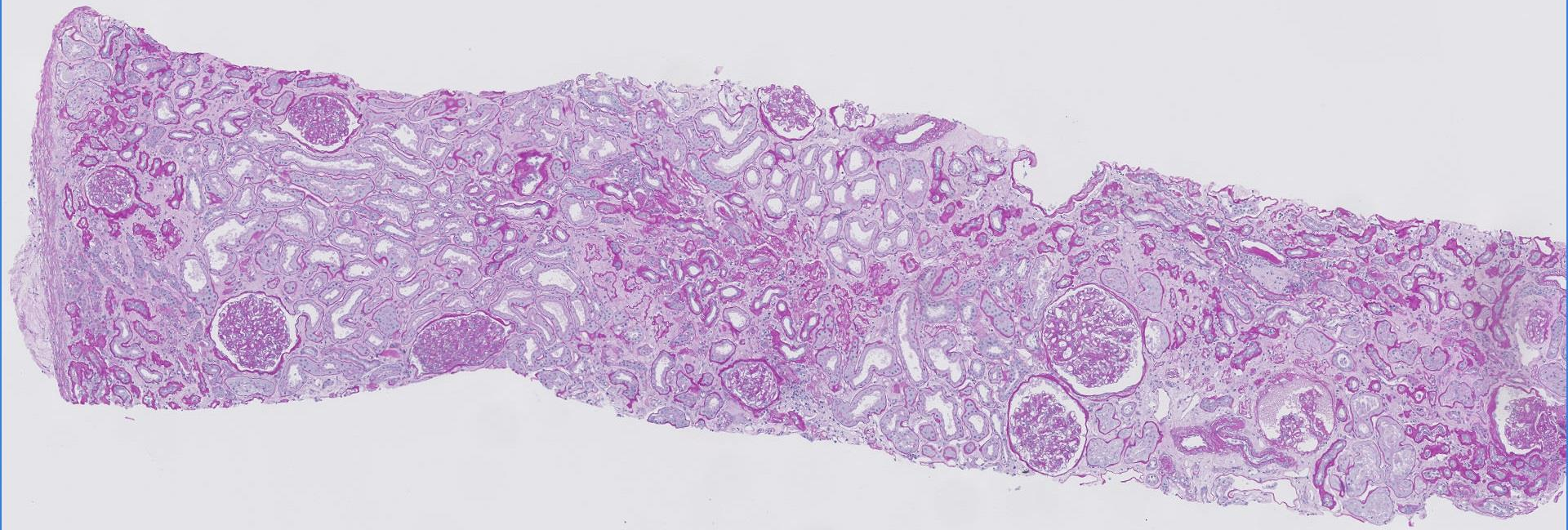

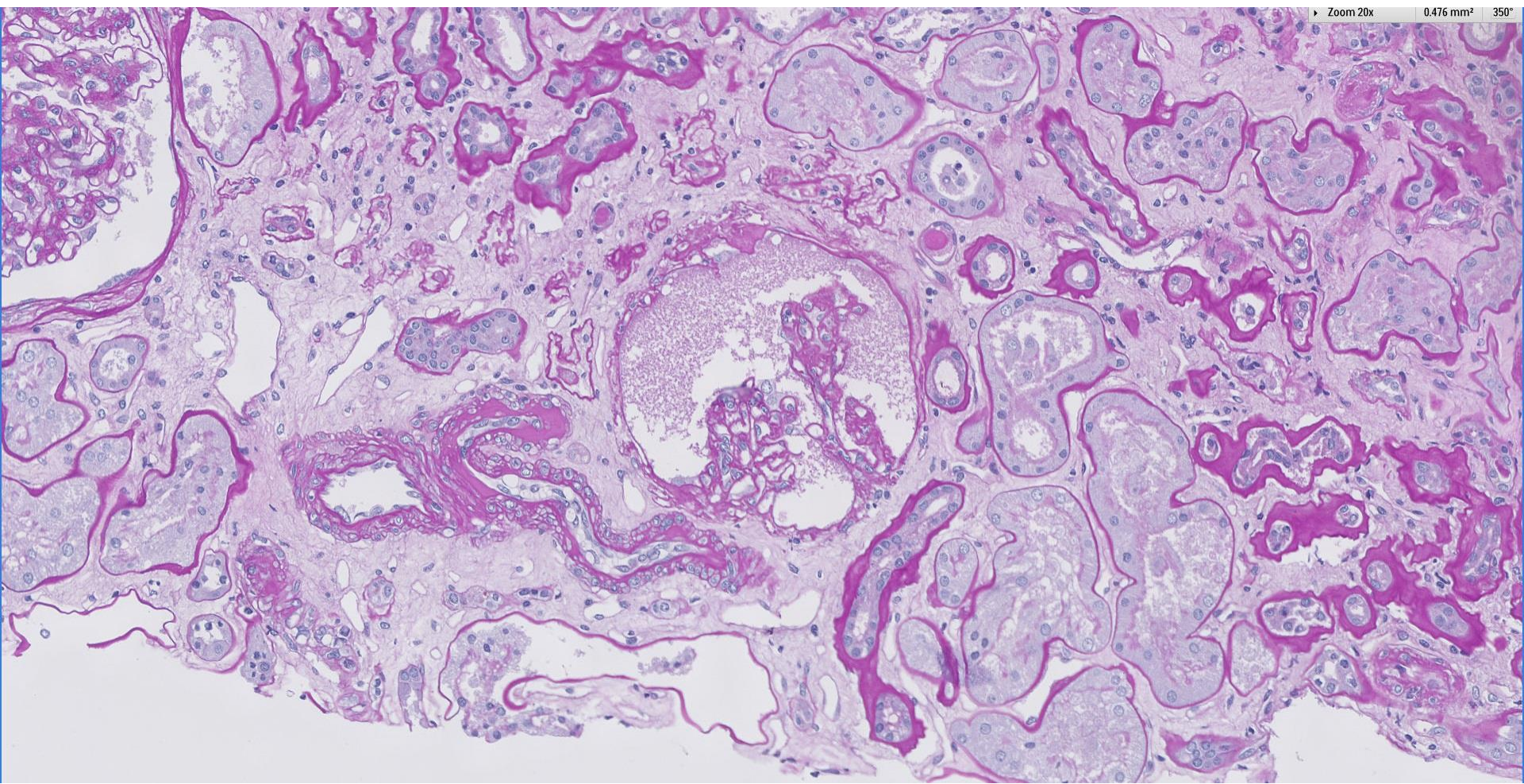

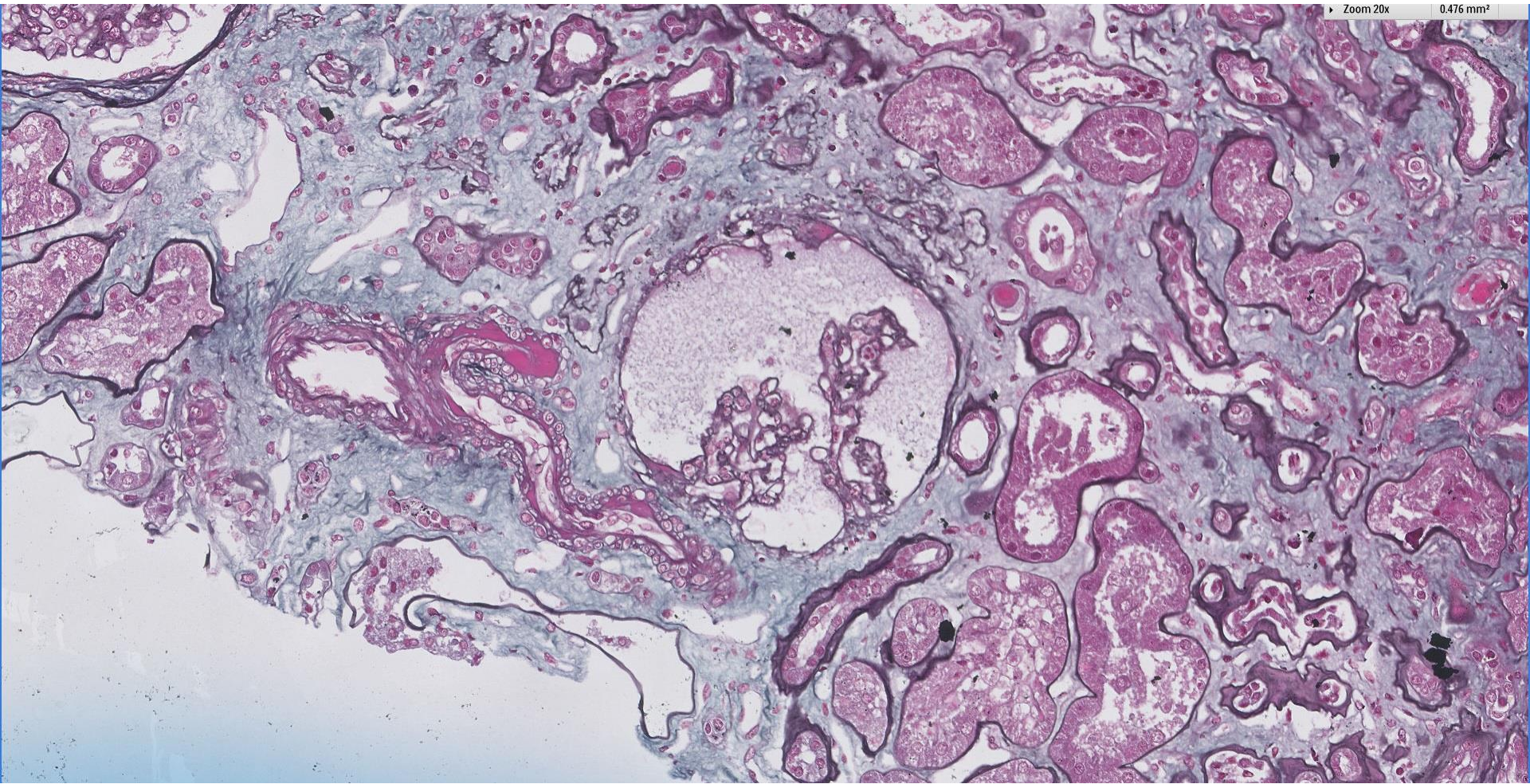

C3



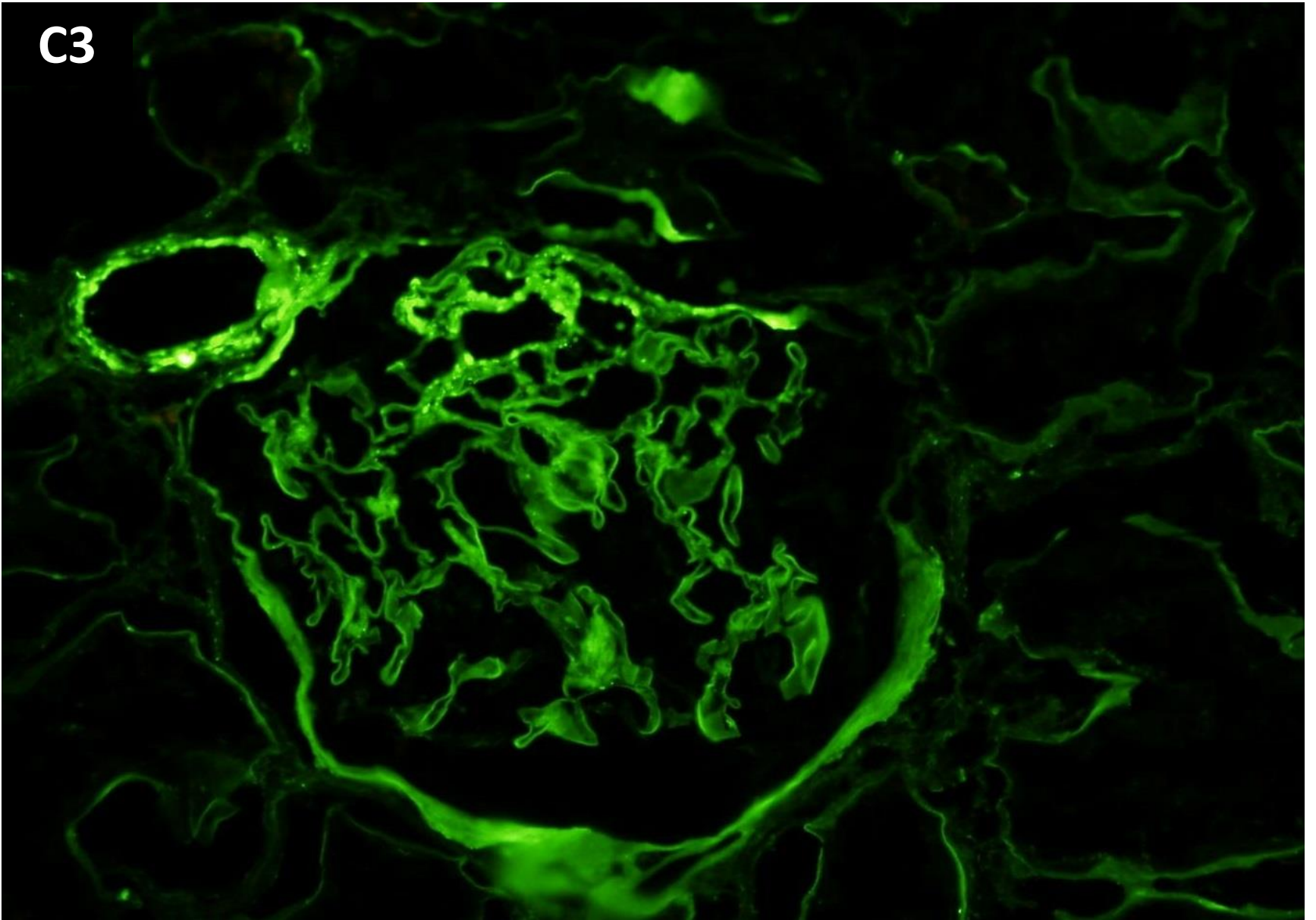

IgG

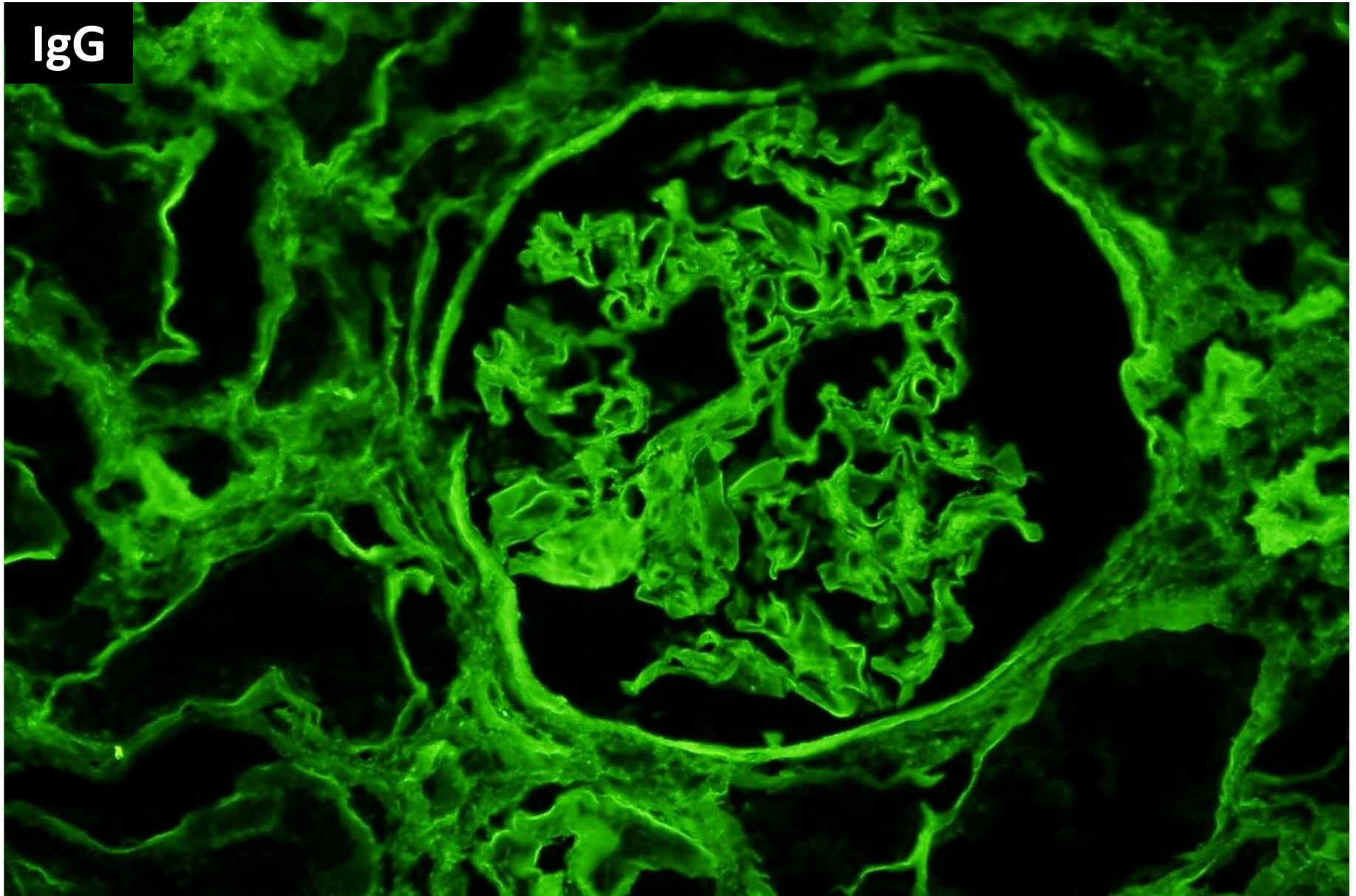

IgA

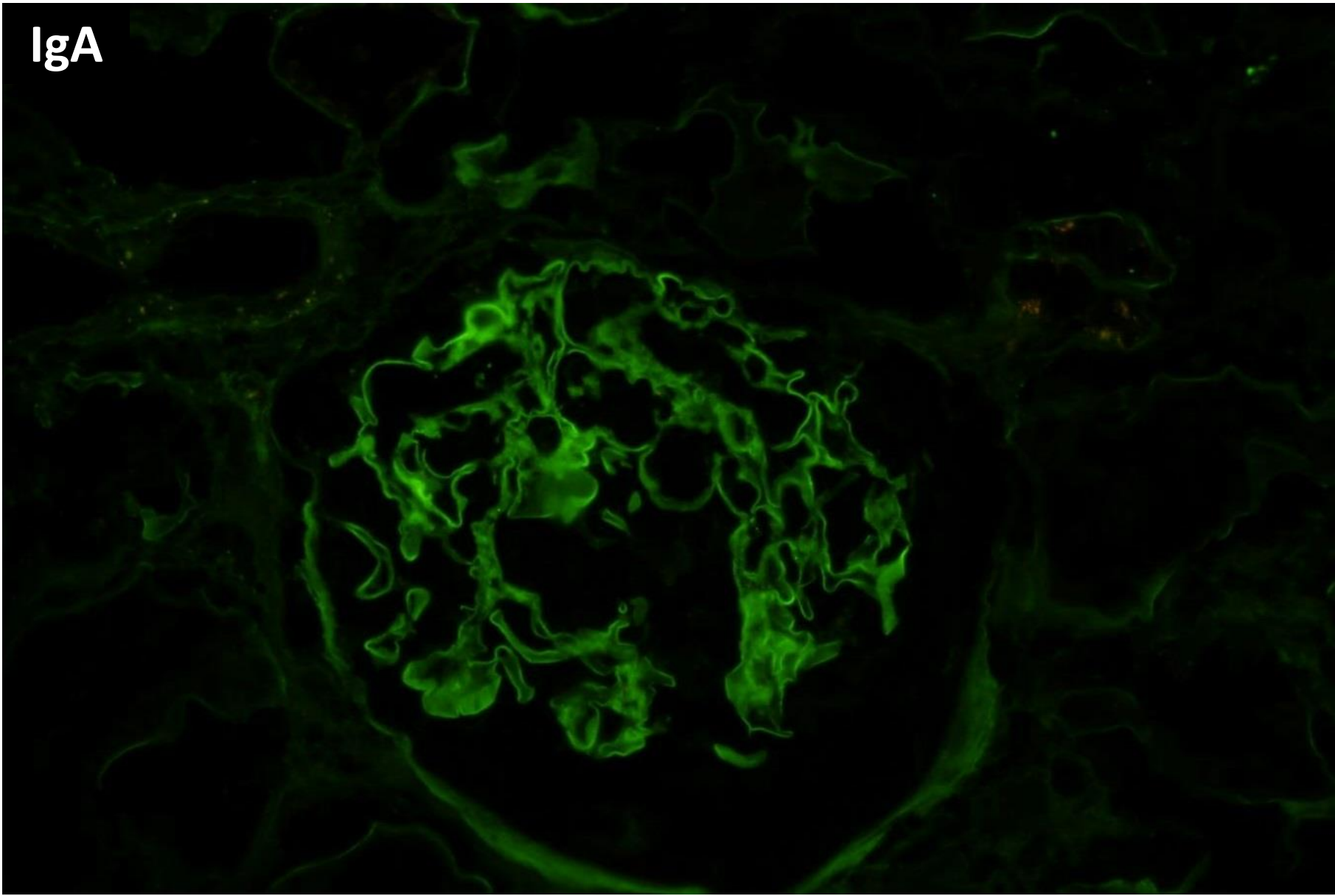

IgM













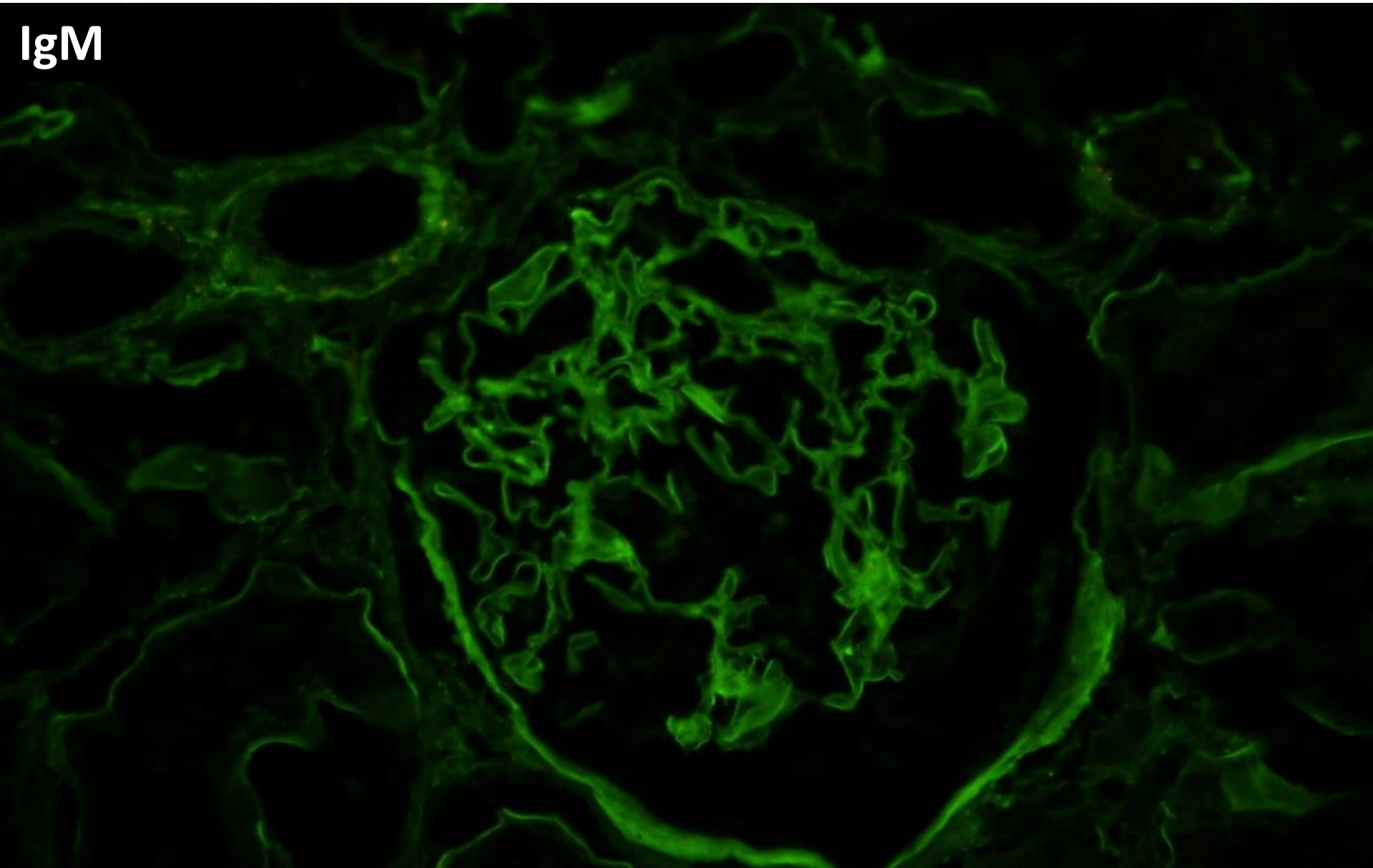

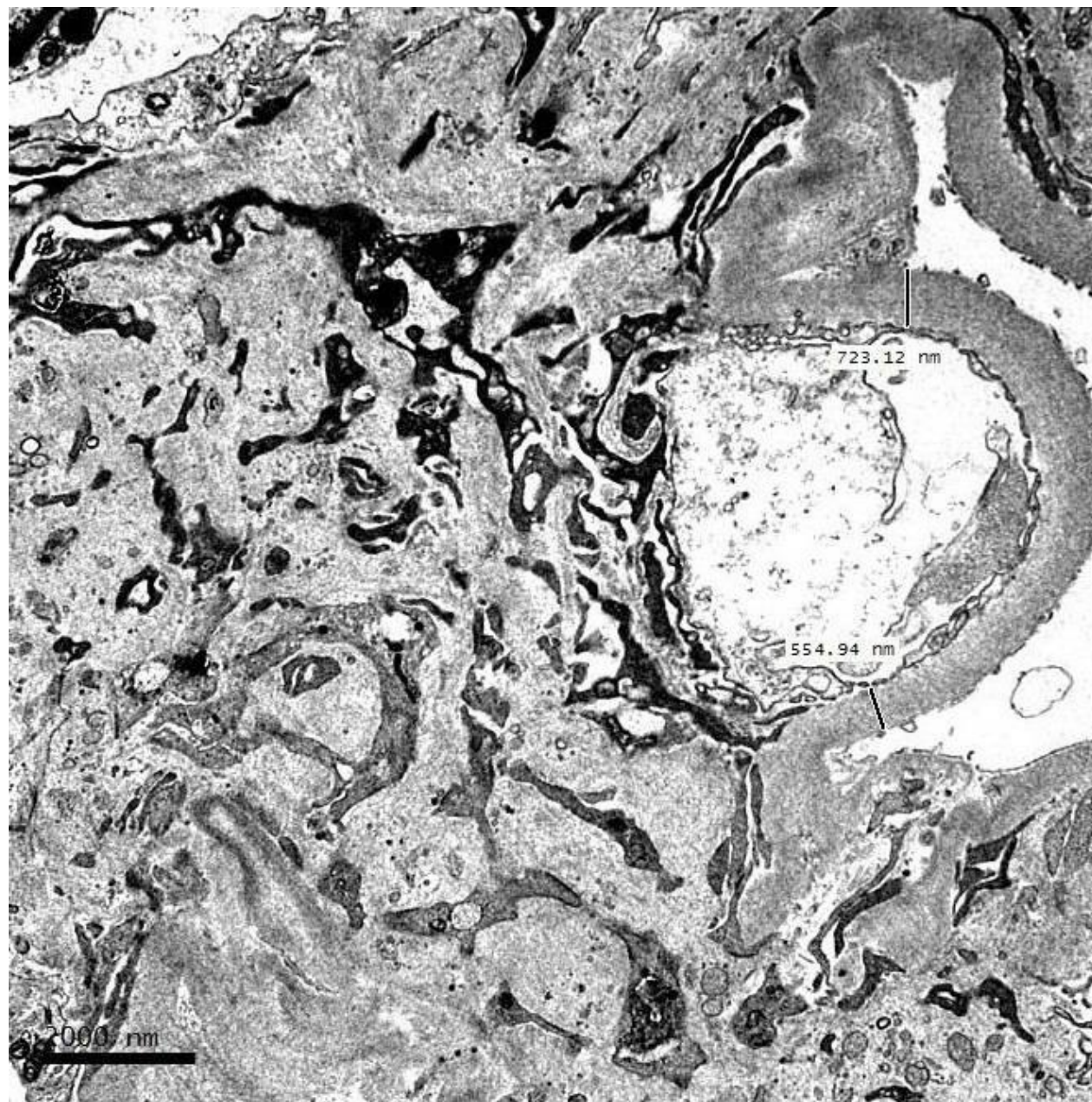

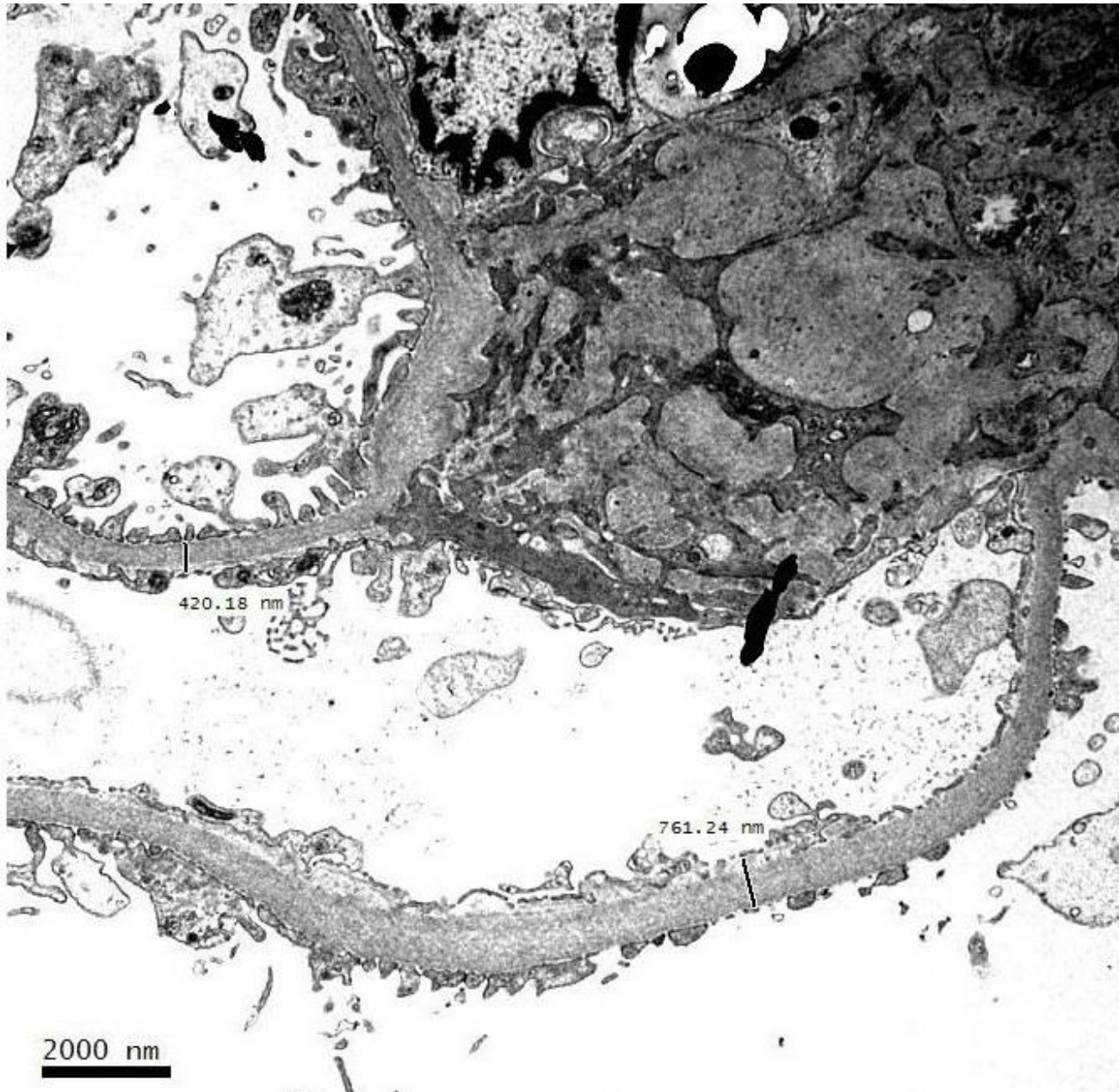

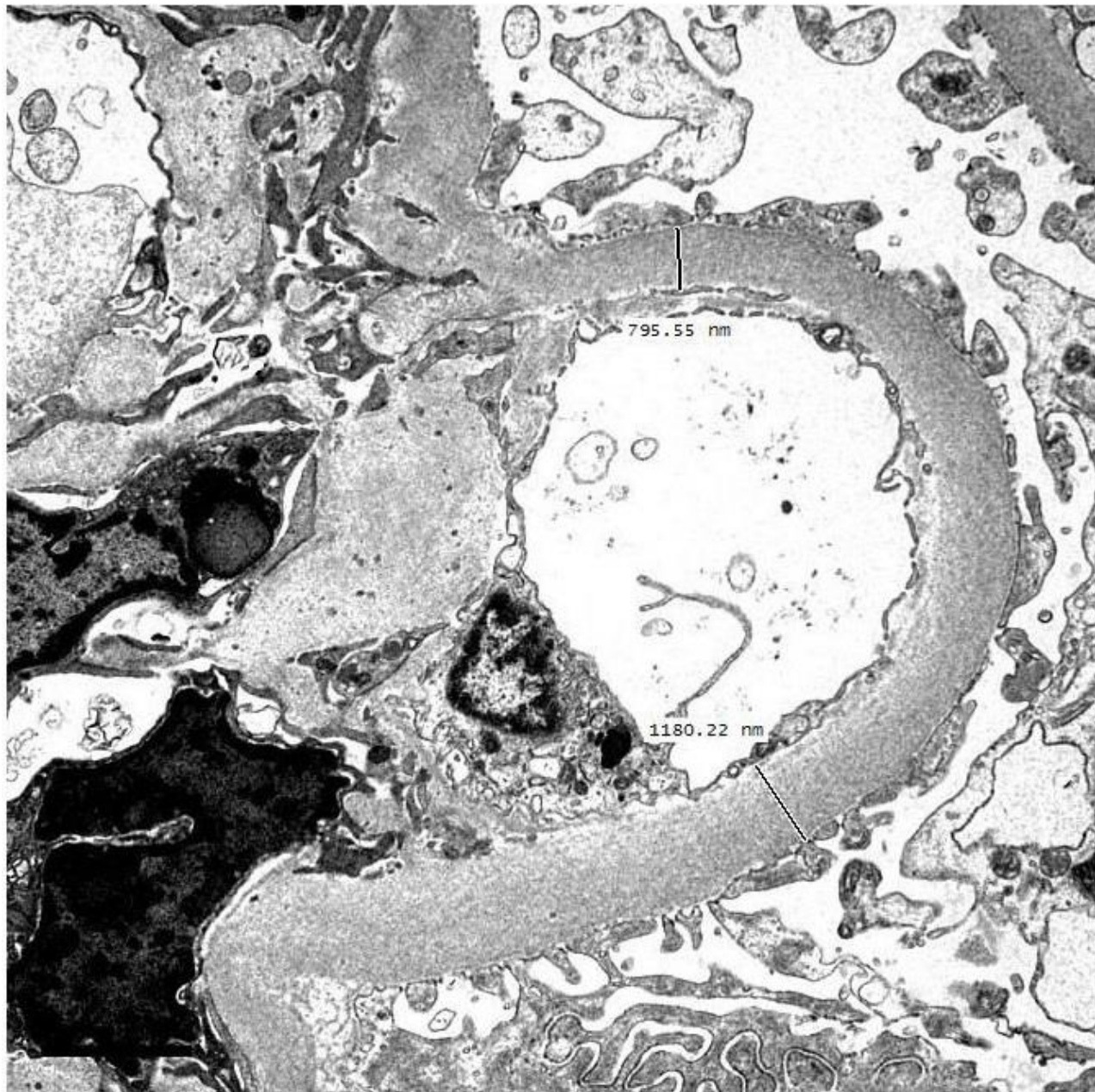

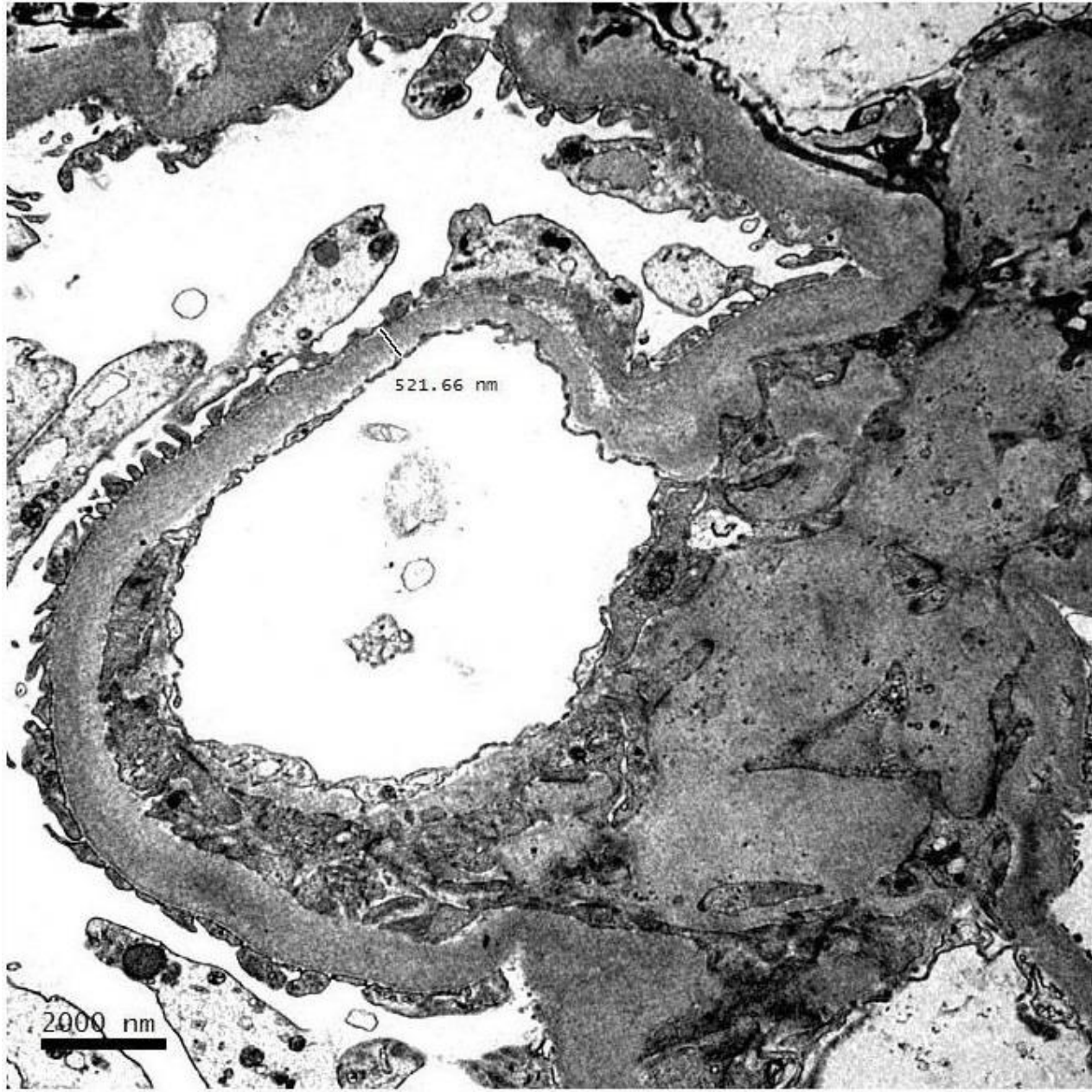

RENAL BIOPSY CLINICOPATHOLOGICAL WORKSHOP 2018



PATHOLOGY



Division of Pathology
Singapore General Hospital



Department of Renal Medicine
Singapore General Hospital



MEDICINE