## Case 2

62 year old female with nephrotic syndrome. Autoimmune markers and serum anti-PLA2R antibody negative.



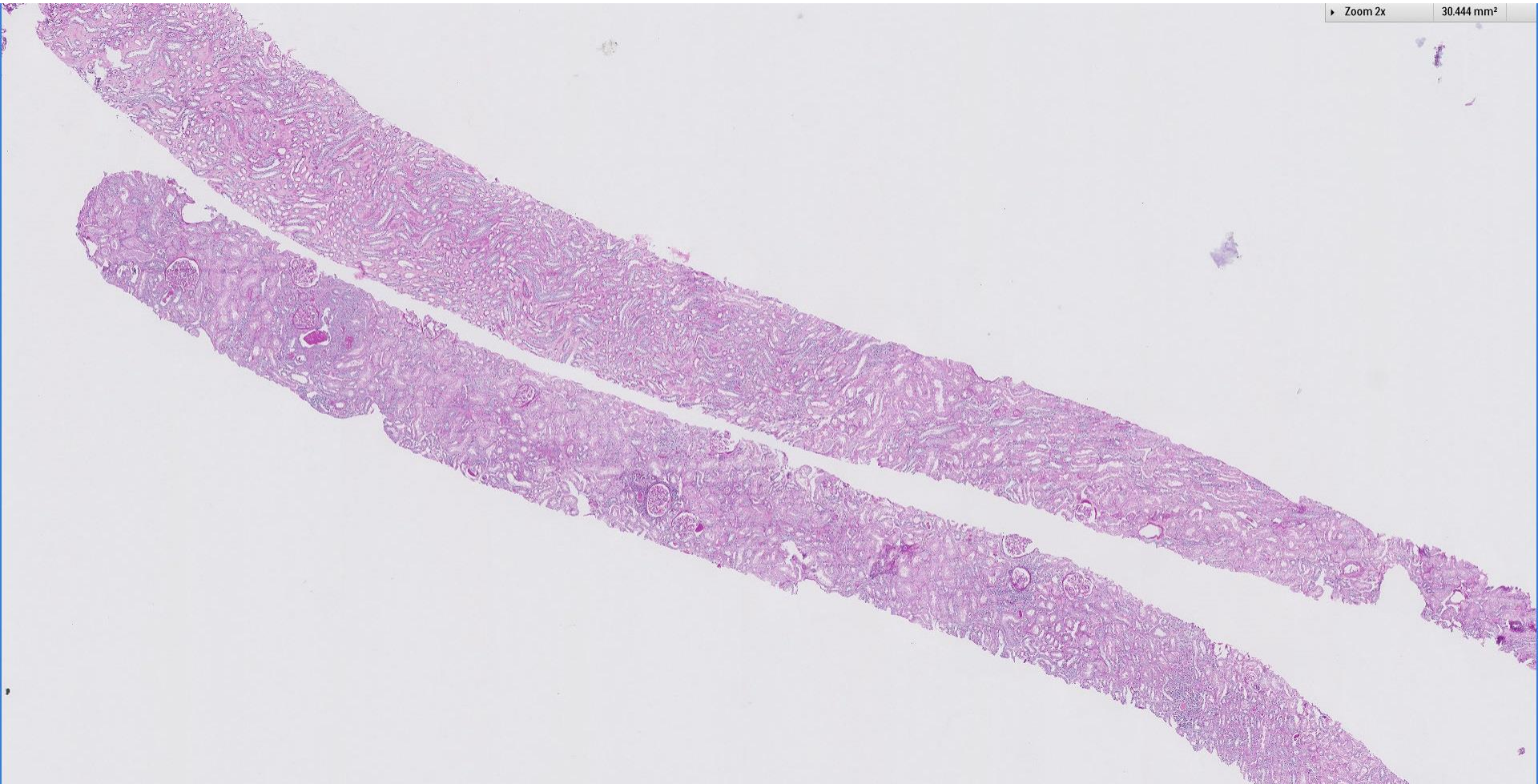

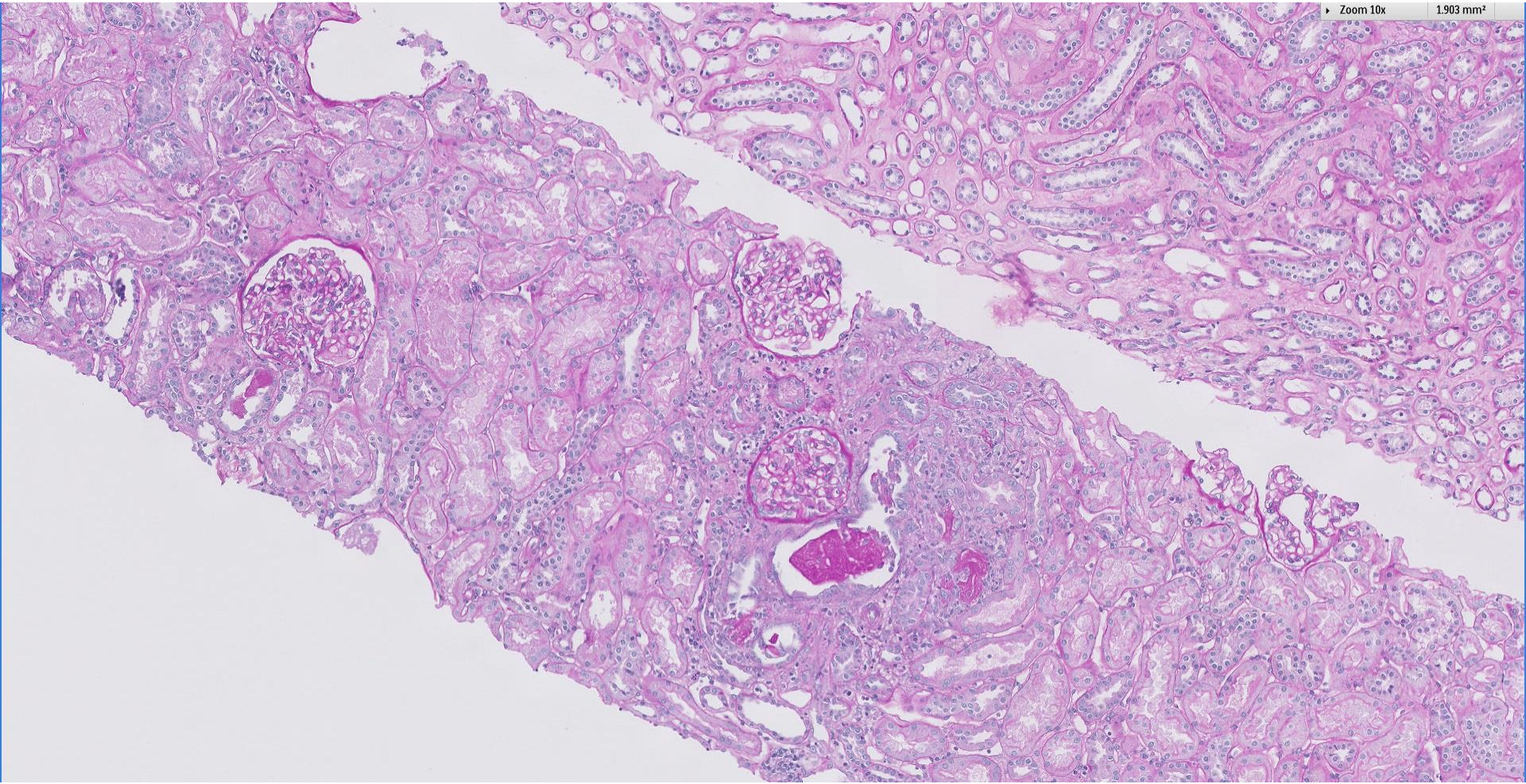

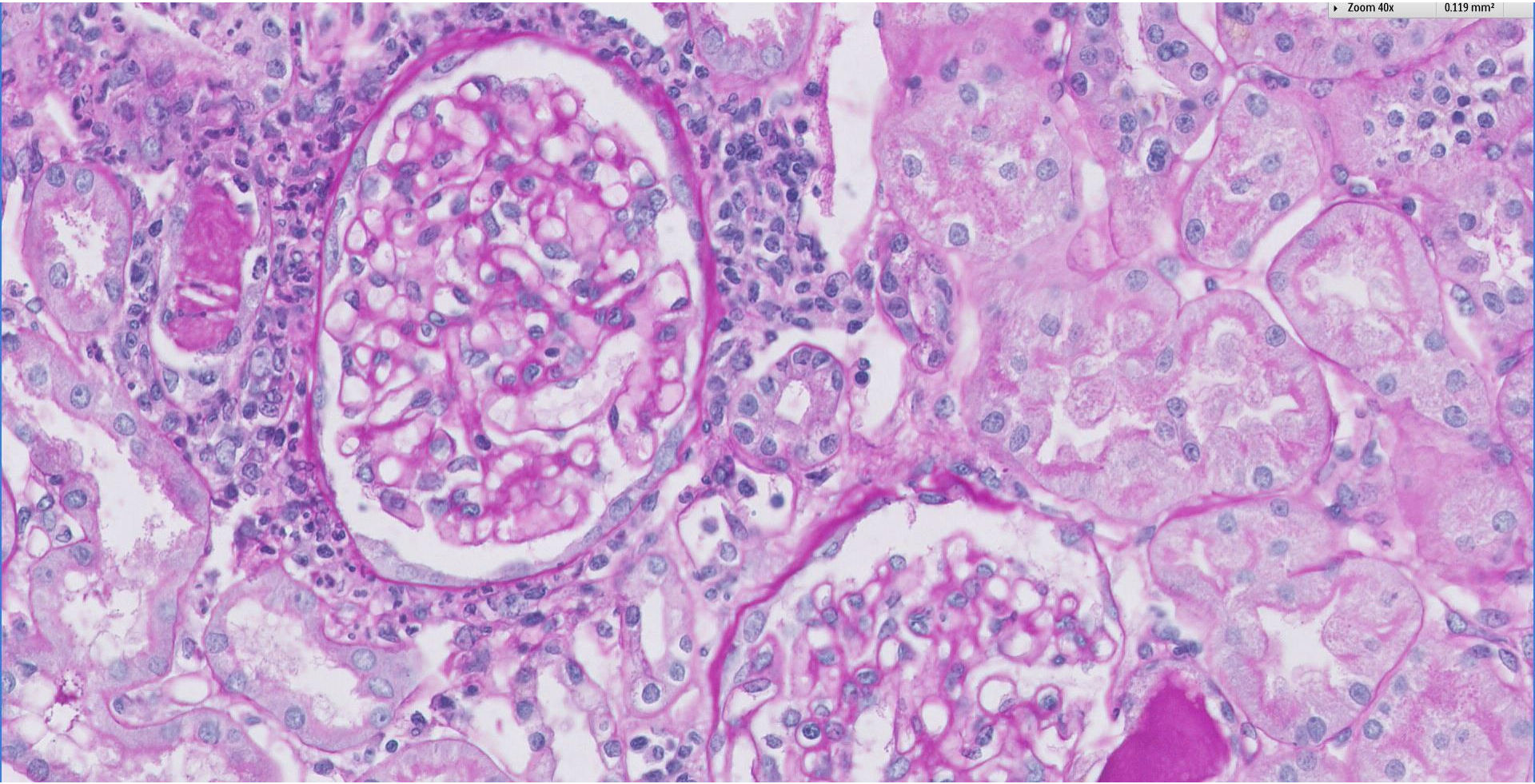

IgG



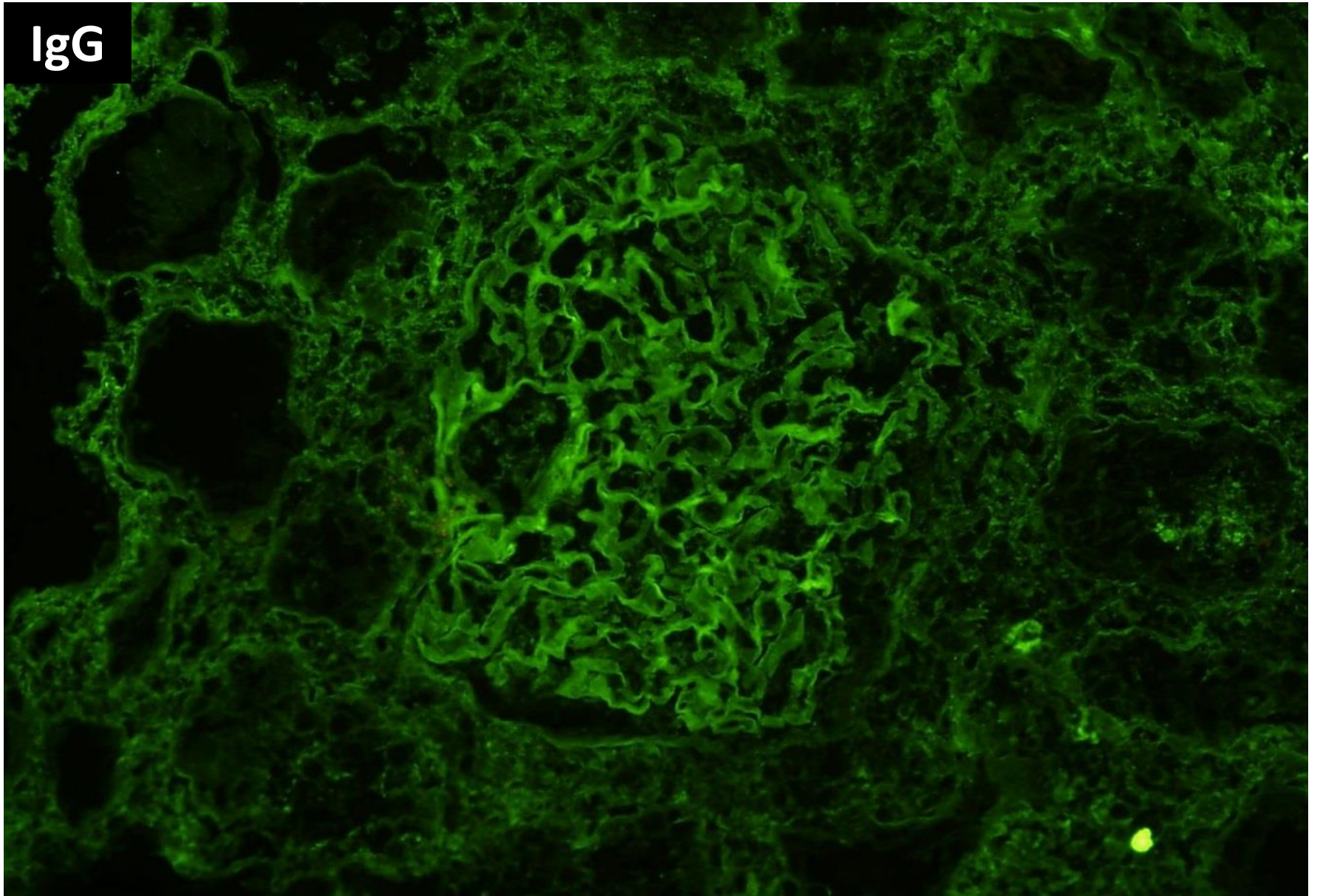

IgA



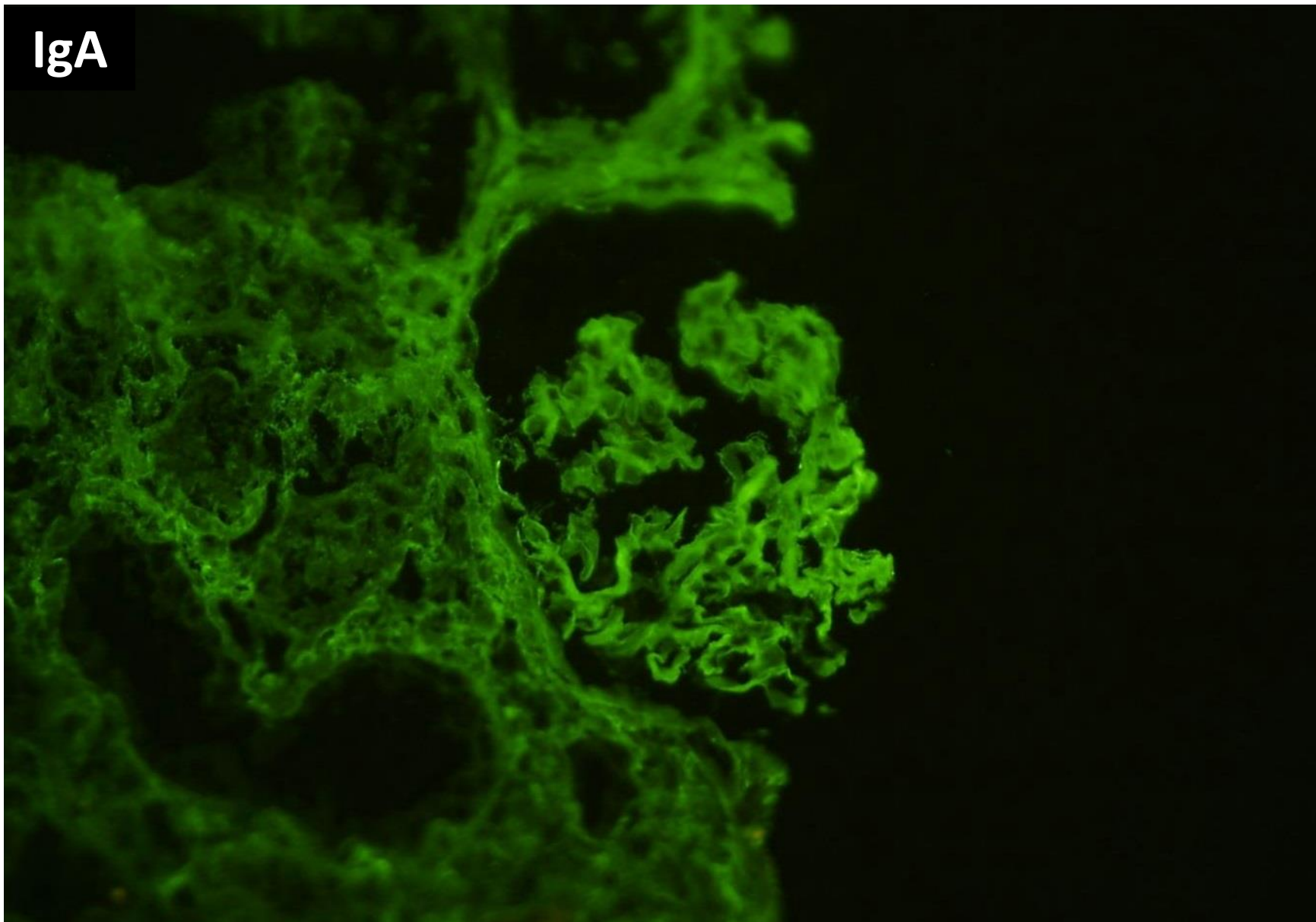

IgM

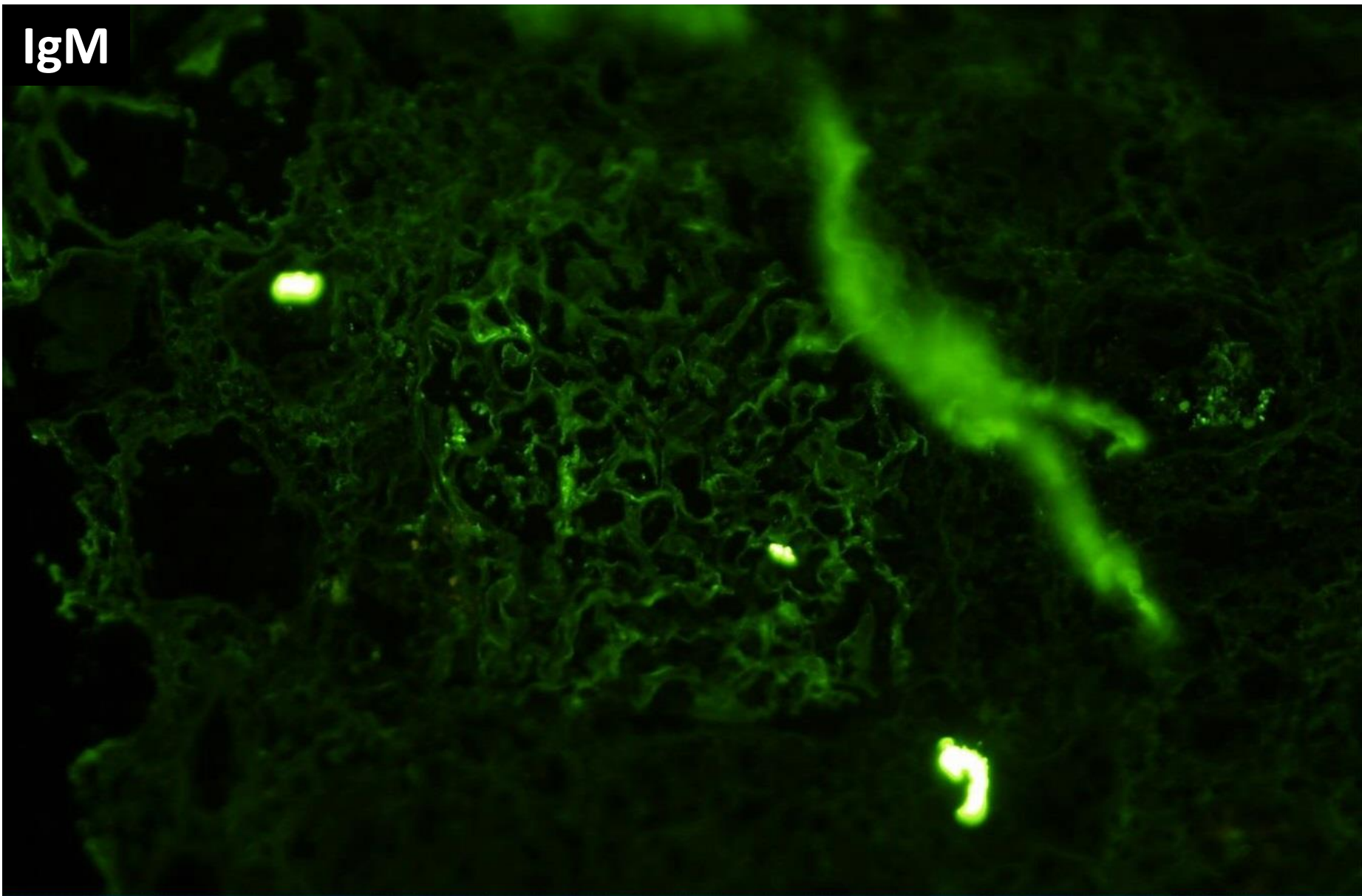

C3













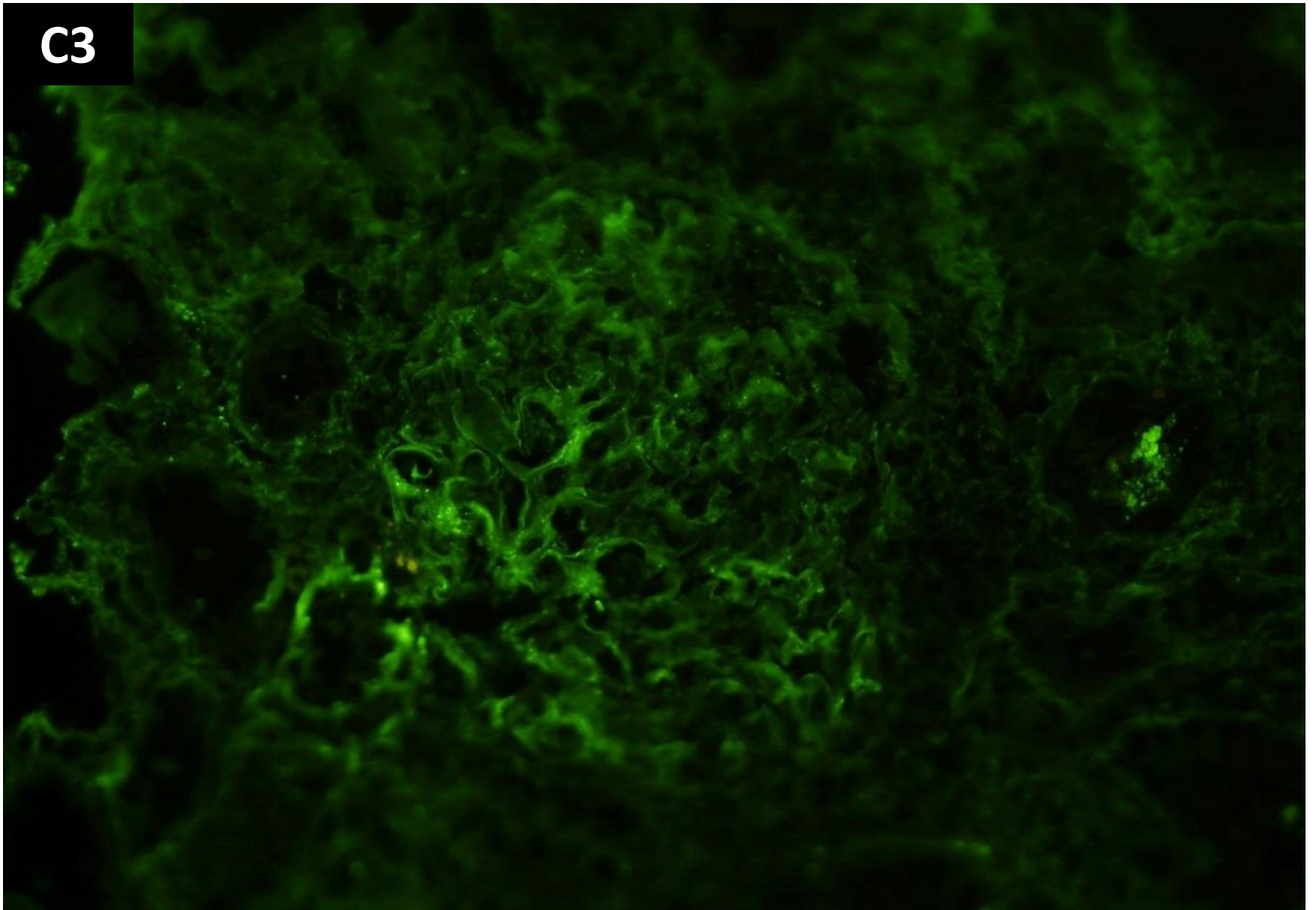

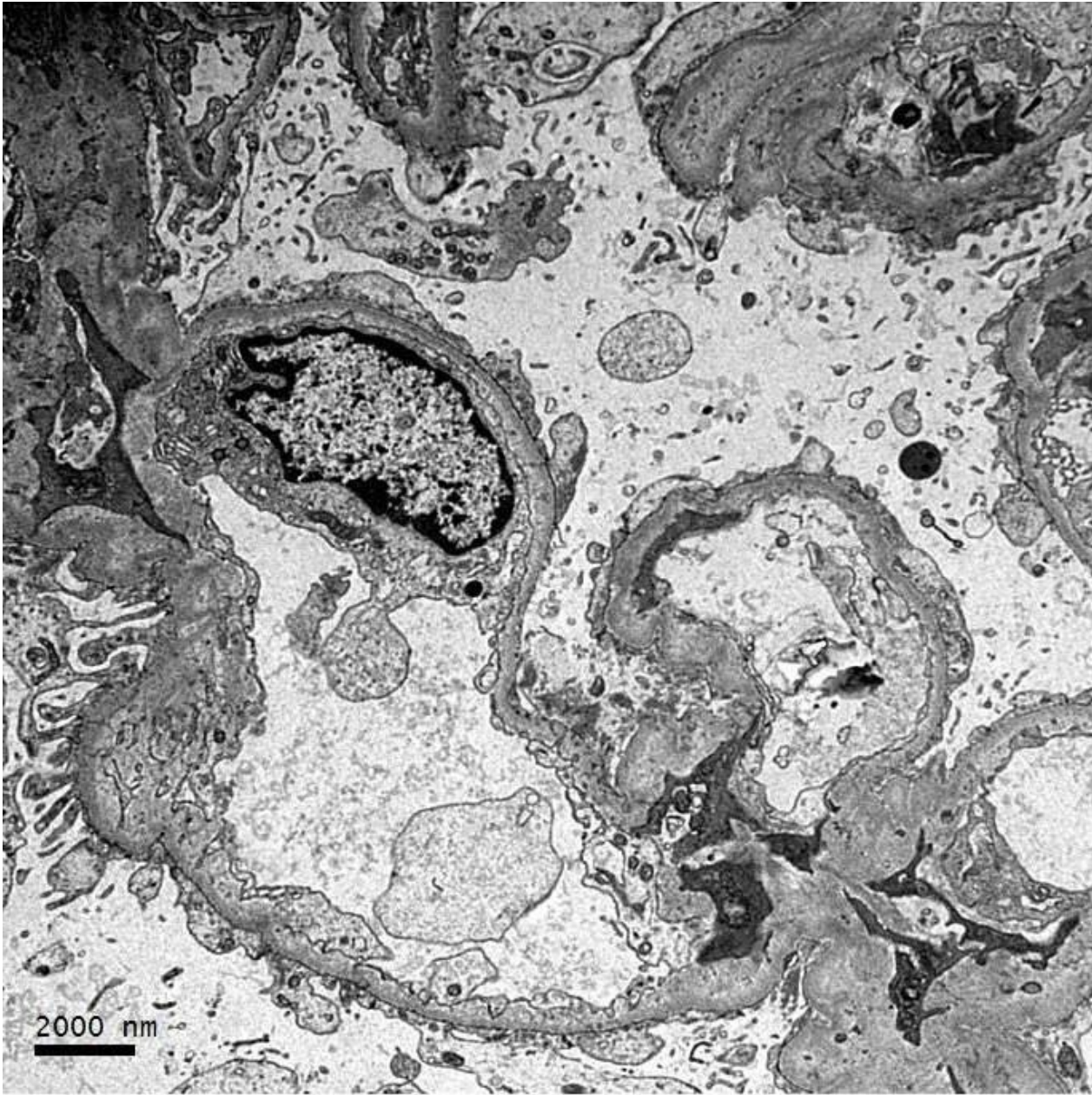

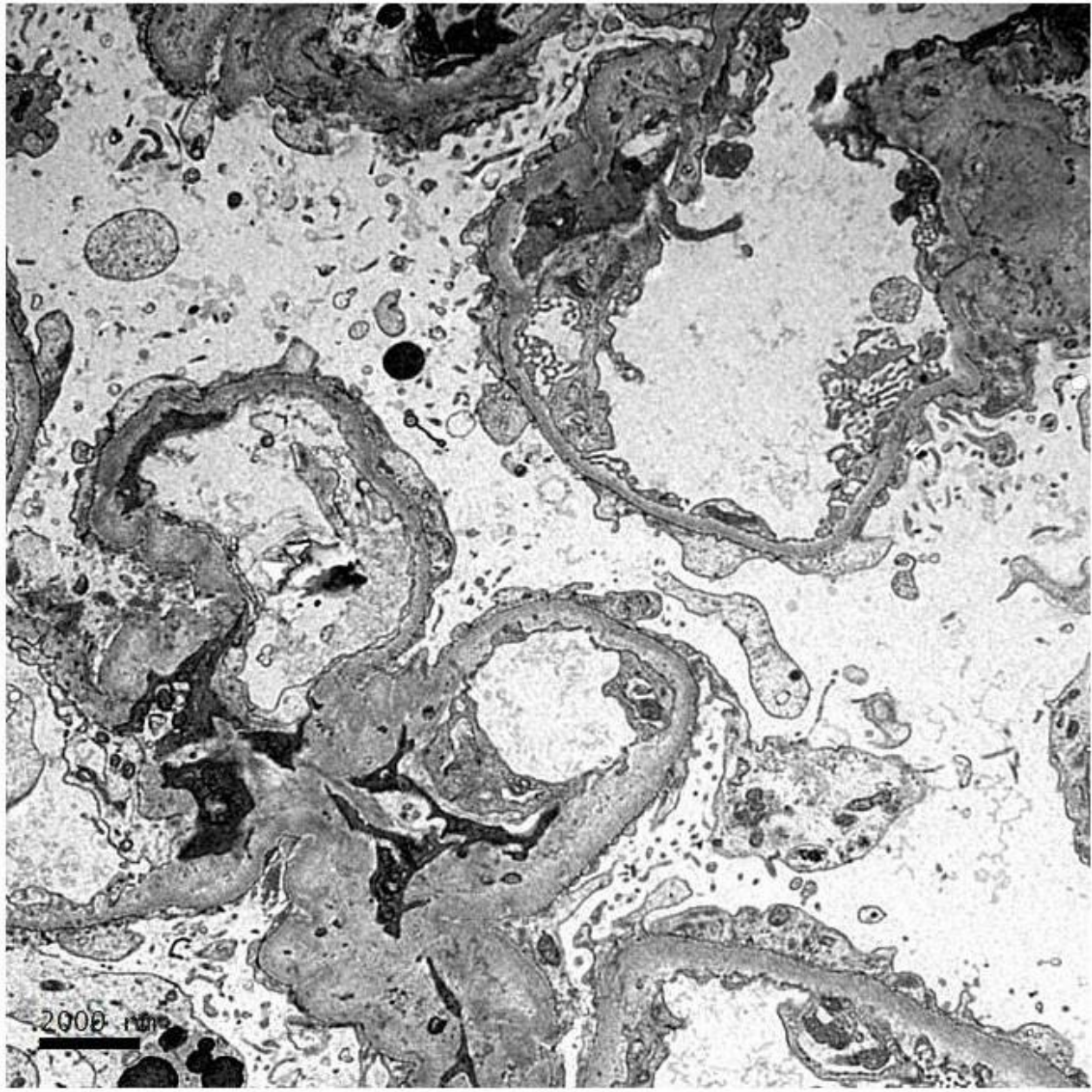

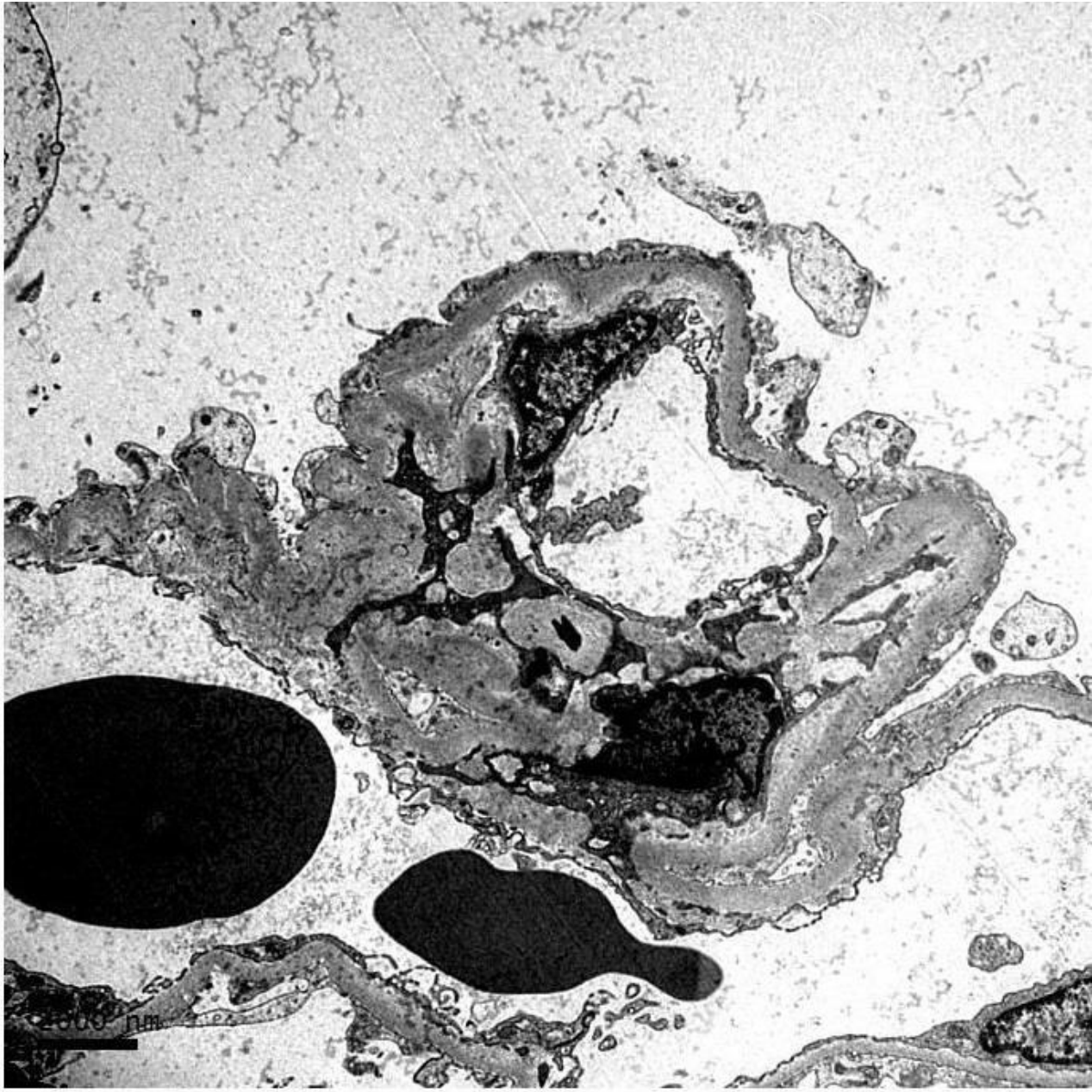

# RENAL BIOPSY CLINICOPATHOLOGICAL WORKSHOP 2018



**PATHOLOGY**



Division of Pathology  
Singapore General Hospital



Department of Renal Medicine  
Singapore General Hospital



**MEDICINE**