

Case 26

65 year old Chinese woman.
Right breast central wide excision.



Singapore
General Hospital

SingHealth

Division of Pathology

PATHOLOGY

IAP

International Academy of Pathology
Singapore Division



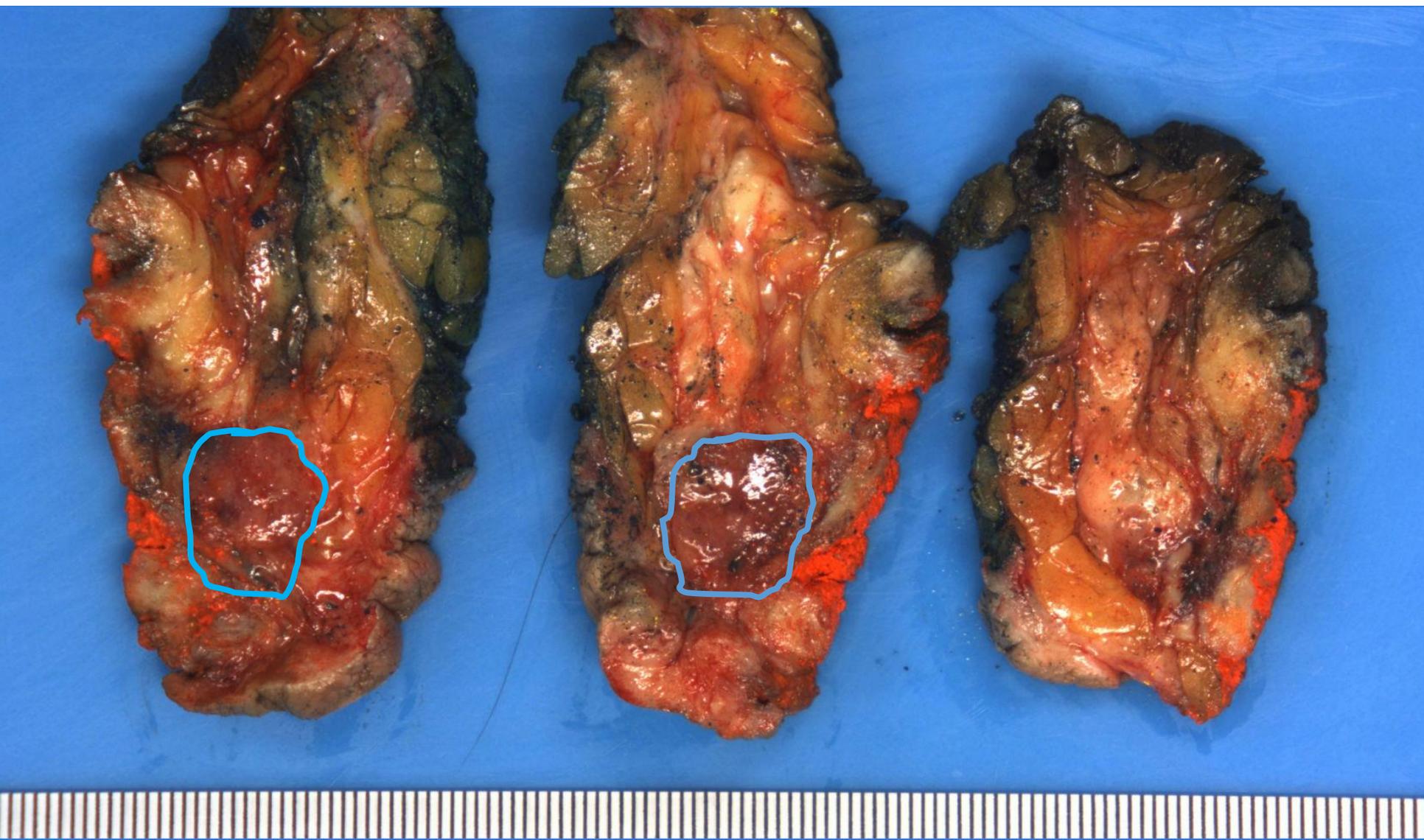

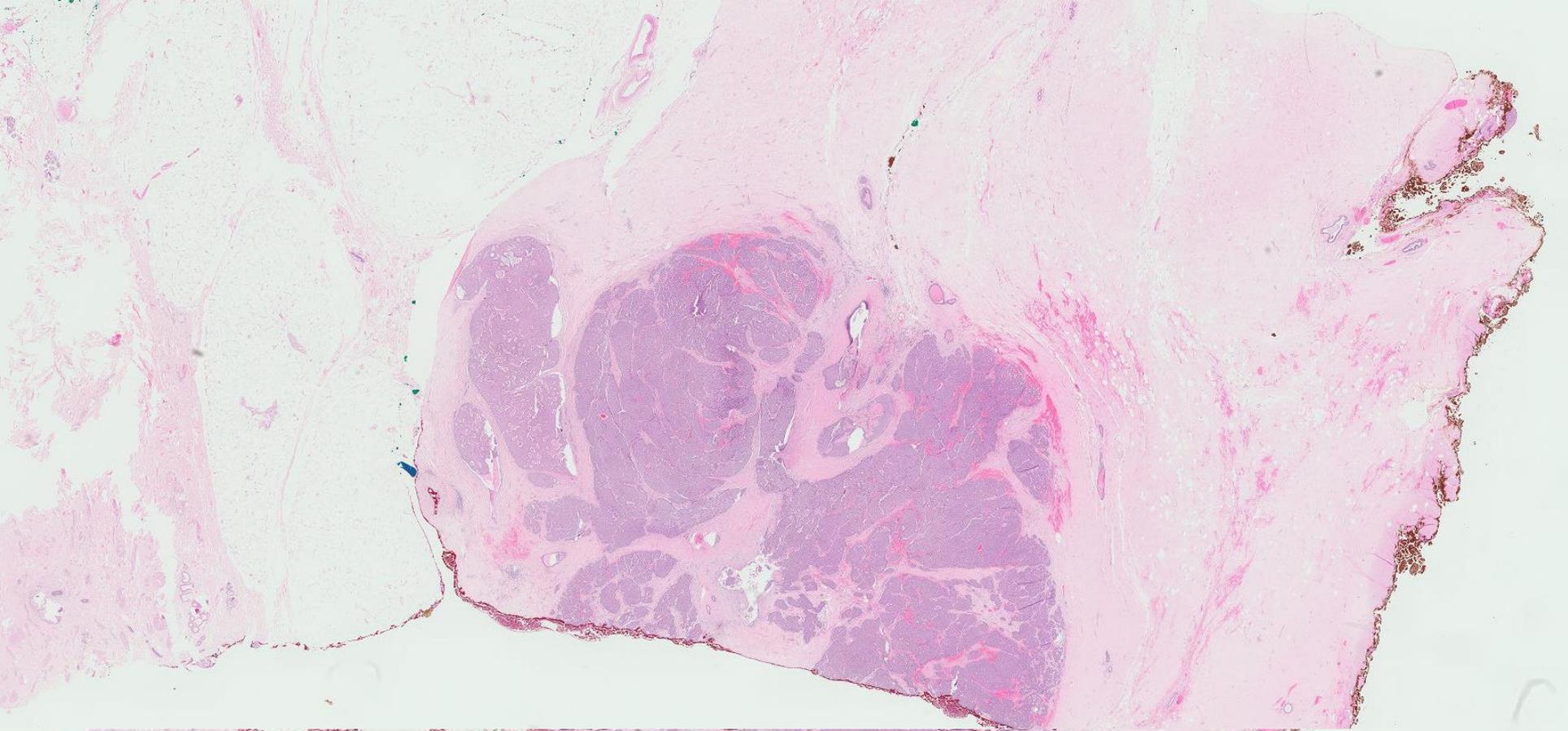

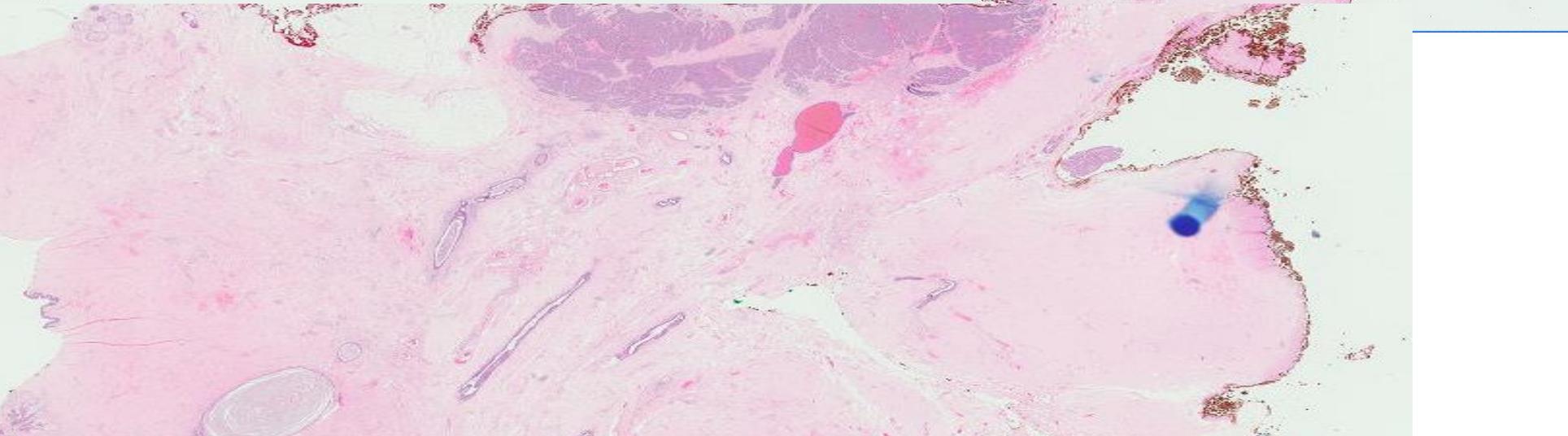

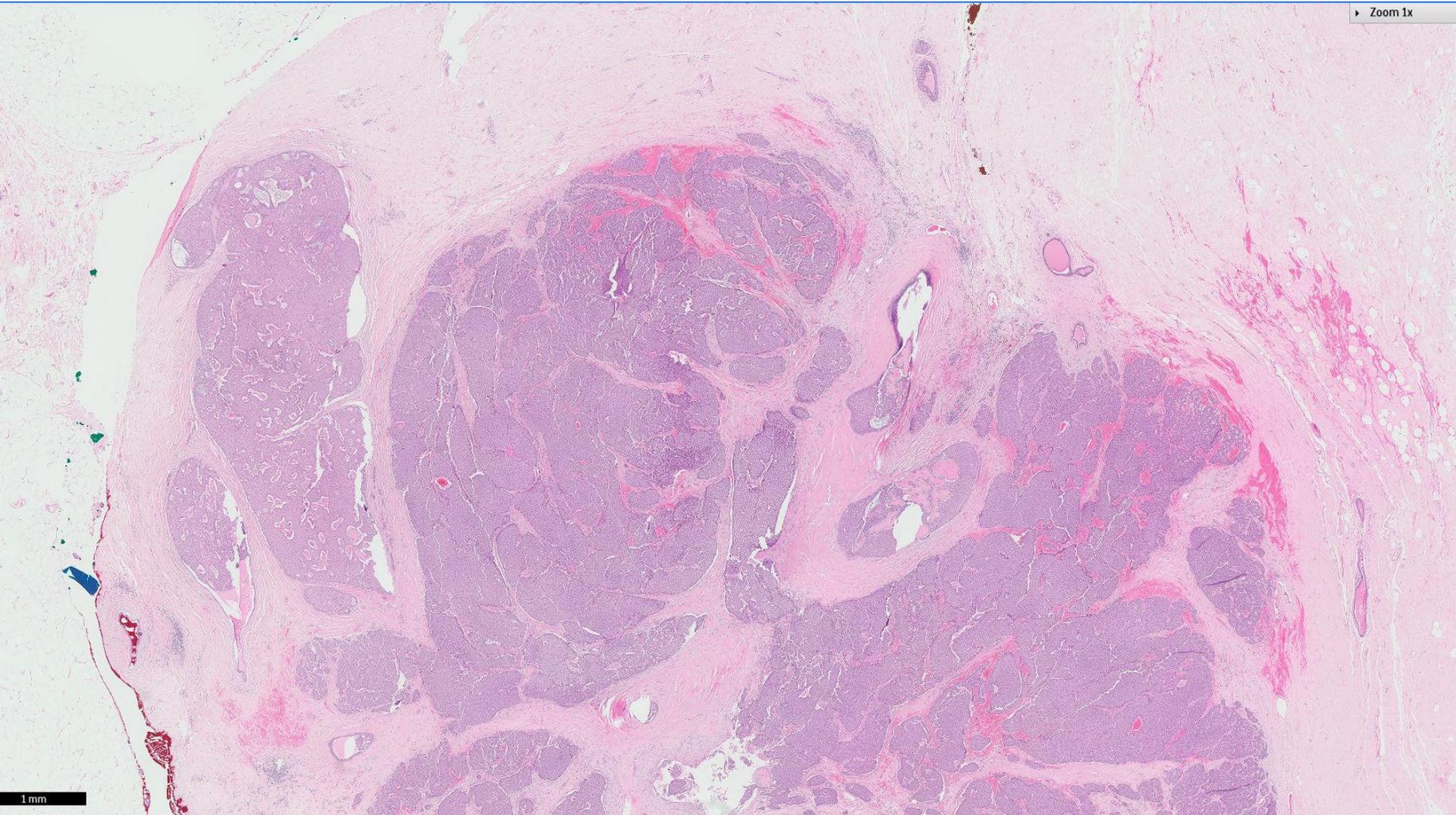

Zoom 5x

7.588 mm²



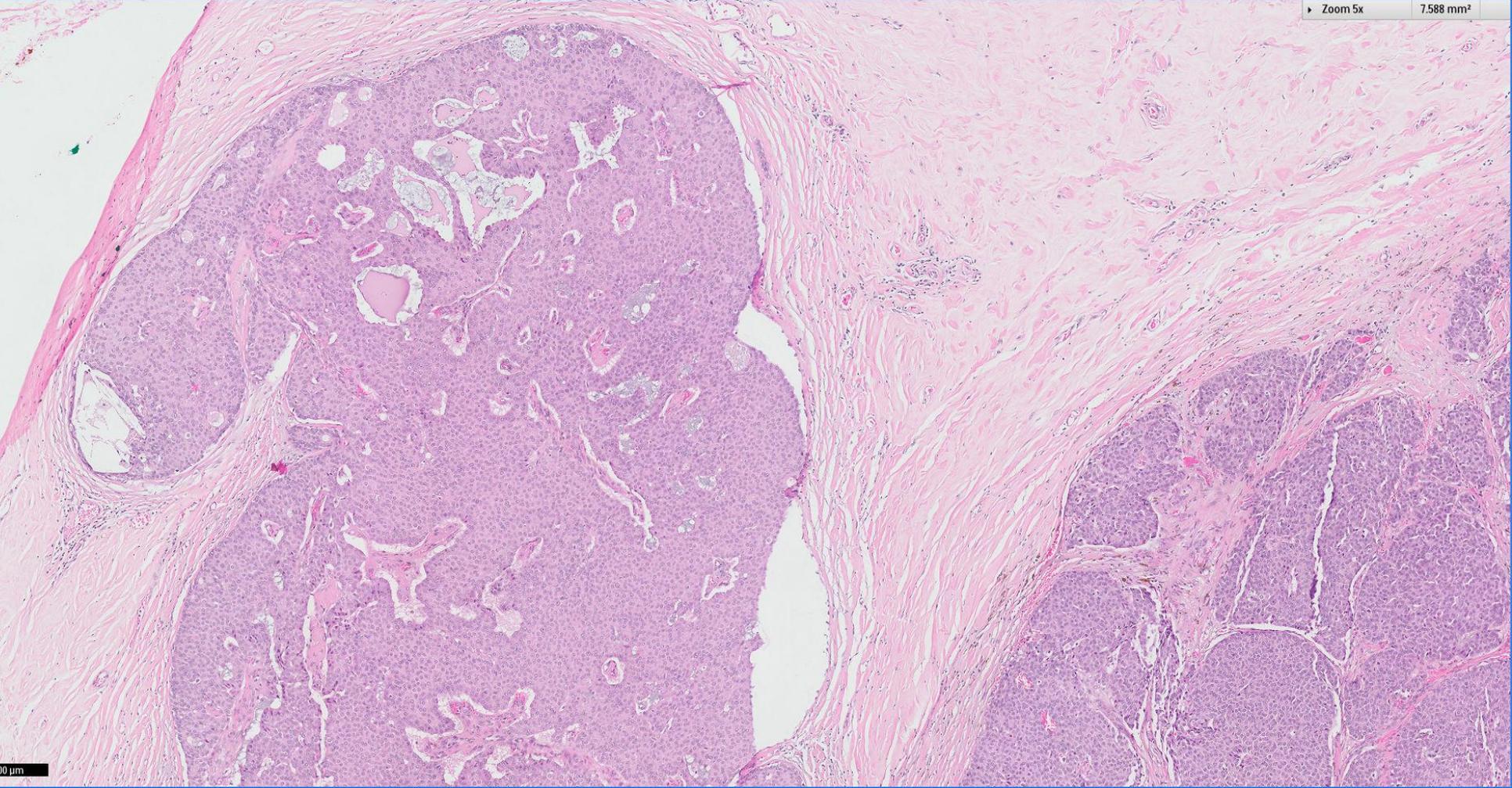

00 μm

Zoom 10x

1.897 mm²



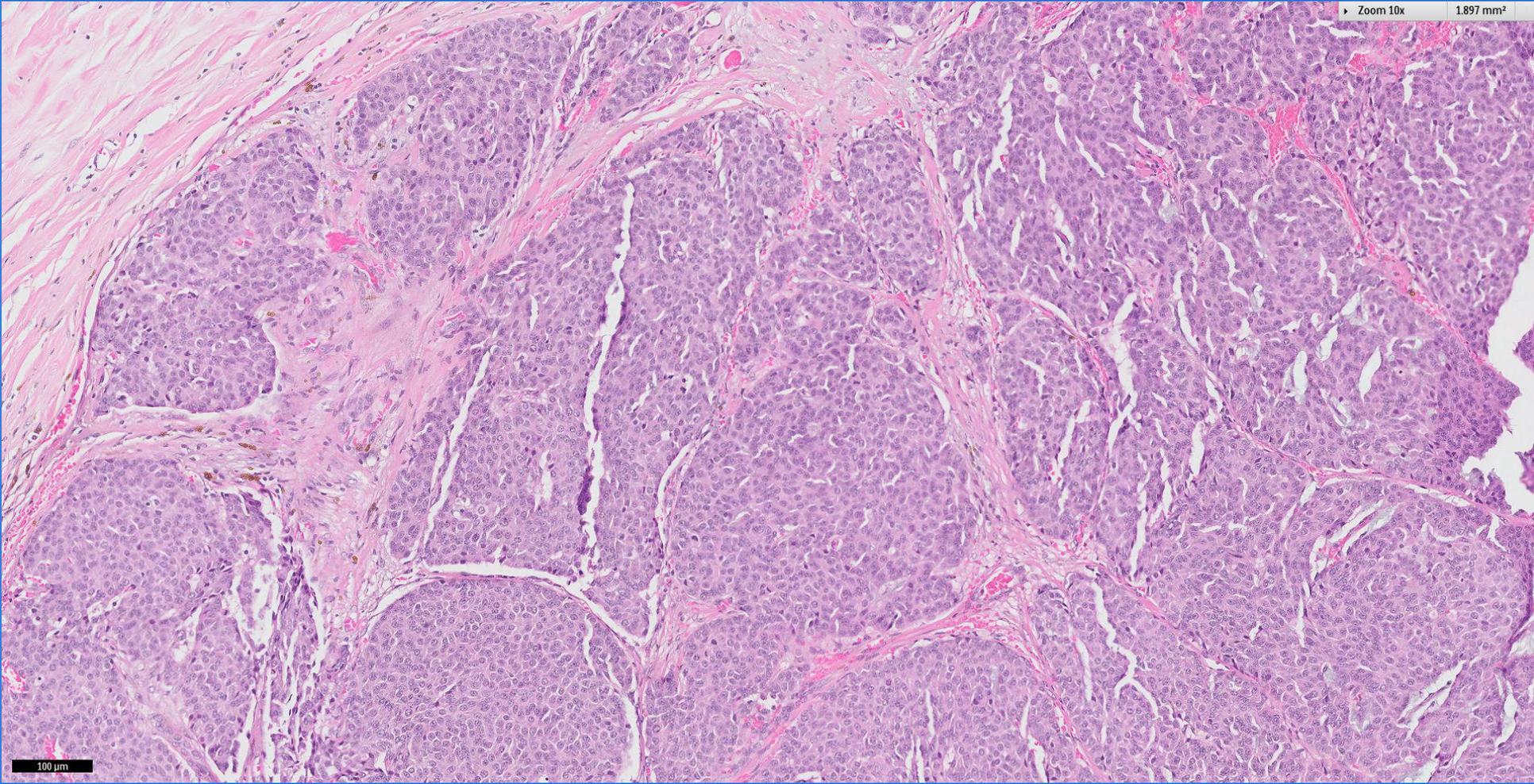

100 μm

Zoom 20x

0.474 mm²



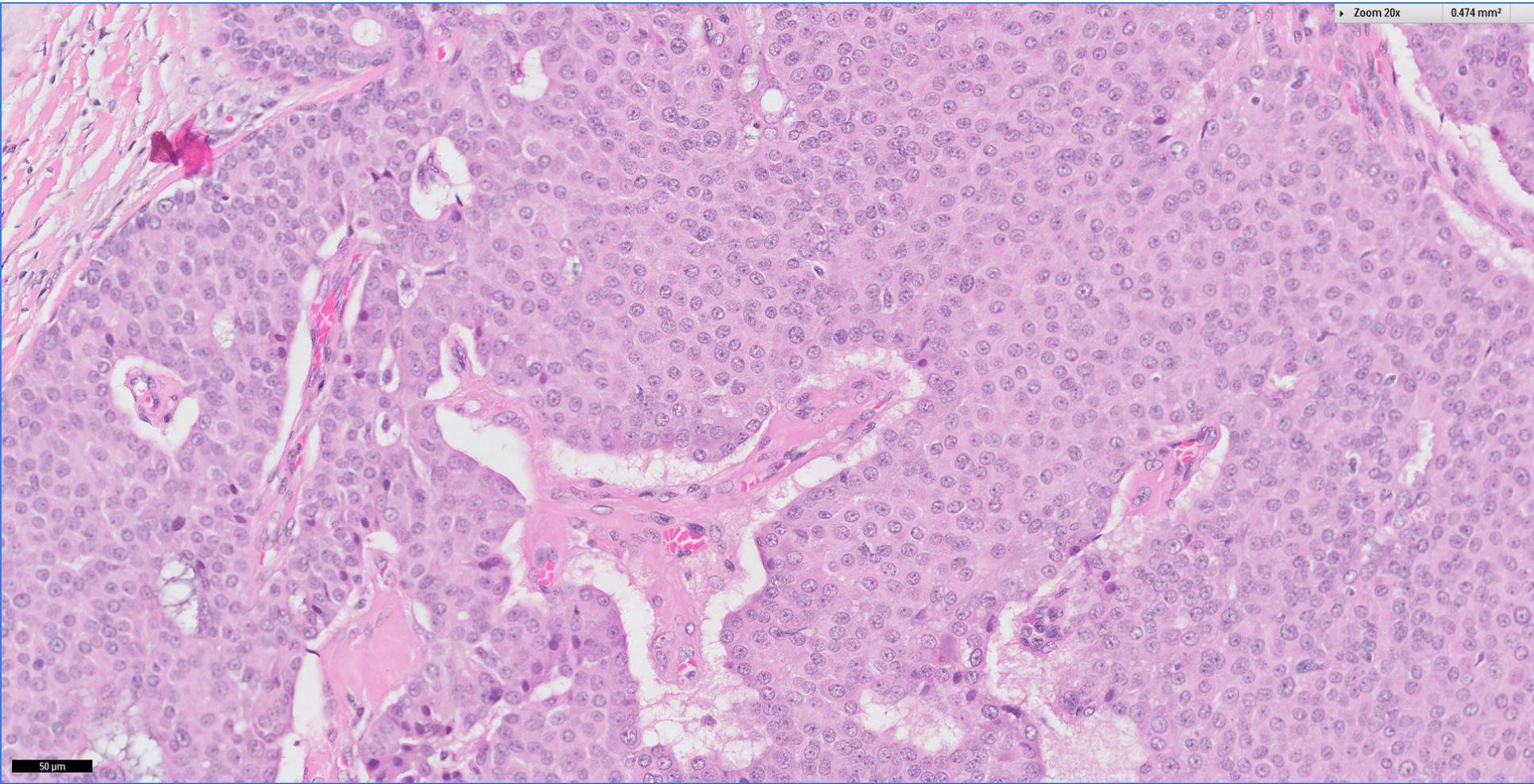

50 μm



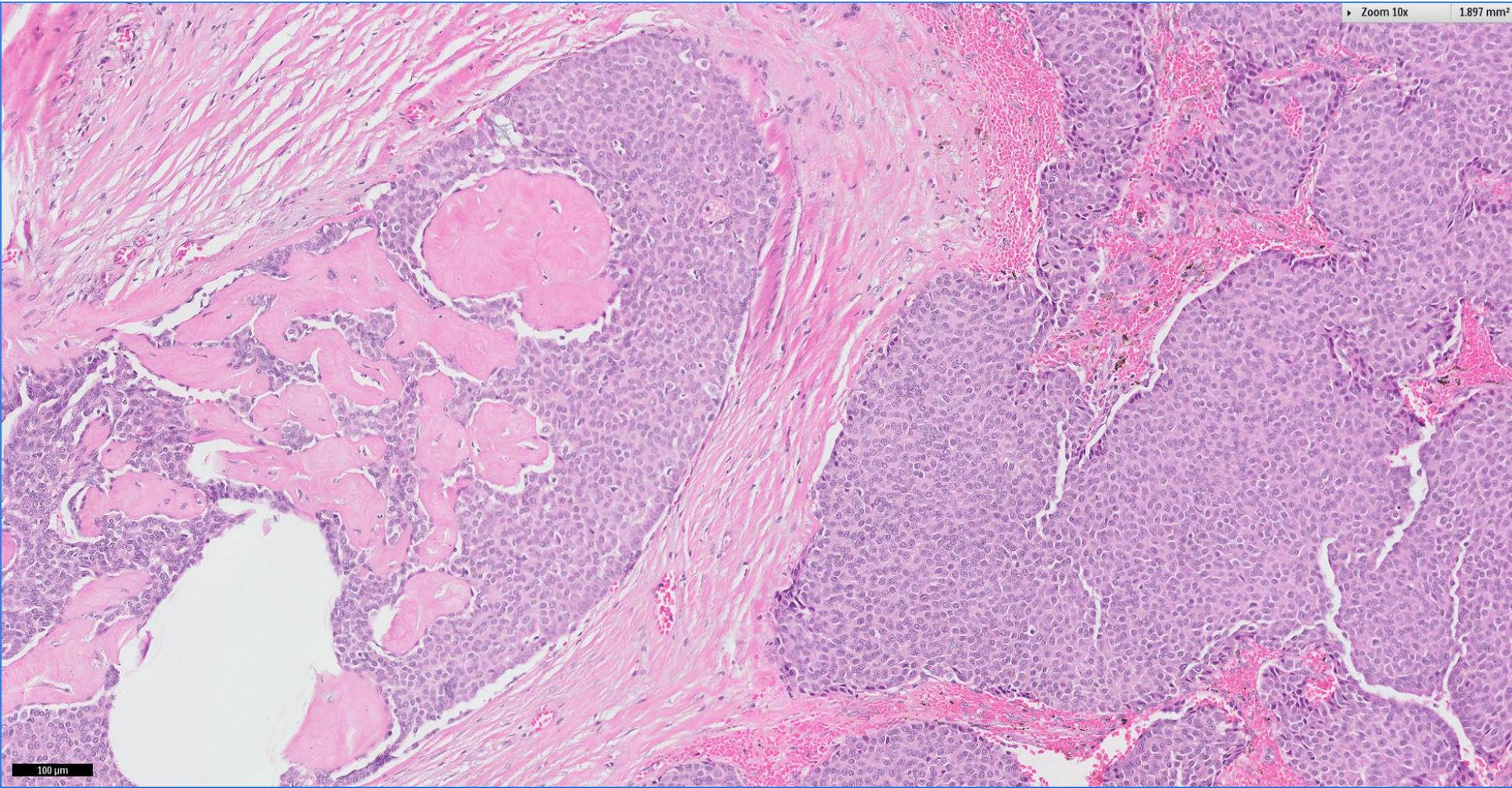

100 µm

Zoom 2x

30.351 mm²

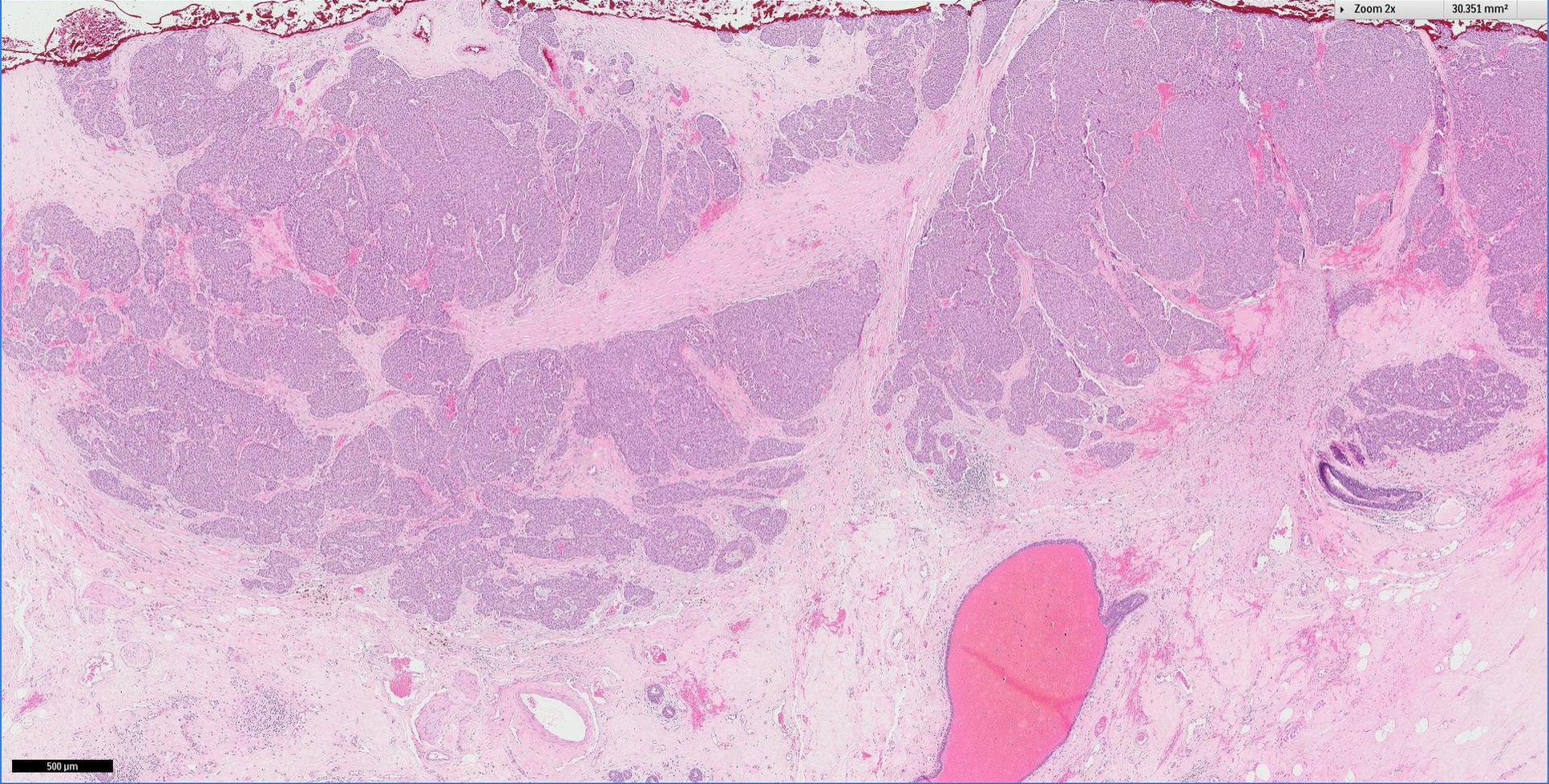

500 μ m



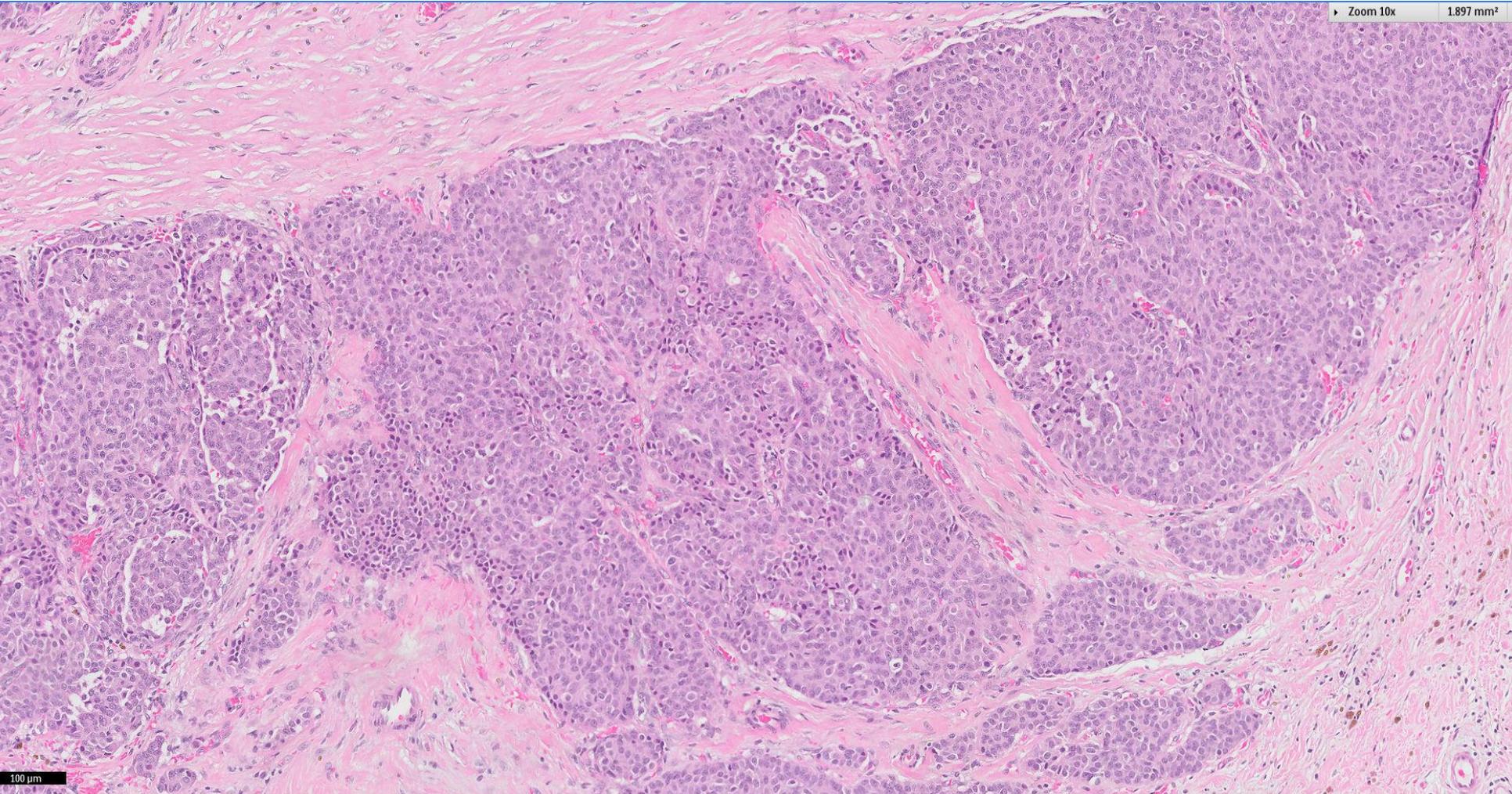

Zoom 40x

0.119 mm²

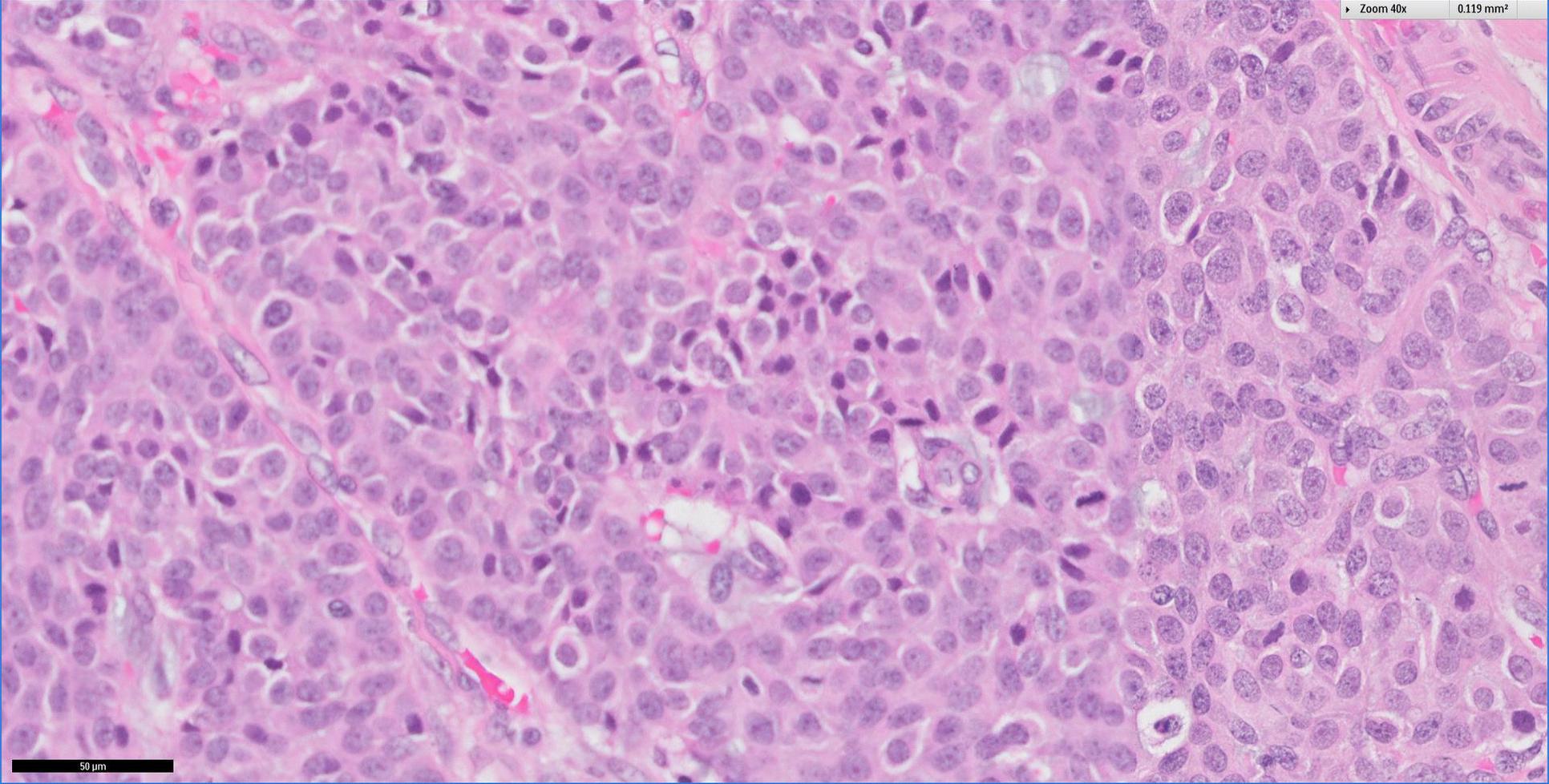

50 μm

ER

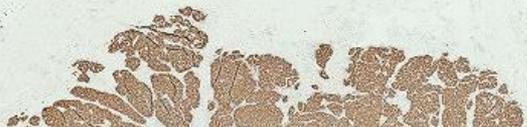

PR

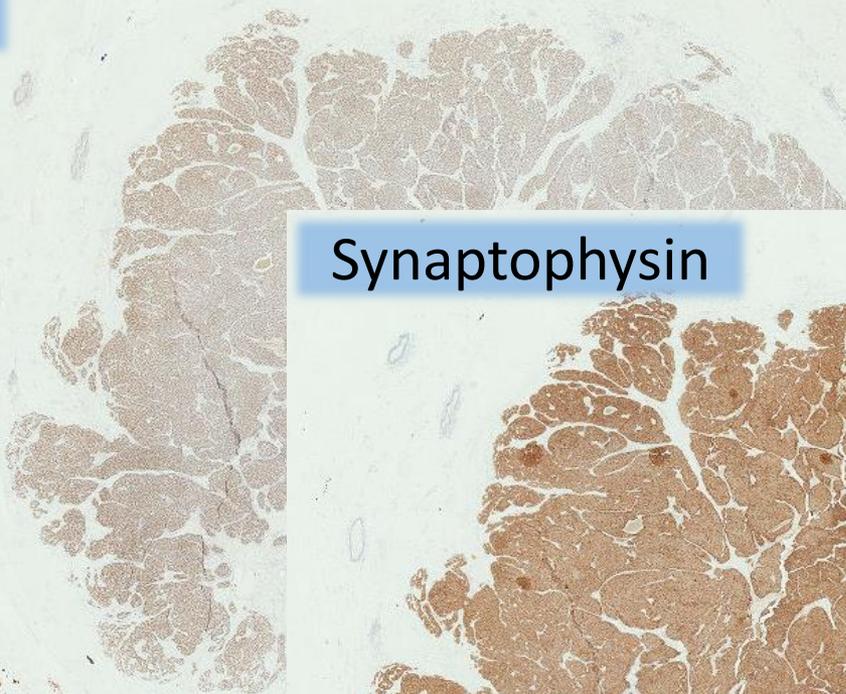

Synaptophysin

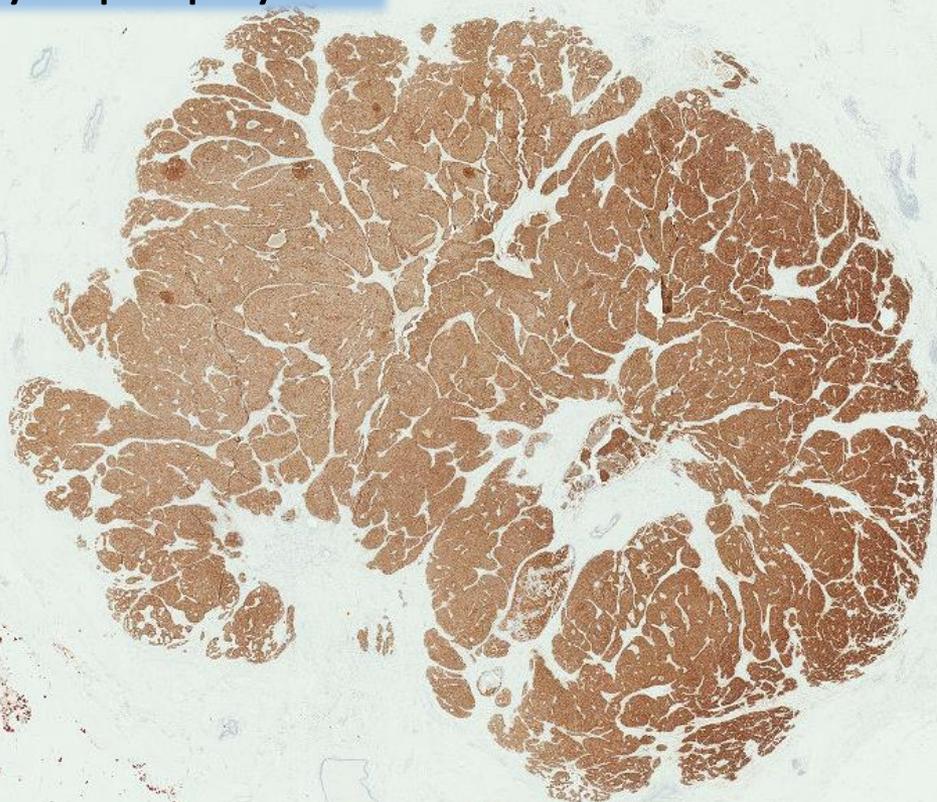

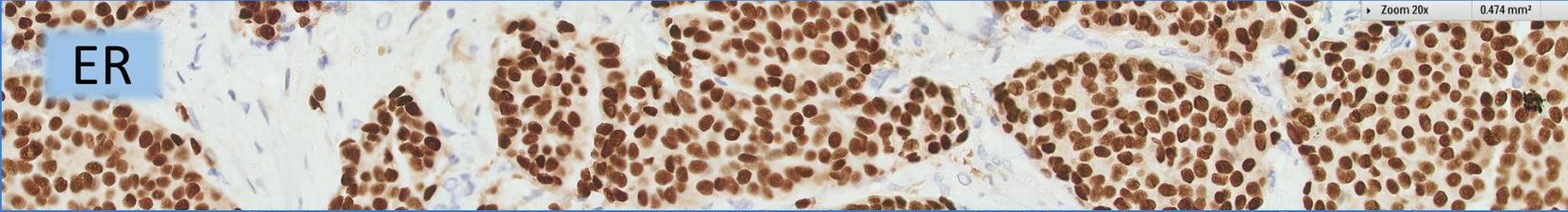

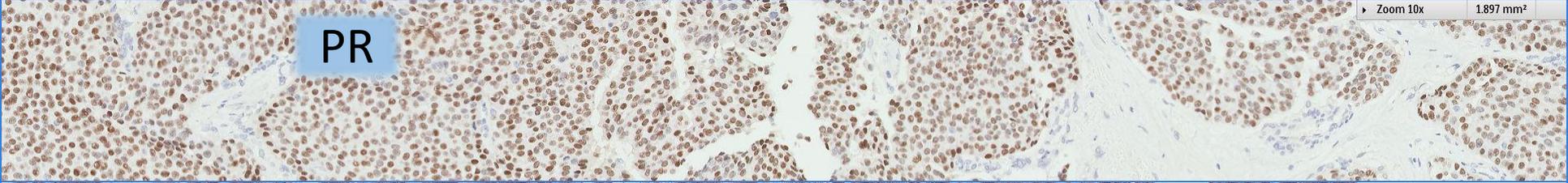

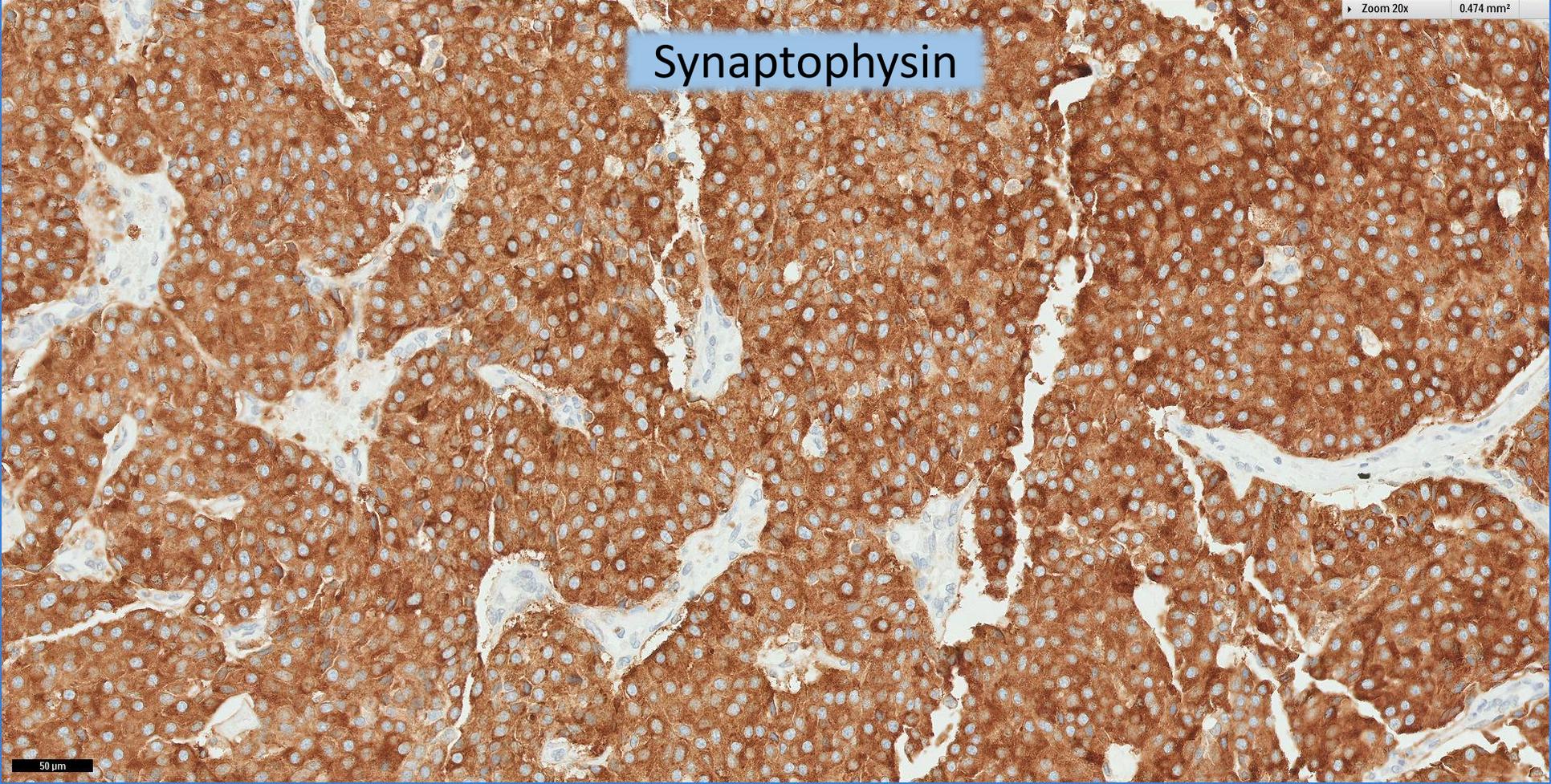

CK14/p63



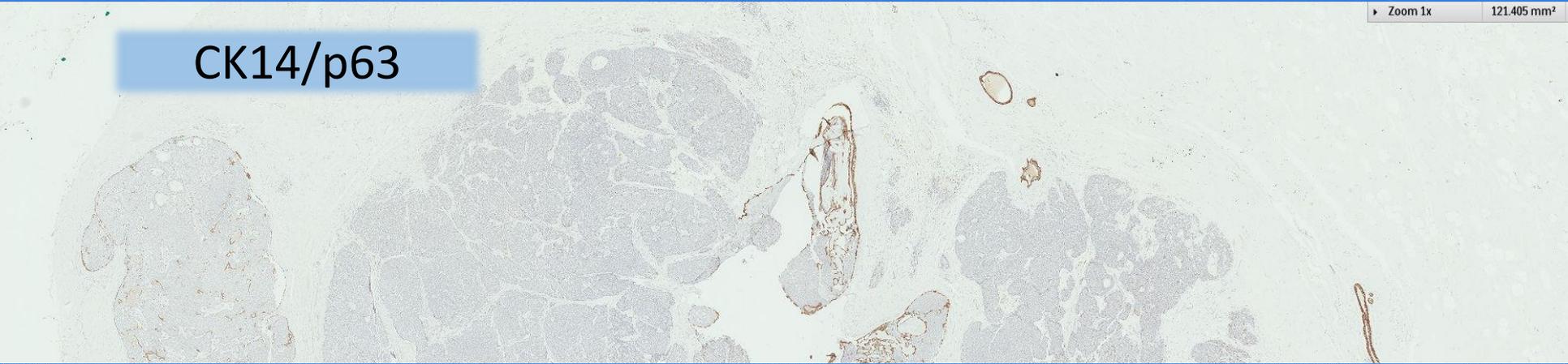

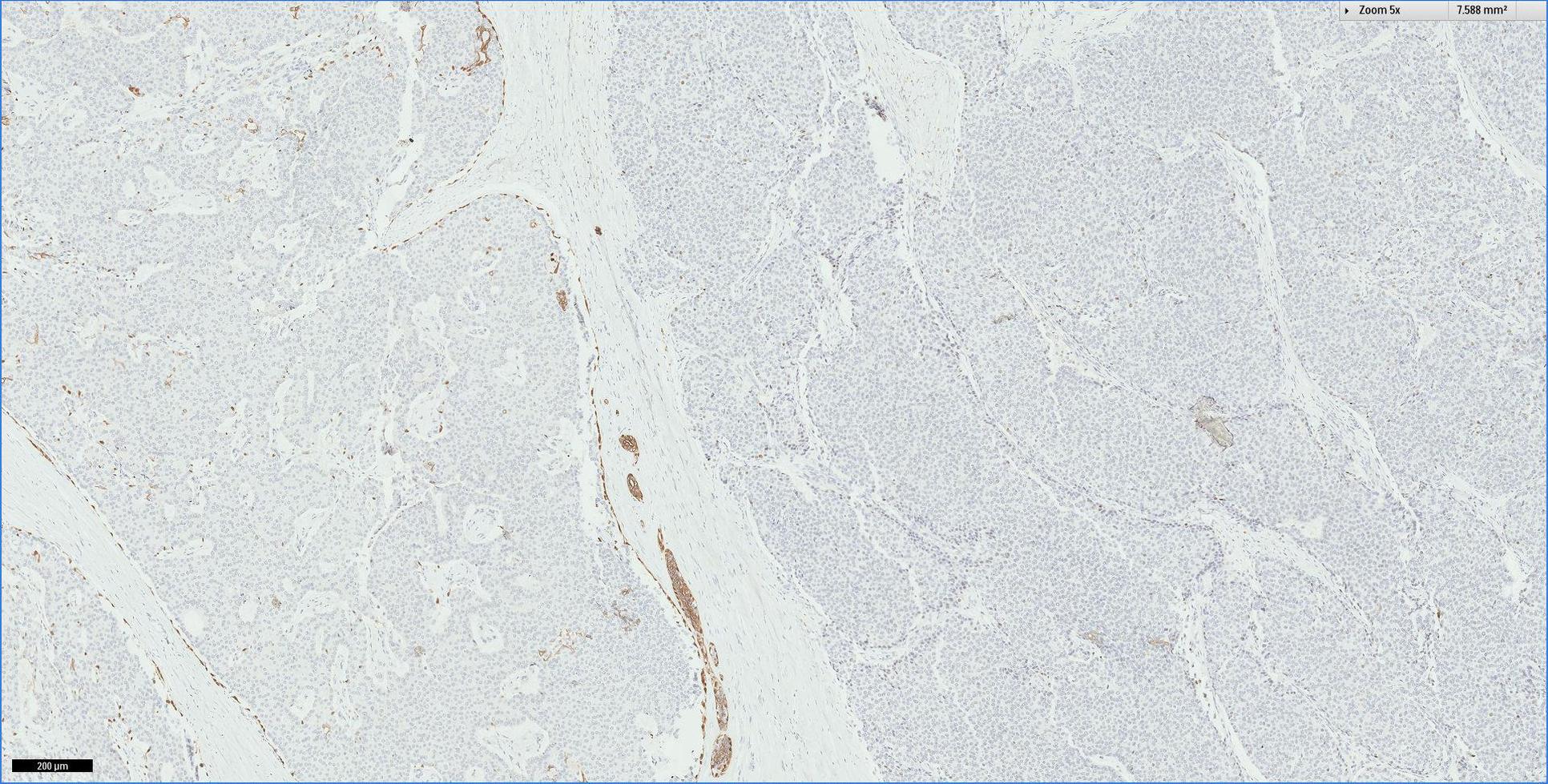

CK14/p63



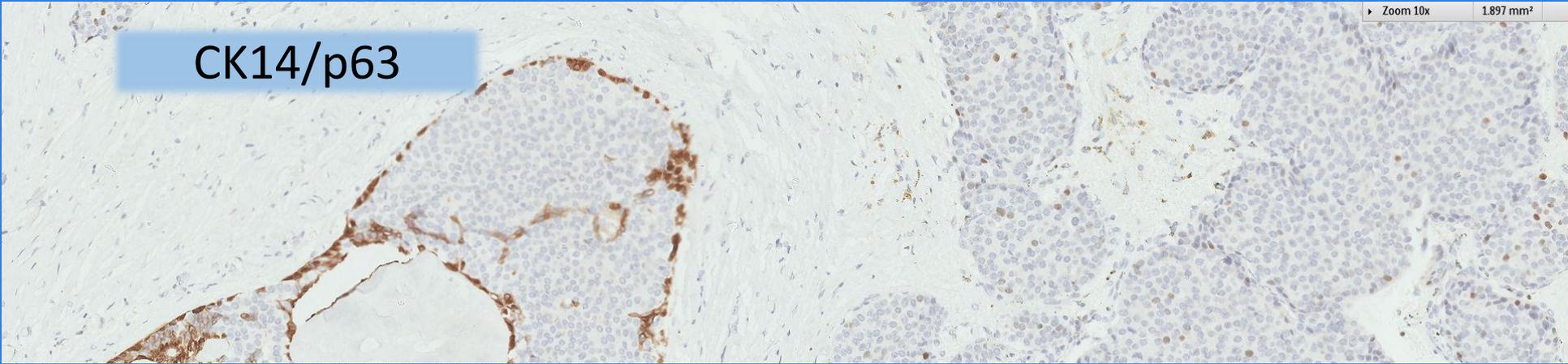

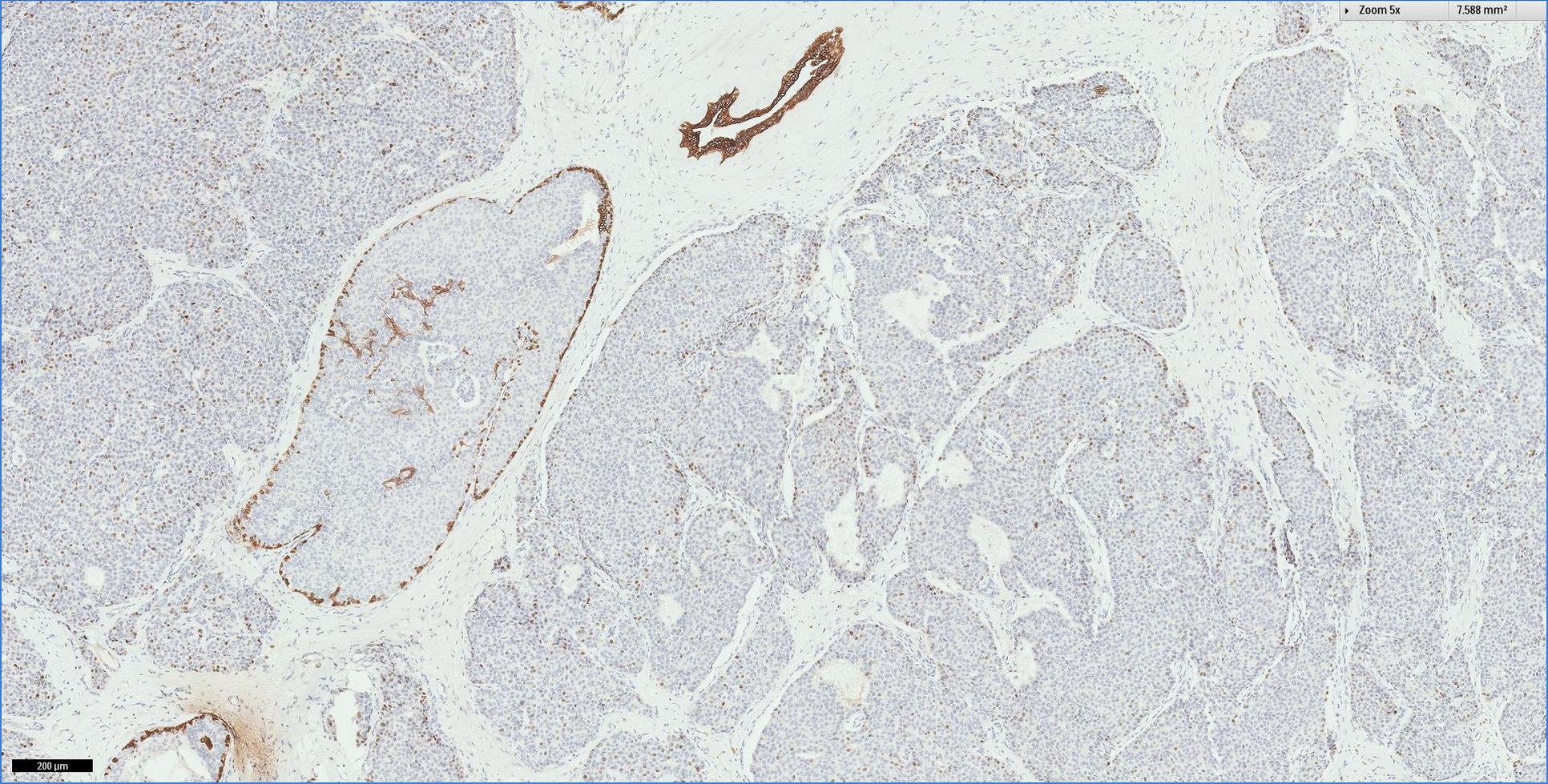

Diagnosis

Right breast central wide excision ~

Invasive solid-papillary carcinoma with neuroendocrine differentiation, 15mm, grade 2.
ER positive, PR positive, cerbB2 negative.



Singapore
General Hospital

SingHealth

Division of Pathology



SingHealth DukeNUS
ACADEMIC MEDICAL CENTRE

PATHOLOGY

IAP

International Academy of Pathology
Singapore Division



   Breast
Pathology
Course 2017

