

Case 23

54 year old Chinese woman.

Right breast mastectomy and sentinel lymph node biopsy.

Section from the right upper outer quadrant tumour, measuring 2.5cm in size.







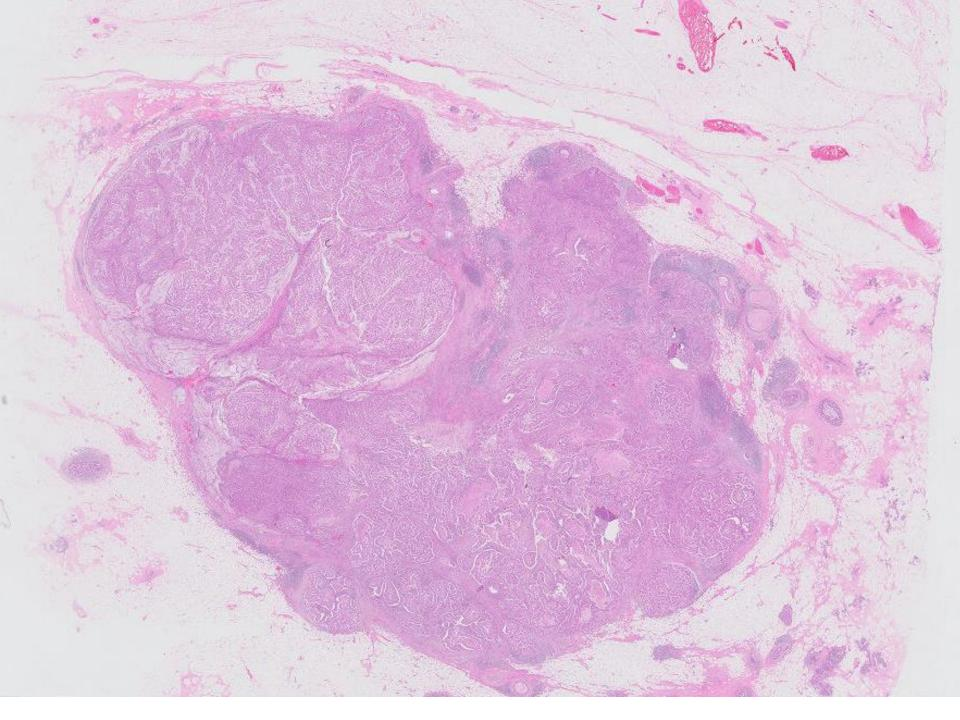

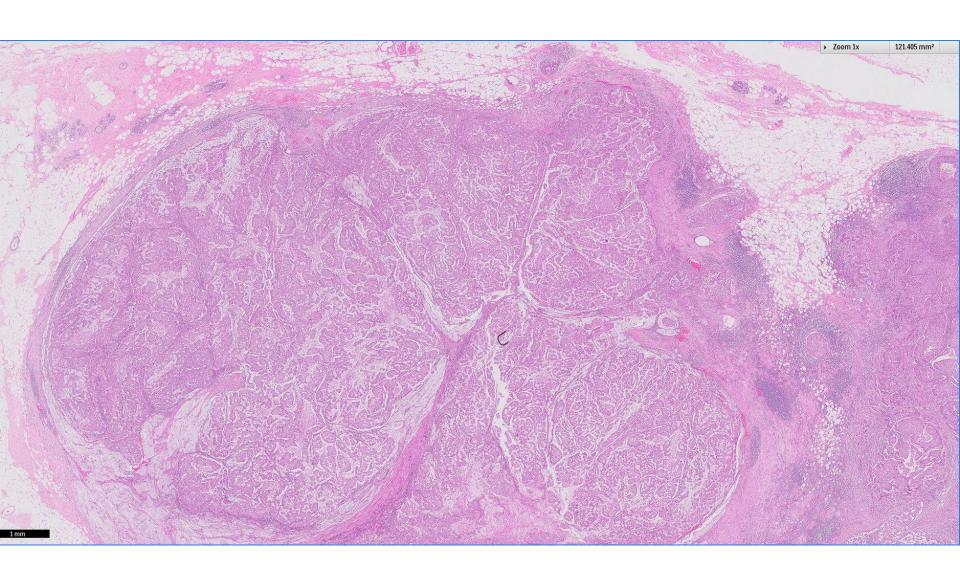

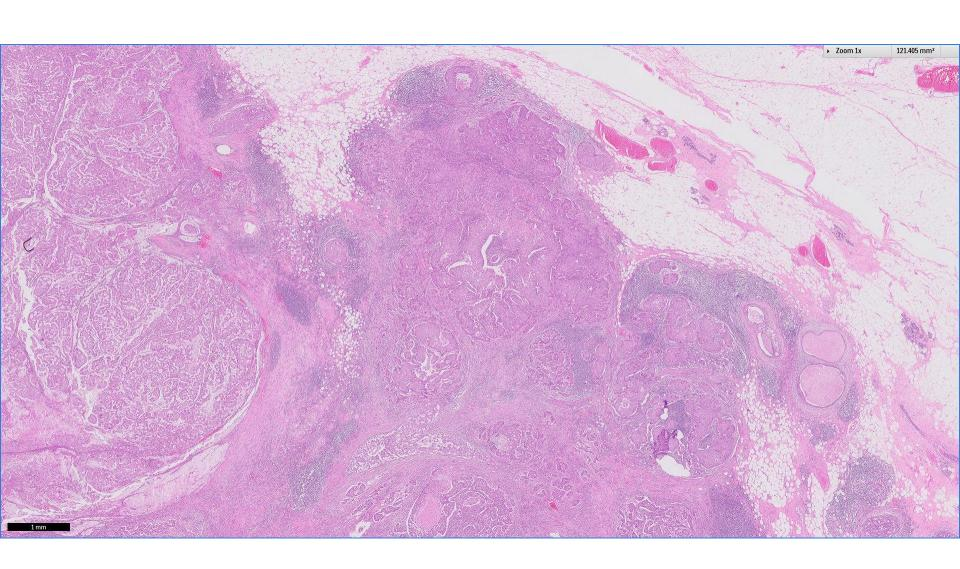

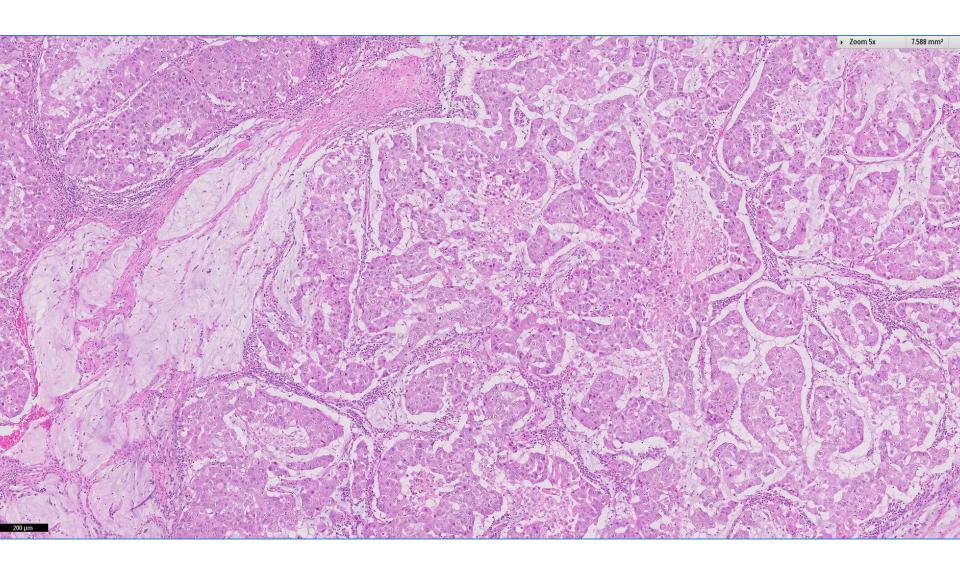

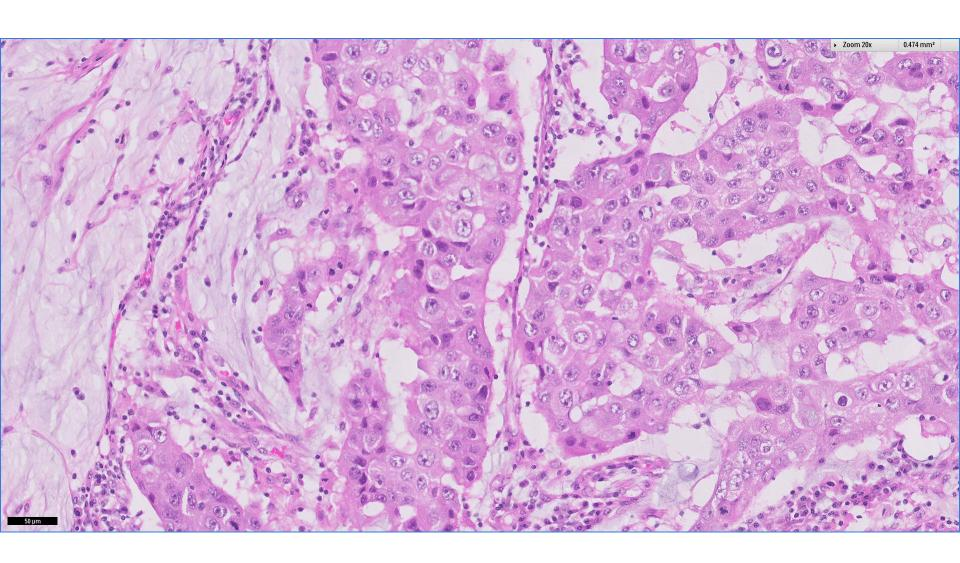

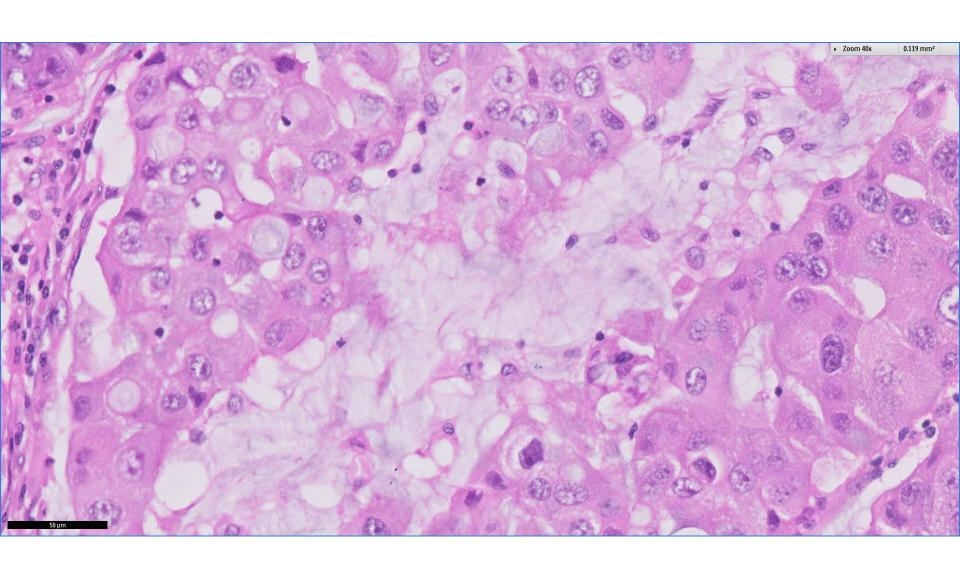

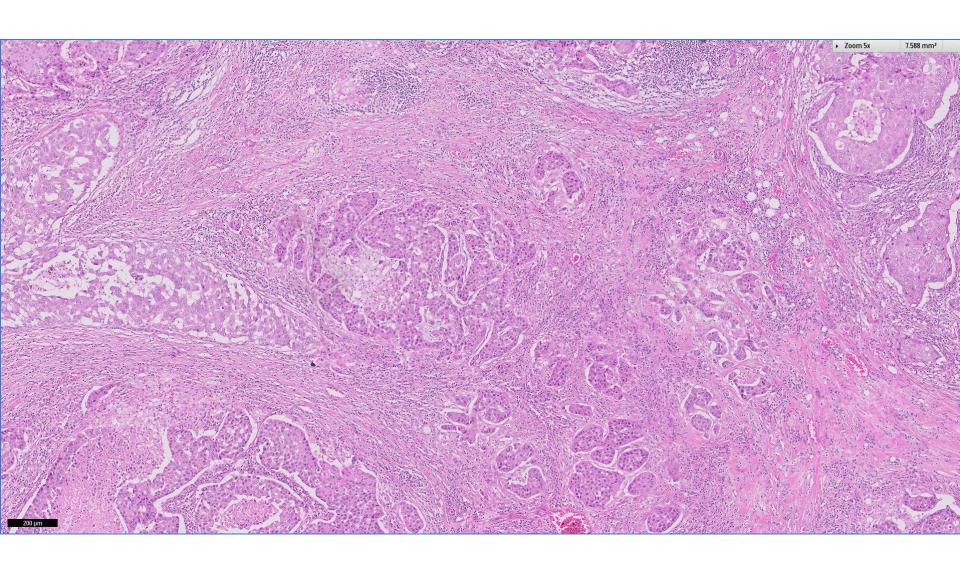

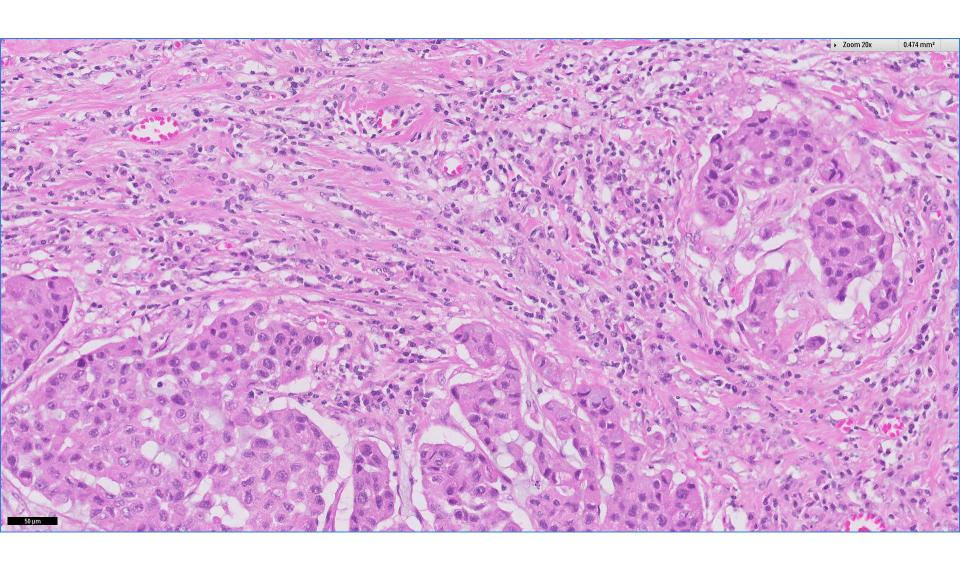

Diagnosis

Right breast, mastectomy ~

Infiltrative ductal carcinoma with apocrine and mucinous differentiation, grade 3.







