

Case 22

44 year old Chinese female.

Left breast mastectomy and axillary clearance.

A haemorrhagic solid and soft tumour measuring 4.7cm was found in the left breast.







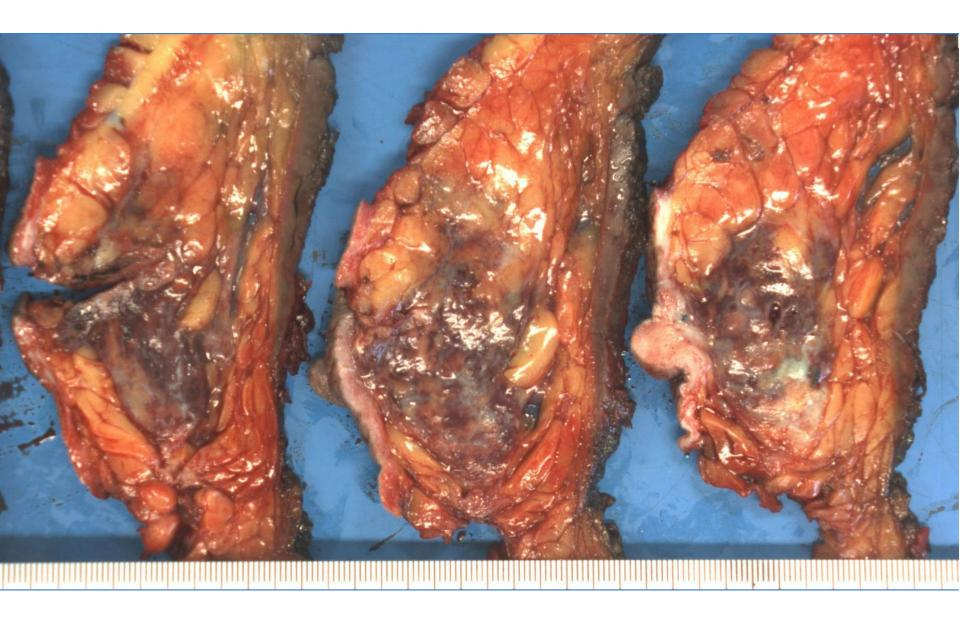

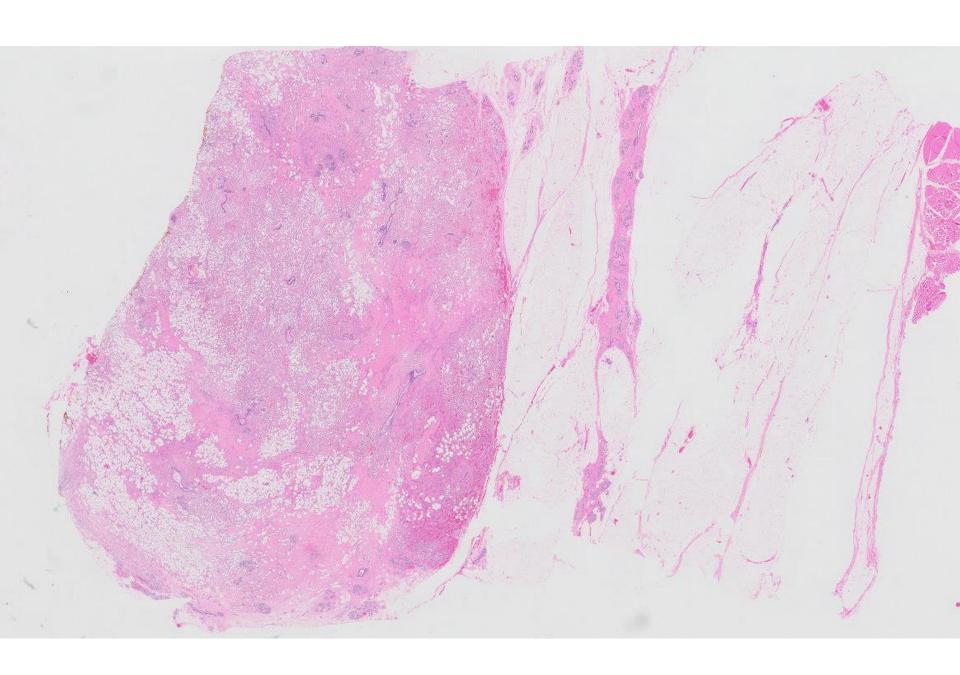

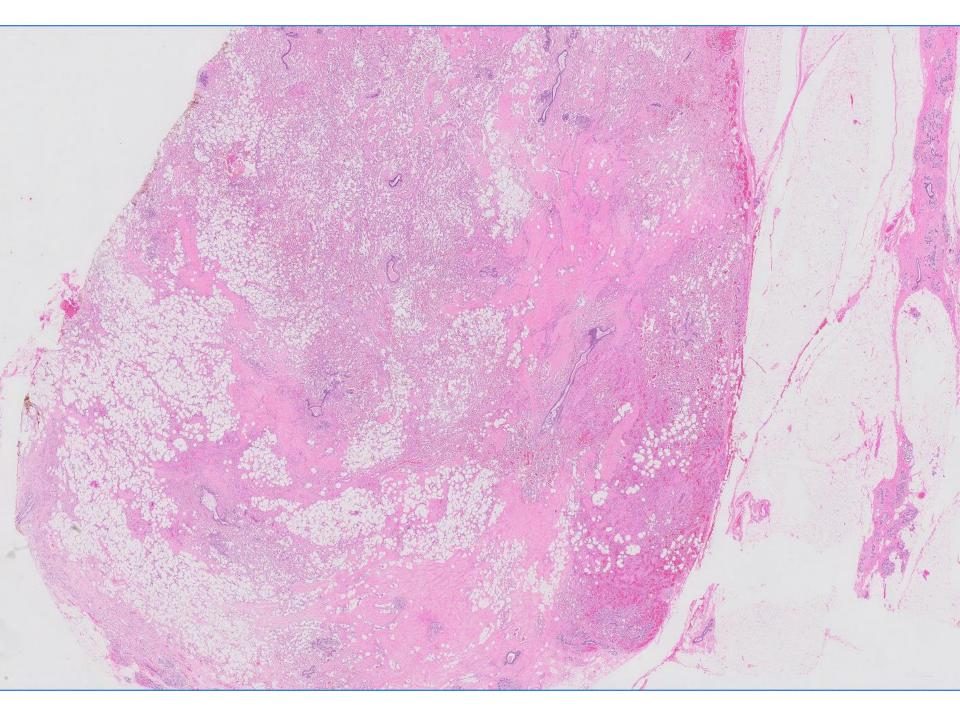

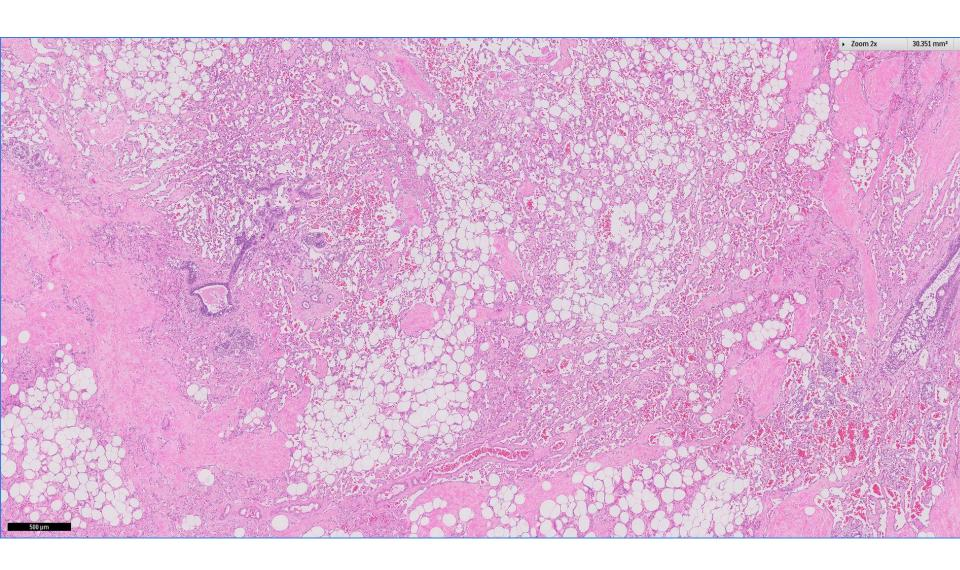

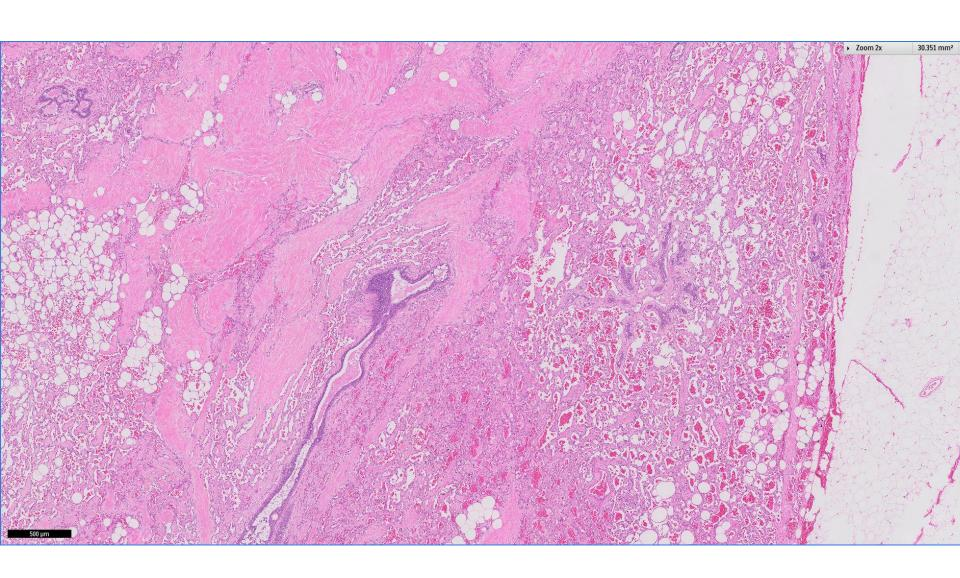

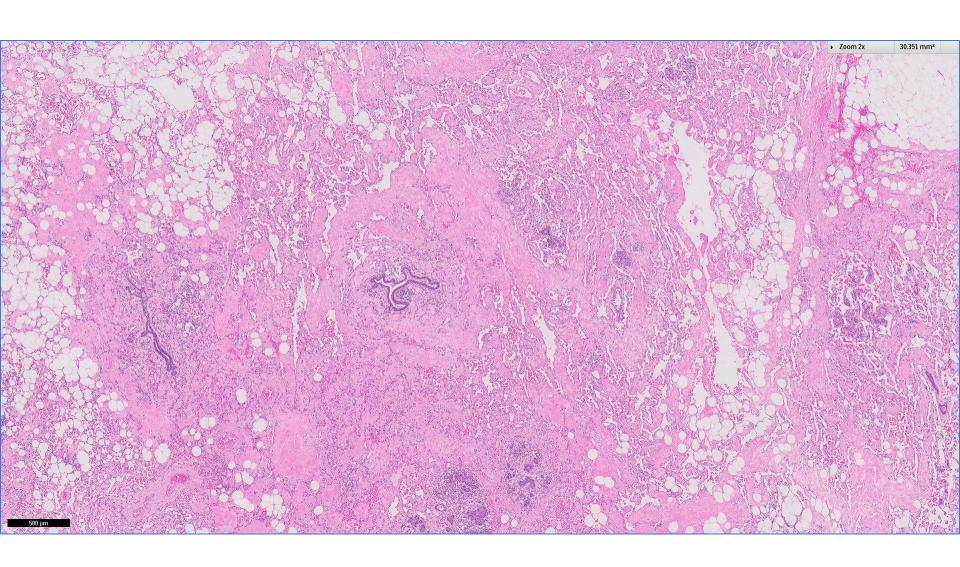

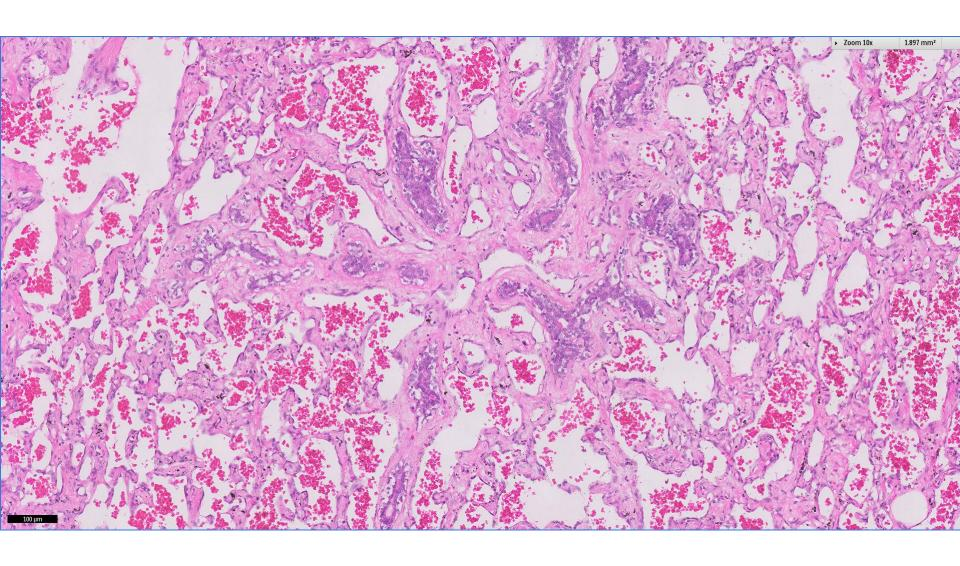

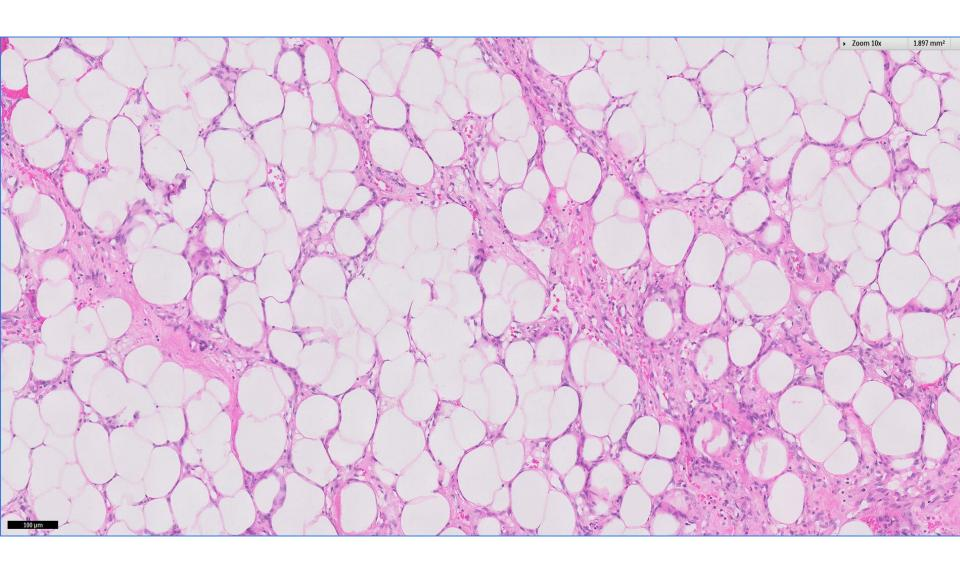

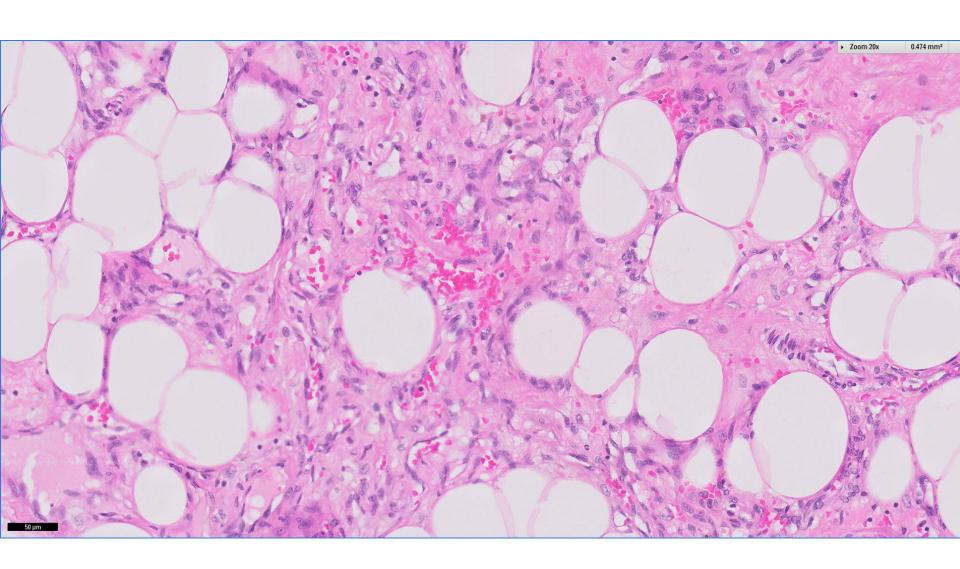

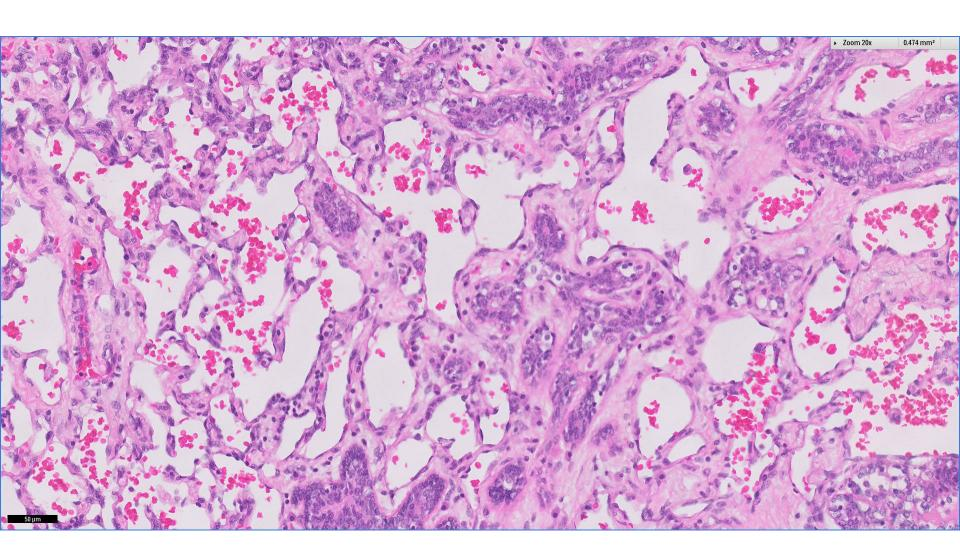

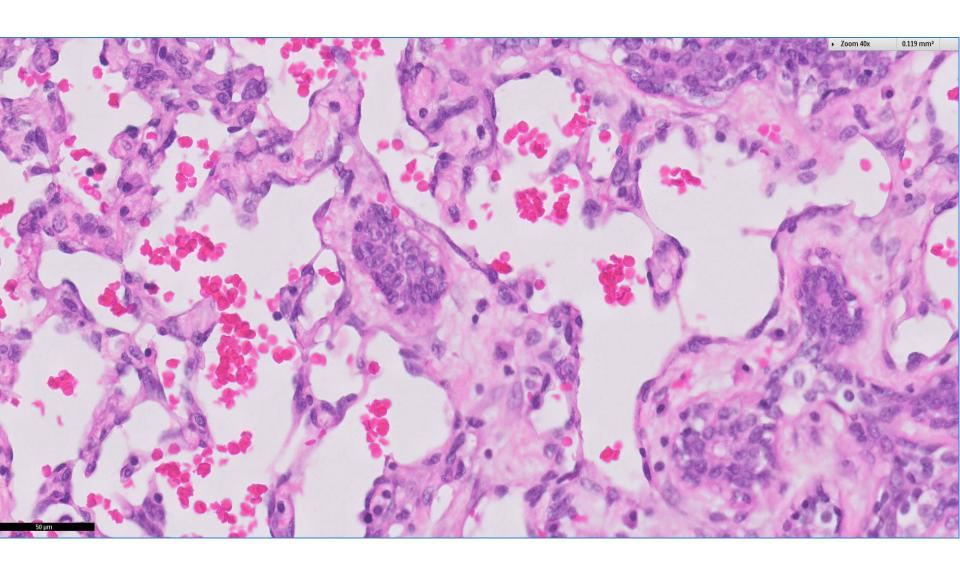

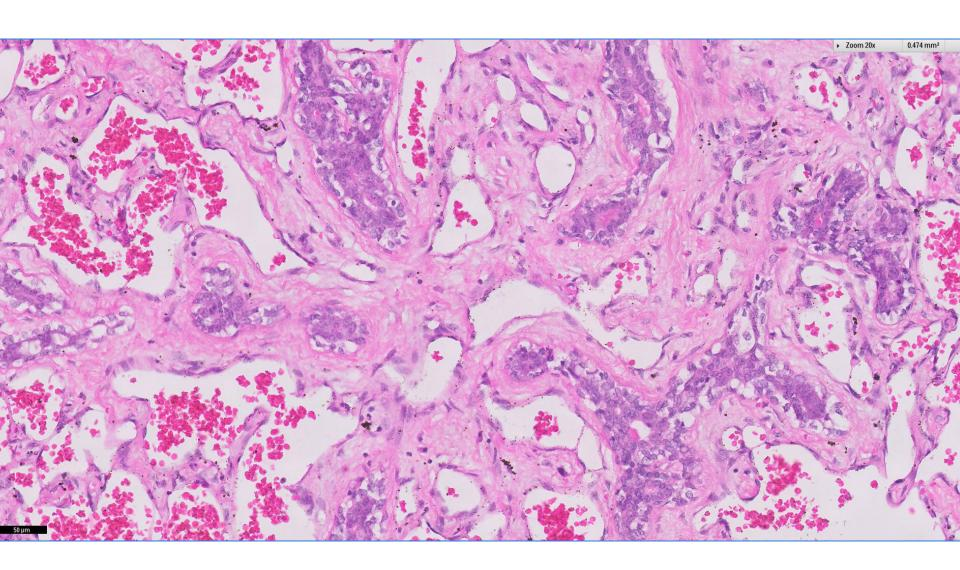

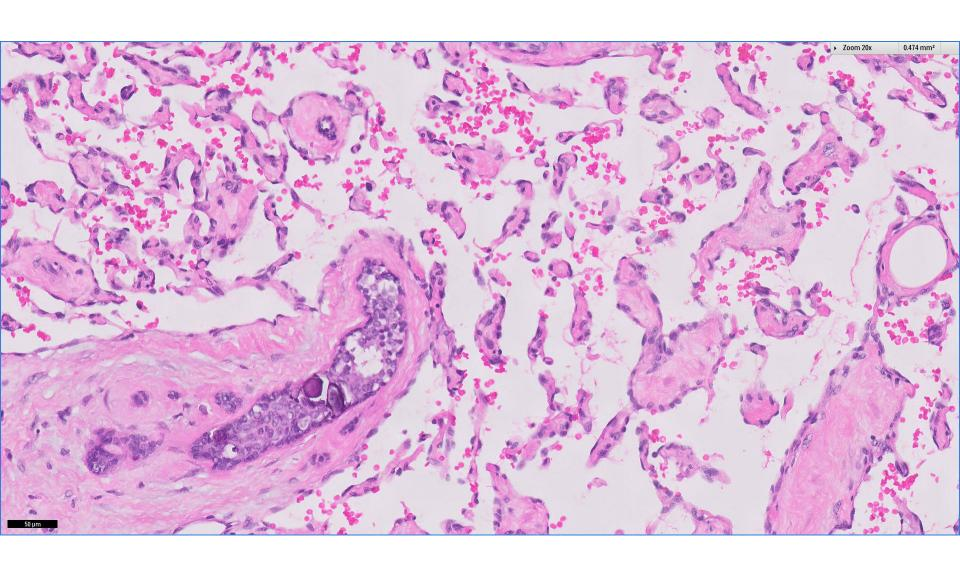

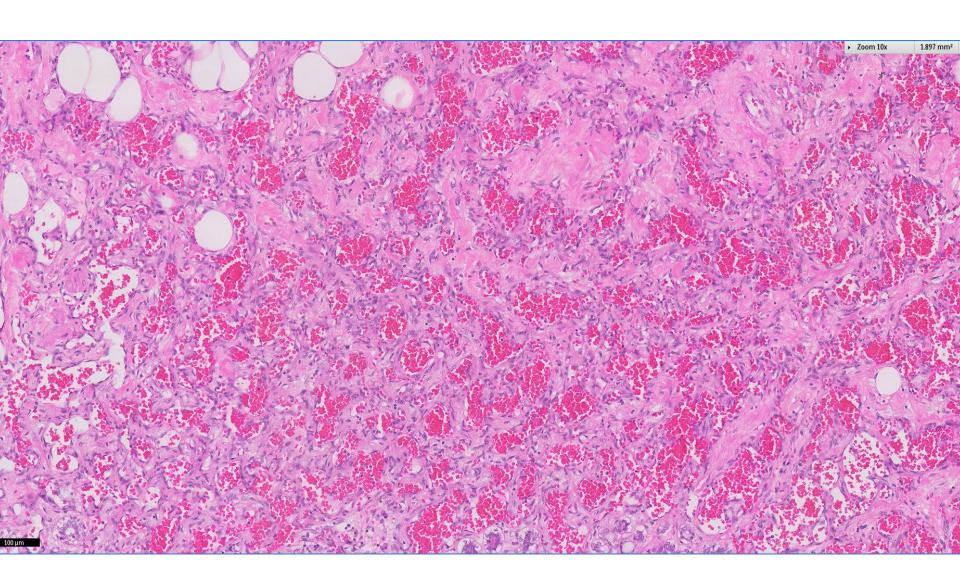

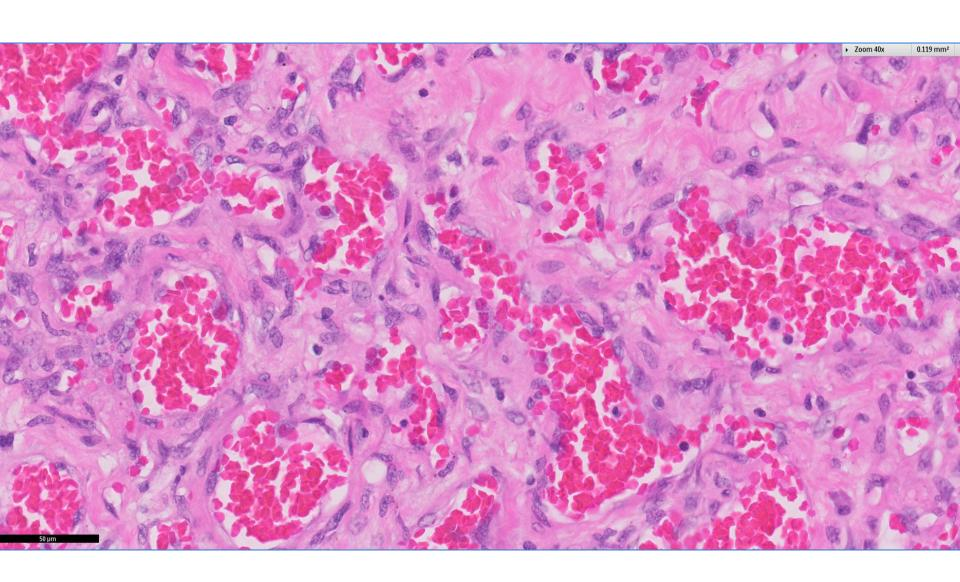

Diagnosis

Left breast, mastectomy and axillary clearance ~

Angiosarcoma, 4.7cm, well to intermediate differentiation.

Seven benign axillary lymph nodes.







Angiosarcoma

- Malignant vasoformative neoplasm that demonstrates endothelial differentiation.
- May be primary, arising de novo within breast parenchyma, or it may be secondary, developing in the skin, chest wall, or breast parenchyma after surgical and radiation treatment for breast cancer.
- Primary angiosarcoma is the second-commonest sarcoma of the breast after malignant phyllodes tumour, accounting for 0.05 % of all primary breast malignancies.
- A history of prior radiation therapy is present in patients with secondary angiosarcoma.







