Case 17

81 year old woman with a left breast lump.

Section from the mastectomy.





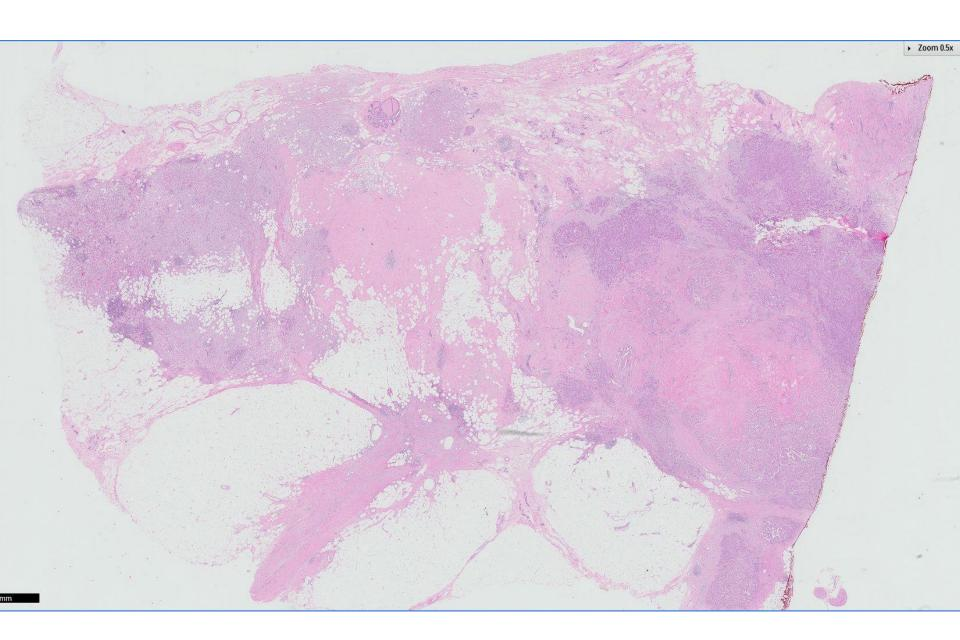

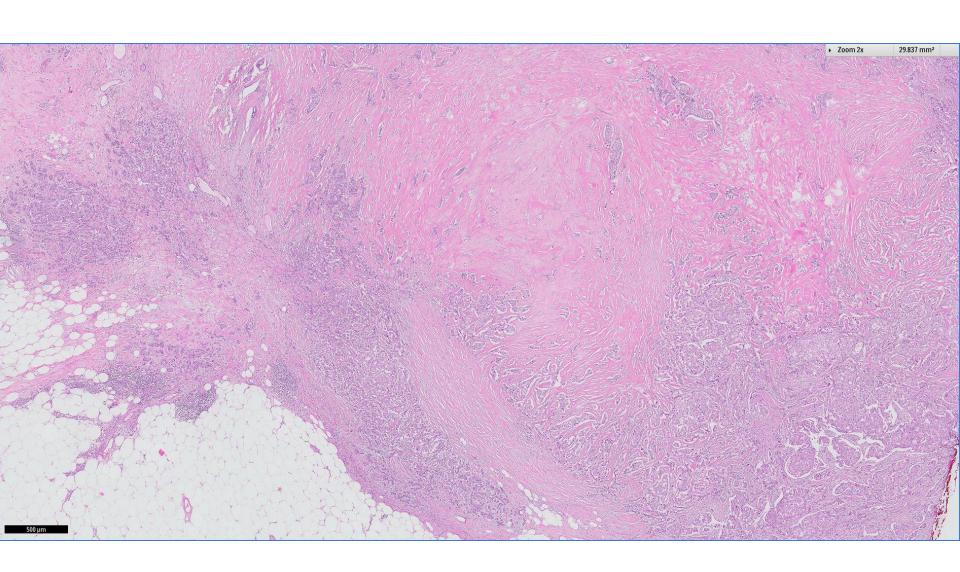

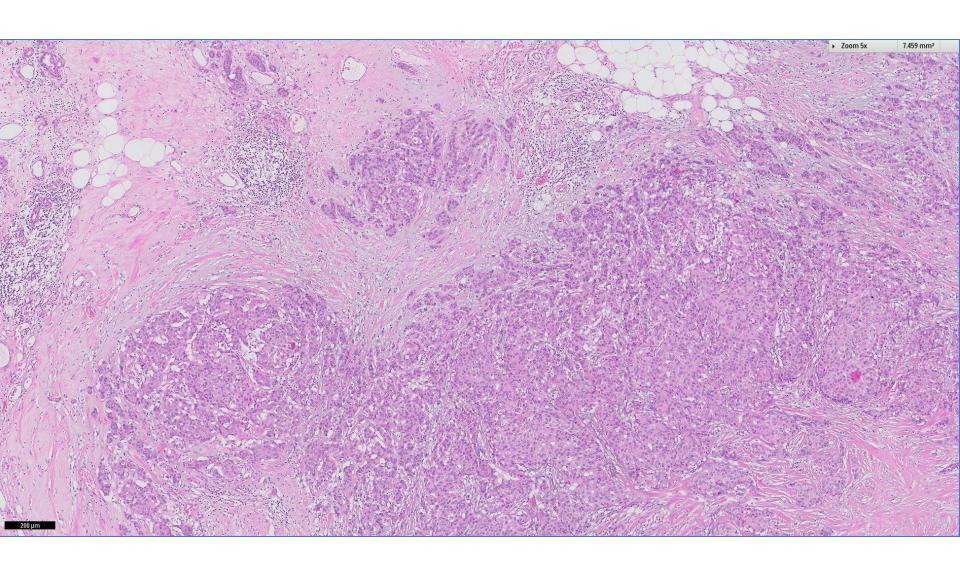

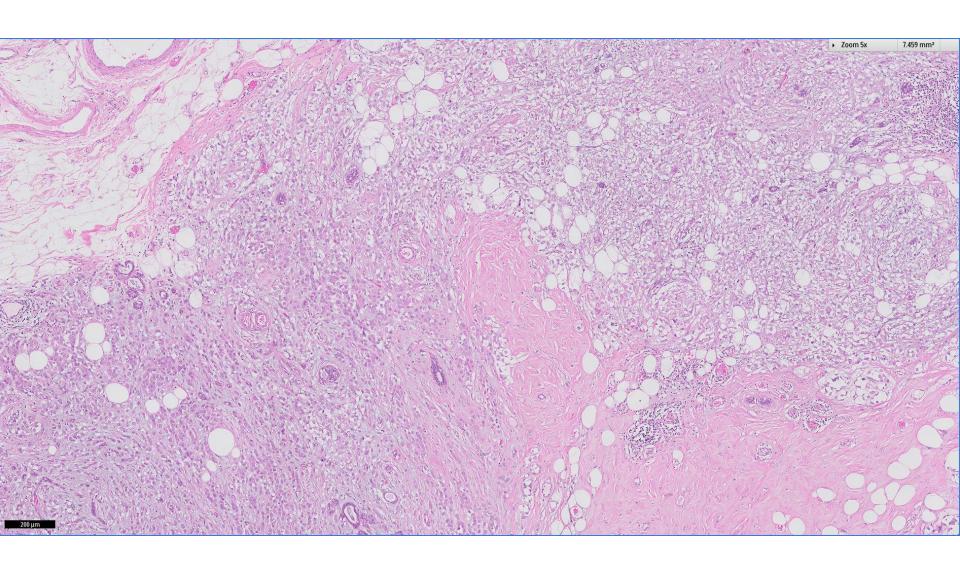

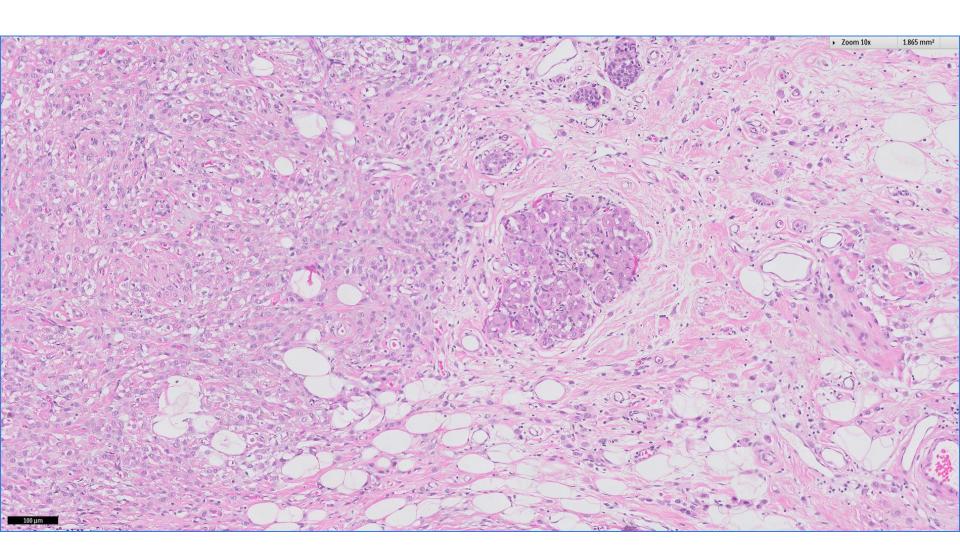



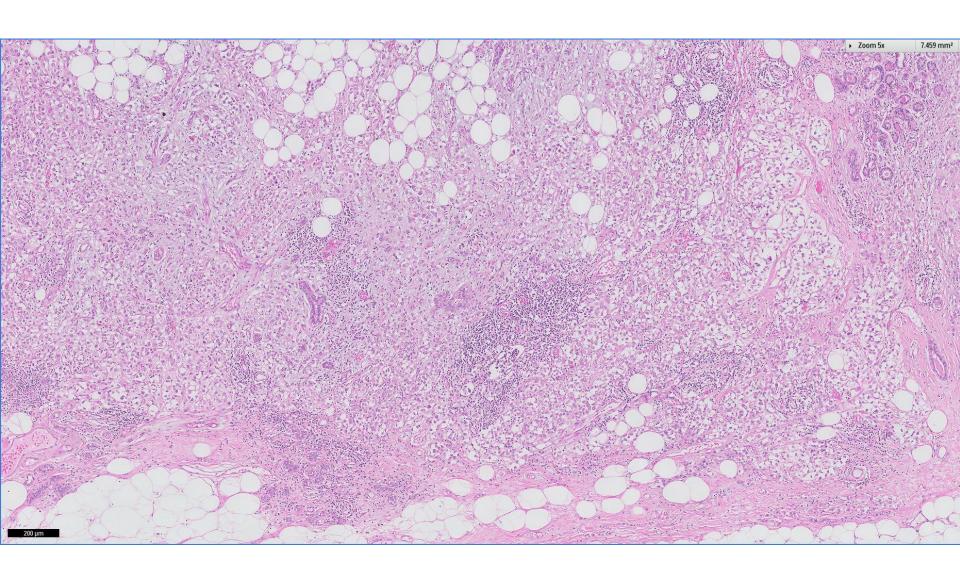

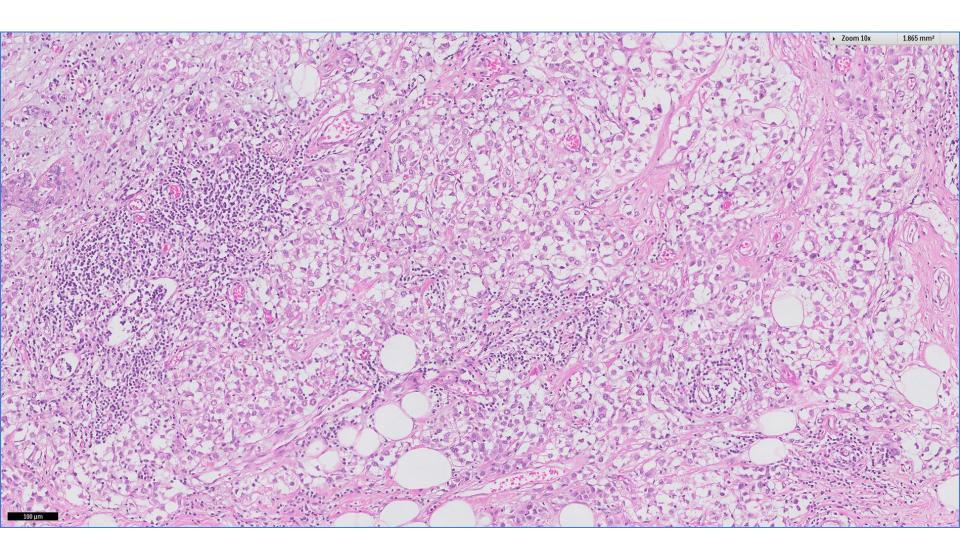

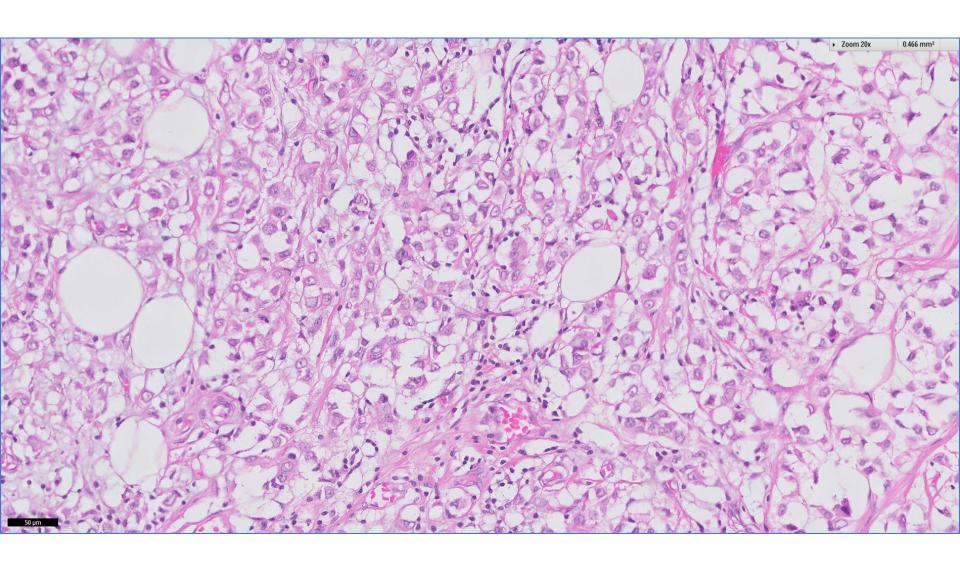

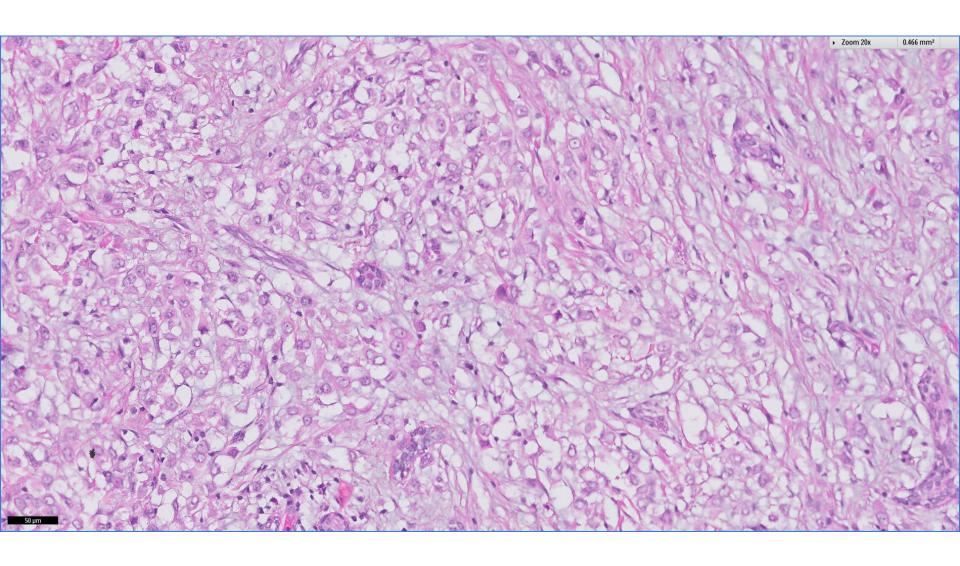

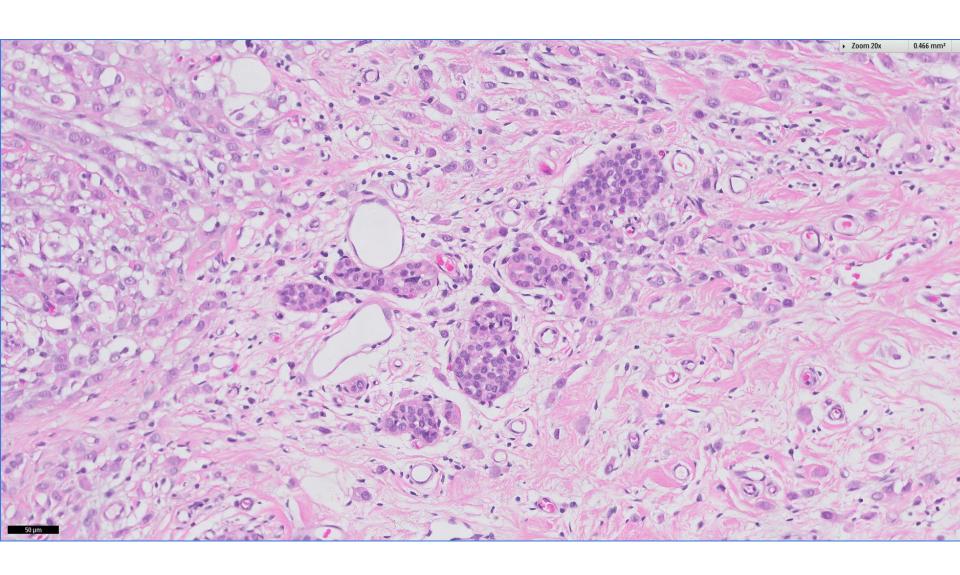

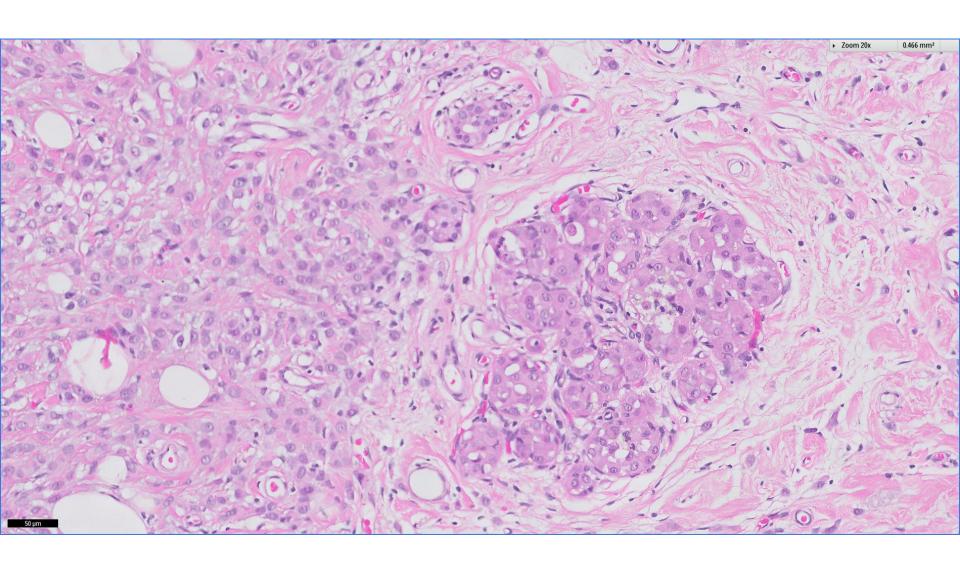

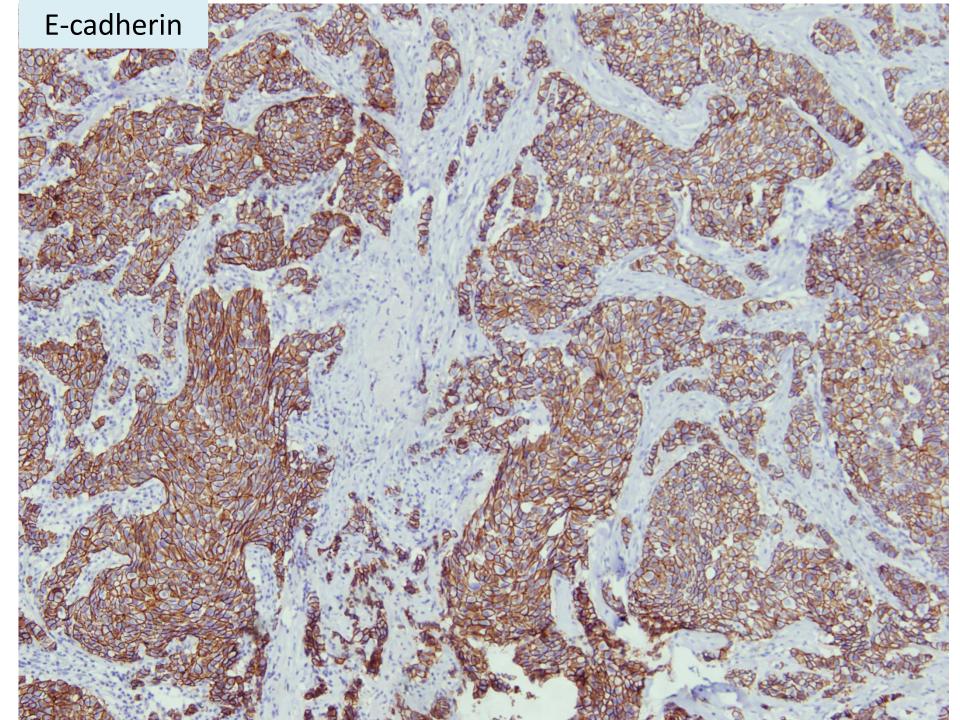

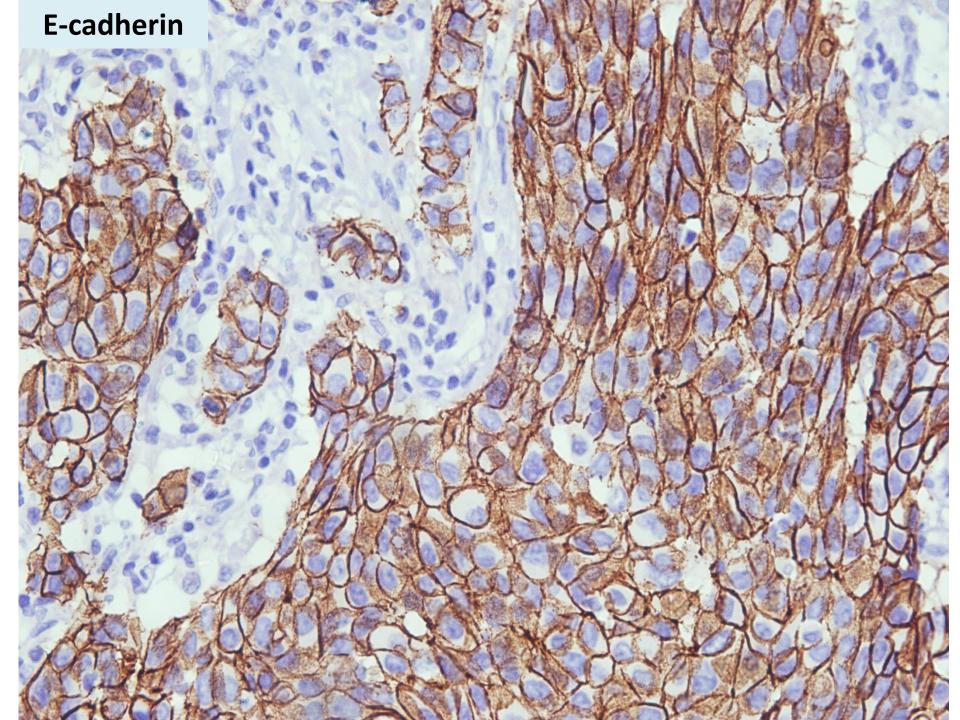

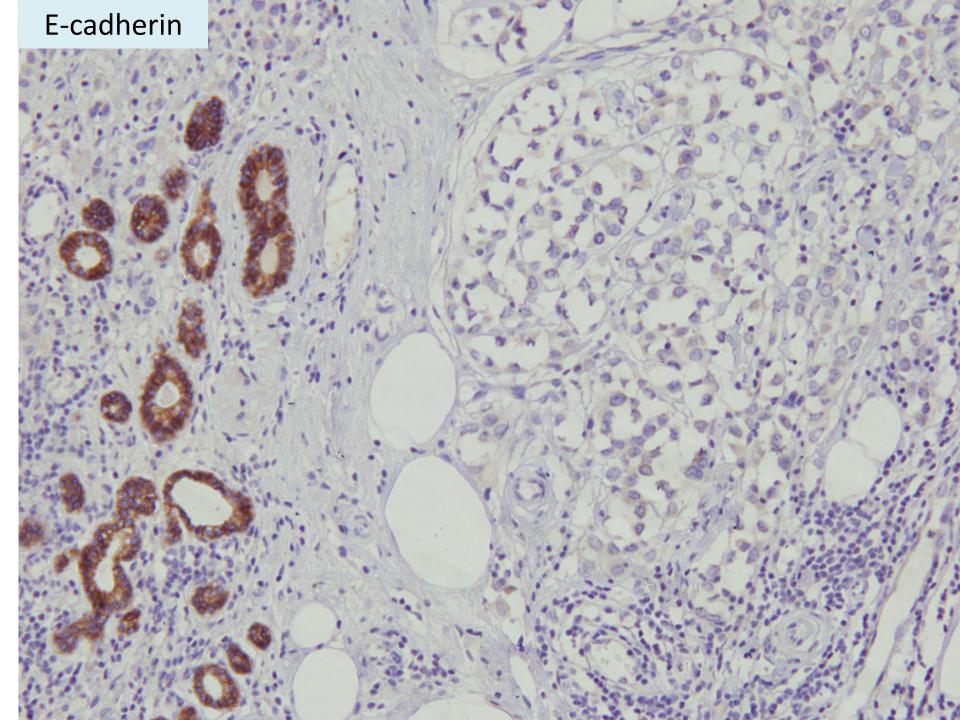

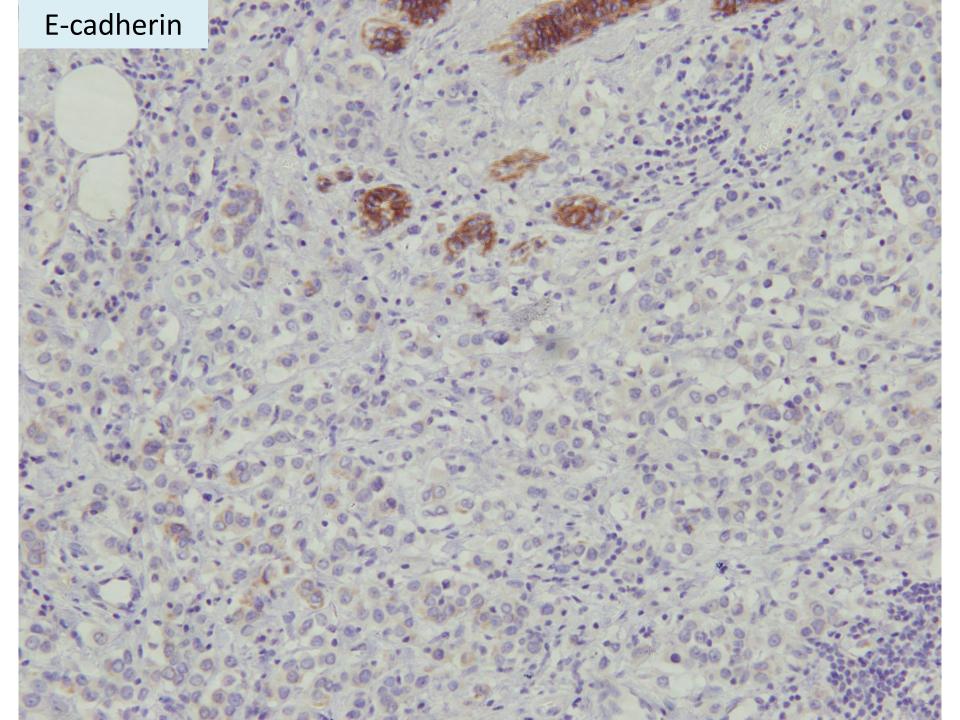

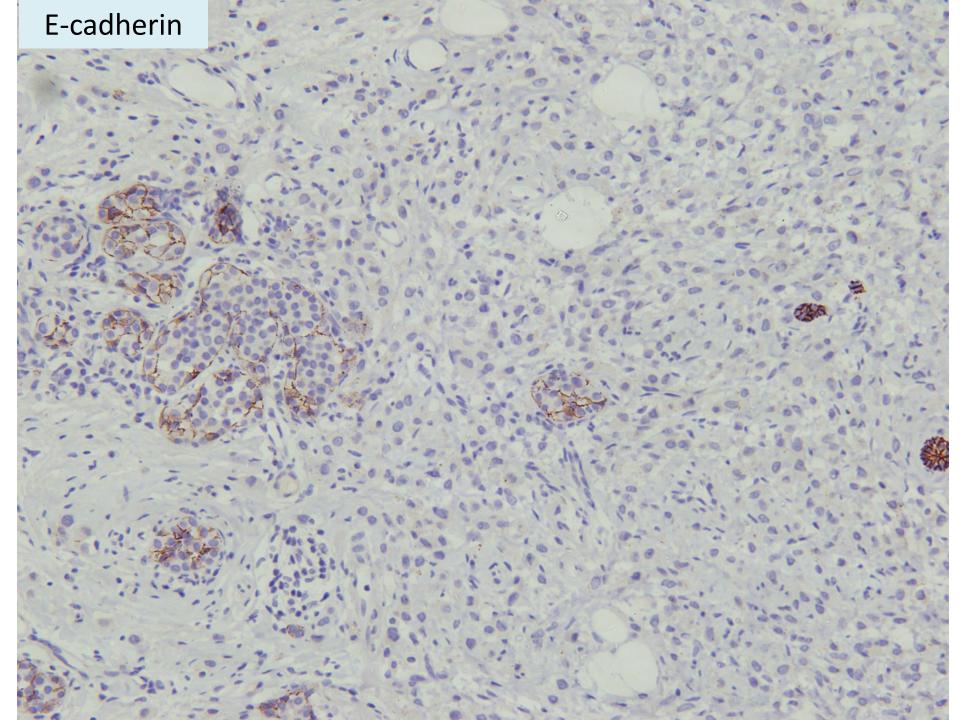

Left breast lump, mastectomy:

Invasive carcinoma with mixed ductal-lobular features, grade 3





