Case 8

62 year old woman with a right breast lump.



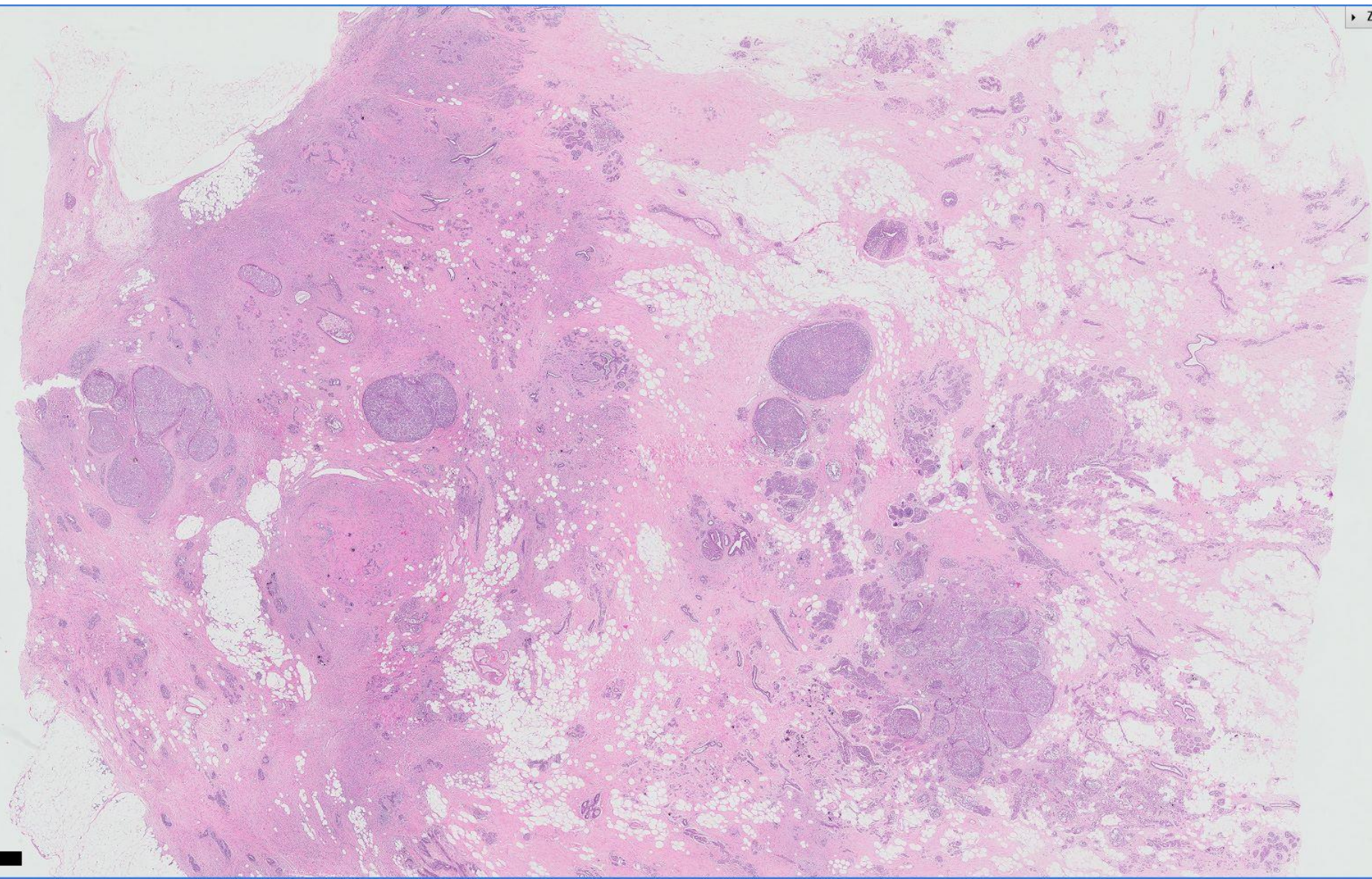

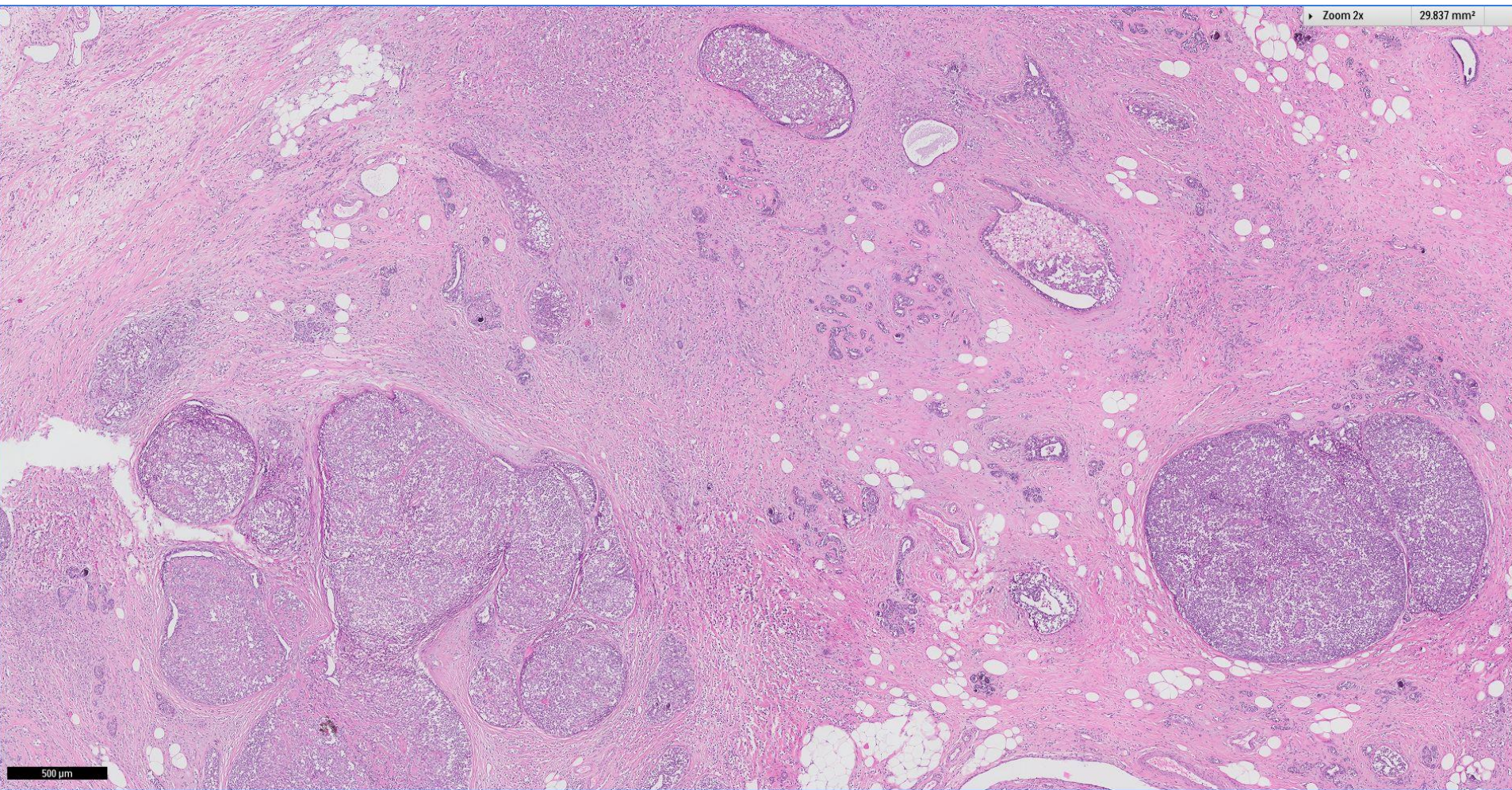

Zoom 5x 7.459 mm²

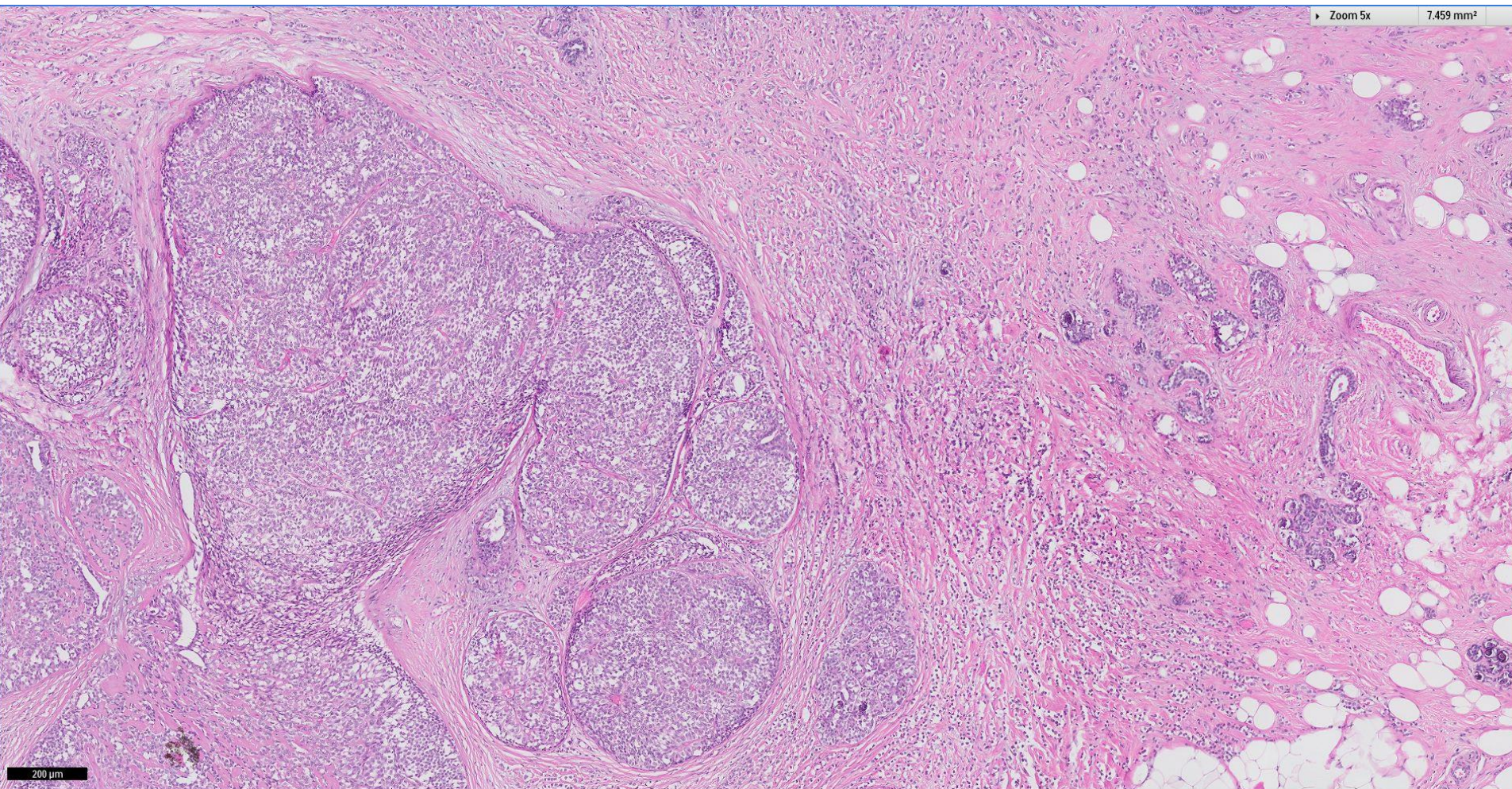

200 μm



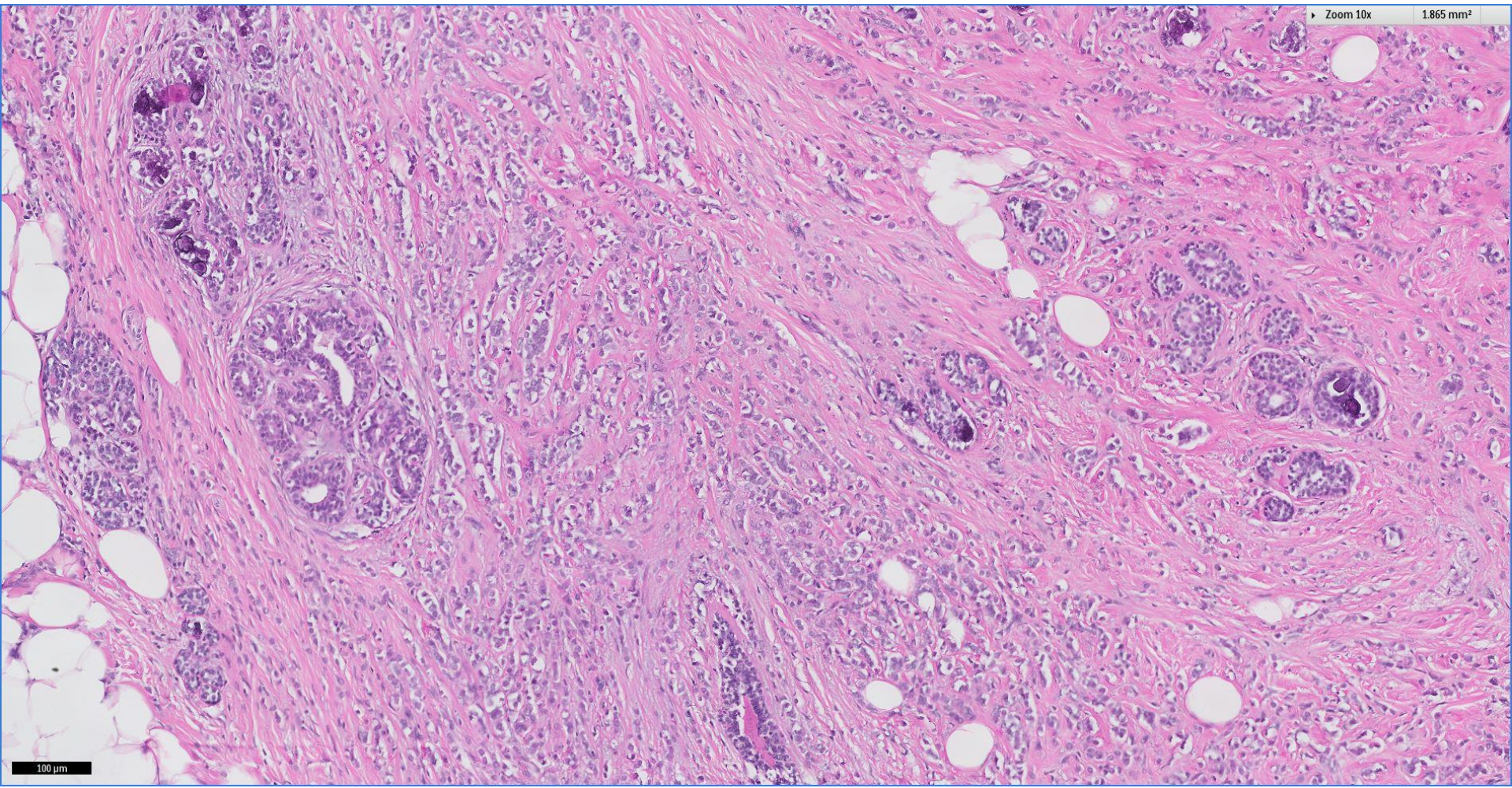

► Zoom 5x

7.459 mm²



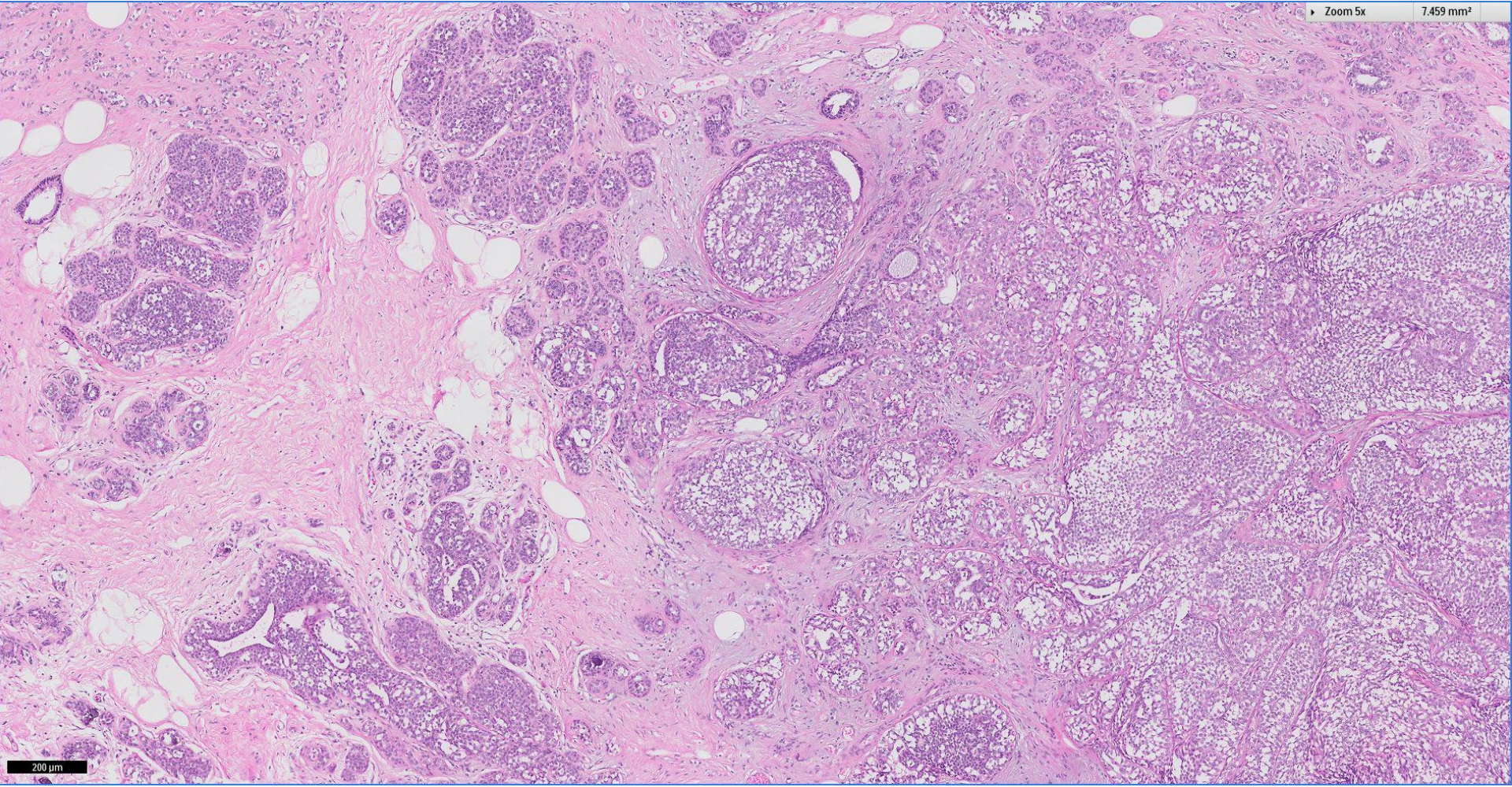

200 µm



1958 - 2013

Department
of
Pathology



Singapore
General Hospital

2013 & Beyond



Zoom 10x

1.865 mm²



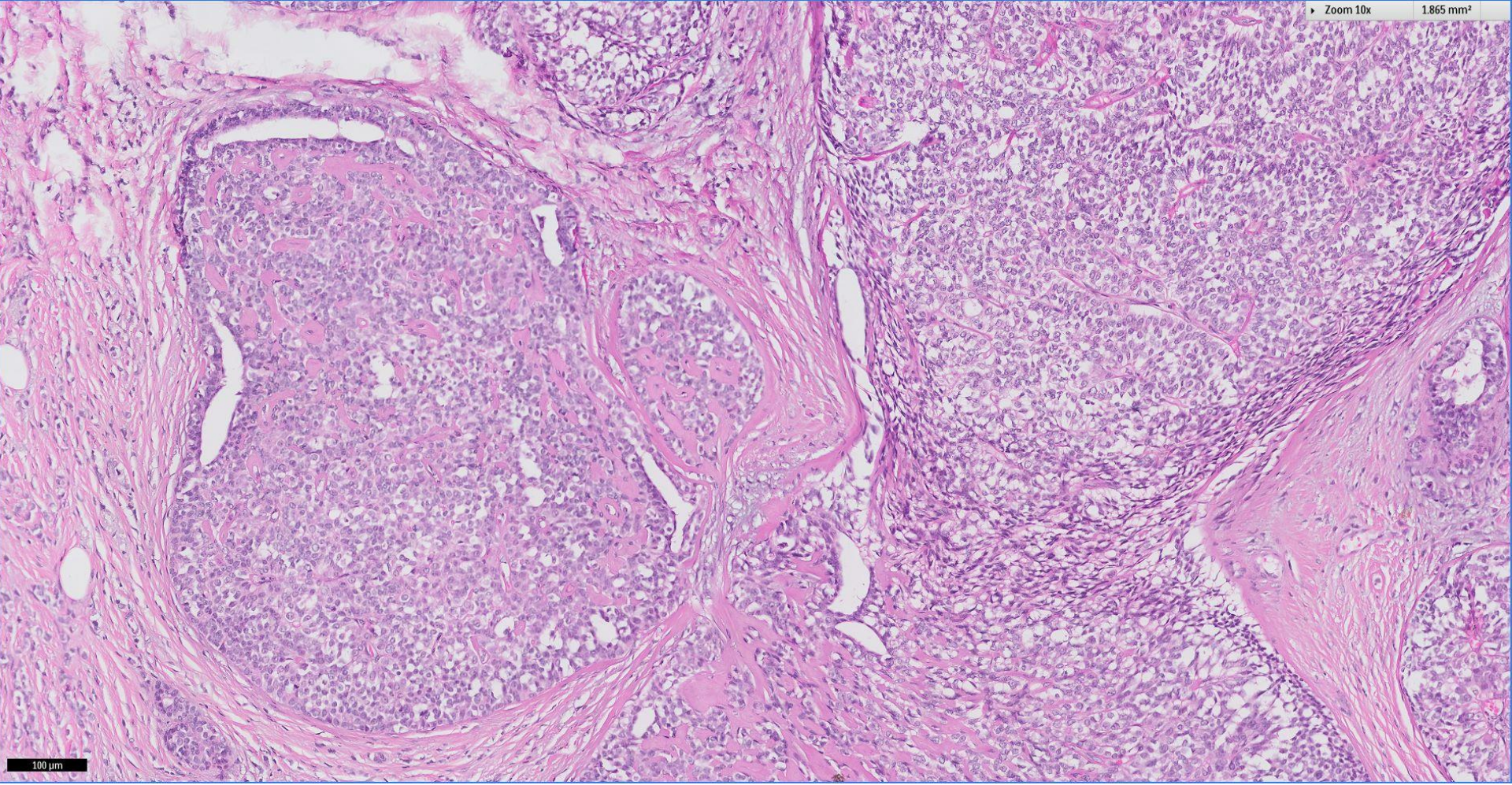

100 µm

Zoom 10x

1.865 mm²



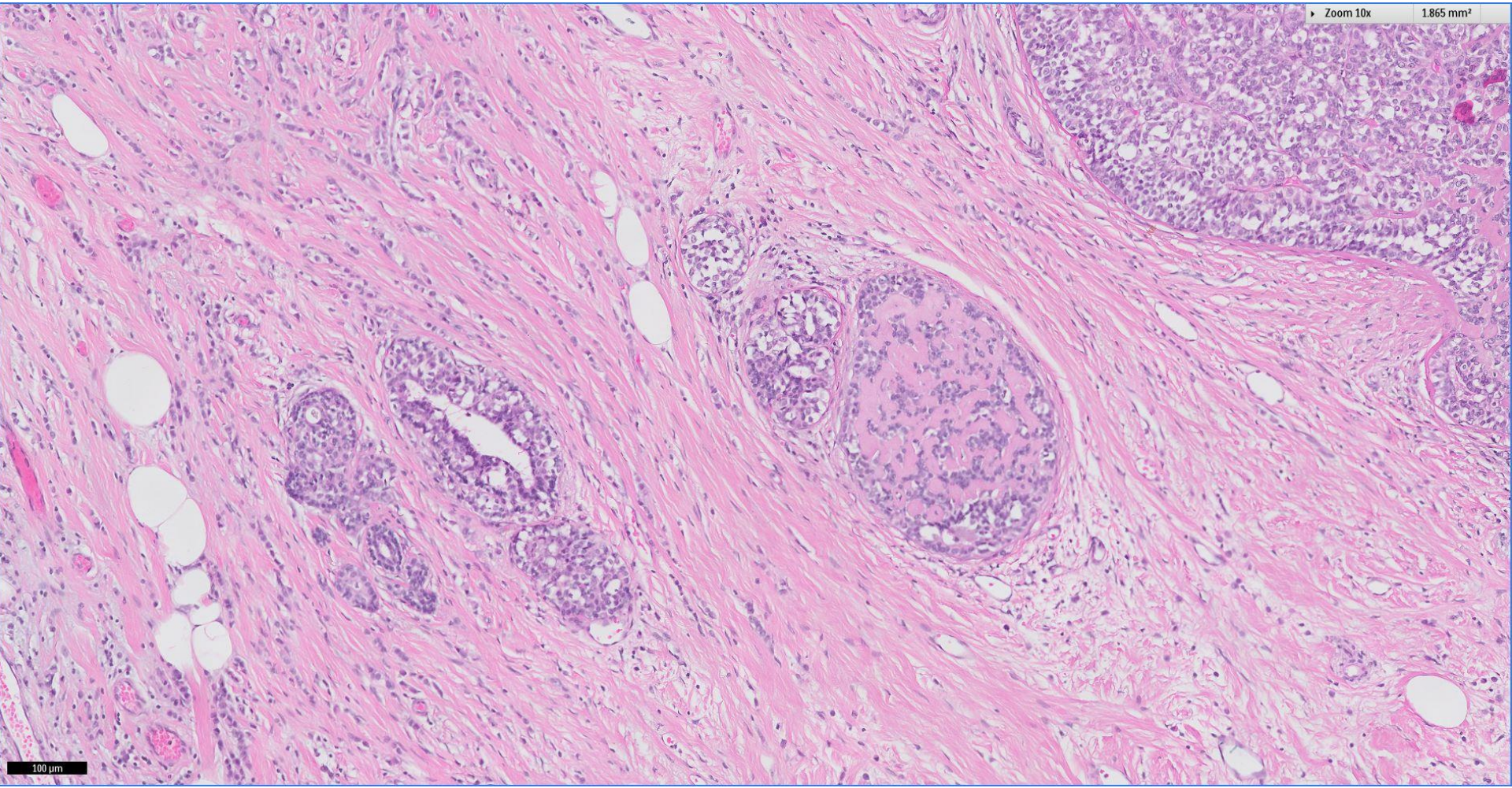

100 μ m

Zoom 20x

0.466 mm²



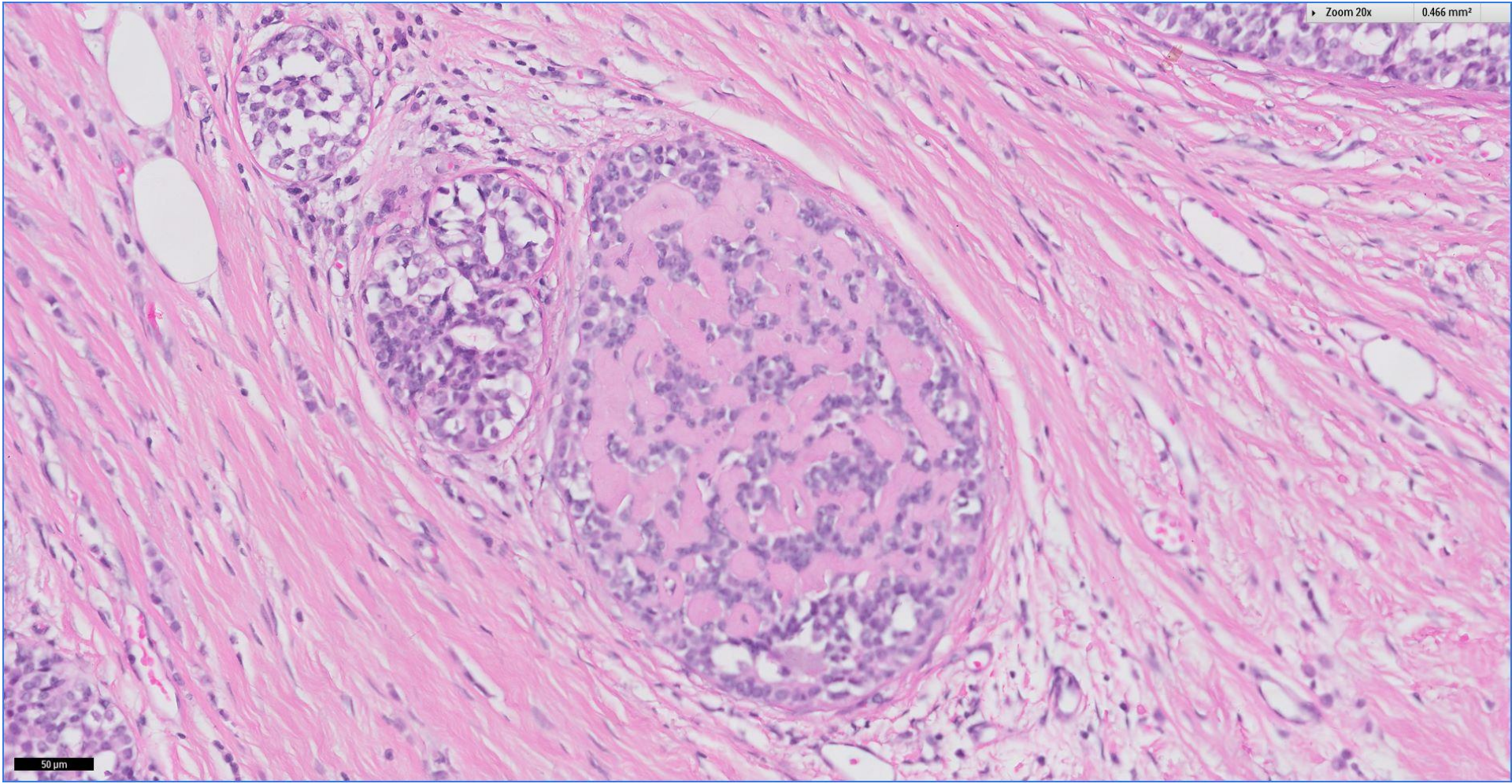

50 μm

► Zoom 10x

1.865 mm²

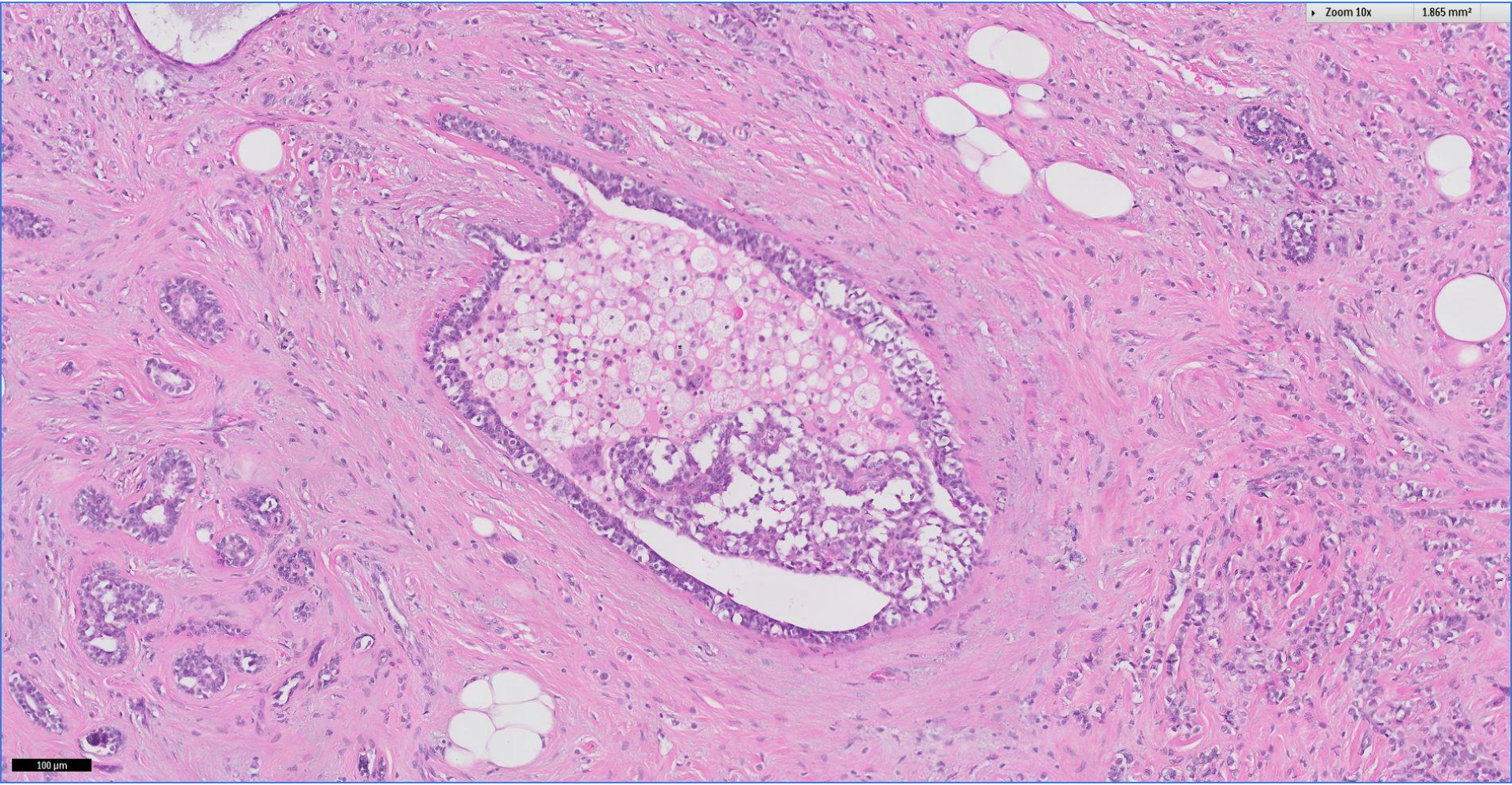

100 μm

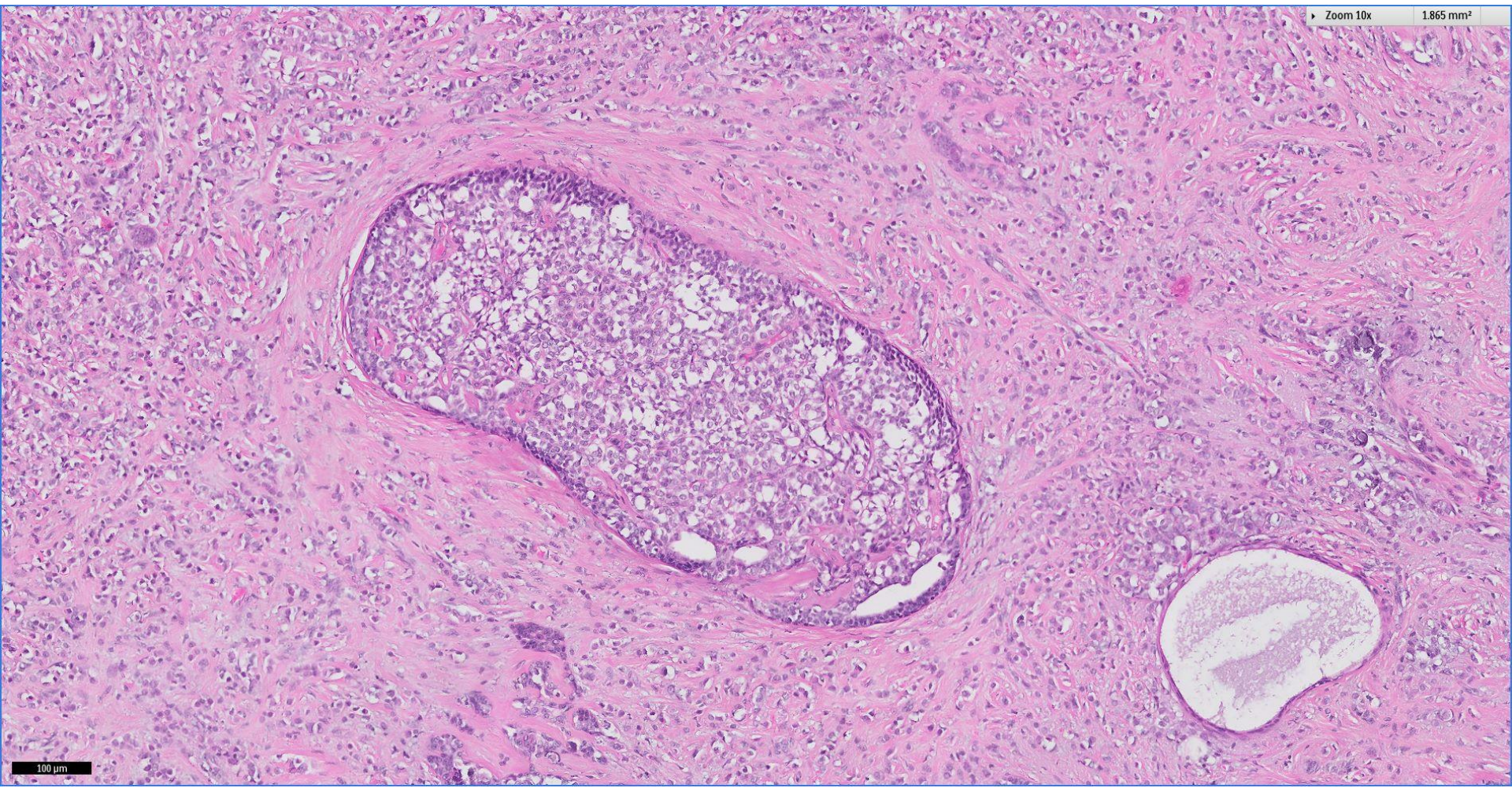

► Zoom 10x

1.865 mm²

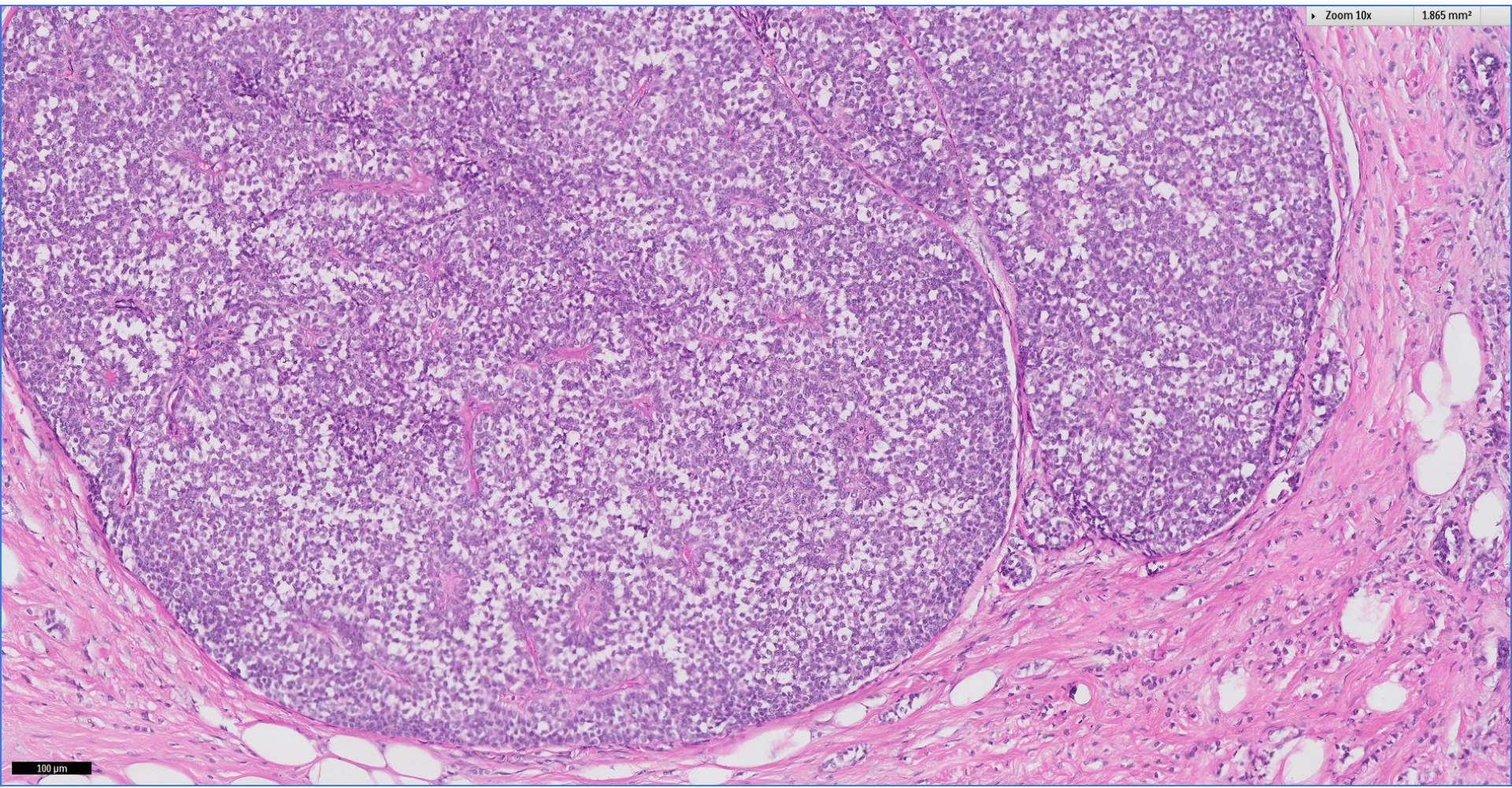

100 µm

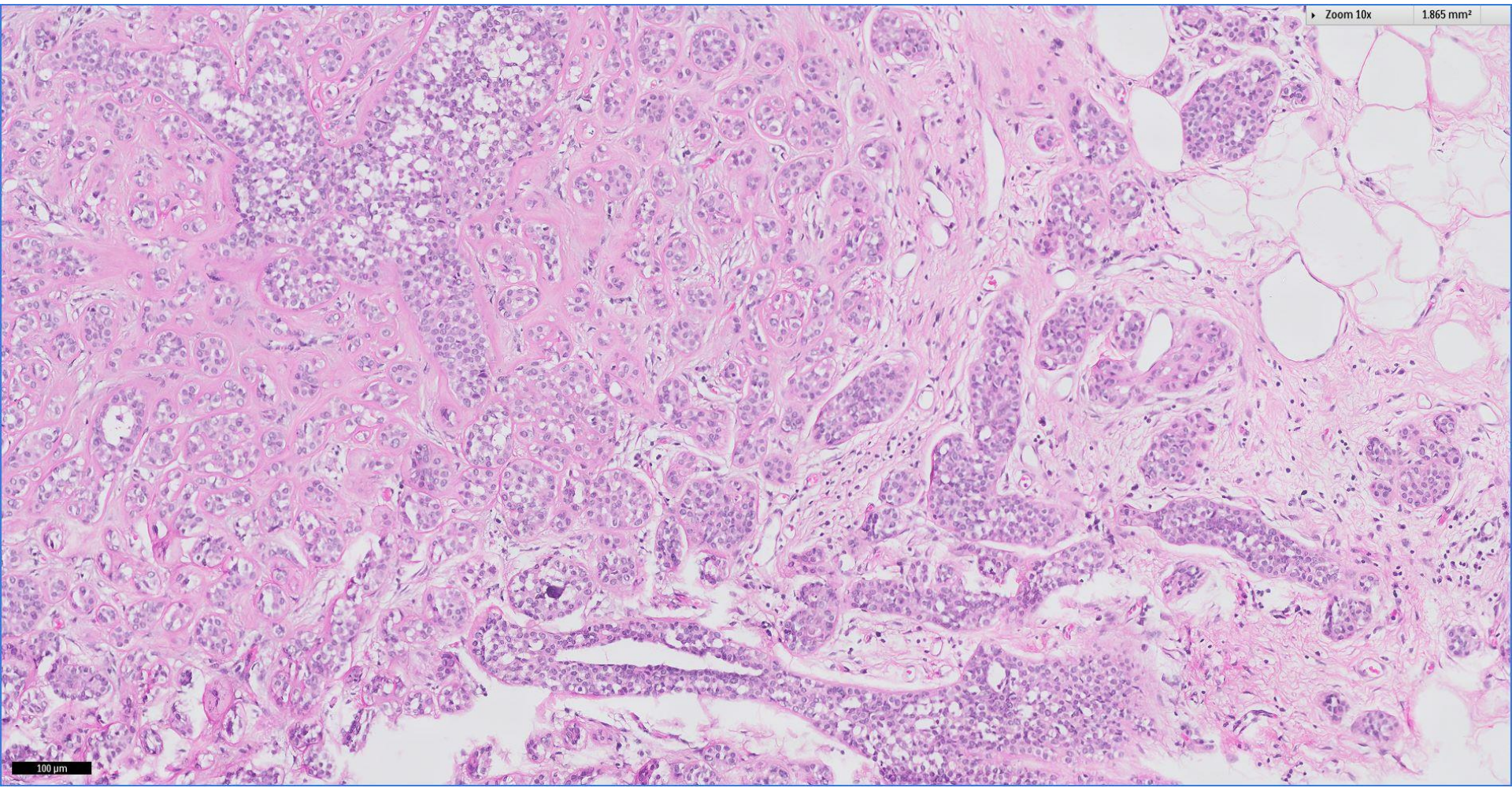

► Zoom 10x

1.865 mm²



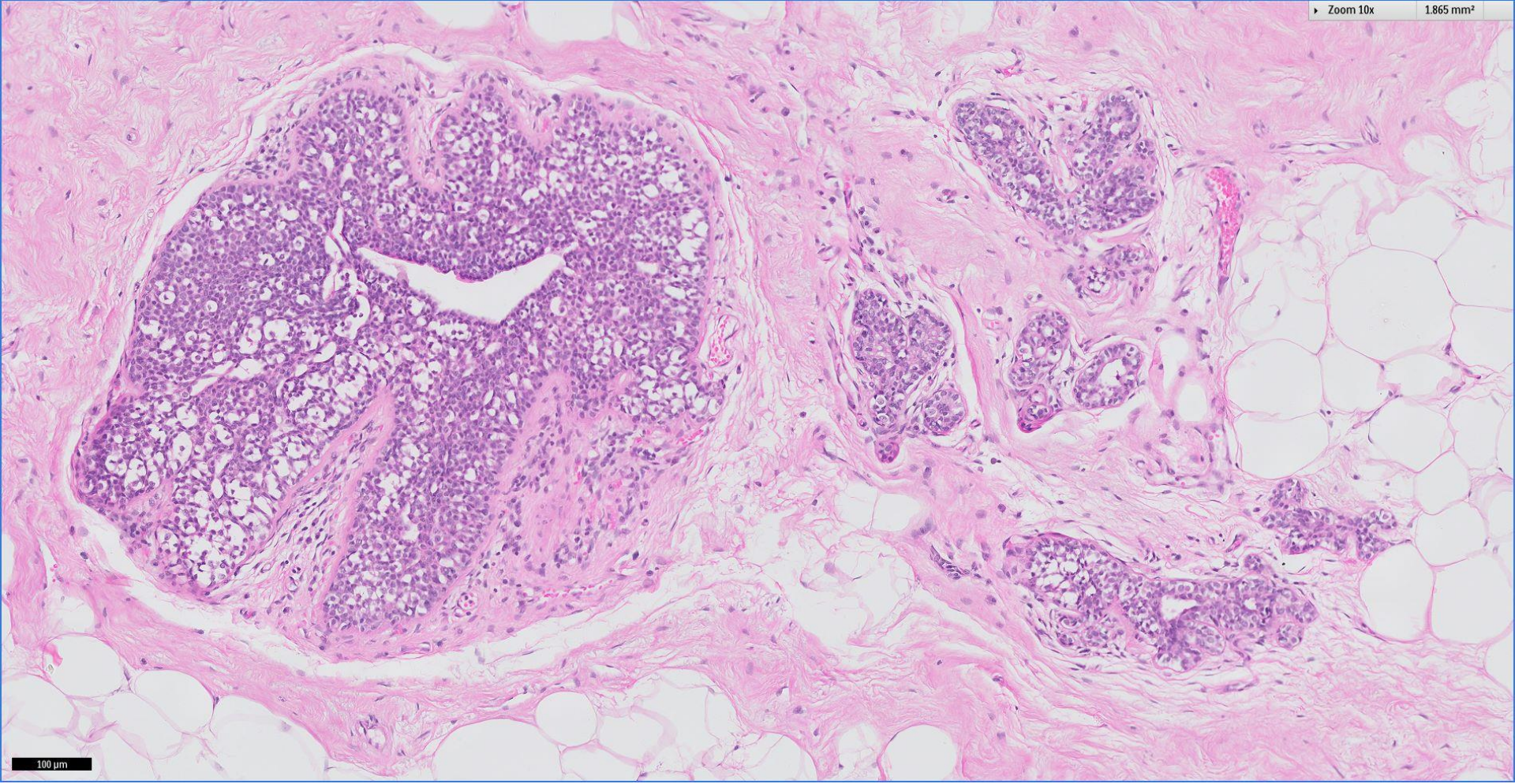

100 μm



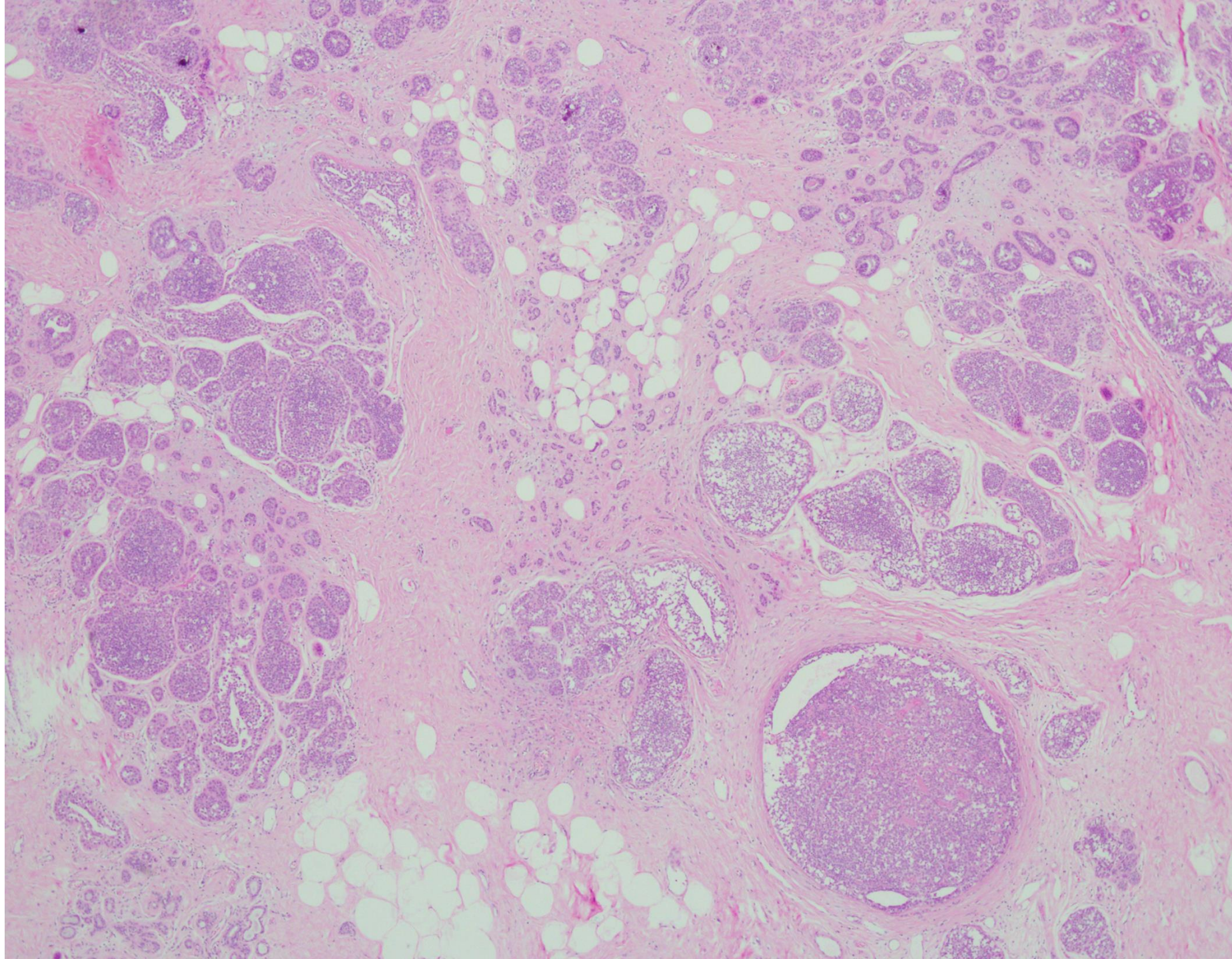

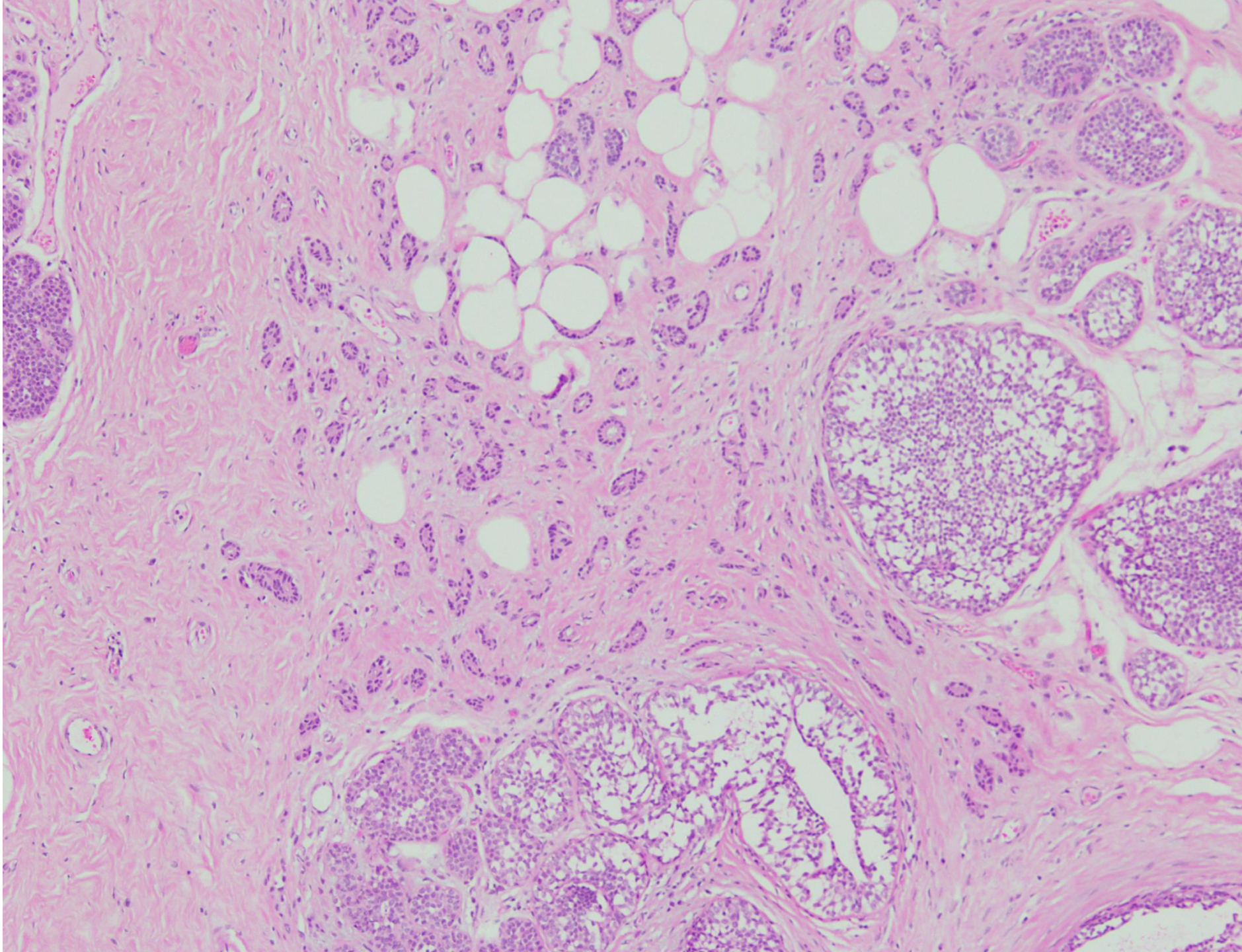

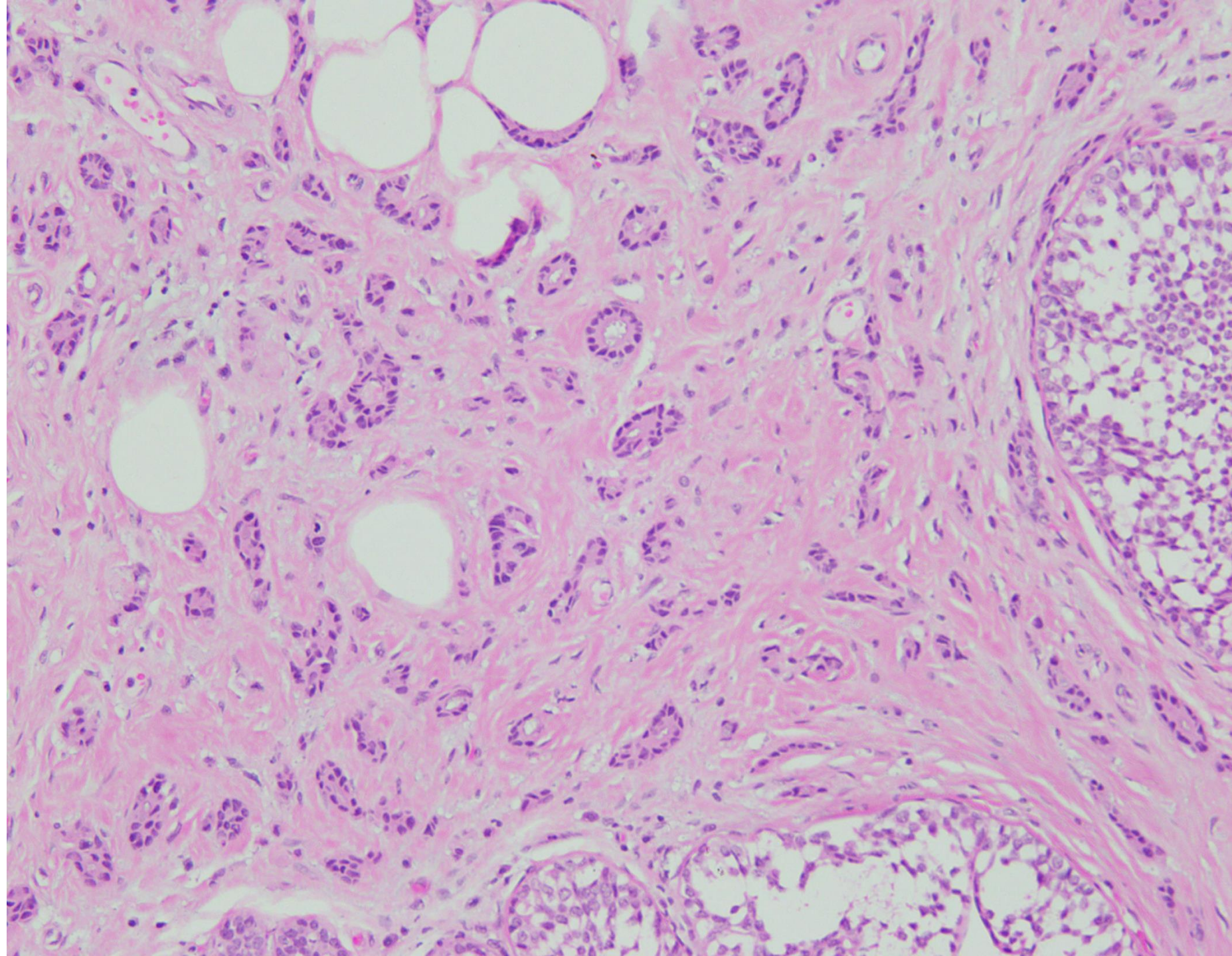

E-cadherin



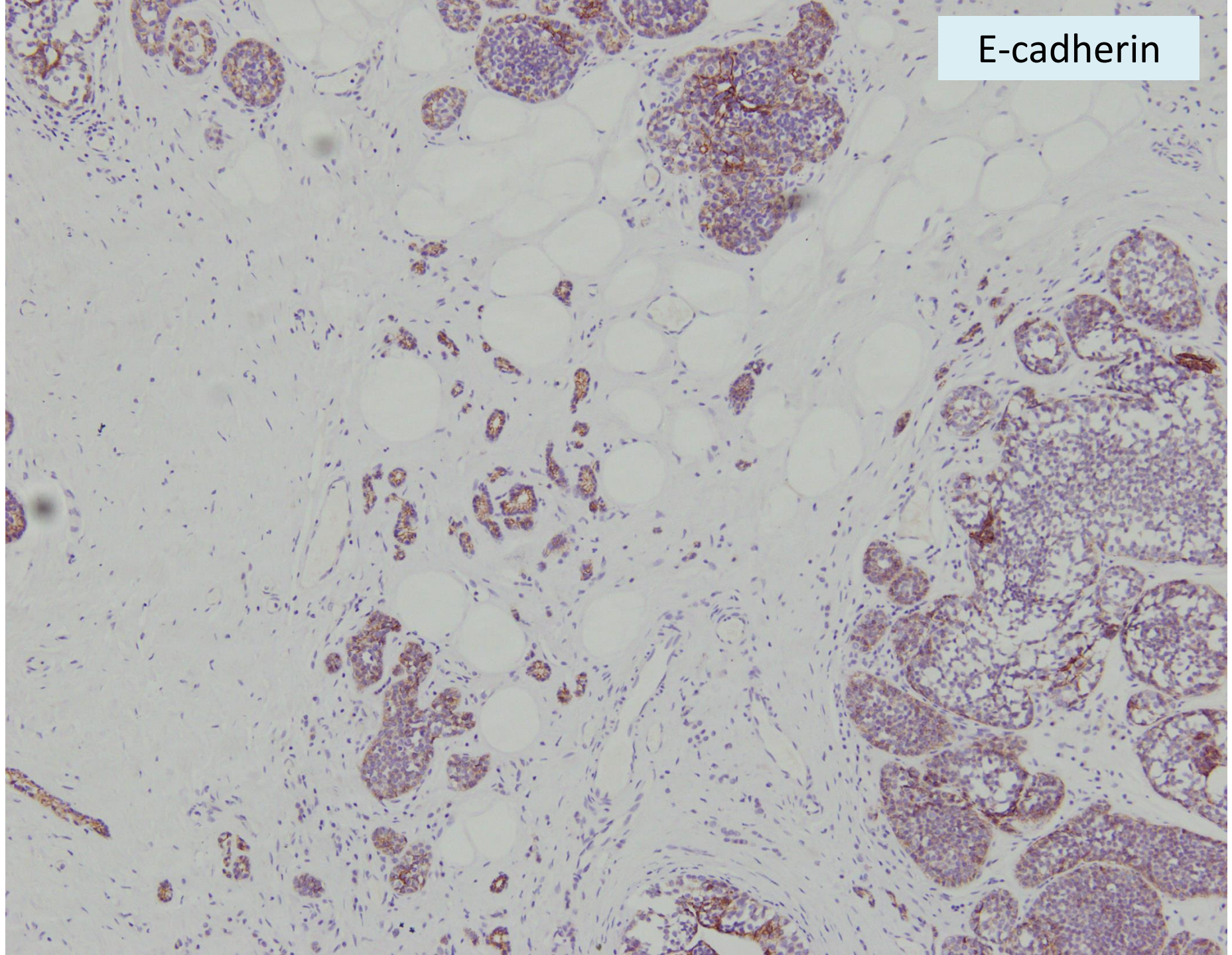

E-cadherin



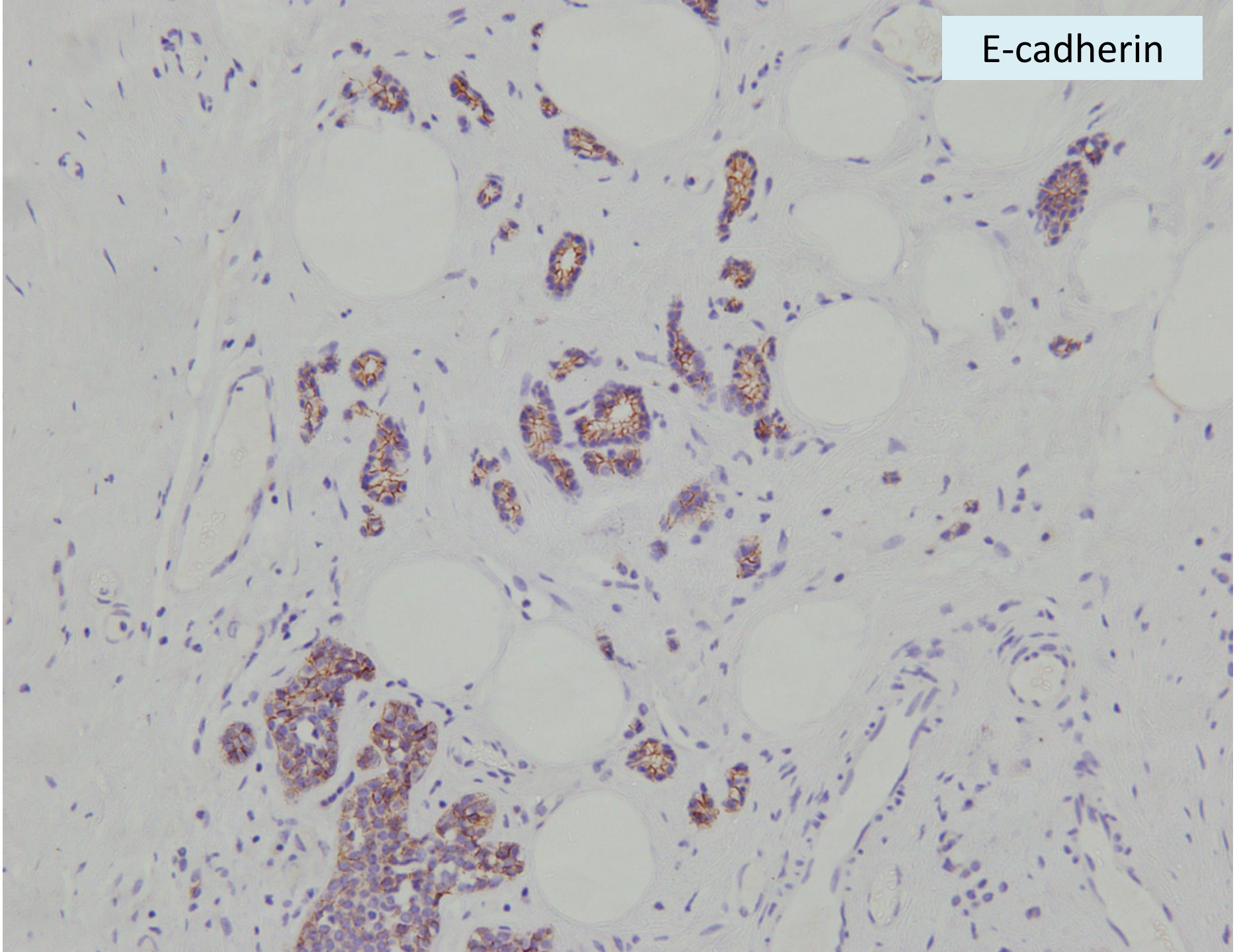

E-cadherin



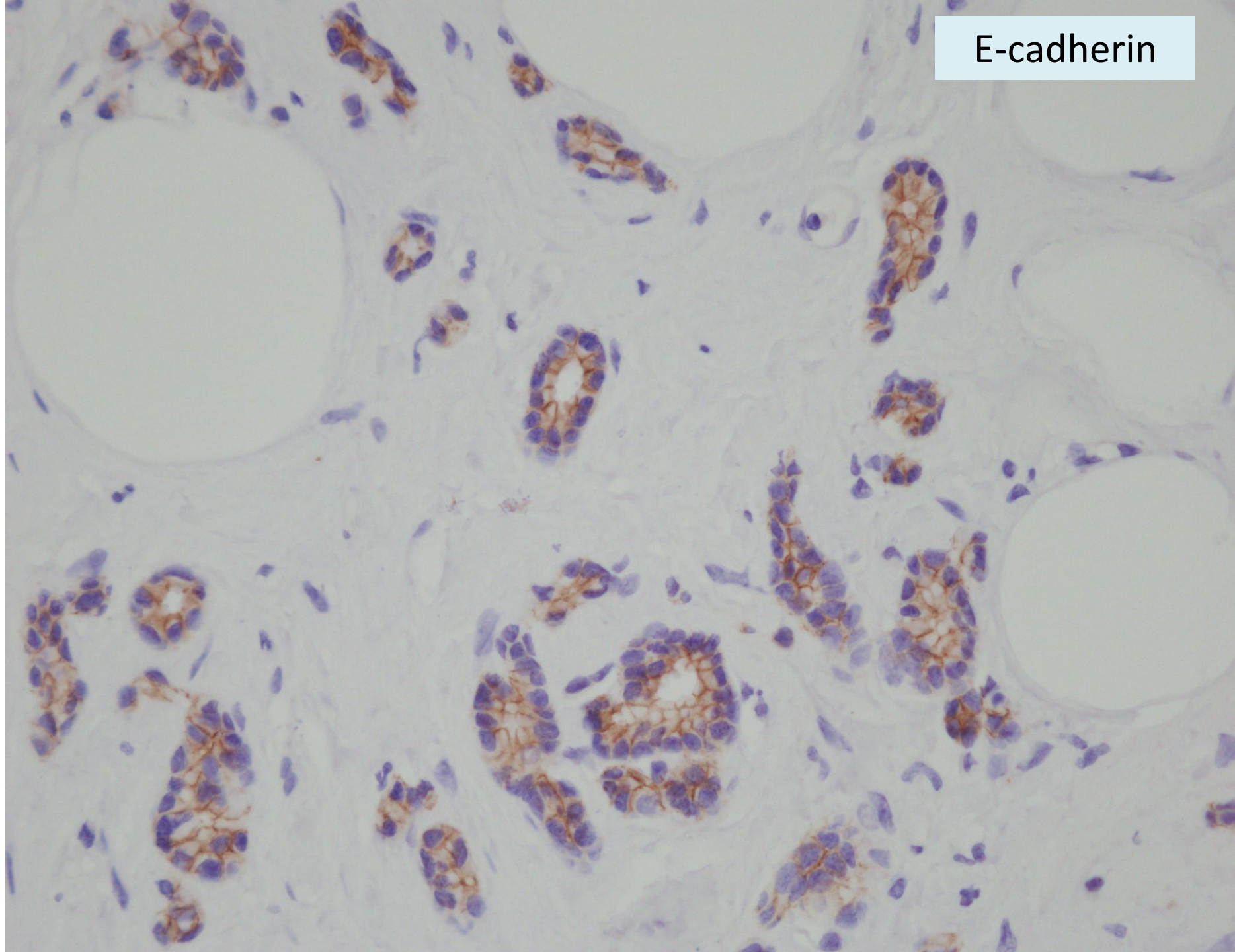

E-cadherin



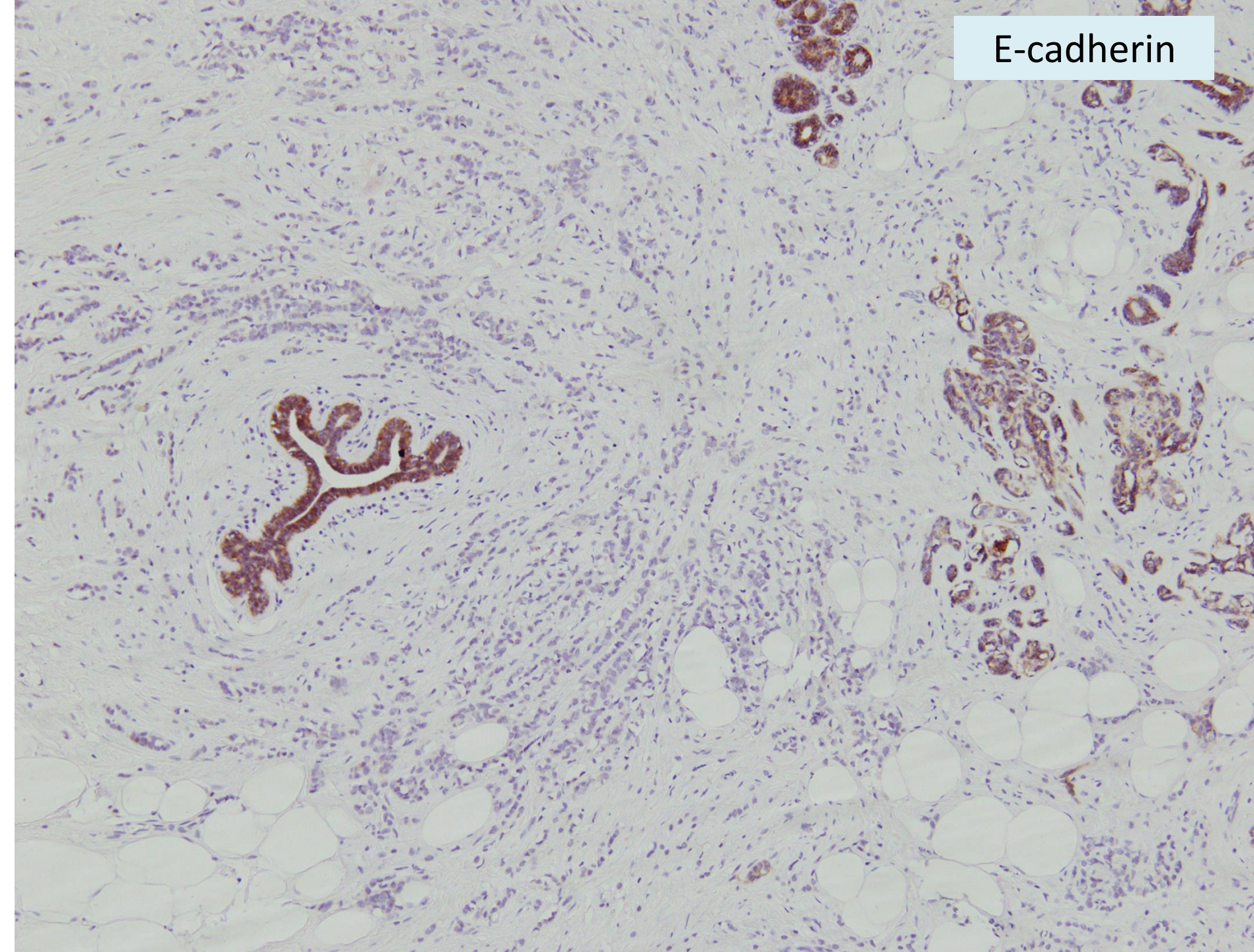

E-cadherin



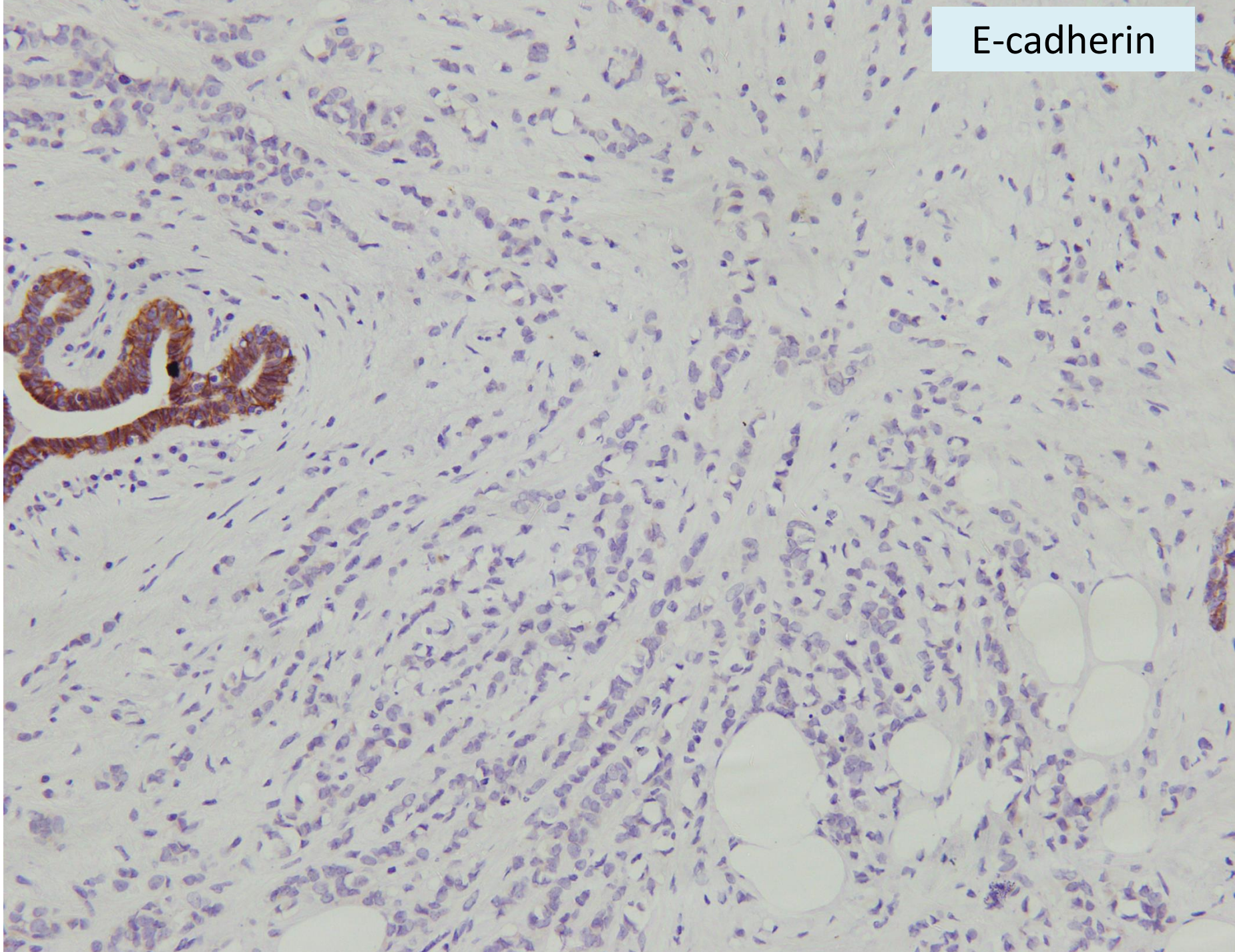

E-cadherin



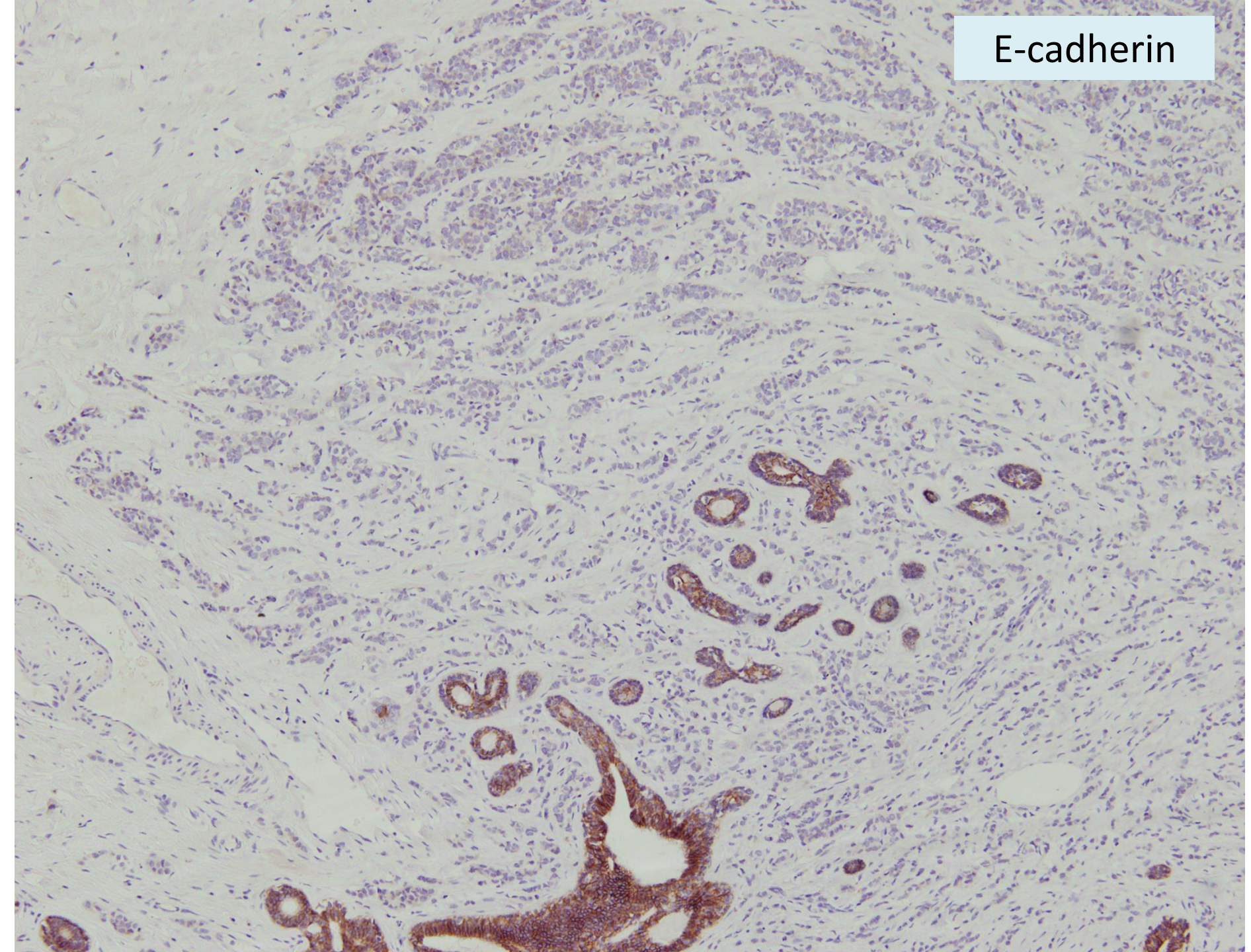

E-cadherin



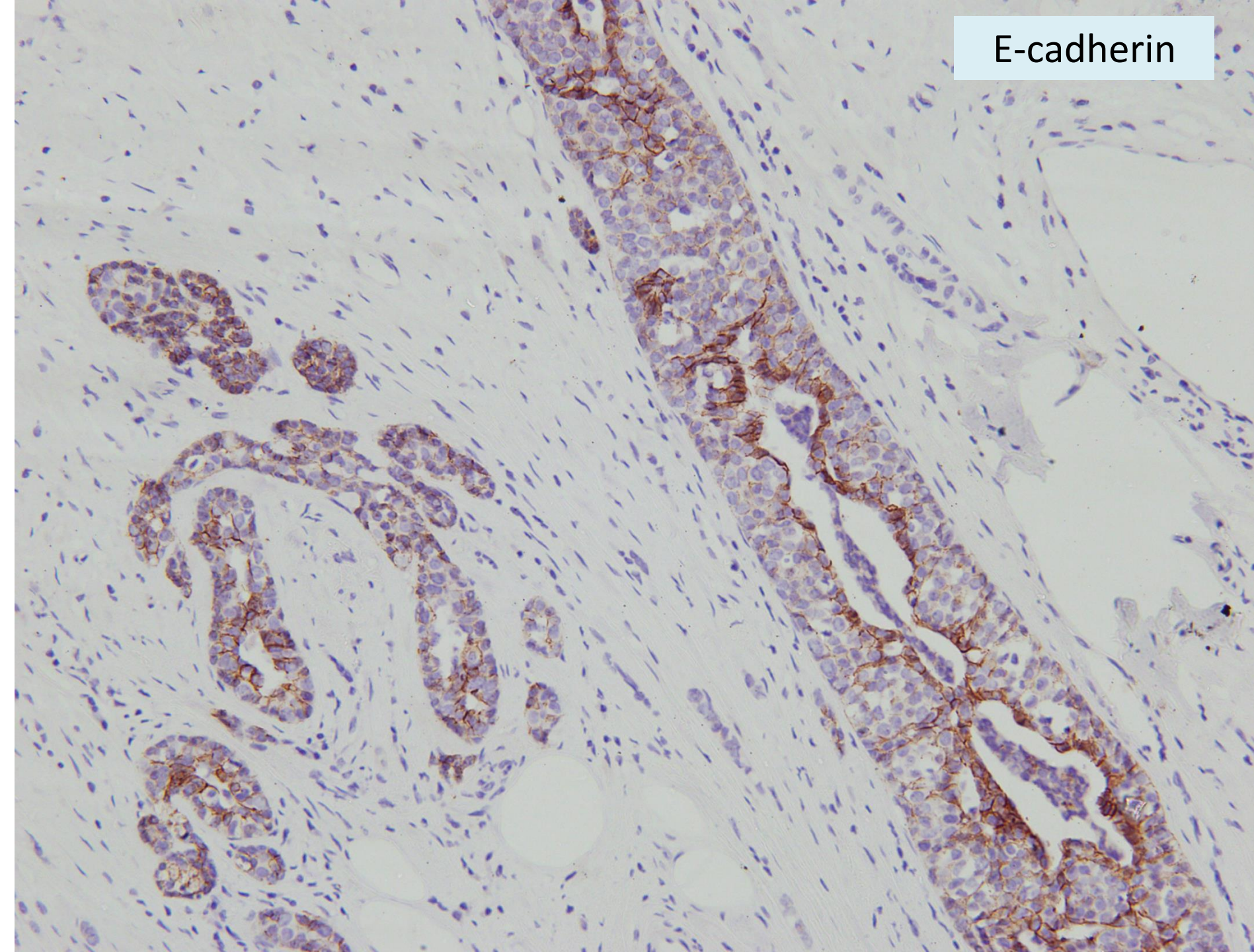

E-cadherin



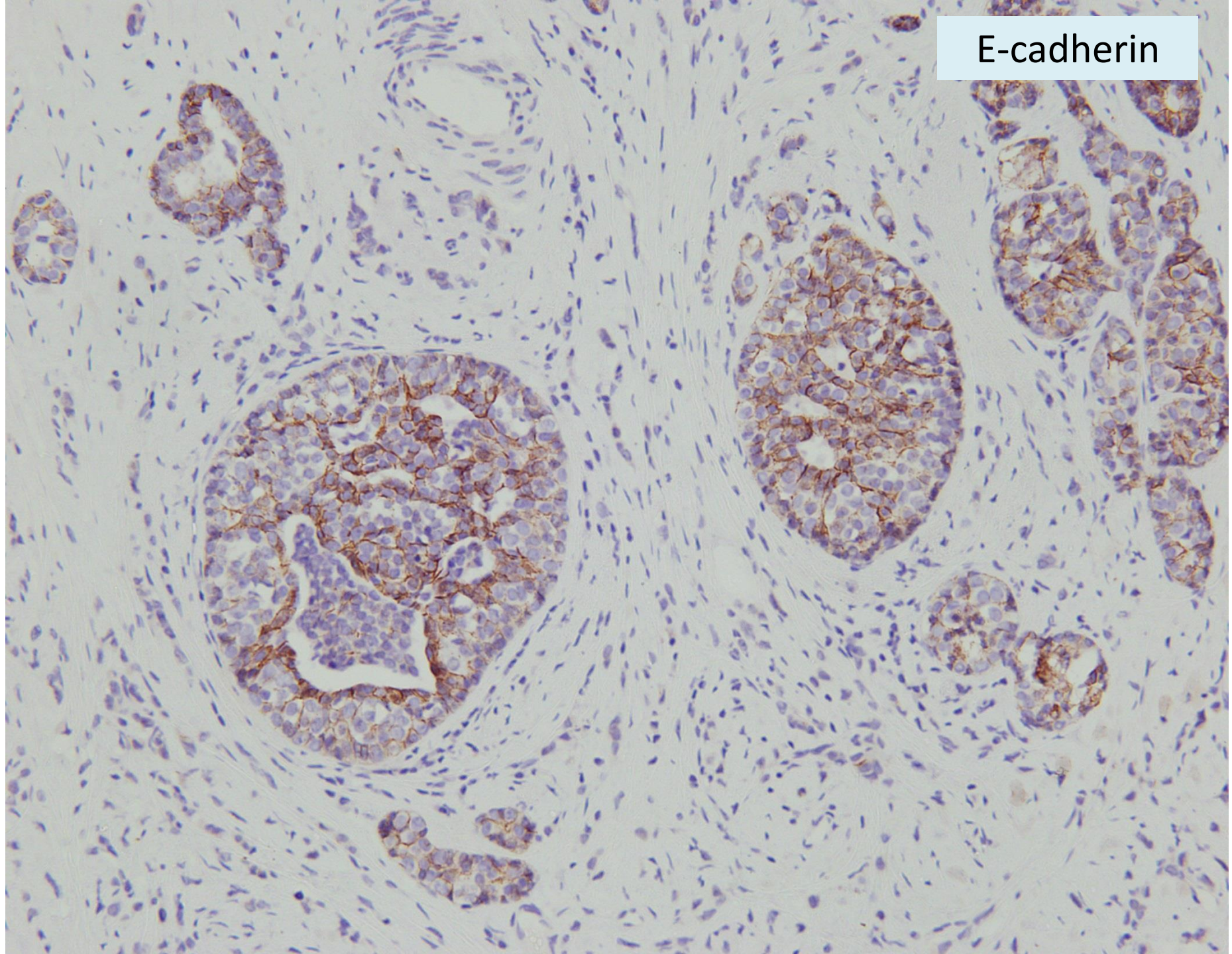

E-cadherin



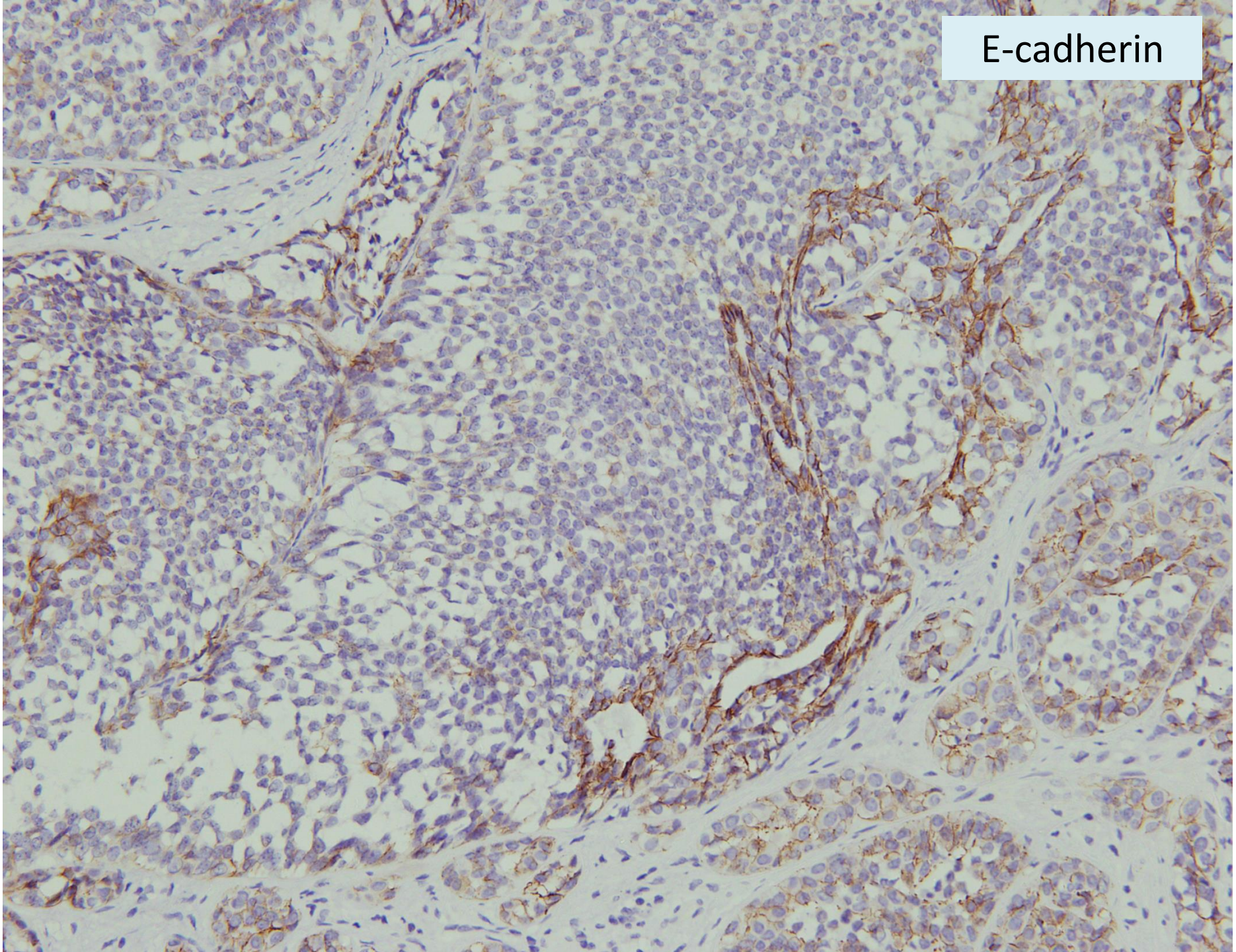

Right breast lump:

Invasive lobular carcinoma
Small focus of tubular carcinoma
Lobular carcinoma in situ



  Breast
Pathology
Course 2014

