Case 30

56 year old lady underwent stereotactic core biopsy of screen detected microcalcifications in the left breast.





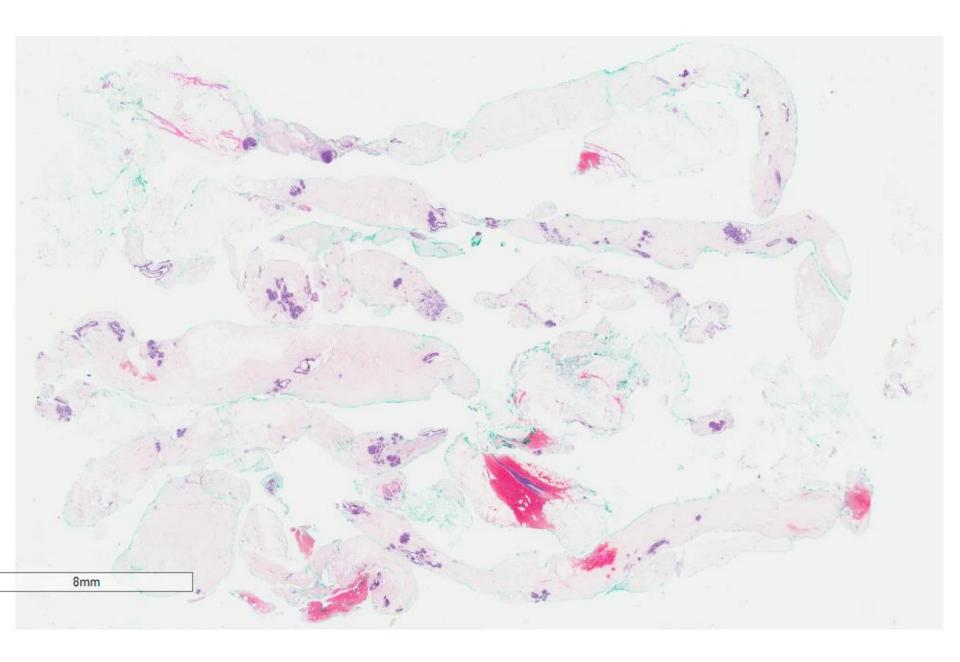

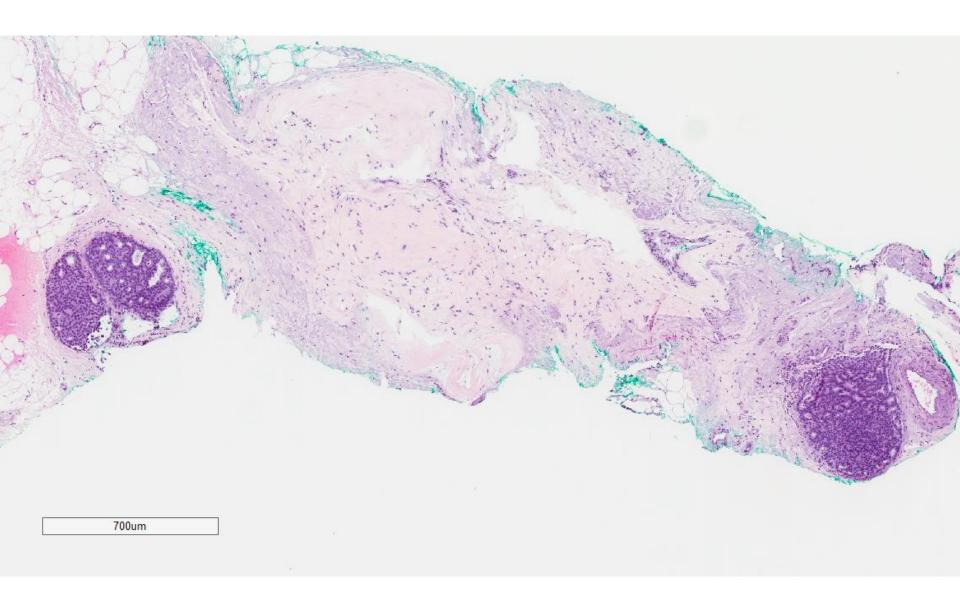

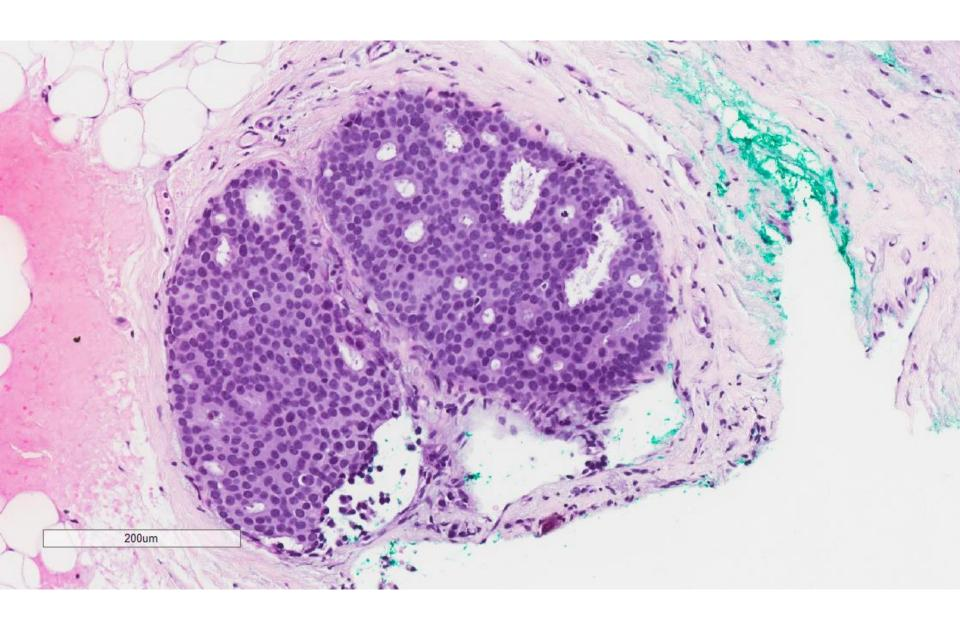

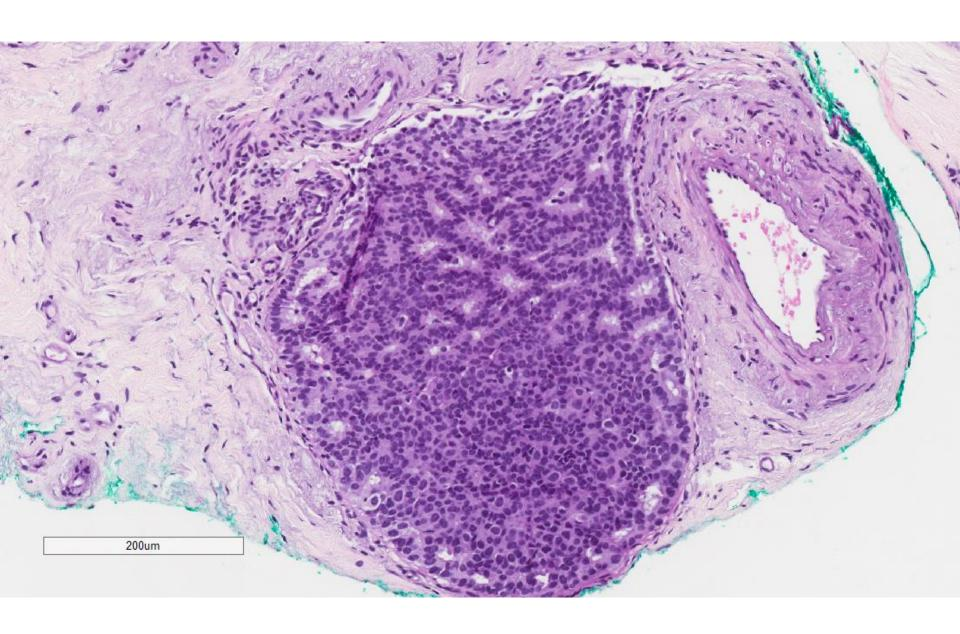

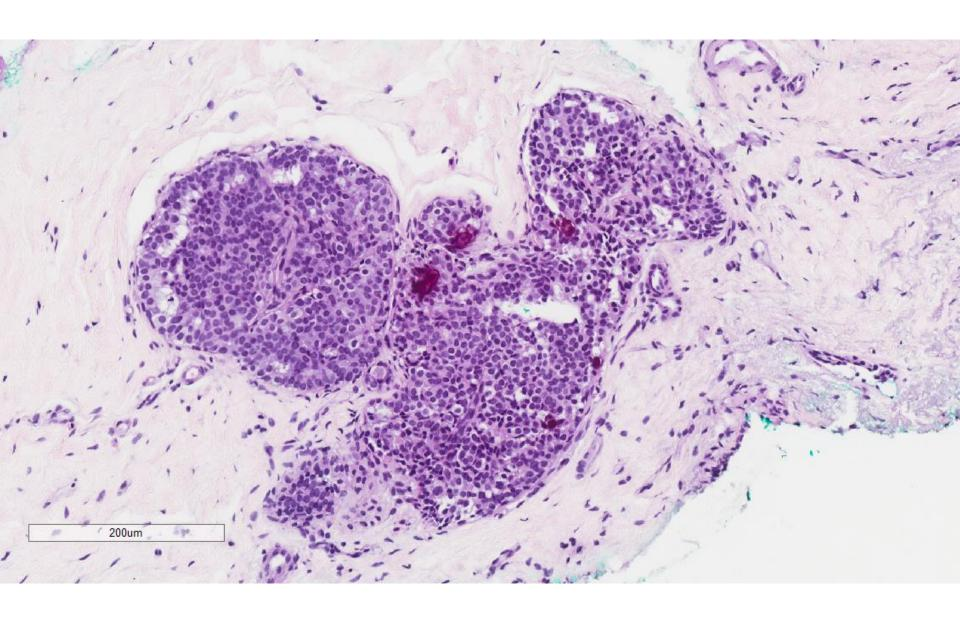

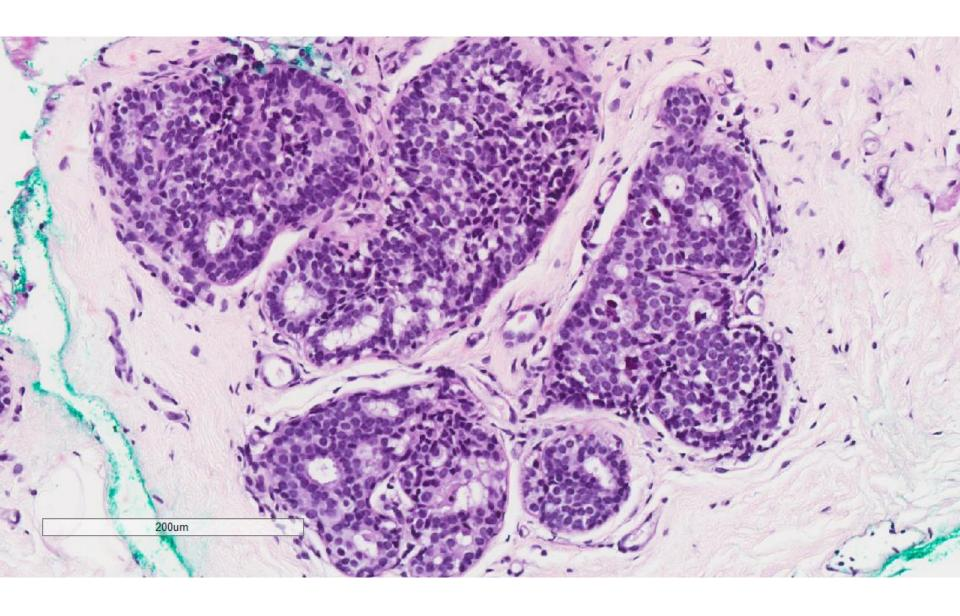

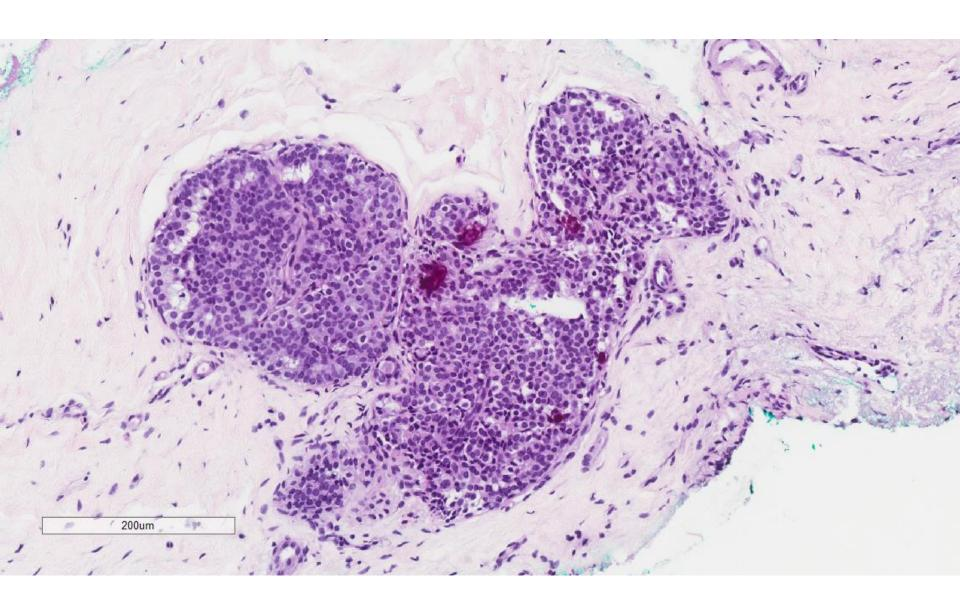

Immunohistochemistry

- Diffuse ER positivity and reduced CK5/6 and CK14 staining of epithelial population in cribriform ducts.
- Multiple foci of involvement in several cores.





Ductal carcinoma in situ, low nuclear grade, with calcifications, without necrosis.





Subsequent resection

 Residual foci of low nuclear grade ductal carcinoma in situ.



