43 year old female with 'intermediate' breast calcifications on radiology. There was no palpable mass. Excision biopsy was performed.

(contributed by Dr Gary Tse)

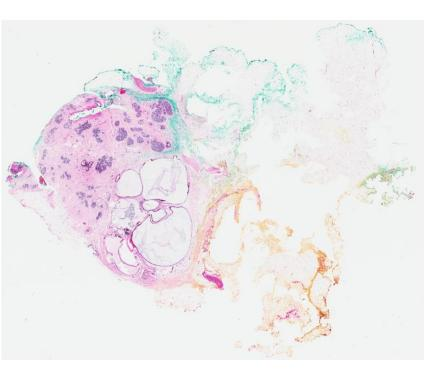

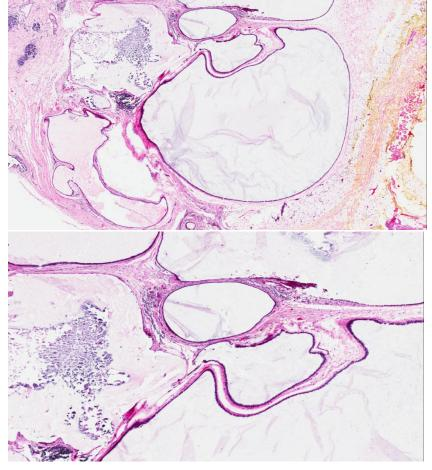

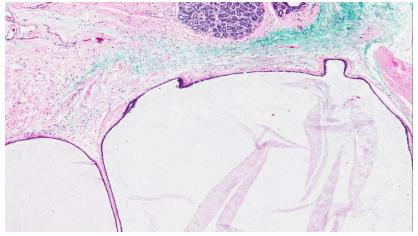

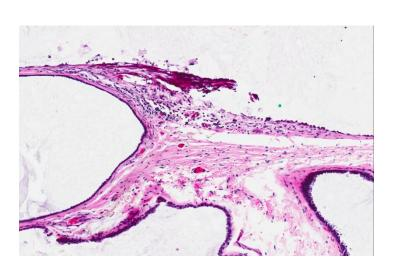

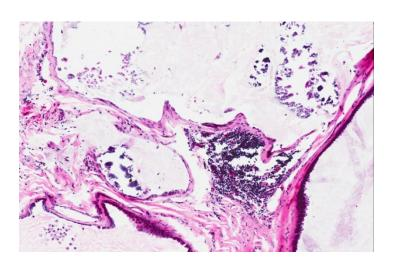

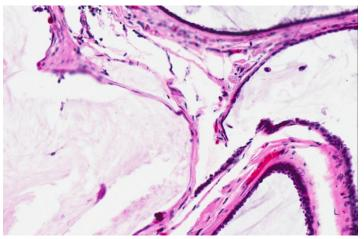

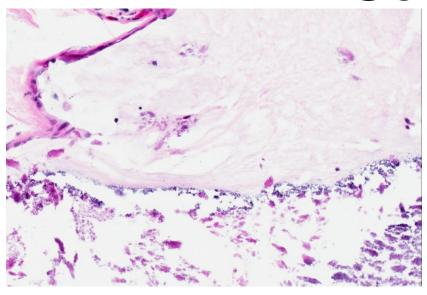

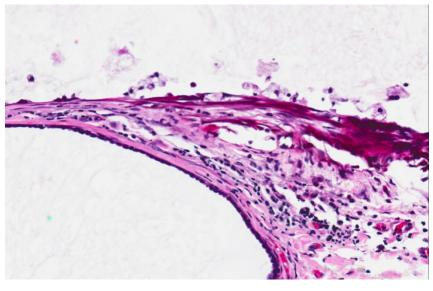

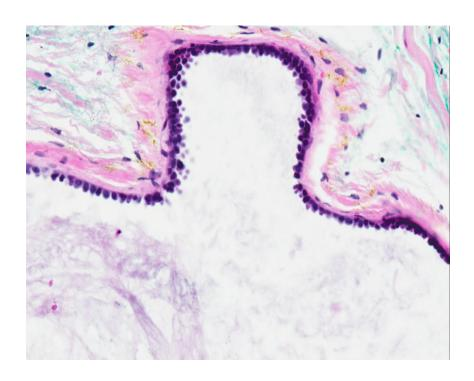

• Mucocele-like lesion, benign.

### Learning points

- Approach to MLL on excision.
- Interpretation when mucin extends to margin.
- Correlation with radiology.