

Case 72

69 year old Chinese lady, history of diabetes and hypertension. Presented with worsening renal function associated with subnephrotic range proteinuria, haematuria and pyuria.







Division of Pathology Singapore General Hospital



Singapore General Hospital





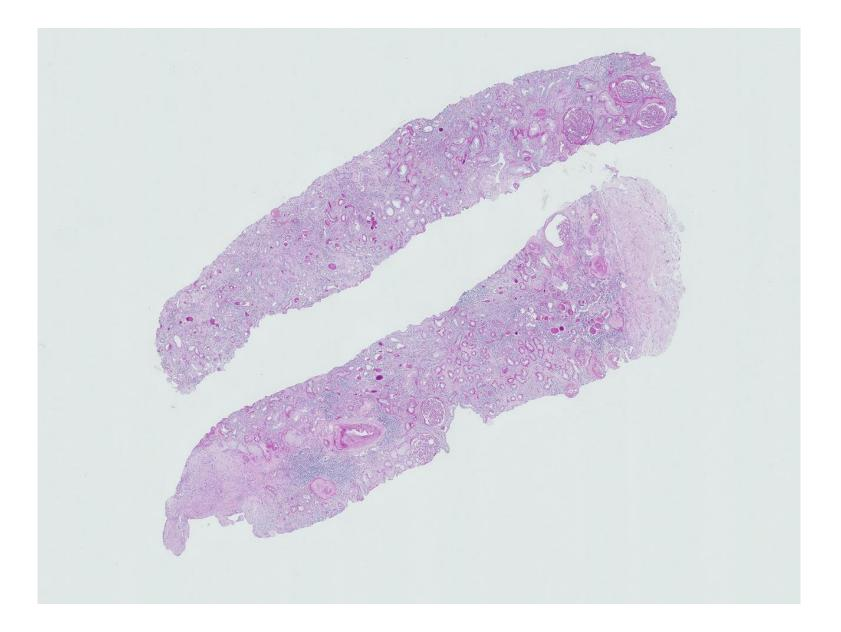

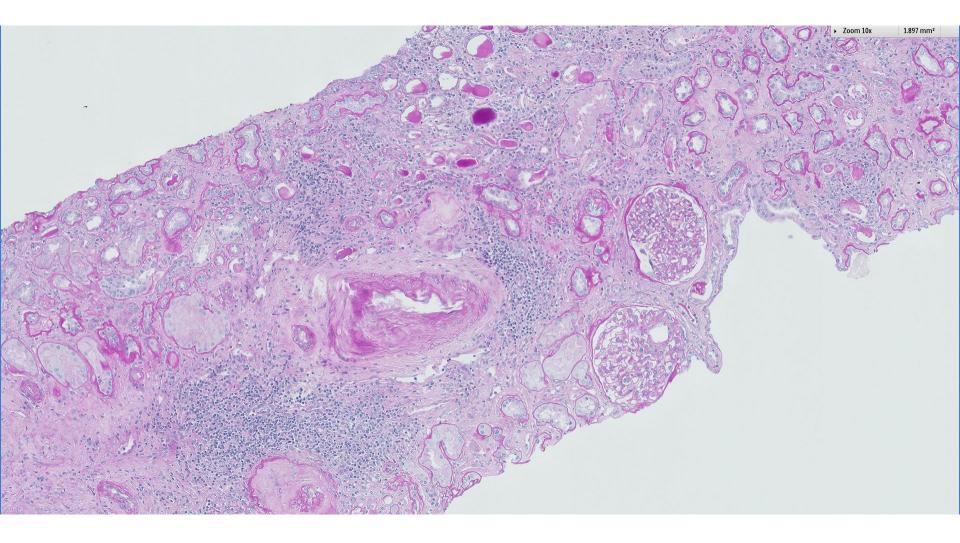

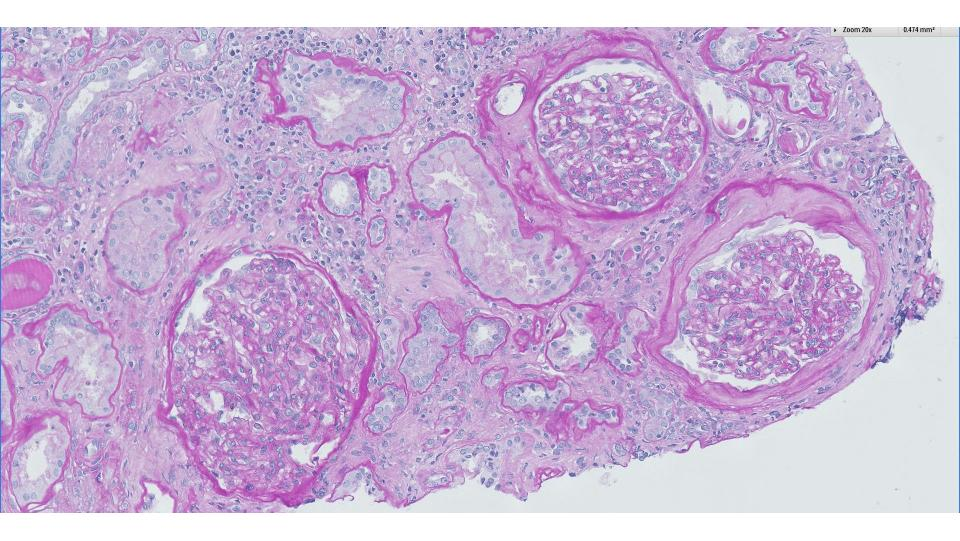

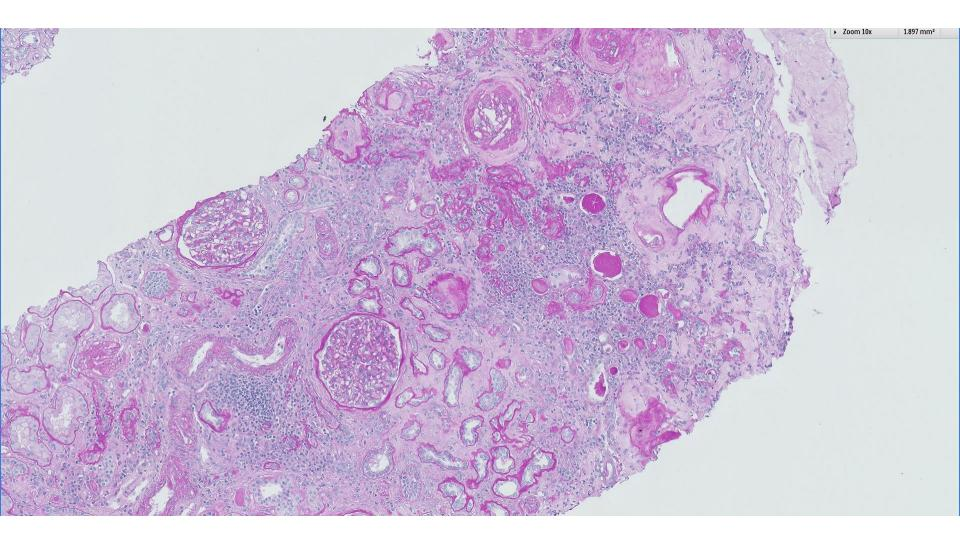

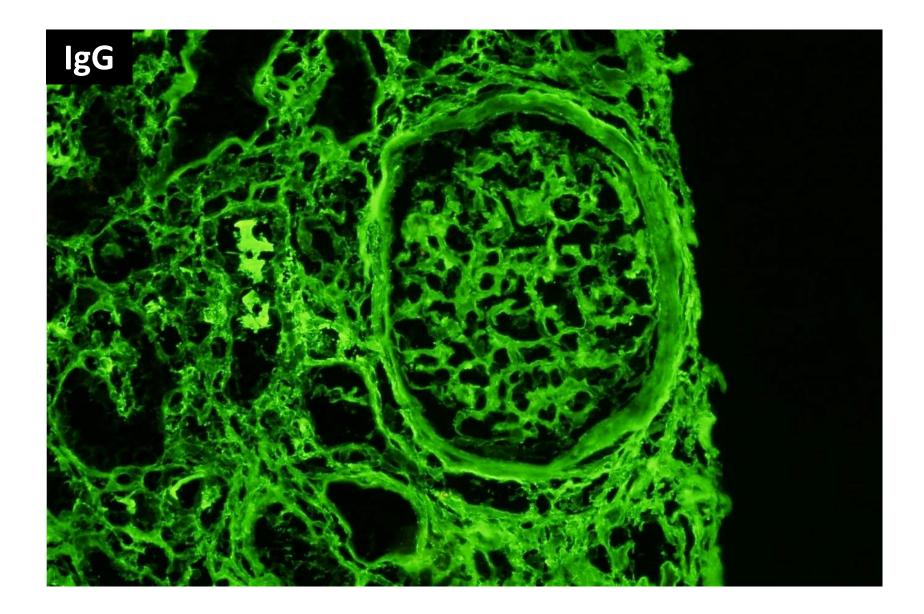

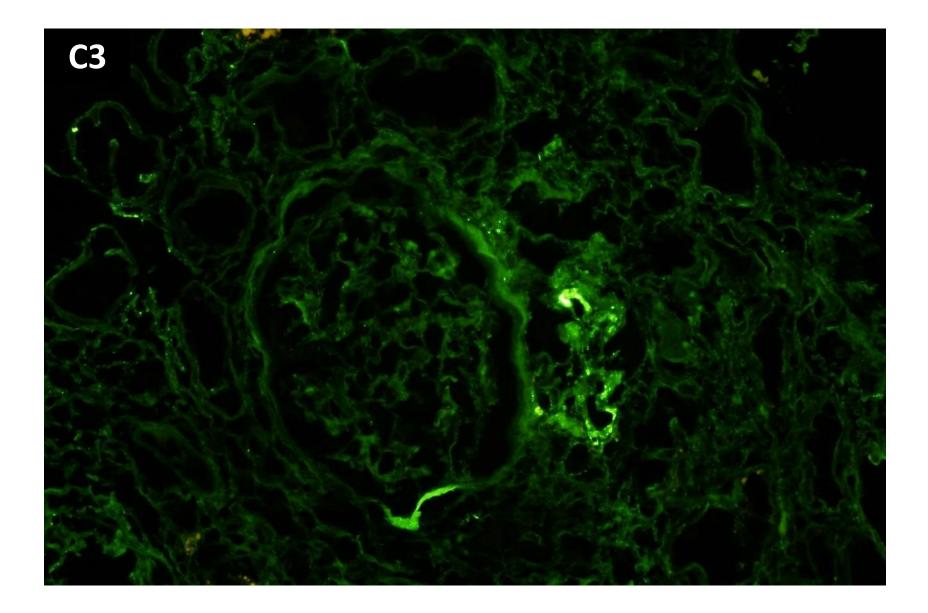



No specimen received for electron microscopy.



PATHOLOGY



Division of Pathology Singapore General Hospital



Department of Renal Medicine Singapore General Hospital







SingHealth DukeNUS





Division of Pathology Singapore General Hospital



Department of Renal Medicine Singapore General Hospital SingHealth DukeNUS

