

Case 71

65 year old Chinese lady, chronic myeloid leukaemia on Imatinib. Presented with haematuria and subnephrotic range proteinuria.



PATHOLOGY



Division of Pathology Singapore General Hospital



Department of Renal Medicine Singapore General Hospital





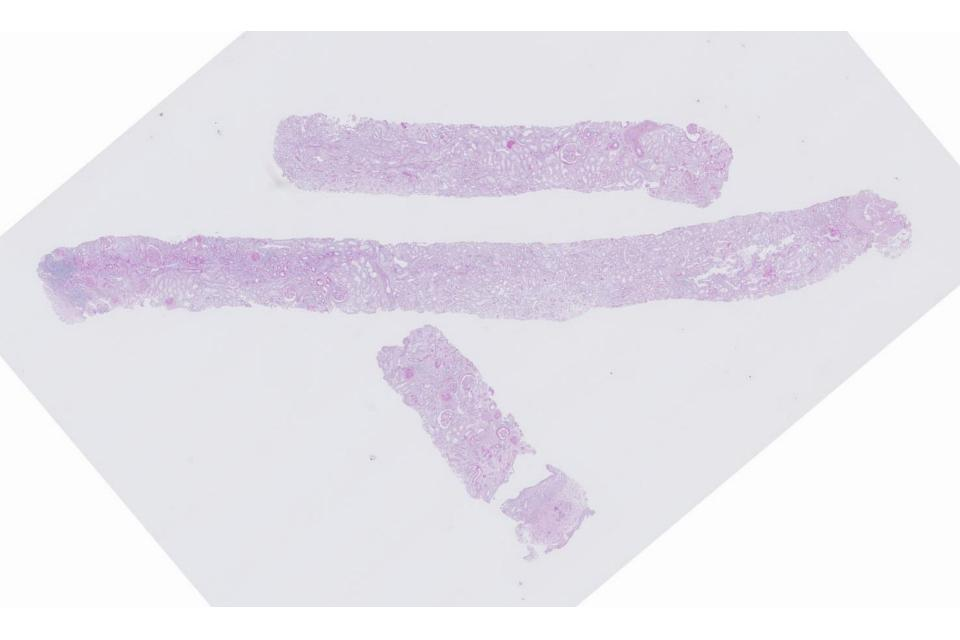

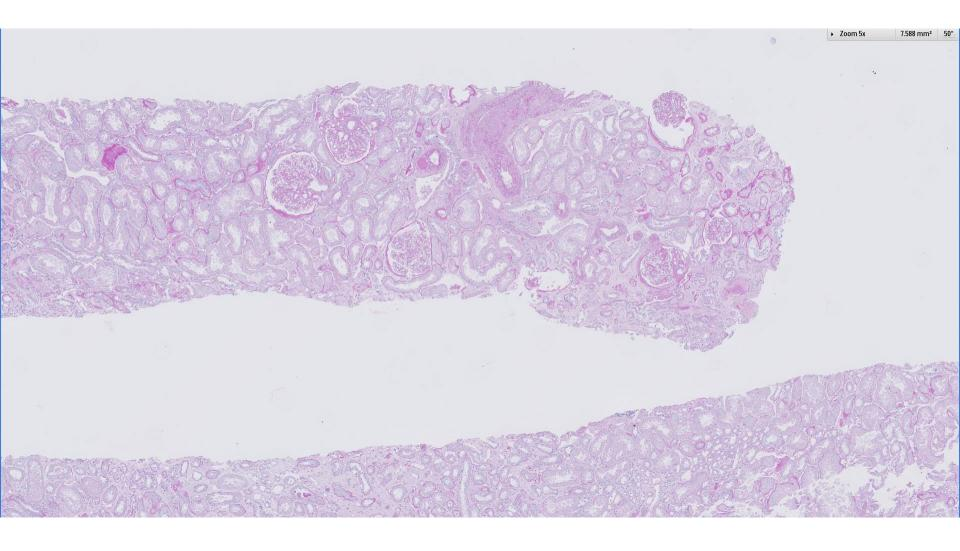

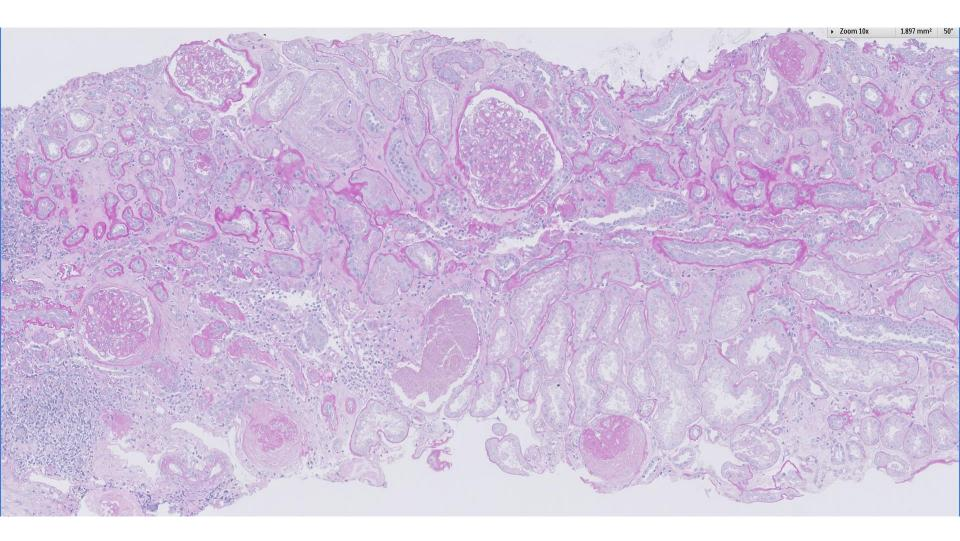

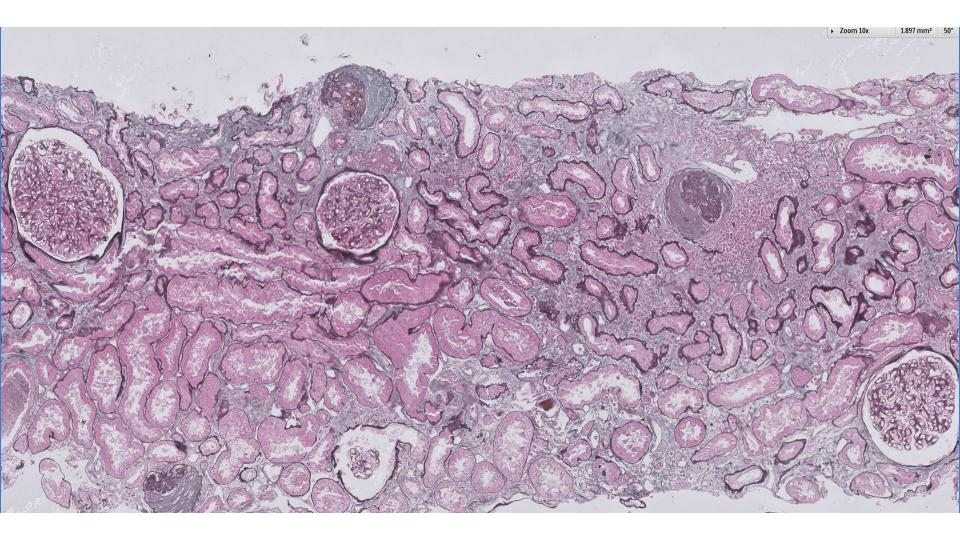

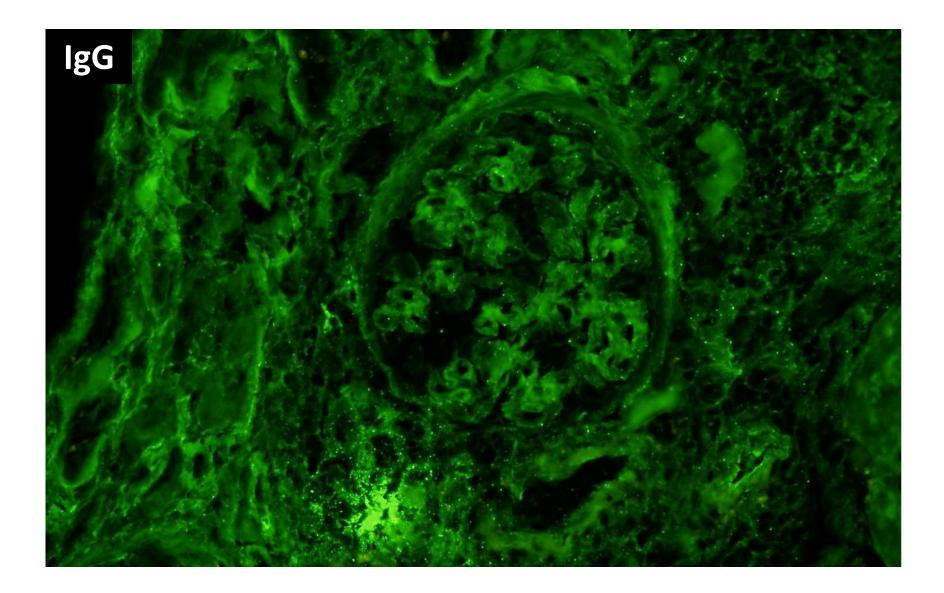

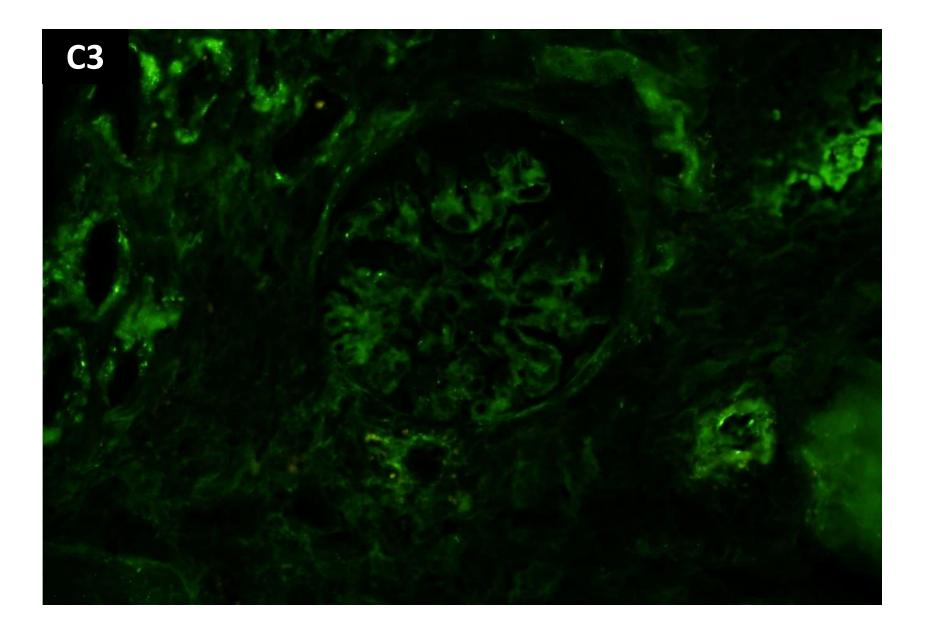

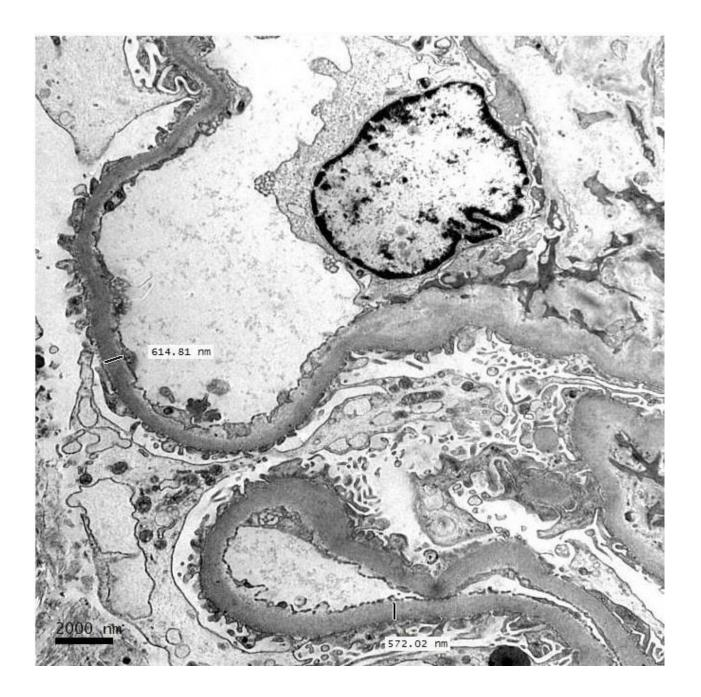

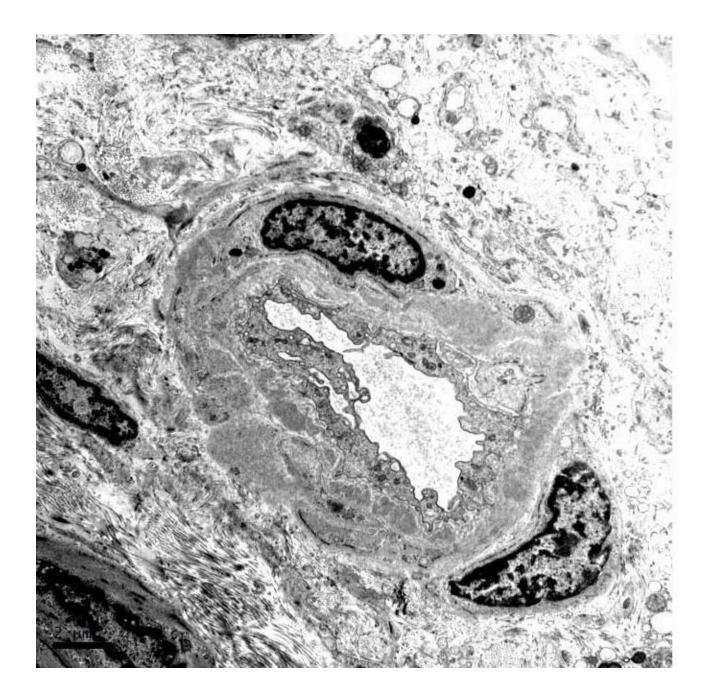



SingHealth DukeNUS





Division of Pathology Singapore General Hospital



Department of Renal Medicine Singapore General Hospital SingHealth DukeNUS

