

Case 56

29 year old Malay lady with repeated episodes of pyelonephritis and cystitis. Accelerated decline of GFR with hypertension and nephrotic range proteinuria.



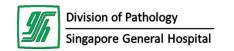

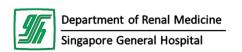



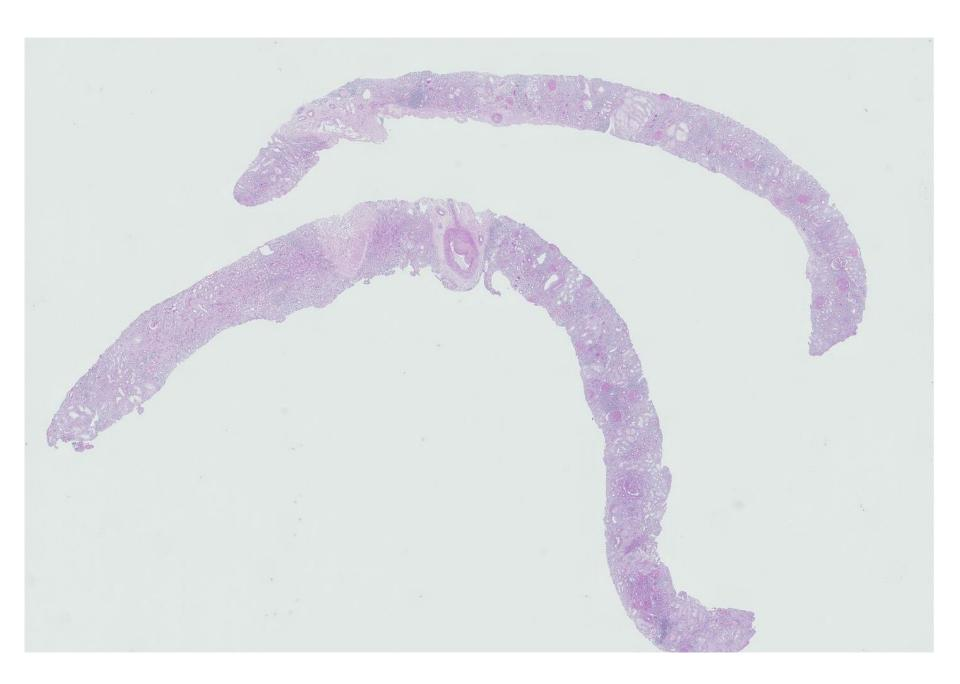

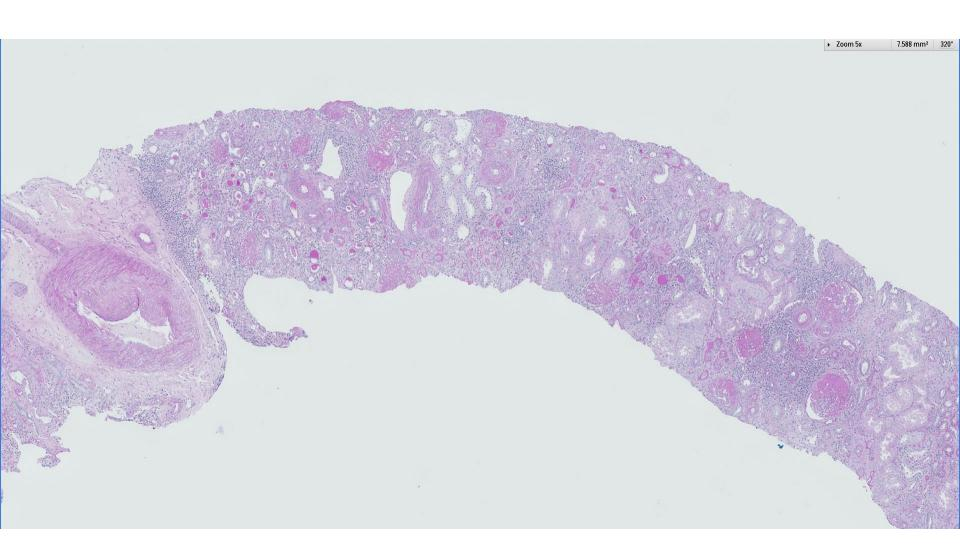

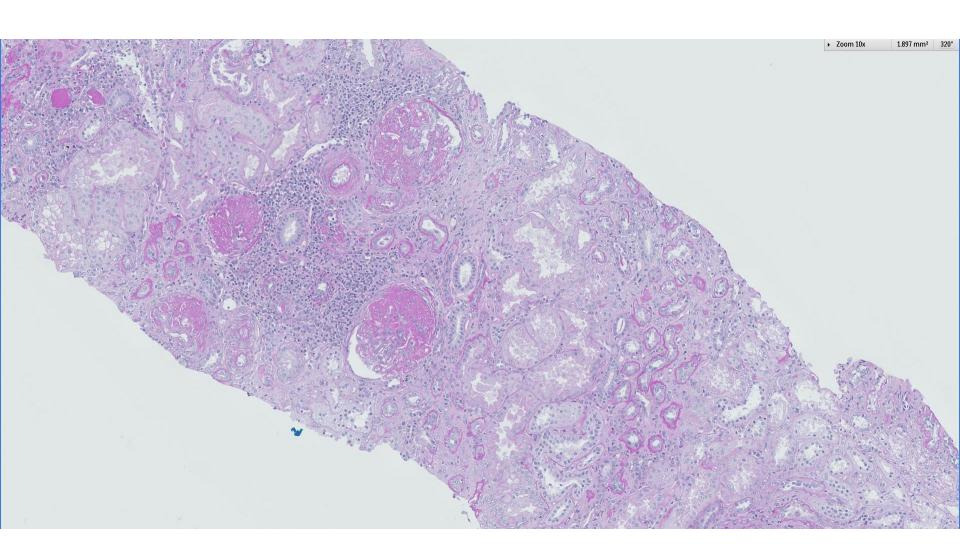

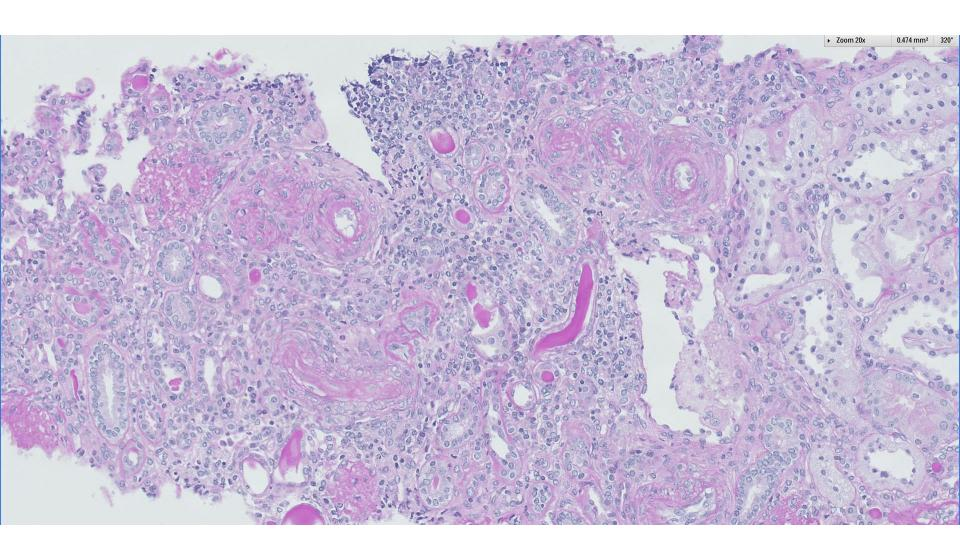

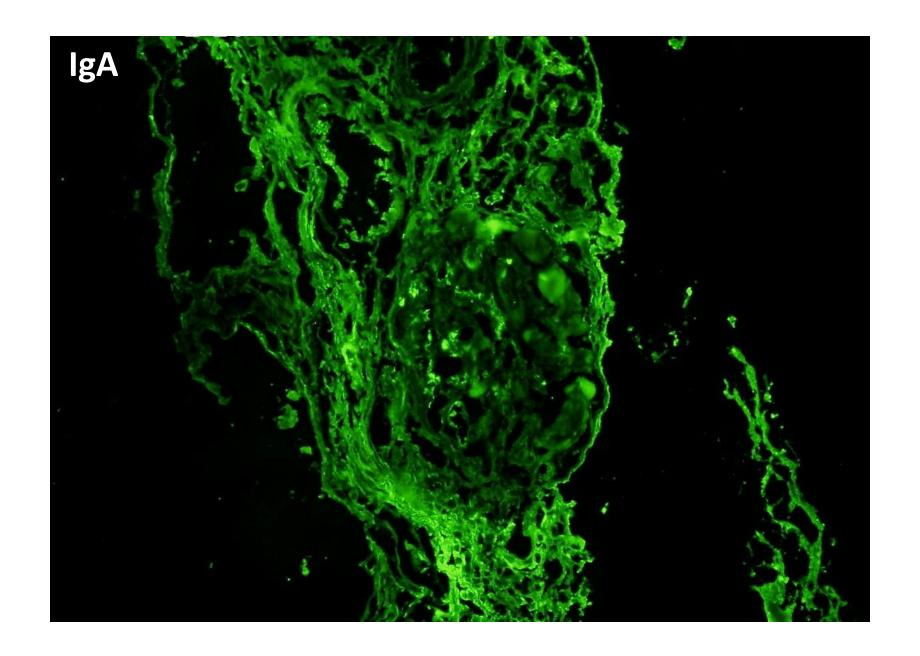

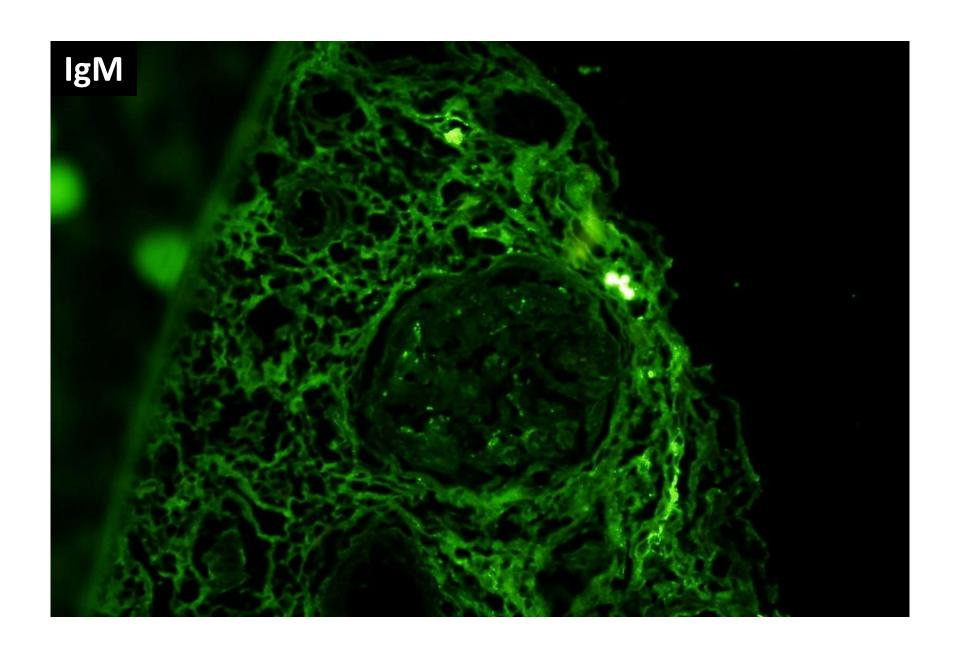

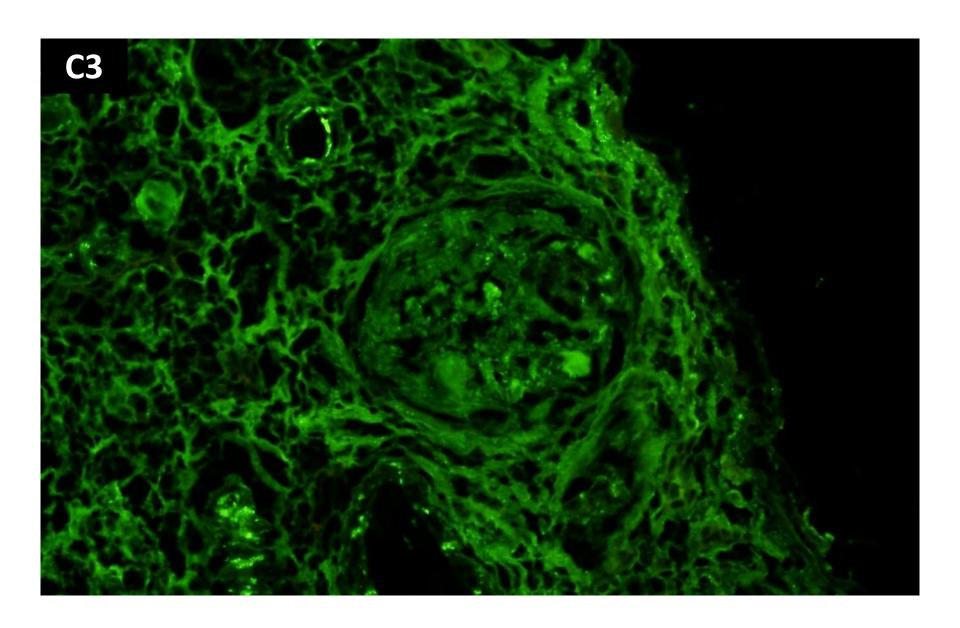



No glomeruli were present in the tissue received for electron microscopy.

No ultrastructural studies performed.



















