

Case 54

28 year old female with diabetes. Presented with nephrotic syndrome.



PATHOLOGY



Division of Pathology Singapore General Hospital



Department of Renal Medicine Singapore General Hospital





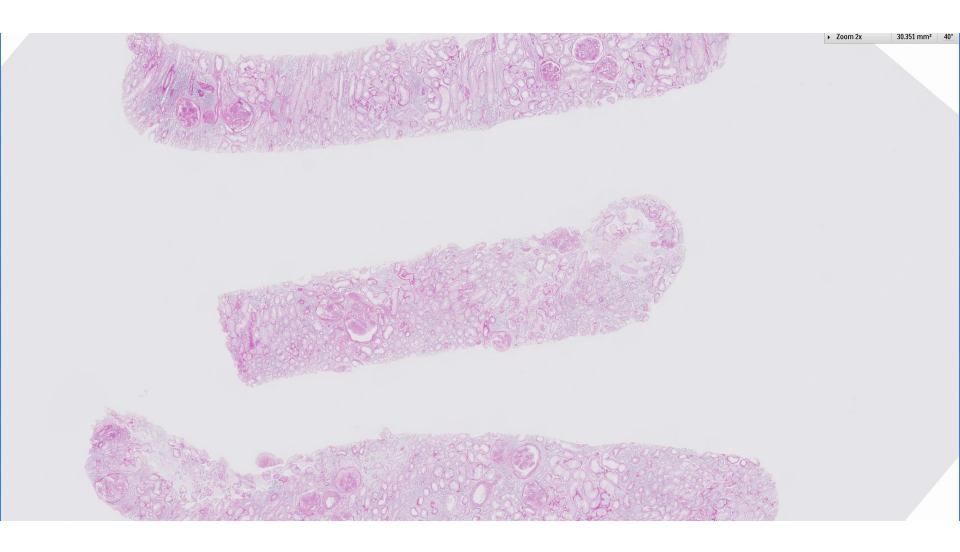

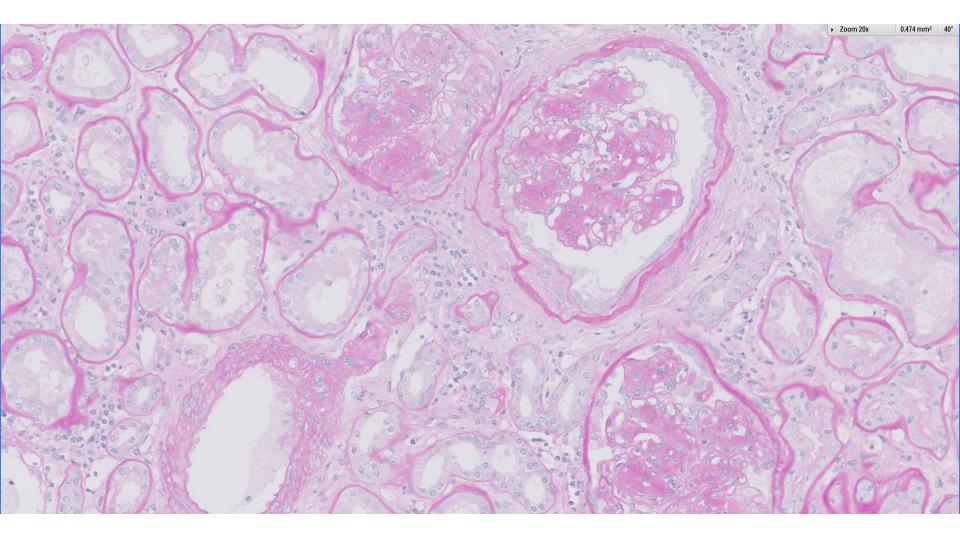

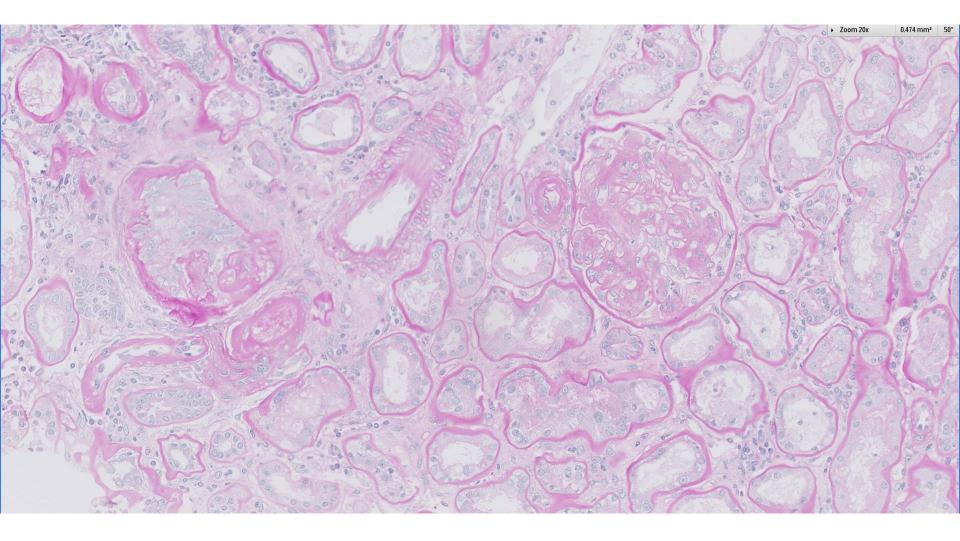

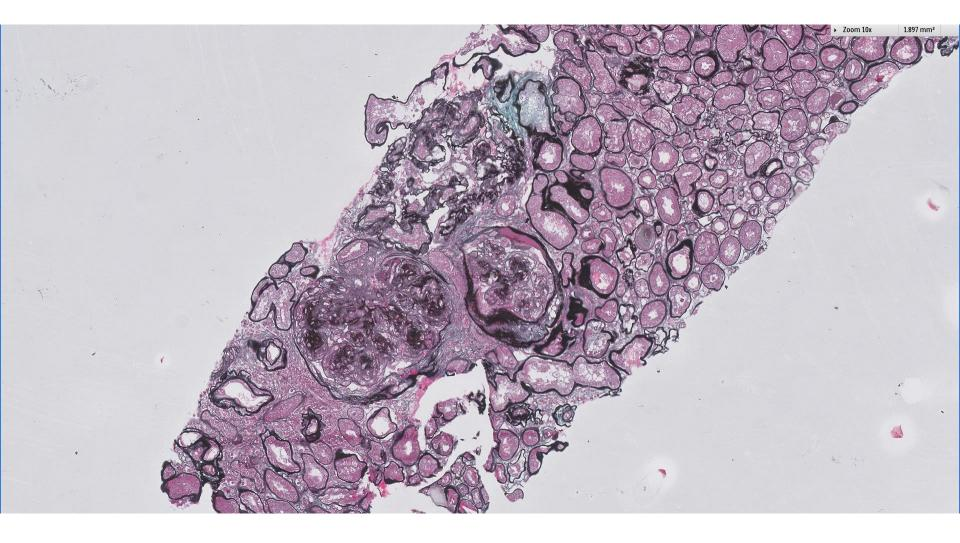

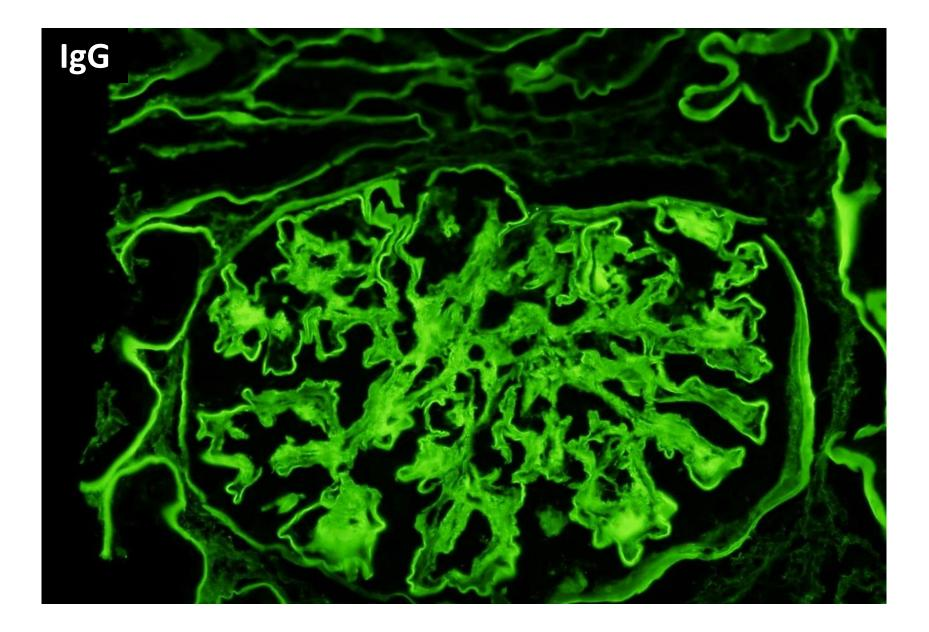

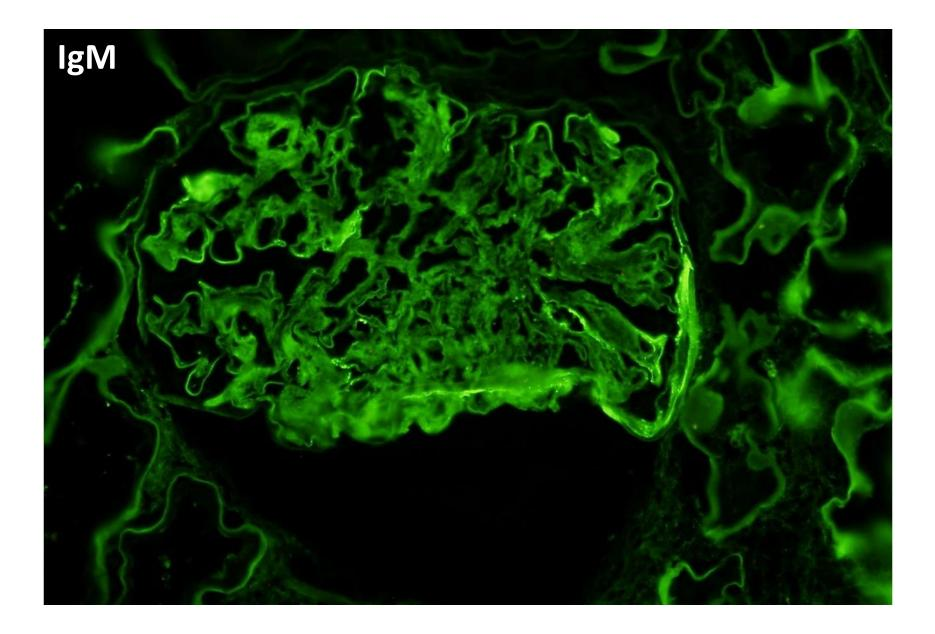

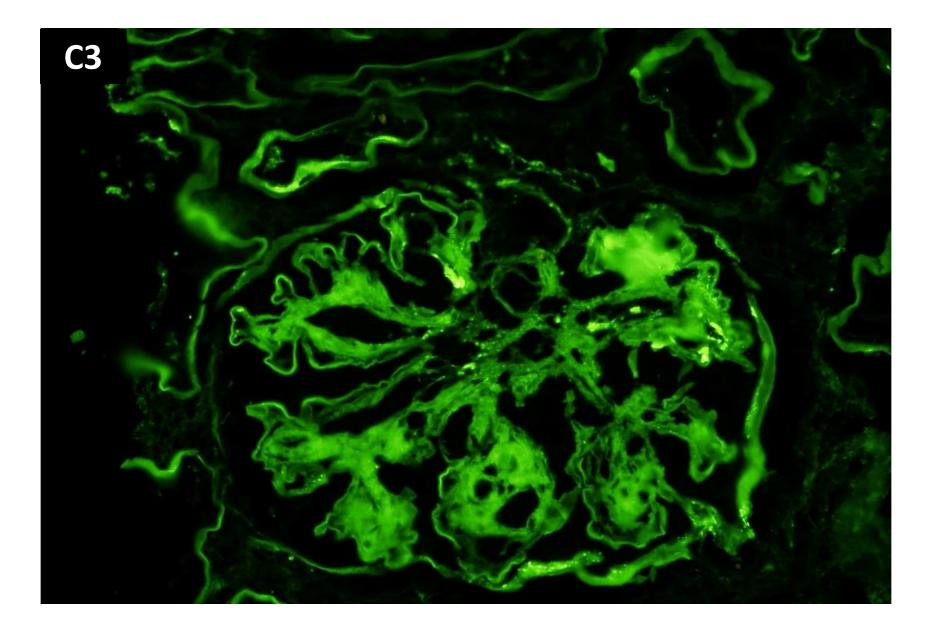

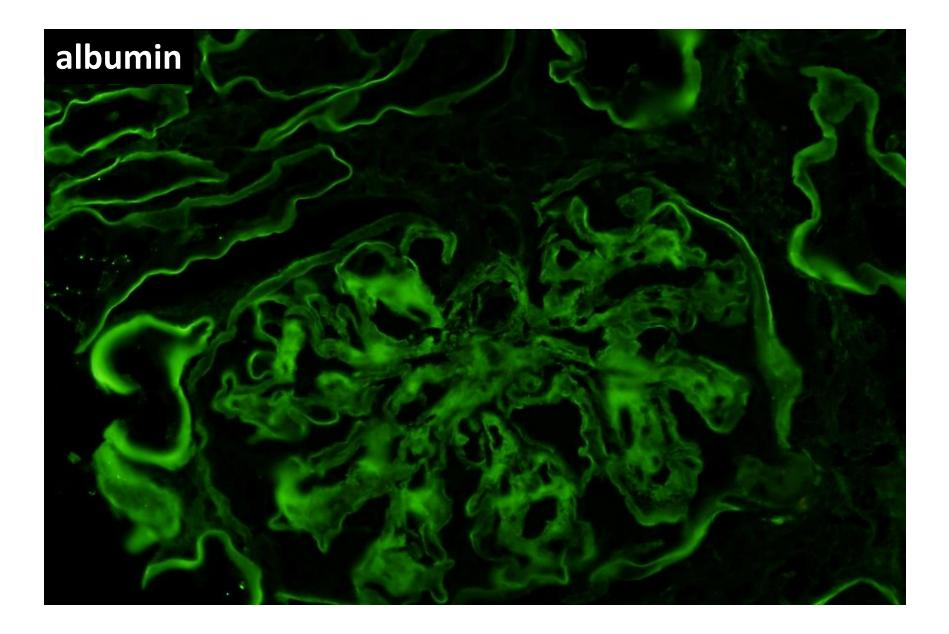

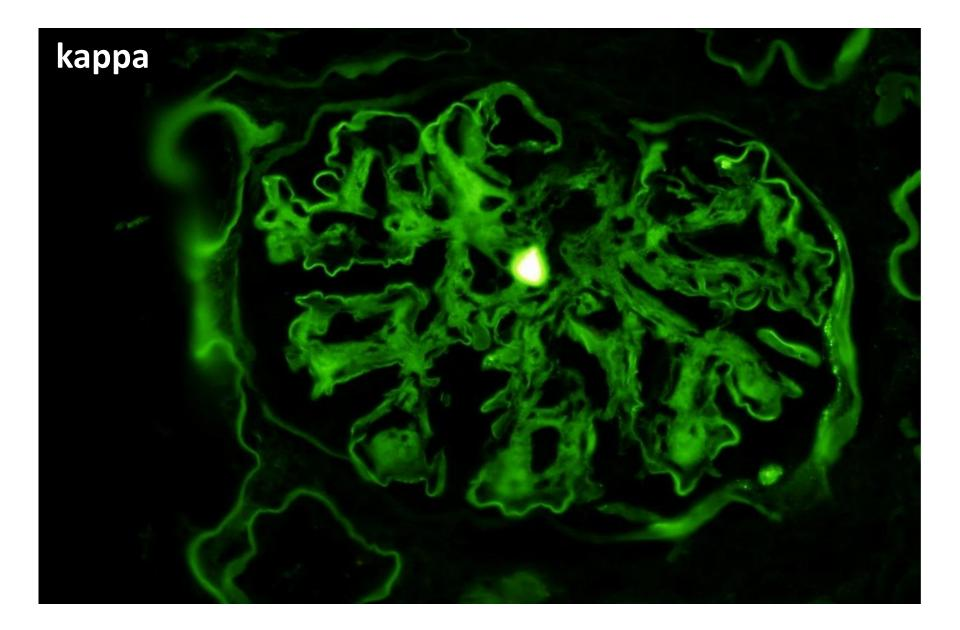

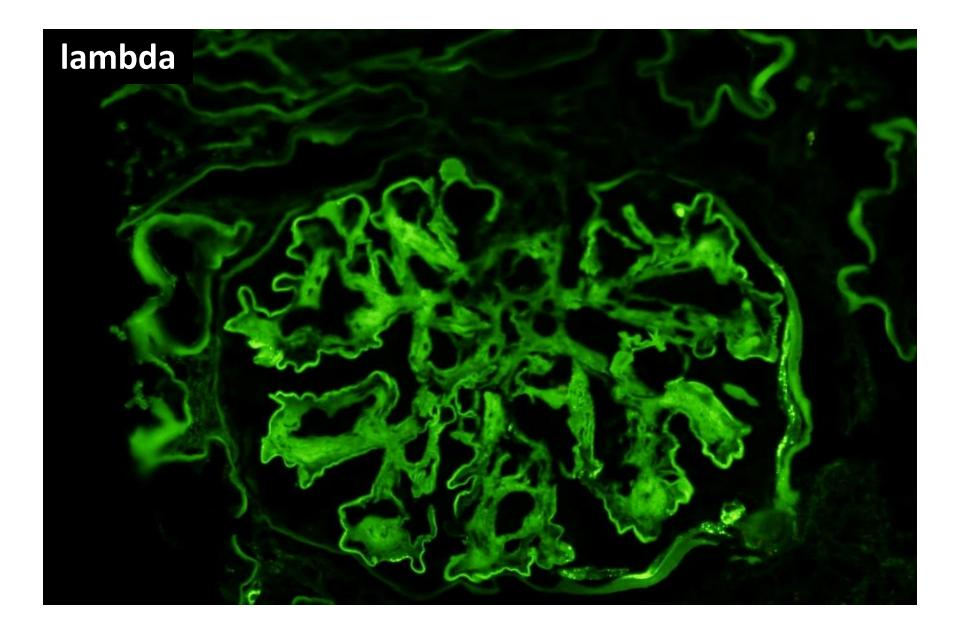

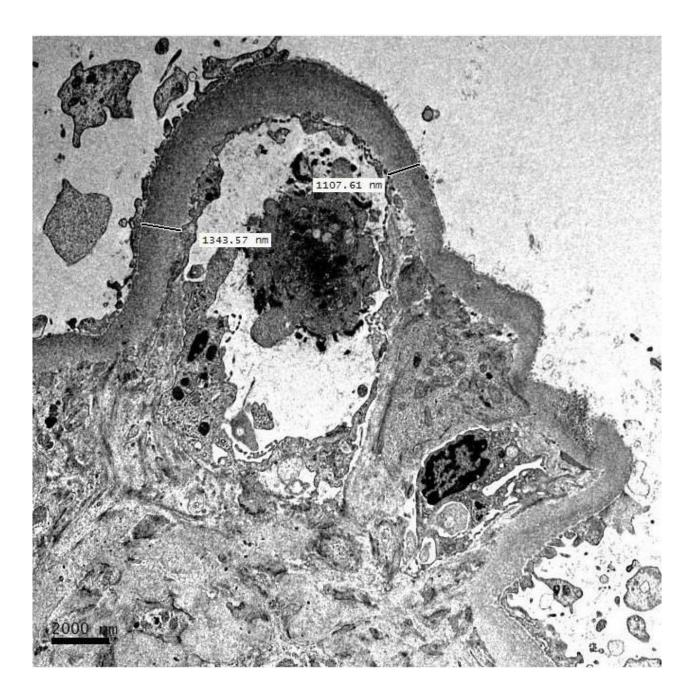

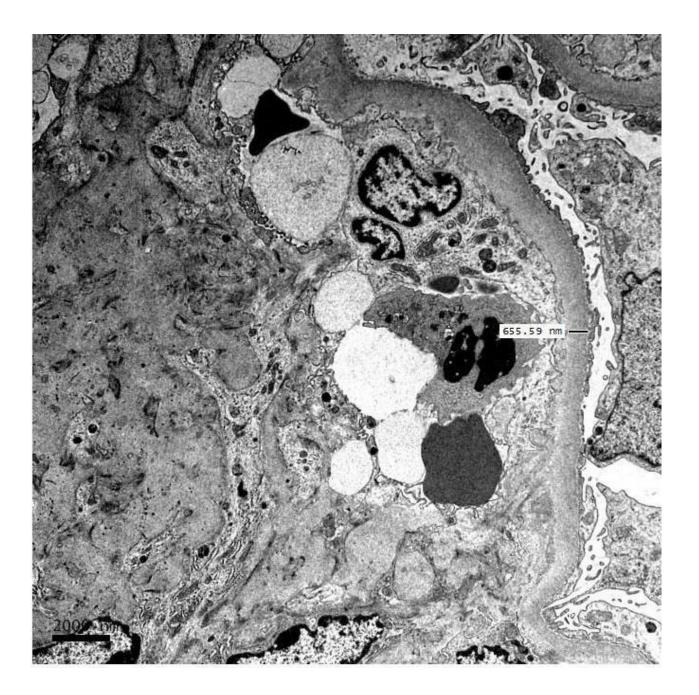

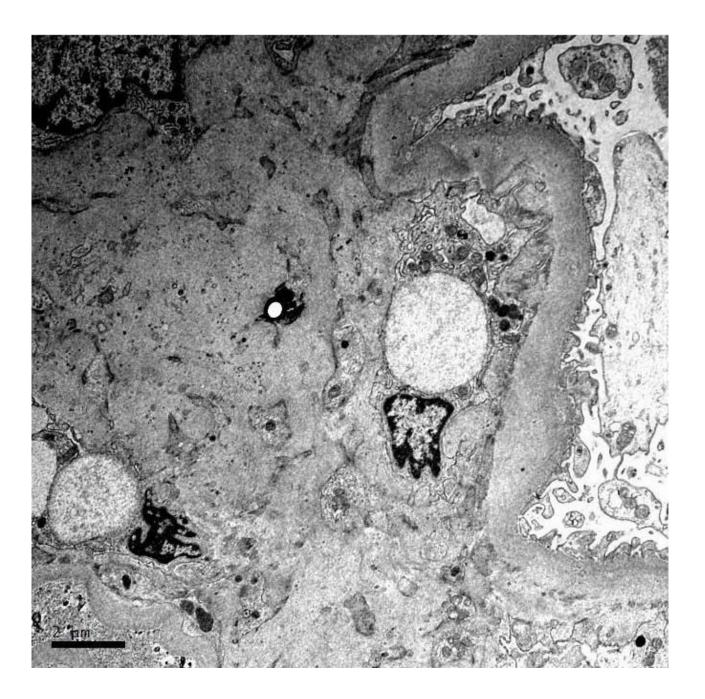



SingHealth DukeNUS





Division of Pathology Singapore General Hospital



Department of Renal Medicine Singapore General Hospital SingHealth DukeNUS

