

Case 46

68 year old female diagnosed with proteinuria TUP 2.8 g/24hours and normal renal function. Autoimmune and virology markers are negative.



PATHOLOGY



Division of Pathology Singapore General Hospital



Department of Renal Medicine Singapore General Hospital





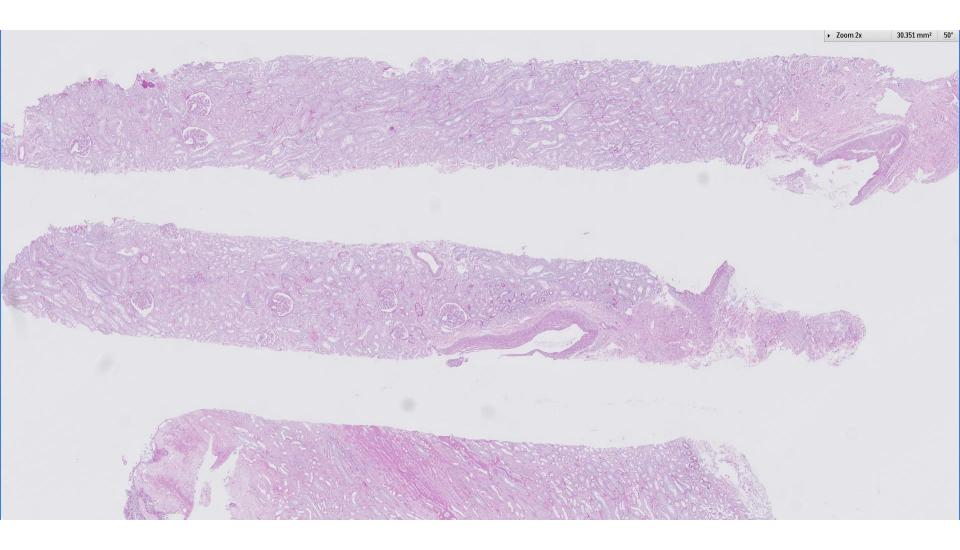

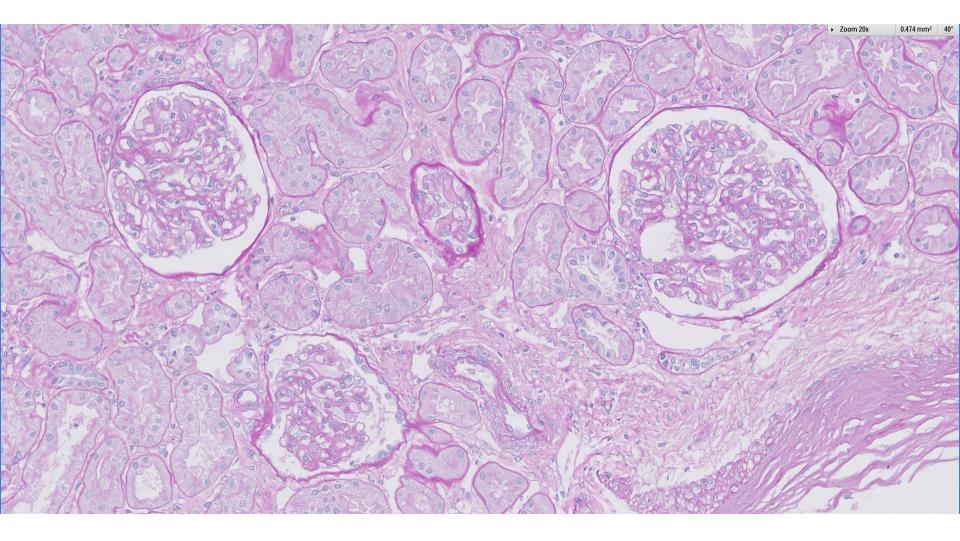

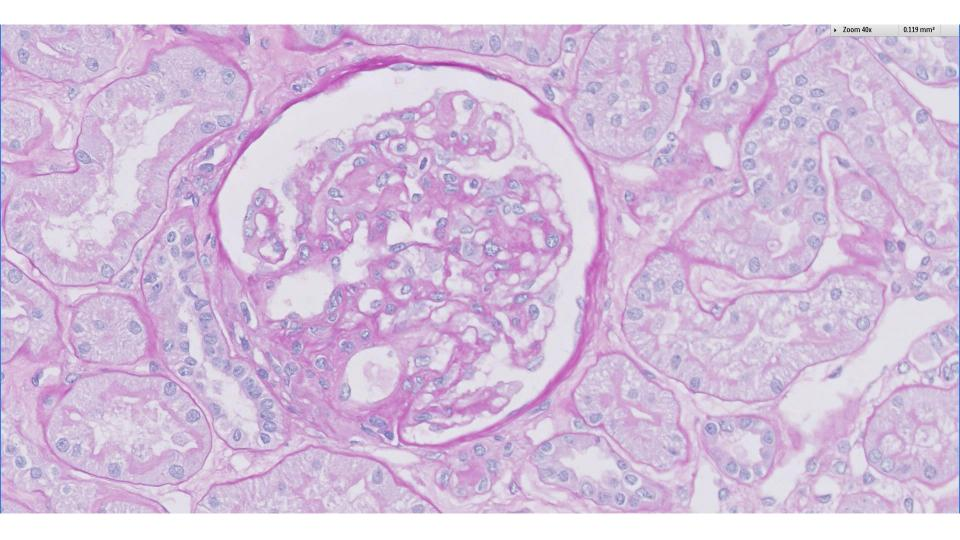

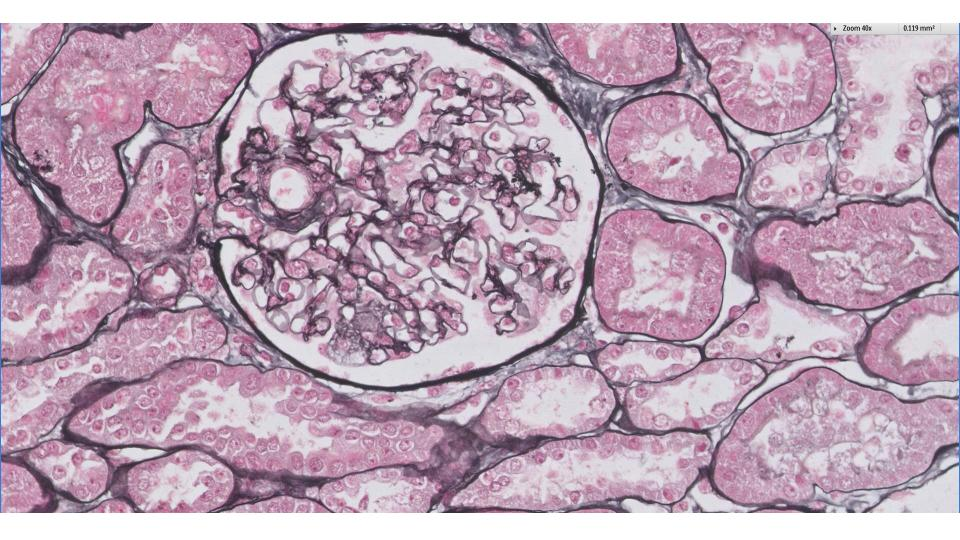

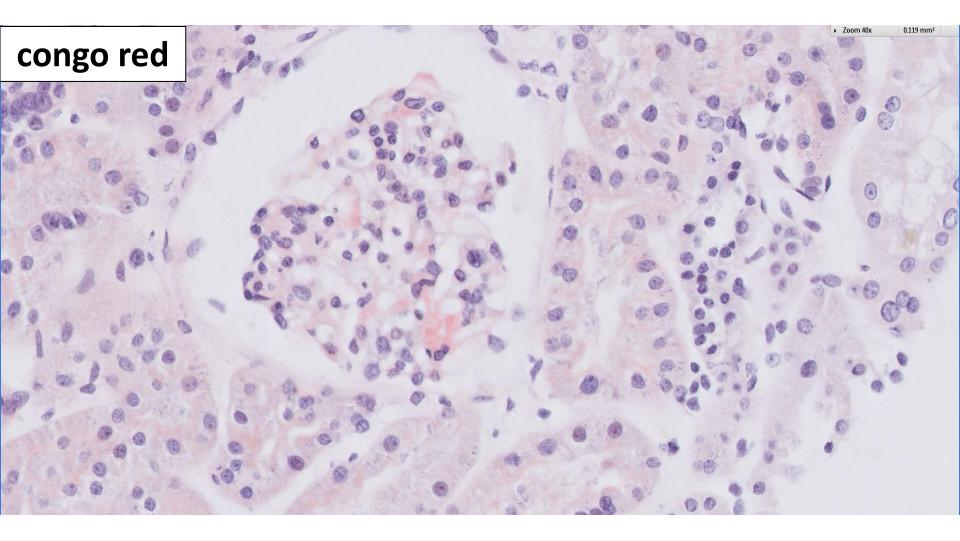

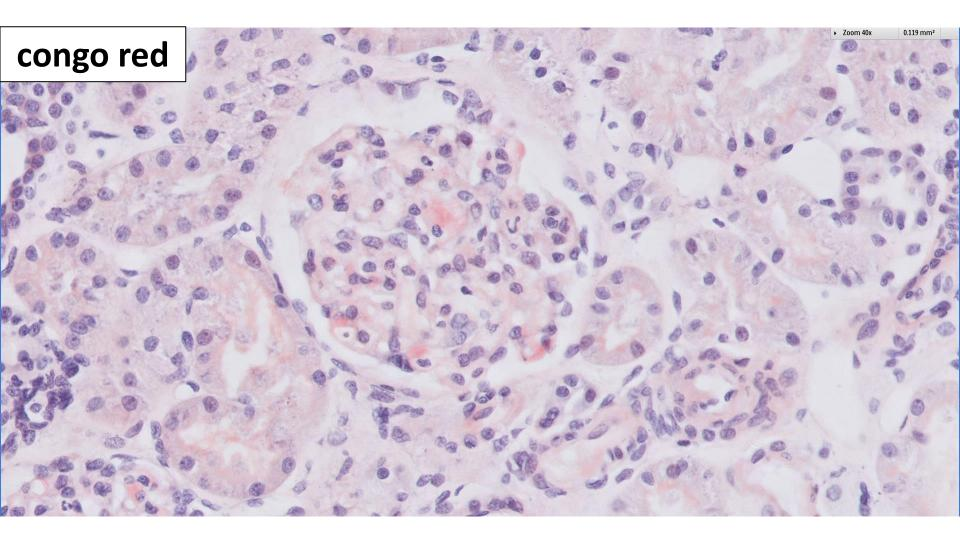

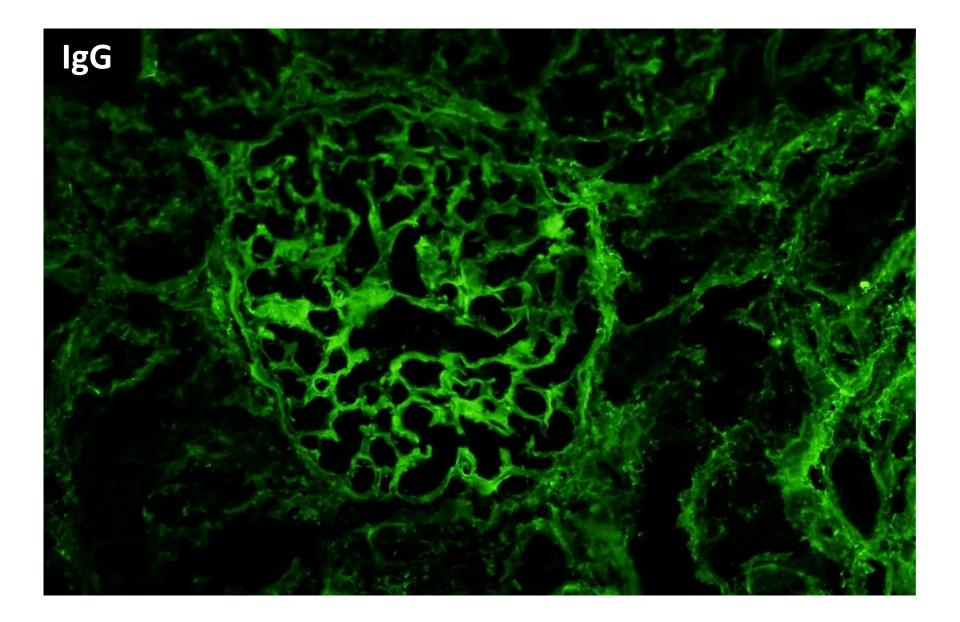

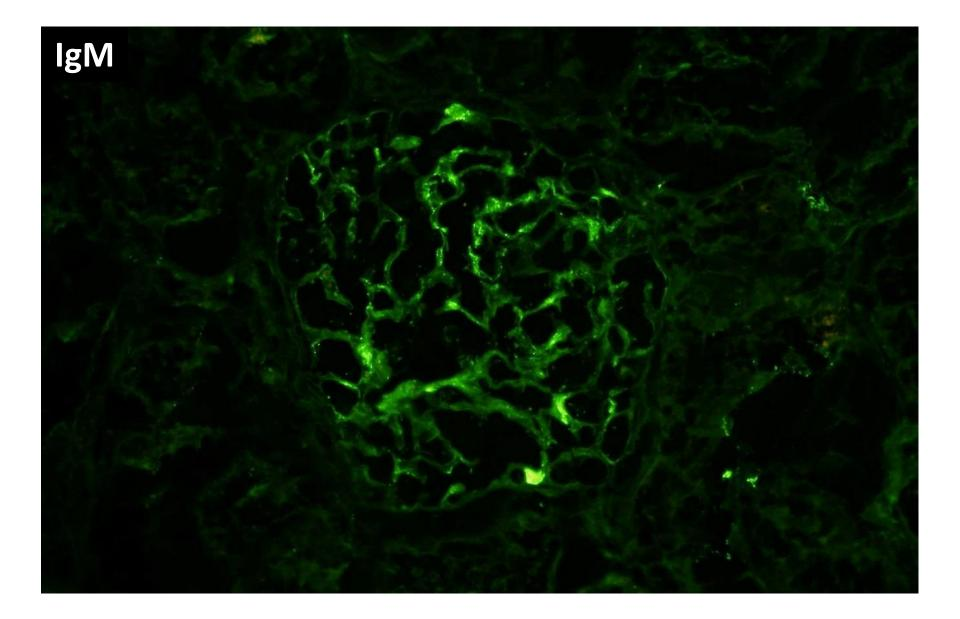

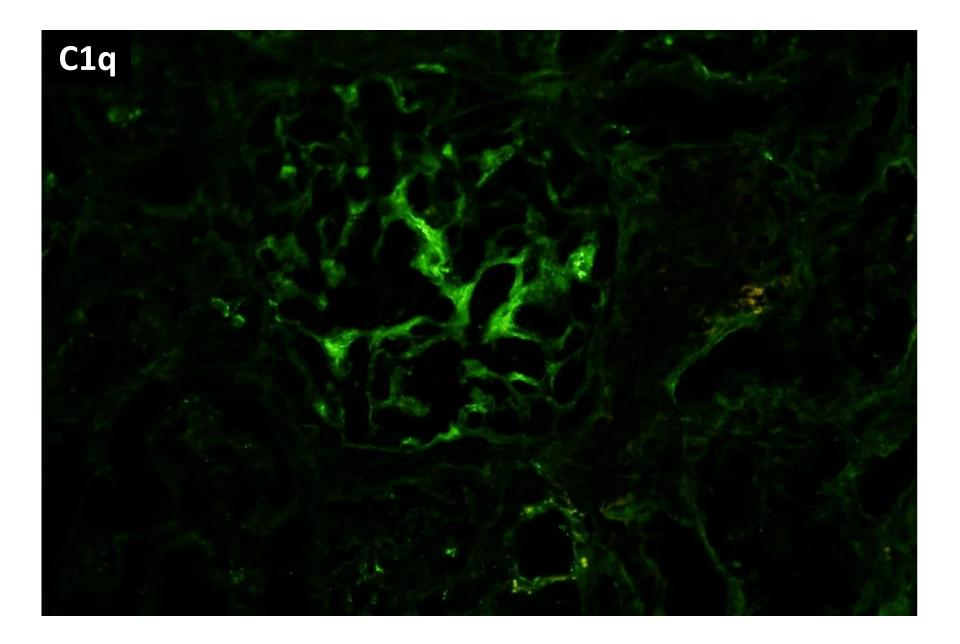

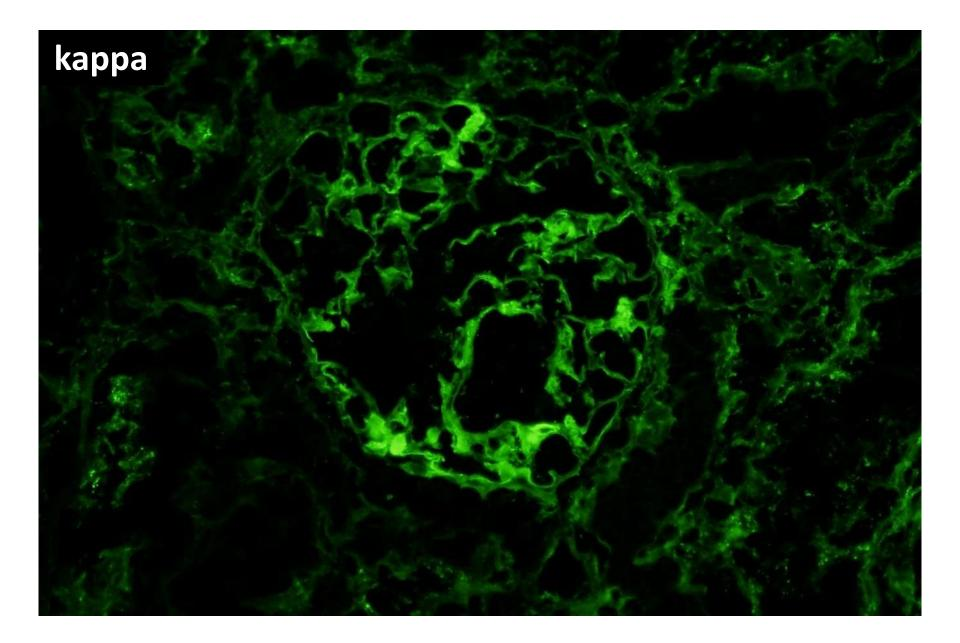

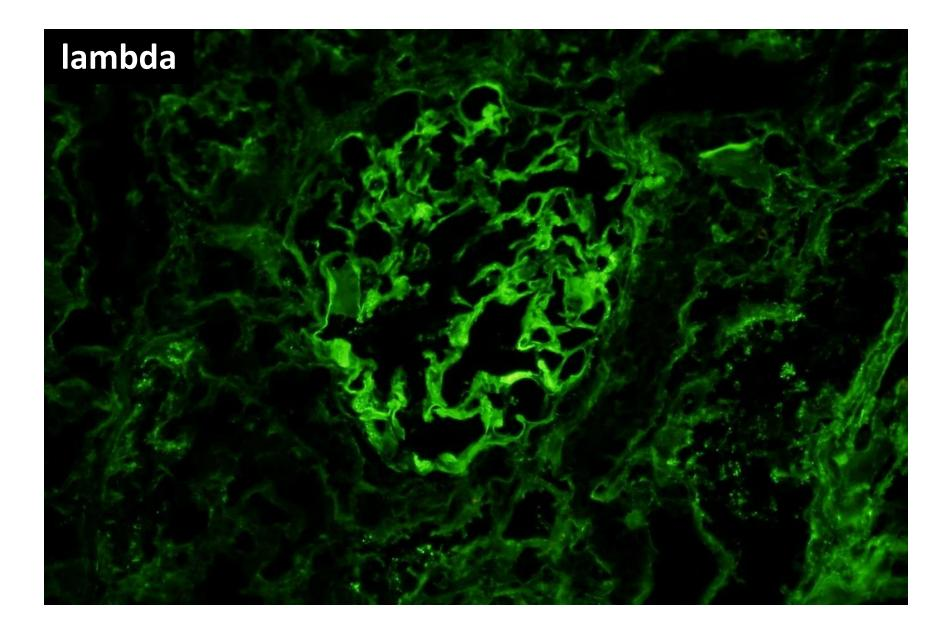

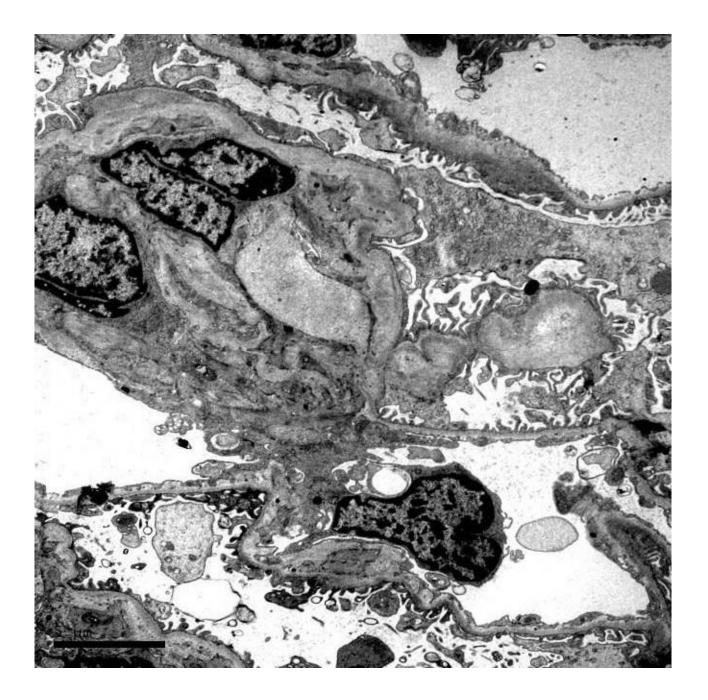

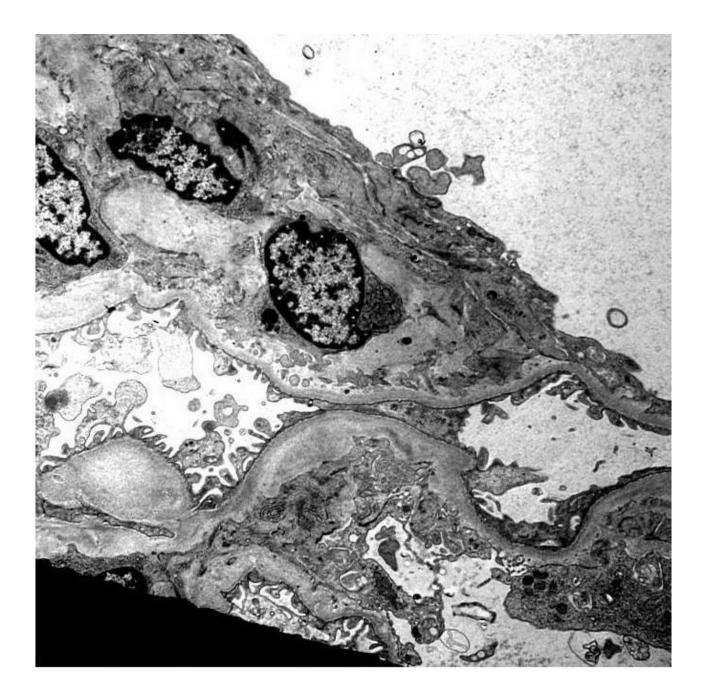

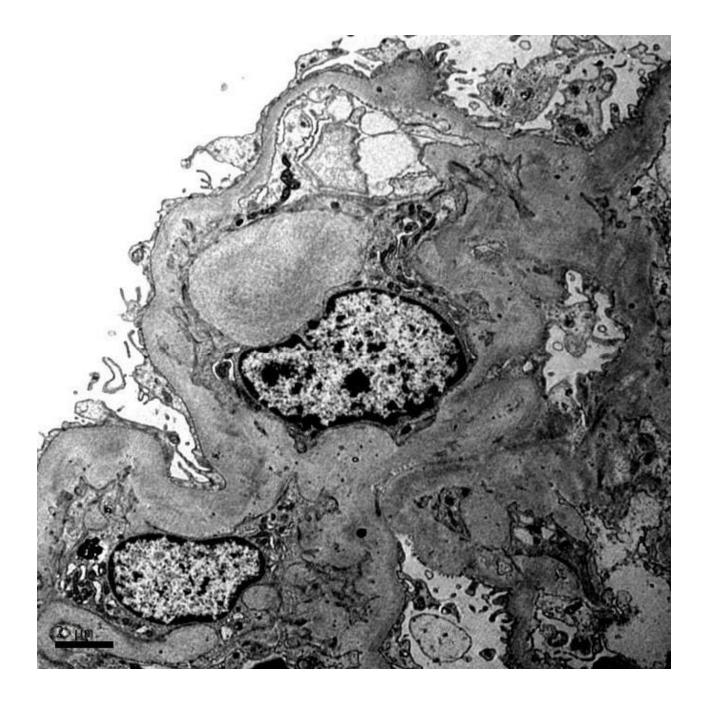





SingHealth DukeNUS





Division of Pathology Singapore General Hospital



Department of Renal Medicine Singapore General Hospital SingHealth DukeNUS

