

Case 44

48 year old female presented with nephritic syndrome.



PATHOLOGY



Division of Pathology Singapore General Hospital



Department of Renal Medicine Singapore General Hospital





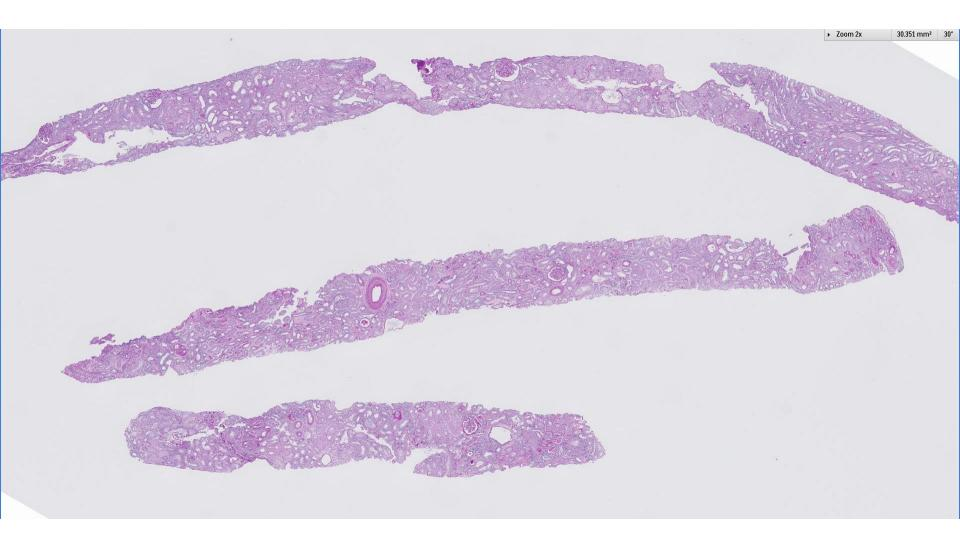

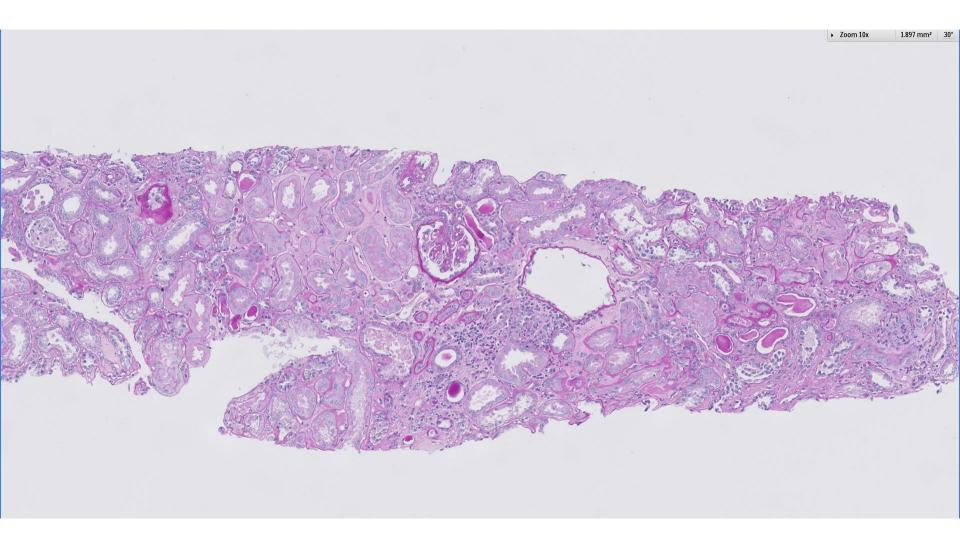

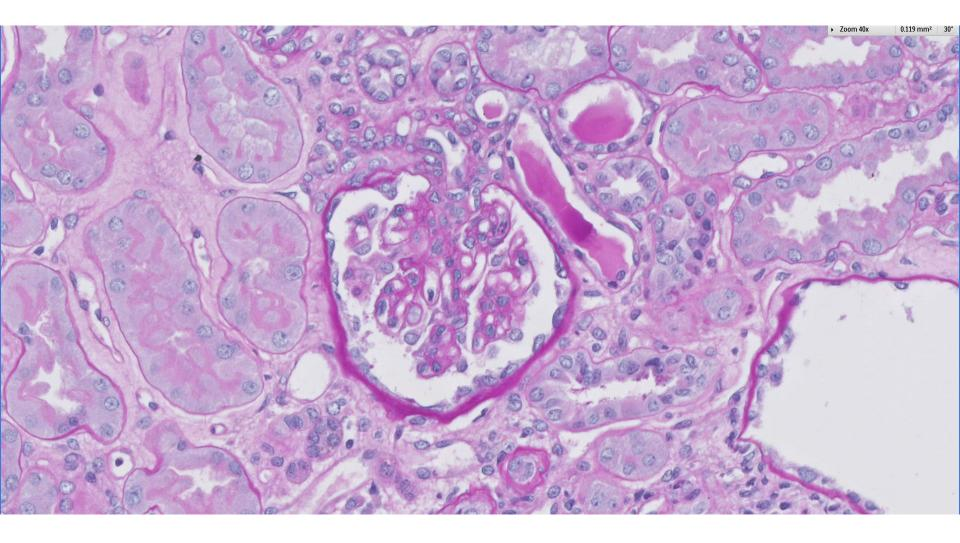

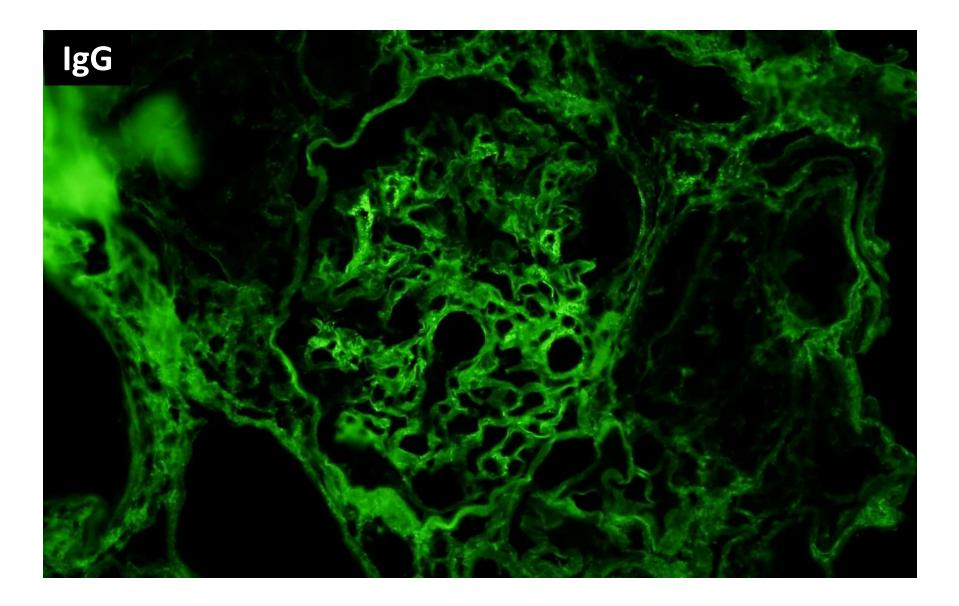

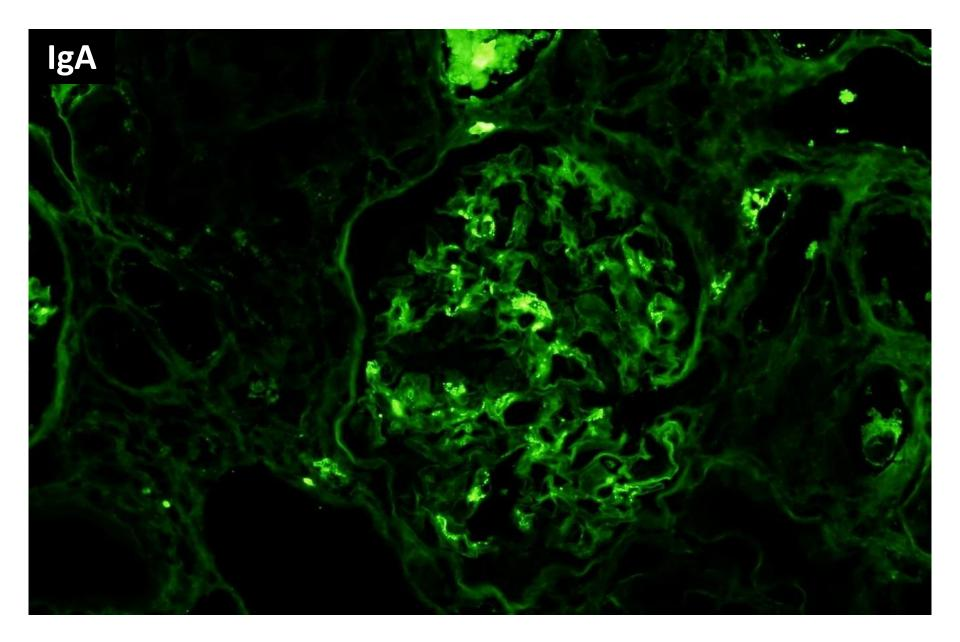

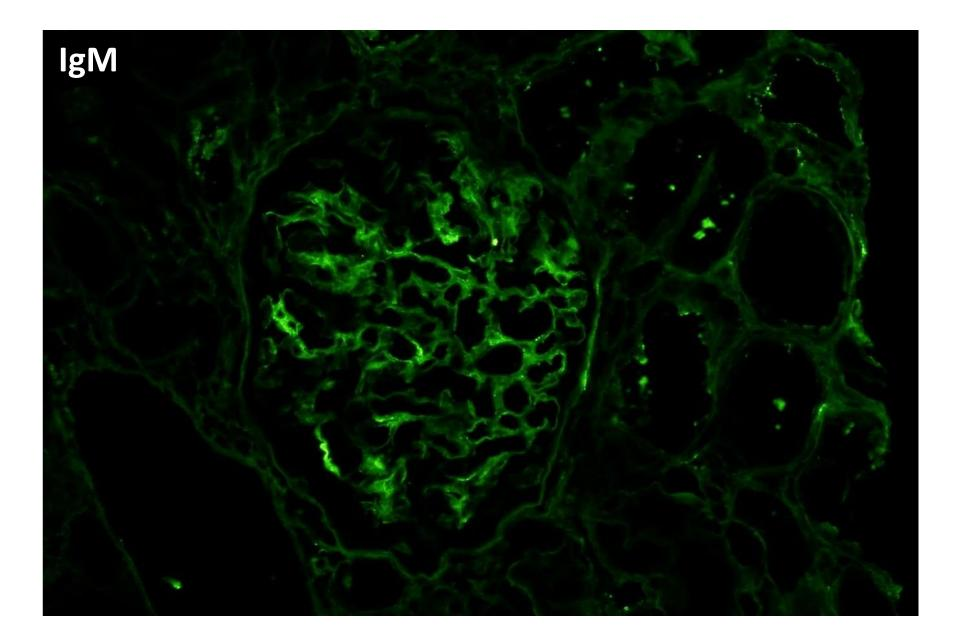

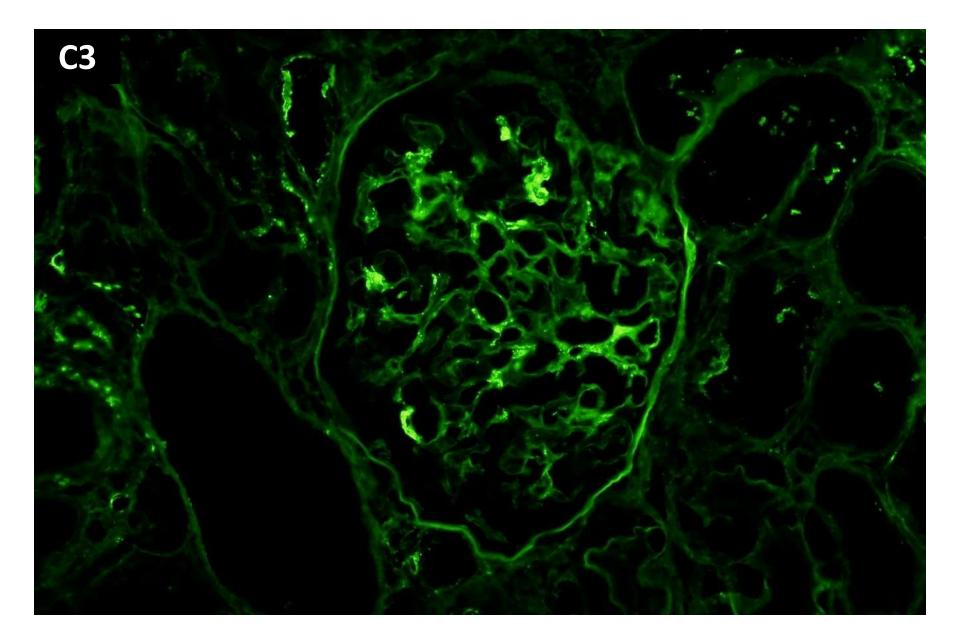

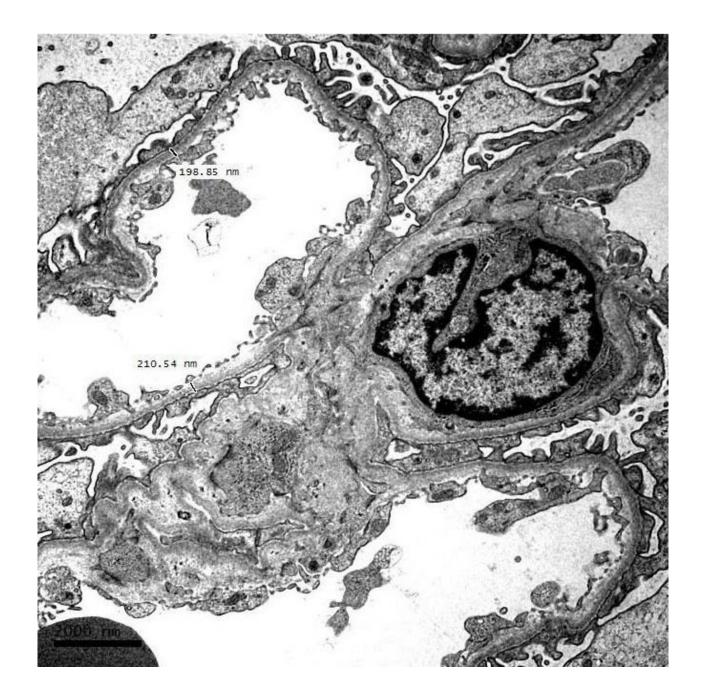

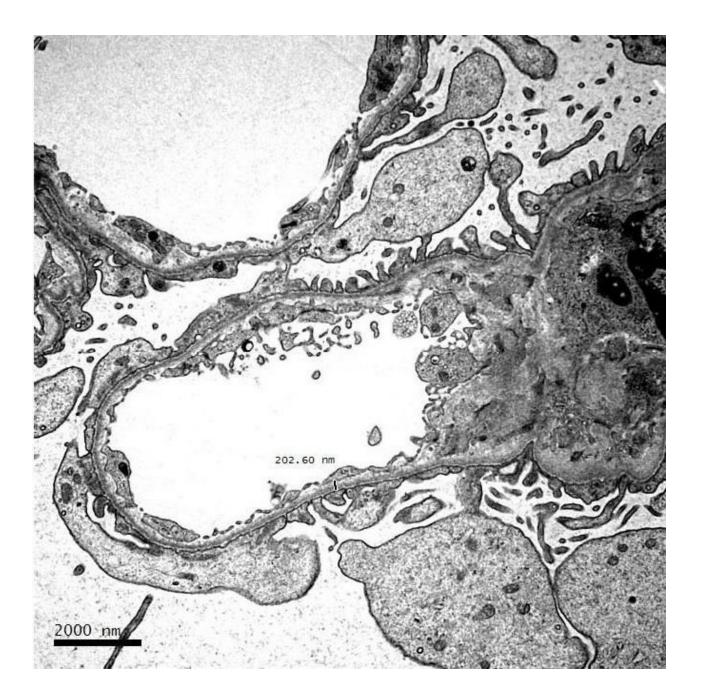

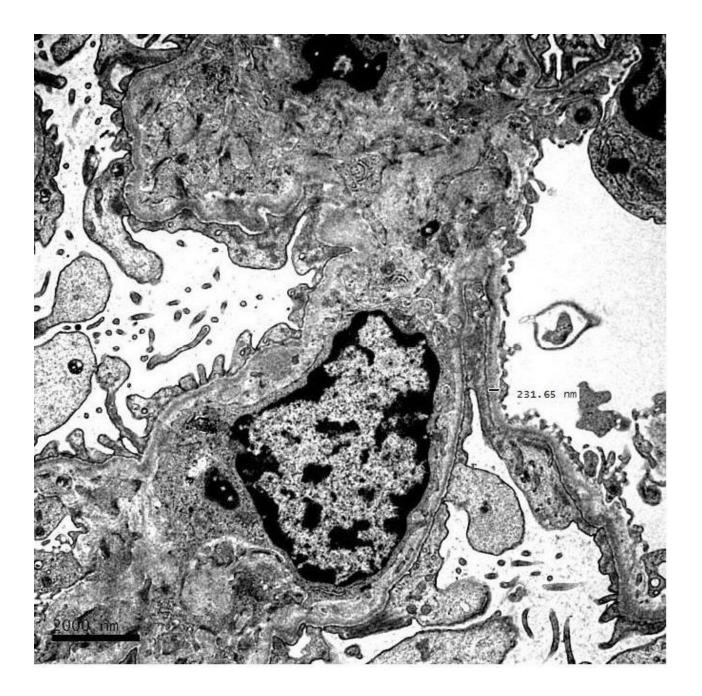

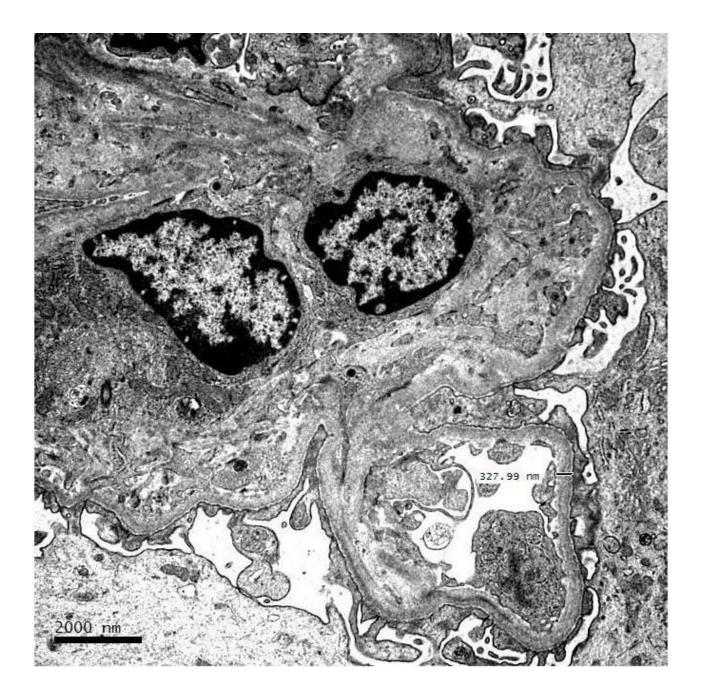

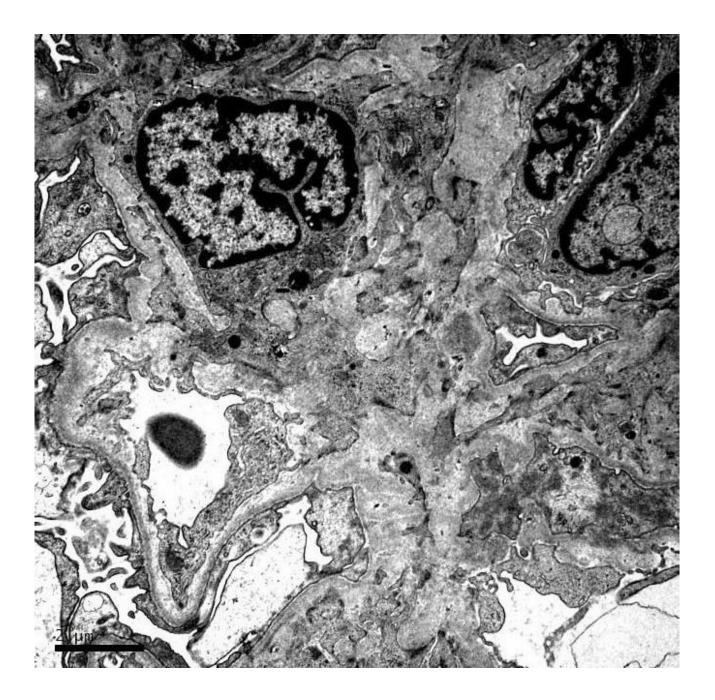



SingHealth DukeNUS





Division of Pathology Singapore General Hospital



Department of Renal Medicine Singapore General Hospital SingHealth DukeNUS

