Case 35

55 year old female with SLE and increasing proteinuria.



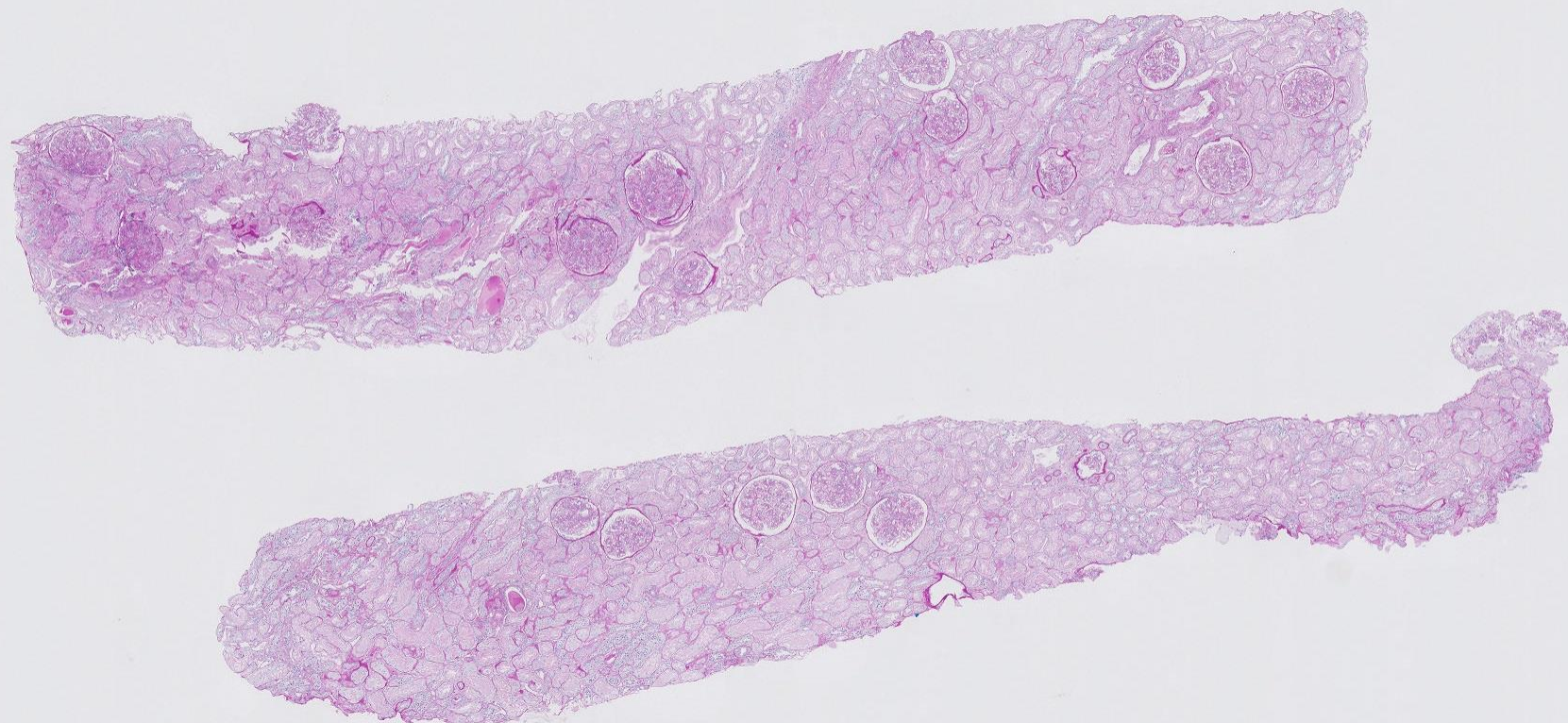

► Zoom 40x

0.119 mm²



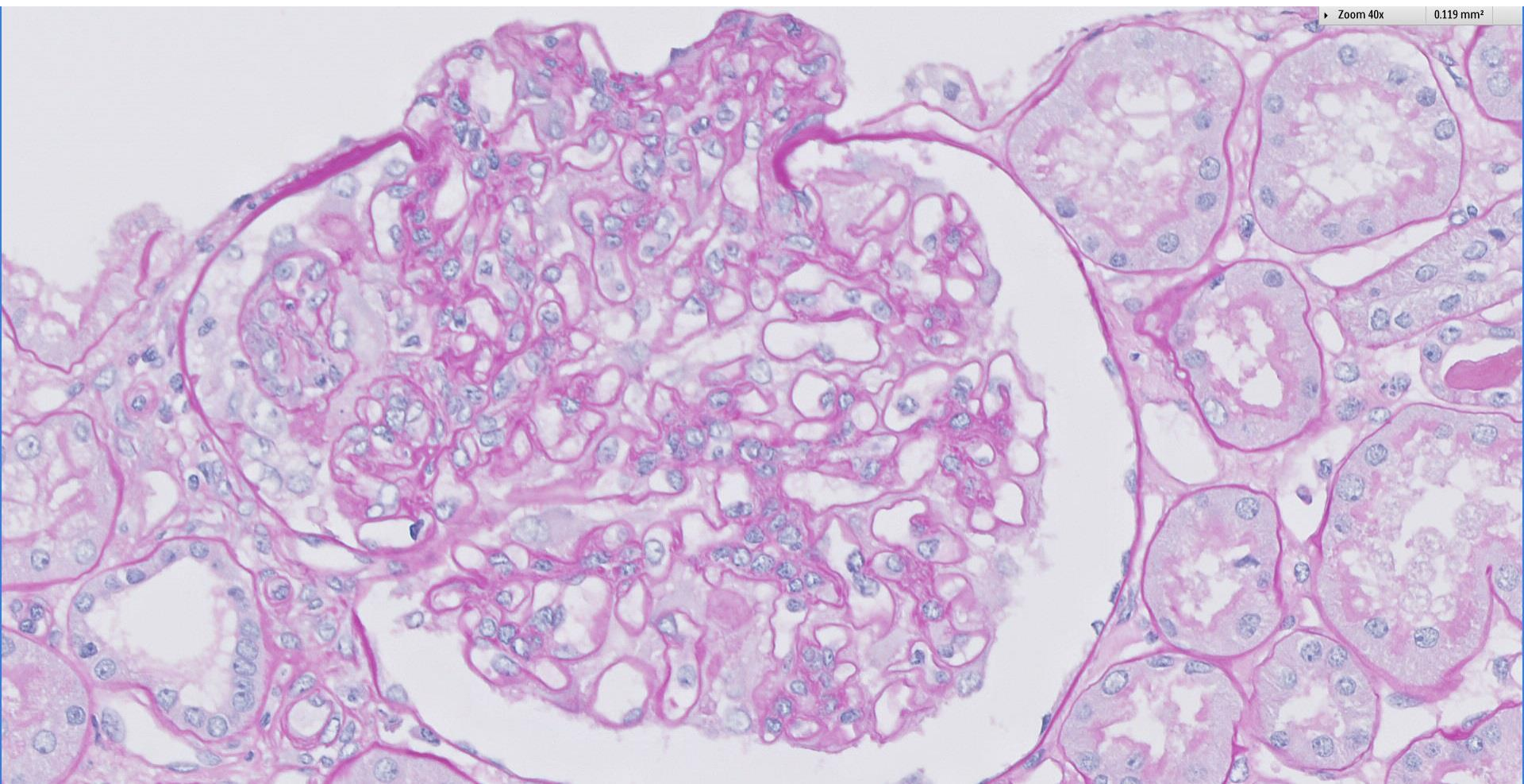

► Zoom 20x

0.474 mm²

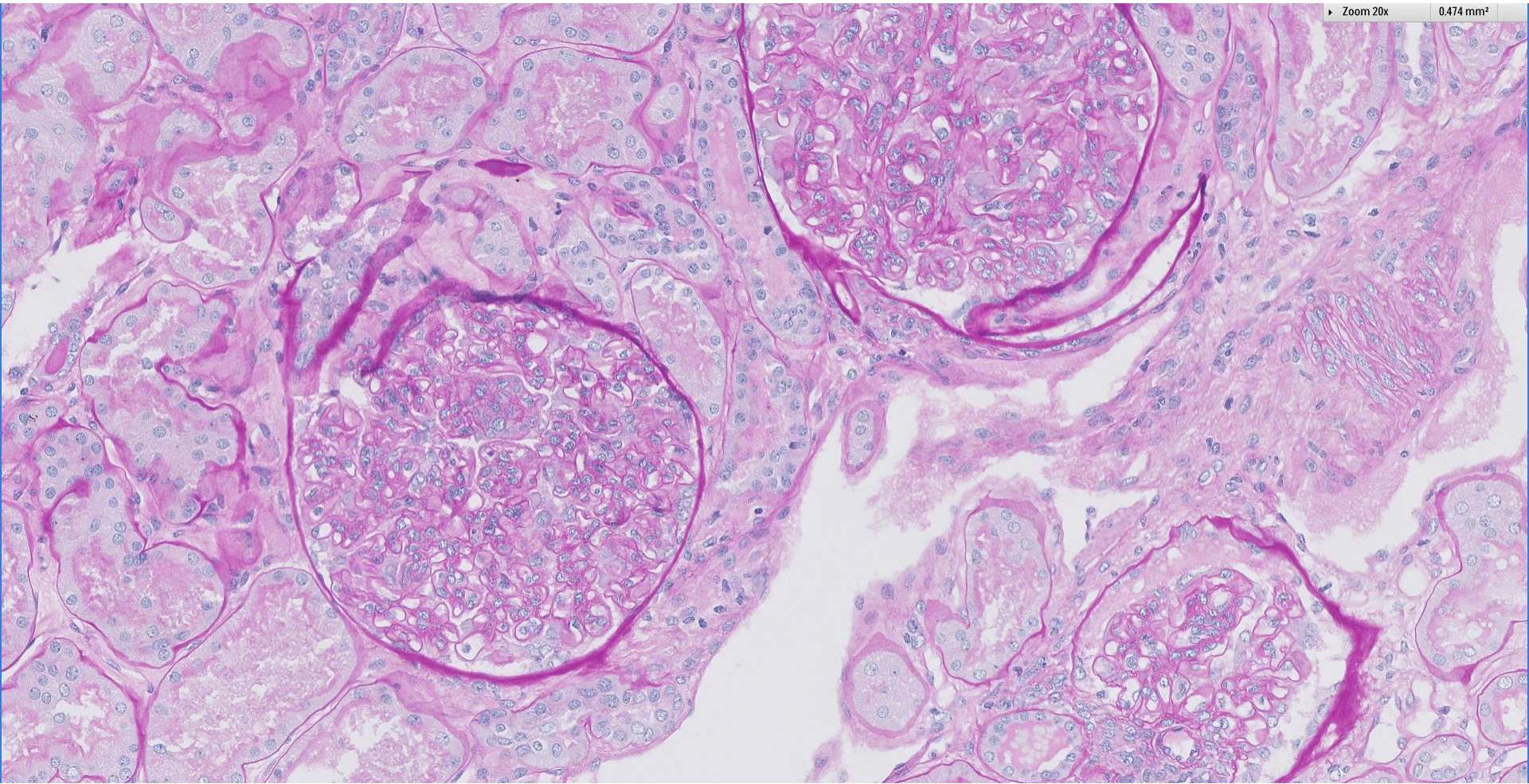

► Zoom 20x

0.474 mm²



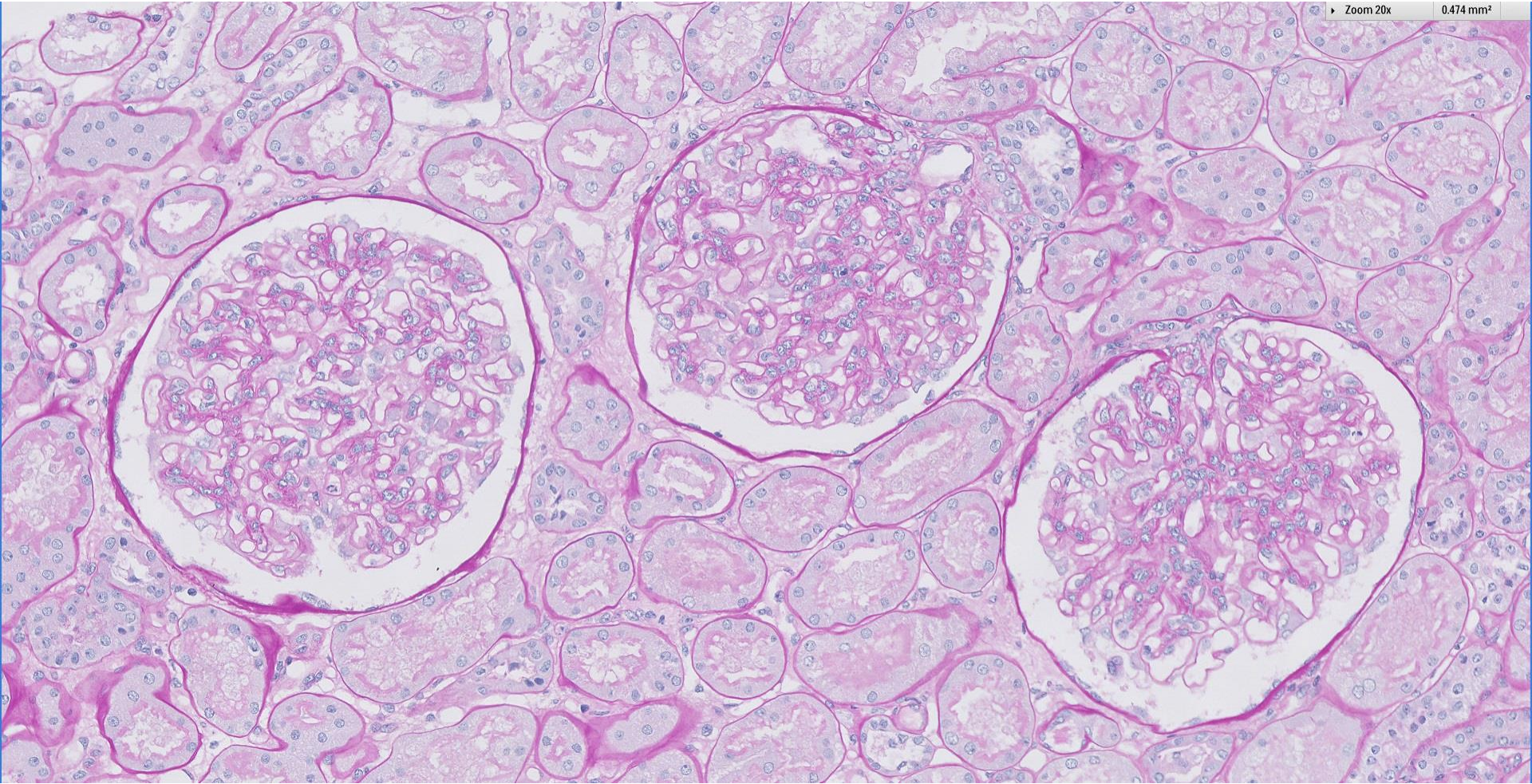

IgG



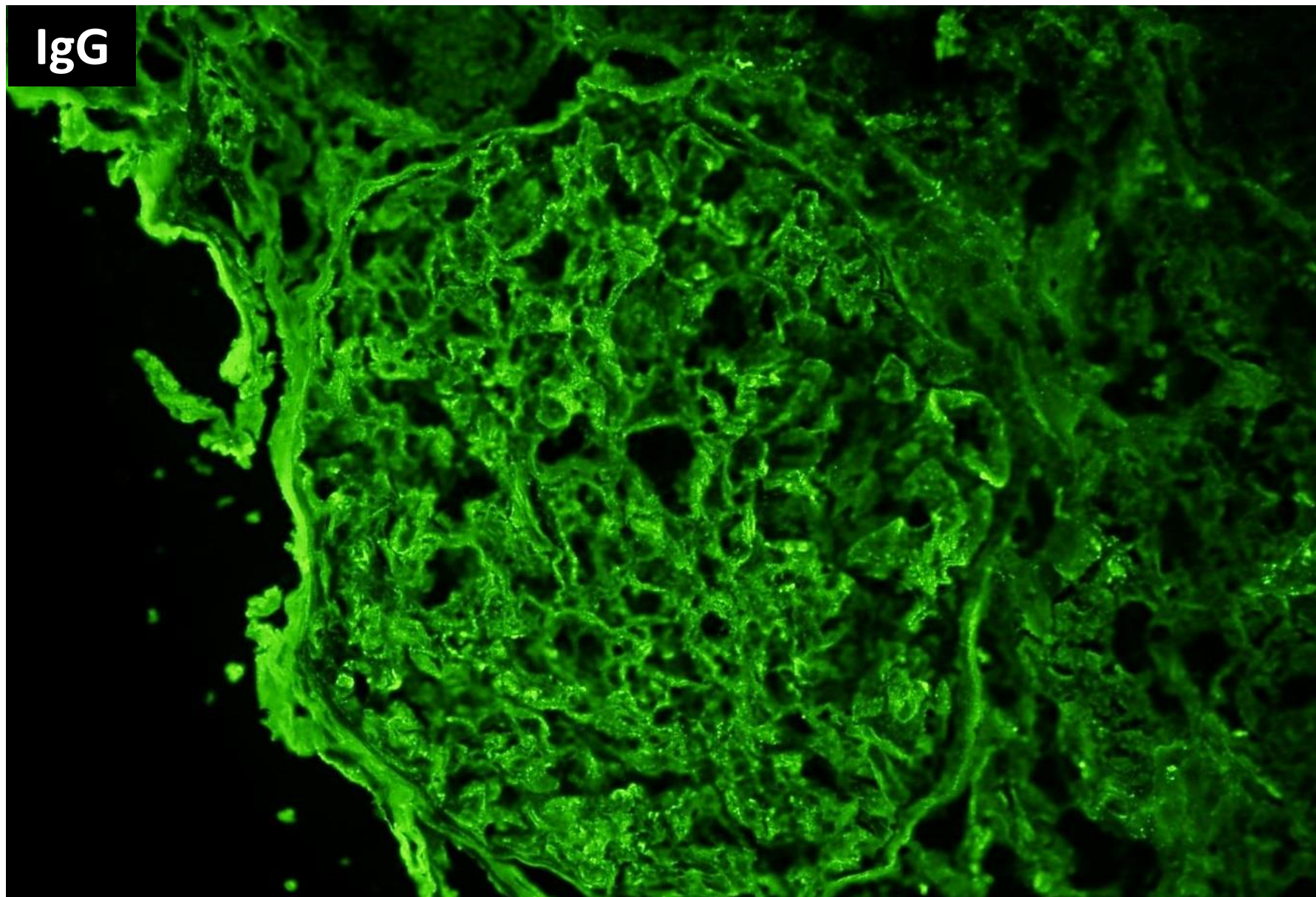

IgA



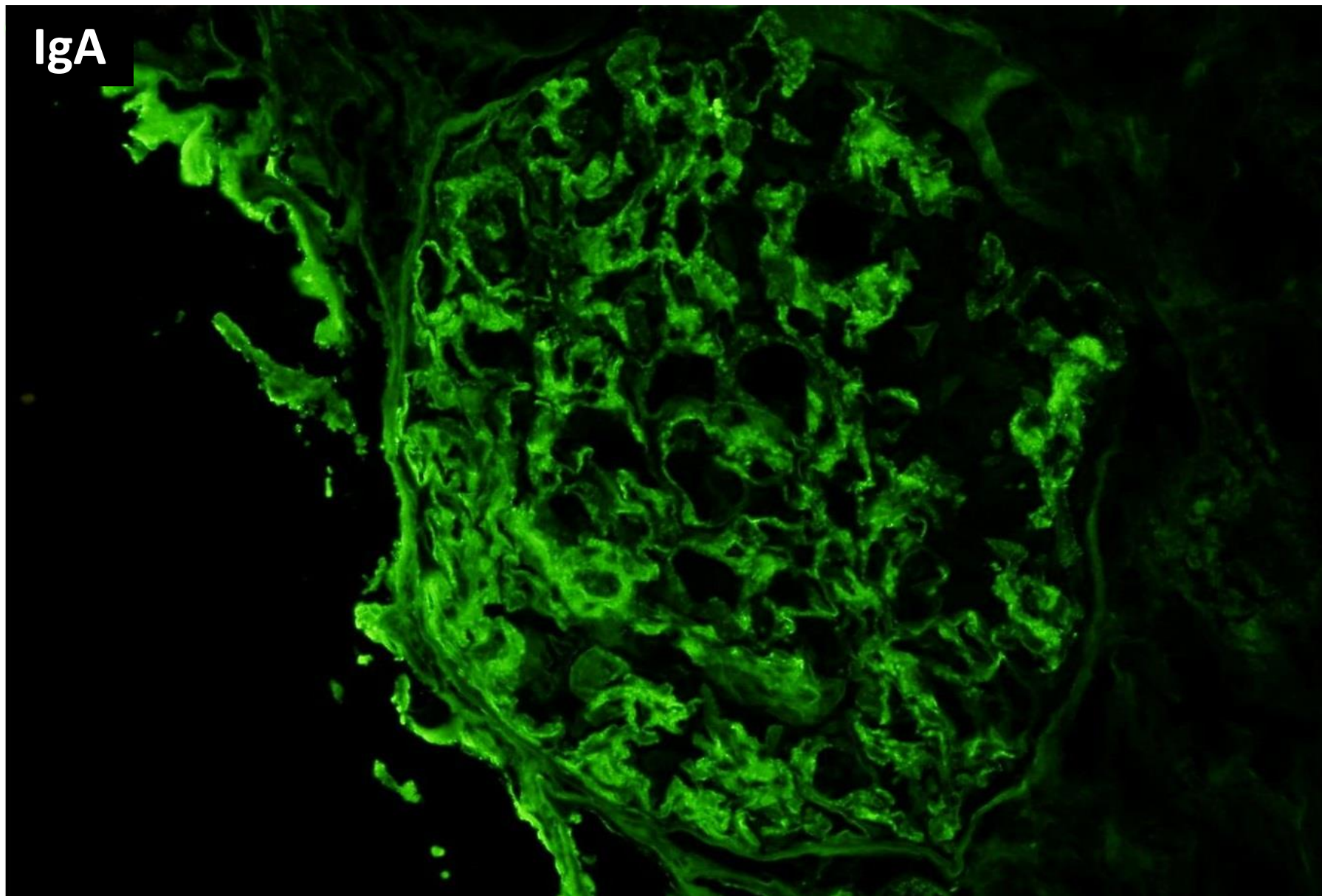

IgM



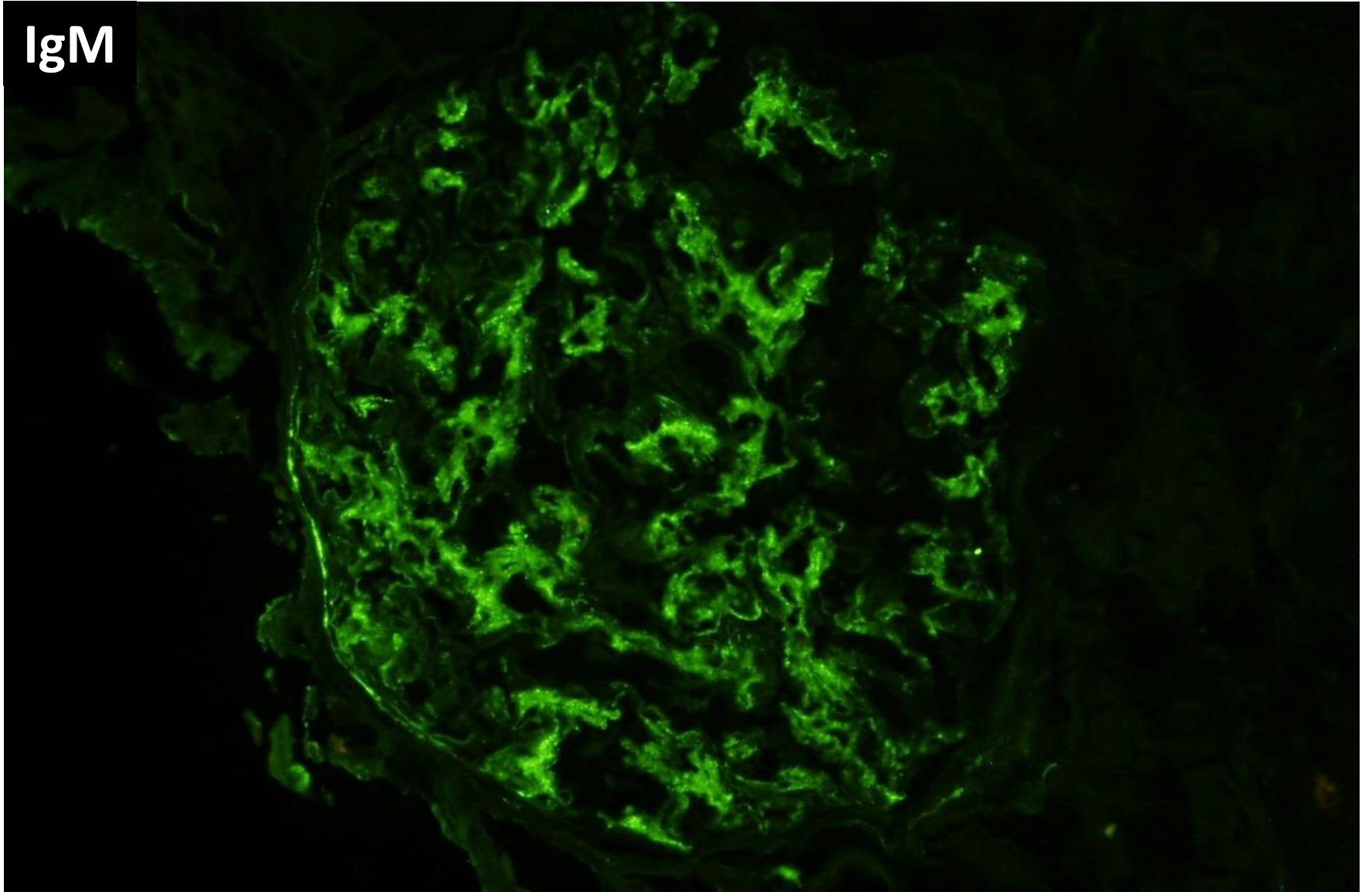

C3



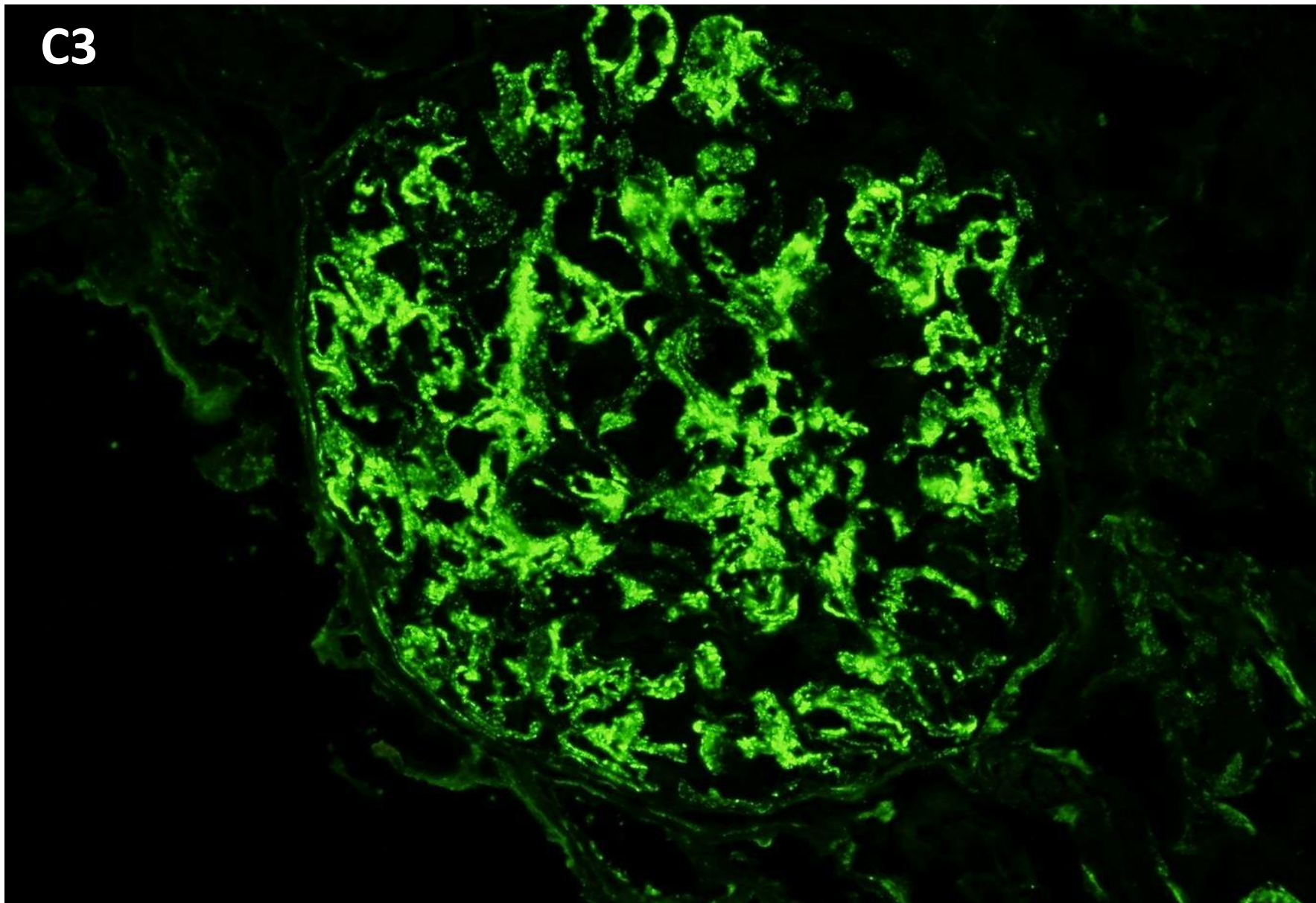

C1q

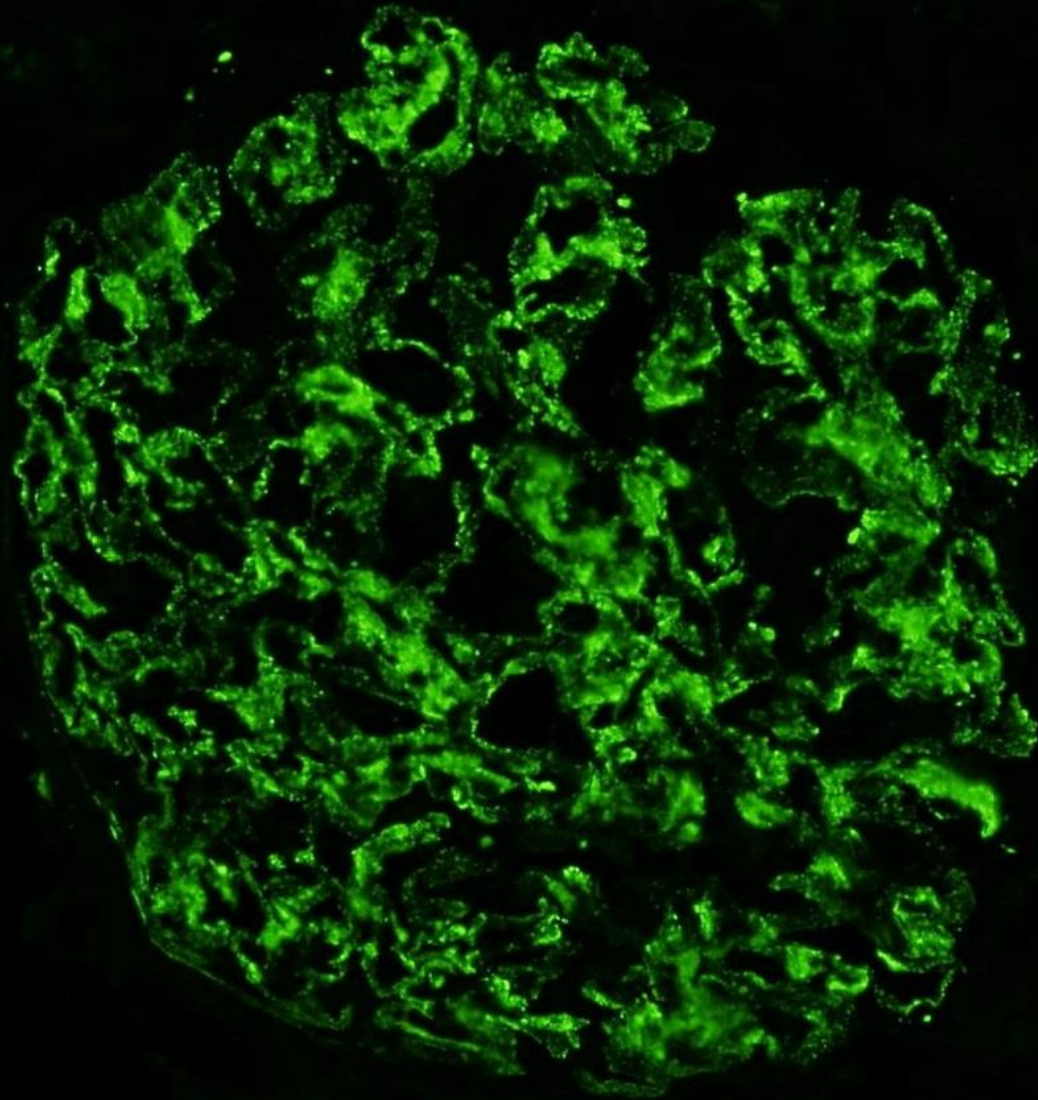

kappa

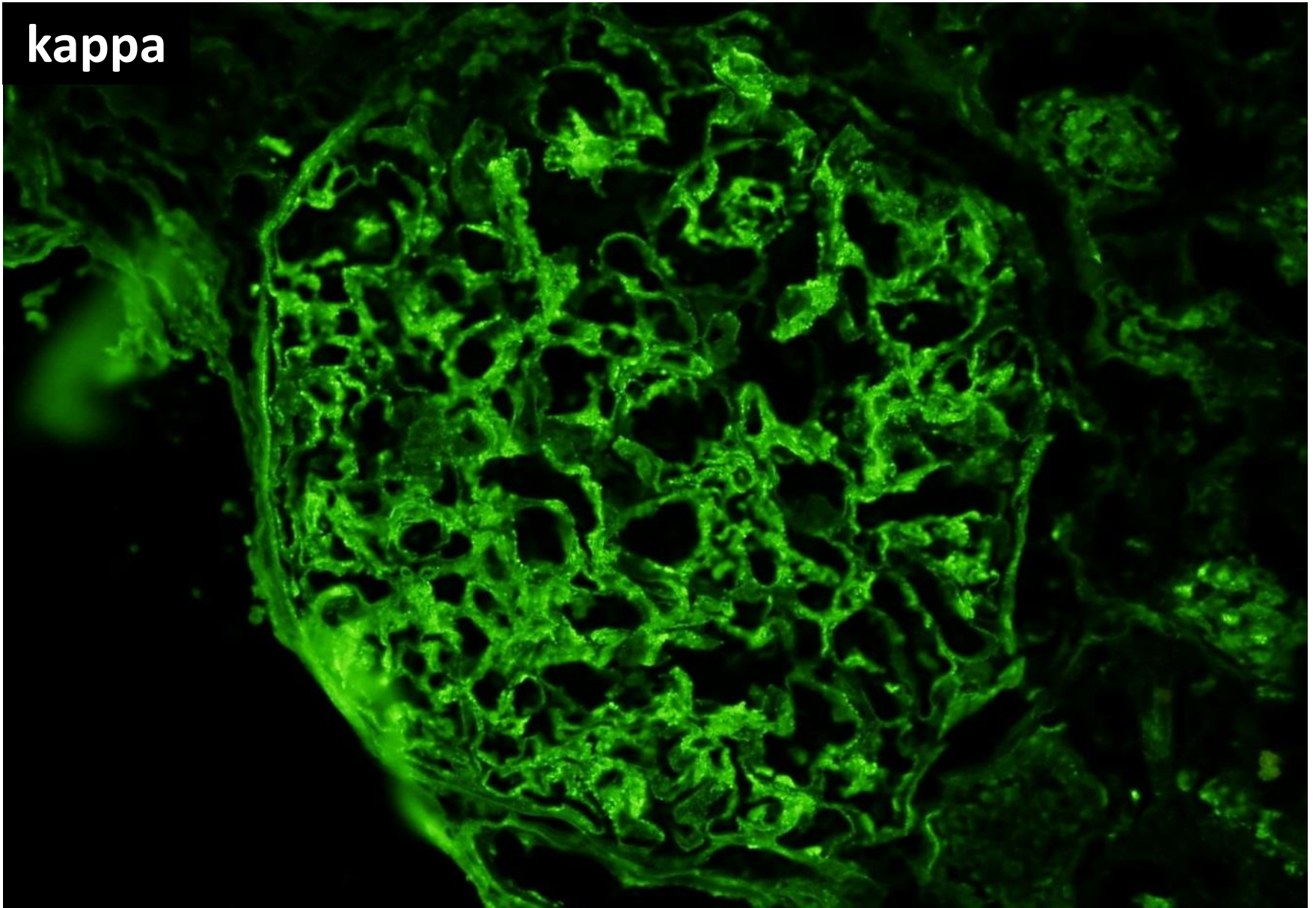

lambda

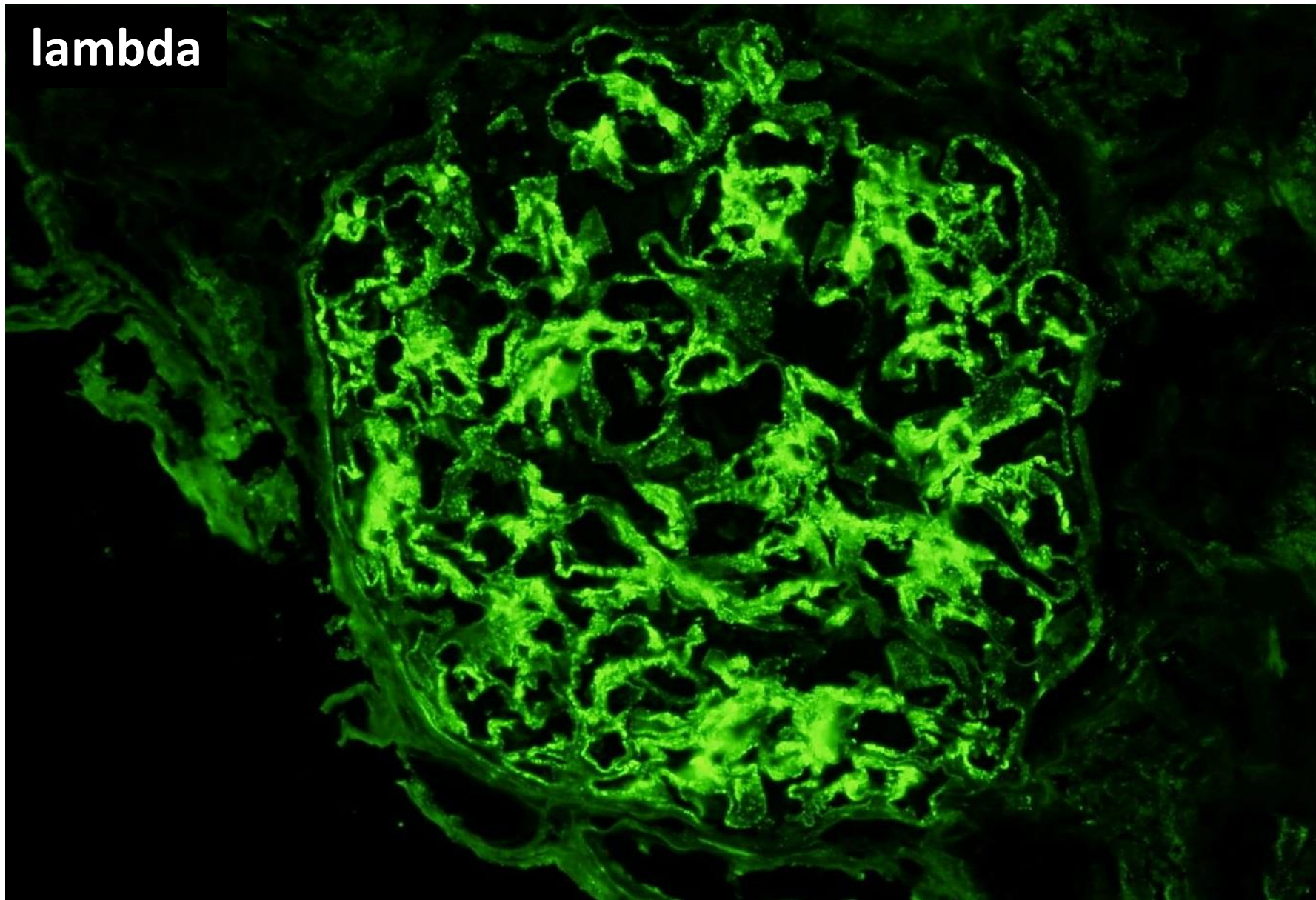

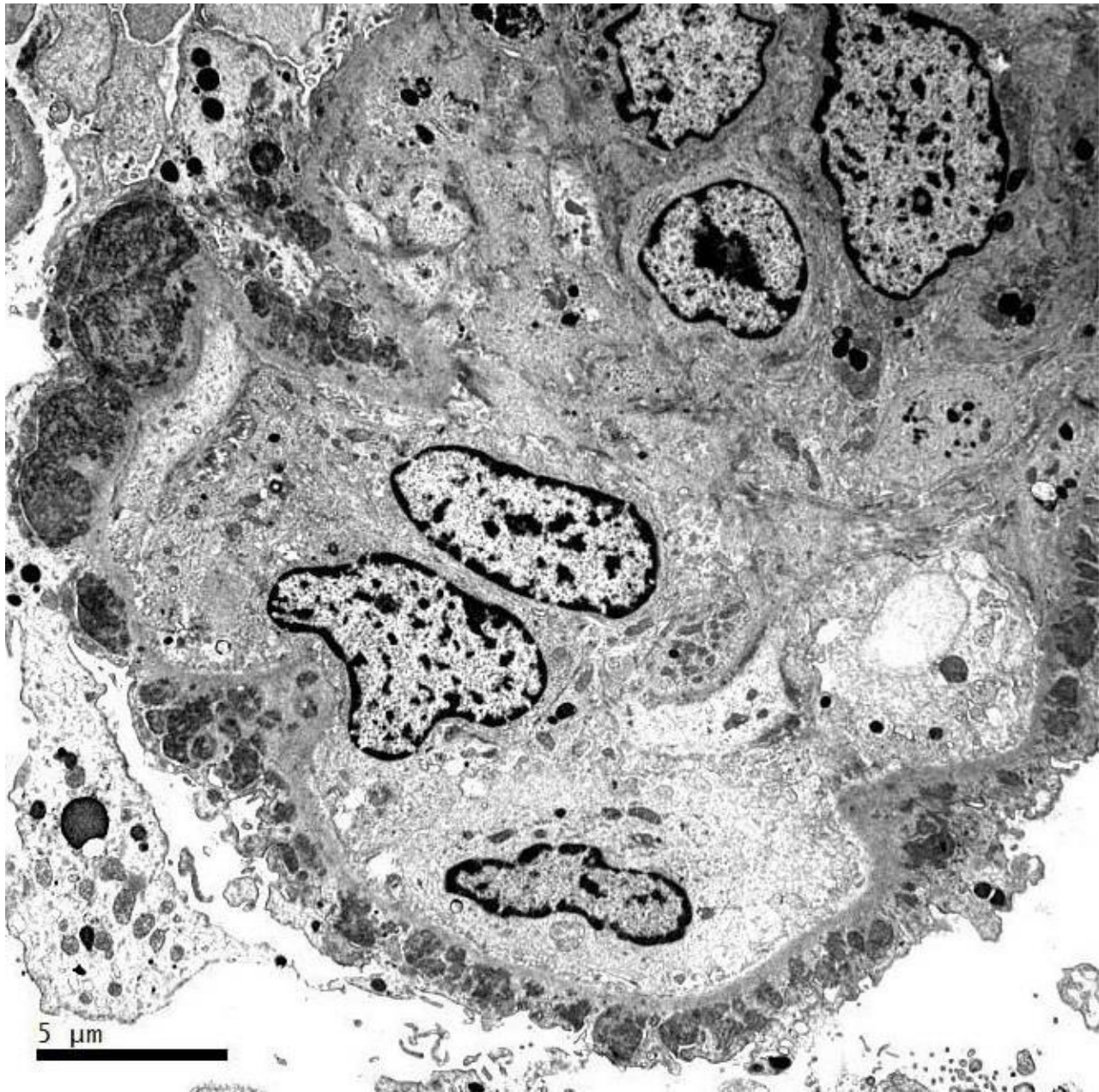

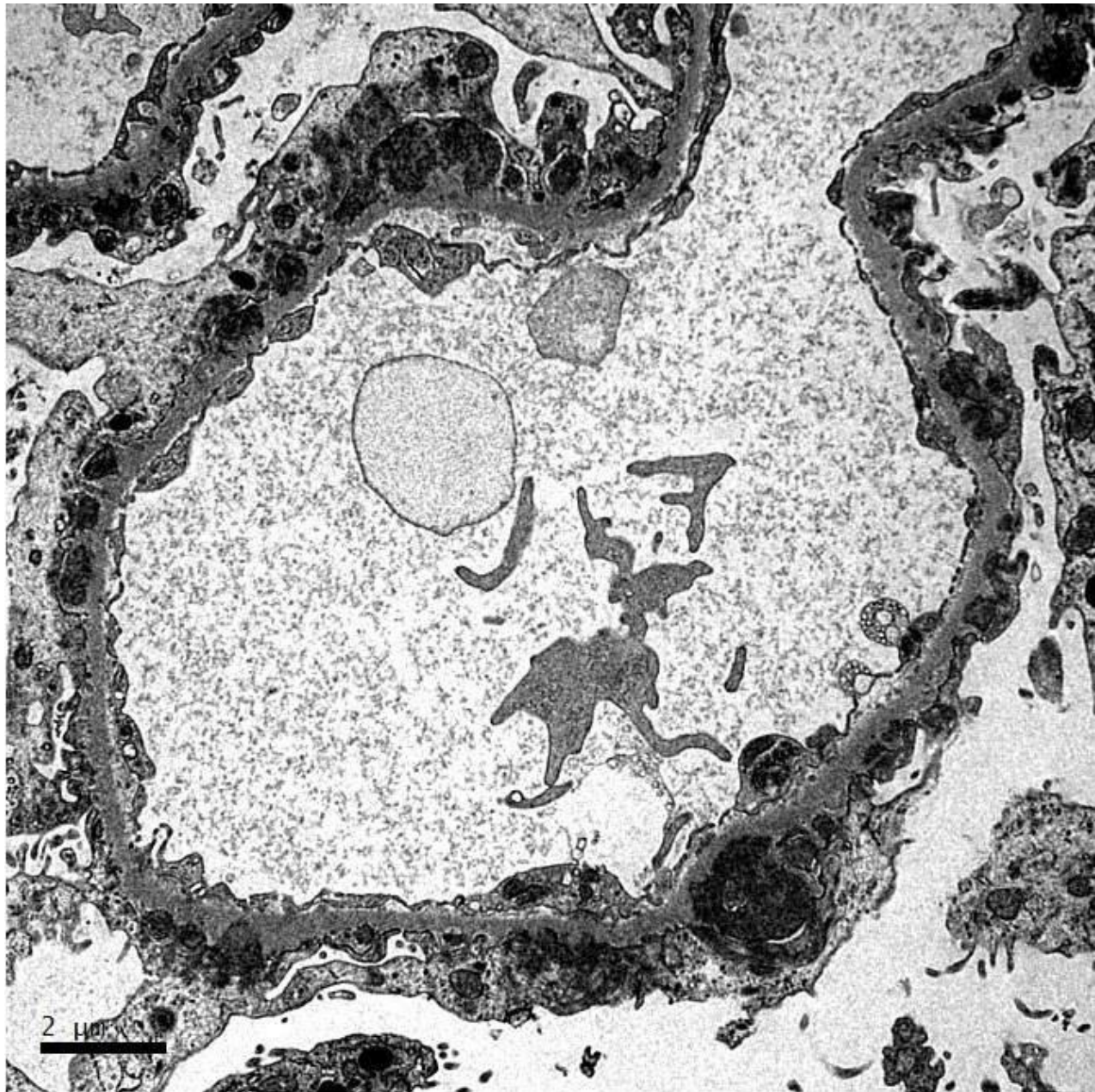

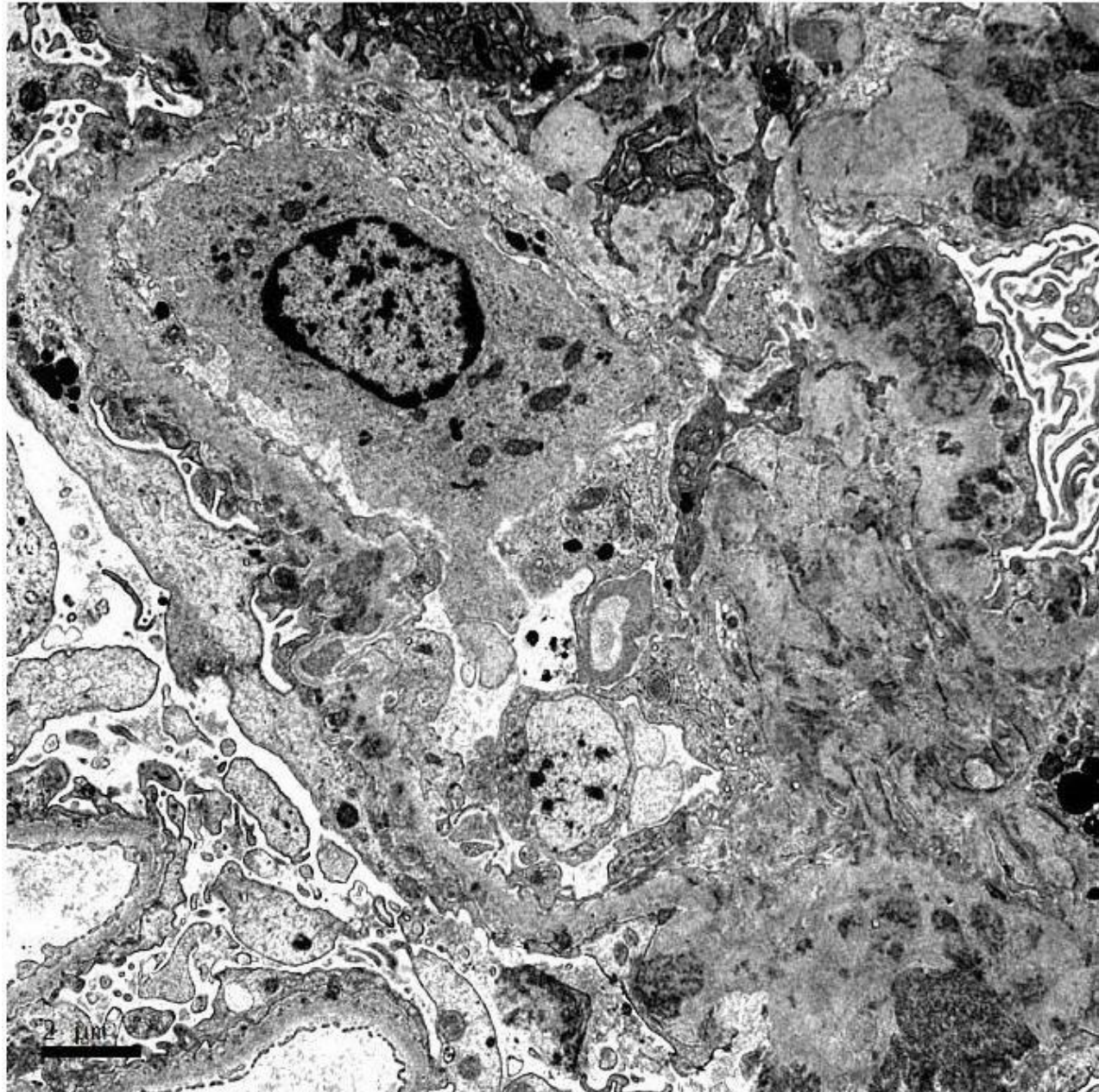

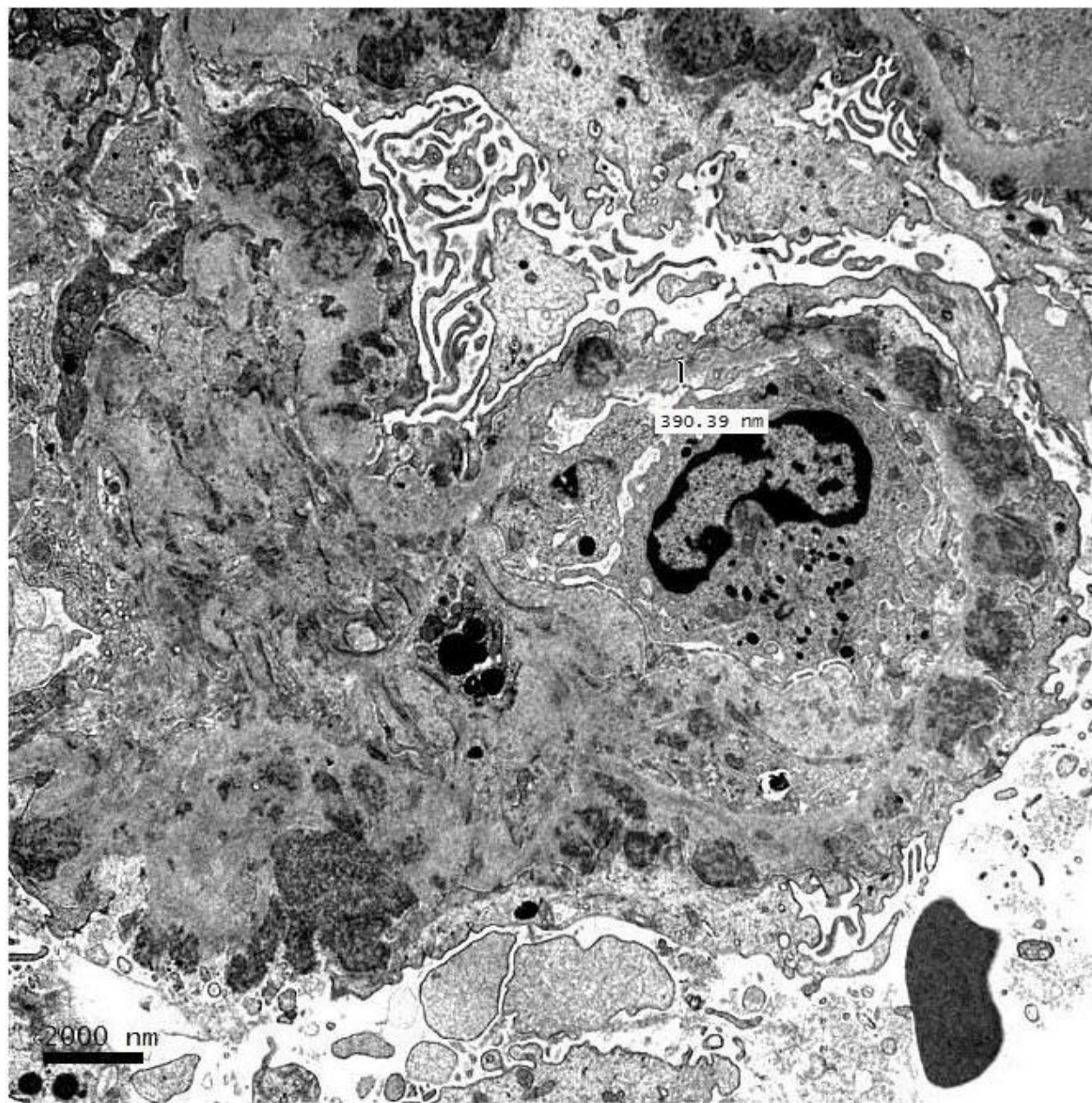

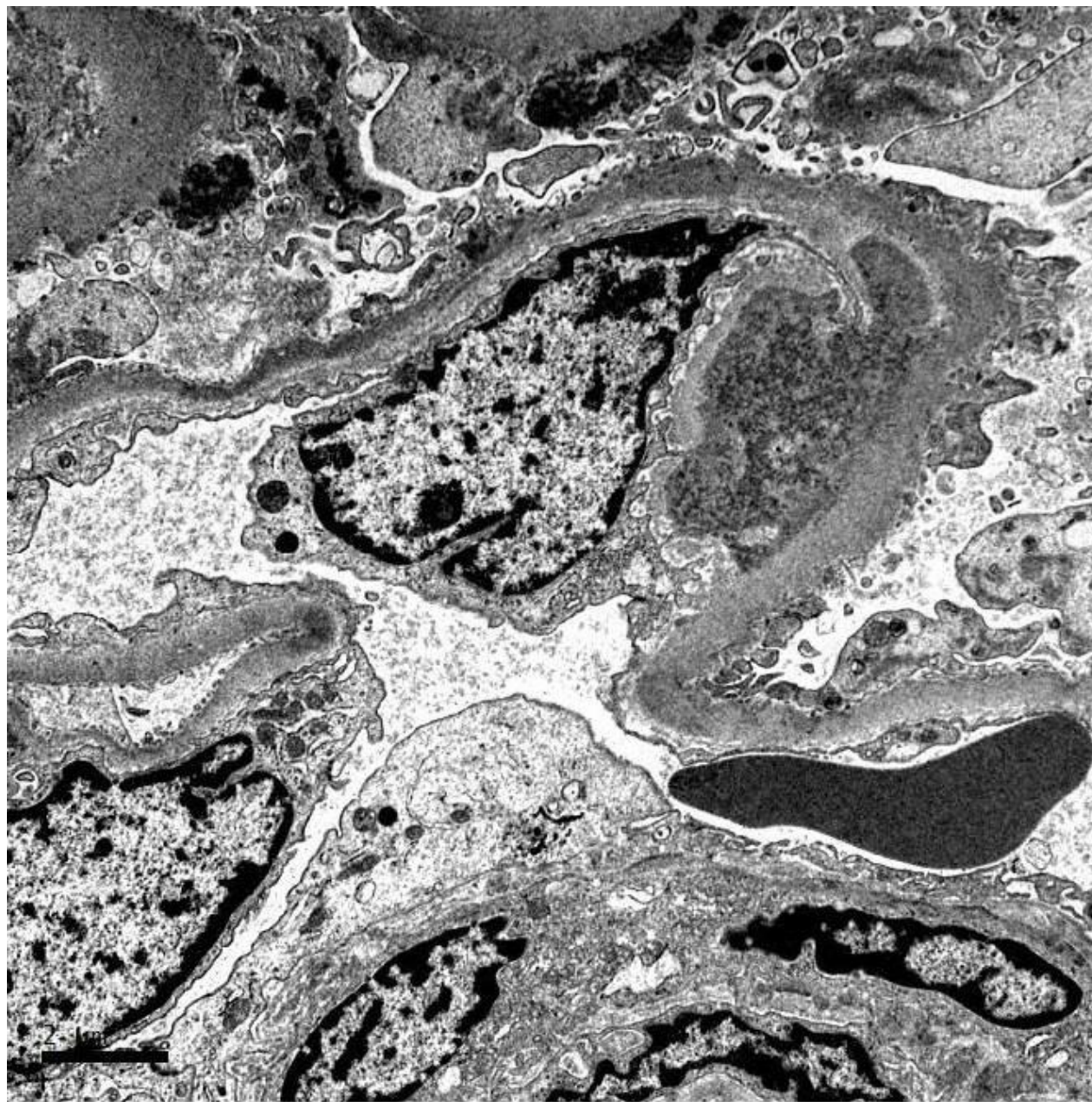

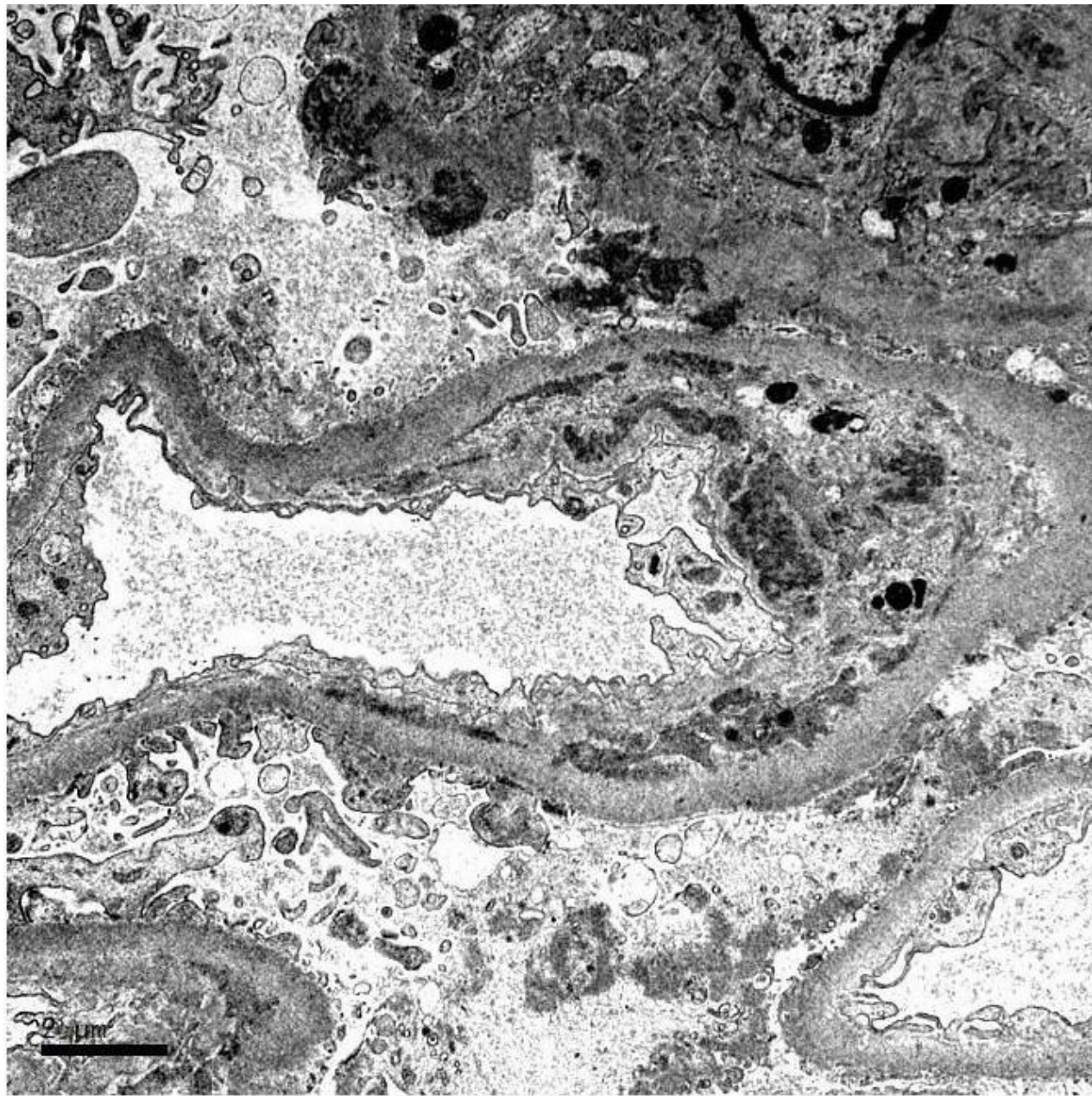

RENAL BIOPSY CLINICOPATHOLOGICAL WORKSHOP 2018

