

Case 29

60 year old male with ischaemic heart disease and hepatitis B liver cirrhosis now presents with nephrotic syndrome.



PATHOLOGY



Division of Pathology Singapore General Hospital



Department of Renal Medicine Singapore General Hospital







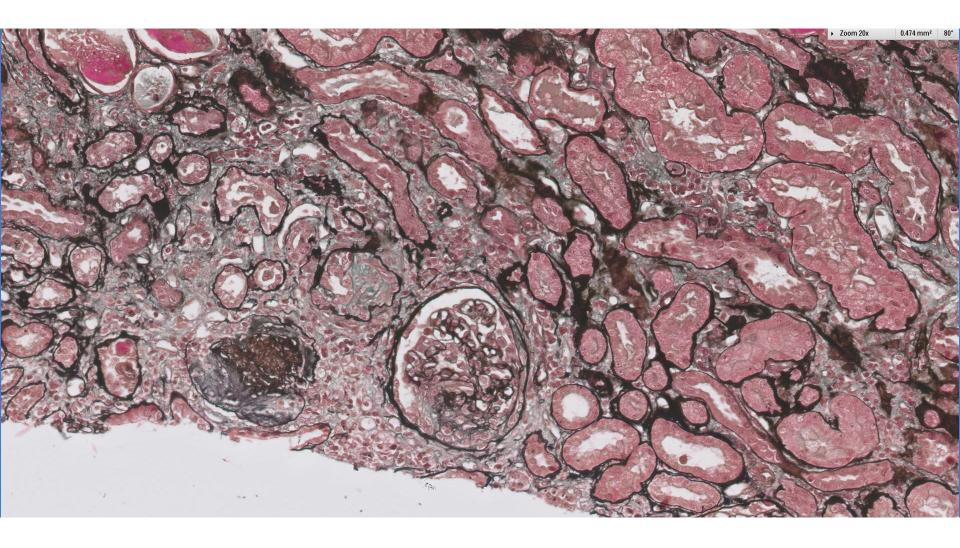

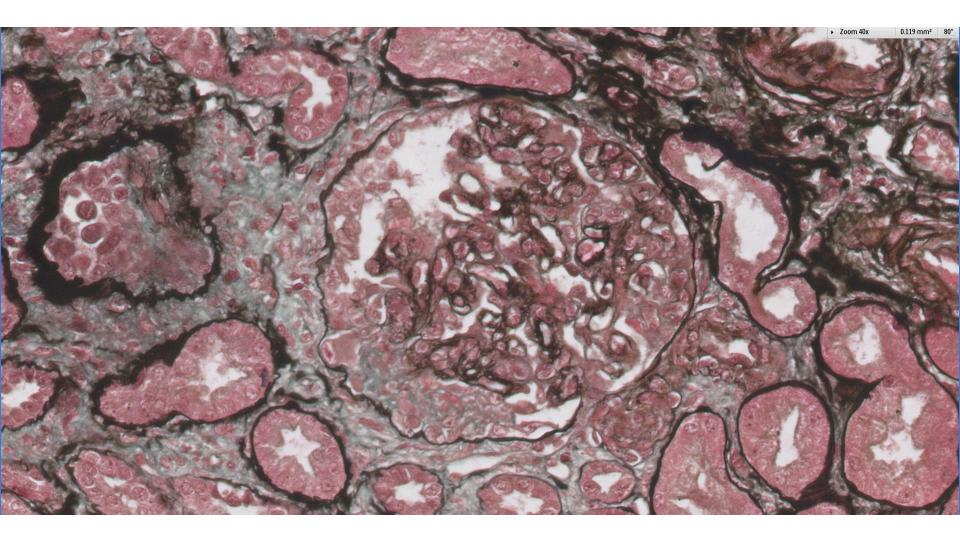

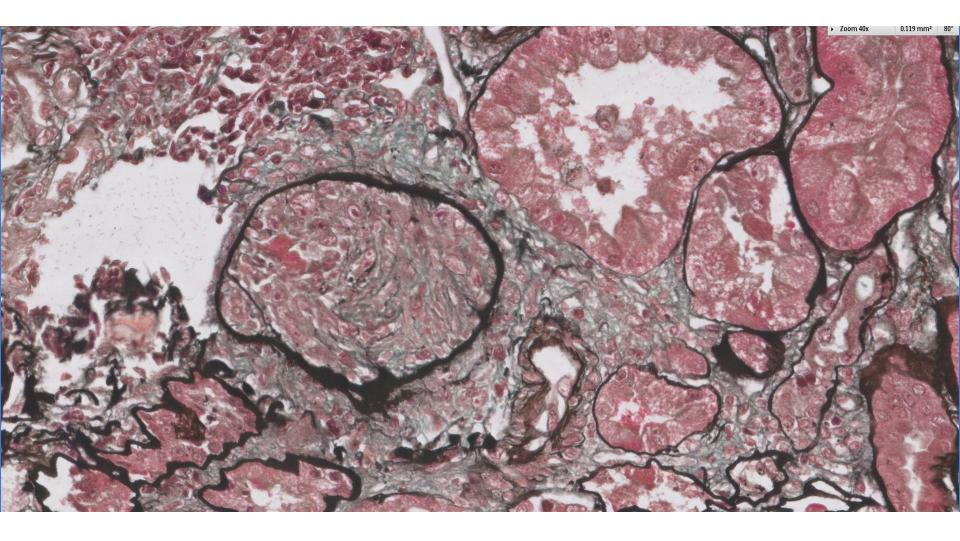



## Immunofluorescence and electron microscopy studies were not available.







Division of Pathology Singapore General Hospital



Department of Renal Medicine Singapore General Hospital









PATHOLOGY



Division of Pathology Singapore General Hospital



Department of Renal Medicine Singapore General Hospital SingHealth DukeNUS

