

Case 20

45 year old female with h/o poorly controlled diabetes now presents with shortness of breath and lower limb swelling. UPCR of 14.09 g/g and 24 hour urine protein of 8.78 g.



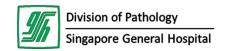

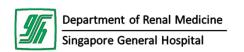



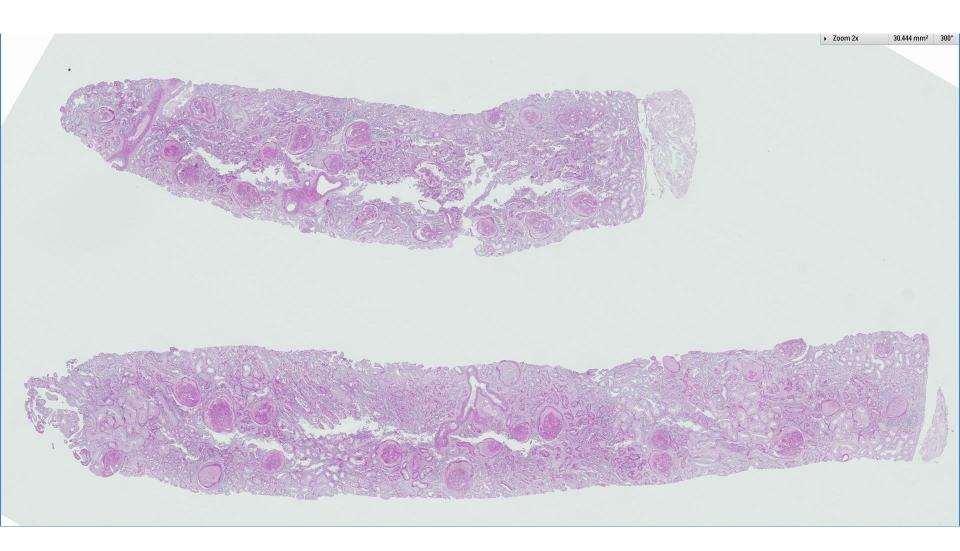

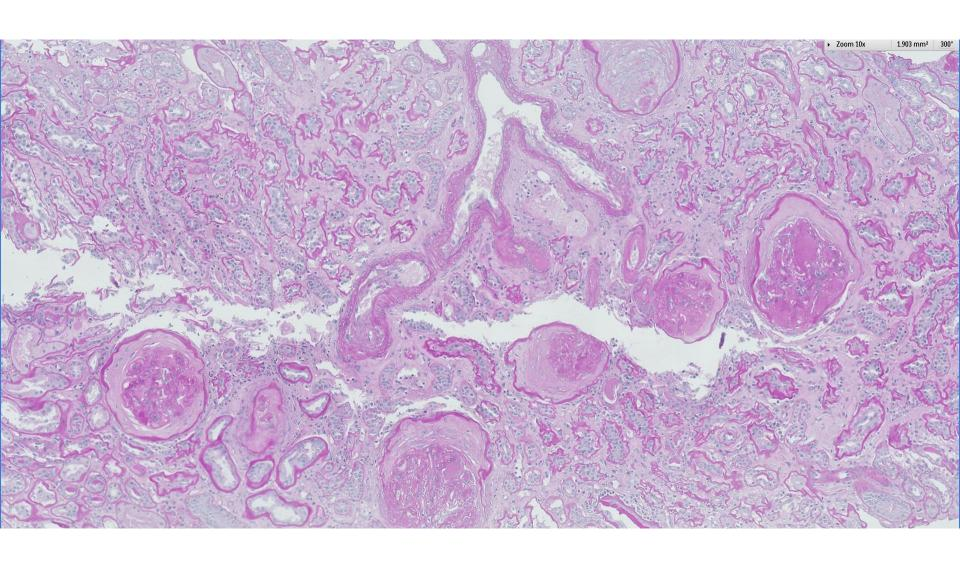

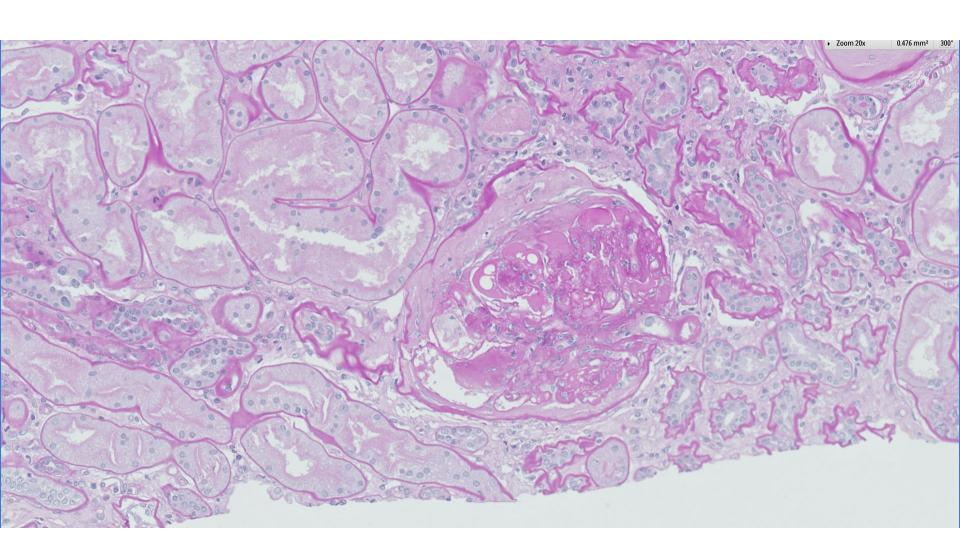

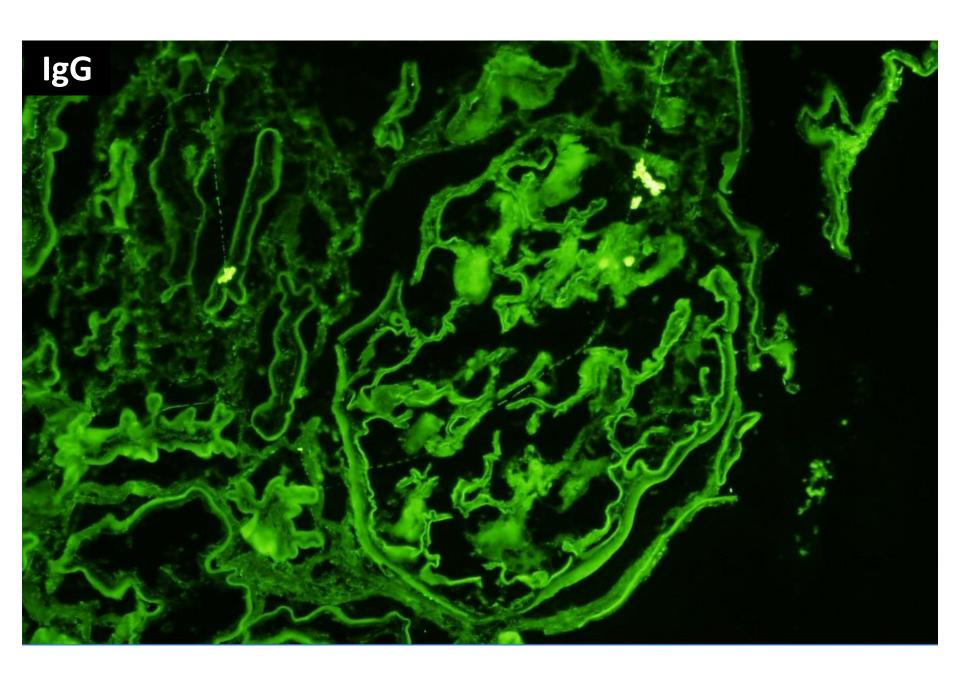

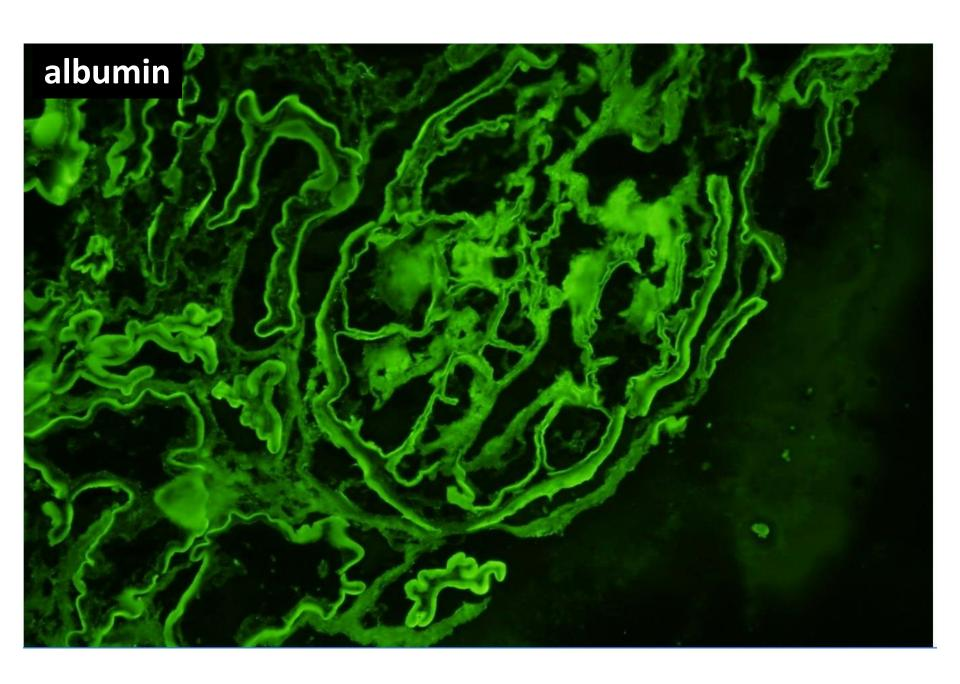



Electron microscopy not done.



















