

Case 14

## 60 year old male with nephrotic syndrome.



PATHOLOGY



Division of Pathology Singapore General Hospital



Department of Renal Medicine Singapore General Hospital





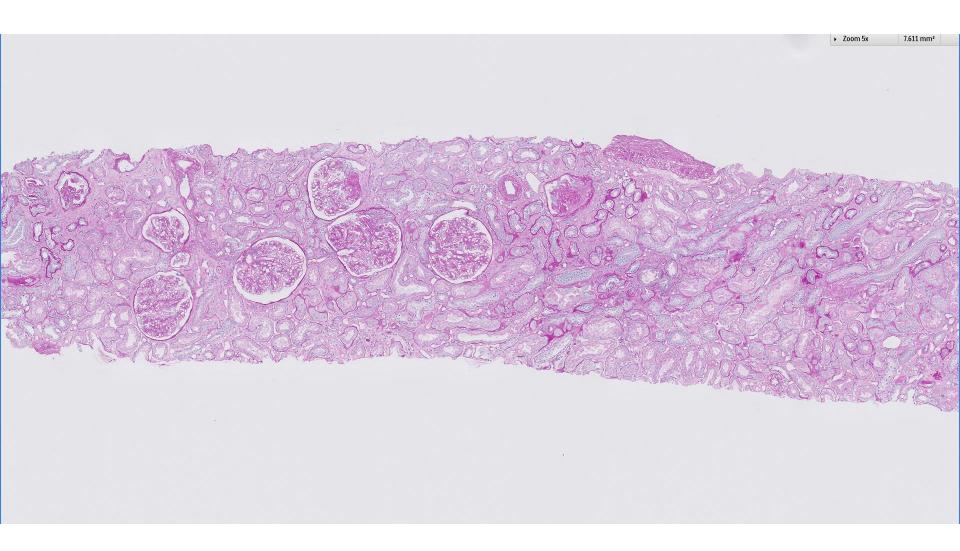

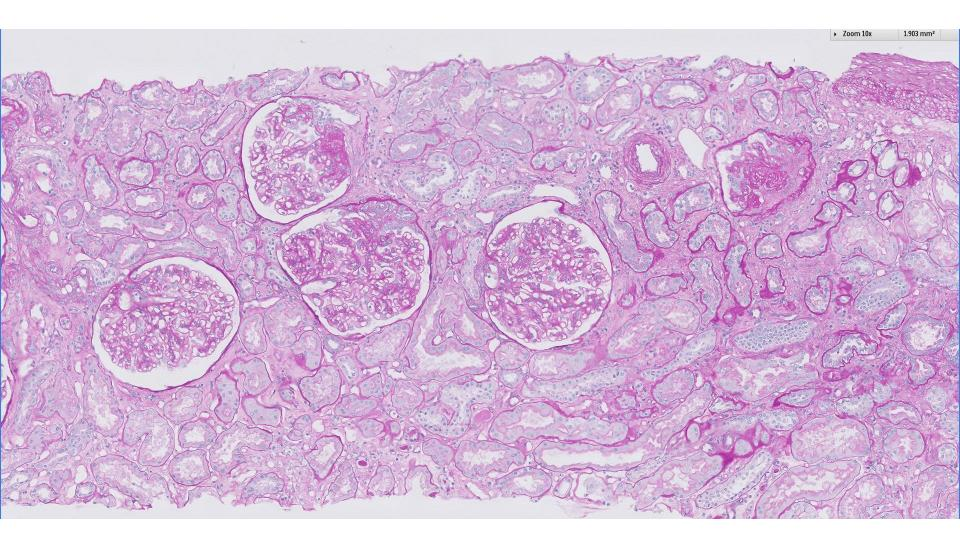

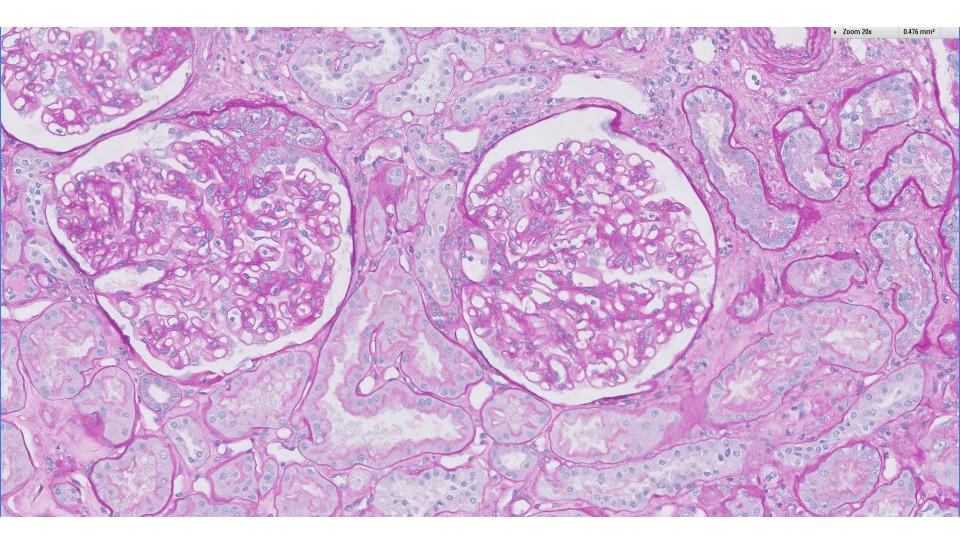

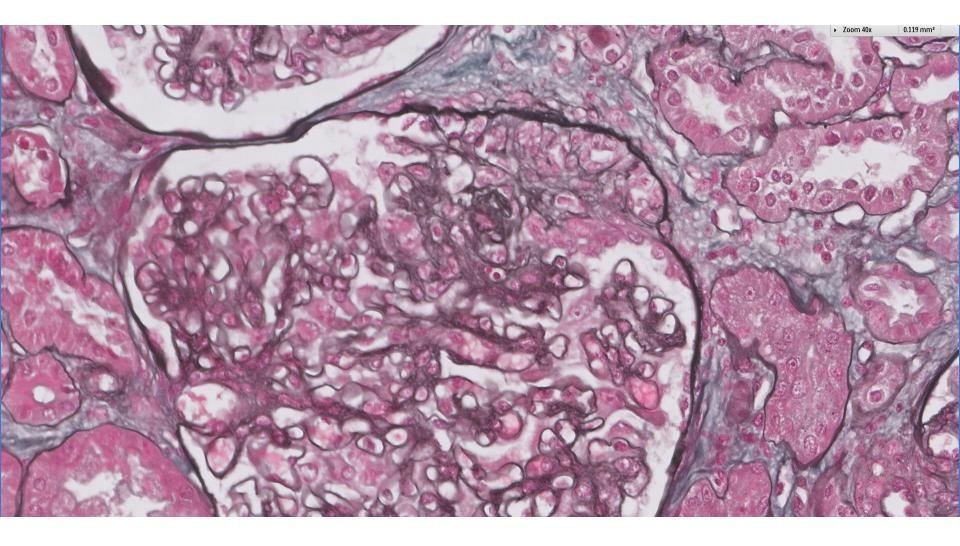

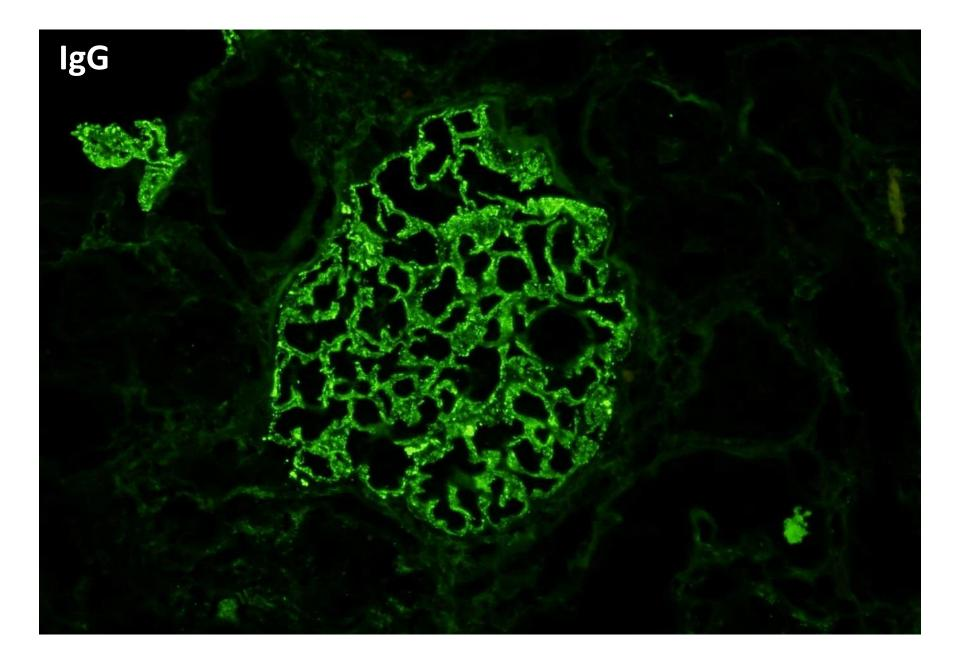

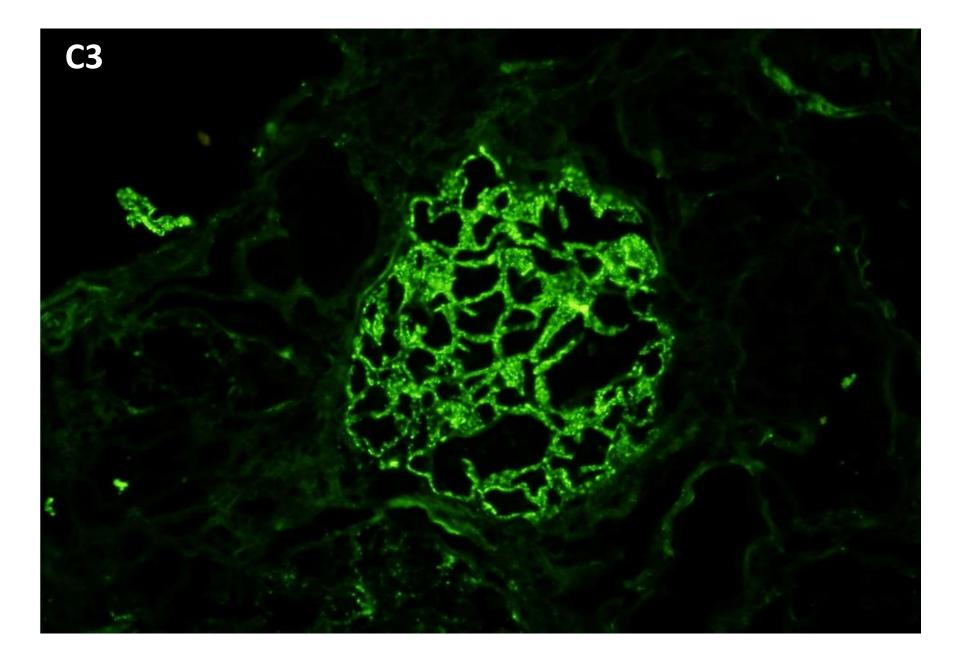

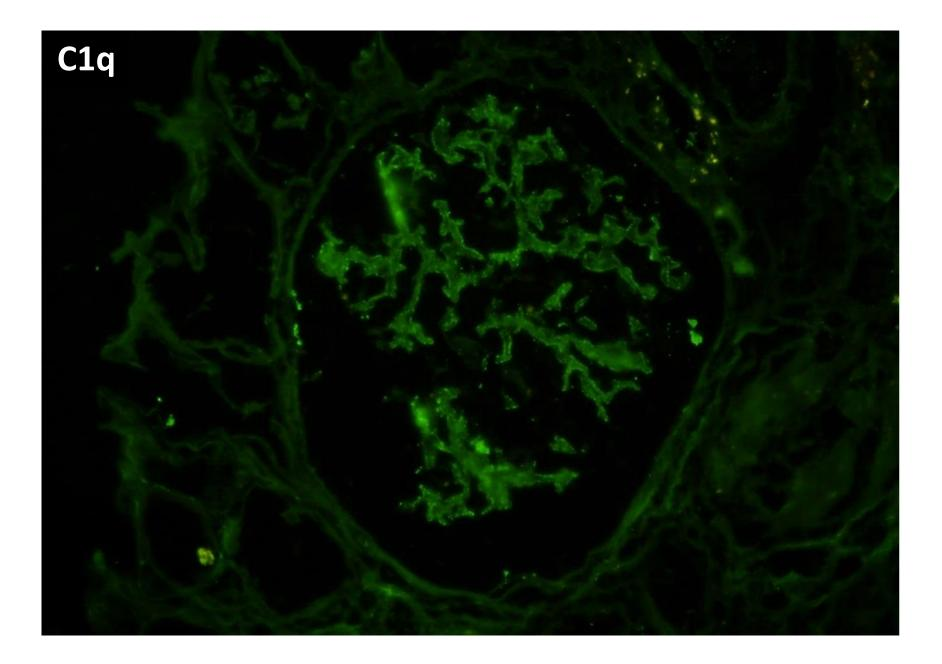

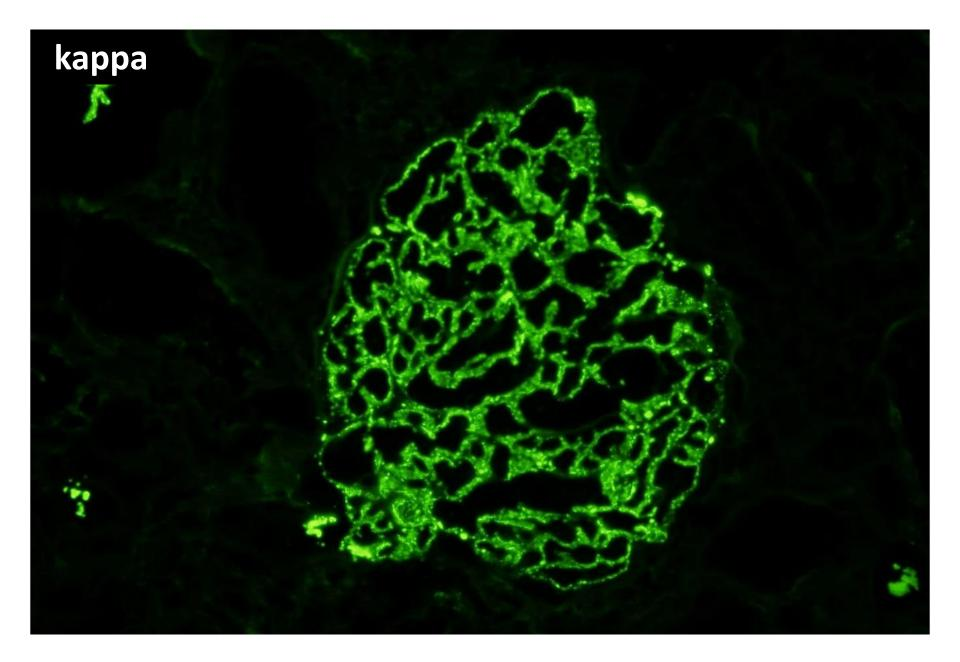

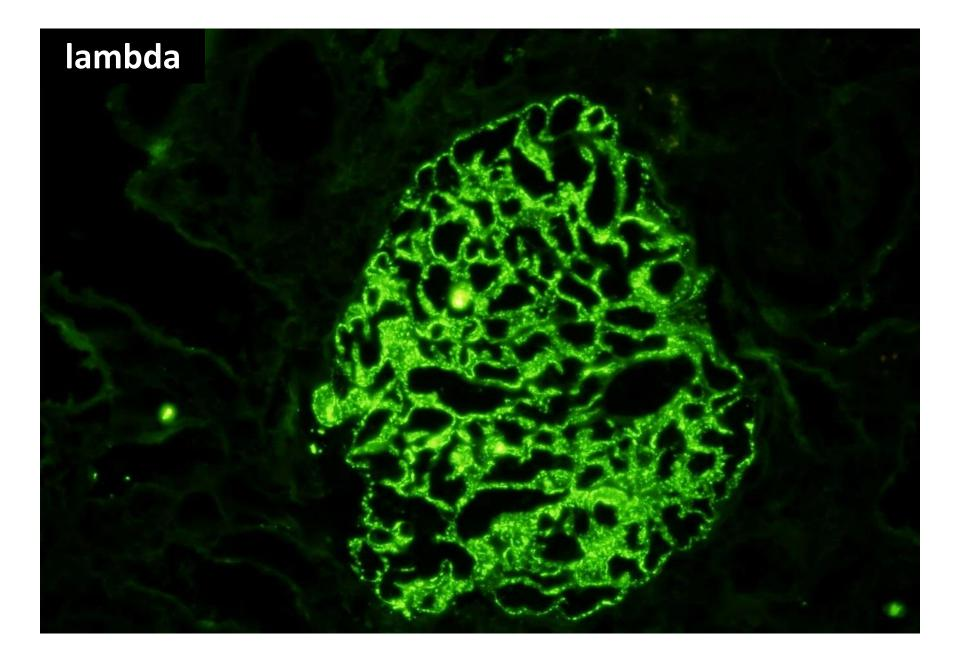

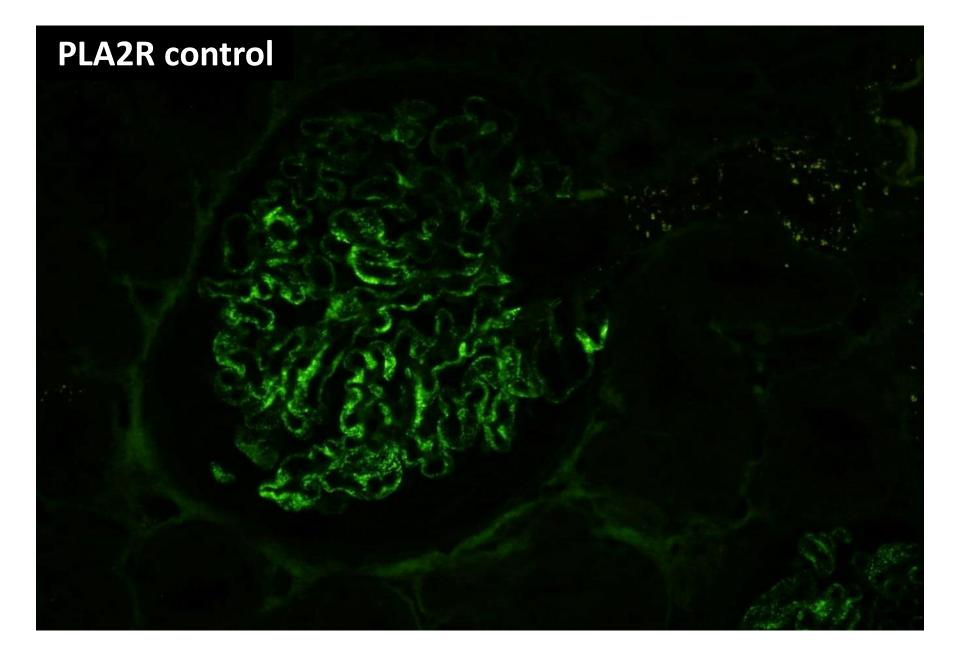

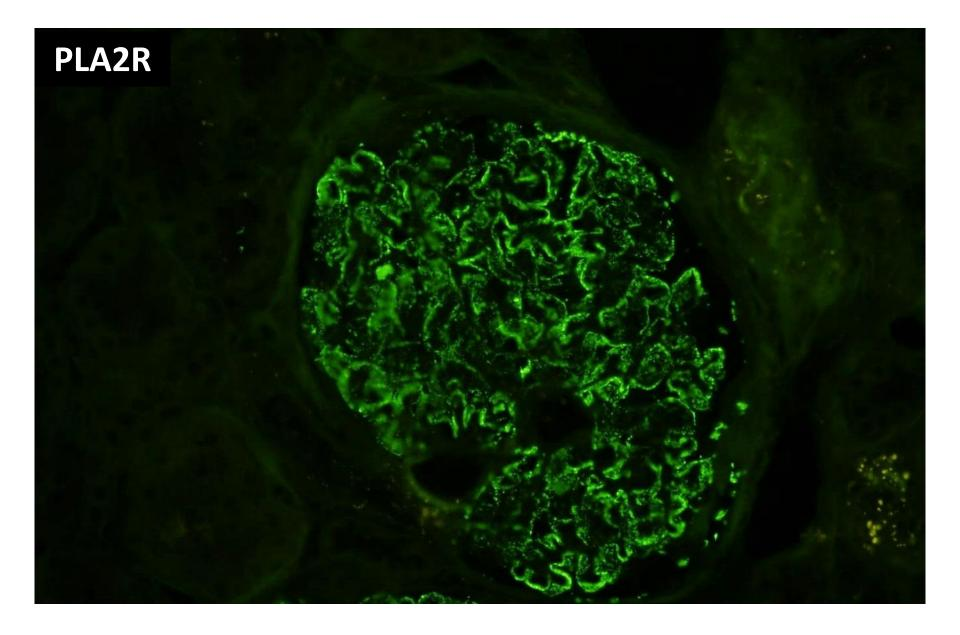

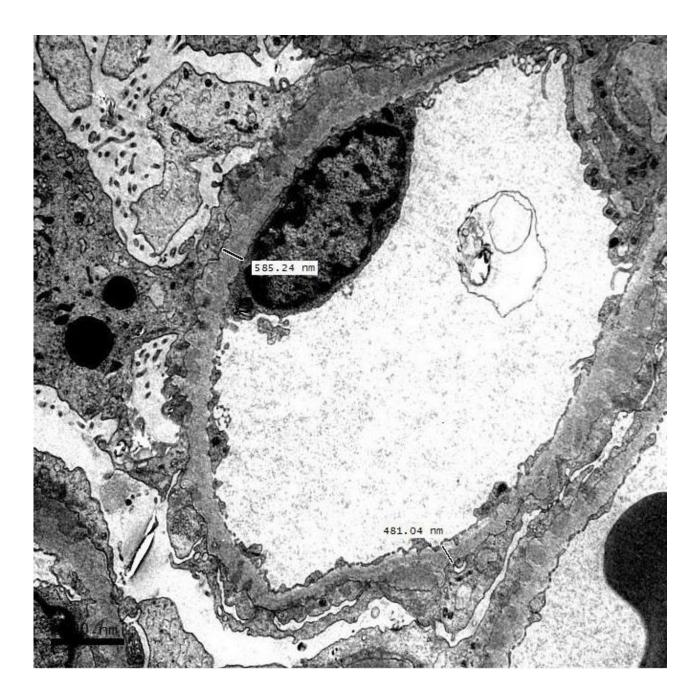

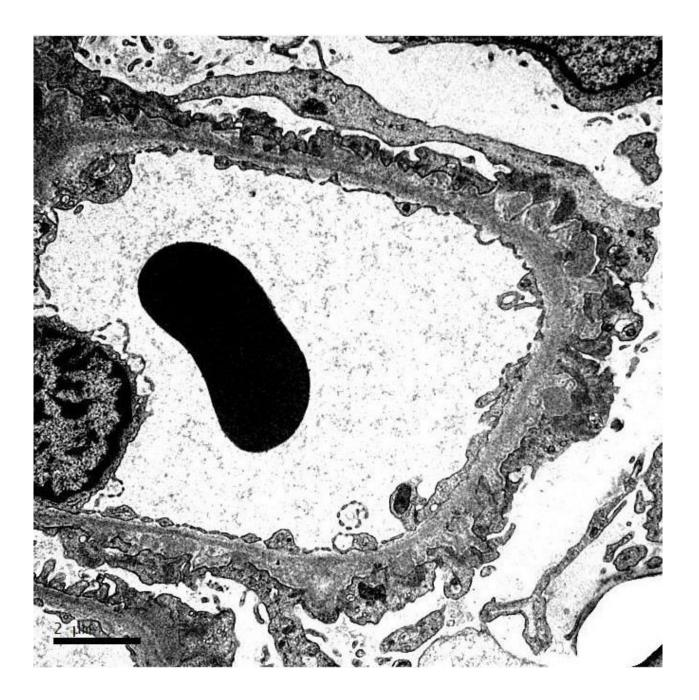

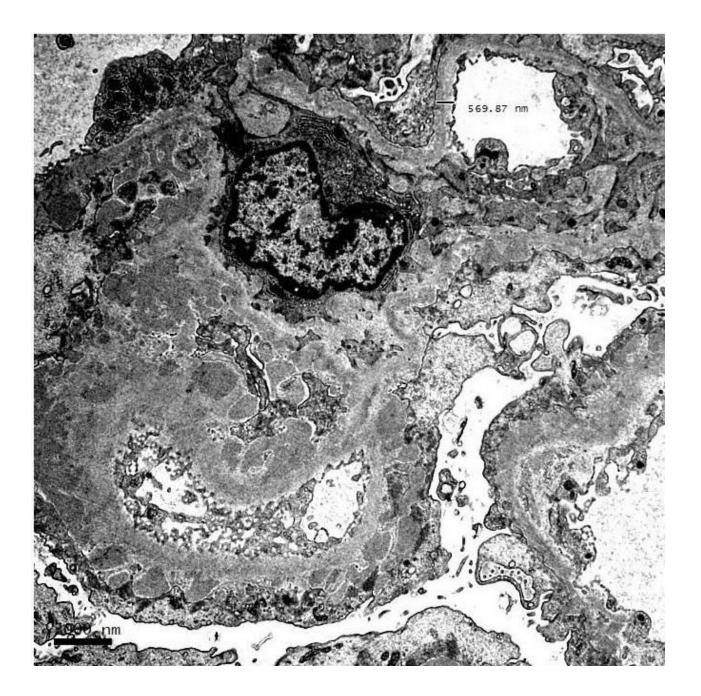

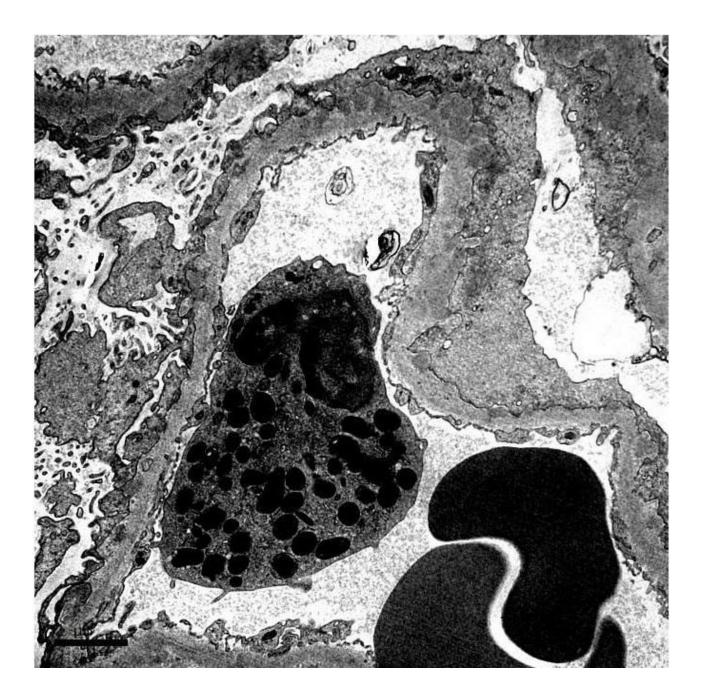



SingHealth DukeNUS





Division of Pathology Singapore General Hospital



Department of Renal Medicine Singapore General Hospital SingHealth DukeNUS

