

Case 4

66 year old diabetic male with nephrotic syndrome and AKI.





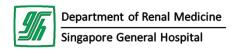



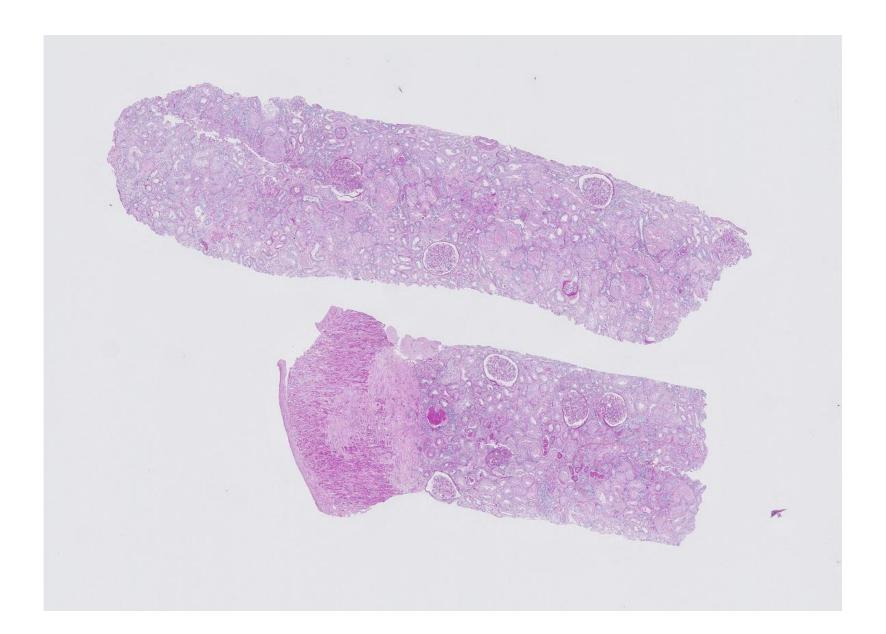

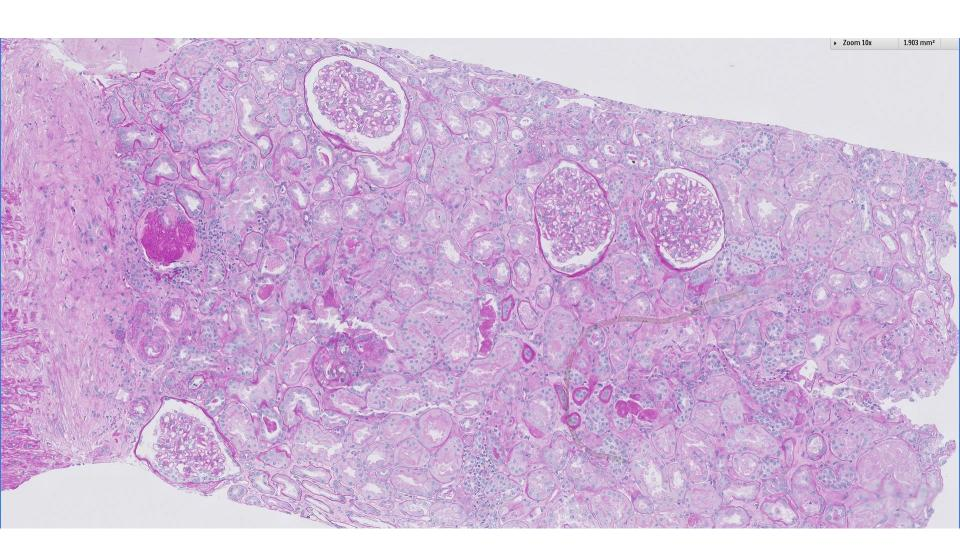

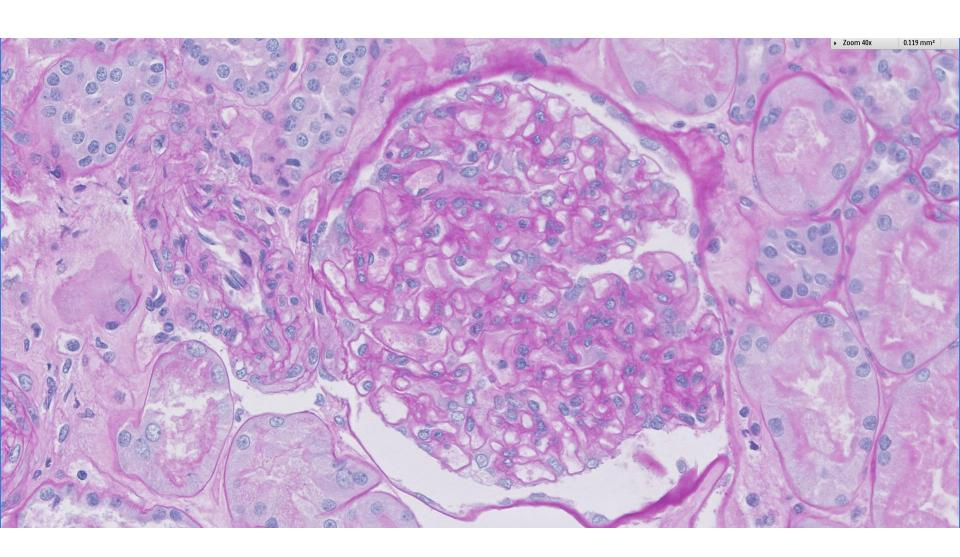

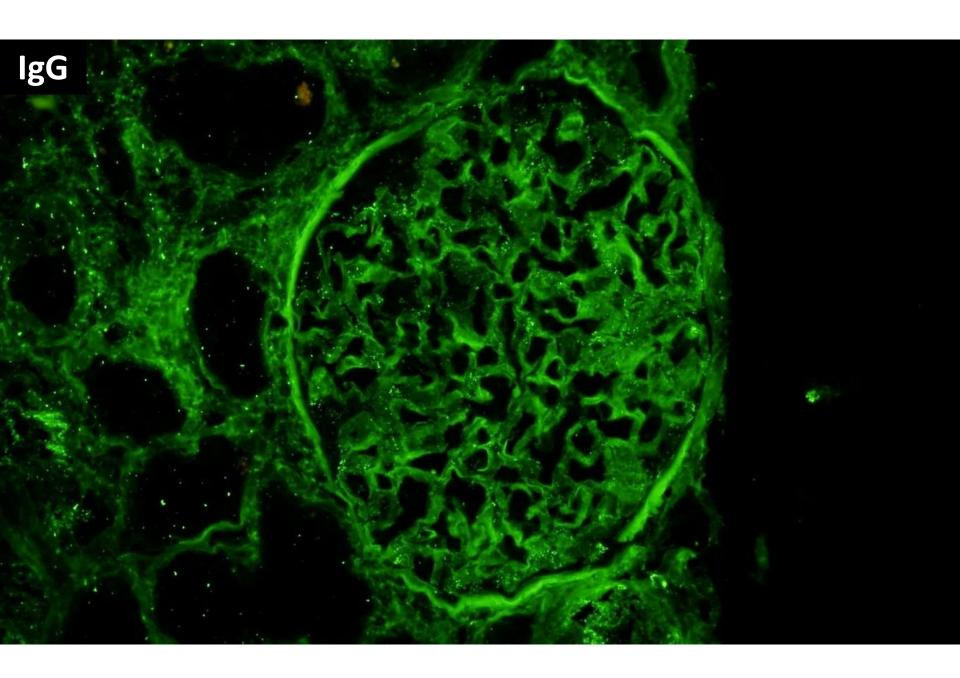

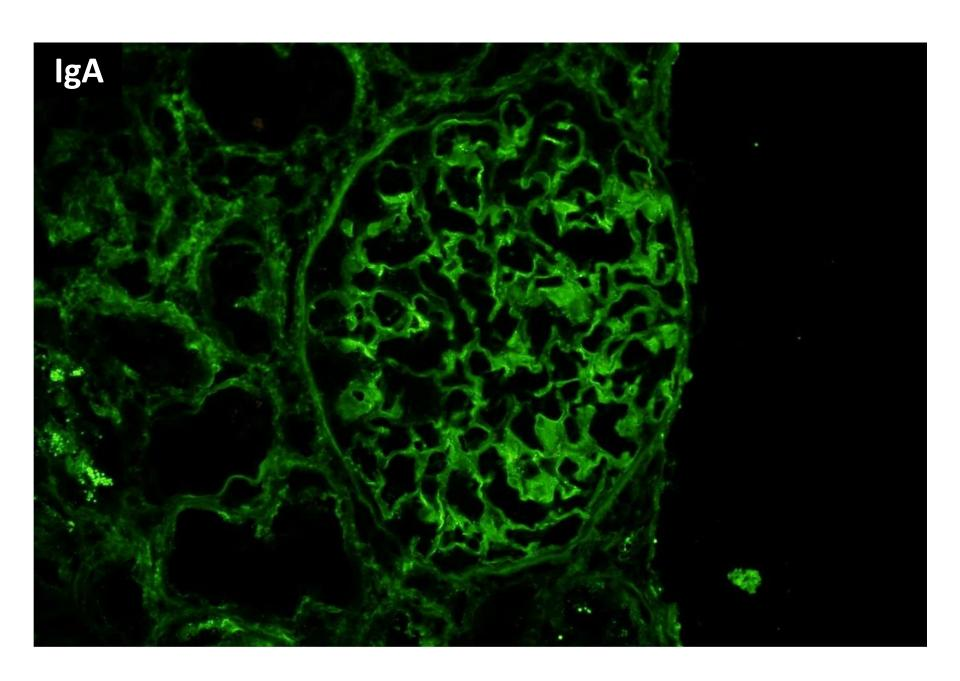

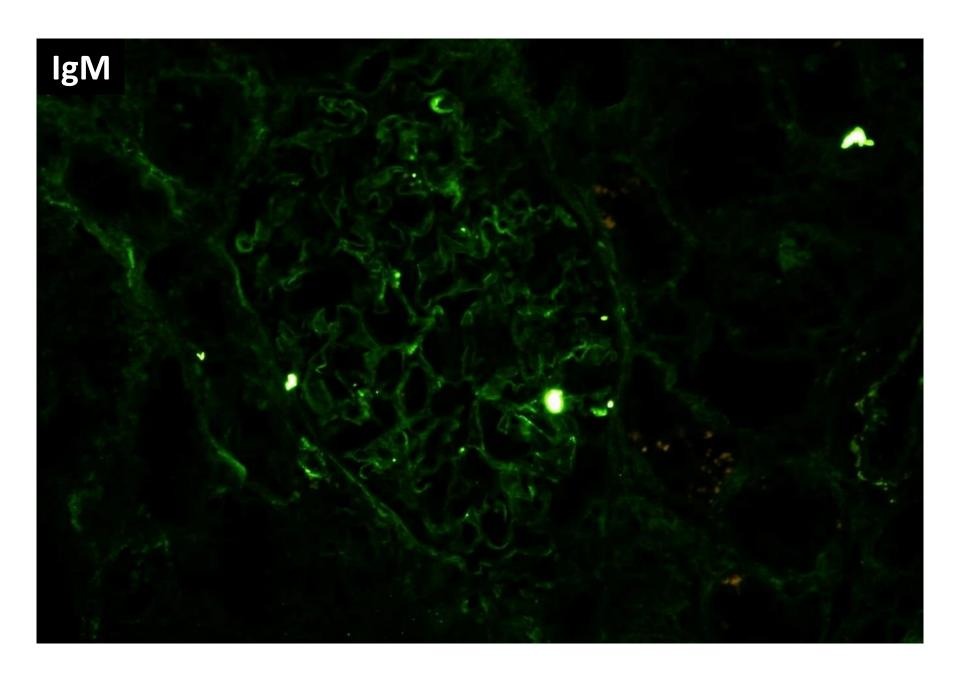

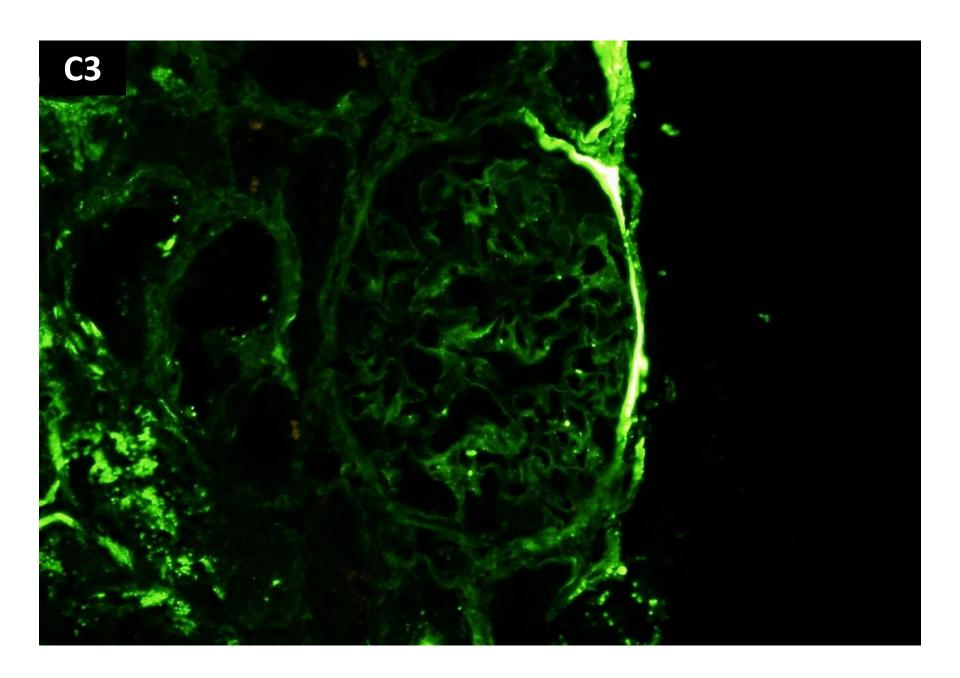

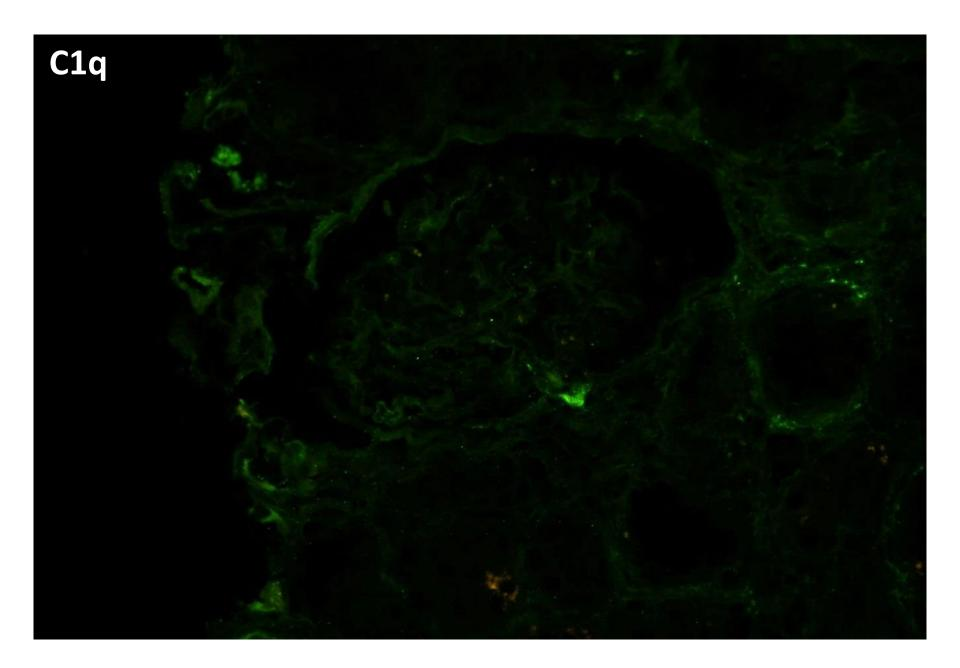



Tissue received for electron microscopy showed no glomeruli.

Ultrastructural studies were not performed.



















