#### SGH CASE 8: 17RE114

- Clinical History:
  - 60+ years old. Male. Absolute peripheral lymphocytosis 42 x 10^9/L.
- Specimen:
  - Bone marrow trephine biopsy

## SGH CASE 8: 17RE114 H&E

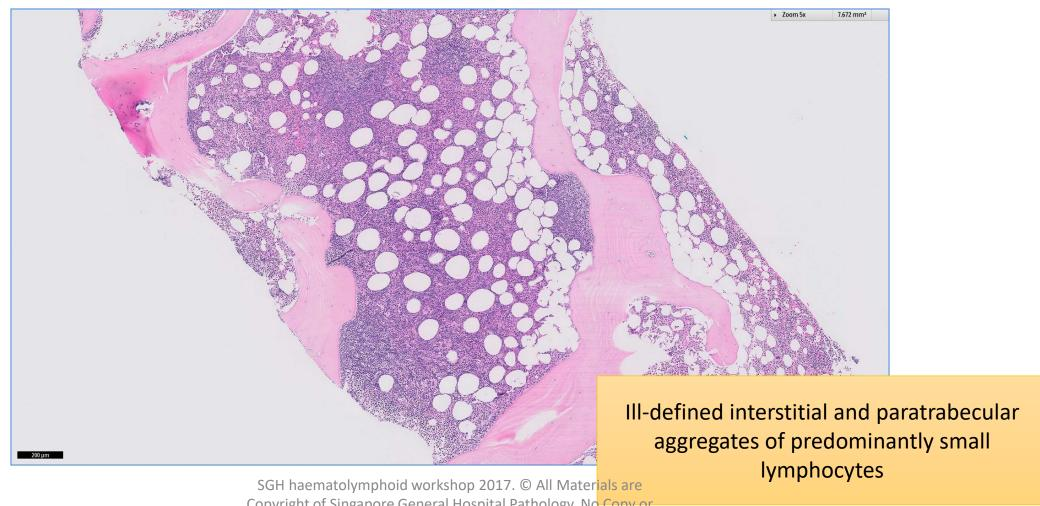

# SGH CASE 8: 17RE114 H&E

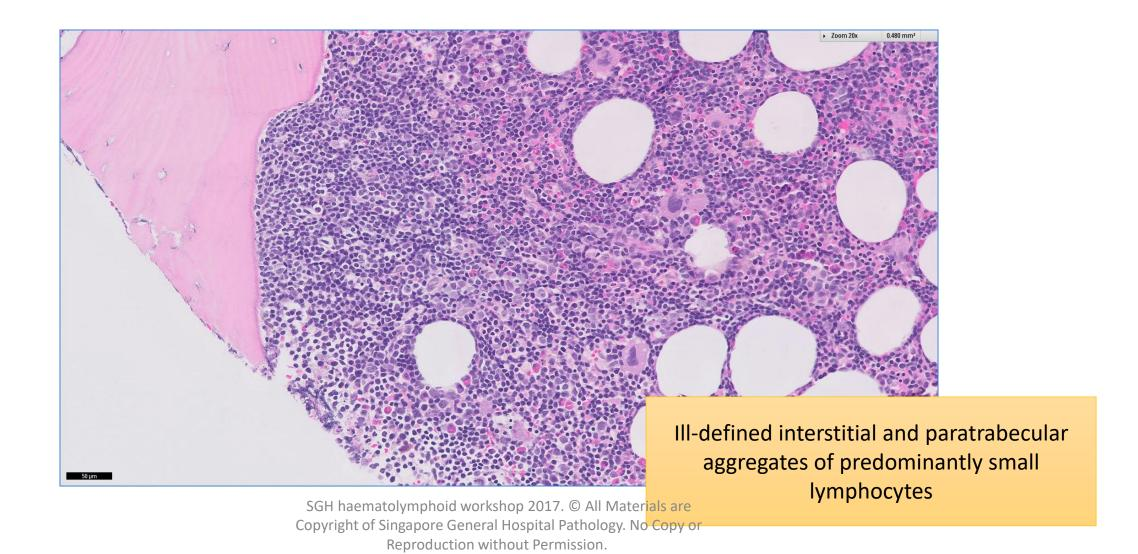

### SGH CASE 8: 17RE114 H&E

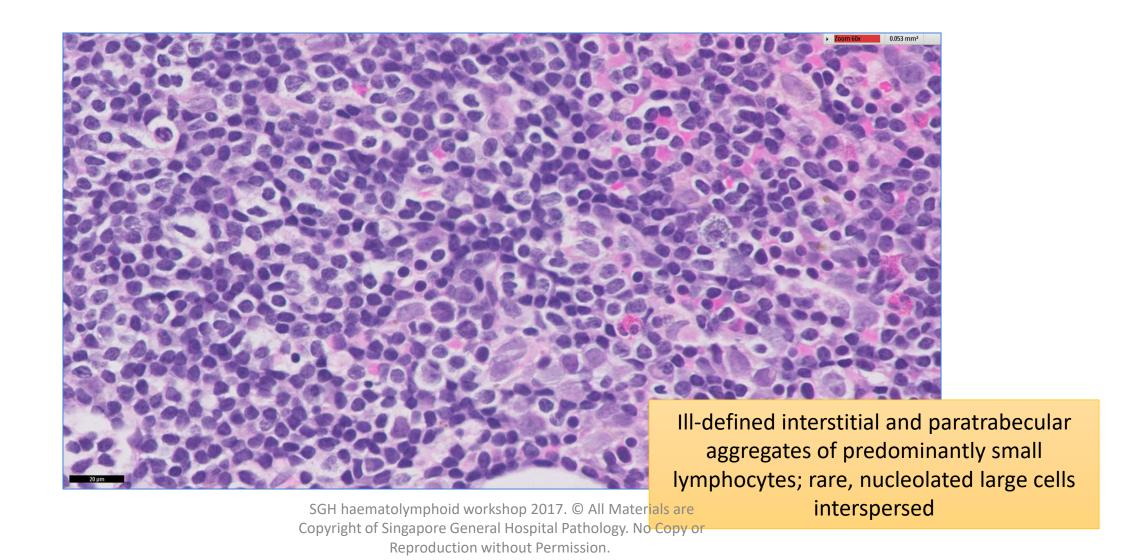

# SGH CASE 8: 17RE114 CD20

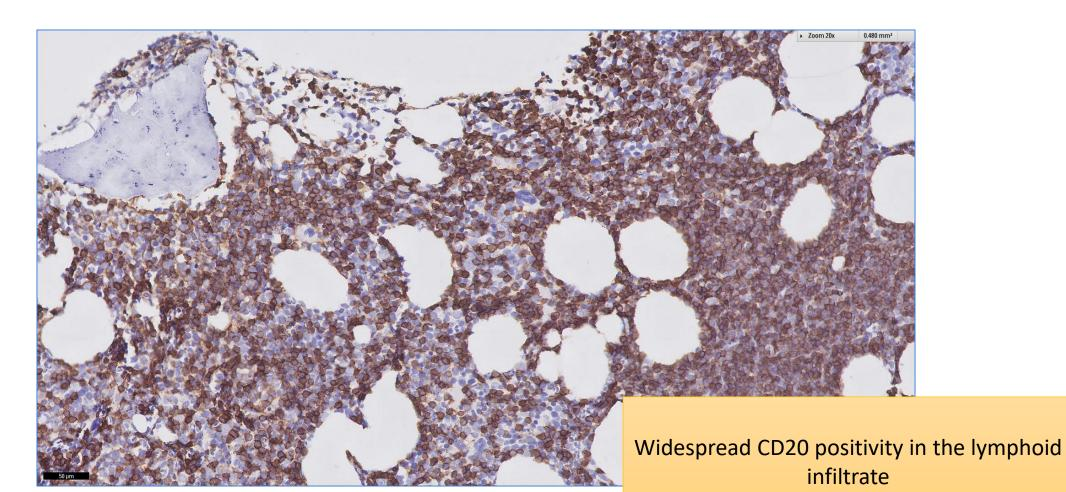

## SGH CASE 8: 17RE114 CD79A

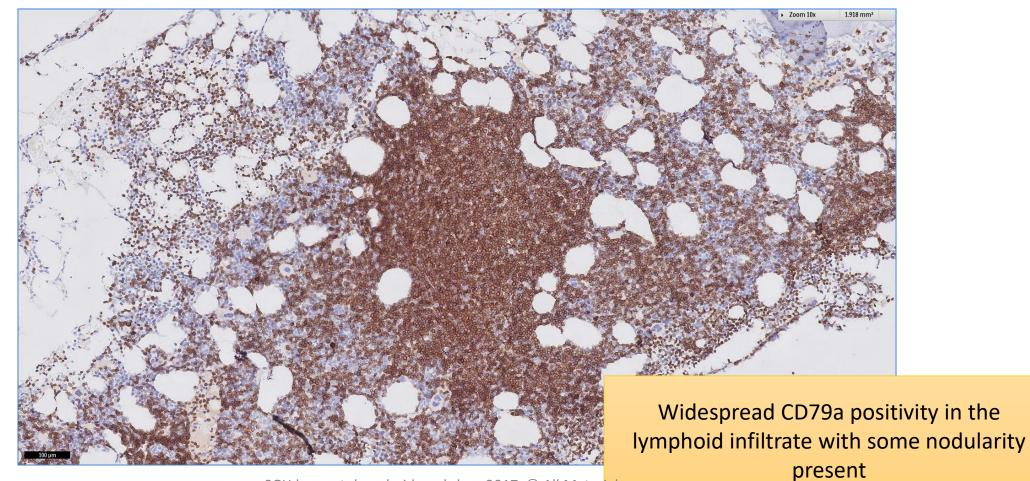

## SGH CASE 8: 17RE114 KI67

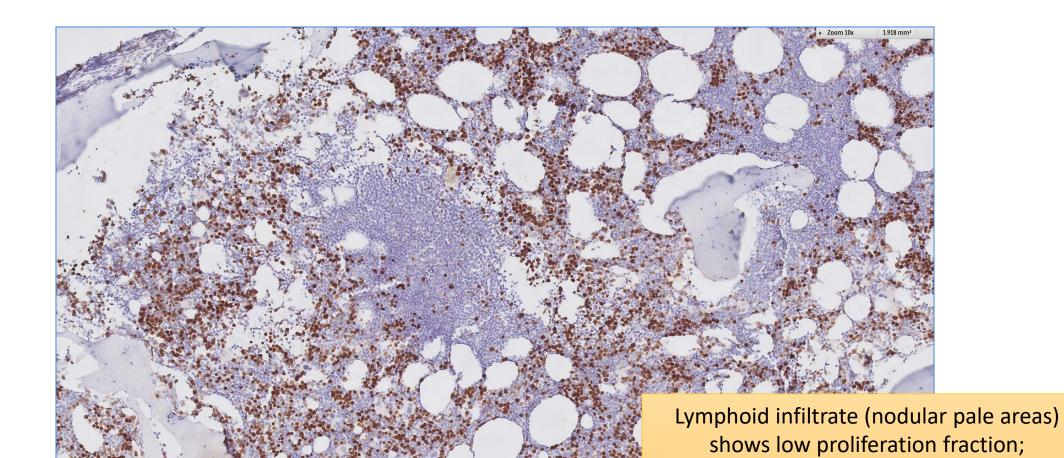

SGH haematolymphoid workshop 2017. © All Materials are Copyright of Singapore General Hospital Pathology. No Copy or Reproduction without Permission.

proliferation largely seen in remnant

haematopoietic elements

# SGH CASE 8: 17RE114 CD5(RED) CD3(BROWN)

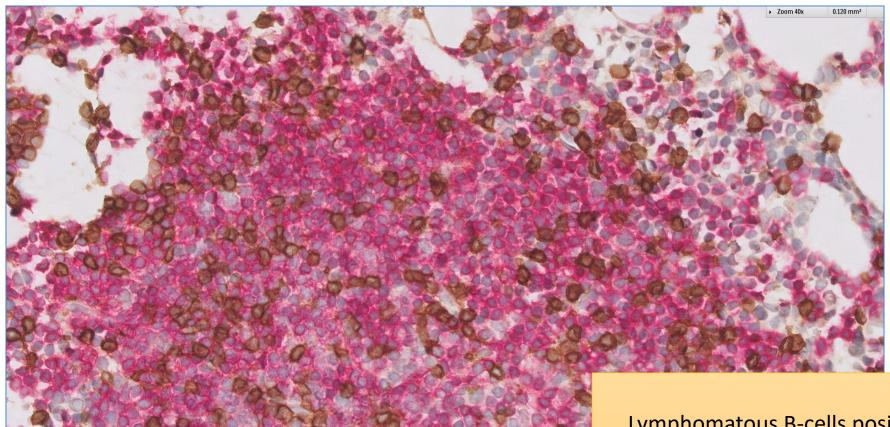

Lymphomatous B-cells positive for CD5 (red) without CD3 (brown)

# SGH CASE 8: 17RE114 CD23

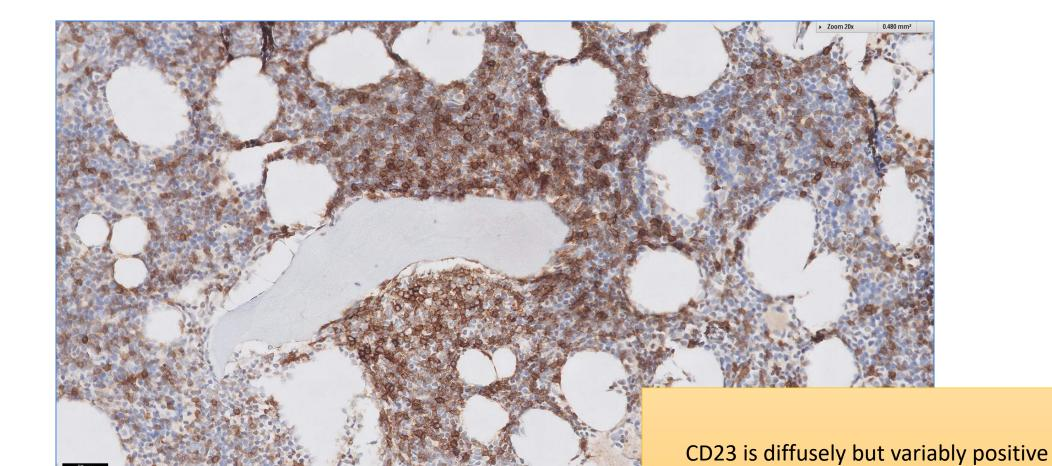

## SGH CASE 8: 17RE114 CD23

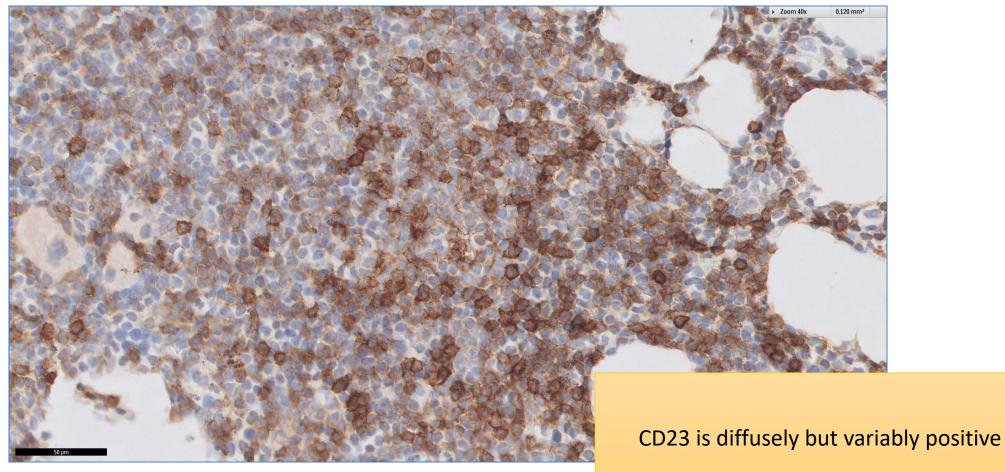

# SGH CASE 8: 17RE114 CYCLIN D1

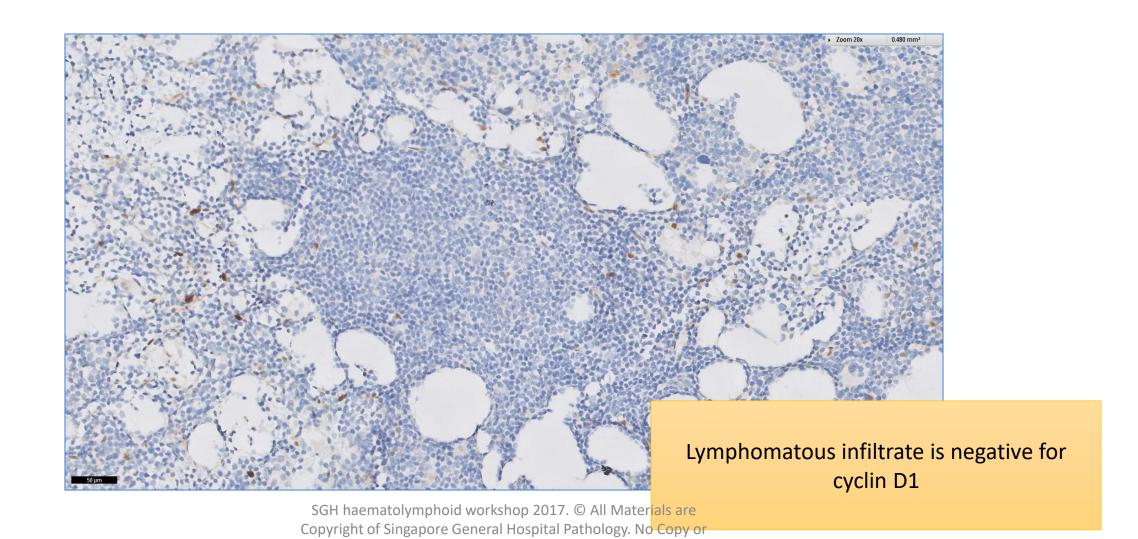

Reproduction without Permission.

# SGH CASE 8: 17RE114 P27

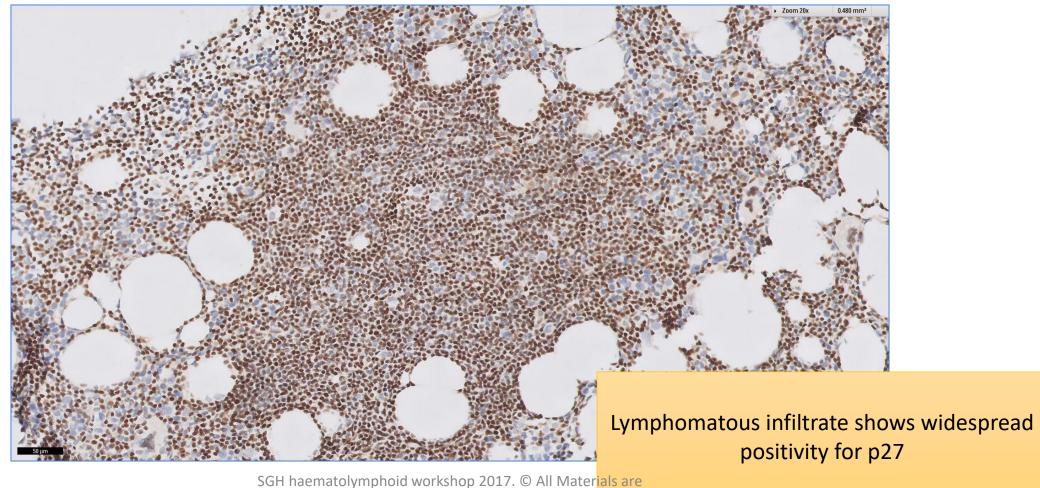

## SGH CASE 8: 17RE114

• Chronic Lymphocytic Leukaemia