

Case 23

Adult female.

Left breast 2 o'clock 4cm solid-cystic mass; ultrasound guided core biopsy was reported as 'florid foreign body type multinucleated giant cell reaction with haemorrhage and necrosis'.

Subsequent excision biopsy done, section provided.



Division of Pathology Singapore General Hospital





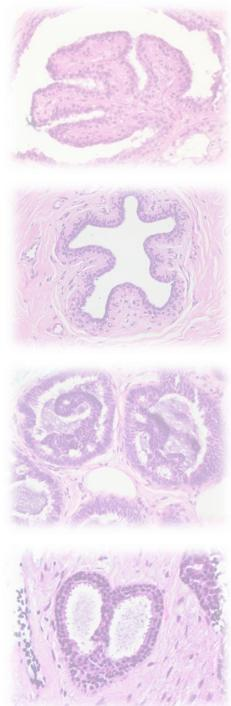

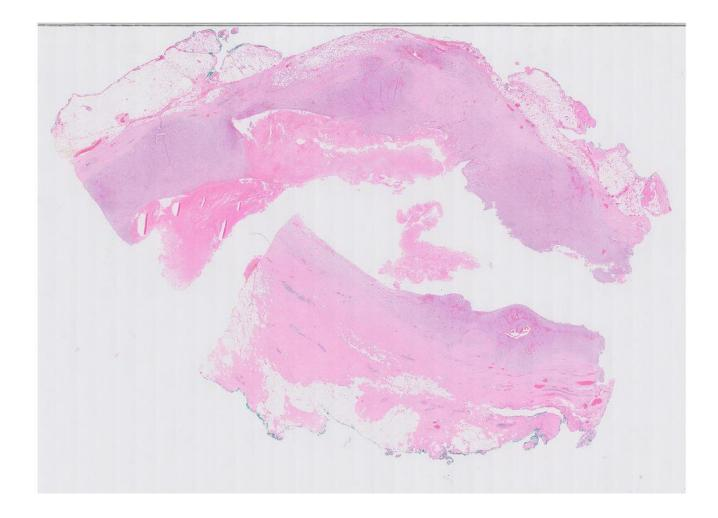









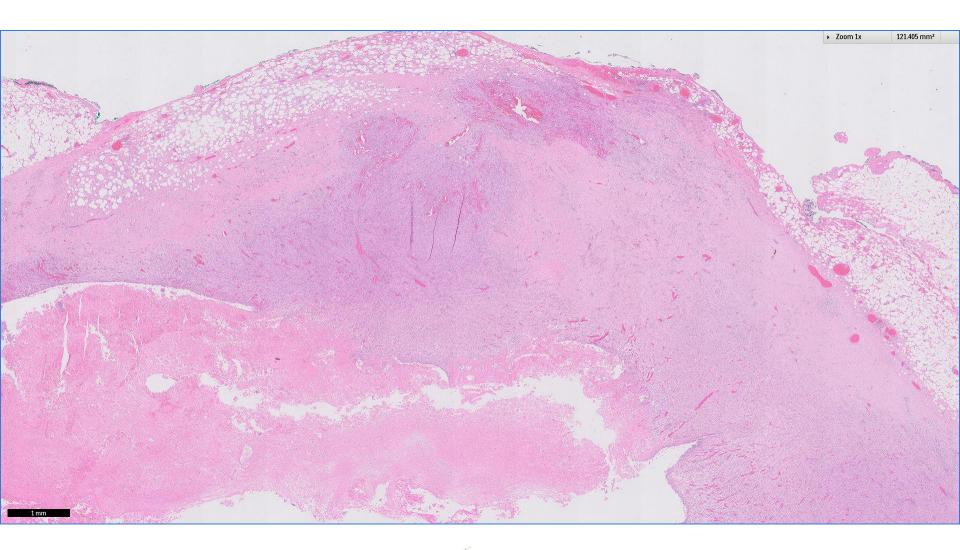

M Division of Pathology Singapore General Hospital







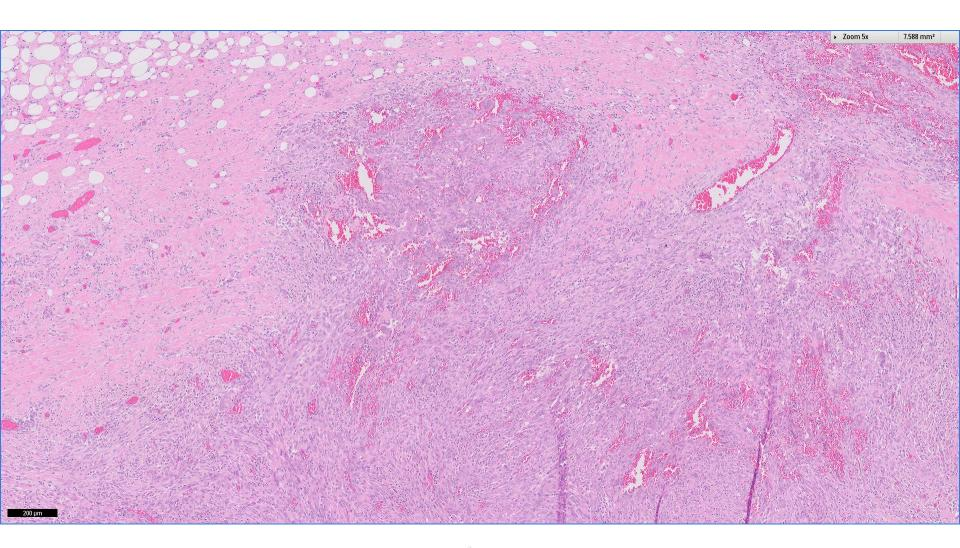









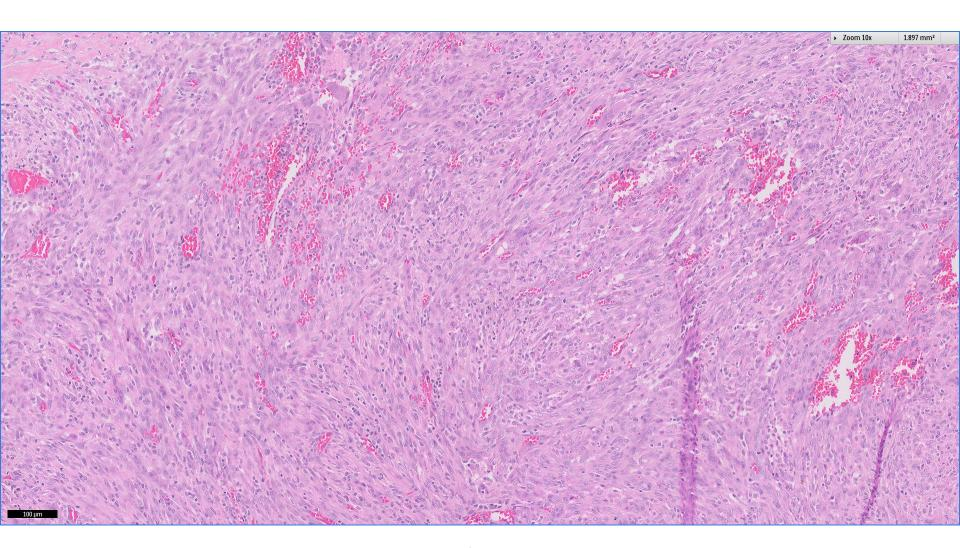









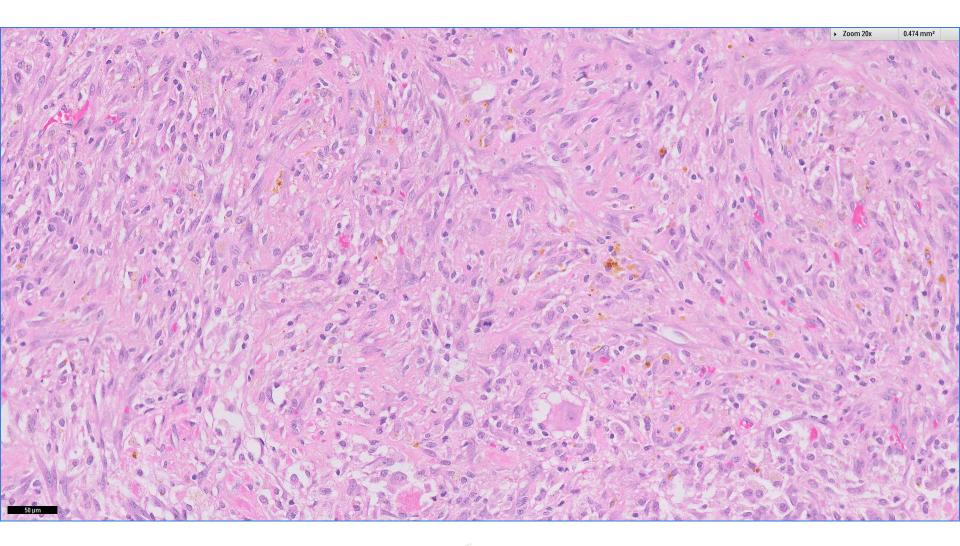

JDivision of Pathology Singapore General Hospital









Thank You







