

Case 7

59 year old Chinese female. Right mastectomy and axillary clearance showed an invasive ductal carcinoma grade 3, 3.5cm, at 10-11 o'clock, with nodal metastases. Separate lesion at 9 o'clock, section provided.

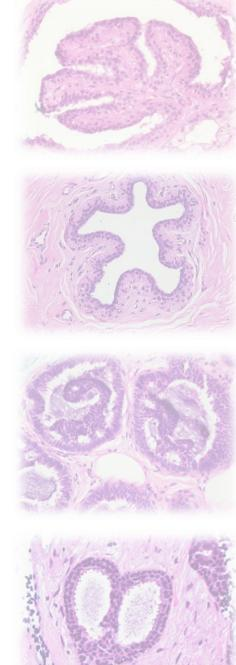







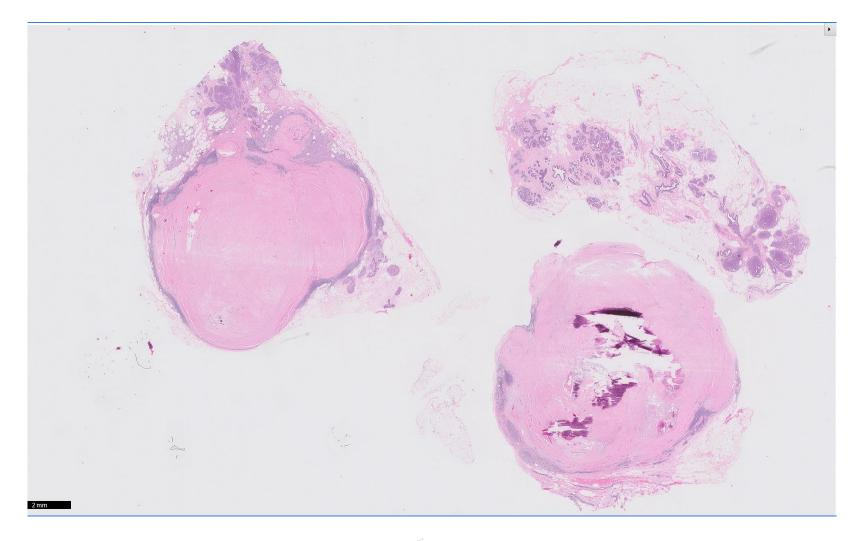









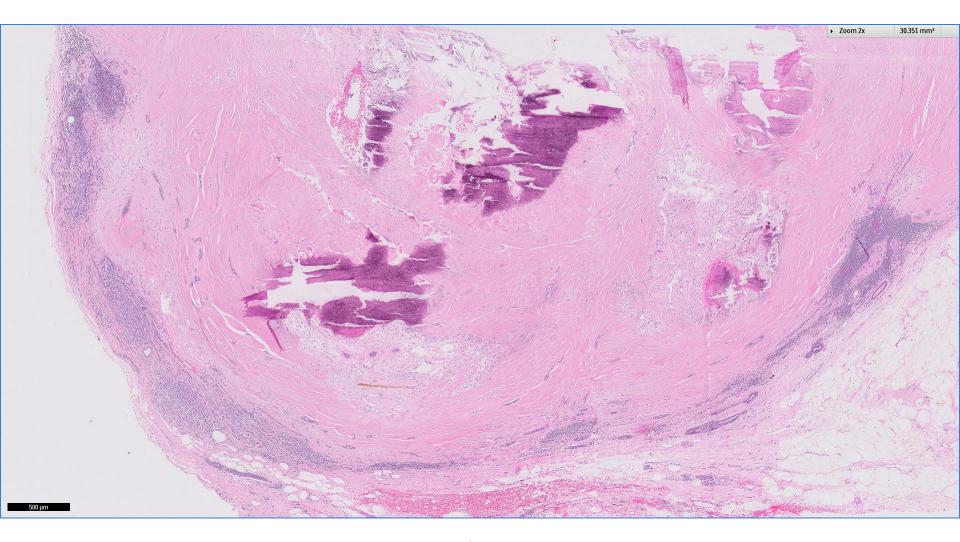









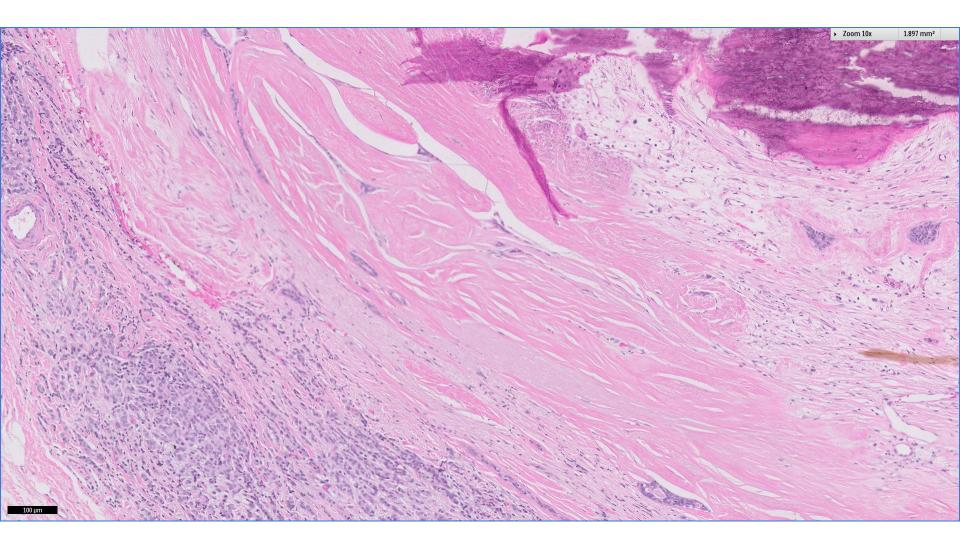

**J**Division of Pathology Singapore General Hospital







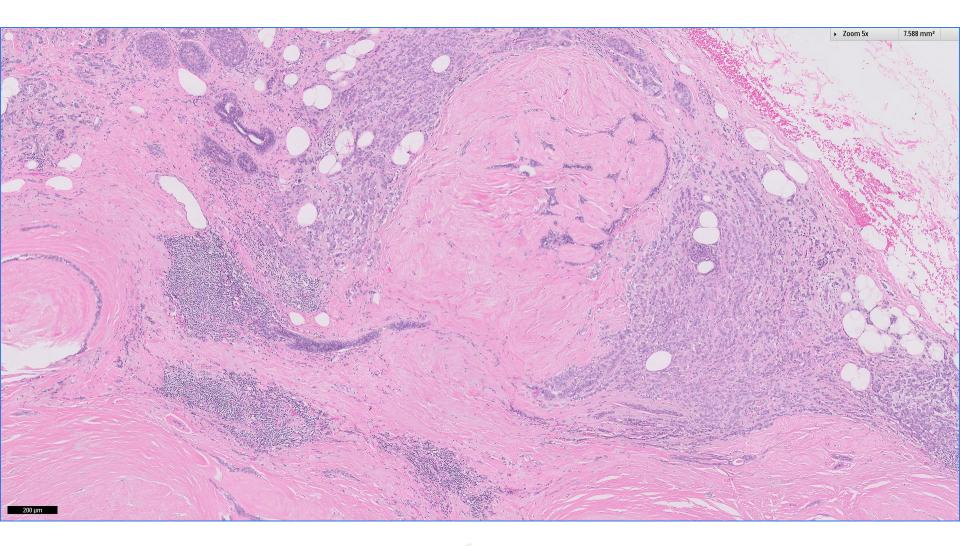









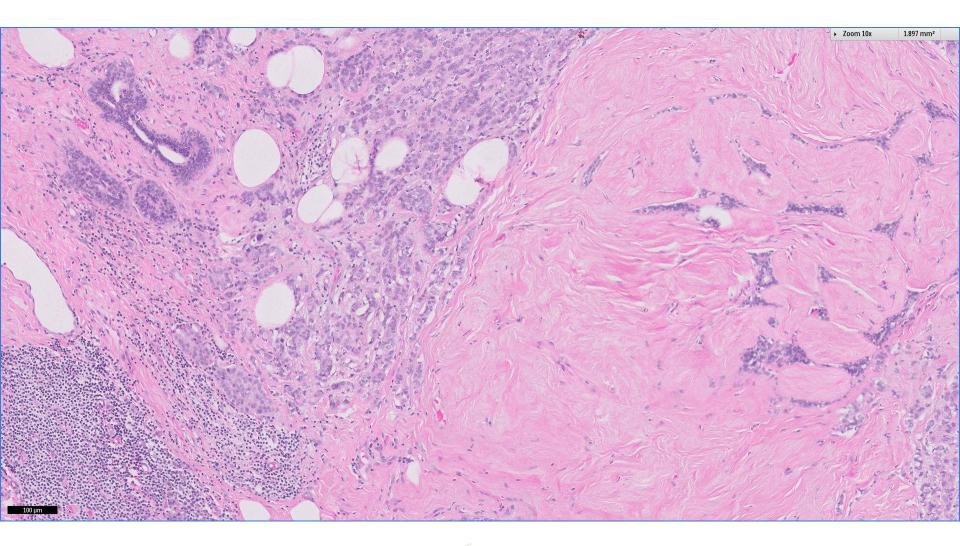

**J**Division of Pathology Singapore General Hospital









## Thank You







