

## Case 33

41 year old female. Right breast 12 o'clock tumour.

Contributed by Dr Mihir Gudi, Kandang Kerbau Women's and Children's Hospital

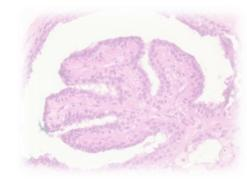

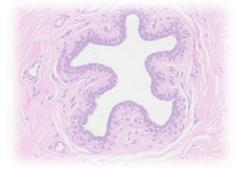

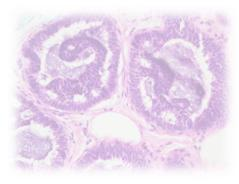

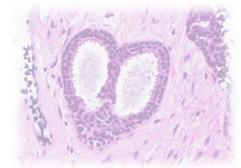







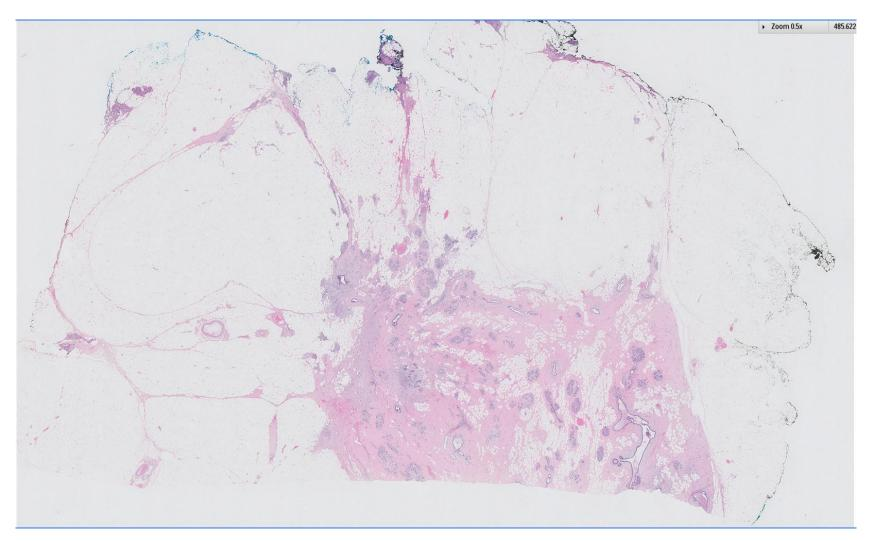







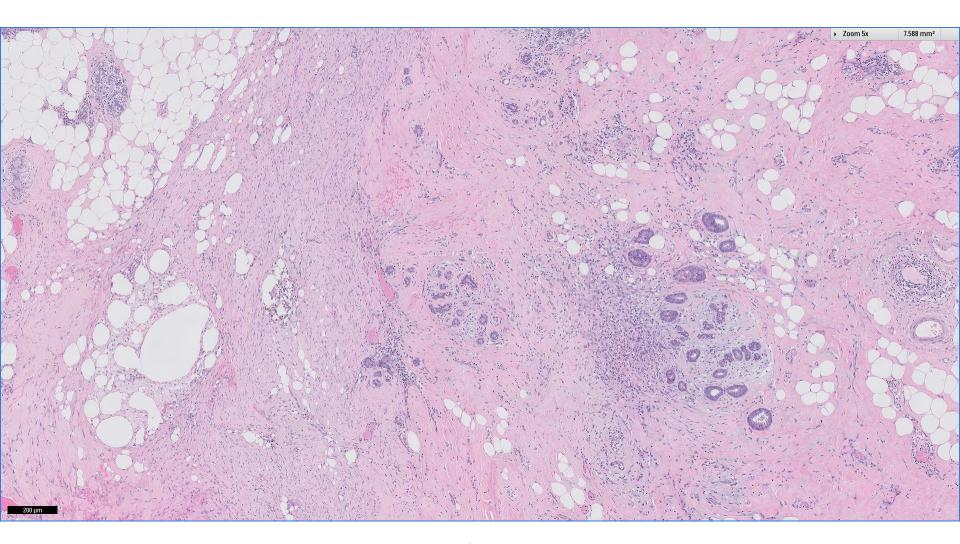







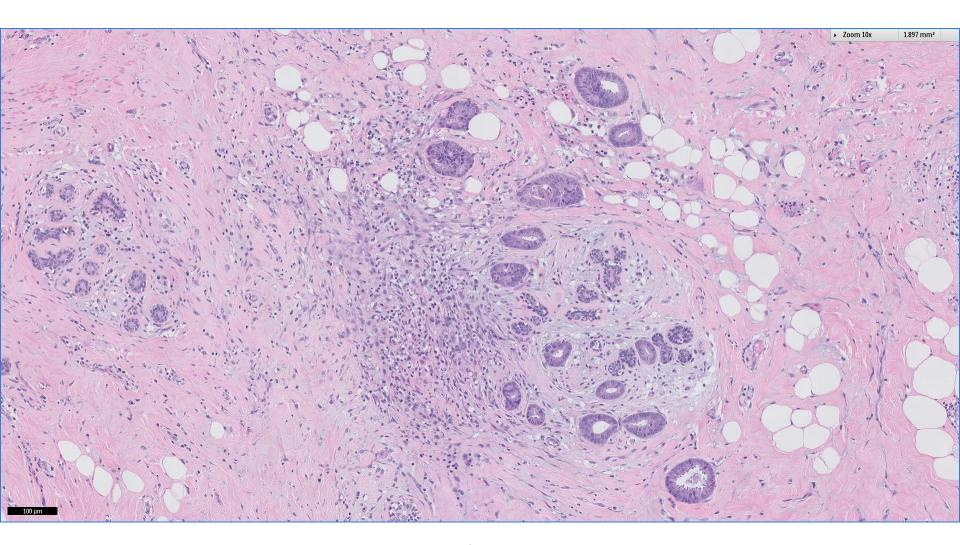







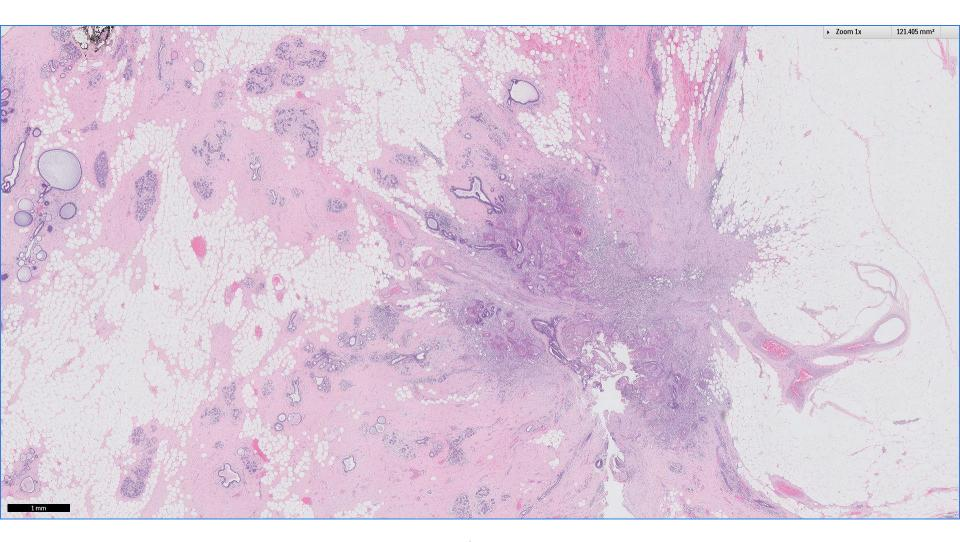







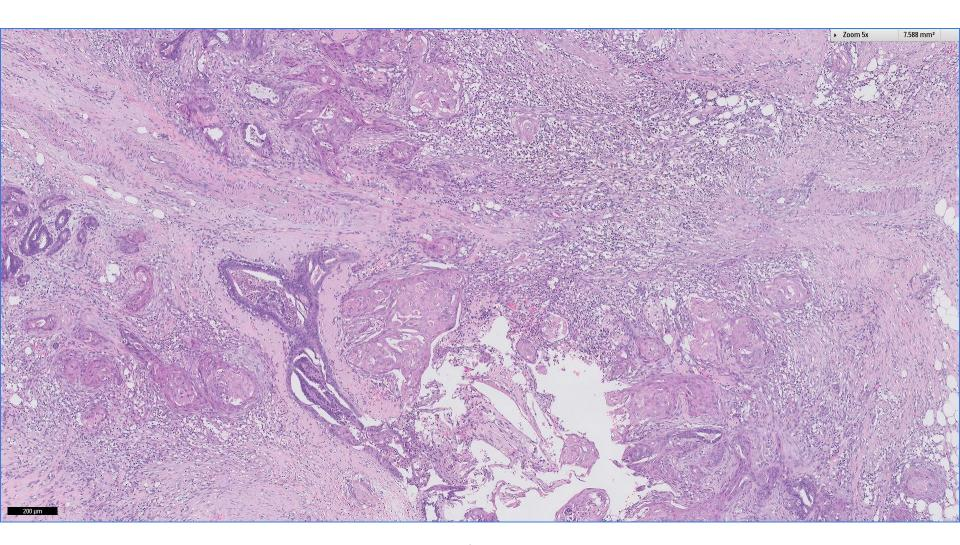







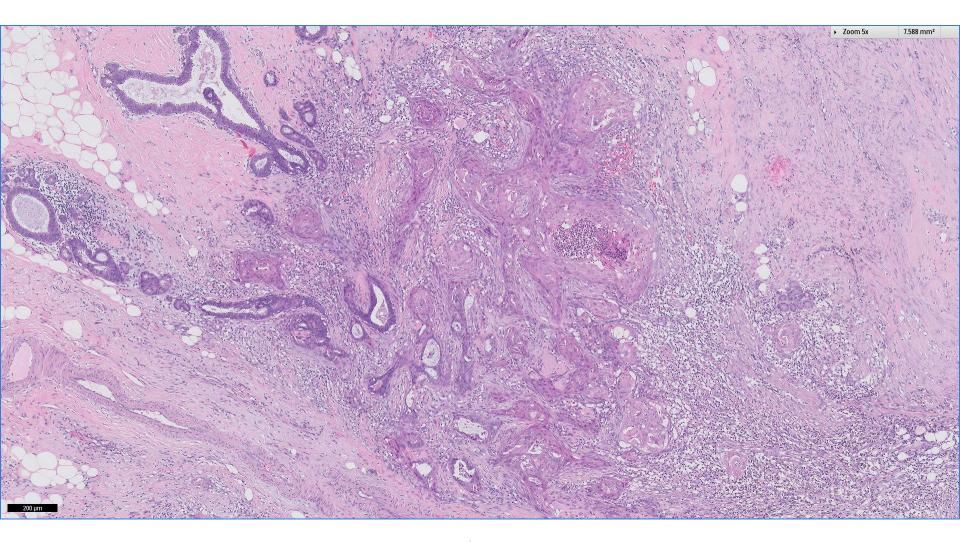







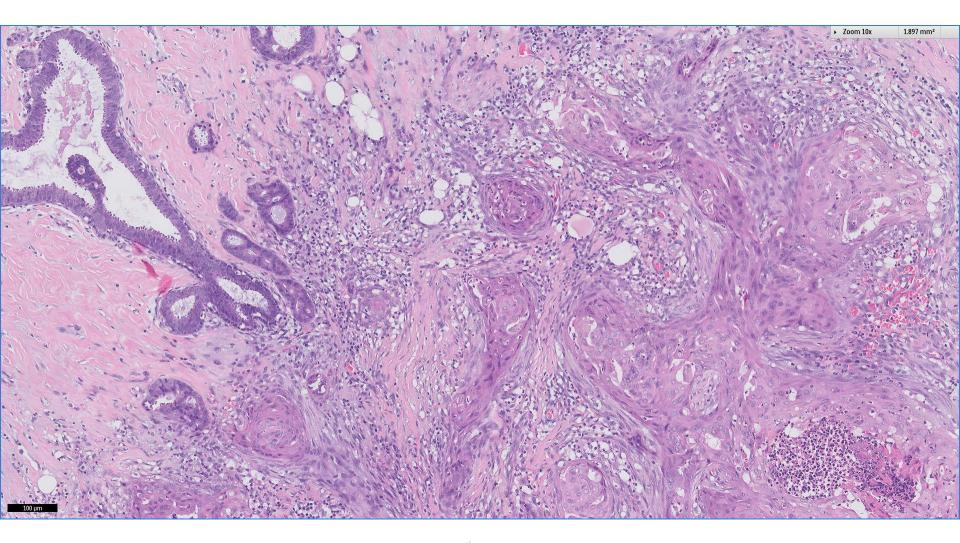







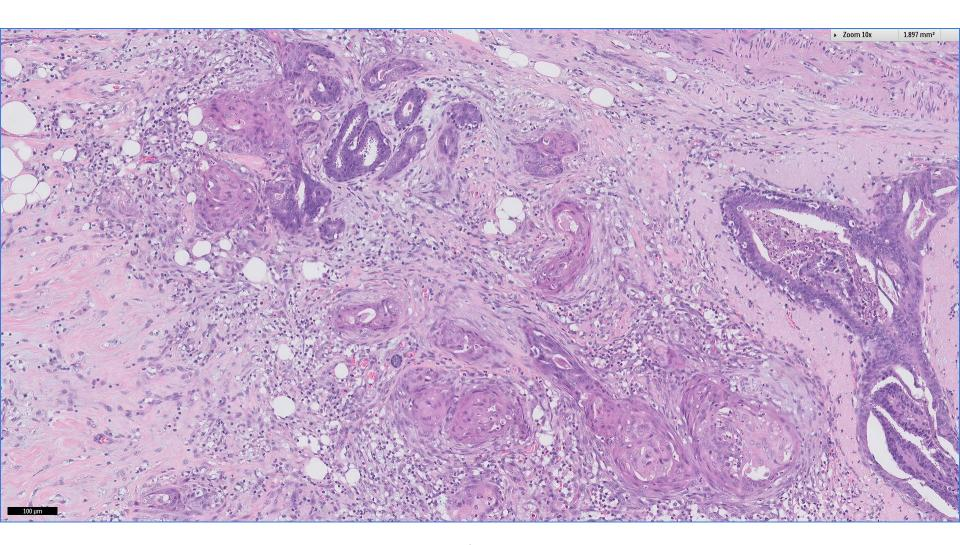









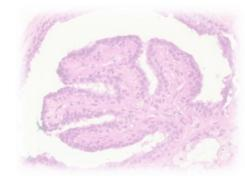

## Additional pictures

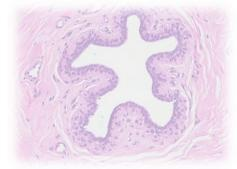

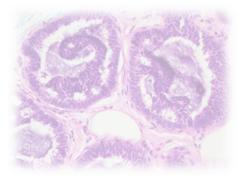







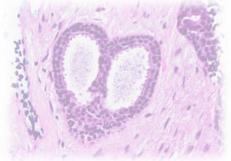

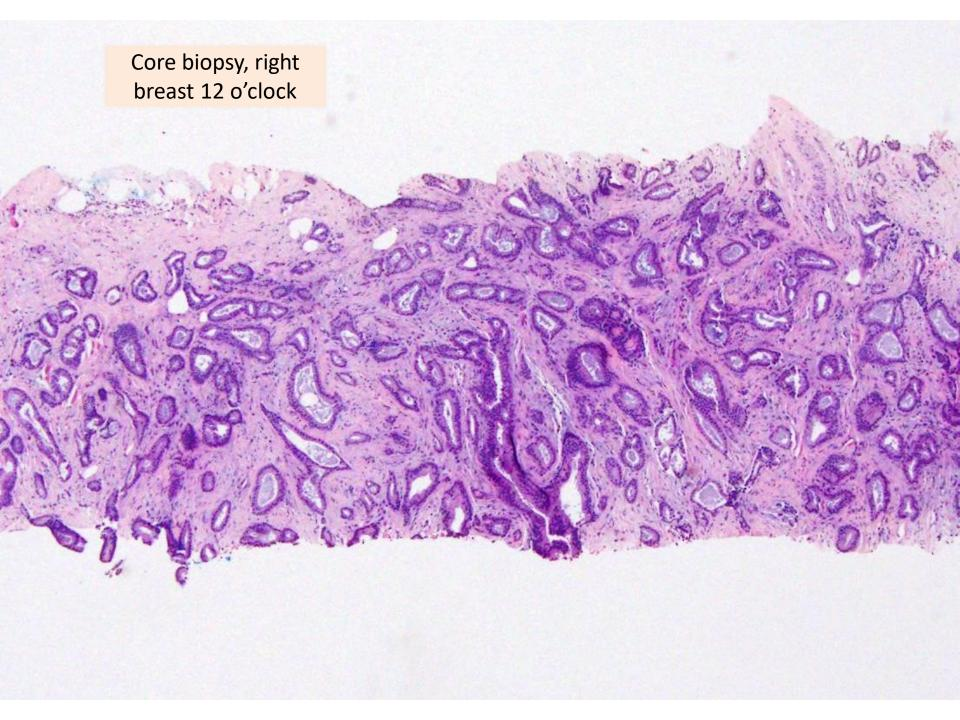

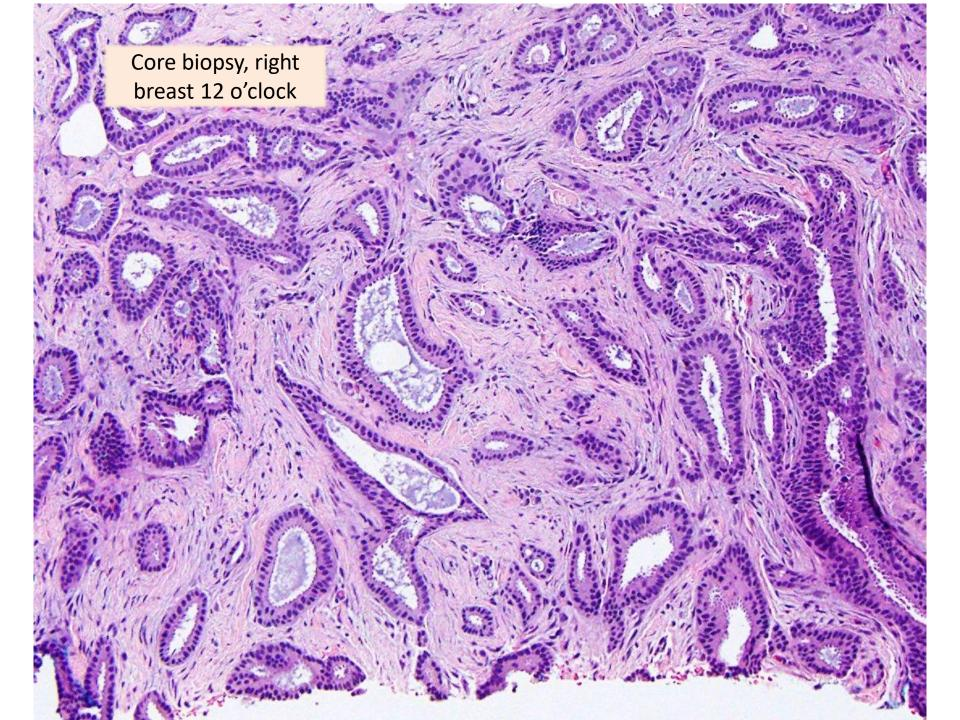

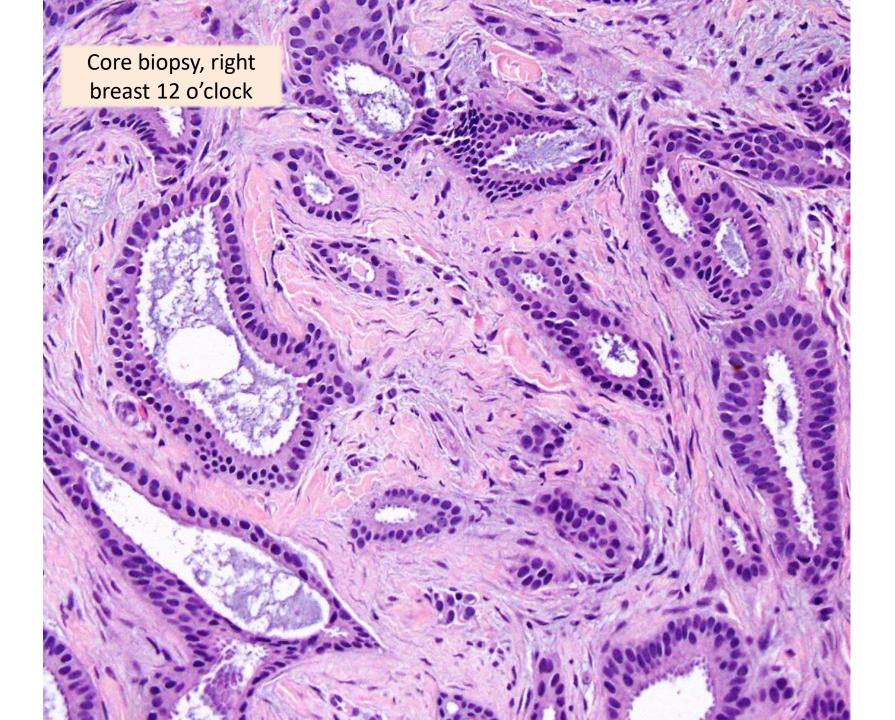

ER

PR

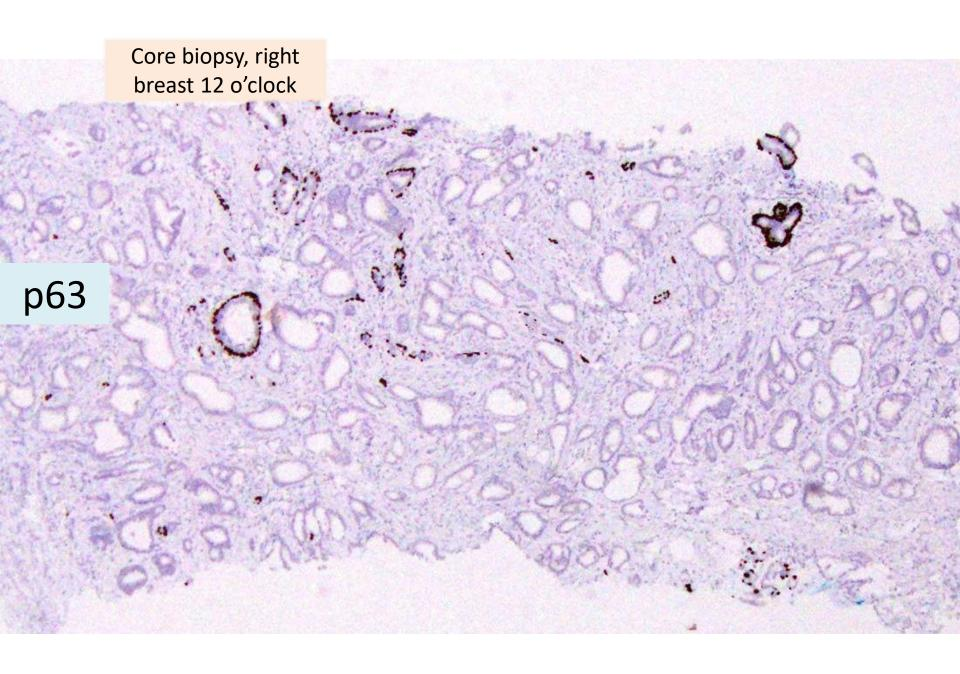

## Diagnosis, case 33

 Right breast 12 o'clock tumour: Invasive tubular carcinoma, grade 1, 10mm.

ER+, PR+, cerbB2-.

Previous biopsy site changes with reactive squamous metaplasia.





















