

Case 25

69 year old female. Breast tumour, exicision biopsy.

Contributed by Dr Andrew Lee, Nottingham UK

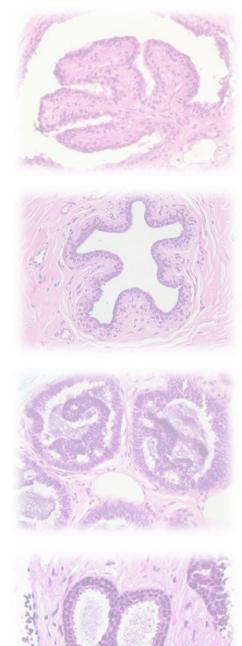







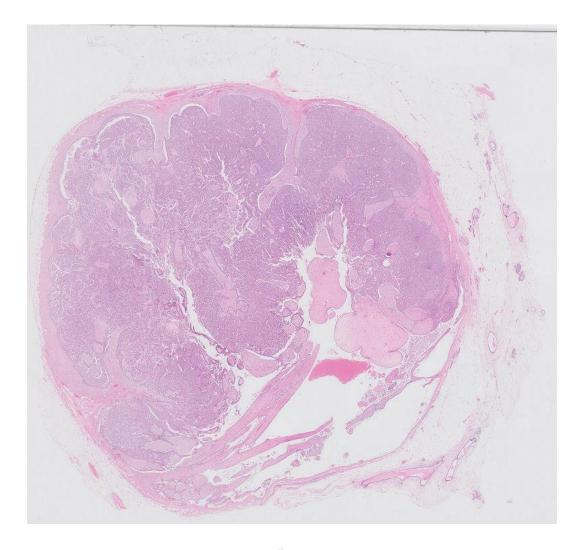







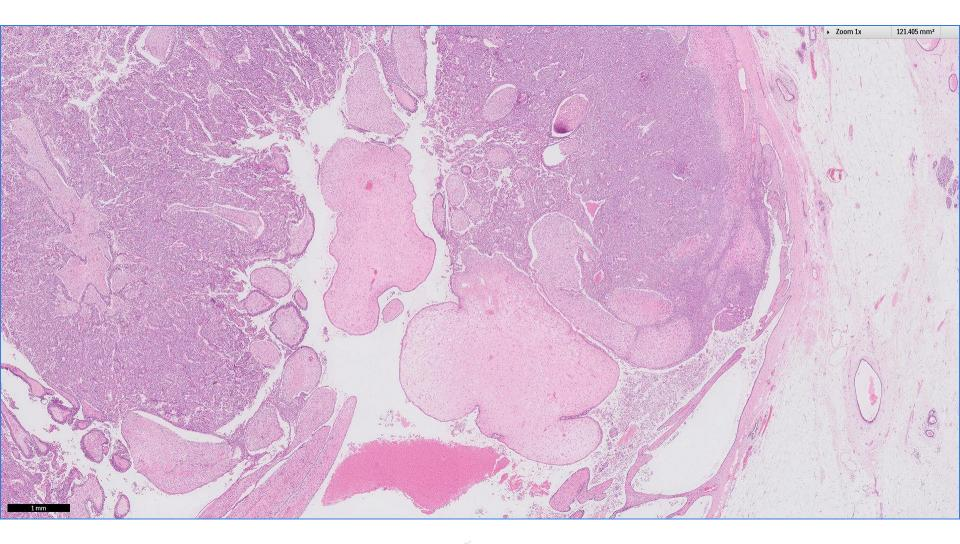







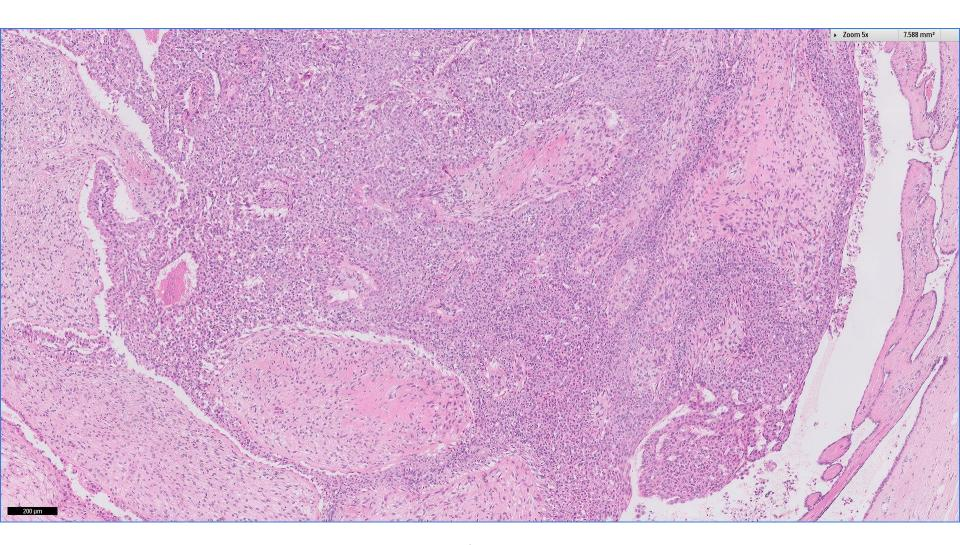







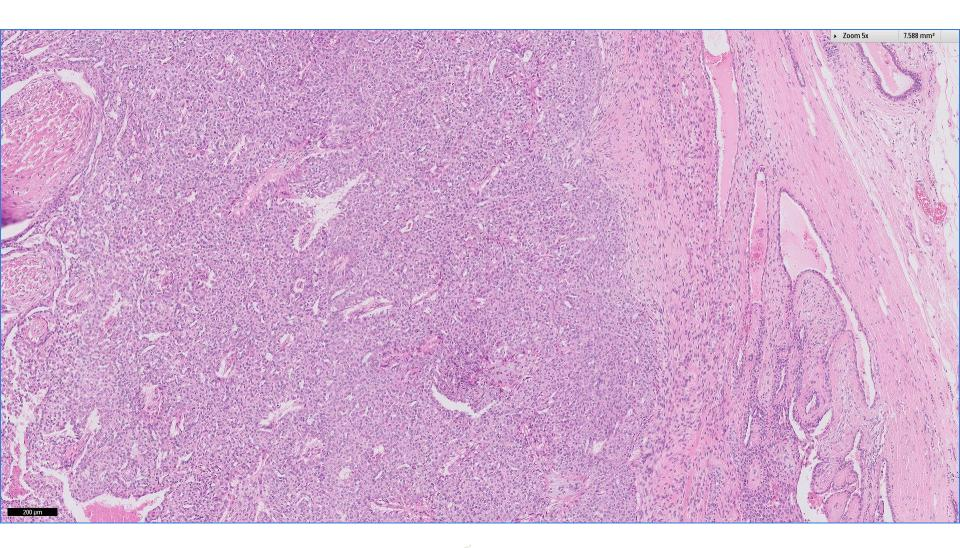







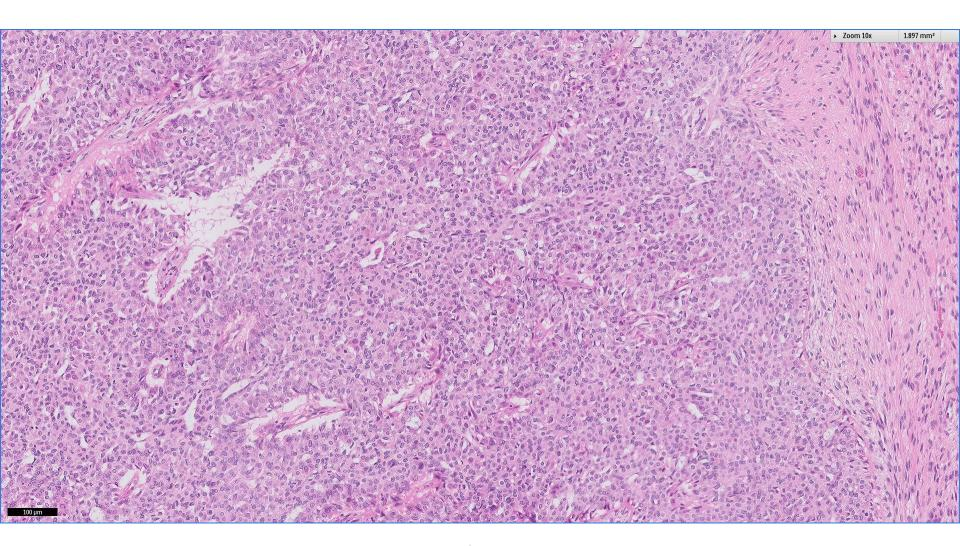









Additional pictures

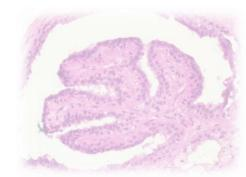

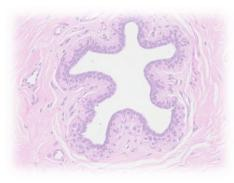

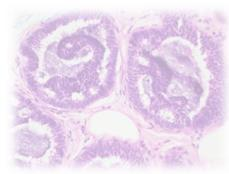







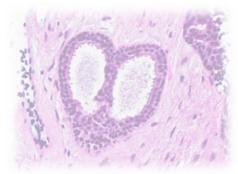

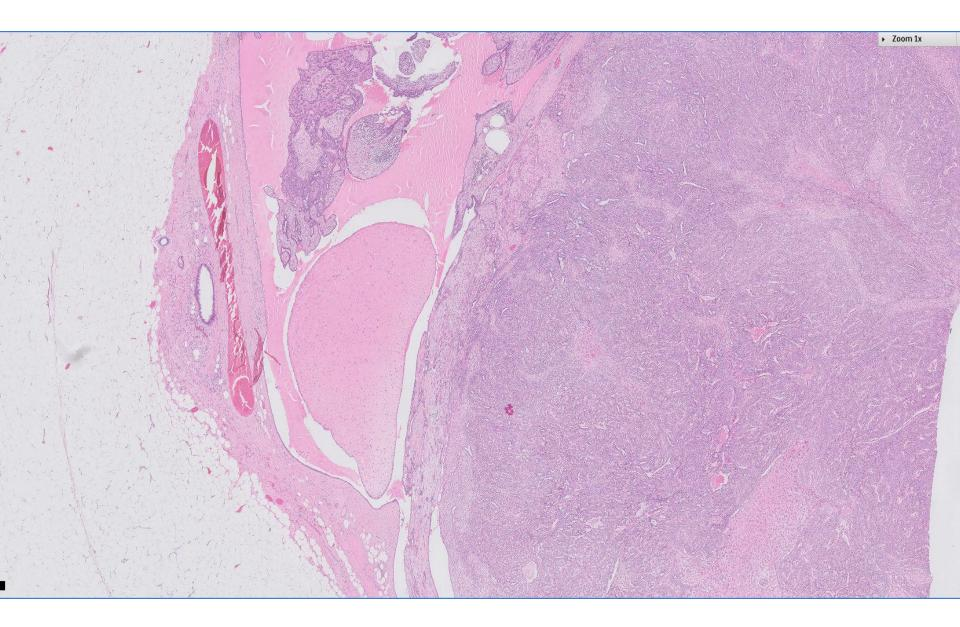

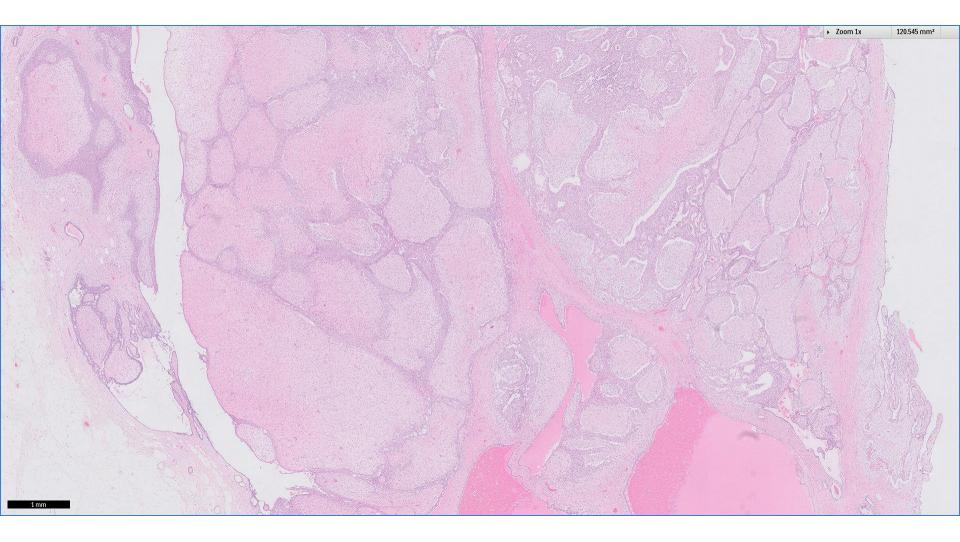

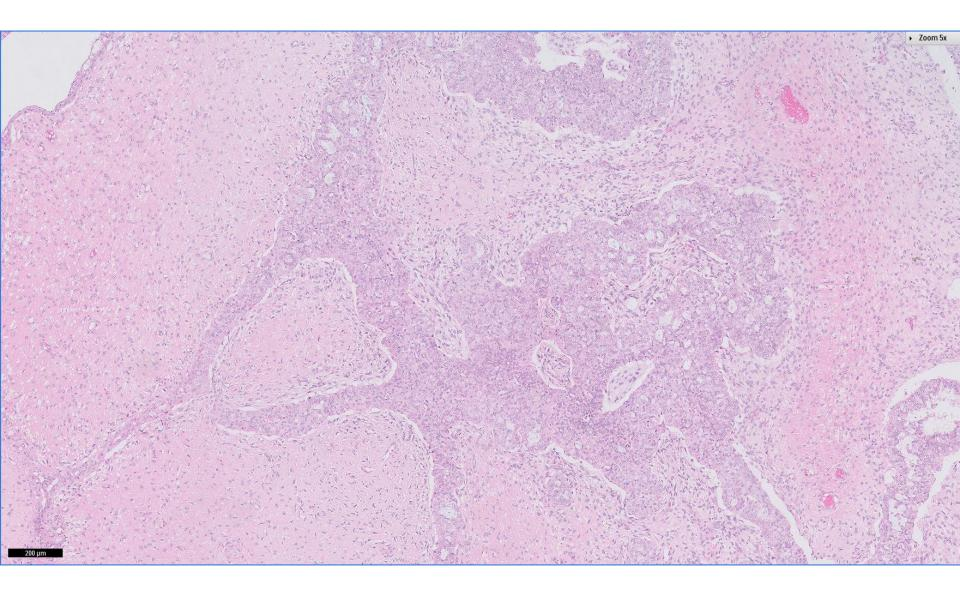

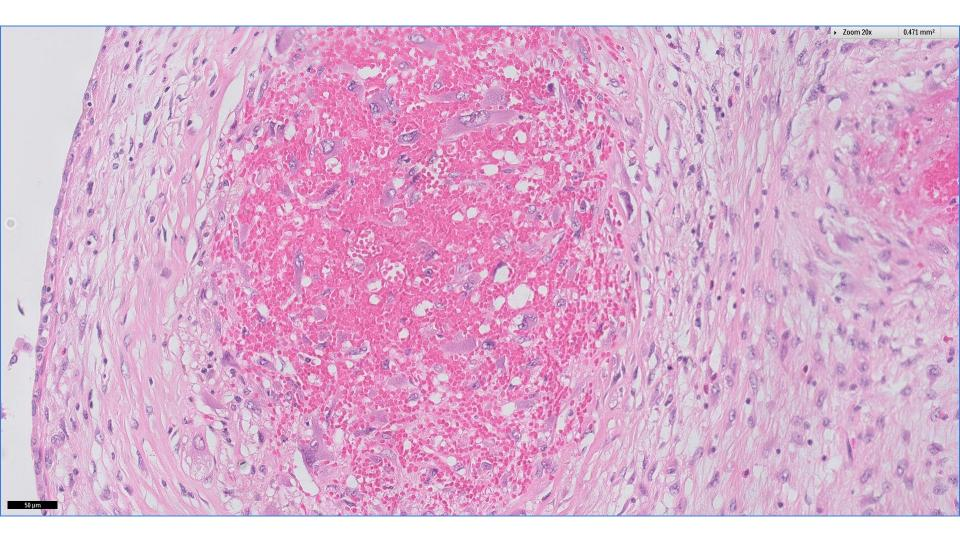

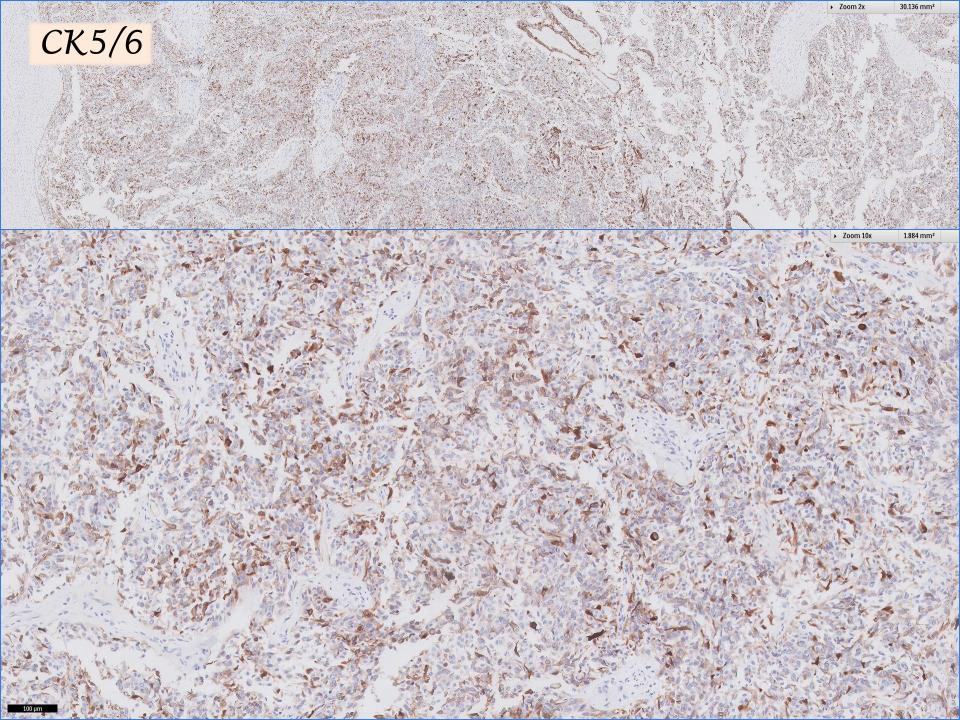

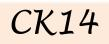

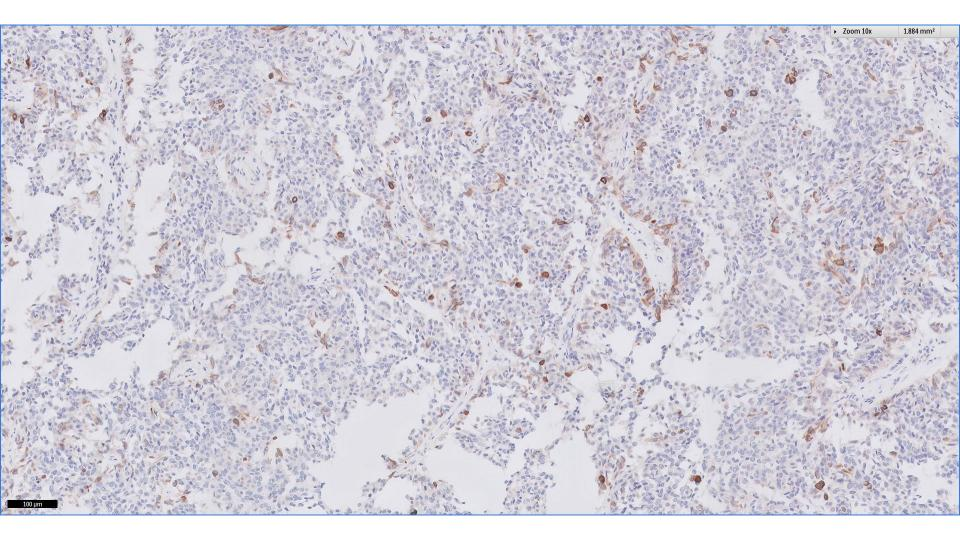

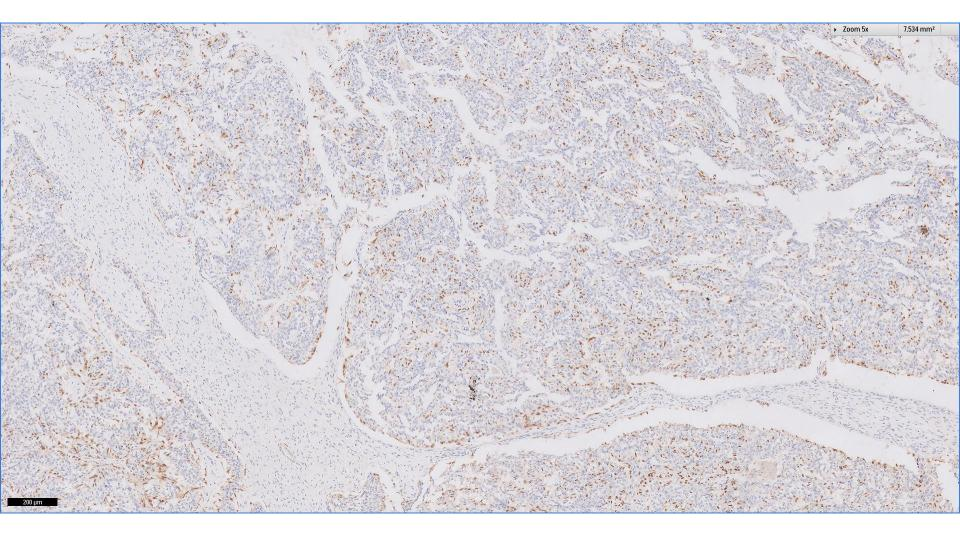



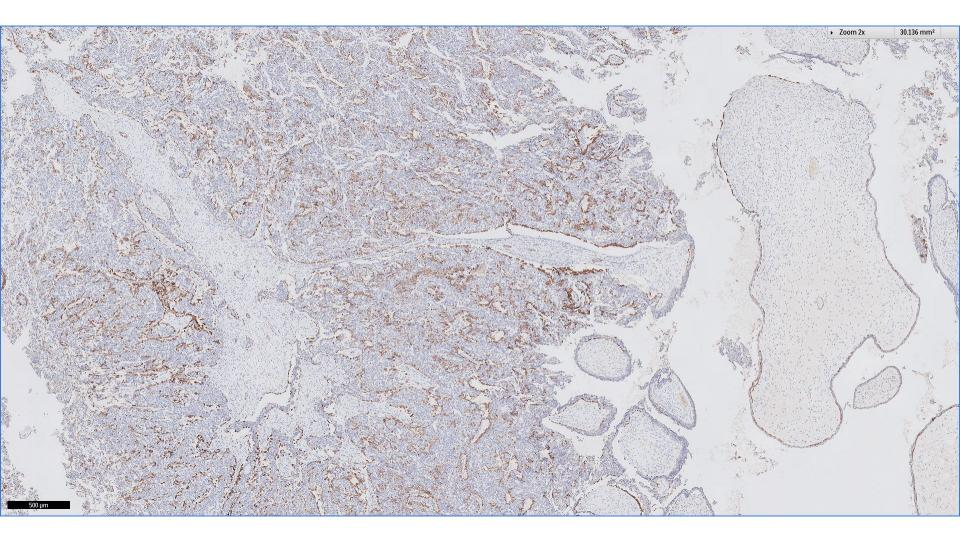

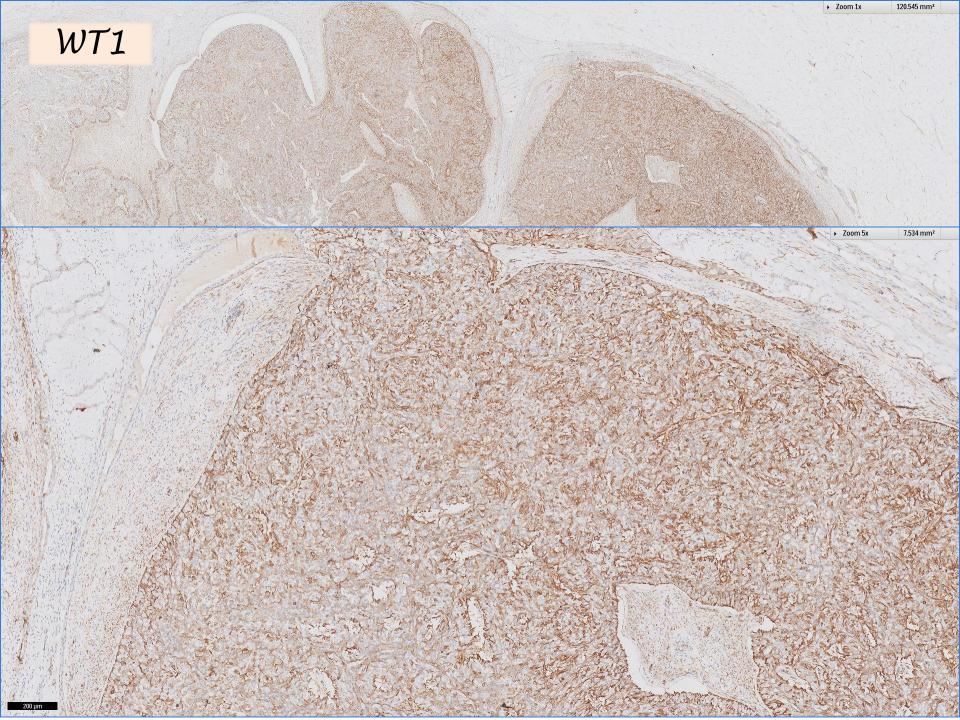

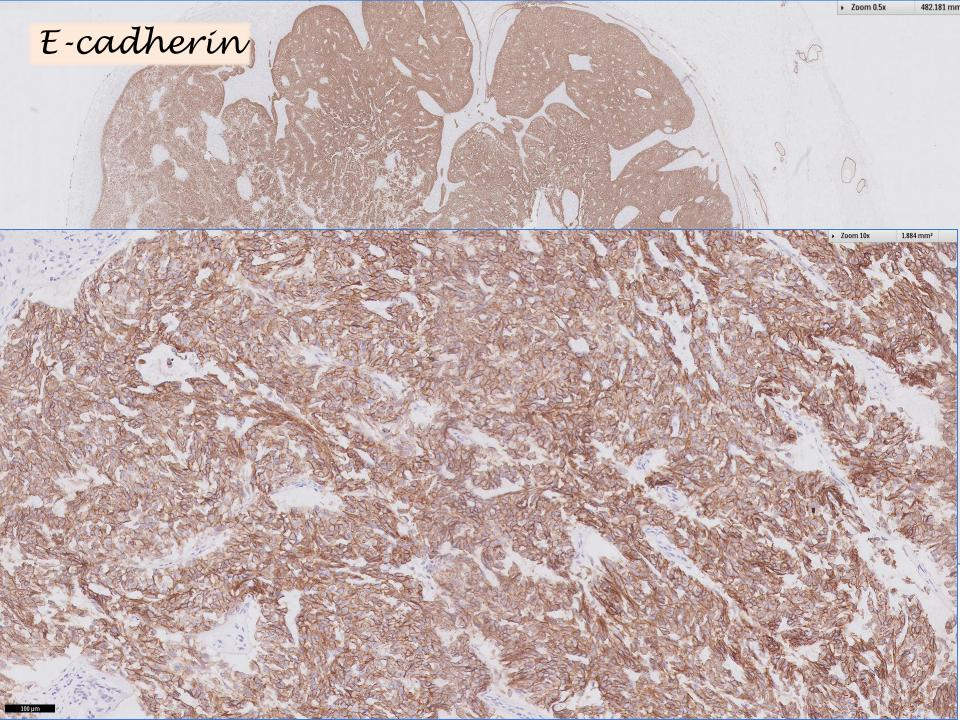

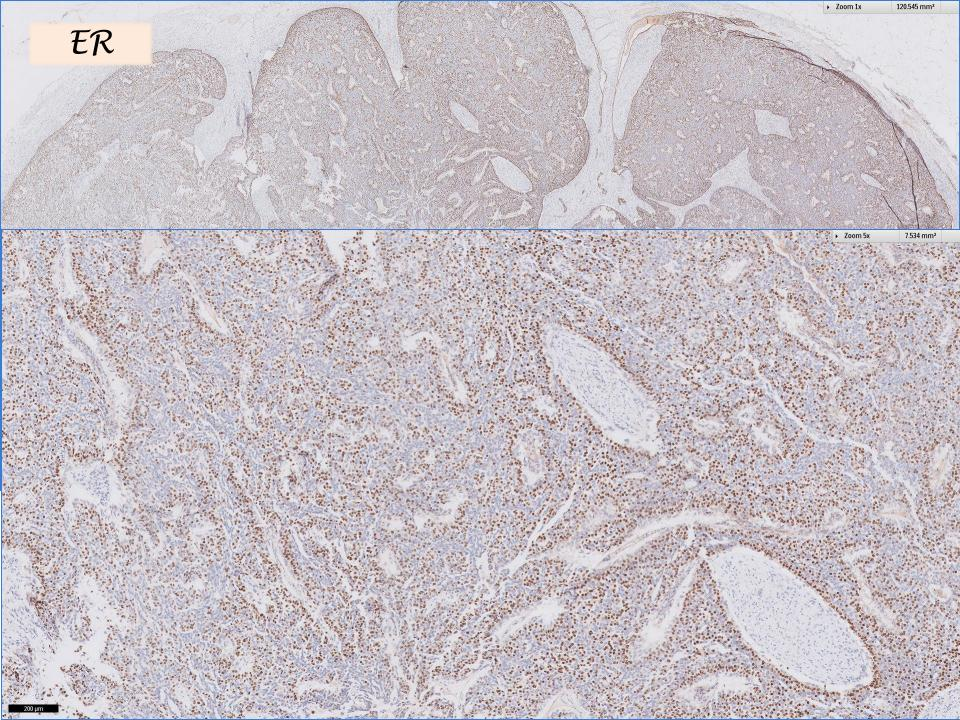

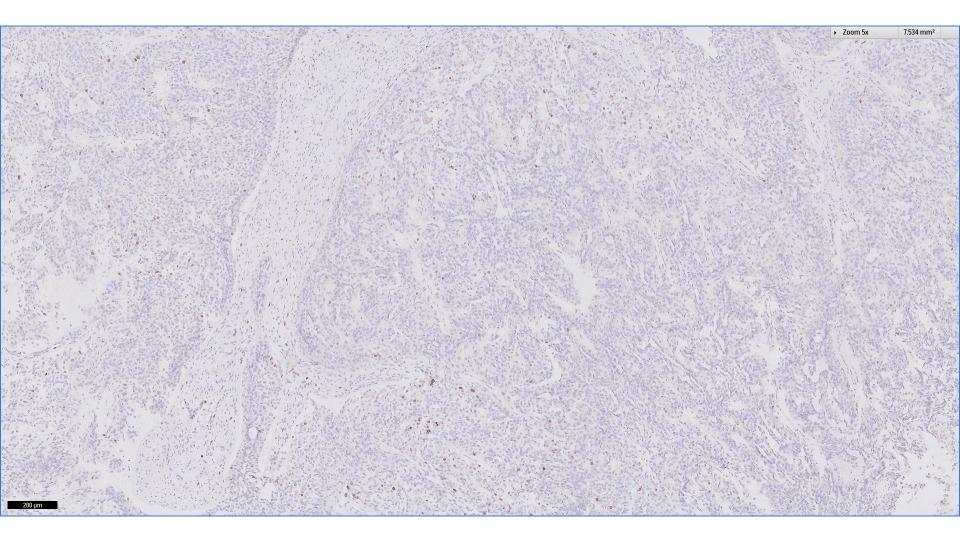

Díagnosís, case 25

 Breast tumour, excision biopsy: Benign phyllodes tumour with solidpapillary proliferation incorporating an adenomyoepitheliomatous component.

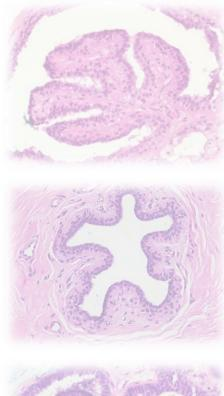

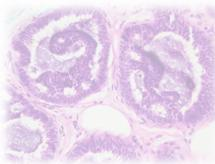







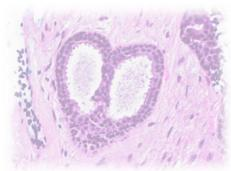



Thank You





