

Case 22

37 year old Chinese female. Left breast lump, excision biopsy.

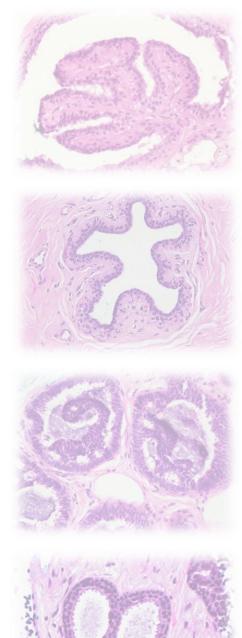







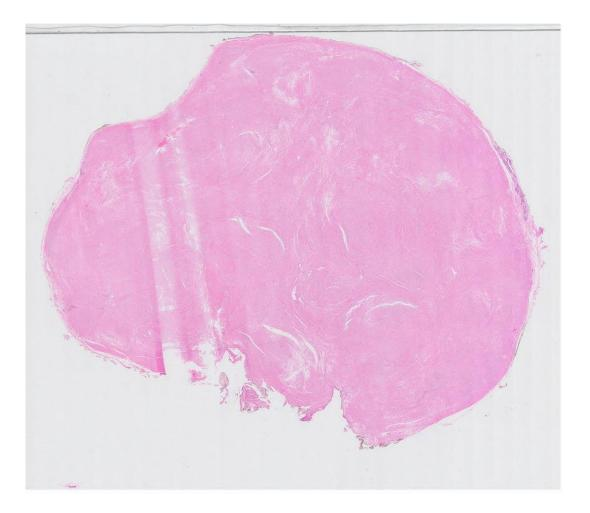







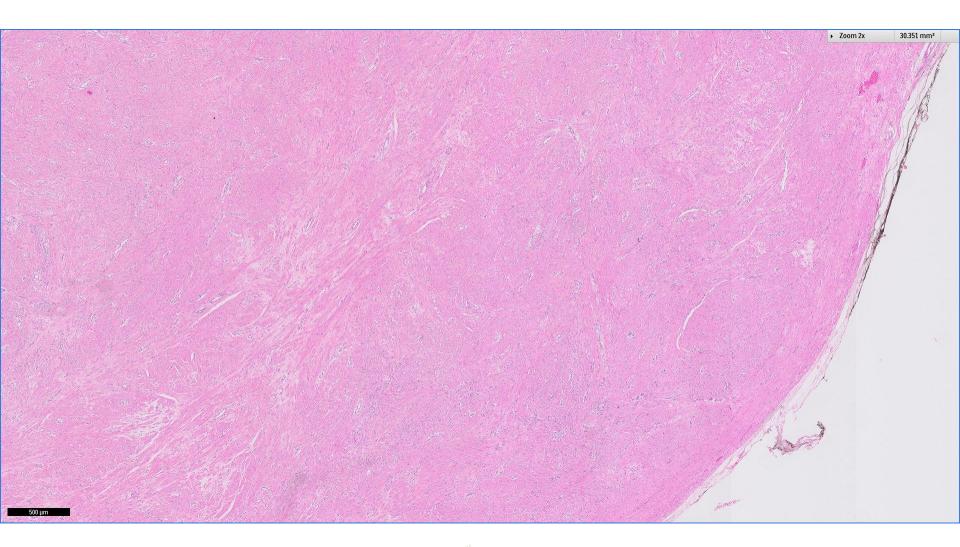









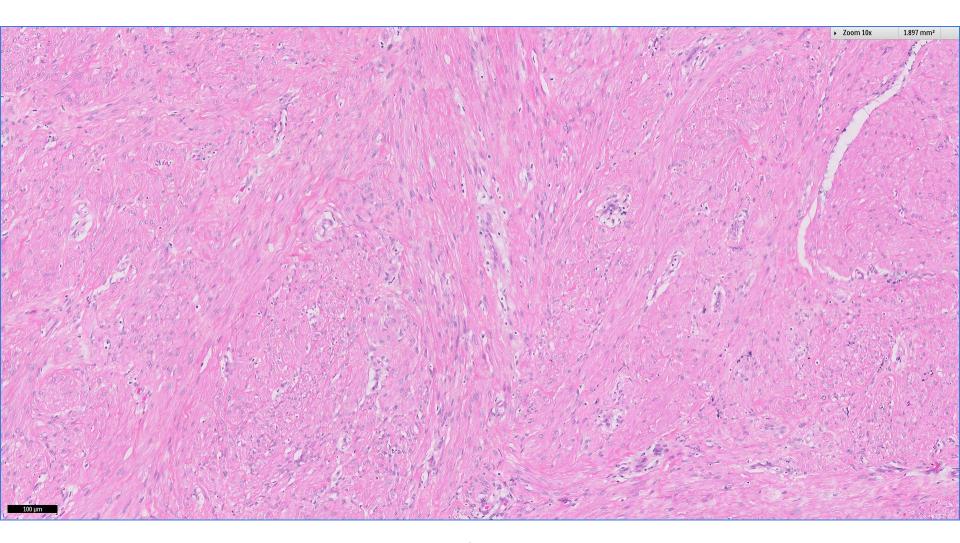

JDivision of Pathology Singapore General Hospital







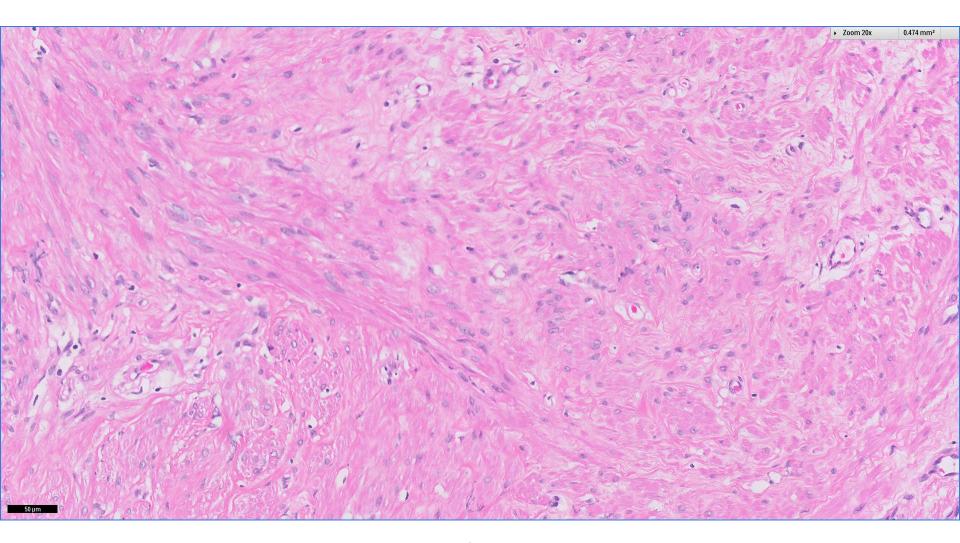

JDivision of Pathology Singapore General Hospital







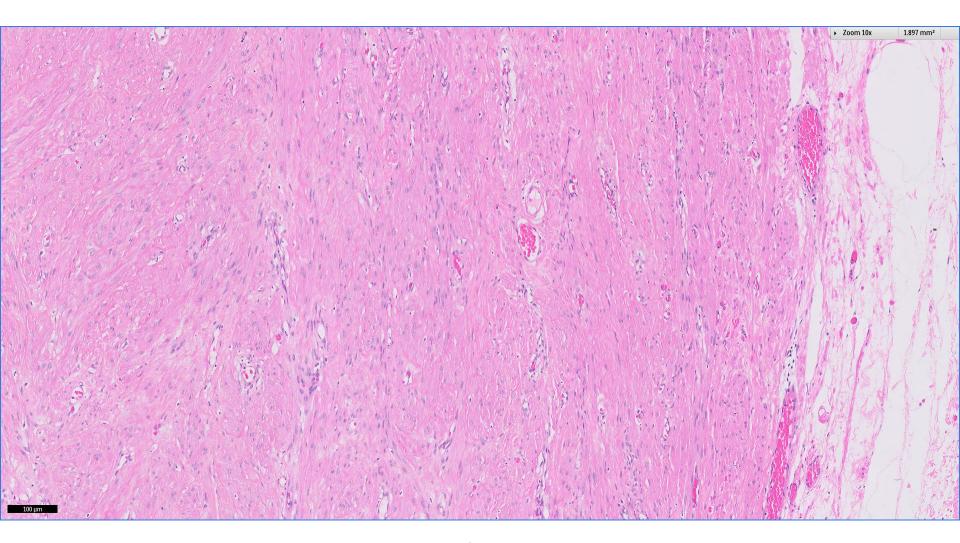

JDivision of Pathology Singapore General Hospital







Díagnosís, case 22

 Left breast lump, excision biopsy: Leiomyoma.

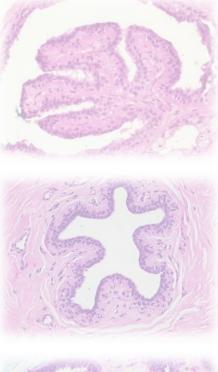

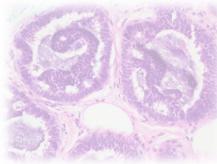







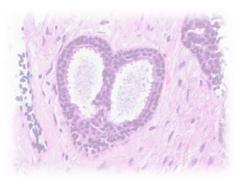



Leiomyoma

- Benign tumour of smooth muscle.
- Subtypes ~
 - Superficial ~ cutaneous (pilar) leiomyoma of the nipple/areola.
 - Deep ~ leiomyoma of the breast parenchyma.
- Clinical features ~
 - Asymptomatic or may present with pain or a palpable nodule/mass without specific imaging features.
 - Multiple tumours occur rarely.
- Epidemiology ~
 - Mostly women, with broad age range (20 70 years), average 43 years.
- Etiology ~
 - A few cases are associated with the syndrome of hereditary leiomyomatosis and renal cell carcinoma (fumarate hydratase mutation)
- Pathogenesis ~
 - Unknown.

WHO 2019



Leíomyoma

- Macroscopic appearance ~
 - Superficial lesions are poorly defined.
 - Parenchymal lesions are well circumscribed.
 - Firm rubbery, grey to tan, whorled cut surface.
 - Superficial lesions usually smaller than deep-seated ones.
- Histopathology ~
 - Identical to smooth muscle tumours elsewhere.
 - Spindle cells with elongated cigar-shaped nuclei and eosinophilic cytoplasm.
 - Focal degenerative nuclear atypia may be present.
 - Mitotic figures are absent.
 - Oedema and hyalinisation may be seen
 - Immunohistochemistry shows SMA, desmin positivity.
 - Loss of FH staining may suggest hereditary leiomyomatosis and renal cell carcinoma syndrome.

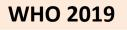



Leiomyoma

- Essential diagnostic criteria ~
 - Tumour composed of cells with smooth muscle differentiation, absence of atypia and substantial mitotic activity.

WHO 2019

- Prognosis and prediction ~
 - Excision is the treatment of choice.
 - Recurrences are rare.







Thank You





PATHOLOGY

