

Case 12

45 year old Indian female. Left breast 2:00 lesion, excision biopsy.

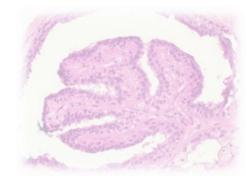

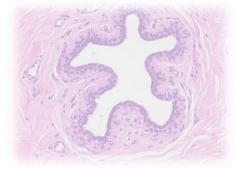

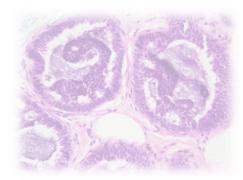







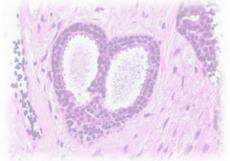

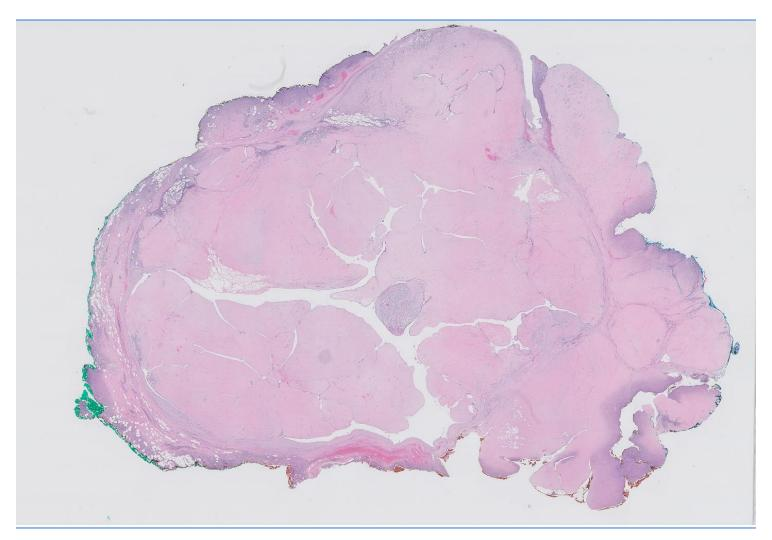







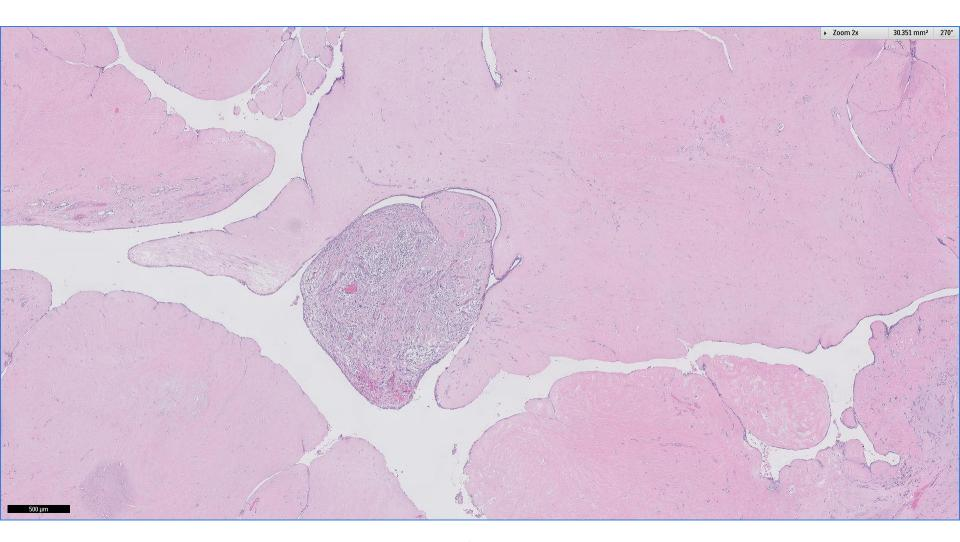







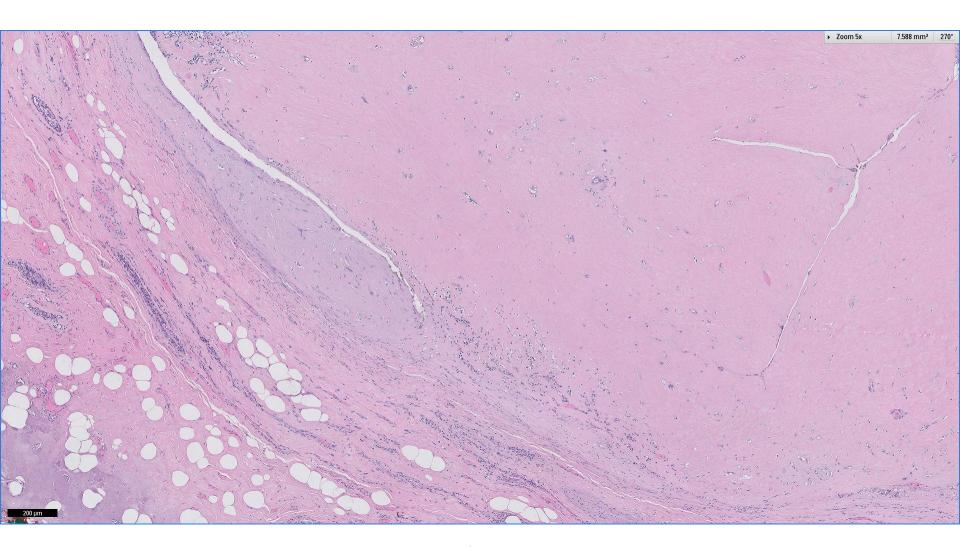







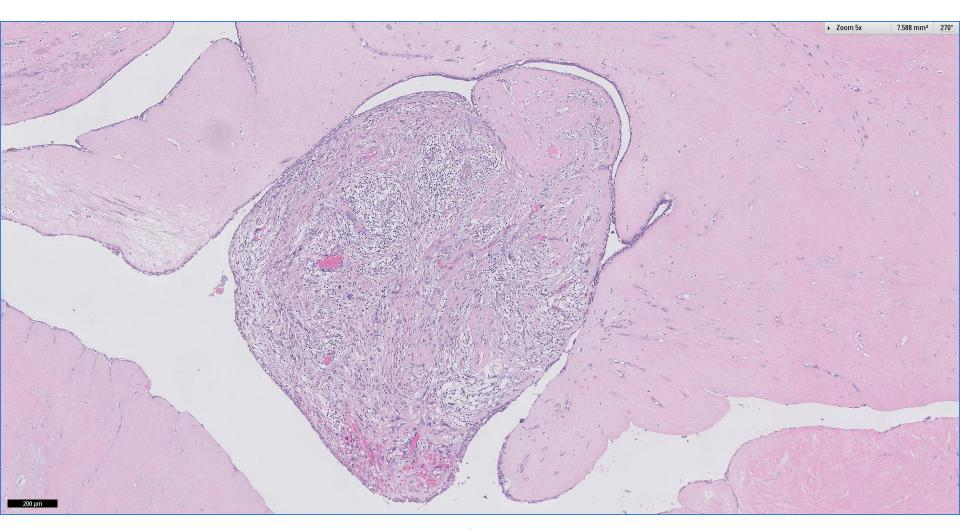







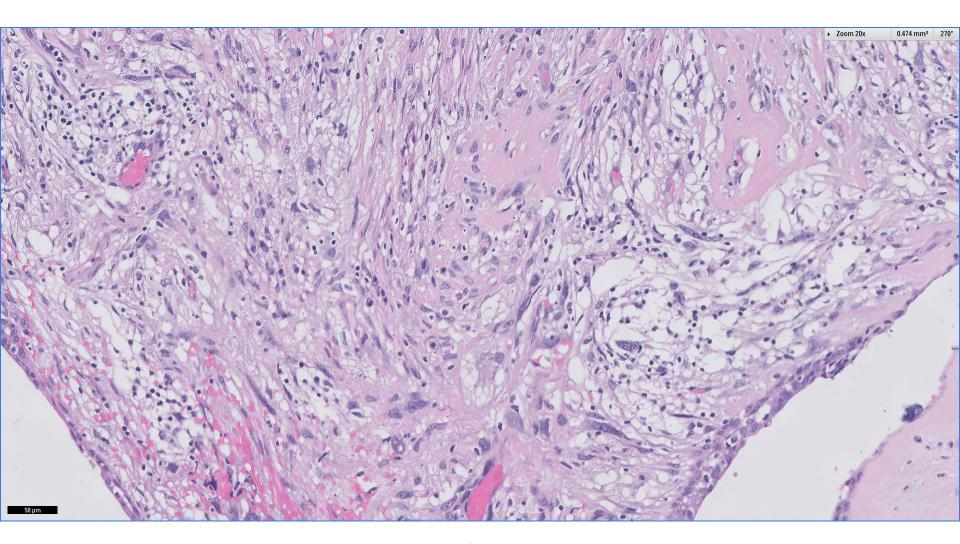







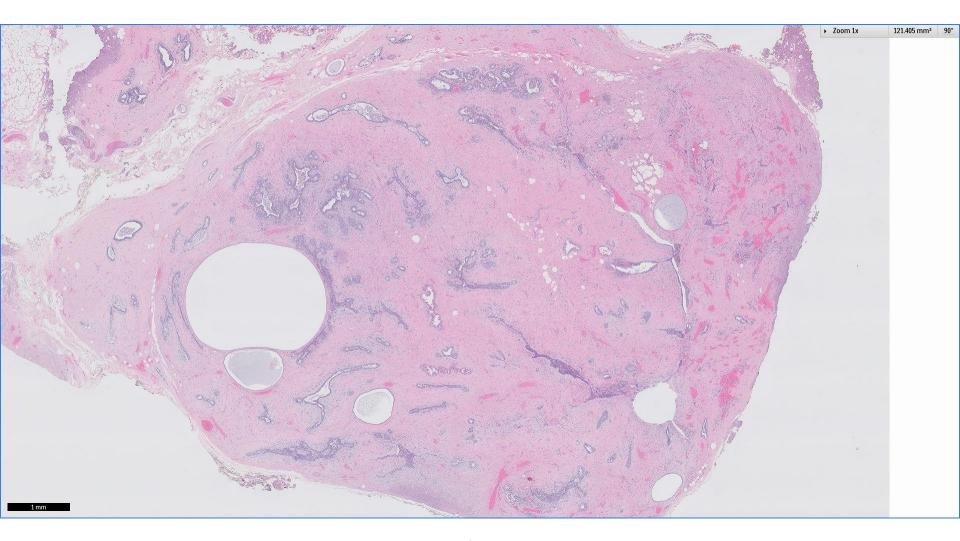







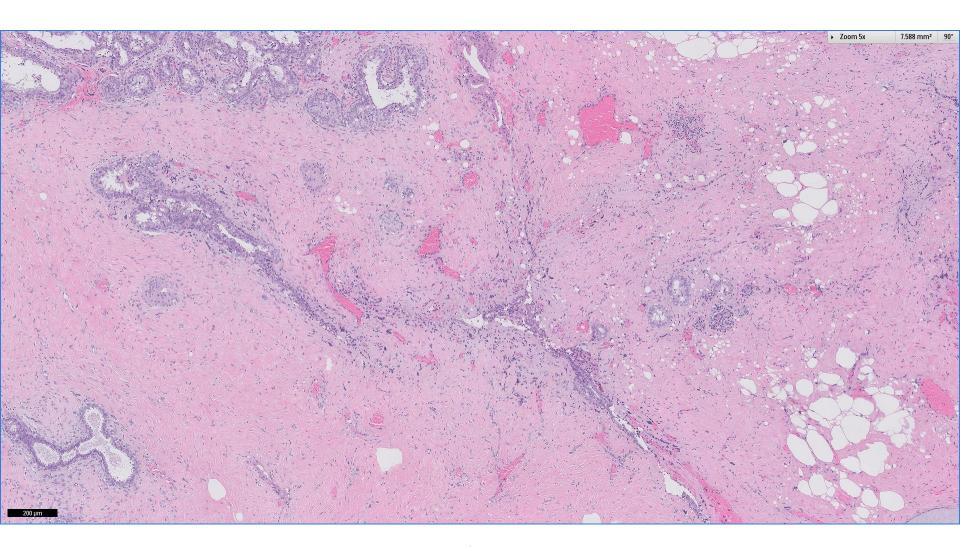







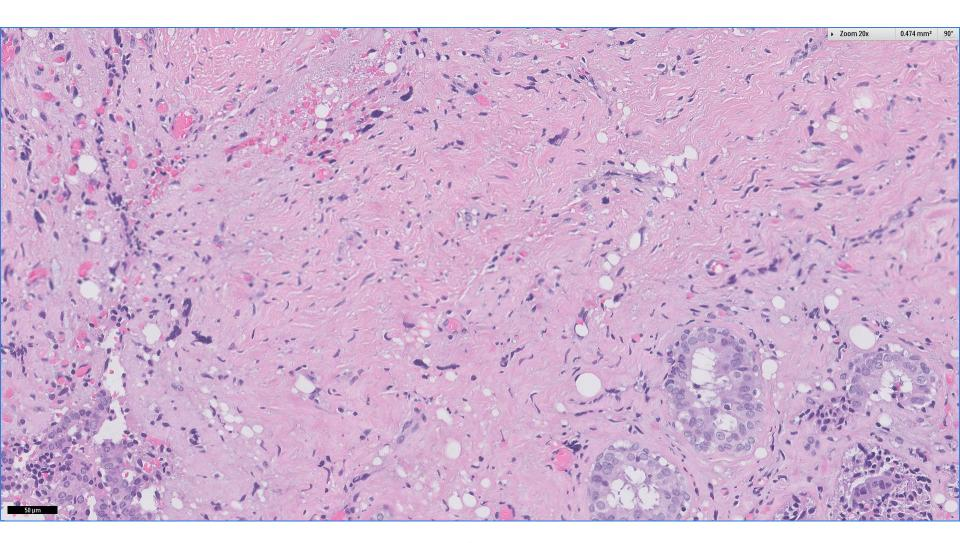









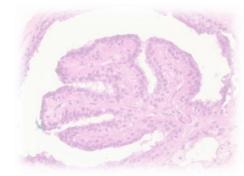

Additional pictures

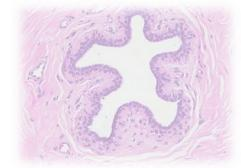

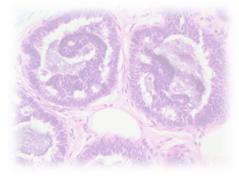

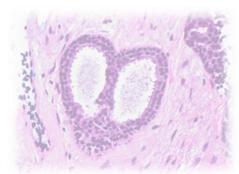









Radiology

- Ultrasound ~
 - Left breast shows a suspicious 3.5 x 2.9 x 2.1cm
 mass at 2 o'clock, 8cm from nipple.
 - Irregular with heterogeneous echogenicity and internal vascularity.
 - No significant axillary lymphadenopathy.







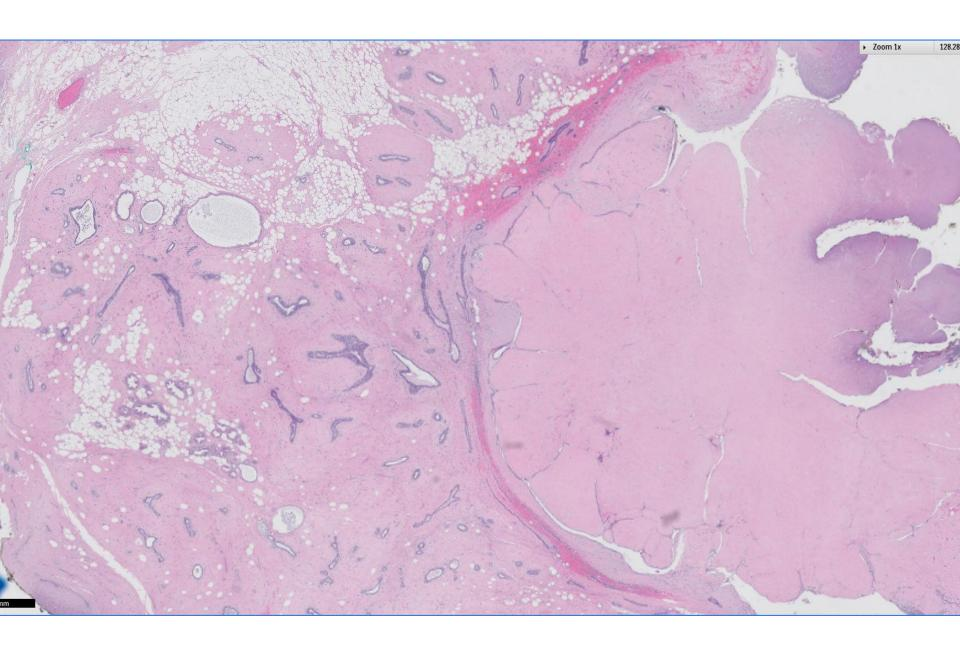

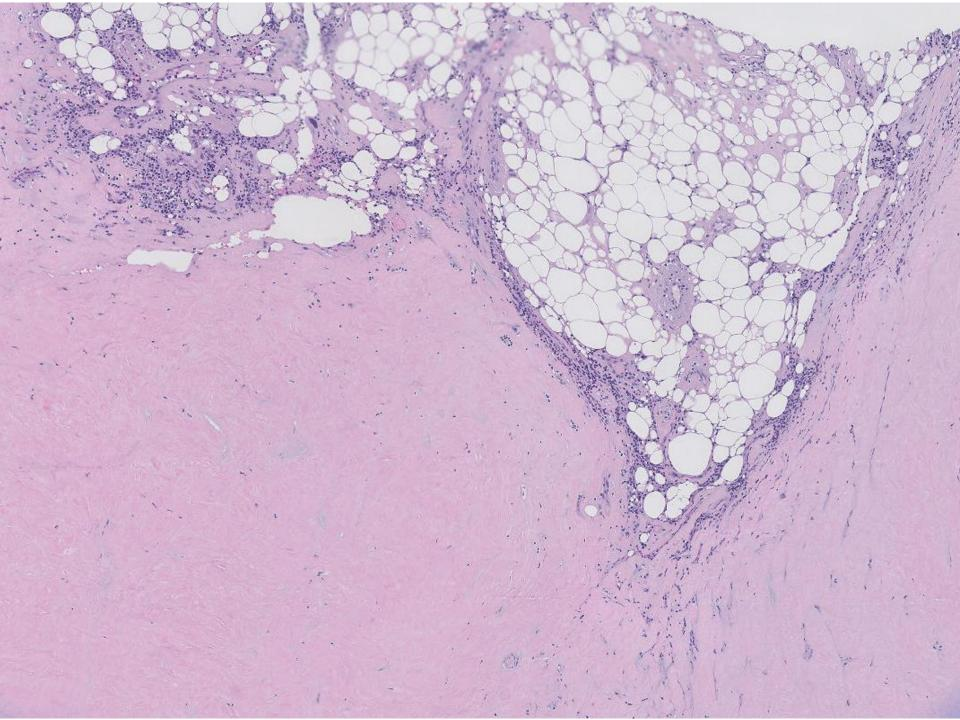

Kí67

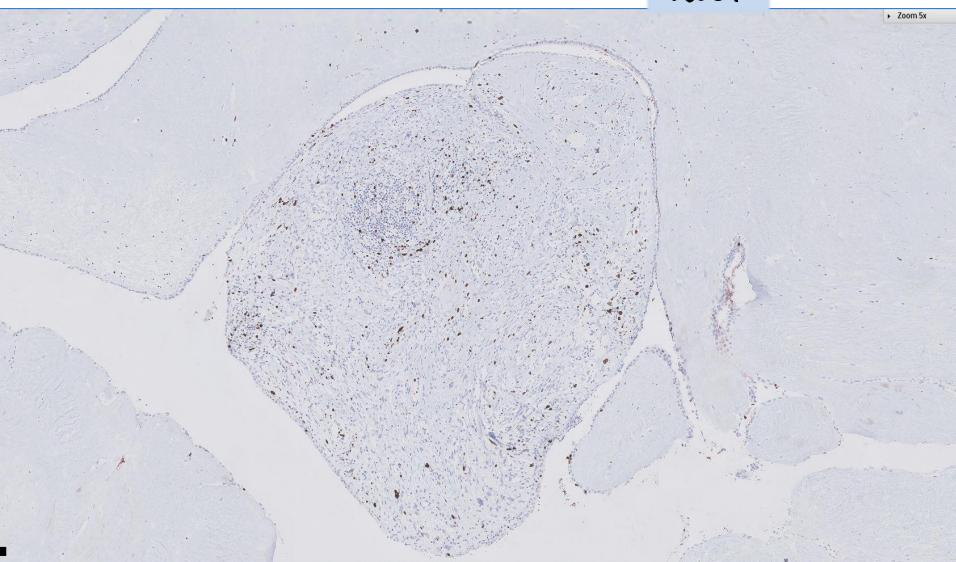

Kí67

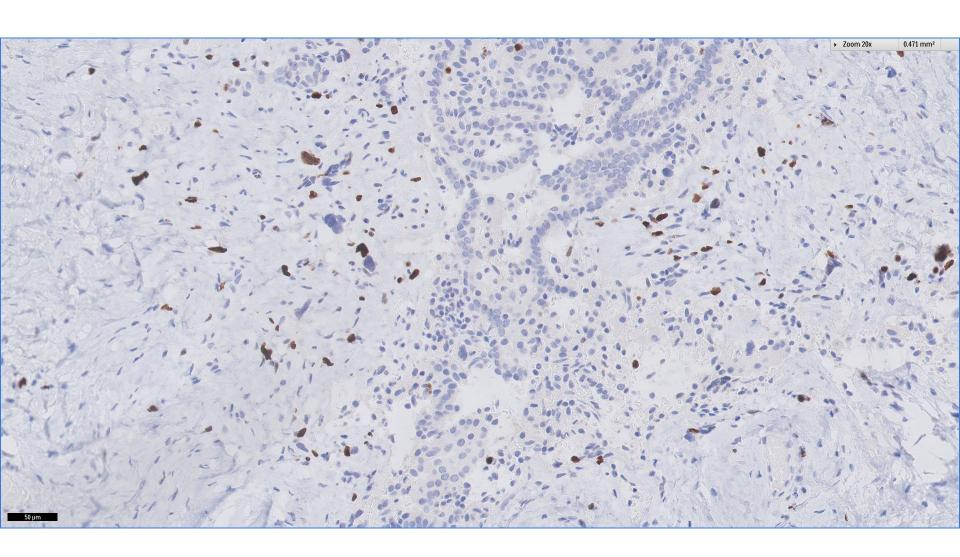

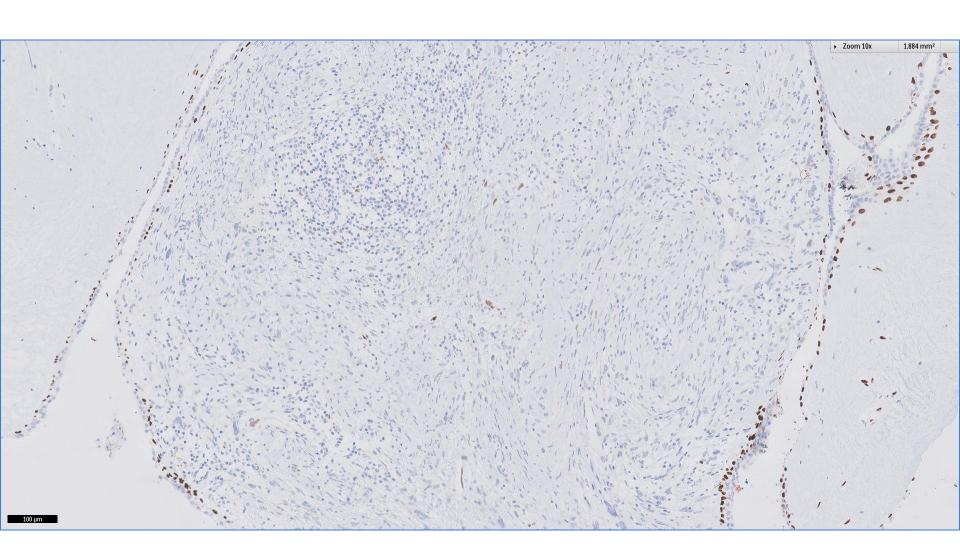

Diagnosis, case 12

 Left breast 2:00 lesion, excision biopsy:

Phyllodes tumour with extensive infarction, favour borderline grade.

Borderline grade favoured ~

stromal hypercellularity, atypia, irregular margins





















