

Case 4

45 year old Chinese female. Right breast skin sparing mastectomy.

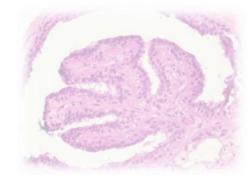

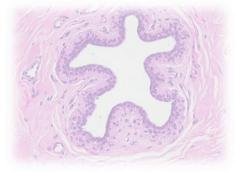

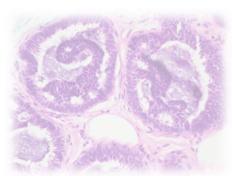

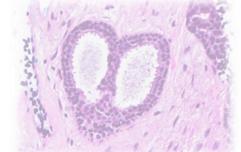







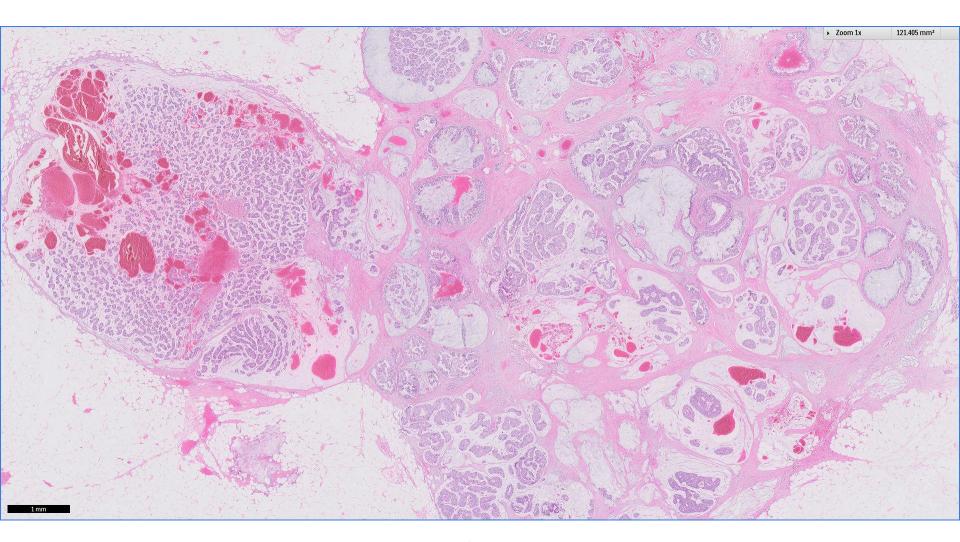







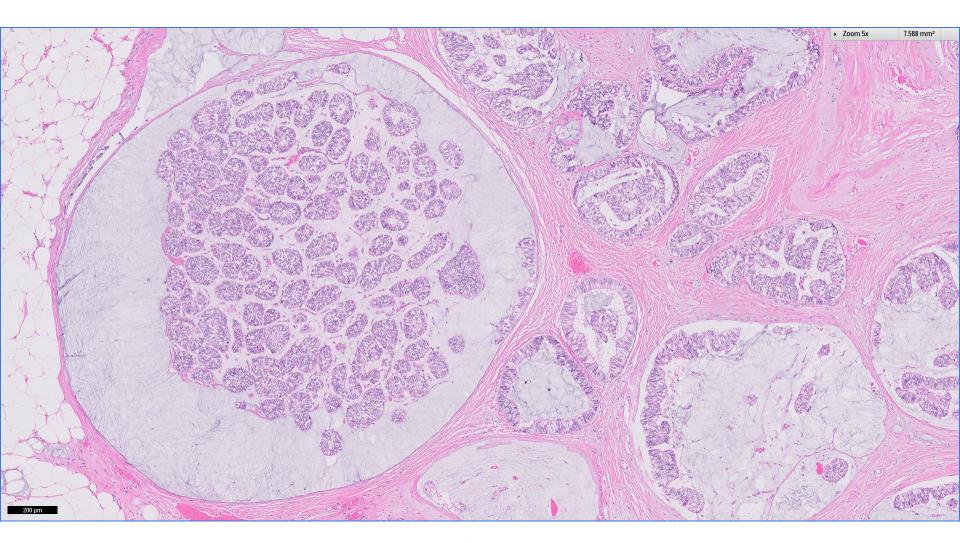







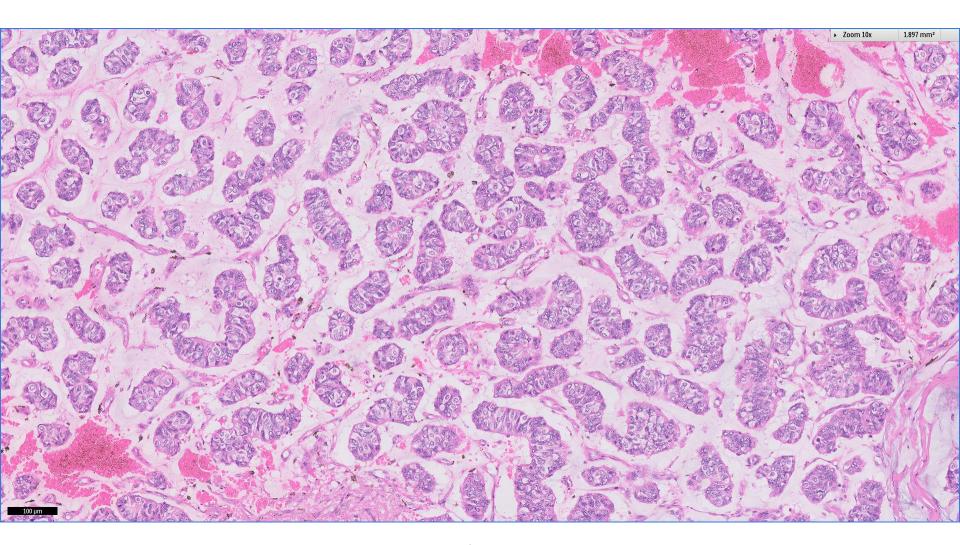







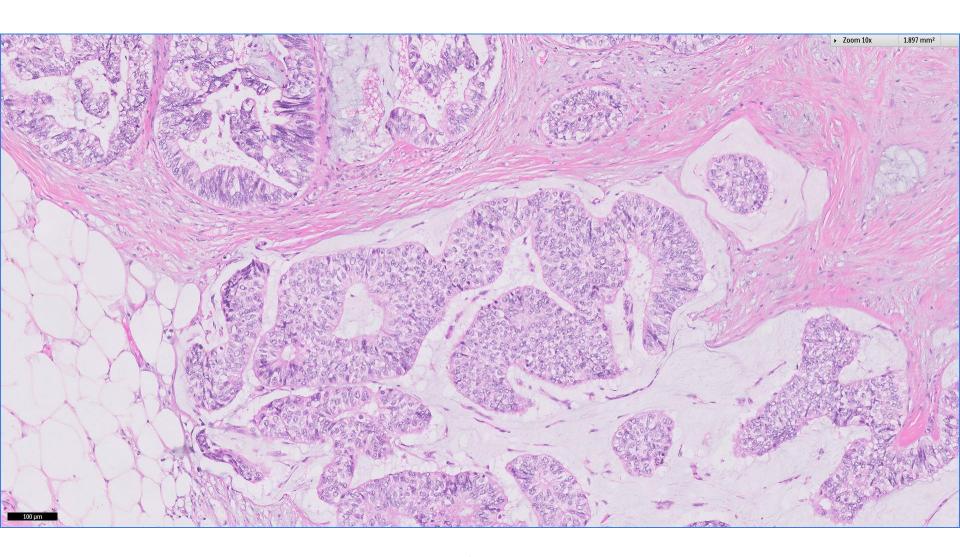







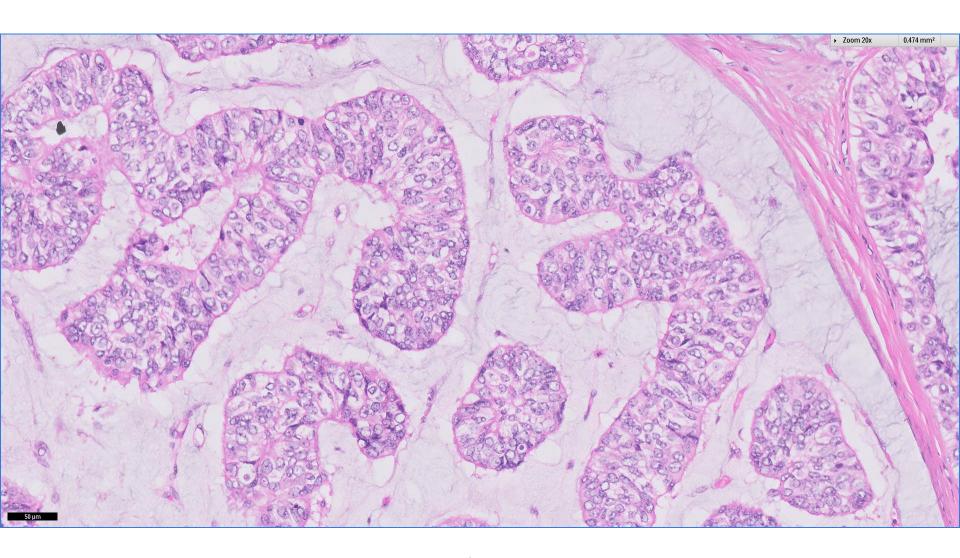









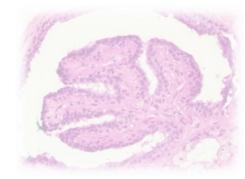

Additional pictures

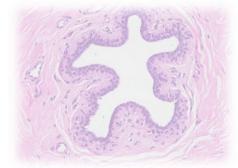

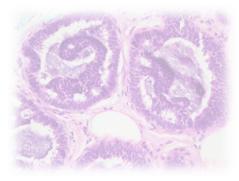







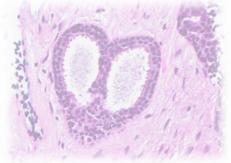

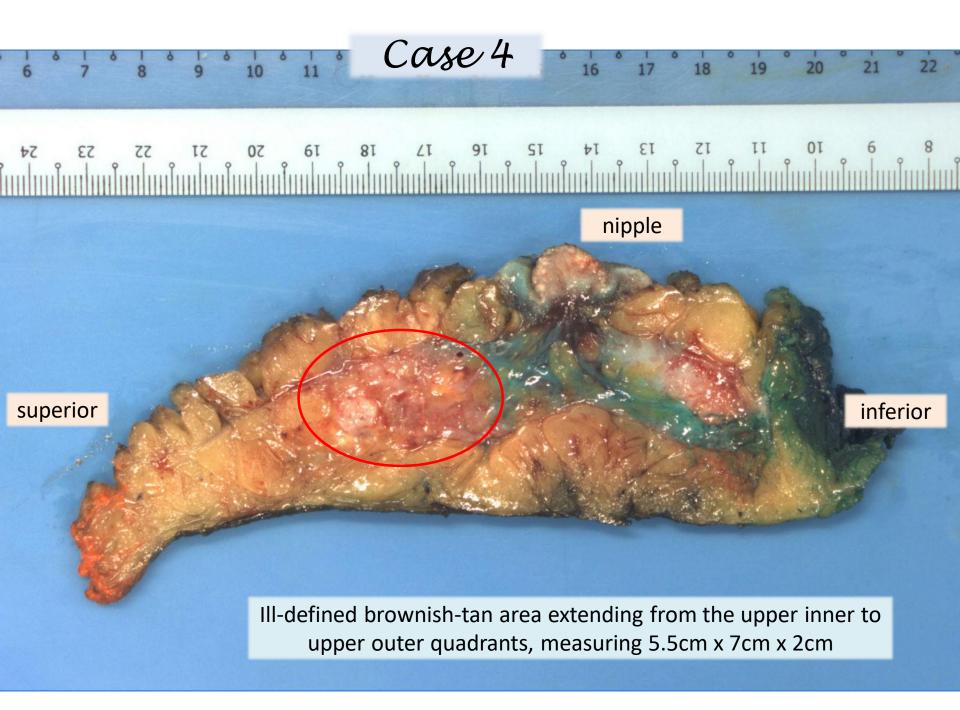

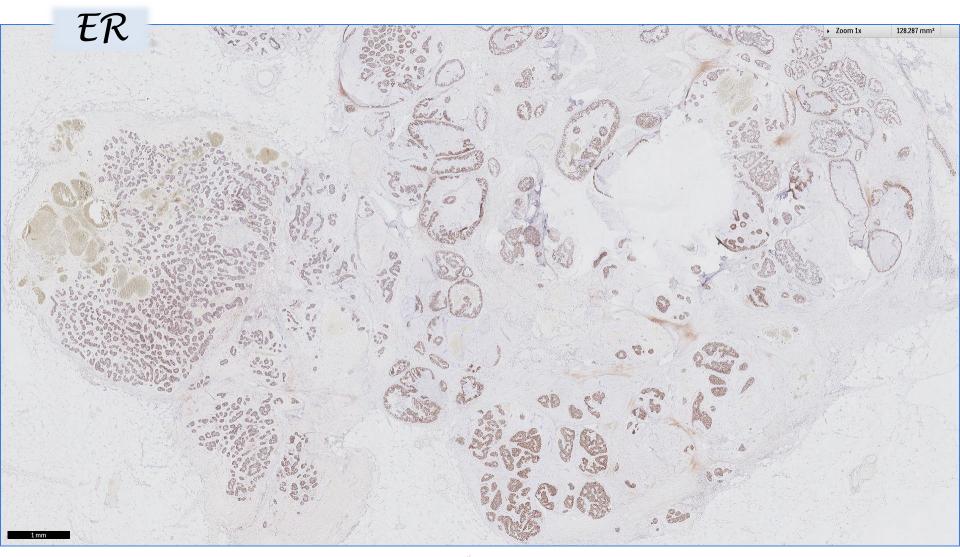







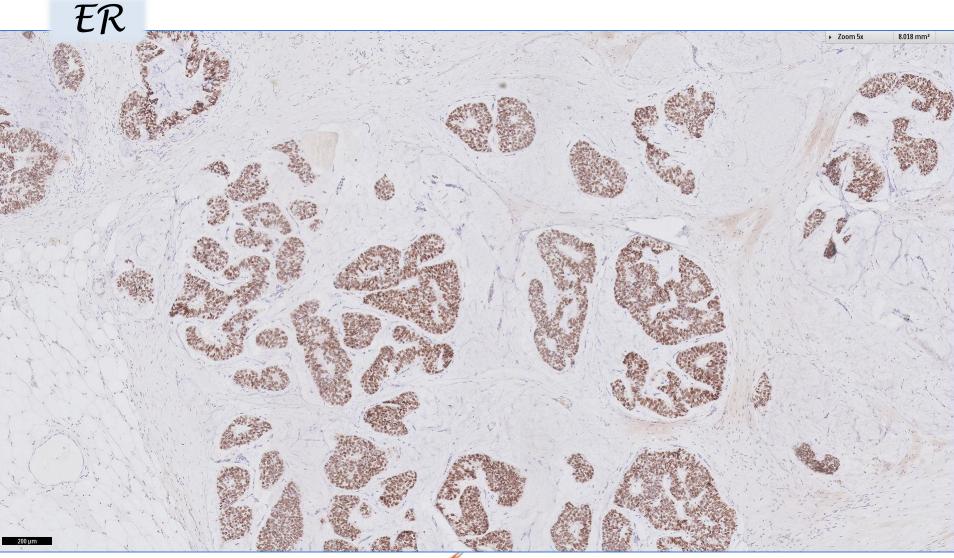







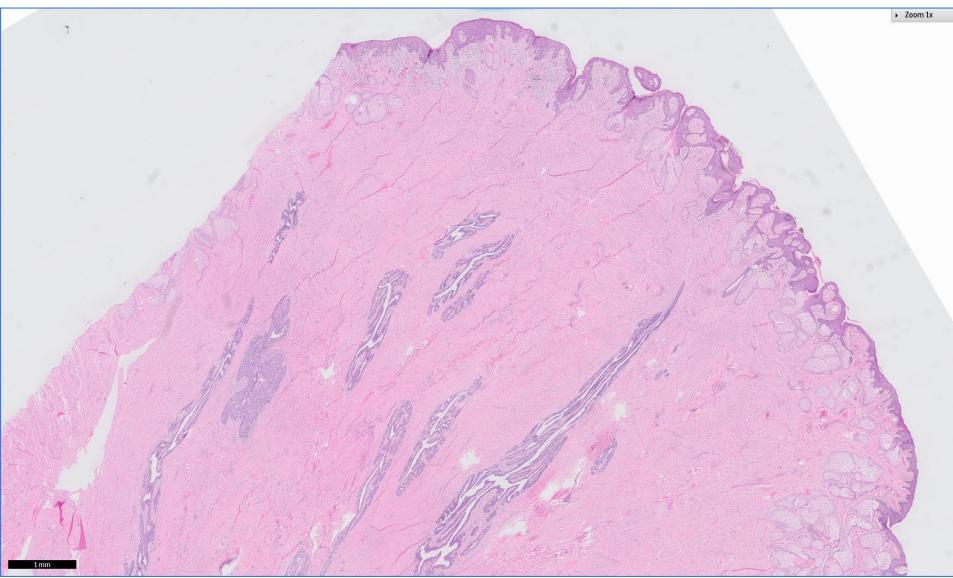







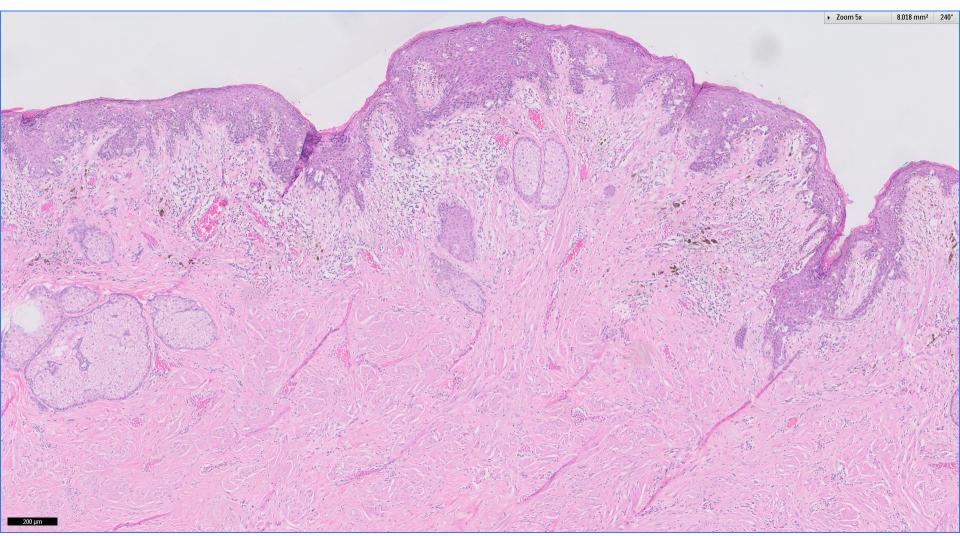







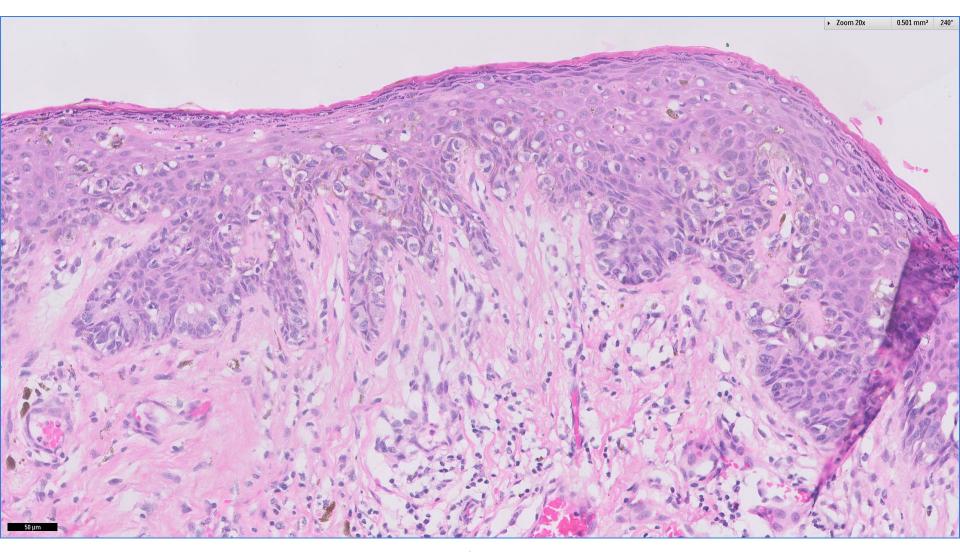







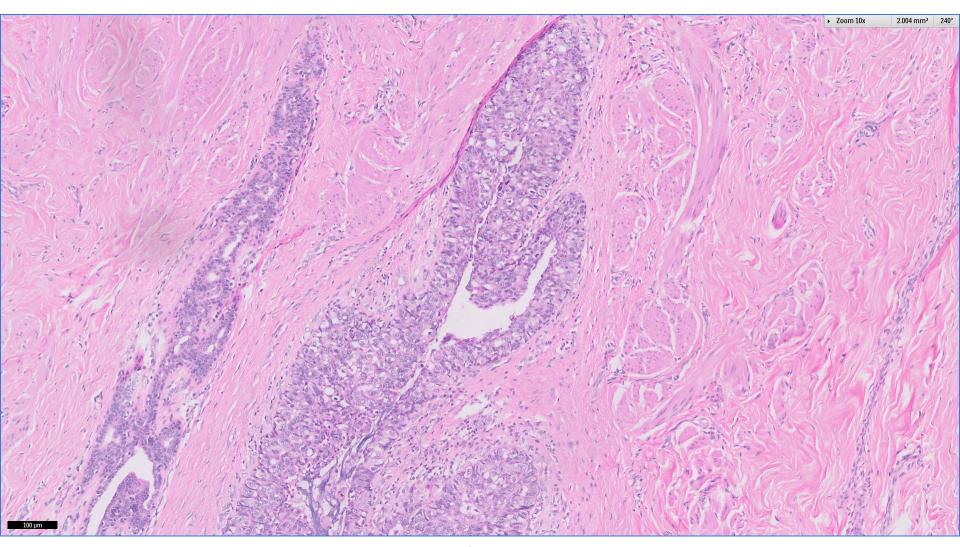







Diagnosis, case 4

- Right breast, skin sparing mastectomy:
 - Infiltrative ductal carcinoma grade 3, with mucinous differentiation, 30mm.
 - ER+, PR focally +, cerbB2 equivocal (FISH non-amplified).
 - Paget disease of the nipple.
 - Extensive DCIS, intermediate and high nuclear grade, with mucin production, necrosis and calcifications.
- Two benign sentinel lymph nodes.







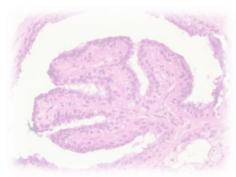

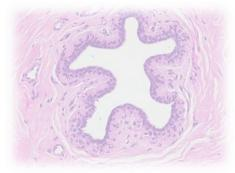

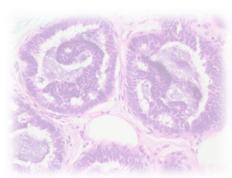

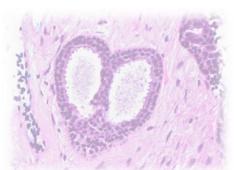



Discussion

Terminology ~

? Mucinous carcinoma grade 3 or invasive carcinoma NST with mucinous differentiation.













