

Case 10

36 year old Malay female. Left breast lump, excision biopsy.

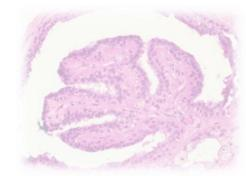

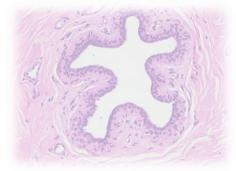

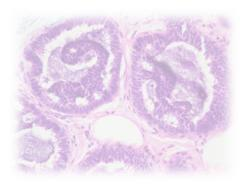

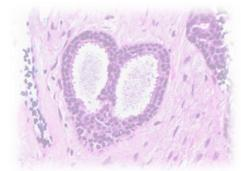







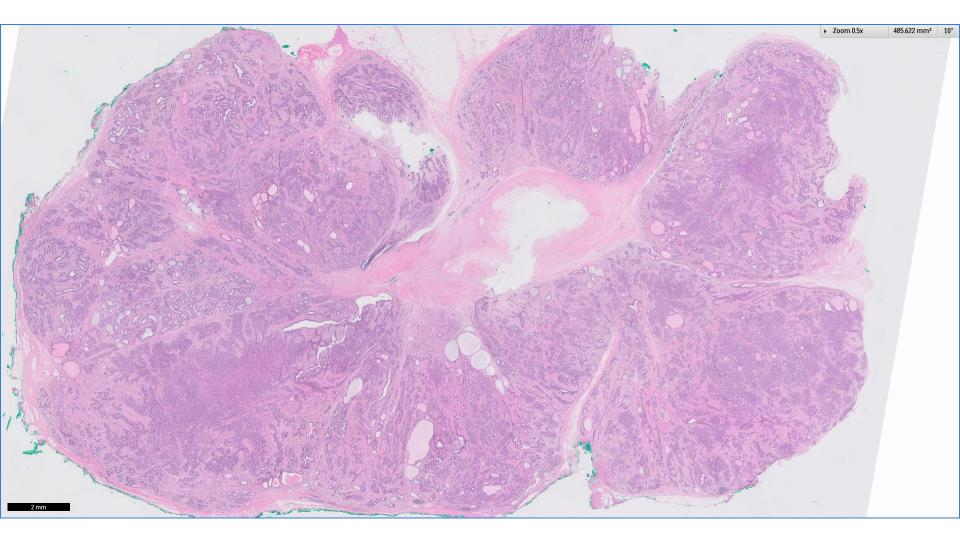







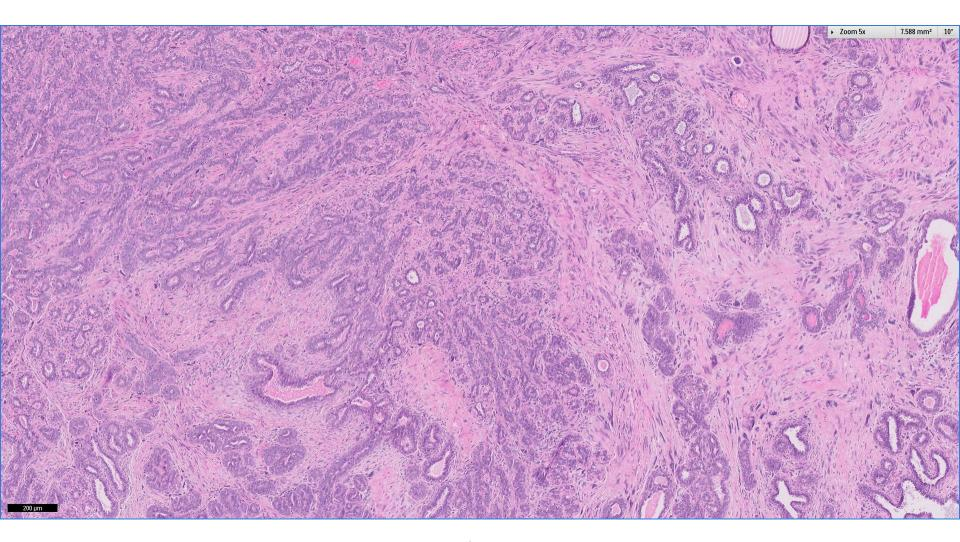







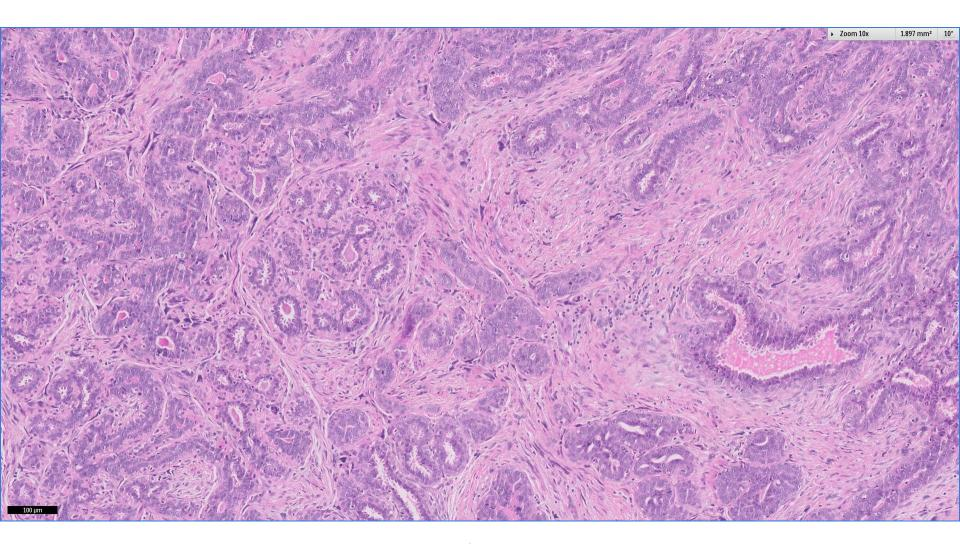







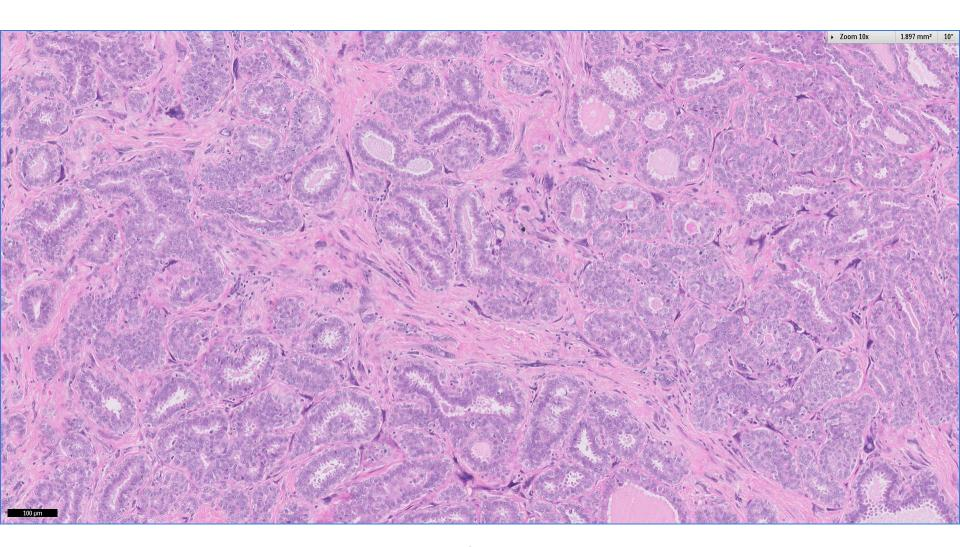







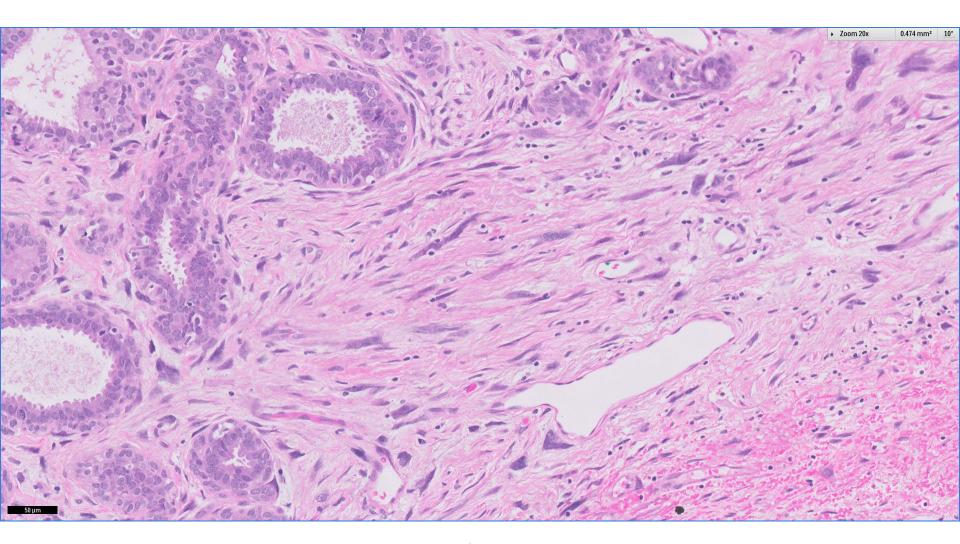









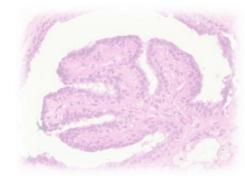

Additional pictures

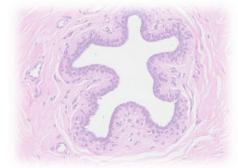

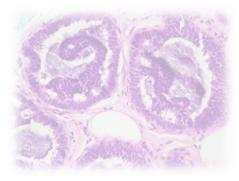







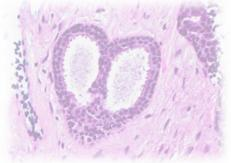

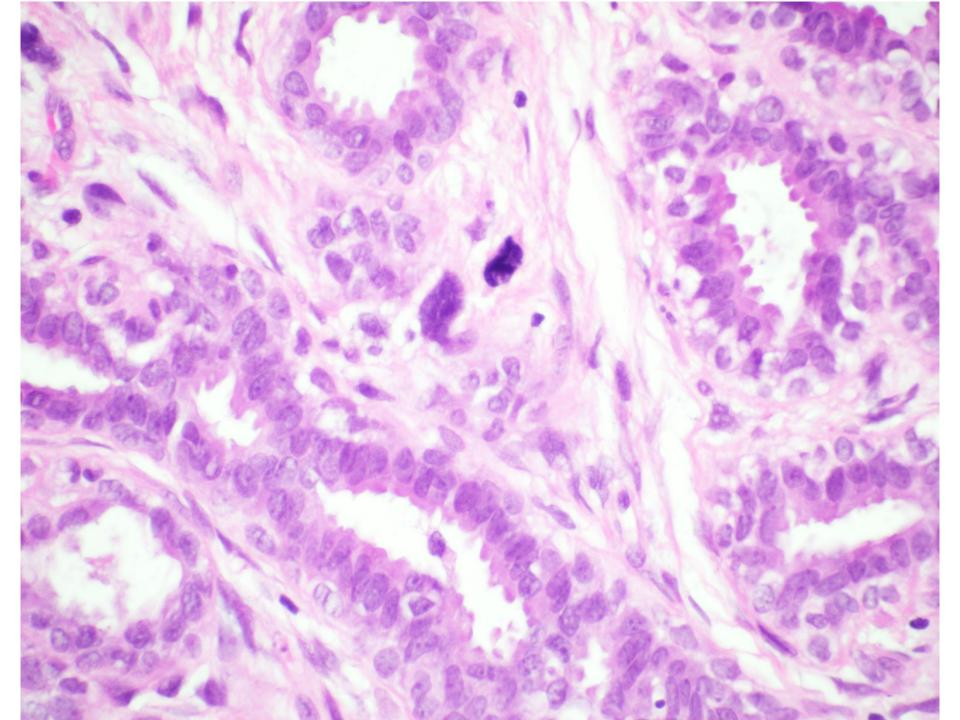

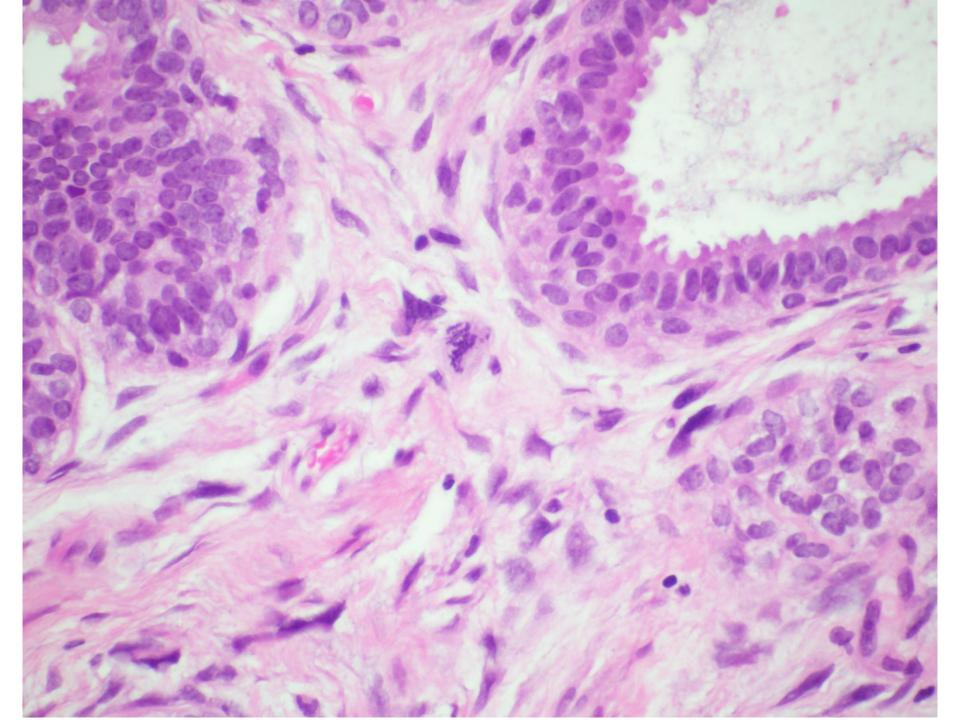

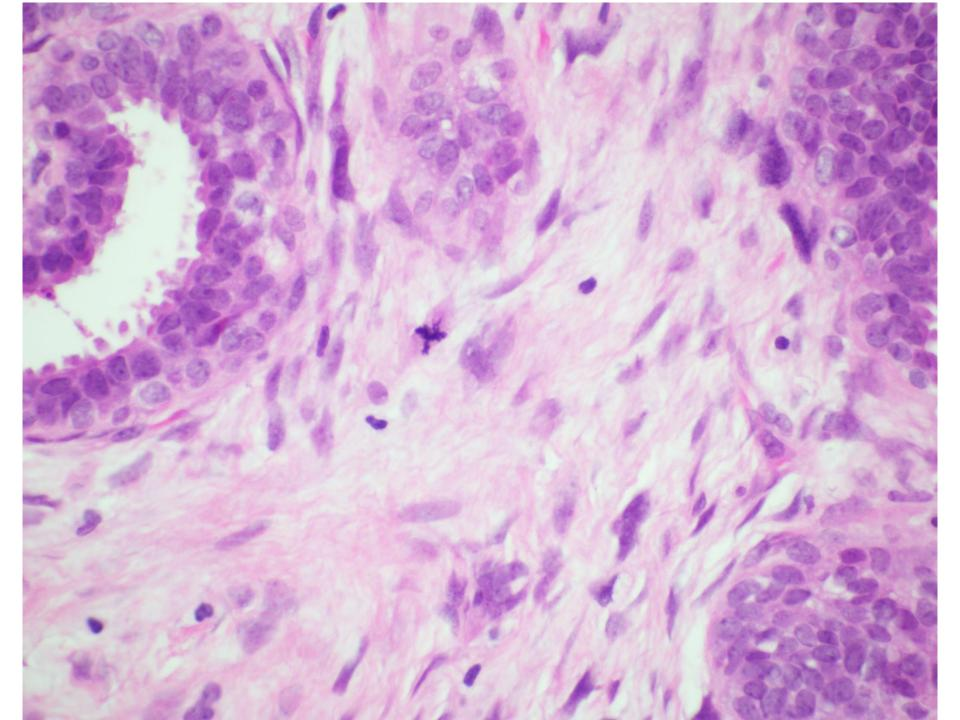



- Stromal mitotic activity ~ 3 to 5 per 10 hpfs.
- Abnormal mitoses ~ tripolar, quadripolar, pentapolar forms.
- No malignant heterologous component.

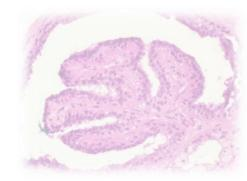

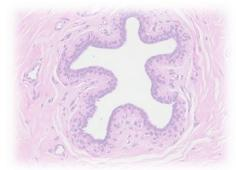

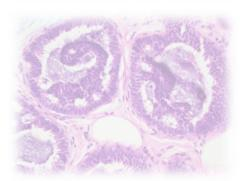







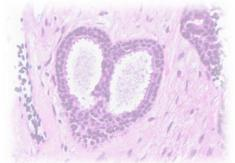

Ki67

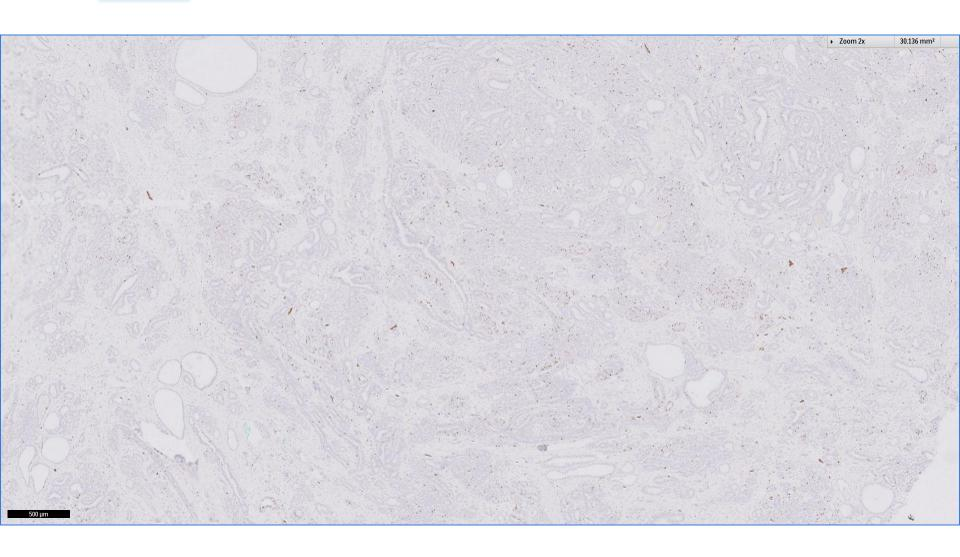

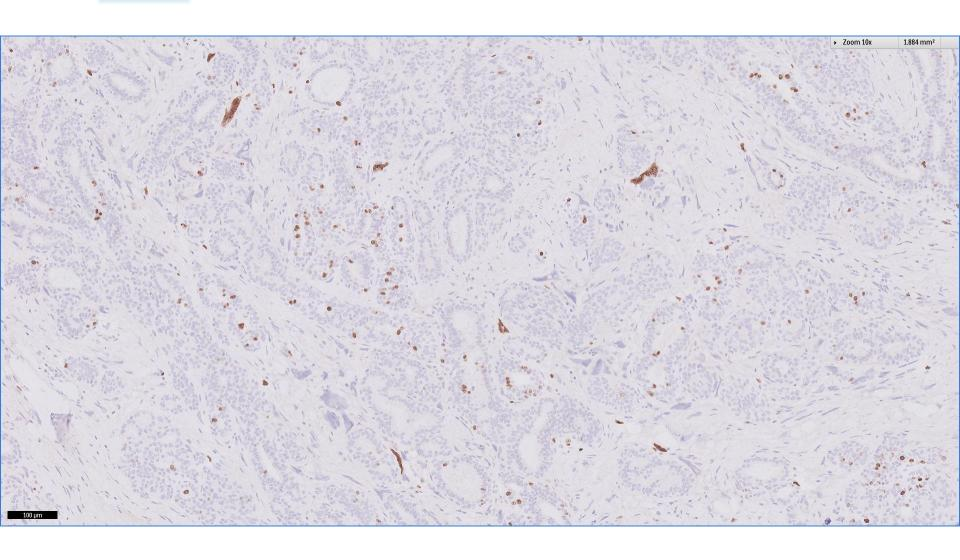

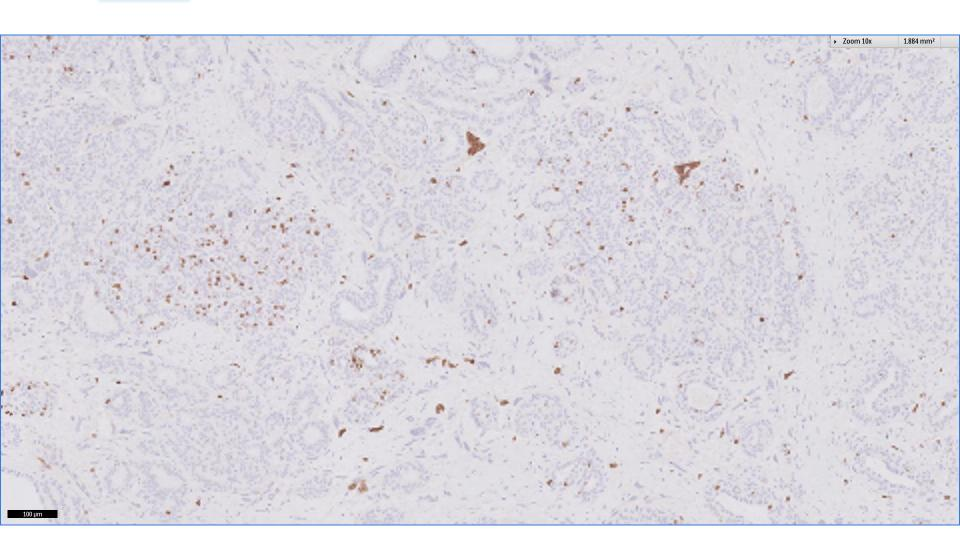



Immunohistochemistry

- CD34 ~ diffuse stromal reactivity.
- p53 ~ sparse scattered stromal nuclei are reactive.
- Ki67 ~ approximately 20%.
- CD68 ~ abnormal stromal cells are negative.

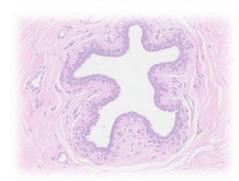

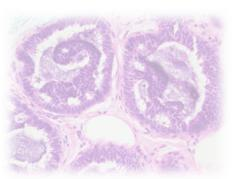







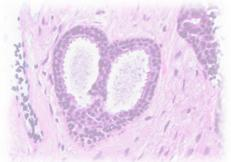

Diagnosis, case 10

Left breast lump, excision biopsy:
Fibroepithelial tumour, favour phyllodes tumour of borderline grade, 4cm.

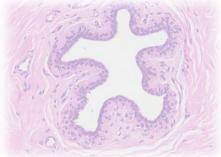

{marked stromal atypia with abnormal mitoses, increased proliferation fraction}

















