

Case 1

59 year old Chinese female. Right mastectomy done for trucut biopsy diagnosed invasive carcinoma with ductal features.

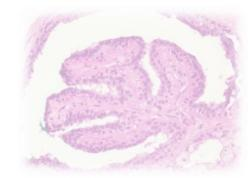

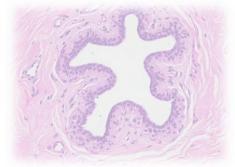

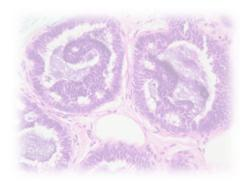







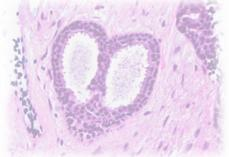

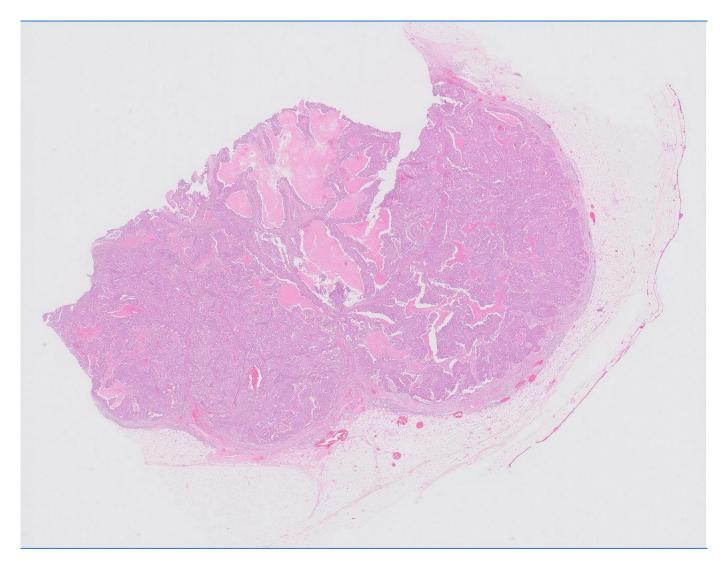







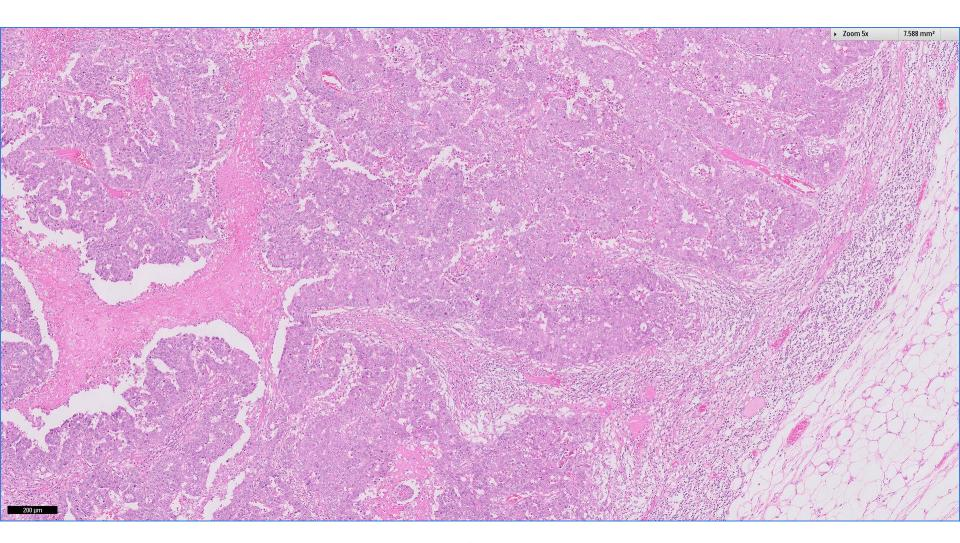







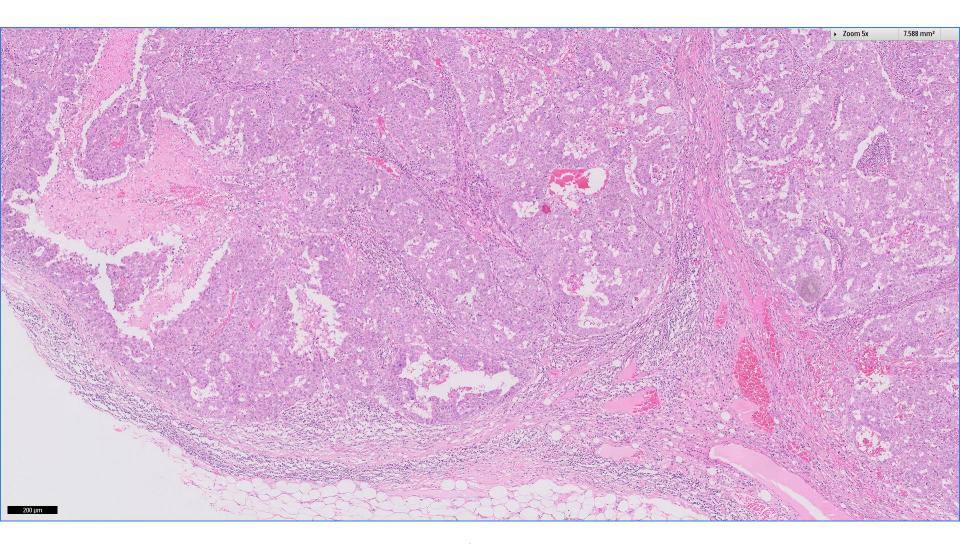







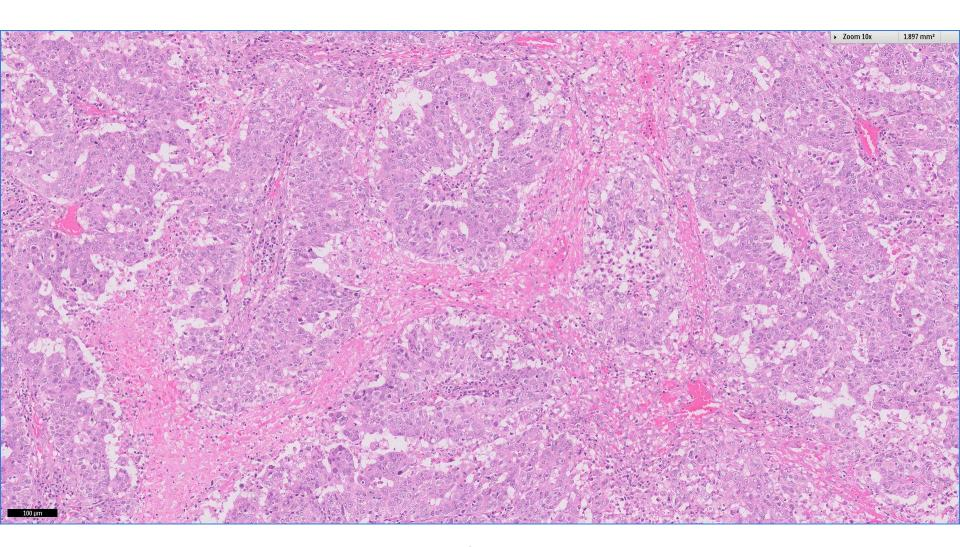







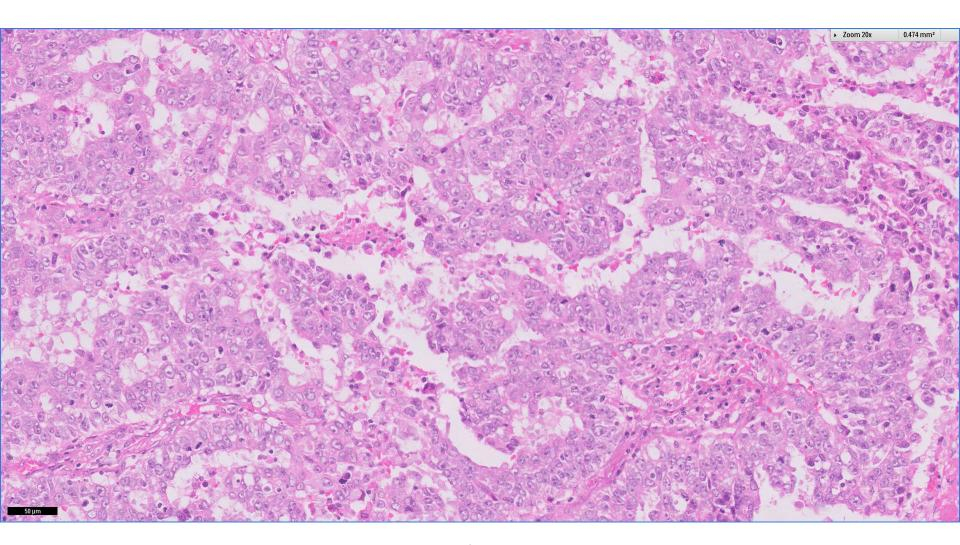







Diagnosis, case 1

Right breast, mastectomy:
 Invasive papillary carcinoma, 32mm, grade 3.

Benign lymph nodes (2 sentinel and 7 axillary).

Previous trucut biopsy reported invasive cancer to be ER-, PR+, cerbB2-.

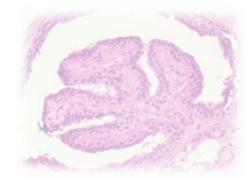

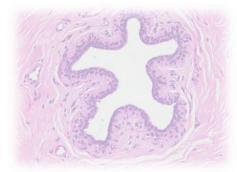

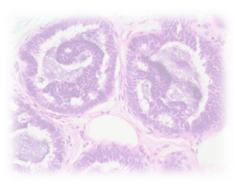







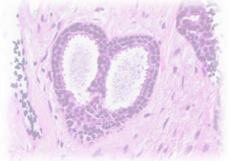

Invasíve papíllary carcinoma

- Invasive breast carcinoma with fibrovascular cores covered by neoplastic epithelium.
- Rare in its pure form.
- Many represent encapsulated papillary carcinoma, solid papillary carcinoma or papillary metastases to the breast from other organs eg ovary, lung, thyroid etc.







Invasíve papillary carcinoma ~ histopathology

- Frankly invasive growth pattern.
- Mildly dilated ducts and microcysts containing papillary formations.
- Myoepithelial cells absent at the periphery and along papillary stalks.
- Differential diagnosis ~
 - Invasive micropapillary carcinoma.
 - Metastases to the breast.













