

SS Case 5

56 year old male with chest wall mass, s/p mastectomy for breast cancer.



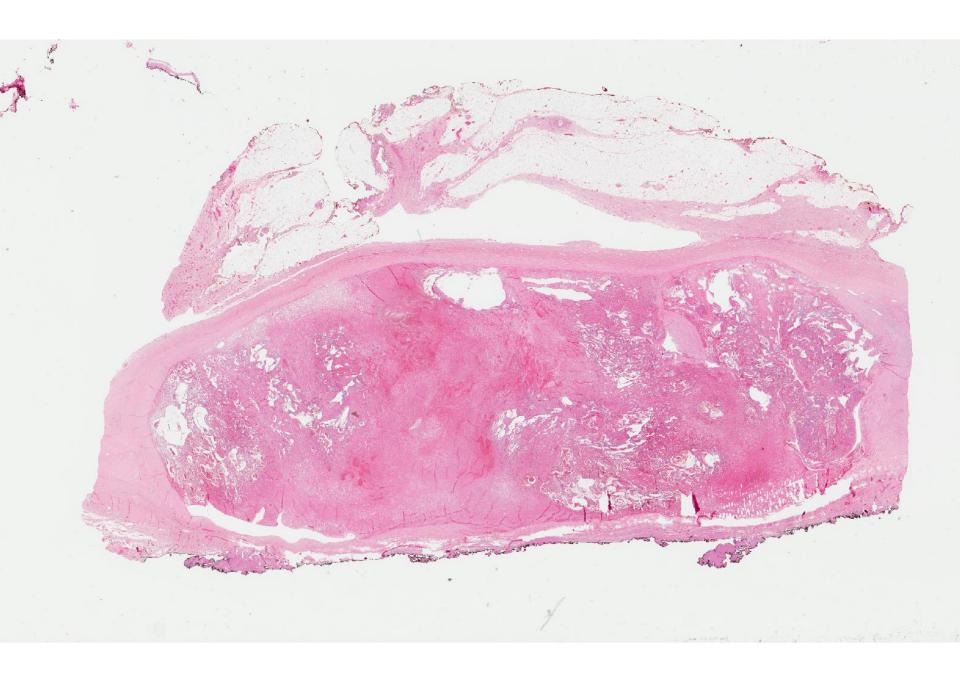

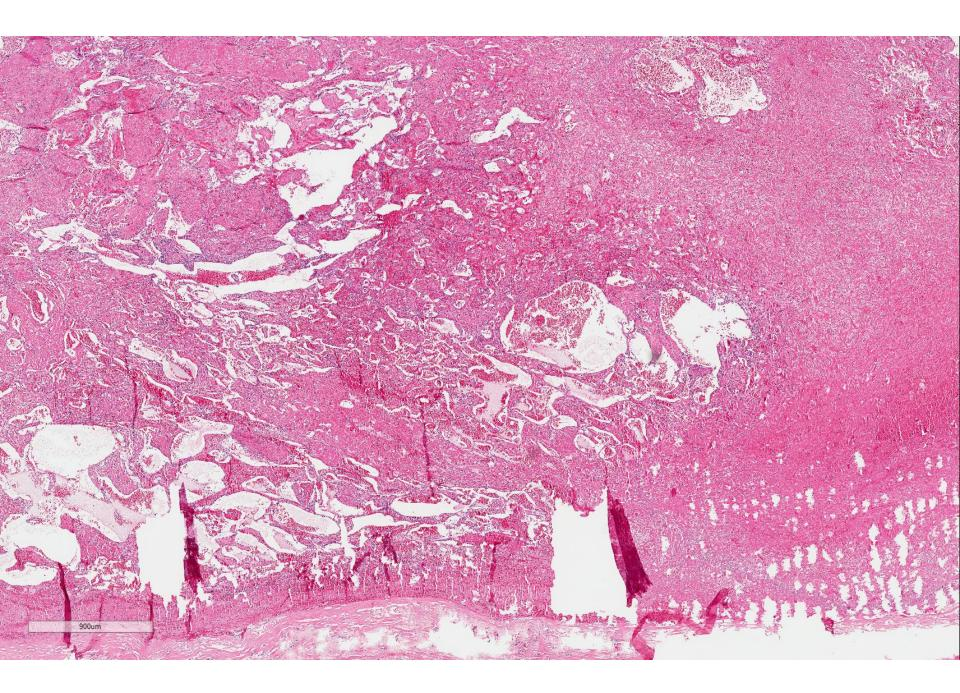

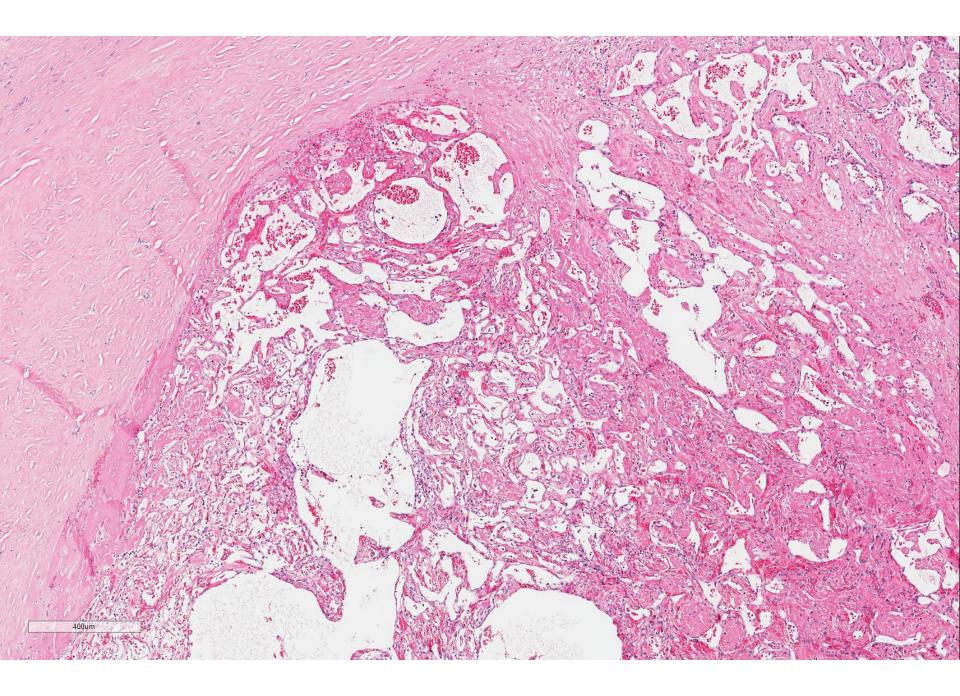

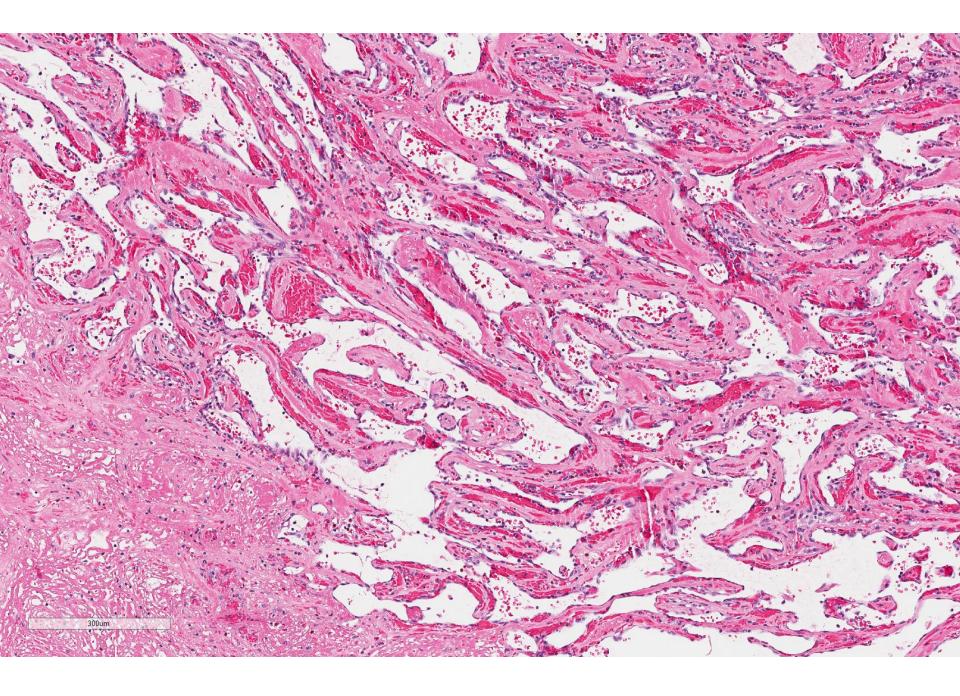

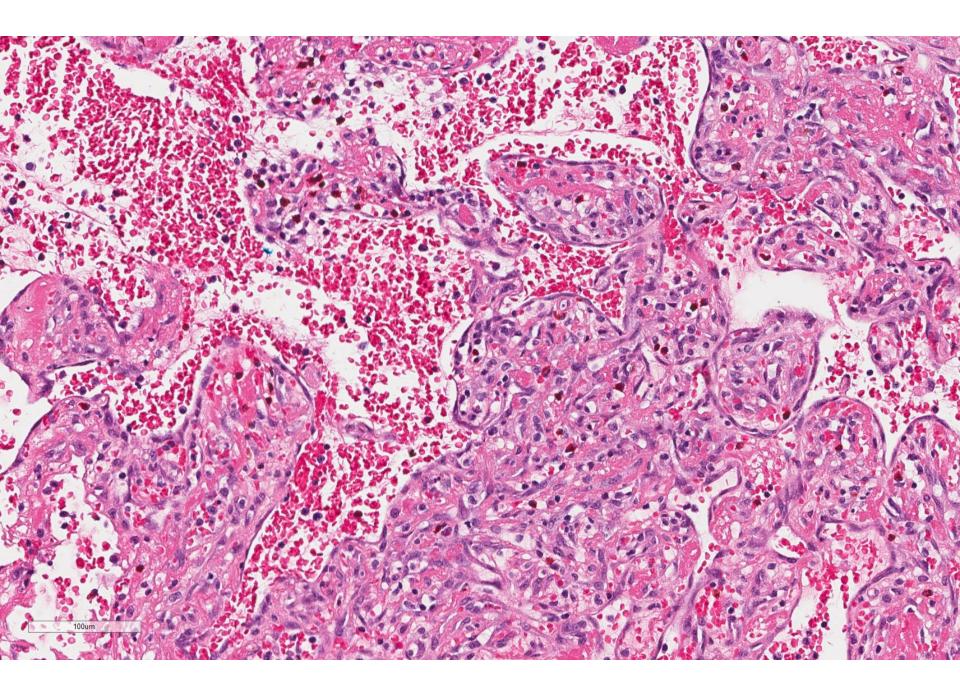

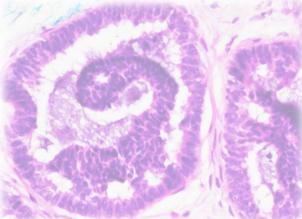

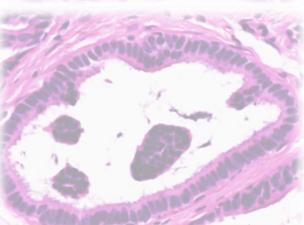

Singapore

SingHealth

General Hospital



