Case 33

60 year old female.
Right breast mastectomy.
Ulcerating fungating 5cm mass.

  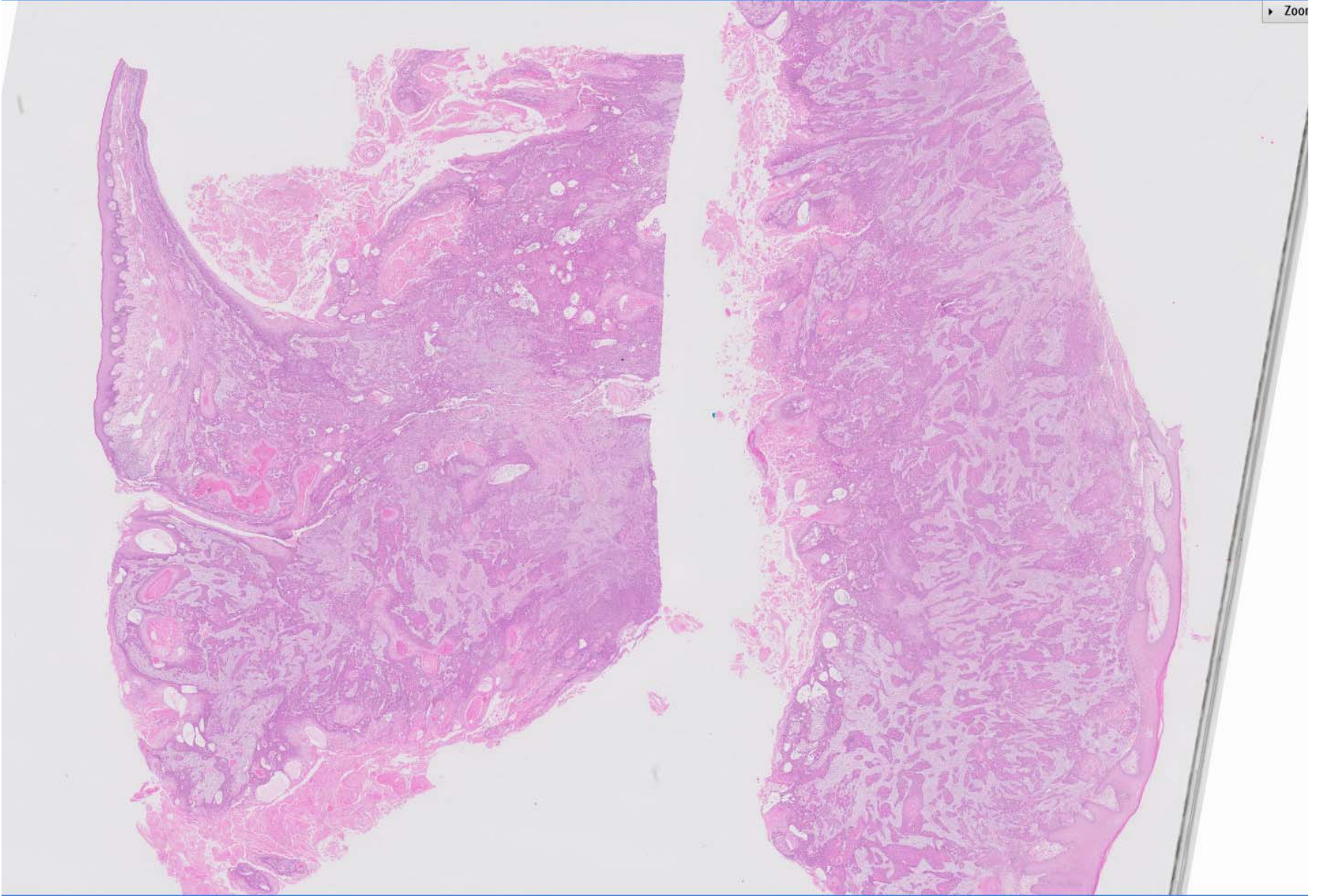 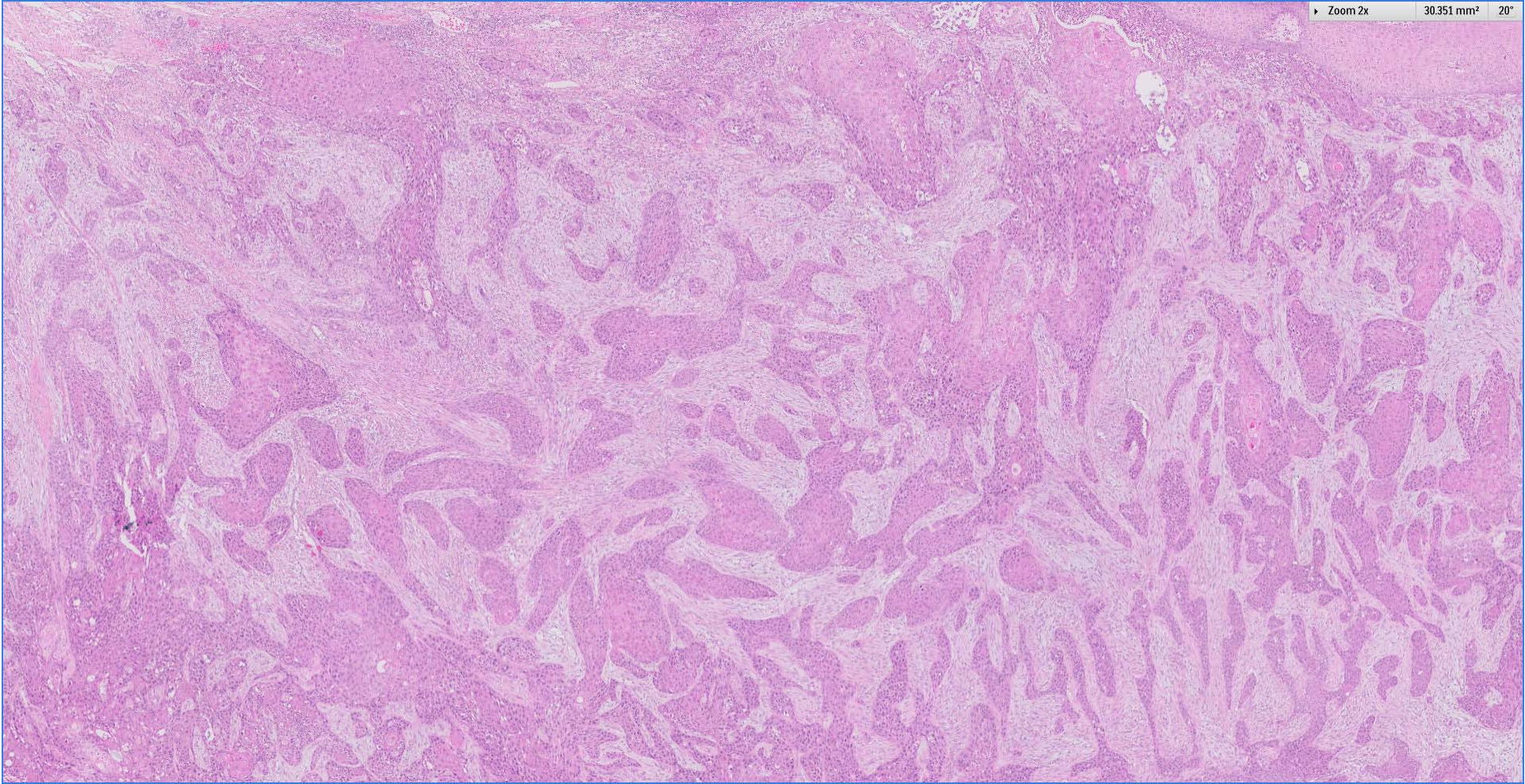 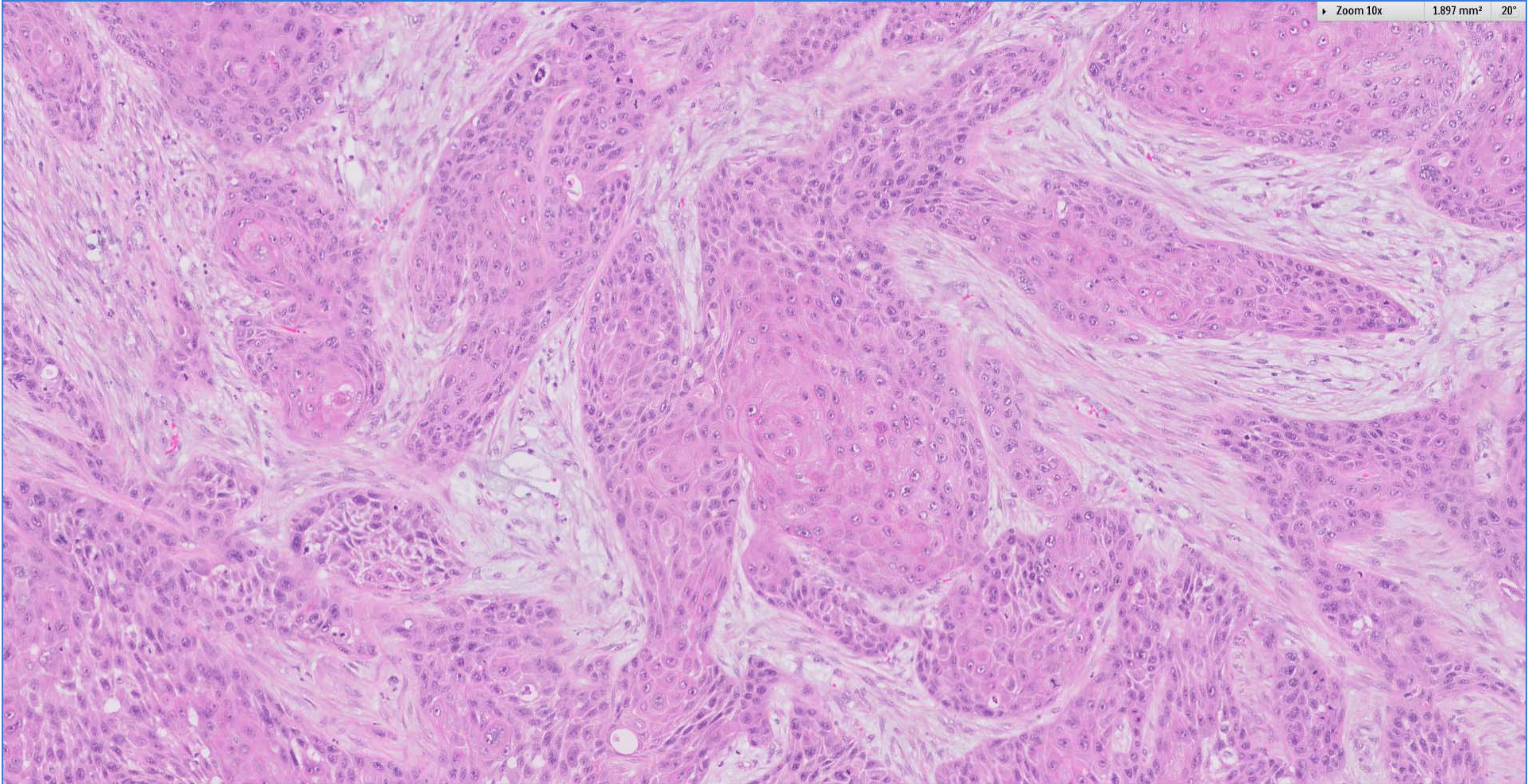 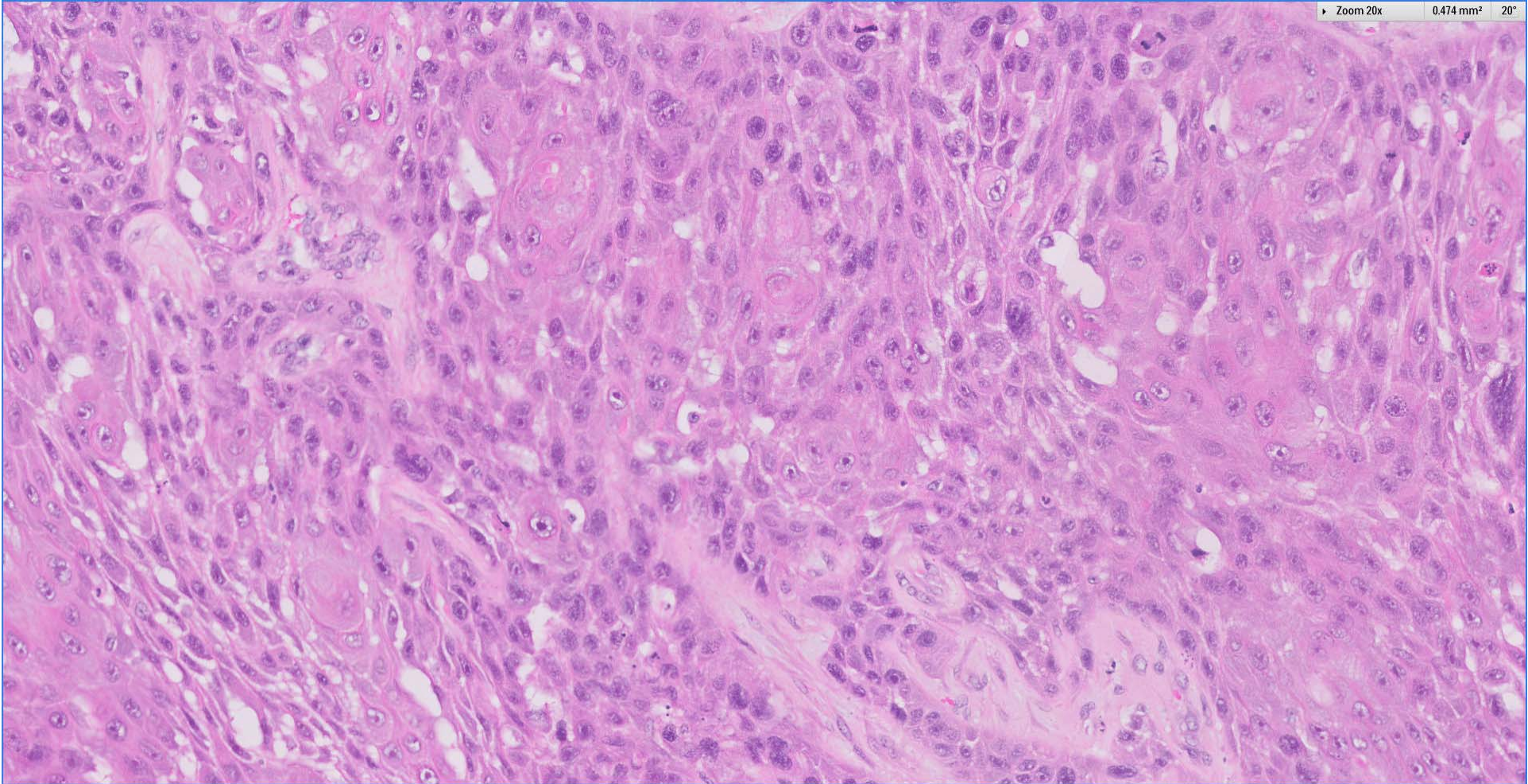 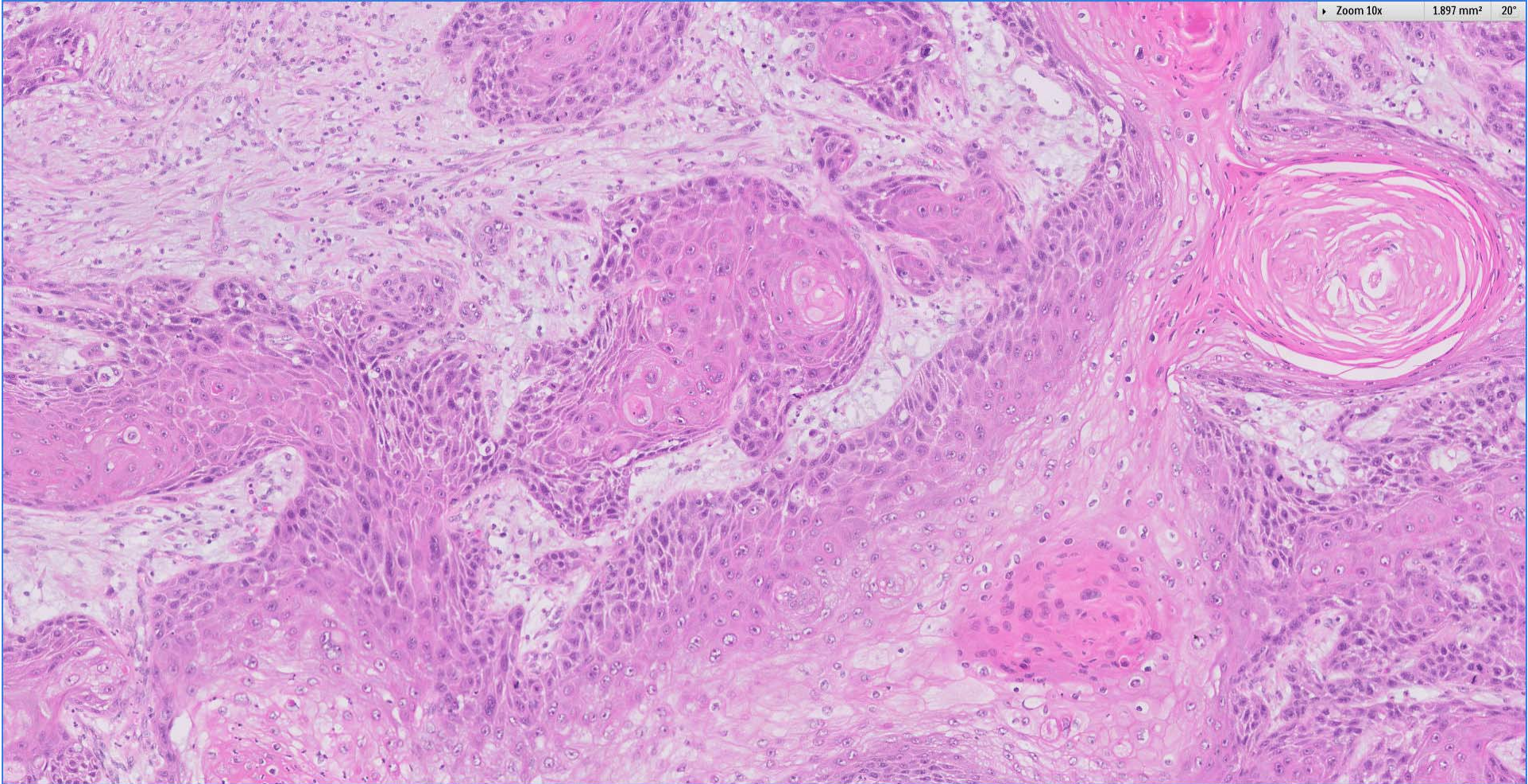 Breast
Pathology
Course 2018



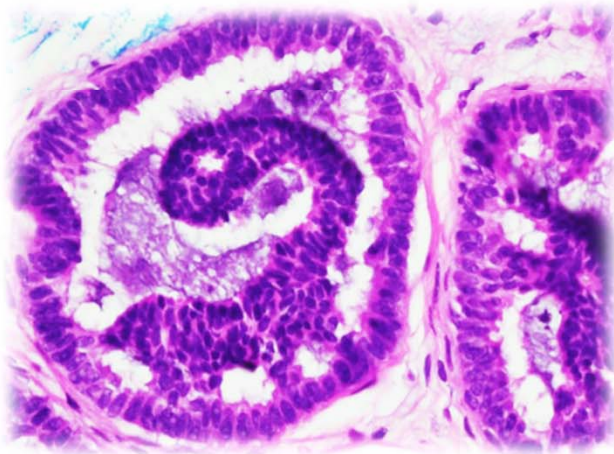

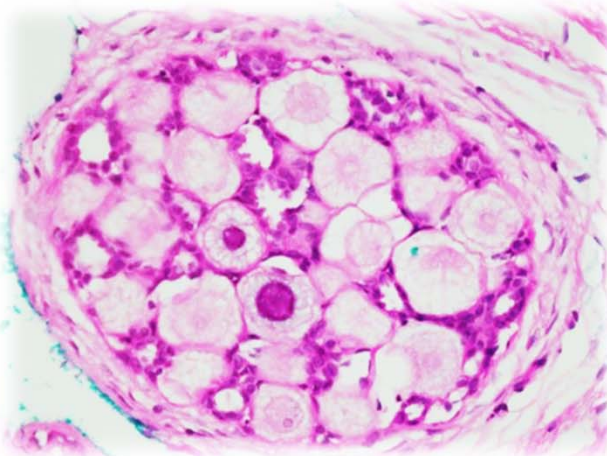

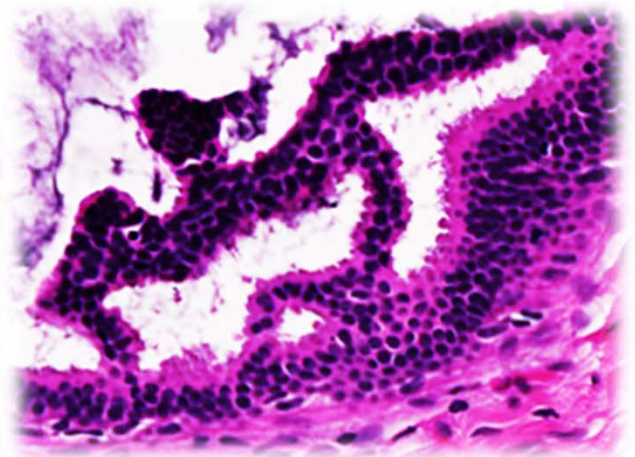

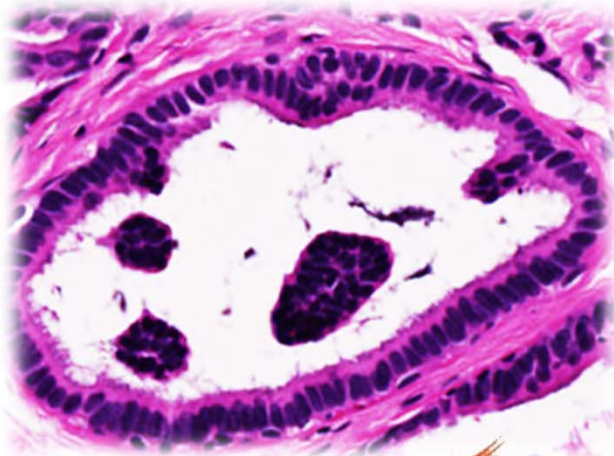

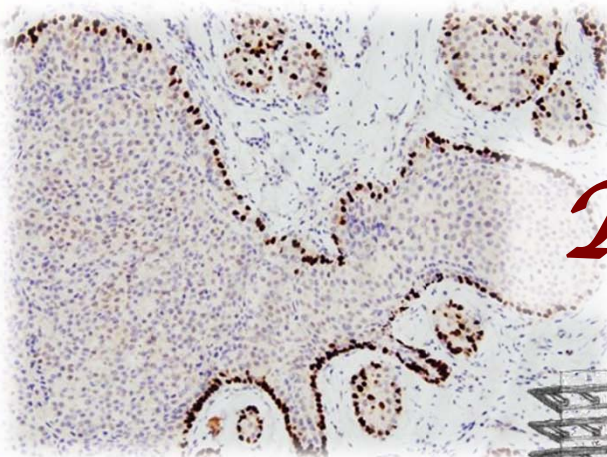

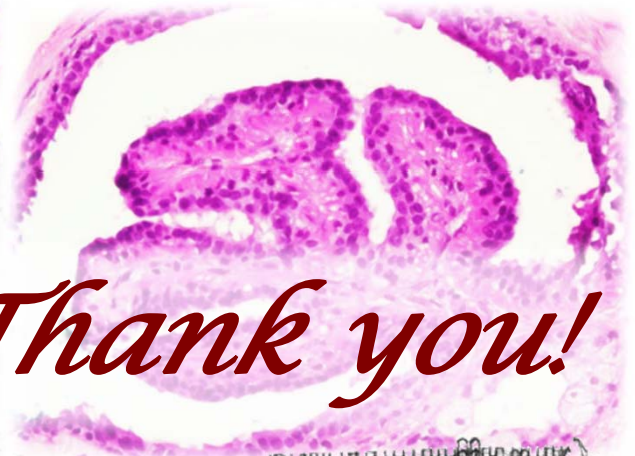

Thank you!



Singapore
General Hospital

SingHealth

Division of Pathology

  SingHealth DukeNUS
ACADEMIC MEDICAL CENTRE

PATHOLOGY

IAP

International Academy of Pathology
Singapore Division



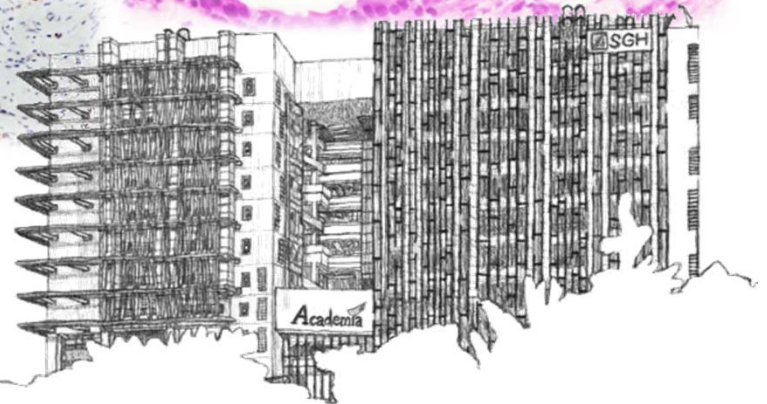

THE ACADEMIA,
SINGAPORE GENERAL HOSPITAL

09.05.2014

Handwritten signature