

## Case 10

53 year old female.

Right mastectomy and axillary clearance.

Irregular whitish tumour measuring 2.5cm was found at

the 12 o'clock position in the right breast.

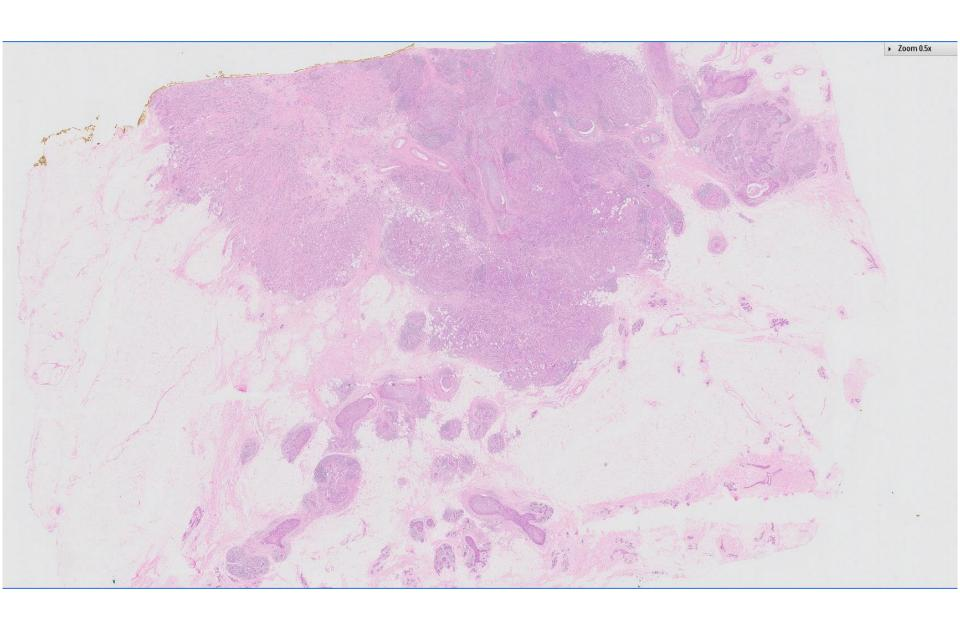

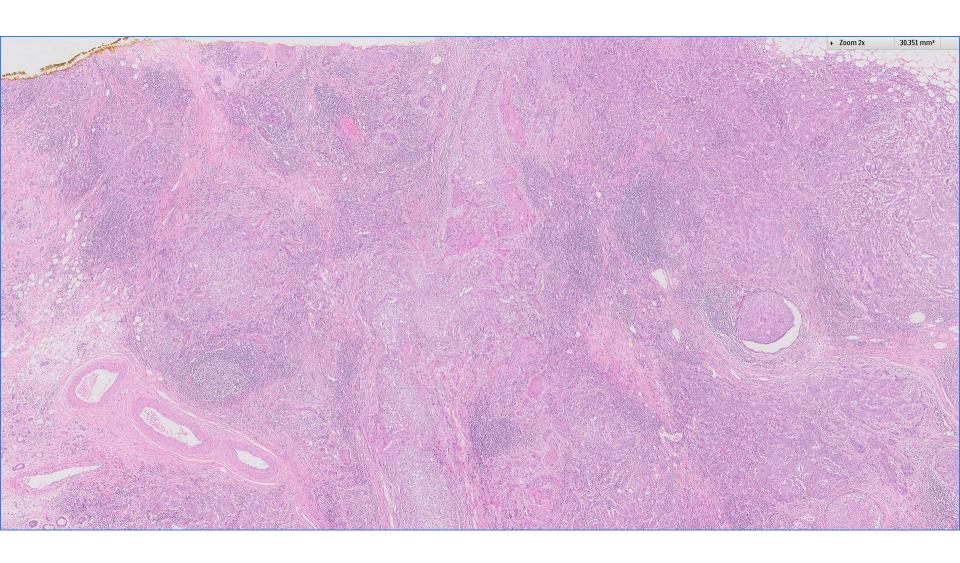

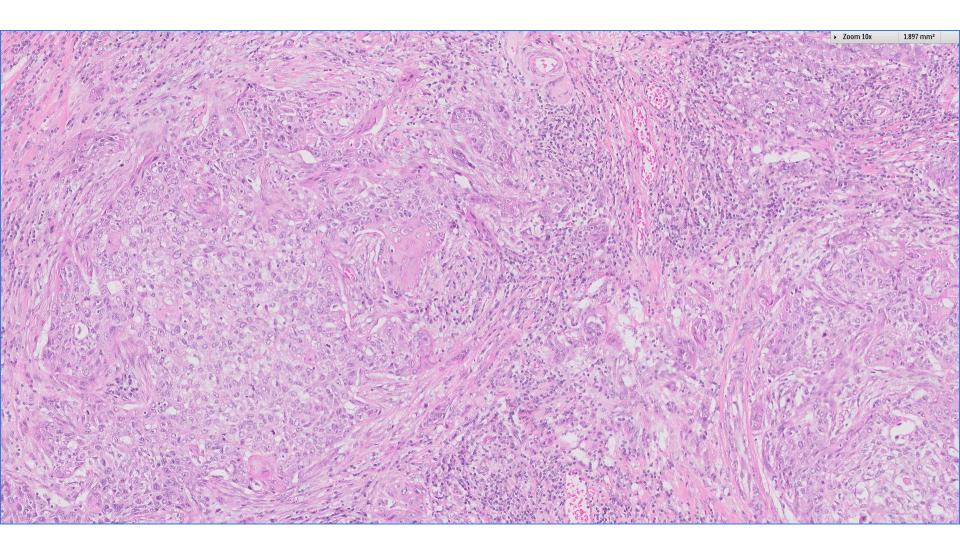

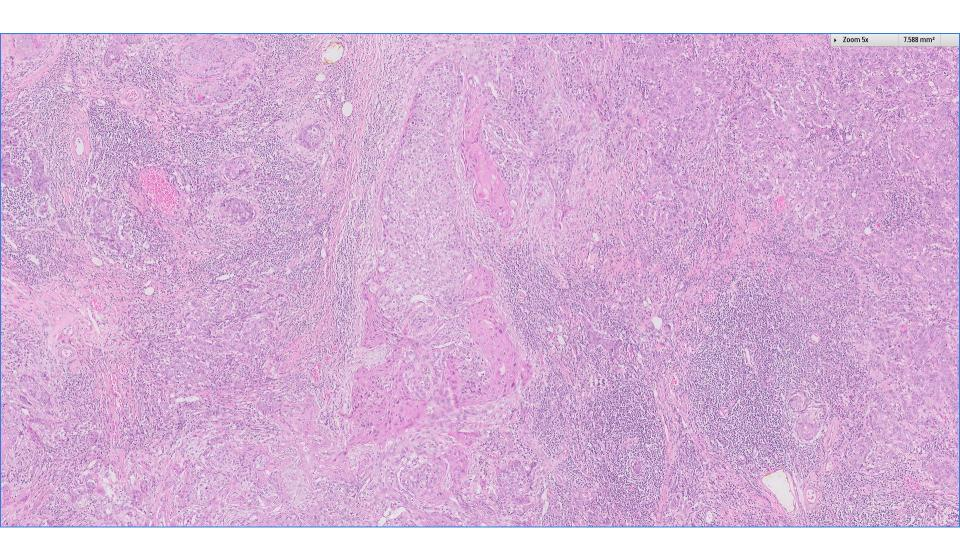

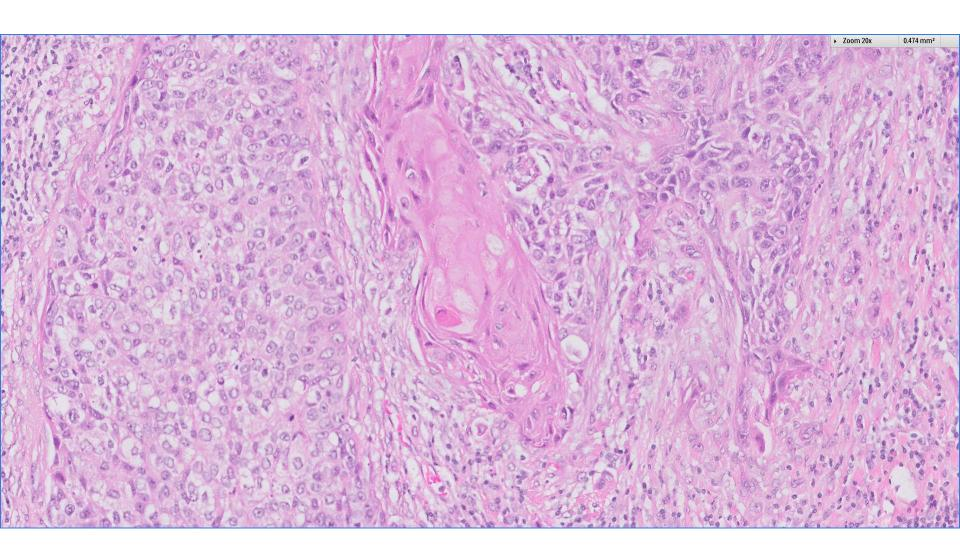

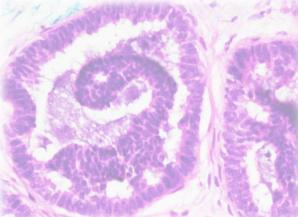

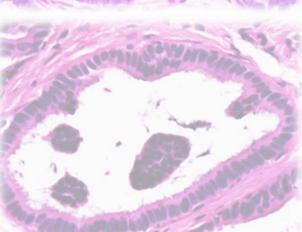

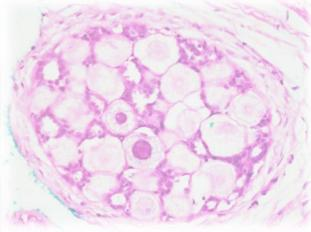

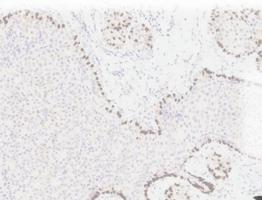

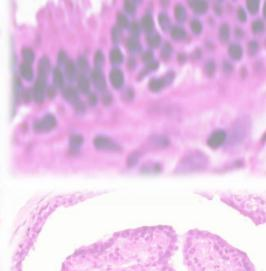

Thank you!







