

EP Case 7

74 year old female. Previous left breast wide local excision. Now presents with new lump above the scar.

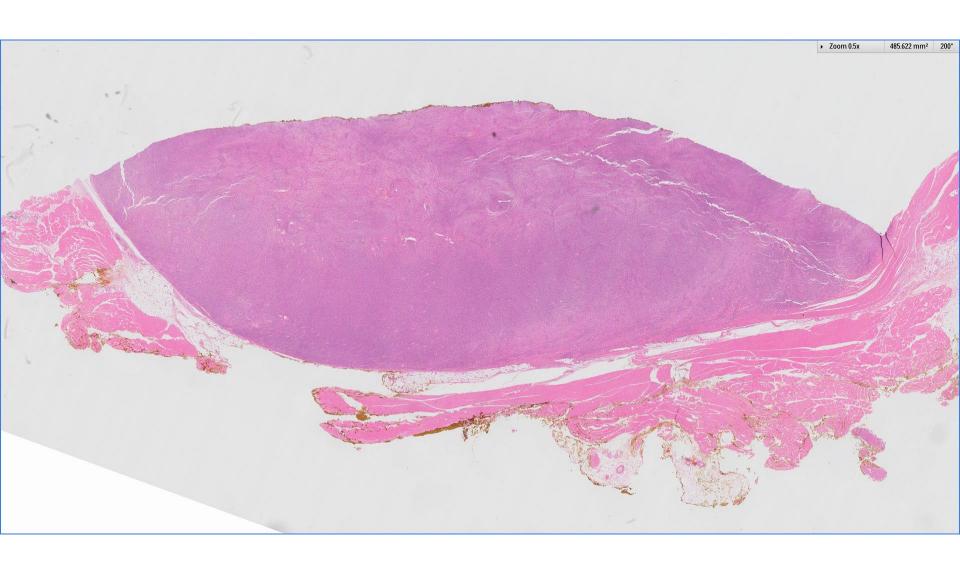

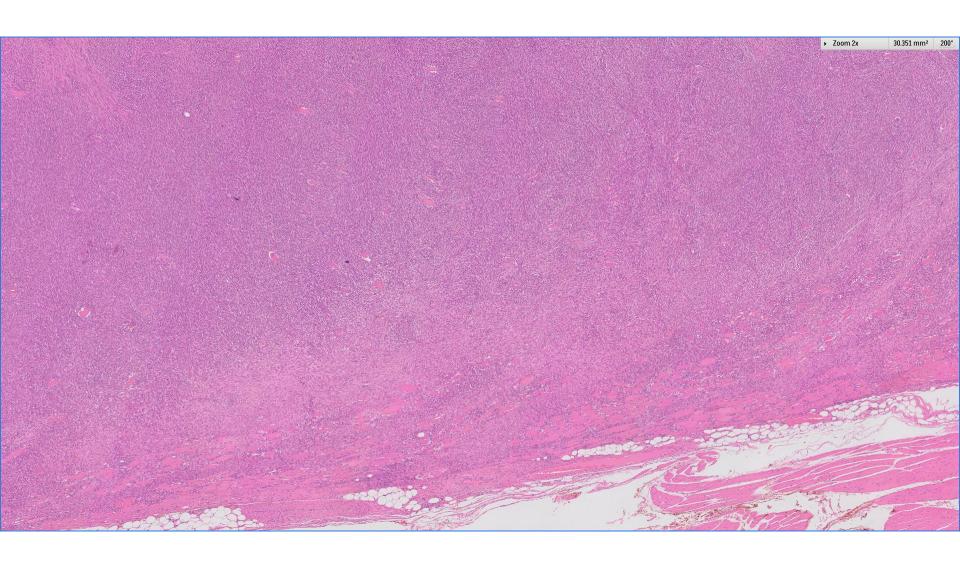

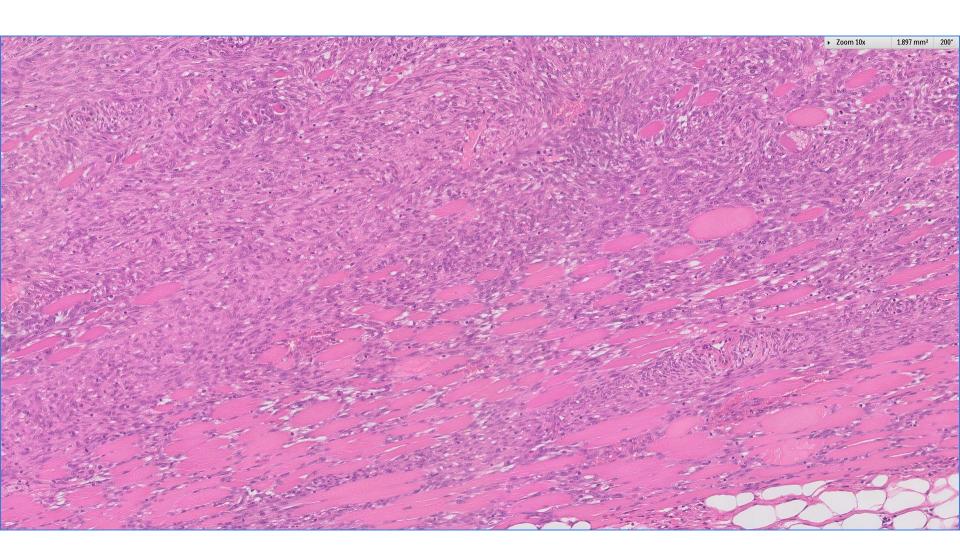

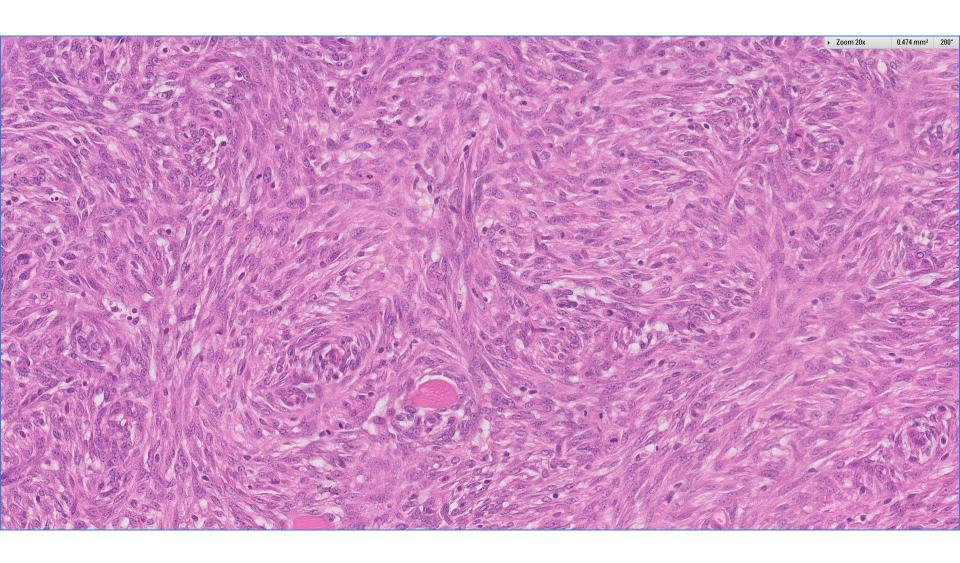

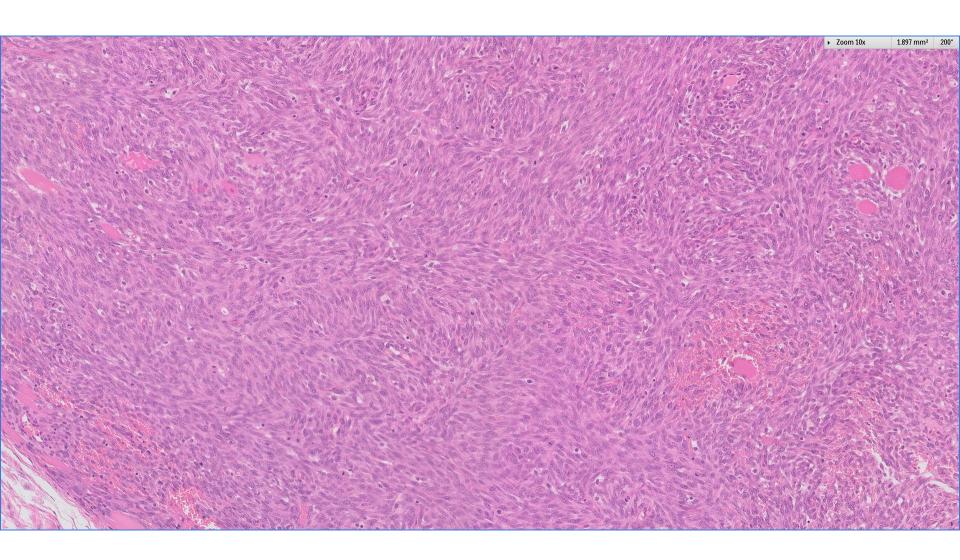

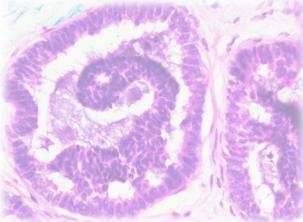

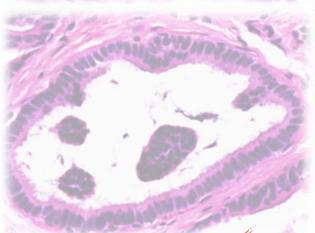

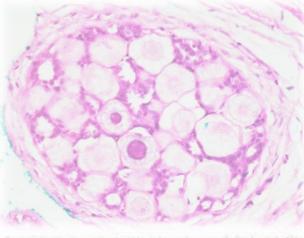

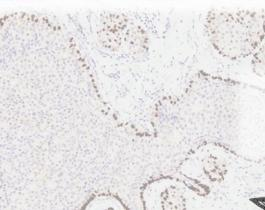

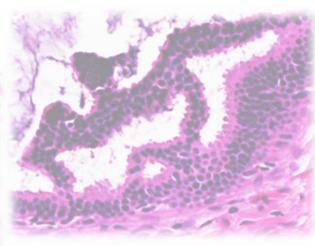

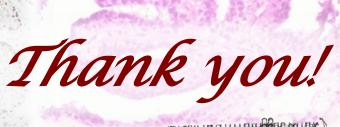

09.05.2014