

EP Case 5

80 year old female. Clinically malignant mass in left inframammary fold.

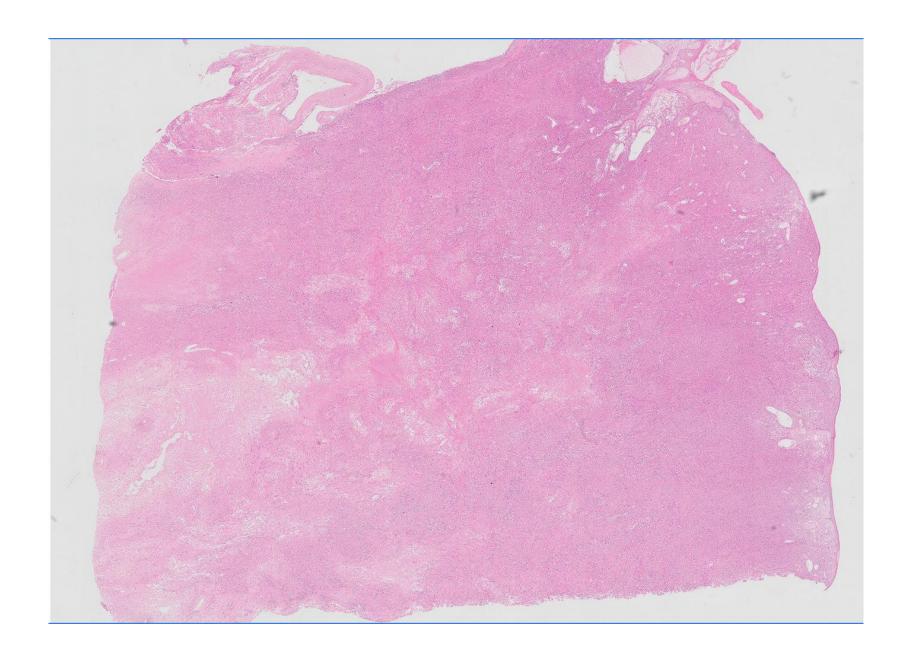

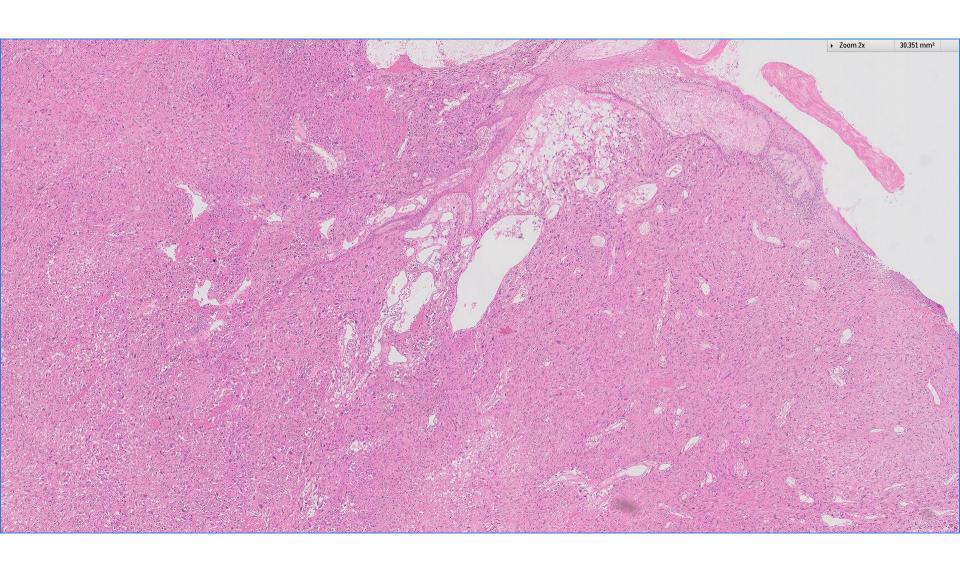

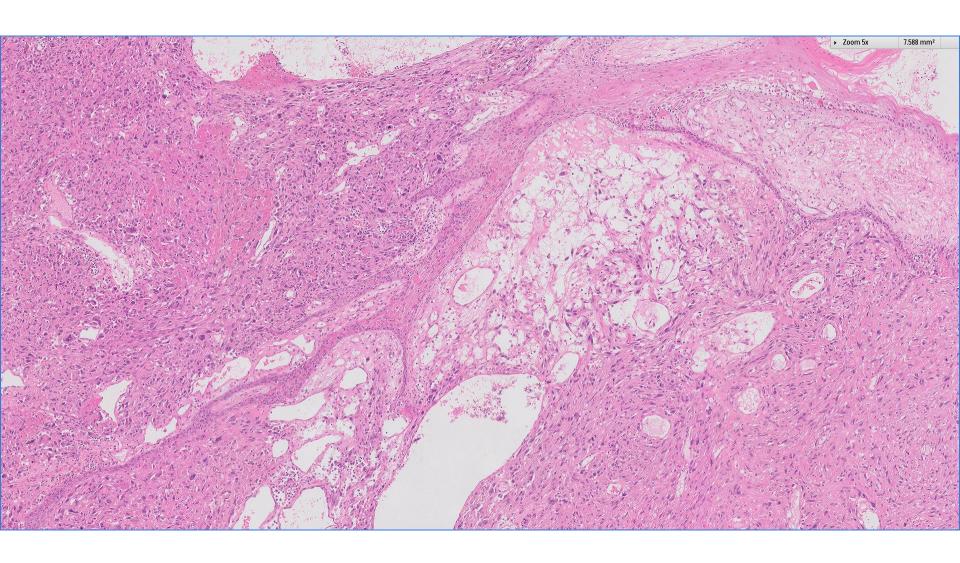

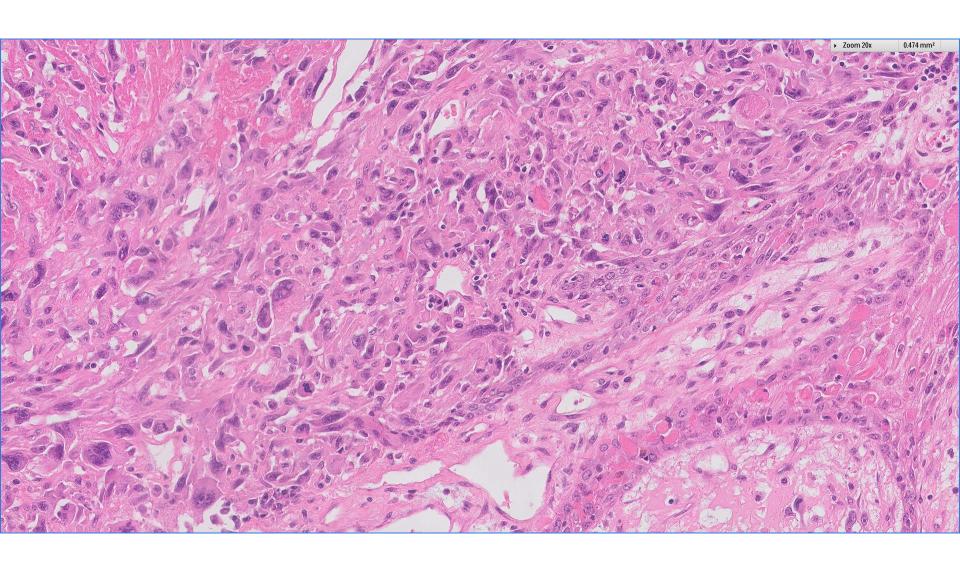

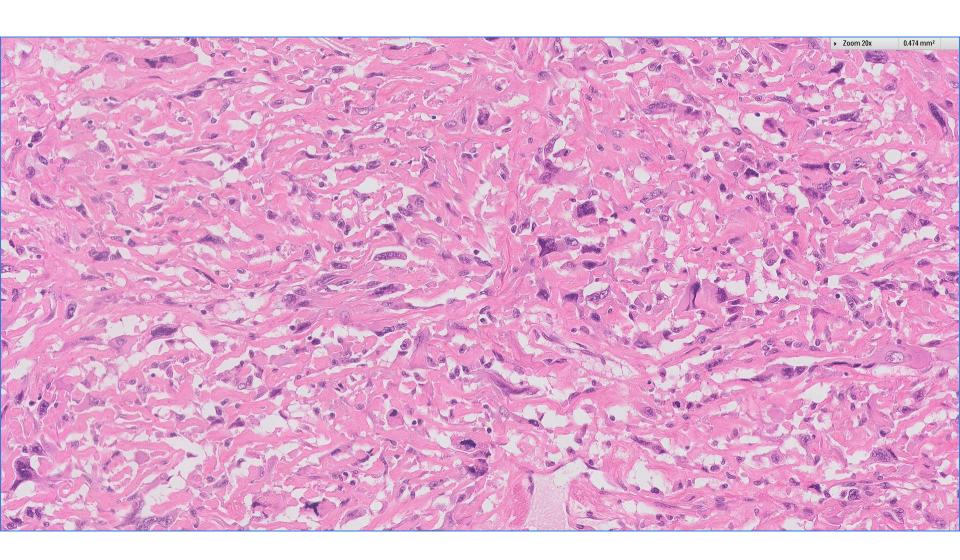

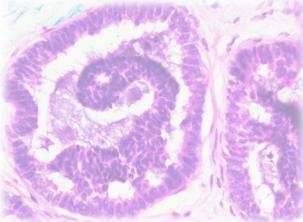

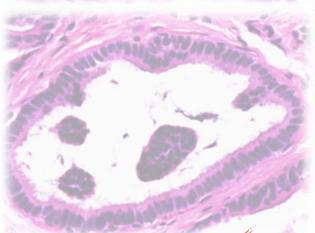

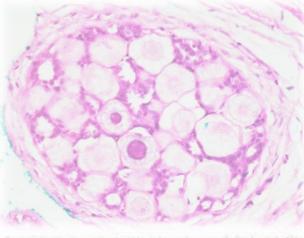

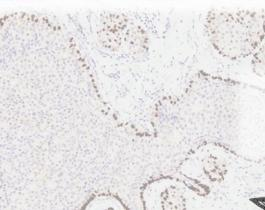

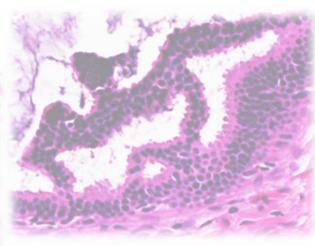

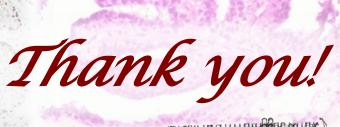

09.05.2014