

## EP Case 4

83 year old female. Previous left breast surgery in 1968. New lump in area of scar suspicious for malignancy.

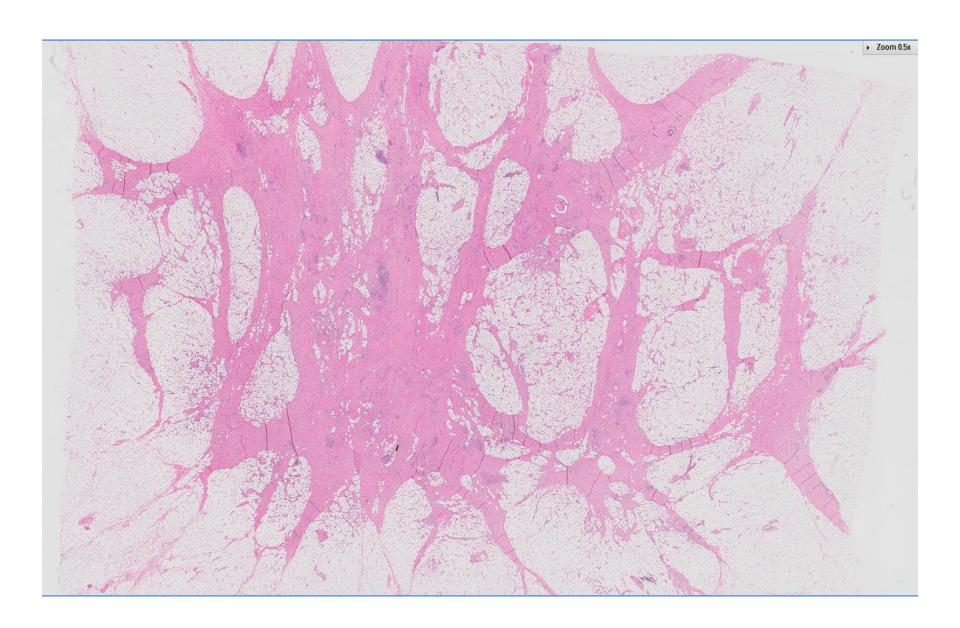

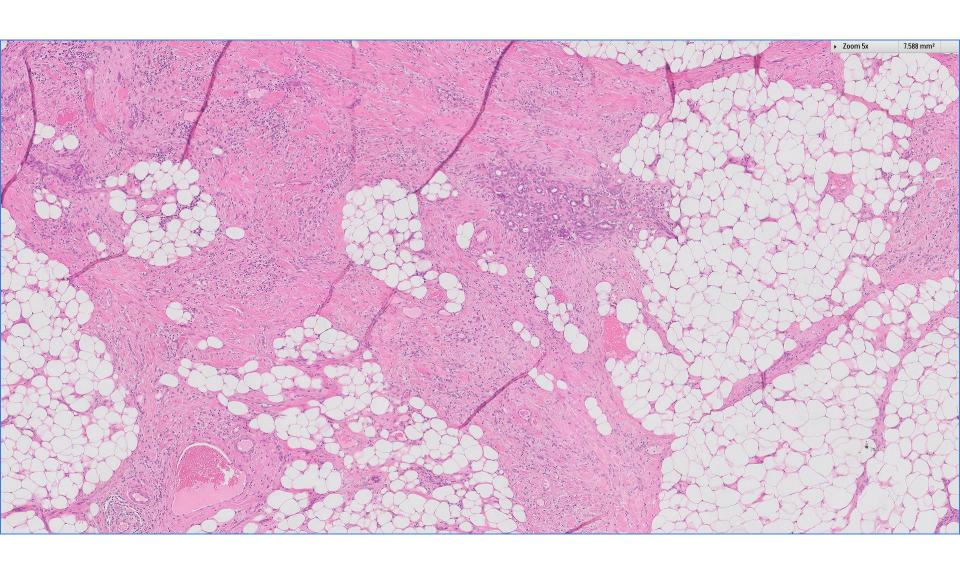

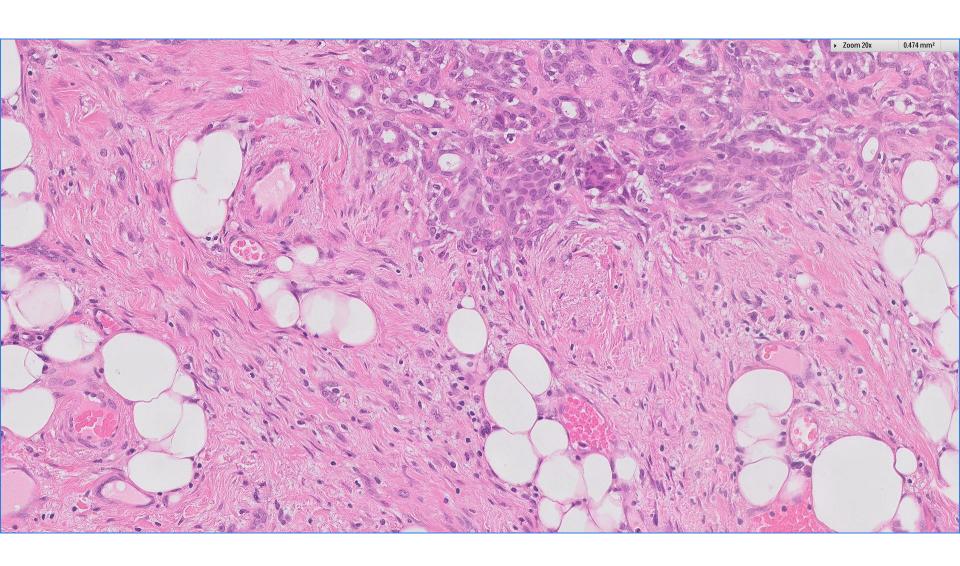

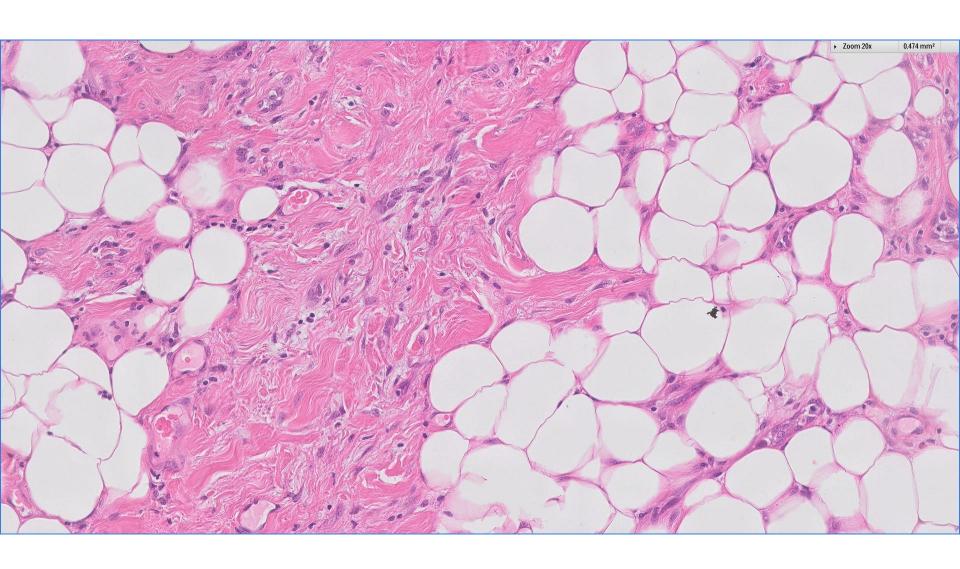

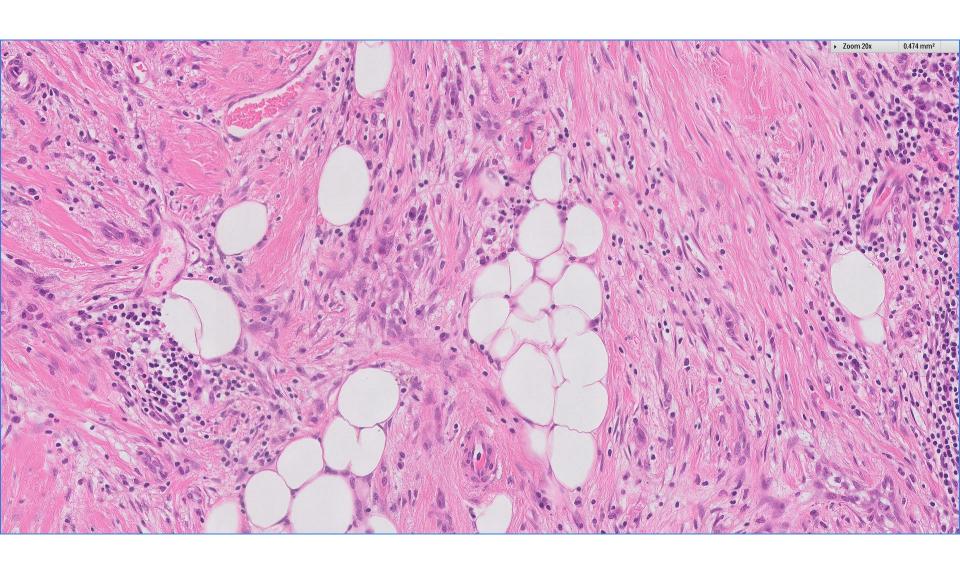

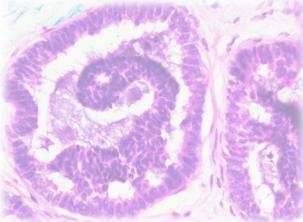

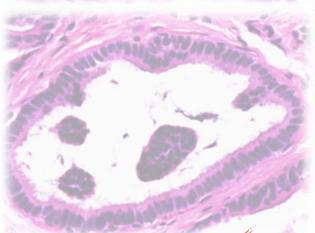

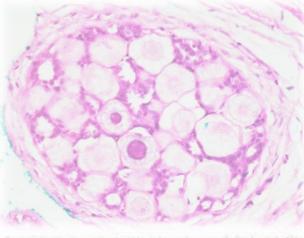

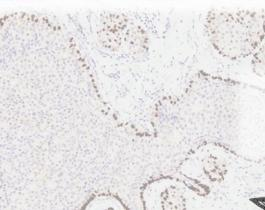

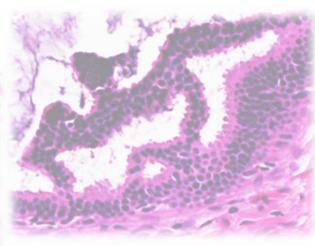

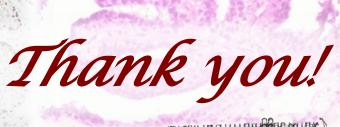

09.05.2014