

EP Case 3

54 year old female. Screening mammogram shows grouped cluster of calcifications in in left UOQ. ? DCIS.

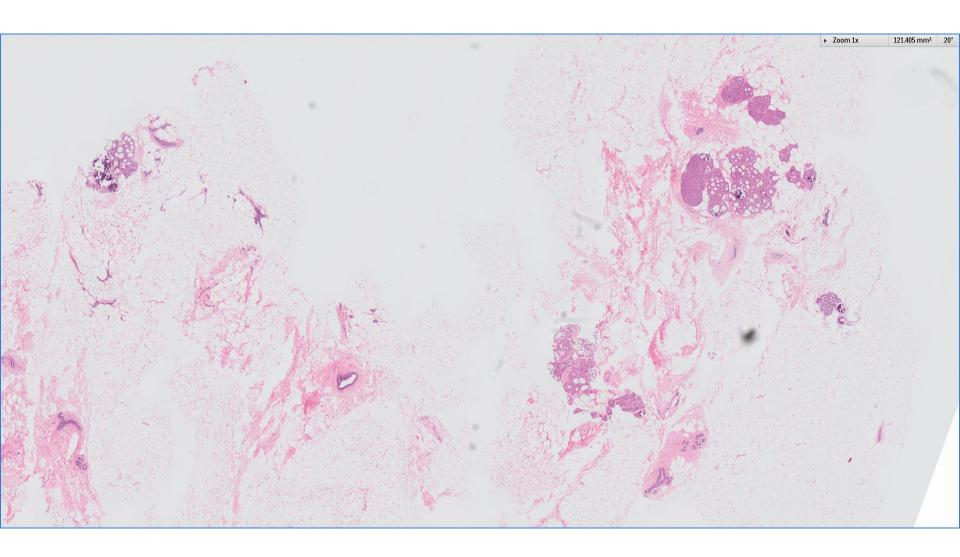

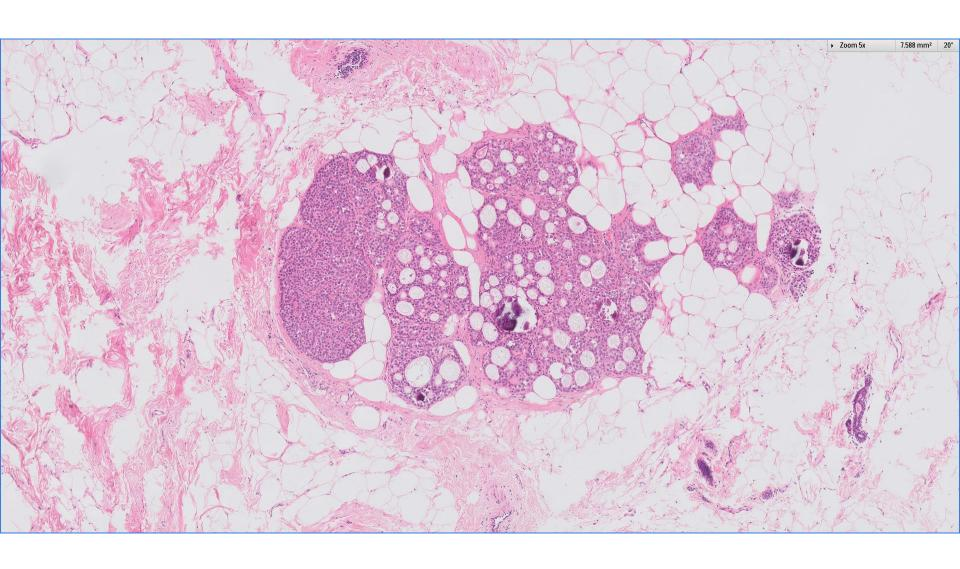

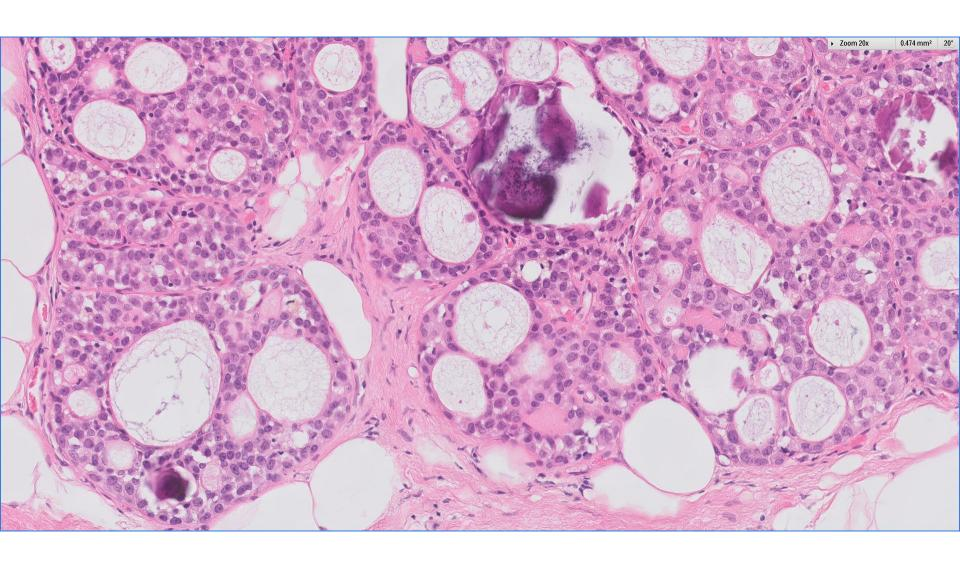

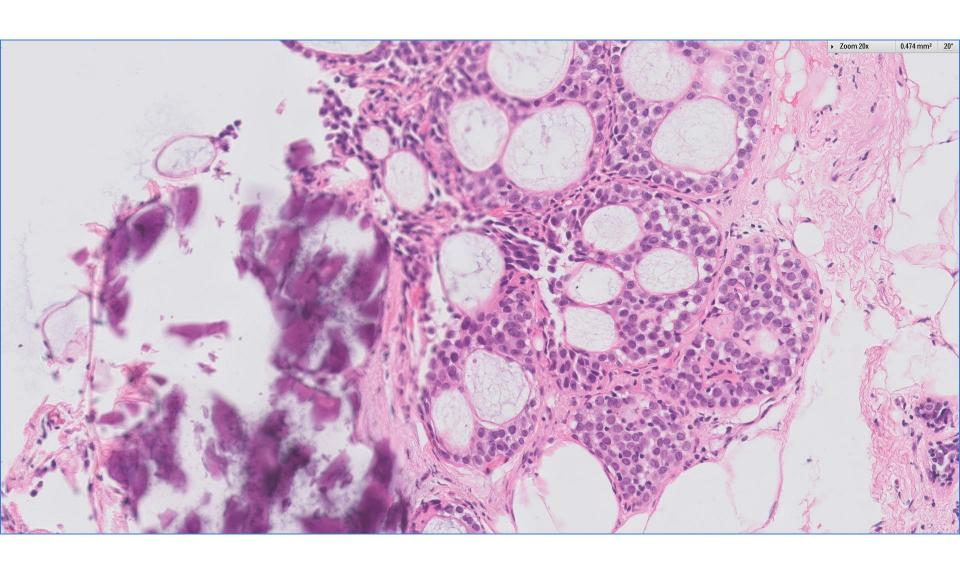

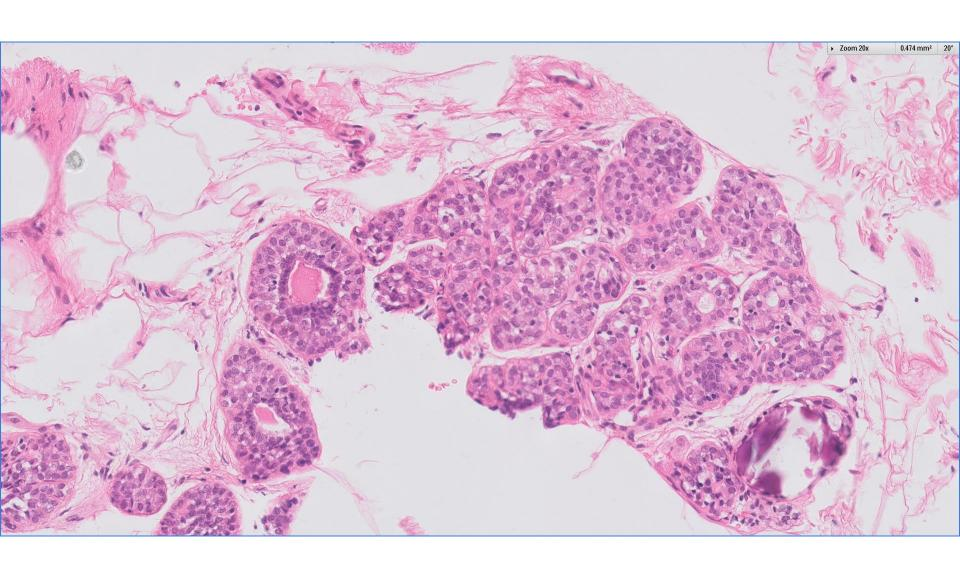

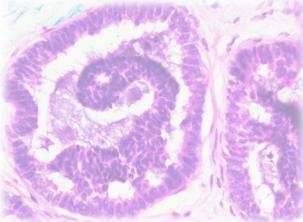

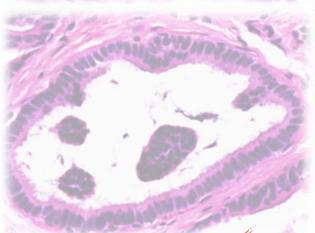

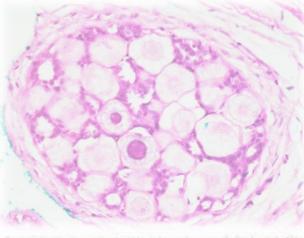

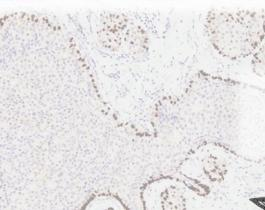

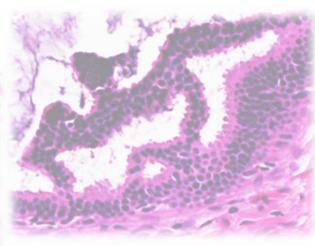

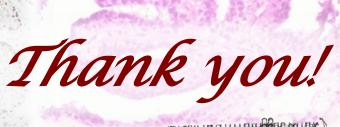

09.05.2014