<u>CASE 8</u>

36 year old Chinese lady complained of right nipple discharge. Ultrasound scans showed a dilated intramammary duct with non-specific echoes within. A mammotome biopsy of the lesion was performed.

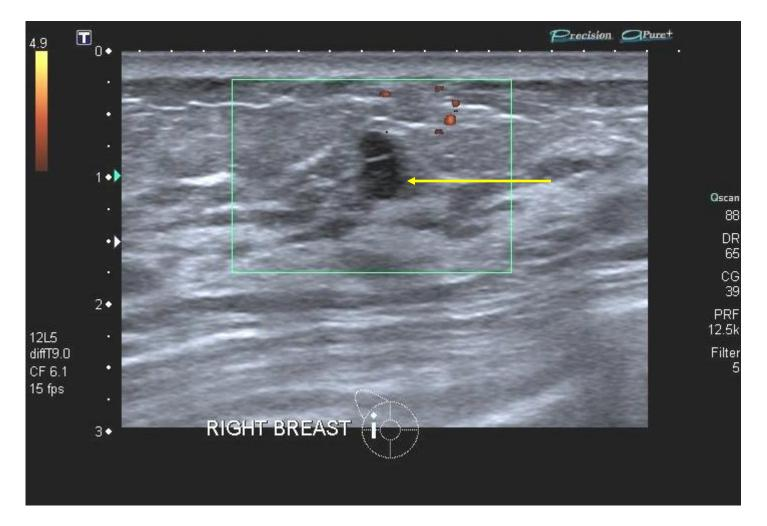

Dilated intrammary duct with some non-specific echoes within it (yellow arrow)

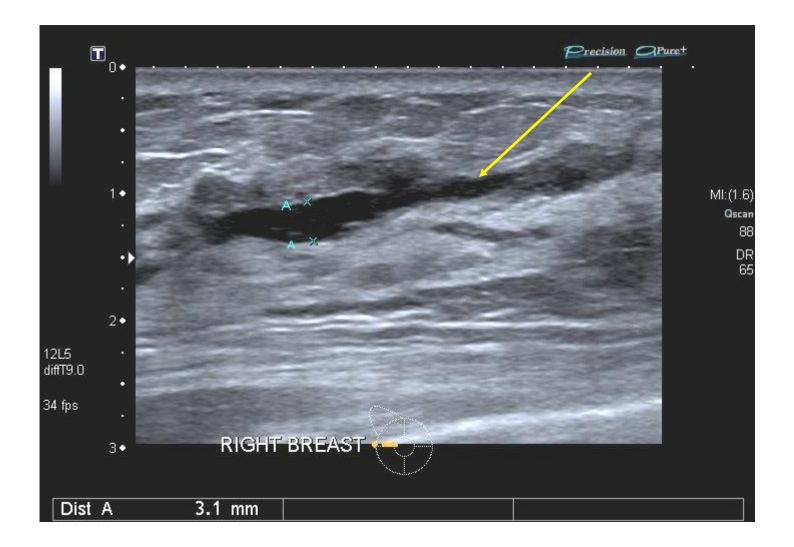

Dilated intrammary duct with some non-specific echoes within it (yellow arrow)

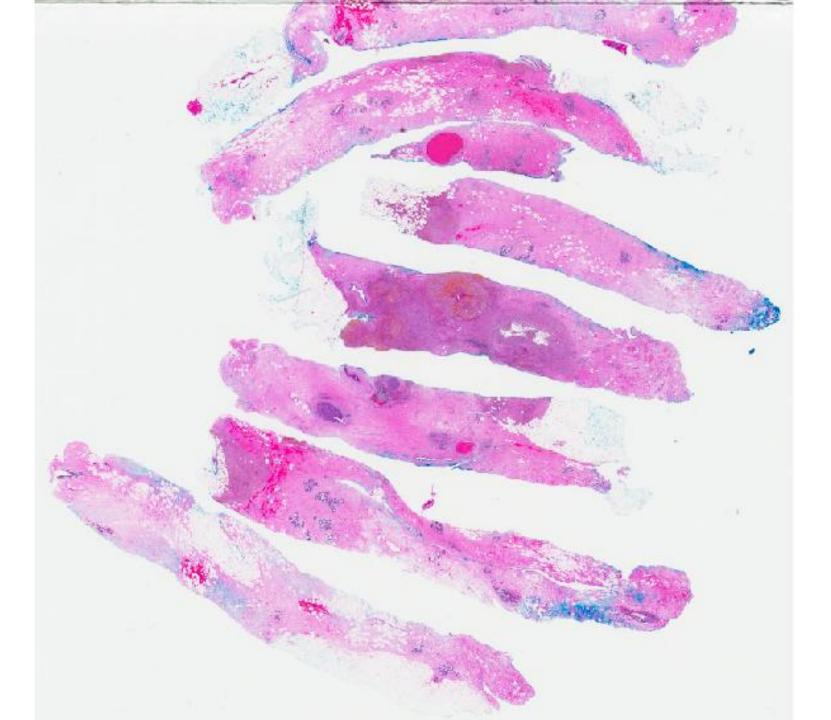

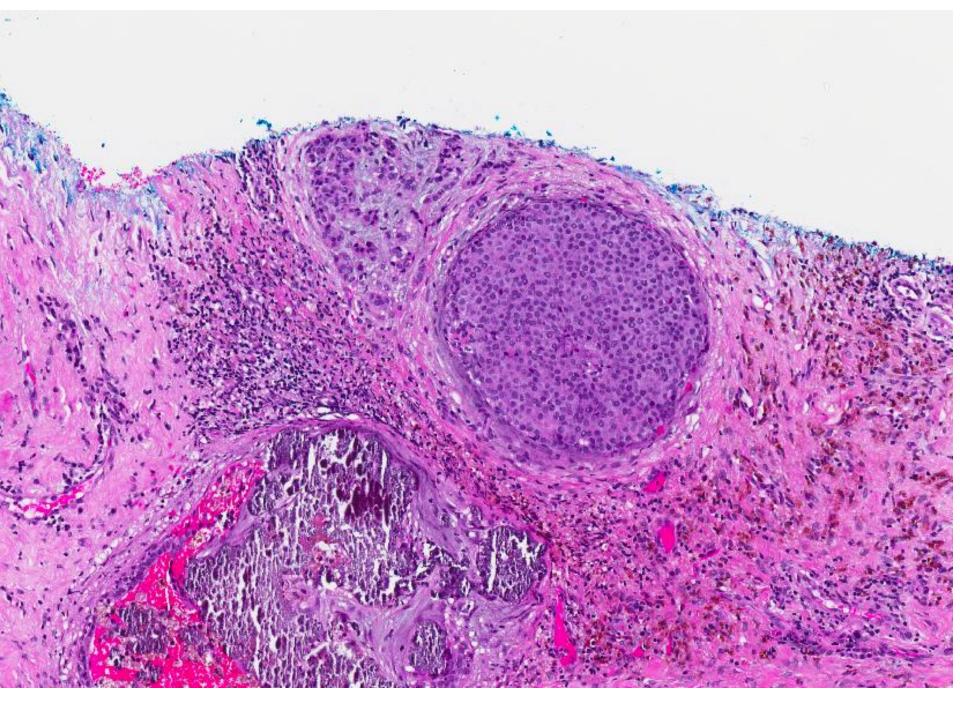

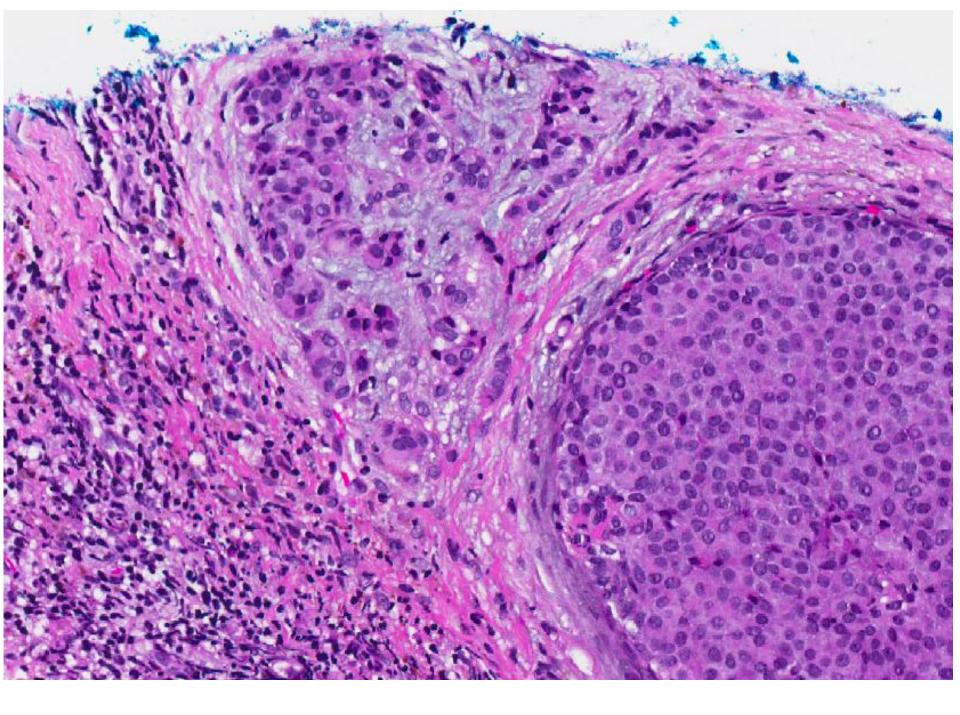

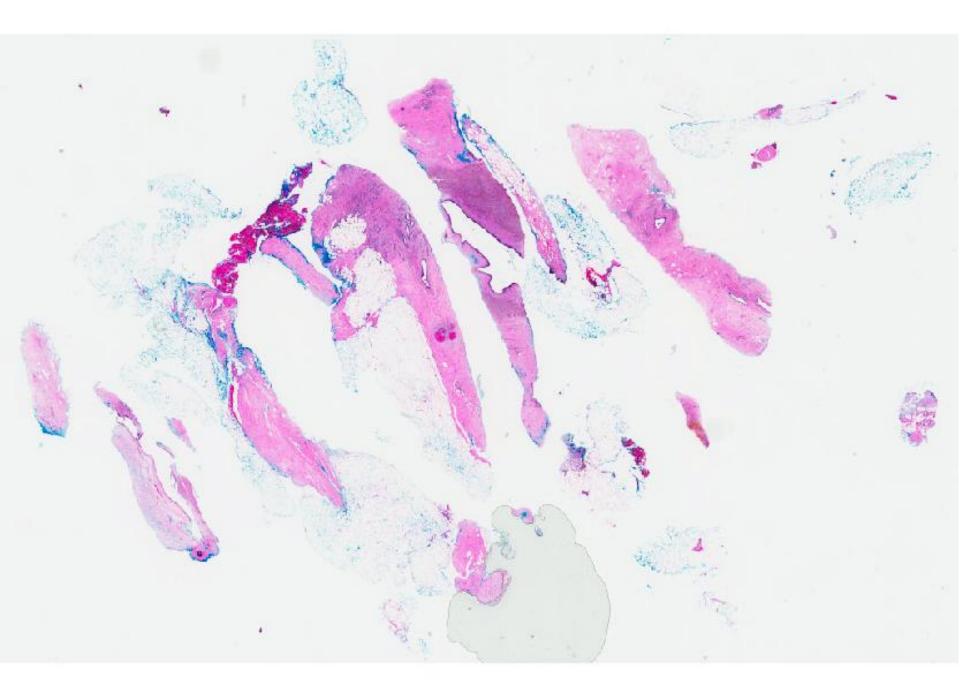

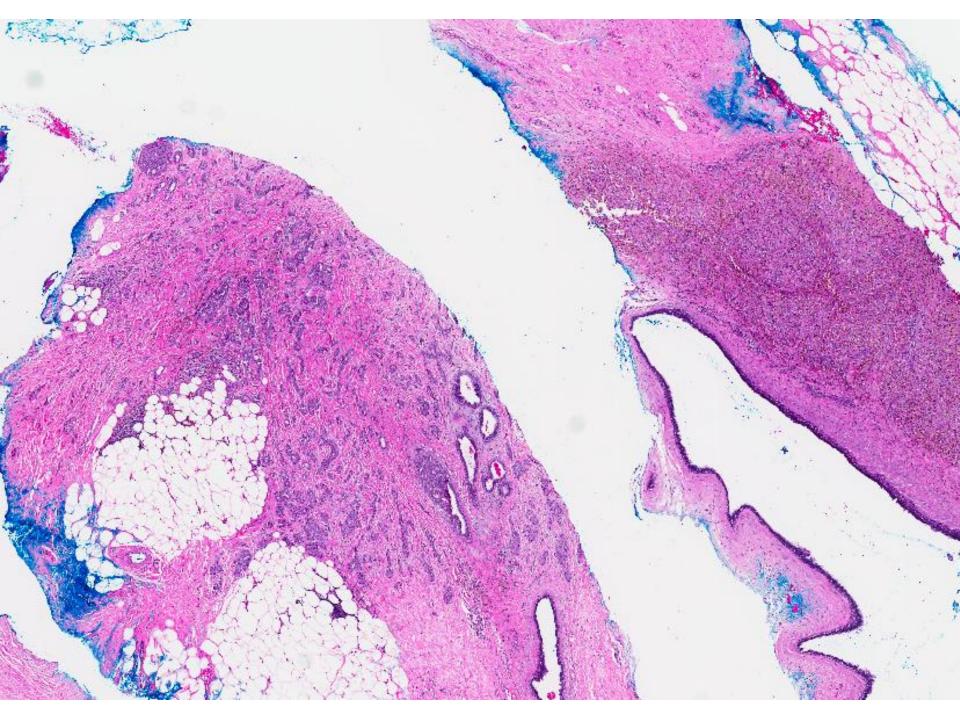

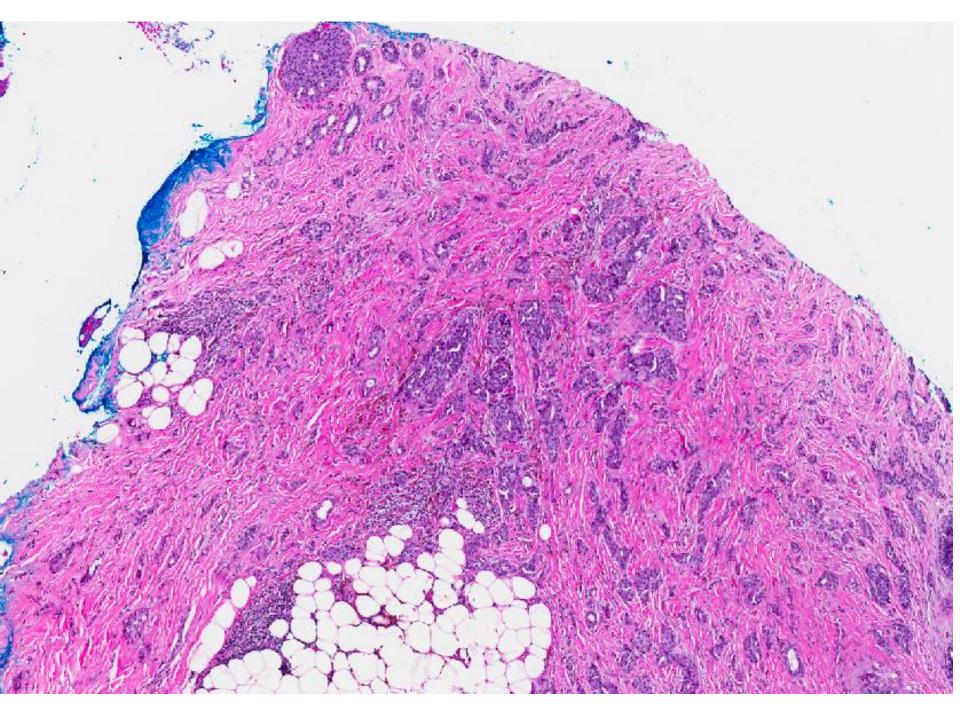

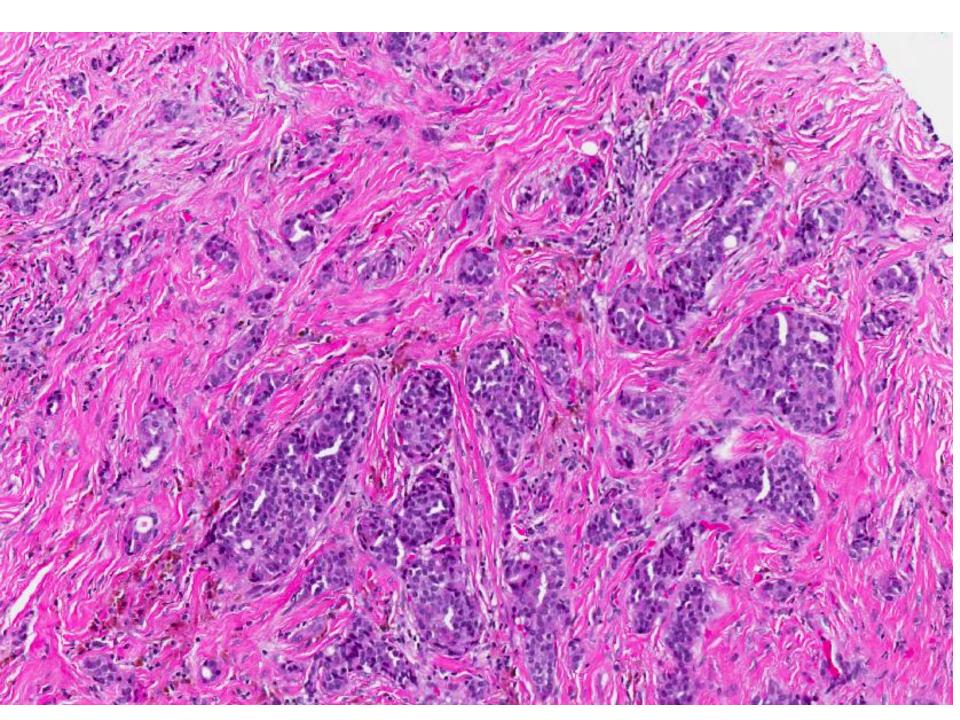

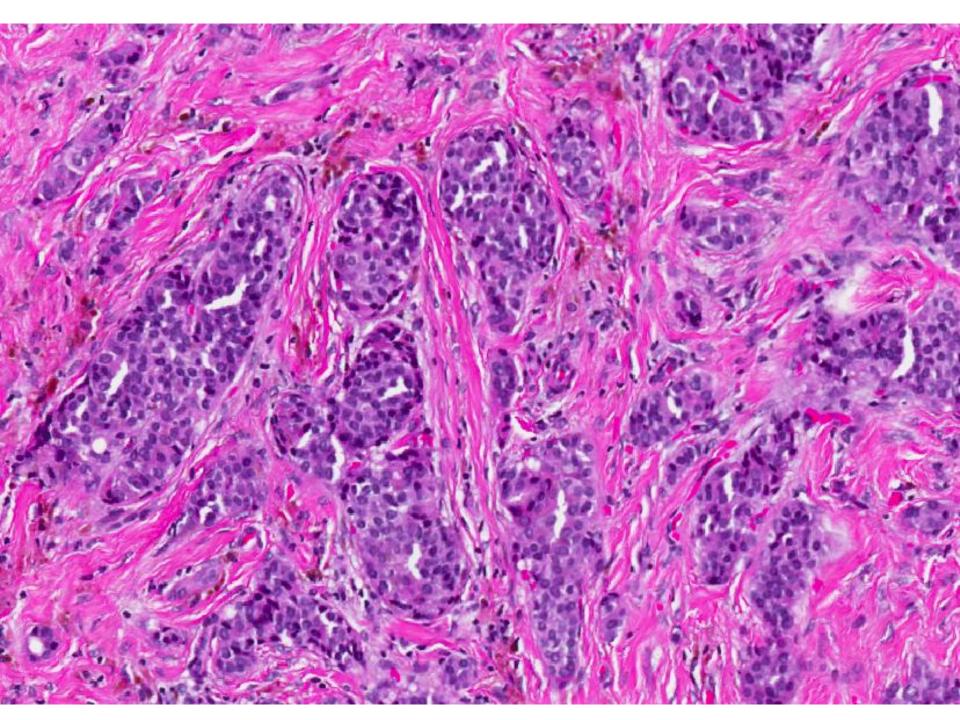

Diagnosis

- Incidental low grade invasive carcinoma with ductal features, 3 mm.
- Fibrocystic changes with duct ectasia, granulomatous response and dystrophic calcification.